Arthroplasty Today 2 (2016) 205-209

FLSEVIER

Contents lists available at ScienceDirect

Arthroplasty Today



journal homepage: http://www.arthroplastytoday.org/

# Original research

# Ceramic-on-ceramic bearings total hip arthroplasty in young patients

Tao Wang, MD<sup>a</sup>, Jun-Ying Sun, MD<sup>a,\*</sup>, Xi-Jiang Zhao, PhD<sup>a, b</sup>, Yong Liu, MD<sup>a</sup>, Hai-bo Yin, MD<sup>a</sup>

<sup>a</sup> Department of Orthopedic Surgery, The First Affiliated Hospital of Soochow University, Suzhou, China <sup>b</sup> Department of Orthopedic Surgery, The Affiliated Hospital of Jiangnan University, Wuxi, Jiangsu, China

## ARTICLE INFO

Article history: Received 27 January 2016 Received in revised form 27 April 2016 Accepted 28 April 2016 Available online 25 August 2016

Keywords: Ceramic-on-ceramic bearings Total hip arthroplasty Younger patients Activity level

## ABSTRACT

*Background:* The results of ceramic-on-ceramic (CoC) total hip arthroplasty (THA) in younger patients were not univocal. This study aims to evaluate the results of CoC bearing THA in patients younger than 50 years.

*Methods:* A total of 90 younger patients performed CoC THAs during March 2003 and May 2008 were included in this study. Hip function and activity were evaluated with Harris hip score and University of California Los Angeles activity score. We had discussed survival rates, radiological findings of component loosening or osteolysis, and ceramic-related complications in these patients.

*Results:* The mean Harris hip score increased from  $46.3 \pm 12.0$  points (range, 28-70 points) before surgery to  $92.5 \pm 5.6$  points (range, 78-100 points) at the final follow-up. The mean preoperative University of California Los Angeles activity score was  $4.2 \pm 1.1$  points (range, 2-6 points), which improved to a mean of  $7.2 \pm 1.3$  points (range, 4-10 points). At the time of the last follow-up, there was found to be 1 occurrence of hip dislocation, 1 squeaking, and 2 "sandwich" ceramic liners fractured during normal activity of daily living. No hips showed osteolysis or required revision for aseptic loosening. Kaplan-Meier survivorship with revision due to loosening or osteolysis was 100% and with revision due to ceramic fracture was 97.3% (95% confidence interval, 93.7%-100%) at a mean of 9.4 years.

*Conclusions:* This study with the use of CoC bearings THAs in younger patients have shown promising results and higher rate of survivorship without evidence of osteolysis.

© 2016 The Authors. Published by Elsevier Inc. on behalf of The American Association of Hip and Knee Surgeons. This is an open access article under the CC BY-NC-ND license (http://creativecommons.org/ licenses/by-nc-nd/4.0/).

## Introduction

Total hip arthroplasty (THA) is among the most successful surgical operations because it relieves pain and restores hip function and mobility for various end-stage degenerative conditions of the hip joint [1,2]. Although THA was initially designed for elderly low-demanding patients, the benefit of this procedure in younger populations has also been well documented; thus, long-term results have increasingly improved over the last decades [3-5]. However, the consequences of bearing surface wear, including osteolysis and aseptic loosening, have been a leading reason of late revision THA, especially in younger and more active patients. Therefore, extended longevity of bearing can meet the increasing demand among

E-mail address: sunjunyingsuda@163.com

younger and more active patients requiring hip replacement; such demand is increasingly becoming an important issue.

Hard-on-hard bearing couples, including metal-on-metal (MoM) and ceramic-on-ceramic (CoC), which are regarded as the optimal choice for the younger and more active patients [6-8], offer the potential to decrease the prevalence of revision THA caused by bearing surface-related failures. However, concerns on the use of MoM bearings exist because they are associated with elevated metal ion levels and adverse local tissue reactions [9]. Conversely, the advantage of CoC bearing is not only the complete avoidance of metal debris but also the reduced risk of wear-induced osteolysis over ultrahigh molecular weight polyethylene. Many studies have reported that the long-term clinical and radiographic results of CoC bearings were promising. However, the long-term results of CoC THAs in younger patients have not been univocal [10,11]. Therefore, the purposes of this study were to summarize the following: (1) the clinical results with CoC cementless THA in younger and more active patients; (2) the survival rate of the CoC bearing THAs; and (3) the results of the activity level, work experience, and career choice.

http://dx.doi.org/10.1016/j.artd.2016.04.004

No author associated with this paper has disclosed any potential or pertinent conflicts which may be perceived to have impending conflict with this work. For full disclosure statements refer to http://dx.doi.org/10.1016/j.artd.2016.04.004.

<sup>\*</sup> Corresponding author. 188 Shizi Street, Suzhou, Jiangsu 215006, P.R. China. Tel.: +86 051267780249.

<sup>2352-3441/© 2016</sup> The Authors. Published by Elsevier Inc. on behalf of The American Association of Hip and Knee Surgeons. This is an open access article under the CC BY-NC-ND license (http://creativecommons.org/licenses/by-nc-nd/4.0/).

### Material and methods

We retrospectively reviewed the medical records of patients who underwent THA from March 2003 to March 2008. Inclusion criteria consisted of patients aged <50 years undergoing primary THAs without cement. A total of 100 primary THAs performed in 93 patients qualified for this study. Of these, 3 patients (3 hips) were lost to follow-up. The remaining 90 patients (97 hips) were available for a complete analysis. The mean patient age at surgery was  $39.0 \pm 8.2$  years (range, 19-50 years old). Forty (44.4%) patients were male and 50 (55.6%) were female. The mean body weight (and standard deviation) was  $64.5 \pm 9.9$  kg (range, 40-89 kg), and the mean body mass index was  $23.25 \pm 2.95 \text{ kg/m}^2$  (range, 16.65-30.44  $kg/m^2$ ). The preoperative diagnostic reasons were avascular necrosis of femoral head in 36 hips, developmental dysplasia of the hip in 23 hips, ankylosing spondylitis in 5 hips, posttraumatic arthritis in 6 hips, primary degenerative arthritis in 15 hips, femoral neck fracture in 7 hips, and rheumatologic disease in 5 hips (Table 1). This study was approved by our institute's ethics committee.

All recorded cementless THAs were performed by the same surgeon through a modified Harding approach. The acetabular component were the SPH Contact acetabular component (Lima-Lto, Italy; n = 57) or Duraloc (DePuy, Warsaw, IN, USA; n = 40). The acetabular cup was fixed with an inclination angle at  $40^{\circ}$ - $45^{\circ}$  and anteversion at  $15^{\circ}$ - $25^{\circ}$  after the acetabular had been reamed. On the femoral side, the femoral components were the C2 stem (Lima-LTO, Italy) or Corail stem (DePuy) in 57 and 40 hips, respectively. Sizes of femoral heads were 28 mm in all hips. The third-generation CoC bearing THAs, including the "sandwich" (Lima-Lto) and the BIOLOX Forte ceramic (Biolox Forte, CeramTec, Germany), were 57 and 40 hips, respectively.

The patients received antibiotic prophylaxis at 0.5 hours before surgery and continued for 48 hours after surgery. Patients were instructed to walk with crutches for toe-touch partial weight bearing for 3 weeks after surgery, except for developmental dysplasia of the hip patients who had femoral shortening osteotomy. Afterward, they were allowed to bear their weight as tolerated using 2 crutches for the next 4-6 weeks.

Clinical and radiographic evaluations were performed at 6 weeks, 3 and 6 months, and 1 year after surgery and annually thereafter. Patients were clinically evaluated for pain, walking, and range of motion using the Harris hip scores (HHSs) system [12]. The level of activity of the patients after THA was assessed with the University of California Los Angeles (UCLA) activity score [13] and Devane activity level scale [14]. Job and occupational choice was assessed by a questionnaire [15] (Table 2).

Radiographic postoperative evaluation consisted of anteroposterior and lateral views of the hip and pelvis and a true lateral view of the hip for cup position, osteolysis, implant loosening, and

#### Table 1

Demographic patient data and preoperative diagnosis for this study.

Characteristic	Number
Number of patients (hips)	90 (97)
Gender (male/female)	36/54
Age $(\overline{\mathbf{x}} + \mathbf{s}, \mathbf{y})$	39.0 ± 8.2 (17-45)
Weight $(\overline{\mathbf{x}} + \mathbf{s}, \mathbf{kg})$	64.5 ± 9.9 (40-89)
BMI $(\overline{\mathbf{x}} + \mathbf{s}, \mathbf{kg}/\mathbf{m}^2)$	23.25 ± 2.95 (16.65-30.44)
Preoperative diagnosis (number of patients/hips)	
Avascular necrosis of femoral head	33/36
DDH	21/23
Posttraumatic arthritis	6/6
Ankylosing spondylitis	4/5
Femoral neck fracture	7/7
Primary degenerative arthritis	15/15
Rheumatoid arthritis	4/5

DDH, developmental dysplasia of the hip.

#### Table 2

A questionnaire regarding job and occupation choice.

AQ1 What was your occupation before THA?
Student () Housewife () Sales marketing or service worker () Factory
worker () Farmer, fisherman, or Construction worker () Other ()
AQ2 Did you change your job after THA? YES ( ); NO ( )
AQ3 If you changed your job, what occupation did you choose after THA?
Student () Housewife () Sales marketing or service worker () Factory
worker () Farmer, fisherman, or Construction worker () Other ()
AQ4 When did you change your occupation? ( ) month(s) or ( ) year(s) after THA
AQ5 What was the main reason for the change of occupation? Was it because of
the THA you underwent?

ceramic fracture. Cup position was assessed according to the acetabular abduction angle and the anteversion angle on the picture archiving and communication system, digital radiograph system with use of the method of Murray [16] and Levinnek et al. [17]. Osteolysis was recorded at the acetabulum according to the zone described by DeLee and Charnley [18] and at the femoral component as described by Gruen et al. [19]. Loosening of the acetabular and femoral components was categorized according to previously accepted criteria [20,21]. Bony ingrowth was described according to the criteria of Engh et al. [21]. Heterotopic ossification was classified according to the system of Brooker et al. [22].

#### Statistical methods

The statistical analysis was performed using the SPSS19.0 (Chicago, Illinois, USA) statistical software system. Survivorship analysis was performed with the Kaplan-Meier method. Revision for osteolysis and loosening was regarded as one end point, and revision due to ceramic fracture at the time of follow-up was regarded as another end point. We determined differences in continuous variances between the preoperative and postoperative scores using a *t*-test for independent samples. The level of significance was set at P < .05.

#### Results

Ninety patients (100 hips) were available for analysis. The mean patient follow-up was 9.4  $\pm$  1.6 years (range, 7-12 years). All wounds healed uneventfully. No postoperative incisional infections and nerve and vascular injuries were observed. Two "sandwich" ceramic liners were fractured during normal activity of daily living after 7 and 9 years, respectively. One patient reported postoperative falling events at their bedside. A squeaking noise was heard in the left hip of a bilateral THA after 18 months, and it disappeared after 4 days. Acetabular abduction and anteversion were  $37^{\circ}$  and  $17^{\circ}$ , respectively. Heterotopic ossification developed in 10 hips by the time of the last follow-up. Six hips had grade I ossification, whereas 4 hips had grade II ossification.

A significant improvement in function was observed as measured with the HHS and UCLA scores. Mean preoperative HHS was  $46.3 \pm$ 12.0 points (range, 28-70 points) and improved to  $92.5 \pm 5.6$  points (range, 78-100 points) at the final follow-up (P = .00 < .05). Of the patients, 83 showed excellent results (80-100), whereas 7 had fair result (70-79). Mean preoperative UCLA scores were  $4.2 \pm 1.1$  points (range, 2-6 points) and this improved to  $7.2 \pm 1.3$  points (range, 4-10 points) at the last follow-up (P = .00 < .05). According to the activity level scale of Devane et al., 13 patients were graded as level 5, 53 were graded as level 4, 20 were graded as level 3, and 4 were graded as level 2 in our series. About 95.6% of patients were able to participate regularly in leisure activities, such as gardening, swimming, and daily routines; 14.4% of them could perform strenuous manual labor. Eight patients had changed their work involving heavy labor before the operation to light manual work after it. Twelve patients were unemployed after operation. The remaining 70 patients were back to work after operation, and most of them engaged in sedentary work, such as office and manual work.

All 97 hips showed radiographic evidence of osseointergration at last follow-up. The mean abduction angle and anteversion of the acetabular component were  $39.9^{\circ} \pm 6.3^{\circ}$  (range,  $26^{\circ}-56^{\circ}$ ),  $15.2^{\circ} \pm 4.51^{\circ}$  (range,  $8^{\circ}-26^{\circ}$ ), respectively. No acetabular component or femoral stem showed radiographic signs of loosening, and no periprosthetic osteolysis was observed around any acetabular cup or femoral stem (Fig. 1).

Kaplan-Meier survivorship as an end point of revision for loosening or osteolysis was 100% at mean 9.4 years. Survivorship rate with revision for ceramic fracture was 97.3% (95% confidence interval, 93.7%-100%) (Fig. 2).

### Discussion

CoC bearing THA has been developed first in the 1970s by the French orthopaedic surgeon Pierre Boutin [23,24]. To date, the ceramic component has developed for 4 generations. The early generation of ceramic component has a high failure rate because of flaws of the design and technology. O'leary et al. [25] reported 69 hips, of which 19 hips (27.2%) were revised and with an average time to revision of 26.2 months. With the development of the design and manufacturing process of ceramics, contemporary CoC bearings have shown better mechanical and superior wear characteristics compared with the early generation ceramics [2]. Wear rate was calculated to be 1000 times less than metal-onpolyethylene and 40 times less than MoM bearing surfaces. In our study, we used the third-generation CoC bearing, resulting in no osteolysis induced by ceramic debris. Capello et al. [26] reported a prospective, randomized, multicenter study of alumina ceramicon-alumina ceramic bearing couples, where osteolysis was seen in only 4 (1.4%) of 287 hips with ceramic bearings compared with 25 (30.5%) of the control group with a traditional mental-onpolyethylene bearing surfaces. Topolovec et al. [27] compared 4 different bearing couples with a detailed radiographic analysis from the same period. Osteolysis was observed in 13 hips (2.95%, 13/441 hips) in the metal-on-polyethylene group compared with 2 hips (0.76%, 2/263 hips) in the CoC group. Kim et al. [28] also investigated a retrospective study that no acetabular or femoral osteolysis was detected in any hip through radiograph and computed tomography scan for an average of 11.1 years (follow-up). Some clinical data also demonstrated that CoC bearing couples had no adverse reaction to wear debris at 10-20 years [29]. The study by Yoon et al. [30] reported that the histological examination has identified wear debris with individual macrophages in the periprosthetic tissue of CoC bearings at revision, but the limited quantity or relative inertness of debris did not generate the foreign body granuloma necessary to trigger the osteolytic reaction. Therefore, CoC bearing THAs significantly reduces the wear rate because it avoids osteolysis, which is common in traditional polyethylene wear debris and improves the longevity of the component.

When THA success has been confirmed, returning to work and taking exercises became our clinical goal and the patients' expectation, especially among younger and more active patients [31,32]. Sechriest et al. [33] found that UCLA scores were positively correlated with postoperative HHSs (r = 0.52, P = .001). Ollivier et al. [32] indicated that the clinical outcomes and functional improvement were greater in high-impact sport group compared with the low-activity group. Lubbeke et al. [34] also noticed that patients with the highest activity (as evaluated by UCLA score) had the best outcome and highest satisfaction after surgery. In this study, UCLA scores were significantly improved from preoperative to postoperative (P < .05). Patients with high UCLA scores also have high HHS, and this result was similar to results obtained by Lubbeke et al. [34] and Sechriest et al. [33]. In addition, the results from our study also showed that THA affects patients' occupation choice. Eight patients (8.9%) changed their job from heavy labor to light manual labor because they were worried about their hip problems. Eighteen patients (13.3%) did not work after THA because of their hip condition, although most of them stated that they considered THA when choosing a job.

In recent years, improvements in manufacturing process have made modern ceramic material stronger and have decreased the risk of fracture; however, ceramic fracture complication has not yet resolved. Yoo et al. [35] evaluated 93 primary alumina-on-alumina THAs after a minimum duration of 5 years follow-up. One patient (one hip) had experienced alumina femoral head fracture because

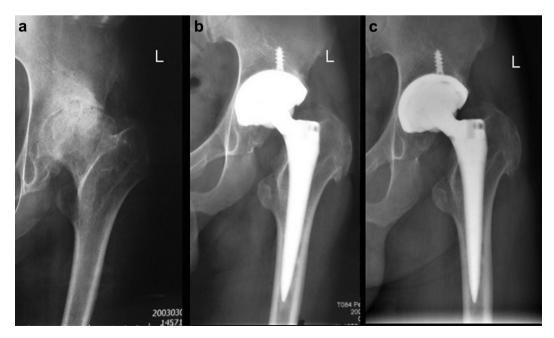

**Figure 1.** Preoperative anteroposterior radiograph of a left femoral head necrosis in a 37-year-old man (a). Anteroposterior radiograph at 7 days after operation with the third CoC bearing THA (b). Anteroposterior radiograph at 11 years postoperatively showing no evidence of osteolysis or loosening (c).

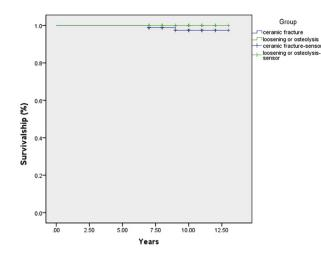

Figure 2. Kaplan-Meier survival curves with revision due to loosening or osteolysis and ceramic fracture as an end point, respectively.

of a major motor-vehicle accident. In addition, Kawano et al. [36] recently reported a set of sandwich ceramic fracture in 50 hips (50/270 hips), and the 13-year survival rate was only 68.0%. In our study, sandwich ceramic liners (3.5%, 2/57 hips) fracture occurred in two patients 7 and 9 years after surgery, respectively. The main cause of implant failure was the design defects of the sandwich ceramic implant, notably the impingement between the femoral stem and acetabular. As a result, we no longer used "sandwich" ceramic articulation in patients who are at risk of ceramic fracture. As for alumina-on-alumina ceramic prosthesis, no ceramic fracture occurred in any hips. In addition to the improvement of prosthetic design and ceramic materials, we also considered appropriately reducing the acetabular abduction angle to avoid edge loading to reduce the ceramic fracture rate. Some authors also speculated the existence of other possible reasons for ceramic fracture, such as implant misalignment [37], rim impingement [38], and stripe wear [39]. Sugano et al. [38] observed impingement in 7 (6%) of 111 cases and suggested that impingement might provide the potential for ceramic fractures. Poggie et al. [39] found that striped wear damage of the head occurred because of edge loading and rim wear, thereby ultimately leading to ceramic liner fracture.

Squeaking was defined as a specific frequency, which was high pitched and audible noise perceived by the patient [40]. Squeaking was interpreted as a minor complication and was largely ignored in CoC bearing THAs. However, many authors have reported that squeaking occurs with an incidence ranging from 0.3% to 20.9% [41-43], and it gained much public attention. Stanat et al. [43] found that squeaking sounds occurred in 2.4% in a meta-analysis on all clinical outcome studies on the third and fourth CoC bearing surfaces implanted. Tozun et al. [44] reported in a review of 540 patients with ceramic bearings that incidence of squeaking was 2.8% at a mean follow-up of 8.2 years. The incidence of squeaking in this study was 1%. Although all hips were in the safe zone, squeaking noise was detected in one hip. Recently, a definitive etiology for squeaking in CoC bearing hips has been elusive and controversial. Stanat et al. [43] and Walter et al. [45] demonstrated that squeaking hips were more common in taller, heavier, younger, and more active patients. Other potential causes of squeaking have also been highlighted, including surgical and implant design [42,46], component malposition [45], femoral neck-acetabular rim impingement [47], edge loading, and stripe wear [48,49]. In our study, one hip, which was in the safe zone, showed intermittent squeaking under heavy load, but squeaking disappeared in the absence of heavy load. Therefore, we considered that edge loading may have caused squeaking in the hip under extreme conditions and resolved on the avoidance of these activities. Recently, some studies have suggested that squeaking may be an early sign of ceramic fracture [44,50]. However, ceramic fracture was not detected in this hip, and further results might be confirmed for long-term follow-up.

This study has some limitations. First, it is a small cohort, singlecenter, retrospective study with a short follow-up period. Second, multiple implants were included in the study (different stems and acetabular cups), and this may influence the survivorship of implants independently of the bearing surface used. Third, we did not use a control group of elderly patients who had THA performed on them using the same devices.

#### Conclusions

Our results with the use of CoC bearings THAs in younger patients aged 50 years or younger have promising midterm results and provide a high rate of survivorship without evidence of osteolysis. Ceramic fracture could be associated with the design of the component.

#### References

- Older J. Charnley low-friction arthroplasty: a worldwide retrospective review at 15 to 20 years. J Arthroplasty 2002;17:675.
- [2] Bierbaum BE, Nairus J, Kuesis D, et al. Ceramic-on-ceramic bearings in total hip arthroplasty. Clin Orthop Relat Res 2002:158.
- [3] Torchia ME, Klassen RA, Bianco AJ. Total hip arthroplasty with cement in patients less than twenty years old—long-term results. J Bone Joint Surg Am 1996;78A:995.
- [4] Springer BD, Connelly SE, Odum SM, et al. Cementless femoral components in young patients: review and meta-analysis of total hip arthroplasty and hip resurfacing. J Arthroplasty 2009;24:2.
- [5] Finkbone PR, Severson EP, Cabanela ME, et al. Ceramic-on-ceramic total hip arthroplasty in patients younger than 20 years. J Arthroplasty 2012;27:213.
- [6] Bozic KJ, Kurtz S, Lau E, et al. The epidemiology of bearing surface usage in total hip arthroplasty in the United States. J Bone Joint Surg Am 2009;91A: 1614.
- [7] Garcia-Rey E, Cruz-Pardos A, Garcia-Cimbrelo E. Alumina-on-alumina Total Hip Arthroplasty in Young Patients: Diagnosis is More Important than Age. Clin Orthop Relat Res 2009;467:2281.
- [8] Nizard R, Pourreyron D, Raould A, et al. Alumina-on-alumina hip arthroplasty in patients younger than 30 years old. Clin Orthop Relat Res 2008;466:317.
- [9] Liudahl AA, Liu SS, Goetz DD, et al. Metal on metal total hip arthroplasty using modular acetabular shells. J Arthroplasty 2013;28:867.
- [10] Seyler TM, Bonutti PM, Shen J, et al. Use of an alumina-on-alumina bearing system in total hip arthroplasty for osteonecrosis of the hip. J Bone Joint Surg 2006;88:116.
- [11] D'Antonio JA, Sutton K. Ceramic materials as bearing surfaces for total hip arthroplasty. J Am Acad Orthop Surg 2009;17:63.
- [12] Harris WH. Traumatic arthritis of the hip after dislocation and acetabular fractures: treatment by mold arthroplasty. J Bone Joint Surg 1969;51:737.
- [13] Zahiri CA, Schmalzried TP, Szuszczewicz ES, et al. Assessing activity in joint replacement patients. J Arthroplasty 1998;13:890.
- [14] Devane PA, Horne JG, Martin K, et al. Three-dimensional polyethylene wear of a press-fit titanium prosthesis. Factors influencing generation of polyethylene debris. J Arthroplasty 1997;12:256.
- [15] Yoon HJ, Yoo JJ, Yoon KS, et al. Alumina-on-alumina THA performed in patients younger than 30 years: a 10-year minimum followup study. Clin Orthop Relat Res 2012;470:3530.
- [16] Murray DW. The definition and measurement of acetabular orientation. J Bone Joint Surg Br 1993;75:228.
- [17] Lewinnek GE, Lewis JL, Tarr R, et al. Dislocations after total hip-replacement arthroplasties. J Bone Joint Surg Am 1978;60:217.
- [18] DeLee JG, Charnley J. Radiological demarcation of cemented sockets in total hip replacement. Clin Orthop Relat Res 1976:20.
  [19] Gruen TA, McNeice GM, Amstutz HC. "Modes of failure" of cemented stem-
- [19] Gruen TA, McNeice GM, Amstutz HC. "Modes of failure" of cemented stemtype femoral components: a radiographic analysis of loosening. Clin Orthop Relat Res 1979:17.
- [20] Sugano N, Takao M, Sakai T, et al. Eleven-to 14-year follow-up results of cementless total hip arthroplasty using a third-generation alumina ceramicon-ceramic bearing. J Arthroplasty 2012;27:736.
- [21] Engh CA, Massin P, Suthers KE. Roentgenographic assessment of the biologic fixation of porous-surfaced femoral components. Clin Orthop Relat Res 1990: 107.
- [22] Brooker AF, Bowerman JW, Robinson RA, et al. Ectopic ossification following total hip replacement. Incidence and a method of classification. J Bone Joint Surg Am 1973;55:1629.

- [23] Boutin P. Total hip arthroplasty using a ceramic prosthesis. Pierre Boutin (1924-1989). Clin Orthop Relat Res 2000;(379):3.
- [24] Boutin P. Total hip arthroplasty using a ceramic prosthesis P Boutin (Reprinted from Rev Chir Orthop, vol. 58, pg 230-246, 1972) Clin Orthop Relat Res 2000:4.
- [25] O'Leary JF, Mallory TH, Kraus TJ, et al. Mittelmeier ceramic total hip arthroplasty. A retrospective study. J Arthroplasty 1988;3:87.
- [26] Capello WN, D'Antonio JA, Feinberg JR, et al. Ceramic-on-ceramic total hip arthroplasty: update. J Arthroplasty 2008;23:39.
- [27] Topolovec M, Cor A, Milosev I. Metal-on-metal vs. metal-on-polyethylene total hip arthroplasty tribological evaluation of retrieved components and periprosthetic tissue. J Mech Behav Biomed Mater 2014;34:243.
- [28] Kim YH, Choi Y, Kim JS. Cementless total hip arthroplasty with ceramic-onceramic bearing in patients younger than 45 years with femoral-head osteonecrosis. Int Orthop 2010;34:1123.
- [29] Jeffers JRT, Walter WL. Ceramic-on-ceramic bearings in hip arthroplasty: state of the art and the future. J Bone Joint Surg Br 2012;94B:735.
- [30] Yoon TR, Rowe SM, Jung ST, et al. Osteolysis in association with a total hip arthroplasty with ceramic bearing surfaces. J Bone Joint Surg Am 1998;80A: 1459.
- [31] Cowie JG, Turnbull GS, Ker AM, et al. Return to work and sports after total hip replacement. Arch Orthop Trauma Surg 2013;133:695.
- [32] Ollivier M, Frey S, Parratte S, et al. Does impact sport activity influence total hip arthroplasty durability? Clin Orthop Relat Res 2012;470:3060.
- [33] Sechriest VF, Kyle RF, Marek DJ, et al. Activity level in young patients with primary total hip arthroplasty - a 5-year minimum follow-up. J Arthroplasty 2007;22:39.
- [34] Lubbeke A, Garavaglia G, Barea C, et al. Influence of patient activity on femoral osteolysis at five and ten years following hybrid total hip replacement. J Bone Joint Surg Br 2011;93B:456.
- [35] Choy WS, Kim KJ, Lee SK, et al. Ceramic-on-ceramic total hip arthroplasty: minimum of six-year follow-up study. Clin Orthop Surg 2013;5:174.
- [36] Kawano S, Sonohata M, Shimazaki T, et al. Failure analysis of alumina on alumina total hip arthroplasty with a layered acetabular component: minimum ten-year follow-up study. J Arthroplasty 2013;28:1822.

- [37] Viste A, Chouteau J, Desmarchelier R, et al. Fractures of a sandwich ceramic liner at ten year follow-up. Int Orthop 2012;36:955.
- [38] Sugano N, Nishii T, Miki H, et al. Mid-term results of cementless total hip replacement using a ceramic-on-ceramic bearing with and without computer navigation. J Bone Joint Surg Br 2007;89B:455.
- [39] Poggie RA, Turgeon TR, Coutts RD. Failure analysis of a ceramic bearing acetabular component. J Bone Joint Surg Am 2007;89A:367.
- [40] Restrepo C, Parvizi J, Kurtz SM, et al. The noisy ceramic hip: is component malpositioning the cause? J Arthroplasty 2008;23:643.
- [41] Keurentjes JC, Kuipers RM, Wever DJ, et al. High incidence of squeaking in THAs with alumina ceramic-on-ceramic bearings. Clin Orthop Relat Res 2008;466:1438.
- [42] Jarrett CA, Ranawat AS, Bruzzone M, et al. The squeaking hip: a phenomenon of ceramic-on-ceramic total hip arthroplasty. J Bone Joint Surg Am 2009;91A: 1344.
- [43] Stanat SJC, Capozzi JD. Squeaking in third- and fourth-generation ceramicon-ceramic total hip arthroplasty meta-analysis and systematic review. J Arthroplasty 2012;27:445.
- [44] Tozun IR, Ozden VE, Dikmen G, et al. Mid-term result of ceramic bearings in total hip arthroplasty. Int Orthop 2014;38:2027.
- [45] Walter WL, O'Toole GC, Walter WK, et al. Squeaking in ceramic-on-ceramic hips - the importance of acetabular component orientation. J Arthroplasty 2007;22:496.
- [46] Walter WL, Kurtz SM, Esposito C, et al. Retrieval analysis of squeaking alumina ceramic-on-ceramic bearings. J Bone Joint Surg Br 2011;93B:1597.
- [47] Yang CC, Kim RH, Dennis DA. The squeaking hip: a cause for concern-disagrees. Orthopedics 2007;30:739.
- [48] Taylor S, Manley MT, Sutton K. The role of stripe wear in causing acoustic emissions from alumina ceramic-on-ceramic bearings. J Arthroplasty 2007;22:47.
- [49] Walter WL, Insley GM, Walter WK, et al. Edge loading in third generation alumina ceramic-on-ceramic bearings: stripe wear. J Arthroplasty 2004;19: 402.
- [50] Abdel MP, Heyse TJ, Elpers ME, et al. Ceramic liner fractures presenting as squeaking after primary total hip arthroplasty. J Bone Joint Surg Am 2014;96:27.