

A novel *ABCB11* mutation in an Iranian girl with progressive familial intrahepatic cholestasis

Sassan Saber¹, Reza Vazifehmand², Iman Bagherizadeh³, Mahbubeh Kasiri⁴

¹Genetics Center, Shariati Hospital, Tehran Medical University, Tehran, ²Young Researchers Department, Islamic Azad University, Rasht, ³Sarem Cell Research Centre (SCRC) and Department of Medical Genetics, Sarem Hospital, Tehran, ⁴Genetics Salamat Center, Shahr-e Kord, Tehran, Iran

Progressive familial intrahepatic cholestasis is an autosomal recessive liver disorder caused by (biallelic) mutations in the ATP8B1 of *ABCB11* gene. A nine-year-old girl with cholestasis was referred for genetic counseling. She had a family history of cholestasis in two previous expired siblings. Genetic analysis of the *ABCB11* gene led to the identification of a novel homozygous mutation in exon 25. The mutation 3593- A > G lead to a missense mutation at the amino acid level (His1198Arg). This mutation caused PFIC2 due to abnormal function in the bile salt export pump protein (BSEP).

Key words: ABCB11 gene, novel mutation, progressive familial intrahepatic cholestasis

usually develop fibrosis and end-stage liver disease before adulthood.^[4] PFIC type 1 is caused by mutations in *ATP8B1* (chromosome 18q21), which encodes FIC1 protein. PFIC type 2 is identified by mutations in *ABCB11* (chromosome 2q24), which encodes bile salt export pump (BSEP) and defects in ABCB4-encoding the multi-drug resistant 3 (MDR3) protein – impair biliary phospholipid secretion cause PFIC3. Both PFIC1 and PFIC2 are caused by impaired bile salt secretion appearing in first months of life but PFIC3 is caused by impaired biliary phospholipid secretion and may manifest later.^[1,2]

Introduction

Progressive familial intrahepatic cholestasis (PFIC), known as a group of heterogeneous autosomal recessive disorders, hit liver hepatocellular bile salt secretion as a cholestasis of hepatocellular origin appearing in infants and leading to death from liver failure. Three types of PFIC have been defined from the hepatocellular transport system defects and related genes, which involved in bile formation.^[1-3] Main clinical manifestations include cholestasis, pruritus and jaundice. These patients

Case Report

A nine-year-old girl with cirrhosis was referred for genetic counseling. The patient was affected by icterus and pruritus from newborn period. Her brother and sister displayed the same symptoms; they died at the age of 1.5 and 7 years, respectively. Her parents had a non-consanguinity marriage. The patient's serum biochemical analysis indicated high in total and direct bilirubin and S.G.P.T (ALT). The copper level was raised in serum biochemical result. In CT scan examination, liver and gallbladder had normal sizes but spleen was significantly enlarged. Microscopic examination from a liver biopsy specimen showed significant pathological characterizations of cholestasis. Hepatocytes indicated extensive pseudo acinar transformation; ballooning degeneration, cholestasis and bile plague. Portal tracts contain moderate lymphocytic infiltration and also

Access this article online

Quick Response Code:



Website:

www.ijhg.com

DOI:

10.4103/0971-6866.120813

Address for correspondence: Dr. Sassan Saber, Genetics Center, Shariati Hospital, Tehran Medical University, Tehran.
E-mail: Sassansaber@yahoo.com

necrosis in focal confluent. Fibrosis expansion of portal tracts with marked bridging and focal bile duct damage were observed. From the pathological examination of the hepatocytes and clinical demonstrations, the changes were compatible with progressive familial intra-hepatic cholestasis type 1 or 2. The liver biopsy result from the expired sister had the same pathological characteristics of the proband and ended with cirrhosis.

Pathological study

The diagnosis of the kind of PFIC can be difficult because PFIC type 1 has initial clinical and laboratory findings similar to those of PFIC type 2.^[1,2] Pathological features may differ. In PFIC type 1 bland canalicular cholestasis with variable fibrosis is found. In PFIC type 2, variable features include canalicular cholestasis and a neonatal hepatitis pattern, with hepatocellular swelling and giant cell transformation.^[1,2] Immune staining is a useful diagnostic tool for PFIC type 2 since most patients with *ABCB11* mutations and hepatobiliary disease of onset in infancy have no canalicular BSEP expression.^[5] So pathological study was performed on proband. Hepatocellular swelling with multinucleated canalicular and hepatocellular cholestasis, portal lymphocytic infiltration and fibrosis, newly formed liver nodules, bridging necrosis, bile duct proliferation, giant

cells and micro vesicular fat droplet can be seen in proband liver biopsy [Figure 1].

Mutation Analysis

Mutation analysis was performed on DNA of the patient and both parents. The genomic DNA was extracted from peripheral blood leukocytes and *ABCB11* of all 27 coding exons and intron/exon borders were screened by intronic oligonucleotide primers as reported previously^[6] and direct sequencing of PCR products. A novel homozygous mutation 3593-A > G was detected in exon 25 [Figure 2]. This mutation leads to the missense mutation (His1198Arg). There is a small physicochemical difference between His and Arg, but the amino acid histidine at codon 1198 is highly conserved between species (up till *C. elegans*) and isoforms (*ABCB* 1, 4, 5, 6, 7, 8, 9, 11). PolyPhen predicts a probably damaging

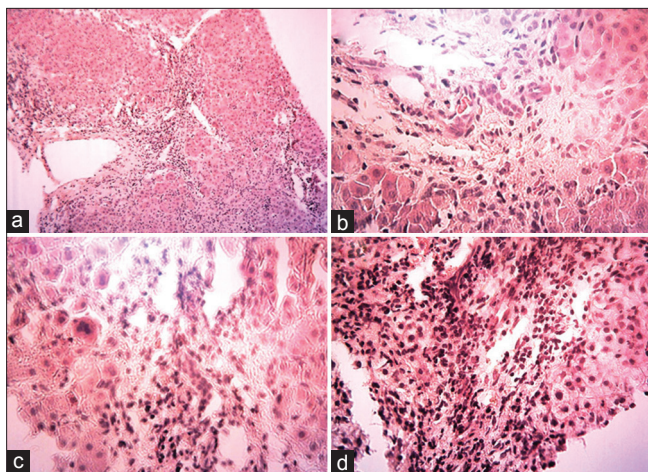

Figure 1: Liver biopsy, pathologic findings on liver biopsy including (a) Trichrom staining; newly formed liver nodules – Bridging necrosis Porto portal, 10 × 100 (b) Trichrom staining; Bile duct proliferation, 25 × 100 (c) Trichrom staining; Giant cell (arrow head), 40 × 100 (d) Trichrom staining; Hydro pic and microvascular fat droplet, 25 × 100

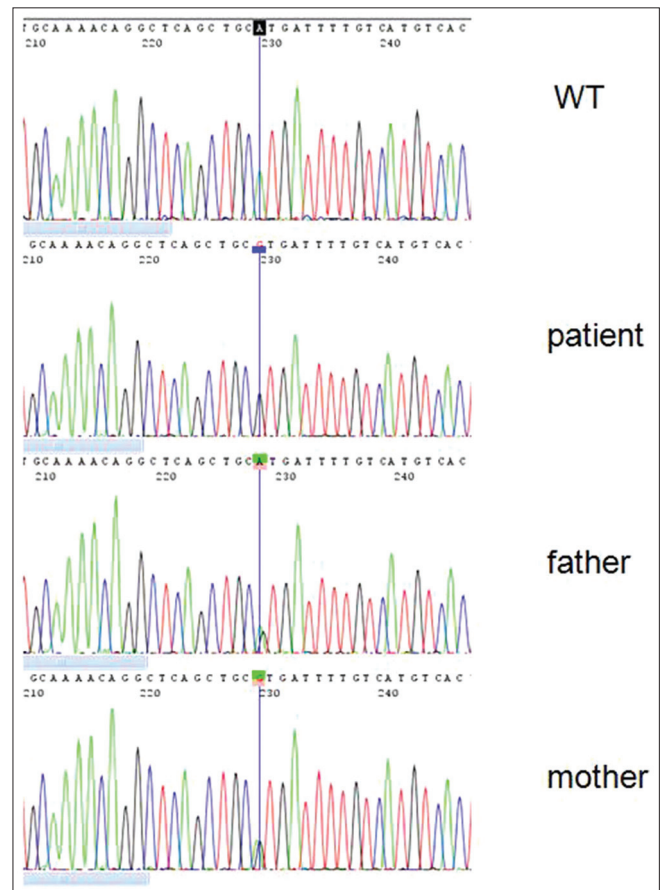

Figure 2: Sequence chromatograph showing a novel homozygous mutation (3593-A > G) in exon 25 of *ABCB11* gene

effect (PSIC score difference: 3.349) and SIFT also predicts that this substitution could affect protein function. Parents were heterozygote for this mutation.

Discussion

To the best of our knowledge, this is the first case report of a patient with typical clinical characterizations of pathological PFIC type 2 in Iran. The patient had the clinical presentation of progressive cholestasis toward the cirrhosis like her two previous siblings expired at the age of 1.5 and 7 years old had affected to the PFIC type 2. The primary diagnosis of the disease was between PFIC type 1 or 2. The most clinical features of the patient and her previous sister are in common. The first clinical characterizations of disease appeared at the early stage of infancy with jaundice incidence. Alanine transferase (ALT) and total and direct bilirubin and serum copper were elevated in serum biochemical result. Liver and gallbladder had normal sizes but spleen size was significantly enlarged. Bile duct proliferation, inflammation, fibrosis or cirrhosis is common features in liver histology of patients with PFIC type 1 and 2. Pathological examination indicated pseudo acinar transformation, ballooning degeneration, cholestasis and bile plague. Portal tracts contain moderate lymphocytic infiltration and also necrosis in focal confluent. Fibrosis expansion of portal tracts with marked bridging and focal bile duct damage were observed. In PFIC type 2, the liver histology shows more inflammatory activity than in PFIC type 1 with giant cell transformation and lobular and portal fibrosis. To date, more than 100 mutation in *ABCB11* gene have been identified.^[5,7,8] Severe phenotypes are often associated with mutations that lead to premature protein truncation or failure of protein production. Insertion, deletion, nonsense, and splicing mutations result in damaging effects, and patients who have clinical PFIC associated with such mutations exhibit little or no BSEP expression in hepatocyte canaliculi.^[2,5] In Asian patients, few reports of mutations in PFIC type 2 exist^[9,10] Goto *et al.*^[8] have reported four mutations in *ABCB11* gene, predicated to yield V330X, R487H, R575X and E636G in two Japanese PFIC patients. Chen

et al.^[10] have reported seven BSEP mutations (M183V, V284L, R303K, R487H, W493X, G1004D and 1145delC) in four PFIC patients of Chinese descent; none of these mutations has been described in Caucasian patients. But here we found a new mutation in *ABCB11* gene. This mutation is a novel homozygous mutation that leads to the missense mutation (His1198Arg).

References

1. Alissa FT, Jaffe R, Shneider BL. Update on progressive familial intrahepatic cholestasis. *J Pediatr Gastroenterol Nutr* 2008;46:241-52.
2. Davit-Spraul A, Gonzales E, Baussan C, Jacquemin E. Progressive familial intrahepatic cholestasis. *Orphanet J Rare Dis* 2009;4:1.
3. Harris MJ, Le Couteur DG, Arias IM. Progressive familial intrahepatic cholestasis: Genetic disorders of biliary transporters. *J Gastroenterol Hepatol* 2005;20:807-17.
4. Whittington PF, Freese DK, Alonso EM, Schwarzenberg SJ, Sharp HL. Clinical and biochemical findings in progressive familial intrahepatic cholestasis. *J Pediatr Gastroenterol Nutr* 1994;18:134-41.
5. Strautnieks SS, Byrne JA, Pawlikowska L, Cebecauerová D, Rayner A, Dutton L, *et al.* Severe bile salt export pump deficiency: 82 different ABCB11 mutations in 109 families. *Gastroenterology* 2008;134:1203-14.
6. Suporn Treepongkaruna, Amornphun Gaensan, Paneeya Pienvichit, Ondrej Luksan, AS Knisely, Pattana Sornmayura, and Milan Jirsa. Novel ABCB11 mutations in a Thai infant with progressive familial intrahepatic cholestasis, *World J Gastroenterol*. 2009 September 14;15(34):4339-4342.
7. Pauli-Magnus C, Stieger B, Meier Y, Kullak-Ublick GA, Meier PJ. Enterohepatic transport of bile salts and genetics of cholestasis. *J Hepatol* 2005;43:342-57.
8. Goto K, Sugiyama K, Sugiura T, Ando T, Mizutani F, Terabe K, *et al.* Bile salt export pump gene mutations in two Japanese patients with progressive familial intrahepatic cholestasis. *J Pediatr Gastroenterol Nutr* 2003;36:647-50.
9. Chen HL, Chang PS, Hsu HC, Ni YH, Hsu HY, Lee JH, *et al.* FIC1 and BSEP defects in Taiwanese patients with chronic intrahepatic cholestasis with low gamma-glutamyltranspeptidase levels. *J Pediatr* 2002;140:119-24.
10. Chen HL, Liu YJ, Su YN, Wang NY, Wu SH, Ni YH, *et al.* Diagnosis of BSEP/ABCB11 mutations in Asian patients with cholestasis using denaturing high performance liquid chromatography. *J Pediatr* 2008;153:825-32.

Cite this article as: Saber S, Vazifehmand R, Bagherizadeh I, Kasiri M. A novel ABCB11 mutation in an Iranian girl with progressive familial intrahepatic cholestasis. *Indian J Hum Genet* 2013;19:366-8.

Source of Support: Nil, **Conflict of Interest:** None declared.