Published: September 28, 2017

Case Report

Bendamustine plus rituximab is an effective first-line treatment in hairy cell leukemia variant: a report of three cases

Andrea Visentin^{1,2}, Silvia Imbergamo¹, Federica Frezzato^{1,2}, Marco Pizzi³, Roberta Bertorelle⁴, Edoardo Scomazzon¹, Tamara Berno¹, Marcello Riva¹, Elisa Piva⁵, Monica Facco^{1,2}, Francesco Piazza^{1,2}, Gianpietro Semenzato^{1,2} and Livio Trentin^{1,2}

¹Hematology and Clinical Immunology Unit, Department of Medicine, University of Padua, Padua, Italy

²Venetian Institute of Molecular Medicine, Centro di Eccellenza per la Ricerca Biomedica Avanzata, Padua, Italy

³General Pathology and Cytopathology Unit, Department of Medicine, University of Padua, Padua, Italy

⁴Immunology and Molecular Diagnostic Oncology Unit, Veneto Institute of Oncology IOV-IRCSS, Padua, Italy

⁵Unity of Laboratory Medicine, University of Padua, Padua, Italy

Correspondence to: Livio Trentin, email: livio.trentin@unipd.it

Keywords: HCL, HCL variant, bendamustine, BR, treatment naive

Received: April 21, 2017 Accepted: September 15, 2017

Copyright: Visentin et al. This is an open-access article distributed under the terms of the Creative Commons Attribution License 3.0 (CC BY 3.0), which permits unrestricted use, distribution, and reproduction in any medium, provided the original author and source are credited.

ABSTRACT

Hairy cell leukemia variant (HCLv) is a chronic lymphoproliferative disorder classified as a provisional entity in the 2016 WHO Classification of Lymphoid Tumors. HCLv is characterized by unfavorable prognosis, low complete remission rates and limited disease control following classical hairy cell leukemia-based regimens. In this study, we report 3 cases of elderly patients with treatment-naive, *TP53* unmutated HCLv, who were effectively treated with four cycles of bendamustine plus rituximab. The regimen was completed in all the patients with acceptable toxicity. All patients achieved a complete clinical response with no evidence of residual disease at bone marrow biopsy and flow-cytometry examination. After a median follow-up of 19 months, the 3 subjects are still in complete remission. In this work, bendamustine plus rituximab proved to be an effective and feasible first-line treatment strategy for elderly patients with *TP53* unmutated HCLv.

MAIN TEXT

Hairy cell leukemia (HCL) variant (HCLv) is a rare chronic lymphoproliferative disorder, classified as a provisional entity among the unclassifiable splenic B-cell lymphoma category in the 2008 and updated 2016 World Heath Organization Classification of hematopoietic and lymphoid tissue tumors. HCLv is characterized by peculiar immunophenotypic, molecular and clinical features that significantly differ from those of classical HCL [1]. HCLv represents 10% of all HCL, with an estimated incidence of 0.3 cases per 1.000.000 people/year.

HCLv usually affects elderly males and is characterized by splenomegaly, lymphocytosis and cytopenia, without monocytopenia. Although lymphocytosis is a typical feature of HCLv and helps in the differential diagnosis with classical HCL, significant variations in lymphocyte levels have been reported [2] and almost 10% of HCLv patients may present with a normal white blood cell count [3]. Leukemic-HCLv cells express mature B cell markers (CD19, CD20 and CD22), CD11c and CD103 but, unlike classical HCL, they are often negative for CD25 and CD123. Somatic hypermutations in the immunoglobulin heavy chain gene are detected in almost 70% of patients with a preferential usage of the IGHV4-34 family [2, 4]. Data on recurrently mutated genes in HCLv are scanty; the BRAF V600E mutation is absent in HCLv [5], as compared with classical HCL, while MAP2K1 [6] and TP53 [7] mutations have been reported in 48% and 30% of cases, respectively. The prognosis in patients with HCLv is worse than that in HCL. The estimated 5-year overall survival rates for patients with HCLv and HCL are 57% and 80%, respectively [7, 8]. In particular, patients with advanced age, anemia (Hb < 100 g/L) and TP53 mutations may face a poor survival outcome [7].

The treatment of HCLv is challenging, since effective first line agents for classical HCL (i.e. the purine analogs, 2'chlorodeoxyadenosine [2-CDA] or 2'deoxycoformycin [DCF]) are of limited utility in HCLv, being characterized by rare complete responses (CR), partial responses in only half of the cases and a median duration of responses (DOR) of 15 months [3]. In literature, several single case reports of HCLv have been reported following treated with weekly single agent rituximab with complete recovery of cytopenias within 3 months after treatment [9–11]. These preliminary results induced physicians to combine purine analogs with anti-CD20 antibody. Ravandi et al. documented a high activity of 2-CDA administrated at day 1 to 5 followed by 8 weekly doses of Rituximab, with 3 out of 5 HCLv patients achieving a CR with a DOR of 12 months [12]. Kreitman et al. used a different schedule of 2-CDA plus Rituximab, with the monoclonal antibody infused on day 1. Nine of 10 patients achieved a CR and 8 of them maintained the response with a median follow-up of 27 months [13]. These data pointed out that the combination of 2-CDA plus rituximab was significantly superior to 2-CDA alone, as employed in previous studies, but these results are derived only from 10 [13] and 5 [12] patients, respectively.

As a consequence, new treatment strategies are needed to improve responses, to prolong the survival of patients and to manage relapsed diseases.

In this retrospective study we investigated the activity and the therapeutic effect of the combination of bendamustine plus rituximab (BR) in 3 treatment naïve patients with HCLv, followed at the Hematology and Clinical Immunology unit of Padua University hospital.

Patients were diagnosed to be affected by HCLv following flow cytometry analysis on peripheral blood, according to Shao H. et al. [2]. Criteria for starting treatment were neutrophil count $< 1,000/\mu$ L, hemoglobin (Hb) ≤ 10 g/L, platelets (PLT) $\leq 100,000/\mu$ L, lymphocytes $> 5,000/\mu$ L, symptomatic splenomegaly and enlarged nodes > 1.5 cm. All patients performed bone marrow biopsy and marrow flow cytometry before treatment and within six weeks after the end of treatment. The estimated glomerular filtration rate (eGFR) was calculated using the Cockcroft-Gault formula. BRAFV600E and TP53 mutations were analyzed on purified HCL cells from peripheral blood and performed as reported by Tiacci [5] and Hockely [7]. Patients received bendamustine at 70 mg/m² on day 1 and 2 and rituximab 375 mg/m² on day 1 every 28 days for 4 cycles. Pneumocystis and antiviral prophylaxis were performed with thrimetophrimsulfametoxazol 800-160 mg 1/2 compress and acyclovir 400 mg 1 compress every day till 6 months after the last cycle. Response evaluation was assessed according to 2015 ESMO guidelines [14].

Patients' features are summarized in Table 1. Subjects were elderly, with a median age at the time of treatment of 83 years. The median number of comorbidities and

CIRS score were 4 and 7, respectively. They did not have history of recurrent infections nor autoimmune diseases. The median white blood cells count was 17,800 cells/ μ L and the median absolute neutrophil count was 2,853 cells/µL. The median Hb and PLT levels were 107 g/L and 97,000/µL, respectively. All patients had enlarged spleens with the lower margin reaching the umbilical transverse line but no lymphadenopathies were detected. Peripheral blood films (Supplementary Figure 1) from the three patients revealed abnormal, medium to large size lymphocytes with abundant and irregular cytoplasm and fine circumferential projections, round eccentric nuclei and a prominent nucleolus. In patient #2 we also observed rare bi-nucleated cells. By flow-cytometry we identified light-chain restricted B cells that were brightly positive for CD20, CD22 and CD11c, positive for CD19 and CD103 but negative for CD5, CD23, CD25 and CD123. The BRAF V600E mutation was absent in all three cases. TP53 mutations were tested in subject #1 and #3 and were not present. Bone marrow was easily aspirated for all patients and trephine biopsy (Figure 1E) showed normal maturing trilineage hematopoiesis with a subtle intra-sinusoidal and/or interstitial lymphocytic infiltrate, composed of medium-sized cells with pale cytoplasm. Nodular lymphoid aggregates, plasma cell differentiation and/or diffuse stromal invasion with peri-adipocytic lymphocytic rosettes were not documented. Reticulin stain showed only focal to mild bone marrow fibrosis. By immunohistochemistry, neoplastic cells displayed strong positivity for pan-B cell markers (CD20, CD22 Figure 1E-1F) and Bcl2 (Figure 1G), with consistent negativity for CD3, CD5, CD23, CD25, Annexin A1, Cyclin D1 and the BRAF V600E-specific antibody (Supplementary Figure 2).

Based on clinical, flow cytometry and histological features of the lymphoid infiltrate a final diagnosis of HCLv was obtained.

As shown in Table 1, patient #1 required treatment for lymphocytosis, symptomatic splenomegaly and low PLT count, #2 for anemia and #3 for lymphocytosis, anemia and thrombocytopenia.

The treatment was well tolerated and all patients completed the planned 4 cycles without time delay. A decrease in lymphocyte count and an improvement of cytopenia were observed after starting treatment, as reported in Figure 1A–1D. Fatigue and splenomegalyassociated symptoms resolved completely as long with the reduction of spleen size (median longitudinal spleen diameter at CT scan before and after treatment: 18.3 cm vs 13.3 cm; p = 0.0082). Patient #3 developed a G3 neutropenia during the third cycle and patient #2 had a transient G2 increase of hepatic cytolytic enzymes during the second cycle.

The overall response rate (ORR) was 100%. All patients achieved a CR, as confirmed by the normalization of blood cell count and by the absence of leukemic cells at post-therapy immunohistochemical (CD20 and CD22)

and flow-cytometry marrow examination (representative pre- and post-treatment histological findings for patient #2 are reported in Figure 1E–1L). After a median follow-up of 19 months from the beginning of treatment (range: 18–20 months), all subjects were on CR, with no evidence of splenomegaly or circulating clonal B cells.

Bendamustine has features of both alkylating and purine analog drugs. It lacks cross resistance with other

alkylating agents and its multiple mechanisms of action include the activation of DNA damage responses and the base excision repair pathway, the inhibition of mitotic checkpoints, the activation of p53 and the induction of mitotic catastrophe [15].

In the last years, different groups demonstrated that the addition of rituximab to bendamustine is able to induce deep and durable response in several indolent non-

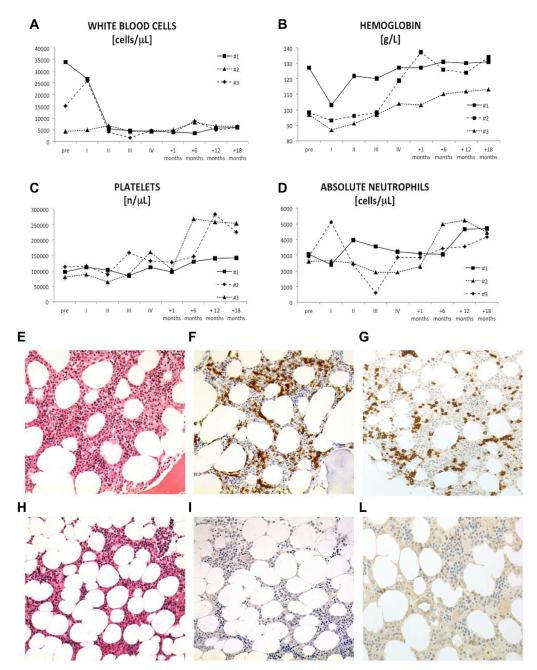

Figure 1: Complete blood count values **and bone marrow biopsy.** In the top-half of the figure are reported data on (A) total white blood cell count, (B) hemoglobin, (C) platelets and absolute neutrophil count (D) from the 3 patients with HCLv before starting treatment (pre), at the first (I), second (II), third (III) and four (IV) cycles of bendamustine plus rituximab, after one and six months from the end of therapy. In the low-half of the figure there are representative histologic features of pre- and post-treatment HCLv (**E**–**L**). Pre-treatment bone marrow biopsy showed an interstitial infiltrate of small to medium size lymphocytes with abundant, pale cytoplasm (**E**). Immunohistochemical analysis (CD20 and CD22 antigen) confirmed the presence of interstitial and intra-sinusoidal neoplastic B-cells (**F**–**G**). Post-treatment biopsy showed normal cellularity with trilinear hematopoiesis (**H**). Negative CD20 and CD22 immunostaining were consistent with complete histologic responses (**I**–**L**).

VARIABLES	#1	#2	#3
Age [yy]	77	83	90
Gender	Female	Female	Male
Immunophenotype	CD11c+ CD19+ CD20+ CD103+ CD5- CD10- CD25-	CD11c+ CD19+ CD20+ CD103+ CD5- CD10- CD25-	CD11c+ CD19+ CD20+ CD103+ CD5- CD10- CD25-
BRAF V600E	absent	absent	absent
WBC [cell/µL]	33.960	4.240	15.200
ANC [cell/µL]	3.060	2.600	2.900
Hb [g/L]	127	93	87
PLT [plt/µL]	97.000	114.000	80.000
eGFR [ml/min]	25	44	61
LDH [U/L]	142	222	136
Response criteria	CR	CR	CR

WBC = white blood cells; ANC = absolute neutrophils count; Hb = hemoglobin; PLT = platelets; LDH = lactate dehydrogenase. eGFR = estimated glomerular filtration rate.

Hodgkin lymphoma and in mantle cell lymphoma [16–18]. In many of these settings, such an approach has proven safe and efficacious in heavily pretreated patients and in older populations without major toxicities.

However, little in known on the activity of BR in classical HCL and its effects on HCLv have not been characterized. Burotto et al. demonstrated that BR was able to induce 100% of ORR with 58% CR and sustained disease remission in 12 relapsed or refractory classical HCL [19]. The median age of this group was 62 years, ranging from 55 to 70 years. The most common grade 3-4 adverse events were lymphopenia, thrombocytopenia, neutropenia, rituximab infusion reaction and transaminase elevation. Recently, Bohn JP et al. described a case of an 82-year-old male with HCLv treated with BR as first-line therapy, which was stopped after the third cycle for sever cutaneous toxicity. Two years later, the patient relapsed and received 2-CDA and ofatumumab without any clinical improvement. The subsequent administration of ibrutinib was associated with a good disease control even after 16 months of follow-up [20].

In conclusion, alternative treatment approaches are needed for patients with HCLv, given the more aggressive clinical course as compared to classical HCL and the lack of effective therapeutic regimens. We reported 3 elderly treatment-naive HCLv patients with impaired renal function, who were successfully managed with BR. All the patients completed the planned 4 courses of treatment, achieved a complete response and experienced acceptable toxicities profiles (comparable with those reported in other works). We, herein, provided evidence that the combination of bendamustine plus rituximab represents an effective and feasible first-line treatment strategy in elderly patients with TP53 un-mutated HCLv.

Author contributions

AV designed the study, performed statistical analysis, visited patients and wrote the article; SI, ES, MR, FP provided intellectual inputs and visited patients; FF performed biological assays and provided intellectual inputs; MP performed histological assays; RB and MF performed molecular analyses; EP performed morphological evaluations; TB, GS and LT visited patients, provided intellectual inputs and reviewed the article.

ACKNOWLEDGMENTS

This work was supported by funds from A.I.R.C. projects to LT (project IG-15397) and GS (IG-15286), Ministero dell'Istruzione dell'Università e della Ricerca, AIRC Regional Project with Fondazione CARIPARO and CARIVERONA, and Regione Veneto on Chronic Lymphocytic Leukemia.

CONFLICTS OF INTEREST

All the authors have nothing to disclose.

REFERENCES

- Swerdlow SH, Campo E, Pileri SA, Harris NL, Stein H, Siebert R, Advani R, Ghielmini M, Salles GA, Zelenetz AD, Jaffe ES. The 2016 revision of the World Health Organization classification of lymphoid neoplasms. Blood. 2016; 127:2375–90. https://doi.org/10.1182/blood-2016-01-643569.
- 2. Shao H, Calvo KR, Gronborg M, Tembhare PR, Kreitman RJ, Stetler-Stevenson M, Yuan CM. Distinguishing hairy

cell leukemia variant from hairy cell leukemia: development and validation of diagnostic criteria. Leuk Res. 2013; 37:401–9. https://doi.org/10.1016/j.leukres.2012.11.021.

- Matutes E, Martinez-Trillos A, Campo E. Hairy cell leukaemia-variant: Disease features and treatment. Best Pract Res Clin Haematol. 2015; 28:253–63. https://doi. org/10.1016/j.beha.2015.09.002.
- Xi L, Arons E, Navarro W, Calvo KR, Stetler-Stevenson M, Raffeld M, Kreitman RJ. Both variant and IGHV4-34-expressing hairy cell leukemia lack the BRAF V600E mutation. Blood. 2012; 119:3330–2. https://doi.org/10.1182/ blood-2011-09-379339.
- Tiacci E, Schiavoni G, Forconi F, Santi A, Trentin L, Ambrosetti A, Cecchini D, Sozzi E, Francia di Celle P, Di Bello C, Pulsoni A, Foa R, Inghirami G, et al. Simple genetic diagnosis of hairy cell leukemia by sensitive detection of the BRAF-V600E mutation. Blood. 2012; 119:192–5. https://doi.org/10.1182/blood-2011-08-371179.
- Waterfall JJ, Arons E, Walker RL, Pineda M, Roth L, Killian JK, Abaan OD, Davis SR, Kreitman RJ, Meltzer PS. High prevalence of MAP2K1 mutations in variant and IGHV4-34-expressing hairy-cell leukemias. Nat Genet. 2014; 46:8–10. https://doi.org/10.1038/ng.2828.
- Hockley SL, Else M, Morilla A, Wotherspoon A, Dearden C, Catovsky D, Gonzalez D, Matutes E. The prognostic impact of clinical and molecular features in hairy cell leukaemia variant and splenic marginal zone lymphoma. Br J Haematol. 2012; 158:347–54. https://doi.org/10.1111/ j.1365-2141.2012.09163.x.
- Matutes E, Wotherspoon A, Brito-Babapulle V, Catovsky D. The natural history and clinico-pathological features of the variant form of hairy cell leukemia. Leukemia. 2001; 15:184–6.
- 9. Makita M, Nakamura K, Kono A. [Successful rituximab treatment in a patient with refractory hairy cell leukemia-Japanese variant and suffering from acute respiratory distress]. Rinsho Ketsueki. 2005; 46:1196–201.
- 10. Quach H, Januszewicz H, Westerman D. Complete remission of hairy cell leukemia variant (HCL-v) complicated by red cell aplasia post treatment with rituximab. Haematologica. 2005; 90 Suppl:ECR26.
- Narat S, Gandla J, Dogan A, Mehta A. Successful treatment of hairy cell leukemia variant with rituximab. Leuk Lymphoma. 2005; 46:1229–32. https://doi. org/10.1080/10428190500083433.
- 12. Ravandi F, O'Brien S, Jorgensen J, Pierce S, Faderl S, Ferrajoli A, Koller C, Challagundla P, York S, Brandt M, Luthra R, Burger J, Thomas D, et al. Phase 2 study of

cladribine followed by rituximab in patients with hairy cell leukemia. Blood. 2011; 118:3818–23. https://doi. org/10.1182/blood-2011-04-351502.

- Kreitman RJ, Wilson W, Calvo KR, Arons E, Roth L, Sapolsky J, Zhou H, Raffeld M, Stetler-Stevenson M. Cladribine with immediate rituximab for the treatment of patients with variant hairy cell leukemia. Clin Cancer Res. 2013; 19:6873–81. https://doi.org/10.1158/1078-0432.CCR-13-1752.
- Robak T, Matutes E, Catovsky D, Zinzani PL, Buske C, Committee EG. Hairy cell leukaemia: ESMO Clinical Practice Guidelines for diagnosis, treatment and followup. Ann Oncol. 2015; 26 Suppl 5:v100–7. https://doi. org/10.1093/annonc/mdv200.
- Ujjani C, Cheson BD. Bendamustine in chronic lymphocytic leukemia and non-Hodgkin's lymphoma. Expert Rev Anticancer Ther. 2010; 10:1353–65. https://doi. org/10.1586/era.10.116.
- 16. Rummel M, Kaiser U, Balser C, Stauch M, Brugger W, Welslau M, Niederle N, Losem C, Boeck HP, Weidmann E, von Gruenhagen U, Mueller L, Sandherr M, et al. Bendamustine plus rituximab versus fludarabine plus rituximab for patients with relapsed indolent and mantlecell lymphomas: a multicentre, randomised, open-label, non-inferiority phase 3 trial. Lancet Oncol. 2016; 17:57–66. https://doi.org/10.1016/S1470-2045(15)00447-7.
- Flinn IW, van der Jagt R, Kahl BS, Wood P, Hawkins TE, Macdonald D, Hertzberg M, Kwan YL, Simpson D, Craig M, Kolibaba K, Issa S, Clementi R, et al. Randomized trial of bendamustine-rituximab or R-CHOP/R-CVP in firstline treatment of indolent NHL or MCL: the BRIGHT study. Blood. 2014; 123:2944–52. https://doi.org/10.1182/ blood-2013-11-531327.
- Mondello P, Steiner N, Willenbacher W, Wasle I, Zaja F, Zambello R, Visentin A, Mauro E, Ferrero S, Ghione P, Pitini V, Cuzzocrea S, Mian M. Bendamustine plus rituximab versus R-CHOP as first-line treatment for patients with indolent non-Hodgkin's lymphoma: evidence from a multicenter, retrospective study. Ann Hematol. 2016; 95:1107–14. https://doi.org/10.1007/s00277-016-2668-0.
- Burotto M, Stetler-Stevenson M, Arons E, Zhou H, Wilson W, Kreitman RJ. Bendamustine and rituximab in relapsed and refractory hairy cell leukemia. Clin Cancer Res. 2013; 19:6313–21. https://doi.org/10.1158/1078-0432.CCR-13-1848.
- Bohn JP, Wanner D, Steurer M. Ibrutinib for relapsed refractory hairy cell leukemia variant. Leuk Lymphoma. 2016:1–3. https://doi.org/10.1080/10428194.2016.1239262.