www.surgicalneurologyint.com

## Surgical Neurology International

Editor-in-Chief: Nancy E. Epstein, MD, Clinical Professor of Neurological Surgery, School of Medicine, State U. of NY at Stony Brook. Editor

SNI: Spine

**Open Access** 

Nancy E. Epstein, MD Clinical Professor of Neurological Surgery, School of Medicine, State U. of NY at Stony Brook

Case Report

ScientificScholar<sup>®</sup>

Publisher of Scientific Journals

Knowledge is power

# Two-level cervical disc arthroplasty in patients with Klippel-Feil syndrome: A case report and review of the literature

Robert C. Ryu<sup>1</sup>, Phillip H. Behrens<sup>1</sup>, Blake A. Burkert<sup>1</sup>, J. Patrick Johnson<sup>2</sup>, Terrence T. Kim<sup>1</sup>

Departments of <sup>1</sup>Orthopaedics, <sup>2</sup>Neurosurgery, Cedars-Sinai Medical Center, Los Angeles, California, United States.

E-mail: \*Robert C. Ryu - rcryu5@gmail.com; Phillip H. Behrens - philliphbehrens@gmail.com; Blake A. Burkert - blake.burkert@gmail.com; J. Patrick Johnson - patrick.johnson@cshs.org; Terrence T. Kim - terrence.kim@cshs.org



\*Corresponding author: Robert C. Ryu, Department of Orthopaedics, Cedars-Sinai Medical Center, Los Angeles, California, United States.

rcryu5@gmail.com

Received : 27 August 2020 Accepted : 09 September 2020 Published: 02 October 2020

DOI 10.25259/SNI\_587\_2020

Quick Response Code:



## ABSTRACT

Background: Klippel-Feil syndrome (KFS) is defined by multiple abnormal segments of the cervical spine with congenital synostosis of two or more cervical vertebrae. KFS patients who demonstrate progressive symptomatic instability and/or neurologic sequelae are traditionally managed with operative decompression and arthrodesis.

Case Description: A 44-year-old female with chronic neck pain and radiculopathy and a C7-T1 KFS presented with adjacent segment degenerative disc disease at the C5-6 and C6-7 levels. She was successfully managed with a two-level cervical disc arthroplasty (CDA).

Conclusion: Patients with KFS and disease at two contiguous, adjacent levels (e.g., cervical disc disease) may be safely and effectively managed with two-level CDA.

Keywords: Adjacent segment disease, Artificial disc replacement, Cervical disc arthroplasty, Congenital cervical fusion, Klippel-Feil syndrome, Motion preservation surgery

## **INTRODUCTION**

The United States Food and Drug Administration investigational device exemption trial documented that 10 years following two adjacent level cervical disc arthroplasty (CDA), patients continued to show clinical improvement and preservation of motion at the operated levels.<sup>[1]</sup>

In this case study, a 44-year-old female with a history of a C7-T1 Klippel-Feil syndrome (KFS) and two-level adjacent disc disease, successfully and safely underwent a contiguous two-level CDA (i.e., at the C5-C6 and C6-C7 levels).

## CASE REPORT

#### History and examination

A 44-year-old female with a history of C7-T1 KFS presented with the chief complaint of neck and right-arm pain with radiculopathy. On examination, she had limited cervical flexion and extension, right paraspinal cervical tenderness, and weakness in the right C6 and C7 root distributions (both 4/5).

This is an open-access article distributed under the terms of the Creative Commons Attribution-Non Commercial-Share Alike 4.0 License, which allows others to remix, tweak, and build upon the work non-commercially, as long as the author is credited and the new creations are licensed under the identical terms. ©2020 Published by Scientific Scholar on behalf of Surgical Neurology International

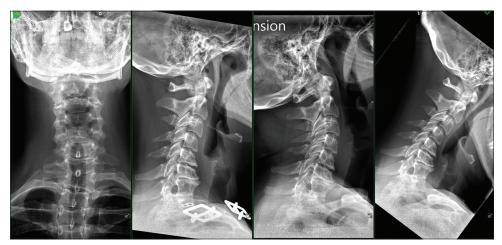

Figure 1: X-ray cervical spine with flexion and extension views revealing of advanced cervical degenerative disc disease at C5-6 and C6-7 with congenital fusion of C7-T1.

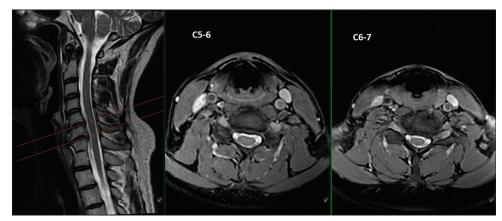

Figure 2: MRI cervical spine revealing of advanced cervical degenerative disc disease at C5-6 and C6-7 with congenital fusion of C7-T1.

#### Imaging

Cervical dynamic X-rays showed a loss of the normal cervical lordosis with a congenital KFS fusion at the C7-T1 level; dynamic studies confirmed no instability at that level [Figure 1]. In addition, the MR revealed bilateral, right greater than left, neuroforaminal stenosis at the C5-C6 and C6-C7 levels, without accompanying significant central stenosis [Figure 2]. The CT also confirmed the presence of the KFS congenital fusion at the C7-T1 level [Figure 3].

#### **CASE DESCRIPTION**

The patient underwent a two-level C5-C6 and C6-C7 CDA. A routine exposure was performed. Complete C5-C6 and C6-C7 discectomies, including resection of the posterior longitudinal ligament, were performed. In addition, the endplates at both levels were contoured and keels were cut to allow for implantation of the CDA devices [Table 1 and Figure 4].

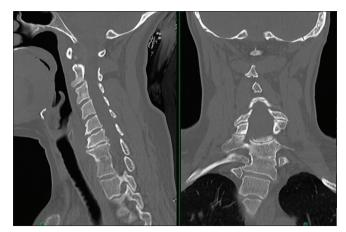

**Figure 3:** CT cervical spine revealing of congenital fusion of C7-T1 vertebral bodies.

Postoperatively, the patient regained full 5/5 strength of her right C6 and C7 root distributions. Formal upright vertical radiographs the next day, before discharge, confirmed adequate CDA positioning [Figure 5]. The patient returned

to work with restrictions and activity modifications 2 weeks later. At 8 postoperative months, her neurologic examination

Table 1: Cervical disc arthroplasty implant sizes.								
CDA implant	Height (mm)	Depth (mm)						
C5-6 C6-7	5	16						
C6-7	5	18						

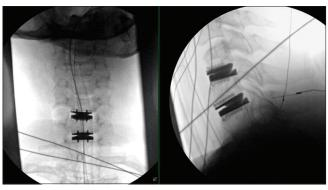

Figure 4: Final AP and lateral intraoperative fluoroscopic views confirming excellent placement of the cervical disc arthroplasty devices.

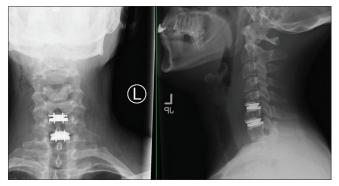

**Figure 5:** POD#1 AP and lateral cervical radiographs confirming excellent placement of the cervical disc arthroplasty devices.

was normal, and radiographically, the CDA devices were adequately positioned [Figure 6].

#### DISCUSSION

Klippel-Feil patients with progressive symptomatic instability and/or neurologic sequelae are traditionally managed with ACDF. However, adjacent segment disease with the added loss of cervical range of motion is of particular concern in this patient population.

#### Symptomatic adjacent segment disease

Hilibrand and Robbins established that symptomatic adjacent segment disease occurs in 2.9% of patients/year and that 25% develop adjacent segment disease requiring additional surgery within 10 years following an ACDF.<sup>[2]</sup> Therefore, motion-preserving CDA offers an alternative treatment modality.

#### Theory behind CDA

The theory behind utilizing CDA, specifically adjacent to a KFS, is to decrease the incidence of future adjacent cervical disc disease. Gornet and Lanman's multicenter data demonstrated the superiority of two-level CDA over ACDF at 10 postoperative years; the overall success was 80.4% for CDA versus 62.2% for ACDF.<sup>[1]</sup> Postoperatively, the patient's radiographs showed excellent movement of the segments treated.

A recent meta-analysis of 19 trials found that CDA was superior to ACDF in terms of overall neck disability index (NDI), neurological recovery of function, higher 36-Item Short Form Health Survey (SF-36) results, higher patient satisfaction, greater range of motion, and fewer secondary operations (P < 0.05).<sup>[3]</sup> Another meta-analysis involving 650 patients, observed that CDA was superior to ACDF for two

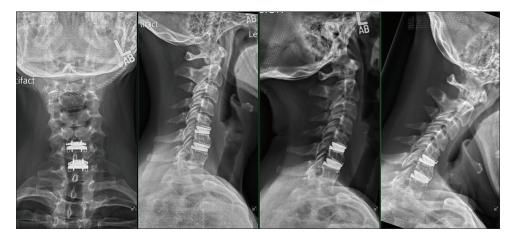

Figure 6: One-month postoperative AP and lateral cervical radiographs confirming excellent placement of the cervical disc arthroplasty devices and motion through flexion and extension.

Table 2: Meta-analysis compa	ring CDA ve	rsus ACDI	F for two cor	ntiguous leve	el cervical d	legenerative	e disc diseases.	
Mean blood loss	CDA			ACDF			Weight	Std. mean difference
Study or subgroup	Mean	SD	Total	Mean	SD	Total		IV, fixed, 95% CI
Cheng, 2011 Hou, 2013 Total (95% CI) <i>P</i> <0.00001	100.2 168	29.4 51	14 31 45	150.2 210	41.2 61	17 88 105	21.9% 78.1% 100.0%	-1.34 (-2.13, -0.55) -0.71 (-1.13, -0.29) -0.85 (1.22, -0.48)
Neck disability index		CDA			ACDF			Std. mean difference
Study or subgroup	Mean	SD	Total	Mean	SD	Total		IV, fixed, 95% CI
Cheng, 2011 Davis, 2015 Hou, 2013 Jawahar, 2010 Kim, 2009 Total (95% CI) <i>P=0.002</i>	50.6 36.5 19.5 44.9 8	6 21.3 12. 2.6 0.9	14 225 31 16 12 286	50.1 28.5 18.7 43 7.8	5.8 18.3 12.3 2.9 1.3	17 105 88 6 28 216	7.3% 61.0% 21.8% 3.9%	0.08 (-0.63, 0.79) 0.39 (0.16, 0.62) 0.06 (-0.35, 0.47) 0.68 (-0.28, 1.65) Not estimable 0.31 (0.12, 0.50)
Reoperation	CDA			ACDF		Weight	Risk ratio	
Study or subgroup	Events	Total		Events	Total			M-H, fixed, 95% CI
Cheng, 2011 Davis, 2015 Grob, 2009 Total (95% CI) <i>P=0.0009</i> Total events	0 9 0 9	14 225 19 258		0 16 4 20	17 105 89 211		93.0% 7.0% 100.0%	Not estimable 0.26 (0.12, 0.57) 0.50 (0.03, 8.92) 0.28 (0.13, 0.59)
Adjacent segment disease		CDA   Events Total			ACDF Events Total		Weight	Risk ratio M-H, fixed, 95% CI
Study or subgroup	Events			Events				
Davis, 2015 Hou, 2013 Jawahar, 2010 Kim, 2009 Total (95% CI) <i>P=0.00001</i> Total events	93 5 3 4 105	225 31 16 12 284		90 37 1 16 144	8	05 88 6 28 27	80.2% 12.6% 1.0% 6.3% 100.0%	$\begin{array}{c} 0.48 \ (0.41,  0.57) \\ 0.38 \ (0.17,  0.89) \\ 1.13 \ (0.14,  8.82) \\ 0.58 \ (0.25,  1.38) \\ 0.48 \ (0.4,  0.58) \end{array}$

contiguous level diseases with regard to reduced blood loss, fewer reoperations, less adjacent segment disease, and better NDI [Table 2].<sup>[6]</sup> Furthermore, when Wu *et al.*<sup>[5]</sup> compared the results of CDA versus ACDF (i.e., in five studies) adjacent to a level of previous fusion, they found that CDA had improved clinical outcomes, better preservation of segmental motion, and comparable complication rates. McAfee cited similar findings.<sup>[4]</sup>

#### CONCLUSION

Here, we have demonstrated that a patient with a C7-T1 KFS and two-level adjacent segment disease (e.g., C5-C6 and C6-C7) could be safely and successfully managed with a contiguous, two-level C5-C6/C6-C7 CDA.

#### Declaration of patient consent

Patient's consent not required as patients identity is not disclosed or compromised.

#### Financial support and sponsorship

Nil.

#### **Conflicts of interest**

There are no conflicts of interest.

#### REFERENCES

- 1. Gornet MF, Lanman TH, Burkus JK, Dryer RF, McConnell JR, Hodges SD, *et al.* Two-level cervical disc arthroplasty versus anterior cervical discectomy and fusion: 10-Year outcomes of a prospective, randomized investigational device exemption clinical trial. J Neurosurg Spine 2019;1:1-11.
- Hilibrand AS, Robbins M. Adjacent segment degeneration and adjacent segment disease: The consequences of spinal fusion? Spine J 2004;4 Suppl 6:190S-4S.
- 3. Kan SL, Yuan ZF, Ning GZ, Liu FF, Sun JC, Feng SQ. Cervical disc arthroplasty for symptomatic cervical disc disease: Traditional and Bayesian meta-analysis with trial sequential analysis. Int J Surg 2016;35:111-9.

- 4. McAfee PC. The indications for lumbar and cervical disc replacement. Spine J 2004;4 Suppl 6:177S-81S.
- Wu TK, Meng Y, Liu H, Hong Y, Wang BY, Rong X, et al. Primary cervical disc arthroplasty versus cervical disc arthroplasty adjacent to previous fusion. A retrospective study with 48 months of follow-up. Medicine (Baltimore) 2018;97:e11755.
- 6. Zou S, Gao J, Xu B, Lu X, Han Y, Meng H. Anterior cervical discectomy and fusion (ACDF) versus cervical disc arthroplasty

(CDA) for two contiguous levels cervical disc degenerative disease: A meta-analysis of randomized controlled trials. Eur Spine J 2017;26:985-97.

How to cite this article: Ryu RC, Behrens PH, Burkert BA, Johnson JP, Kim TT. Two-level cervical disc arthroplasty in patients with Klippel-Feil syndrome: A case report and review of the literature. Surg Neurol Int 2020;11:322.