



Since January 2020 Elsevier has created a COVID-19 resource centre with free information in English and Mandarin on the novel coronavirus COVID-19. The COVID-19 resource centre is hosted on Elsevier Connect, the company's public news and information website.

Elsevier hereby grants permission to make all its COVID-19-related research that is available on the COVID-19 resource centre - including this research content - immediately available in PubMed Central and other publicly funded repositories, such as the WHO COVID database with rights for unrestricted research re-use and analyses in any form or by any means with acknowledgement of the original source. These permissions are granted for free by Elsevier for as long as the COVID-19 resource centre remains active.



A review of the main histopathological findings in coronavirus disease 2019[☆]

Walter O. Vasquez-Bonilla MD^{a,b}, Roberto Orozco MD^a,
 Víctor Argueta MD^a, Manuel Sierra MD, PhD^c,
 Lysien I. Zambrano MD, PhD^{b,d}, Fausto Muñoz-Lara MD^{e,f},
 Dennis Salomón López-Molina MD, MSc^{g,h},
 Kovy Arteaga-Livias MD, MSc(c)^{b,i,j}, Zachary Grimes DO^k,
 Clare Bryce MD^k, Alberto Paniz-Mondolfi MD, PhD^{b,k,l,m,n},
 Alfonso J. Rodríguez-Morales MD, MSc, HonDSc^{b,j,o,p,*}

^a Department of Pathology, Hospital General San Juan de Dios, Guatemala City (Ciudad de Guatemala), 01001, Guatemala

^b Latin American Network of Coronavirus Disease 2019-COVID-19 Research (LANCOVID-19), Pereira, Risaralda, 660003, Colombia

^c Central American Technological University, Francisco Morazán, Distrito Central, Tegucigalpa, 11101 Honduras

^d Department of Morphological Sciences, School of Medical, Sciences, Universidad Nacional Autónoma de Honduras (UNAH), Tegucigalpa, 11101, Honduras

^e Department of Internal Medicine, Hospital Escuela, Tegucigalpa, 11101, Honduras

^f Department of Internal Medicine, School of Medical, Sciences, Universidad Nacional Autónoma de Honduras (UNAH), Tegucigalpa, 11101, Honduras

^g Institute Pasteur, Paris, 75008, France

^h Health Biology: Microbiology and Immunology, Faculté de Sciences, Université de Montpellier, 34000, France

ⁱ Facultad de Medicina, Universidad Nacional Hermilio Valdizán, Huánuco, 10160, Peru

^j Master of Clinical Epidemiology and Biostatistics, Universidad Científica del Sur, Lima, 15046, Peru

^k Icahn School of Medicine at Mount Sinai, New York, NY, 15046, USA

^l Laboratorio de Señalización Celular y Bioquímica de Parásitos, Instituto de Estudios Avanzados (IDEA), Caracas, Caracas, 1020, Venezuela

^m Academia Nacional de Medicina, Caracas, 1010, Venezuela

ⁿ Instituto de Investigaciones Biomedicas IDB / Incubadora Venezolana de la Ciencia, Cabudare, Edo. Lara, 3023, Venezuela

^o Public Health and Infection Research Group, Faculty of Health Sciences, Universidad Tecnológica de Pereira, Pereira, Risaralda, 660001, Colombia

[☆] Competing interests: All authors declare no conflict of interest.

* Corresponding author. Universidad Científica del Sur, Lima, Peru.

E-mail address: arodriguez@utp.edu.co (A.J. Rodríguez-Morales).

^P Grupo de Investigación Biomedicina, Faculty of Medicine, Fundación Universitaria Autónoma de Las Americas, Pereira, Risaralda, 660003, Colombia

Received 30 June 2020; revised 23 July 2020; accepted 24 July 2020

Available online 2 August 2020

Keywords:

COVID-19;
Histopathology;
Autopsy;
Pathology;
SARS-CoV-2

Summary Coronavirus disease 2019 (COVID-19), caused by the severe acute respiratory syndrome coronavirus 2 (SARS-CoV-2) virus, has been declared by the World Health Organization as an emerging public health problem of global importance and classified as a pandemic. SARS-CoV-2 infection can result in diverse, multiorgan pathology, the most significant being in the lungs (diffuse alveolar damage in its different phases, microthrombi, bronchopneumonia, necrotizing bronchiolitis, viral pneumonia), heart (lymphocytic myocarditis), kidney (acute tubular injury), central nervous system (microthrombi, ischemic necrosis, acute hemorrhagic infarction, congestion, and vascular edema), lymph nodes (hemophagocytosis and histiocytosis), bone marrow (hemophagocytosis), and vasculature (deep vein thrombosis). An understanding of the spectrum and frequency of histologic findings in COVID-19 is essential for gaining a better understanding of disease pathophysiology and its ongoing impact on public health. To this end, we conducted a systematic meta-analysis of histopathologic observations to date and review the reported findings.

© 2020 Elsevier Inc. All rights reserved.

1. Introduction

By late December 2019, several health-care centers in Wuhan, Hubei province, China, reported on several clusters of patients presenting with pneumonia of unknown cause, which were epidemiologically linked to a wholesale seafood market [1]. In response to this outbreak, the Chinese Center for Disease Control and Prevention sent a response team to accompany health authorities and conduct an epidemiological and etiological investigation. They concluded that the pneumonia was viral in origin [1]. The virus could not be contained, given the high flow of travelers from Wuhan to other cities in China and elsewhere in the world. At this time, a new human pathogen with a high zoonotic capacity, known as the severe acute respiratory syndrome coronavirus 2 (SARS-CoV-2) virus, was identified as the cause of coronavirus disease 2019 (COVID-19). It was declared by the World Health Organization (WHO) as an emerging public health problem of global importance and cataloged as a pandemic on March 11, 2020 [2,3].

As of July 22, 2020, there were 15 million confirmed cases and more than 617,000 deaths from COVID-19 in 215 countries [2–4]. The United States had confirmed more than 3.92 million cases and more than 142,000 deaths. In Latin America, Brazil has reported more than 2.16 million cases, being the second country worldwide in confirmed cases. The case fatality rate in COVID-19 ranges from 1% to 20% [4]. Given the current situation of the pandemic, we carried out a systematic review of the literature describing histopathological findings from samples received at surgical pathology laboratories and from postmortem studies.

Here, we summarize the histopathological findings of COVID-19 reported in publications currently available in the literature.

2. Methods

An electronic search was performed in databases such as PubMed/Medline, SciELO, Scopus, Google Scholar, and Web of Science. Search terms were as follows: “COVID-19 and histopathology” “COVID-19 and autopsy” “COVID-19 and Cytology” “COVID-19 and biopsies” “COVID-19 and Histology” “COVID-19 and the acute respiratory syndrome” “COVID-19 and post mortem findings” The search ended on June 1, 2020. In addition, we reviewed other general sources of information. Studies in English, Spanish, Portuguese, and French were considered for inclusion.

3. Results

The literature search yielded 16,932 articles using the aforementioned search terms. After a careful review by two independent researchers, 27 articles were considered for full analysis and extraction of information for this meta-analysis. These articles combined a total of 226 autopsies and 9 biopsies reported (Table 1).

3.1. Autopsy performance in COVID-19 deaths

Postmortem examination in COVID-19 deaths has been performed in the following ways: postmortem

microbiological sampling without an autopsy, limited autopsy with examination/biopsy of organs of interest, and complete autopsy [5]. As per recommendations of the US Centers for Disease Control and Prevention (CDC), autopsies in suspected or confirmed COVID-19 cases are practicable as long as appropriate safety precautions for infectious disease cases are implemented. However, in many countries, such measures may not be possible owing to lack of adequate infrastructure and/or universal protective equipment availability for prosecutors [6]. To lessen the risk of virus transmission between the cadaver and pathologist, organs should be examined in a way that minimizes aerosolization and fluid splash. In addition, to avoid contamination of the surrounding environment, the autopsy should be performed in a site with appropriate biosafety conditions such as negative-pressure ventilation and restricted access [7,8].

The US CDC recommends standard precautions, contact precautions, and airborne precautions with eye protection (goggles or face shields) during the autopsy. The following factors should be considered when deciding to perform an autopsy in a confirmed or suspected COVID-19 case: legal, medical jurisdiction; environmental monitoring facilities; availability of recommended personal protective equipment (PPE); family; and cultural wishes [9]. If an autopsy is performed on a *suspected* COVID-19 case, collection of the following postmortem specimens is recommended: postmortem swab specimens for SARS-CoV-2 testing (upper respiratory tract, nasopharynx, lower respiratory tract, and both lungs); separate swabs to analyze for other respiratory pathogens; and tissues fixed in formalin, as per autopsy protocol. If an autopsy is *not* performed for a suspected case of COVID-19, collection of the following postmortem specimens is recommended: nasopharyngeal swab specimen and separate swabs to test for other respiratory pathogens. If an autopsy is performed for a *confirmed* case of COVID-19, the following postmortem samples are recommended: separate swab samples to analyze for other respiratory pathogens and formalin-fixed tissues, as per autopsy protocol [10].

In the laboratory biosecurity manual, the WHO classifies the intrinsic biological characteristics of infectious agents into four risk groups (RGs). These range from level 1 (RG1), which includes microorganisms that are unlikely to cause disease in humans or in animals, up to level 4 (RG4), referring to those pathogens that cause severe illnesses and are easily transmissible from one individual to another. As per the international consensus on biosecurity, SARS-CoV-2 should be classified as a human pathogen of RG3 [10]. Laboratory biosecurity is classified into four levels (BSL-1 to BSL-4). These levels constitute a series of protections, including proper safeguards designed to protect laboratory personnel as well as the environment and the surrounding community. The level of biosecurity required in laboratories derives from the risk characterization and is not

automatically derived from the RG to which the pathogen belongs [10].

Coronaviruses related to severe acute respiratory syndrome (SARS) and the Middle East respiratory syndrome (MERS) are considered HG3 pathogens, whereas most of the other viruses in the Coronavirinae subfamily are considered RG2 pathogens. SARS-CoV-2 has recently been classified as an RG3 organism. Other viruses within RG3 include rabies virus; poliovirus; dengue virus; hepatitis B, C, D, and E viruses; and HIV 1 and 2, among others [10]. In general, performing an autopsy on a patient with suspected HG3 organisms requires four areas of attention: risk assessment, understanding of the pathology that can be found, universal standard precautions, and any standard operating procedures for specific HG3 pathogens. The effective use of universal precautions mitigates inaccurate or incomplete information used in risk assessment of individual cases [11].

3.2. Histopathology findings in biopsies and autopsies of COVID-19 cases

The histopathological features of COVID-19 closely resemble those seen in SARS and MERS [12]. SARS, which is a type of pneumonia caused by the SARS coronavirus (SARS-CoV), is highly contagious and can affect multiple organs. The SARS outbreak in 2003 prompted extensive studies of its histopathological features, with the discovery that the disease predominantly attacks the lung and the immune system [13]. According to Ding and Bian [14], the main histopathological changes can be summarized as lung disease, damage to the immune organs, systemic vasculitis, and differences in systemic toxicity and secondary infections [13]. Injury to the lungs results in clinical acute respiratory distress syndrome, which corresponds to diffuse alveolar damage (DAD) histologically. MERS is caused by the Middle East respiratory syndrome coronavirus. The histopathologic features comprise three major patterns: DAD, multiple organ microvasculitis, and lymphocyte infiltration and changes in immune organs [13,14].

Like SARS-CoV and MERS-CoV, SARS-CoV-2 mainly attacks the lungs, causing DAD (Fig. 1), with edema and hyaline membrane formation, which is accompanied by macrophage and lymphocytic infiltration to varying degree. These findings are common to viral pneumonias in general; however, ongoing histopathological studies are determining the specific characteristics with more certainty [13,14]. Additional significant histopathological findings that have been found are described in several case series of surgical samples and autopsies performed in patients and decedents with COVID-19. These findings are summarized in Table 1.

Bryce et al. performed 67 autopsies and described macroscopic diffusely consolidated lungs. The histology revealed DAD in the acute, exudative, and early

proliferative phases in 22 of 25 cases evaluated. In addition, intranuclear inclusions suggestive of viral cytopathic effect, acute and necrotizing pneumonia, intravascular fibrin thrombi, and interstitial inflammatory infiltrate were seen. Other findings were in the liver, with cirrhosis, steatosis, necrosis, congestion, venous flow obstruction, and newly organized thrombi, and in the kidneys, with acute tubular injury. Thoracic lymph nodes showed sinus histiocytosis, with focal hemophagocytosis. In 15 of 25 cases, examination of the heart revealed an epicardial mononuclear infiltrate with a predominance of CD4+ T lymphocytes, and there were occasional small vessel thrombi in regions of epicardial inflammation. Hemophagocytosis was seen in 4 of 6 bone marrows (Fig. 2) and in the spleen (9/22 cases). Within the central nervous system, the prominent finding was widespread presence of microthrombi and acute infarction, observed in 6 of 20 cases. Based on these findings, the authors conclude that COVID-19 causes a hypercoagulable state, endothelial dysfunction, and an imbalance of innate and adaptive immune responses [15].

A series from Italy discussed autopsies of patients with COVID-19, focusing on lung lesions. There were 38 cases, with 33 (86.84%) men and 5 (13.16%) women, with an average age of 69 years (range = 32–86 years); the hospitalization time was from 1 to 23 days (average = 6.87 days). A D-dimer level was available in 26 of 38 patients, with all having a high value (>10 times the upper reference limit). On gross examination, the lungs were congested, with marked edema. On microscopy, the most significant findings were DAD in the exudative and proliferative phases. The fibrotic phase was rarely observed owing to the short life span of the studied patients. Fibrin thrombi of small arterial vessels (diameter <1 mm) were found in 33 of 38 patients, half of them with >25% tissue involvement and associated with high levels of D-dimer in the blood. These histopathological findings could explain the severe hypoxemia that characterizes the SARS symptoms in patients with SARS-CoV-2 infection, in which they conclude that the data found strongly supports the hypothesis proposed by recent clinical studies that COVID-19 is strictly related to coagulopathy and thrombosis. In addition, detection of D-dimer values >1 µg/ml has been associated with a fatal outcome of COVID-19. For these reasons, the use of anticoagulants has recently been suggested as potentially beneficial in patients with severe COVID-19, although their efficacy and safety have not been demonstrated. Immunohistochemistry (IHC) studies were performed on selected cases (CD45, CD68, CD61, TTF1, p40, Ki67), and Masson's trichrome staining was performed to better characterize the inflammatory infiltrate, epithelial cells, and fibrosis [16].

A series of 12 cases studied in Washington had a similar age range, with the age range described in the autopsy series from Italy (70.4 years, range = 42–84 years). The hospital stay after the onset of symptoms until death ranged from 1 to 14 days, with an average of 7 days. The

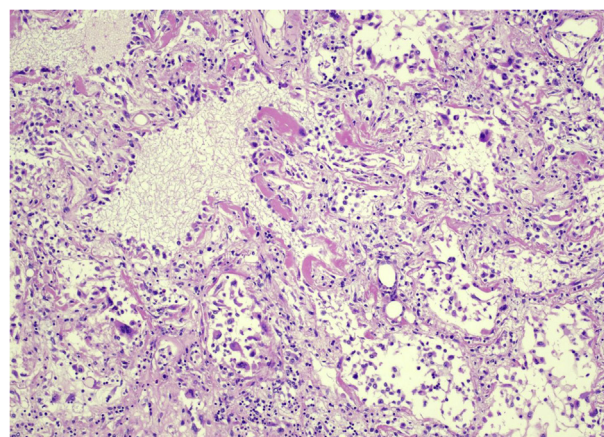

Fig. 1 Lung: diffuse alveolar damage with hyaline membranes (arrows) (H&E, ×10). Photos from Grimes, Bryce, and Paniz-Mondolfi. H&E, hematoxylin and eosin.

macroscopic findings are also similar to those of other studies, with edematous lungs having an average weight of 1804 g, without evidence of lung consolidation. One autopsy case had mild splenomegaly, 350 g. In another case, dotted subarachnoid hemorrhages were observed overlying the brain. Other findings were sinusoidal congestion in the liver (100%), hypertensive changes in the kidney (80%), and various degrees of atherosclerotic coronary artery disease (60%). Histopathological findings in the lungs consisted of DAD in 75% of cases. In one case, there was lymphocytic myocarditis. Kidney findings consisted of arterionephrosclerosis. Viral particles were detected by electron microscopy in type I and II pneumocytes [17]. The kidney showed viral particles in the tubular epithelium, endothelium, and podocytes, without significant inflammation. Viral particles were also observed in the trachea and large intestine. SARS-CoV-2 RNA was detected in the heart tissue of the patient with lymphocytic myocarditis [17].

Schaller et al. [18] performed ten autopsies, with a mean decedent age of 79 years (64–90 years), finding DAD in the lungs in the exudative and proliferative phases, with 1 of 10 cases having DAD in the fibrotic phase and with mild lymphocytic myocarditis. Rimmelink et al. [19] performed 17 autopsies. In addition to DAD in the exudative phase and fibrotic phase, they observed pulmonary arterial microthrombi, acute pneumonia, and bronchopneumonia. SARS-CoV-2 was identified by IHC in the lungs in 11 of 17 autopsies. In the heart, chronic ischemic cardiomyopathy and acute myocardial infarction were identified. In the liver, steatosis, hepatitis, and lobular lymphocytic infiltrates were identified. Cerebral hemorrhage was present in 8 of 17 cases. Other findings in the brain were ischemic necrosis (3/17), edema, and diffuse vascular congestion, in 5 of 17 cases. SARS-CoV-2 RNA was detected in at least one organ of each patient (lung, heart, liver, intestine, spleen, kidney, and brain) [19].

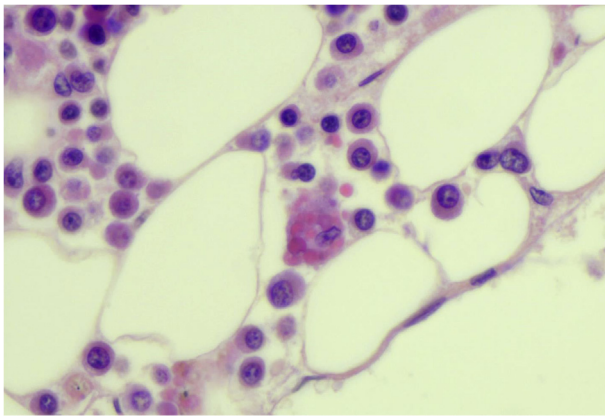

Fig. 2 Bone marrow: hemophagocytosis—macrophages with ingested red cells (H&E, $\times 60$). Photos from Grimes, Bryce, and Paniz-Mondolfi. H&E, hematoxylin and eosin. (For interpretation of the references to color in this figure legend, the reader is referred to the Web version of this article.)

Nunes Duarte-Neto et al. [20] performed ultrasound-guided minimally invasive autopsies on ten cadavers, collecting tissue from different organs. In the lung samples, DAD, as well as foci of squamous alveolar metaplasia, was found in the exudative and proliferative phase. Immunohistochemical Ki-67 expression in alveolar and bronchiolar cells indicated a high rate of epithelial cell proliferation. Other findings were fibrin thrombi in alveolar arterioles and suppurative pneumonia (Figs. 3 and 4). The extrapulmonary findings were divided into three categories: those attributed to comorbidities such as hypertension and diabetes, those attributable to shock, and findings that had an uncertain etiology, that is, secondary to SARS-CoV-2 infection [20]. Prilutskiy et al. [21] studied four autopsies directed to the thoracic cavity and abdomen. They found DAD in the lungs in the exudative phase. A further important finding was present in 3 of 4 autopsies: hemophagocytosis in hilar and mediastinal lymph nodes, the spleen, the liver, and the bone marrow. The predominant form of hemophagocytosis identified was lymphophagocytosis, and these were clinically related [21].

Some case reports have described bilateral DAD, with evidence of hyaline membrane formation and pneumocyte denudation in the right lung, pulmonary edema with hyaline membrane formation in the left lung, interstitial lymphocytic inflammatory infiltrates in both lungs, and cytopathic viral changes, as well as hepatic steatosis and mononuclear infiltrates in the heart [22–24]. Other case reports have revealed congestive cardiomyopathy, with detection of the SARS-CoV-2 viral RNA in pharyngeal mucosa and lung tissue [25]. The first autopsy findings reported from Spain consisted of proliferative and fibrotic phases of DAD in the lungs with cytopathic changes and an interstitial inflammatory infiltrate composed of CD8+ lymphocytes with neutrophils. Thrombi were found in the medium-sized and small blood vessels, the former

showing expression of CD61 by IHC, indicating their platelet composition [26]. In a study describing the lung tissue of a 60-year-old patient with COVID-19, the gross findings were congestion of the lung parenchyma with a hemorrhagic and necrotic appearance. On histology, the main findings were interstitial change with hyaline degeneration, fibrosis, and hemorrhagic infarction, as well as the formation of microthrombi. There was an inflammatory infiltrate consisting mainly of lymphocytes and plasma cells. Necrotizing bronchiolitis and alveolitis was present, with intracytoplasmic viral inclusions in the alveoli and multinucleated giant cells; IHC showed a mixed inflammatory cell population, variously immunopositive for CD3, CD4, CD8, CD20, CD79a, CD5, CD38, and CD68 [27].

In patients who went for surgery owing to cancer with concurrent COVID-19, the histology of the lungs showed proliferative and exudative phases of DAD with accompanying edema and prominent proteinaceous and fibrinoid exudates, vascular congestion, and inflammatory cells including multinucleated giant cells. In addition, reactive alveolar hyperplasia was observed. Fibroblastic proliferation was present, indicative of early organization [28]. Similar findings were described in a report of surgical samples in patients with lung cancer, complicated by COVID-19. IHC revealed a sparse infiltration of CD3, CD20, and CD8 lymphocytes into the alveolar septum. In contrast, plasma cells and CD68-positive macrophages predominated [29]. Pernazza et al. [30], in a surgical sample of a patient with a history of lung cancer, found histological findings such as pneumocyte damage, alveolar hemorrhage, and clusters of macrophages and interstitial inflammatory infiltrates, characteristics similar to those previously described in SARS-CoV-2 infection and consistent with previously postulated mechanisms underlying the lung damage seen in SARS.

A team from Oklahoma, USA, performed two complete autopsies of patients with COVID-19, the first was a 77-year-old male patient, with a six-day history of chills and intermittent fever and a past medical history significant for hypertension, deep vein thrombosis, splenectomy, pancreatitis due to cholelithiasis, and osteoarthritis after total knee replacement. Among the critical findings, the lungs were heavy, weighing 2452 g, firm and diffusely edematous; histologically, there was DAD in the acute stage. IHC studies revealed a mixed inflammatory infiltrate with variable positivity for CD3, CD20, CD8, and CD4. The second case was a 42-year-old man with a history of fever, respiratory distress, and cough, in critical condition, and with a history of myotonic muscular dystrophy. At autopsy, the lungs weighed 1191 g combined and were edematous without effusion. Microscopy revealed acute bronchopneumonia with numerous CD68-positive macrophages in areas of inflammation [31].

Tian et al. [32] performed lung, heart, and liver puncture biopsies on four decedents. The ages of the patients were between 59 and 81 years, with a history of chronic

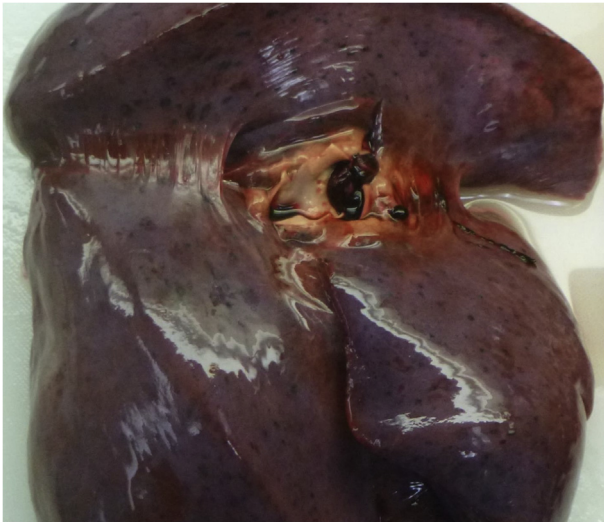

Fig. 3 Pulmonary thromboembolus. Photos from Grimes, Bryce, and Paniz-Mondolfi.

lymphocytic leukemia, cirrhosis, and hypertension. The duration of the clinical course from the start of symptomatic COVID-19 until death ranged from 15 to 52 days. The significant histological finding was DAD in the lung. The heart histology revealed only mild interstitial fibrosis and benign myocardial hypertrophy secondary to the preexisting heart disease. Within the liver, centrilobular sinusoidal dilation and mild lymphocyte infiltration were observed [32].

A case series by Fox et al. [33] from New Orleans reported the first cardiopulmonary findings in four autopsies. The decedents' ages ranged from 44 to 26 years, with a history of chronic noncommunicable diseases such as diabetes. They presented with mild cough and fever. At autopsy, macroscopic features of the lungs were congestion, the lung weights ranging from 680 to 1030 g on the left (reference = 583 ± 216 g) and from 800 to 1050 g on the right (reference = 663 ± 239 g). In some cases, small, firm vascular thrombi were present in sections of peripheral parenchyma. In 3 of 4 cases, the heart was enlarged (cardiomegaly), with right ventricular dilation. Histopathologically, the lung sections showed bilateral DAD with a mild to moderate lymphocytic infiltrate, composed of a mixture of CD4+ and CD8+ lymphocytes, fibrin thrombi within small vessels, and distended capillaries [33].

Zhang et al. [34] described the histopathological findings of a 72-year-old patient who underwent a lung biopsy and reported DAD in the organization phase. Immunostaining of lung sections with an antibody against the Rp3 NP protein of SARS-CoV-2 revealed prominent expression in alveolar cells, including sloughed and damaged cells within the alveolar space [34]. Yao et al. [35], in their study of three minimally invasive postmortems with biopsy of lung tissue, also found that COVID-19 mainly involved the lungs, observing DAD in its different phases as well as

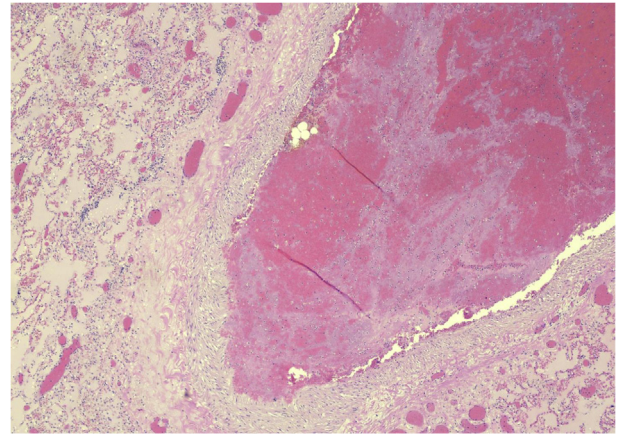

Fig. 4 Lung: pulmonary thromboembolus (H&E, $\times 10$). Photos from Grimes, Bryce, and Paniz-Mondolfi. H&E, hematoxylin and eosin.

hyaline thrombi in blood vessels [35]. Other authors such as Li et al. [36], in their examination of lung tissue taken from a patient with COVID-19, concluded that, in addition to the DAD, thrombotic microangiopathy and associated hemorrhage contributed significantly to death, finding evidence of megakaryocyte activation and formation of small vessel clots [36].

Su et al. [37] reviewed the postmortem histopathological findings of 26 patients with COVID-19. They focused their attention on kidney pathology because clinical observations of patients with COVID-19 revealed acute kidney injury with an incidence of 0.9–29% between different centers. Nineteen men and seven women were included, with an average age of 69 years (range = 39–87 years). Eleven of twenty-six patients had a history of hypertension or diabetes or both. Histopathological findings were acute tubular injury in all patients and acute pyelonephritis with multiple foci of bacteria and diffuse polymorphonuclear leukocyte tubular casts in 2 of 26 patients. Hemosiderin granules were present in the tubular epithelium of 4 of 26 patients [37]. Rossi et al. [38] recently published kidney biopsy findings from a patient with COVID-19. They reported extensive acute tubular injury, with marked degenerative changes and focal acute tubular necrosis [38]. In contrast, Peleg et al. [39] reported a case of a 46-year-old male patient from West Africa with a history of acute kidney injury who tested positive for COVID-19 and then underwent a kidney biopsy. The histopathology revealed collapsing variant of focal segmental glomerulosclerosis, also known as collapsing glomerulopathy, a finding that was not described in the series published by Peleg et al. [39] Among the histopathological findings of 12 autopsies reported by Wichmann et al. [40], there were 7 clinically unsuspected deep vein thromboses. Early-phase DAD, as well as microthrombi within small pulmonary arteries and an interstitial inflammatory infiltrate, was present in 8 of 12 cases. In 1 of 12 cases, there was lymphocytic myocarditis.

Polymerase chain reaction (PCR) detected the highest concentration of SARS-CoV-2 RNA in the lung and pharyngeal tissue, and the authors concluded that the high incidence of thromboembolic events is related to COVID-19–induced coagulopathy; however, further study is needed to determine how the virus could disrupt coagulation pathways [40].

Hosier et al. [41] recently published a case of placental infection with SARS-CoV-2 from a 22-week pregnant woman with COVID-19. Macroscopically, the placenta had adherent marginal blood clot associated with a focal placental infarction, supporting the clinical diagnosis of placental abruption. On histology, diffuse intervillous fibrin was present, and there was an inflammatory infiltrate composed of T lymphocytes and macrophages, the latter evidenced by IHC for CD68. The maternal vessels did not show characteristics of decidual vasculopathy. SARS-CoV-2 was located predominantly in syncytiotrophoblast cells, as demonstrated by IHC for the SARS-CoV-2 protein and SARS-CoV-2 in situ RNA hybridization. Electron microscopic analysis of the placental region adjacent to the umbilical cord identified virus particles within the cytoplasm of placental cells. The virus particles had a diameter of 75–100 nm, which is consistent with the known size and appearance of SARS-CoV-2 [41]. Shanes et al. [42] performed a pathological study on 16 placentas from patients with COVID-19. The authors identified poor maternal vascular perfusion, in particular abnormal or injured maternal vessels, and intervillous thrombi. They conclude that these changes may reflect an inflammatory or hypercoagulable systemic state that adversely affects placental physiology [42].

Dolhnikoff et al. [43] have studied ten COVID-19 autopsy cases to date: five men and five women, with a mean age of 67.8 years (33–83 years). Overall, 7 of 10 decedents had comorbidities including high blood pressure, diabetes mellitus, ischemic heart disease, and chronic obstructive pulmonary disease. The average hospital stay was 5.4 days (0–15 days). Histologically, the lungs showed DAD in the exudative/proliferative phase and little lymphocytic infiltration. The authors also observed a variable number of fibrin thrombi in small pulmonary arterioles in areas of damaged lung parenchyma, concluding and supporting the current concept of a hypercoagulable state in critically ill patients and also demonstrating that the frequency of pulmonary microthrombosis is high [43]. A complex and still poorly understood relationship has been observed between COVID-19 and thrombogenesis, in which SARS-CoV-2 induces a cytokine storm in severe cases, ultimately leading to the activation of the coagulation cascade and causing thrombotic phenomena. However, because autopsy studies to date have a small sample size and frequently use limited sampling of organs, more comprehensive pathological studies are needed to confirm the presence and frequency of thrombi in the lungs and other organs in severe COVID-19 cases and to provide further justification for treatment. A

survey of three autopsies was recently published in which the authors reported viral elements within endothelial cells and inflammatory cells; this finding suggests that SARS-CoV-2 infection facilitates the induction of endotheliitis in various organs as a direct consequence of viral participation during the host's inflammatory response. Endotheliitis could explain the systemic microcirculatory function in different vascular beds and its clinical sequelae in patients with COVID-19 [44]. Acute respiratory failure and systemic coagulopathy are critical aspects of morbidity and mortality that characterize severe infections with SARS-CoV-2. A microvascular injury syndrome, mediated by activation of complement pathways and an associated procoagulant state, is likely central to the devastating clinical course observed in these patients. This concept provides a basis for a better understanding of the pathophysiological importance of the complement in COVID-19 and could suggest targets for a specific intervention [45]. Understanding the mechanism of viral sepsis in COVID-19 is vital for optimizing clinical care in these patients.

4. Discussion

In summary, the organs most reported to be affected by COVID-19 to date included the lung, heart, vasculature, central nervous system, hemolymphatic system, and kidney. Of these, the most common histology findings are within the lungs: DAD at different stages (especially the exudative stage, reported in 22 of 27 studies), inflammatory changes (in 21 studies), and microthrombi/thrombi (in 11 studies) (Table 1).

Findings in other organs include the following: focal lymphocytic myocarditis within the heart, acute tubular injury in the kidney, central nervous system vascular abnormalities with microthrombi, ischemic necrosis, acute hemorrhagic infarction, congestion and vascular edema, hemophagocytosis within the lymph nodes and bone marrow, and deep vein thrombosis within the vasculature with associated pulmonary thromboembolism.

The extent of postmortem examination varies between the different studies, ranging from microbiological sampling without autopsy, limited examination of organs of interest, through full autopsy. Reasons for this variability have included lack of adequate infrastructure, availability of appropriate biosafety conditions and/or PPE, and attempts to minimize prosector exposure to the virus.

After multiple rounds of discussion among basic science researchers, pathologists, and clinicians working on COVID-19, Li et al. [46] have presented various hypotheses on the pathogenesis of SARS-CoV-2. Hypotheses for the pathogenesis of these findings at biopsy or autopsy include disordered immune response to the virus, with a hyper-inflammatory state, and abnormal coagulation, which may be secondary to the immune response or related directly to viral injury of endothelial cells. Ongoing scientific research

is needed to further explore SARS-CoV-2 and its impact on the human body and, by extension, global public health [46].

Because the WHO declared the COVID-19 pandemic, all health-care personnel, including pathologists, have been urged in a common effort of solidarity in the different disciplines in which they work, with an emphasis on prioritization of activities at this time of global health emergency, thus maintaining a high-level and optimal response time for routine diagnostic activity while concurrently investigating the COVID-19 process. Postmortem histopathological findings and biopsies could play an essential role in understanding the pathophysiology of SARS-CoV-2 infection. Indeed, using appropriate biosafety precautions, the US CDC and the WHO calls for action to perform full and detailed autopsies on patients who have suffered from SARS-CoV-2 infection, leading to COVID-19 [47,48]. Finally, further research using fresh, frozen, and formalin-fixed tissues obtained from autopsy or biopsy is needed to better understand the tropism of SARS-CoV-2 and the extent of its effects on different organs and tissues. For example, the central nervous system deserves in-depth analysis to reveal the impact of the virus on the brain and correlation with neurological manifestations and complications [49–51]. IHC, genomic, and PCR-based techniques performed on these tissues will be relevant for such investigations in the near future.

References

- [1] Zhu N, Zhang D, Wang W, Li X, Yang B, Song J, et al. A novel coronavirus from patients with pneumonia in China, 2019. *N Engl J Med* 2020;382:727–33.
- [2] Rodríguez-Morales AJ, Sánchez-Duque JA, Hernández Botero S, Pérez-Díaz CE, Villamil-Gómez WE, Méndez CA, et al. Preparación y control de la enfermedad por coronavirus 2019 (COVID-19) en América Latina. *Acta Méd Peru* 2020;37:3–7.
- [3] Sánchez-Duque JA, Arce-Villalobos LR, Rodríguez-Morales AJ. Enfermedad por coronavirus 2019 (COVID-19) en América Latina: papel de la atención primaria en la preparación y respuesta. *Atención Primaria* 2020;52:369–72.
- [4] Pan American Health Organization/World Health Organization. Epidemiological update: coronavirus disease (COVID-19). May 22, 2020. Washington, D.C.: OPS/OMS; 2020.
- [5] Farkas CB, Petrétai D, Babinszky G, Dudás G, Szabó G, Bognár C, et al. Elhunyattakkal kapcsolatos teendők COVID-19-gyanús, valószínűsített és megerősített esetekben 2020;161:713–22.
- [6] Fineschi V, Aprile A, Aquila I, Arcangeli M, Asmundo A, Bacci M, et al. Management of the corpse with suspect, probable or confirmed COVID-19 respiratory infection – Italian interim recommendations for personnel potentially exposed to material from corpses, including body fluids, in morgue structures and during autopsy pra. *Pathologica* 2020;112:64–77.
- [7] Xue Y, Lai L, Liu C, Niu Y, Zhao J. Perspectives on the death investigation during the COVID-19 pandemic. *Forensic Sci Int: Synergy* 2020;2:126–8.
- [8] Mao DM, Zhou N, Zheng D, Yue JC, Zhao QH, Guan DW, et al. Guide to the forensic pathology practice on death cases related to corona virus disease 2019 (COVID-19). *J Forensic Med* 2020;36:6–15.
- [9] Collection and submission of postmortem specimens from deceased persons with known or suspected COVID-19.
- [10] Barbareschi M, Ascoli V, Bonoldi E, Cavazza A, Colombari R, Cozzi I, et al. Biosafety in surgical pathology in the era of SARS-Cov2 pandemia. A statement of the Italian Society of Surgical Pathology and Cytology. *Pathologica* 2020;1:1–5.
- [11] Hanley B, Lucas SB, Youd E, Swift B, Osborn M. Autopsy in suspected COVID-19 cases. *J Clin Pathol* 2020;73:239–42.
- [12] Liu Q, Wang RS, Qu GQ, Wang YY, Liu P, Zhu YZ, et al. Gross examination report of a COVID-19 death autopsy. *Fa Yi Xue Za Zhi* 2020;36:21–3.
- [13] Wang HJ, Du SH, Yue X, Chen CX. Review and prospect of pathological features of corona virus disease. *Fa Yi Xue Za Zhi* 2020;36:16–20.
- [14] Ding YQ, Bian XW. [Analysis of coronavirus disease-19 (COVID-19) based on SARS autopsy]. *Zhonghua bing li xue za zhi = Chinese J Pathol* 2020;49:291–3.
- [15] Bryce C, Grimes Z, Pujadas E, Ahuja S, Beth M, Albrecht R, et al. Pathophysiology of SARS-CoV-2: targeting of endothelial cells renders a complex disease with thrombotic microangiopathy and aberrant immune response. *Mount Sinai COVID-19 Autopsy Experience*. medRxiv 2020.
- [16] Carsana L, Sonzogni A, Nasr A, Rossi RS, Pellegrinelli A, Zerbi P, et al. Pulmonary post-mortem findings in a series of COVID-19 cases from northern Italy: a two-centre descriptive study. *Lancet Infect Diseases*. Published online June 8, 2020.
- [17] Bradley BT, Maioli H, Johnston R, Chaudhry I, Fink SL, Xu H, et al. Histopathology and ultrastructural findings of fatal COVID-19 infections. medRxiv 2020.
- [18] Schaller T, Hirschbühl K, Burkhardt K, Braun G, Trepel M, Märkl B, et al. Postmortem examination of patients with COVID-19 [published online ahead of print, 2020 May 21] *J Am Med Assoc* 2020;323:2518–20.
- [19] Rimmelink M, De Mendoca R, D’Haene N, De Clercq S, Verocq C, Lebrun L, et al. Unspecific post-mortem findings despite multiorgan viral spread in COVID-19 patients. medRxiv 2020.
- [20] Nunes Duarte-Neto A, de Almeida Monteiro RA, da Silva LFF, Malheiros DMAC, de Oliveira EP, Theodoro Filho J, et al. Pulmonary and systemic involvement of COVID-19 assessed by ultrasound-guided minimally invasive autopsy [published online ahead of print, 2020 May 22] *Histopathology* 2020. <https://doi.org/10.1111/his.14160>.
- [21] Prilutskiy A, Kritselis M, Shevtsov A, Yambayev I, Vadlamudi C, Zhao Q, et al. SARS-CoV-2 Infection Associated Hemophagocytic Lymphohistiocytosis: an autopsy series with clinical and laboratory correlation. medRxiv 2020. 2020.05.07.20094888.
- [22] Xu Z, Shi L, Wang Y, Zhang J, Huang L, Zhang C, et al. Pathological findings of COVID-19 associated with acute respiratory distress syndrome. *Lancet Respiratory Med* 2020;8:420–2.
- [23] Konopka KE, Wilson A, Myers JL. Postmortem lung findings in a patient with asthma and coronavirus disease 2019 [published online ahead of print, 2020 Apr 28] *Chest* 2020. <https://doi.org/10.1016/j.chest.2020.04.032>. S0012-3692(20)30775-3.
- [24] Yan L, Mir M, Sanchez P, Beg M, Peters J, Enriquez O, et al. COVID-19 in a hispanic woman: autopsy report with clinical pathological correlation. *Archives of Pathology & Laboratory Medicine*; 2020 May 18.
- [25] Fitzek A, Spherhake J, Edler C, Schröder AS, Heinemann A, Heinrich F, et al. Evidence for systematic autopsies in COVID-19 positive deceased. *Rechtsmedizin* 2020;30:184–9.
- [26] Autopsia de COVID-19. La primera autopsia de COVID-19 en España realizada durante las primeras etapas de la pandemia. *Rev Esp Patol* 2020;53:182–7. Dirección electrónica: anapat.hrc@salud.madrid.org.
- [27] Luo W, Yu H, Gou J, Li X, Sun Y, Li J, et al. Clinical pathology of critical patient with novel coronavirus pneumonia (COVID-19). Preprints 2020:2020020407.
- [28] Tian S, Hu W, Niu L, Liu H, Xu H, Xiao S-Y. Pulmonary pathology of early-phase 2019 novel coronavirus (COVID-19) pneumonia in two patients with lung cancer. *J Thorac Oncol* 2020;15:700–4.

- [29] Kuang D, Xu SP, Hu Y, Liu C, Duan YQ, Wang GP. [The pathological changes and related studies of novel coronavirus infected surgical specimen]. *Zhonghua bing li xue za zhi = Chinese J Pathol* 2020;49:E008.
- [30] Pernazza A, Mancini M, Rullo E, Bassi M, De Giacomo T, Rocca CD, et al. Early histologic findings of pulmonary SARS-CoV-2 infection detected in a surgical specimen [published online ahead of print, 2020 Apr 30] *Virchows Arch*. 2020:1–6. <https://doi.org/10.1007/s00428-020-02829-1>.
- [31] Barton LM, Duval EJ, Stroberg E, Ghosh S, Mukhopadhyay S. COVID-19 autopsies, Oklahoma, USA. *Am J Clin Pathol* 2020;153:725–33.
- [32] Tian S, Xiong Y, Liu H, Niu L, Guo J, Liao M, et al. Pathological study of the 2019 novel coronavirus disease (COVID-19) through postmortem core biopsies. *Mod Pathol* 2020;33:1007–14.
- [33] Fox SE, Akmatbekov A, Harbert JL, Li G, Quincy Brown J, Vander Heide RS. Pulmonary and cardiac pathology in African American patients with COVID-19: an autopsy series from New Orleans. *Lancet Respiratory Med* 2020 Jul;8:681–6.
- [34] Zhang H, Zhou P, Wei Y, Yue H, Wang Y, Hu M, et al. Histopathologic changes and SARS-CoV-2 immunostaining in the lung of a patient with COVID-19. *Ann Intern Med* 2020;172:629–32.
- [35] Yao XH, Li TY, He ZC, Ping YF, Liu HW, et al. [A pathological report of three COVID-19 cases by minimal invasive autopsies]. *Zhonghua Bing li xue za zhi = Chinese J Pathol* 2020 May;49:411–7.
- [36] Li G, Fox SE, Summa B, Wenk C, Akmatbekov A, Harbert JL, et al. Multiscale 3-dimensional pathology findings of COVID-19 diseased lung using high-resolution cleared tissue microscopy. *bioRxiv* 2020 Apr 11.
- [37] Su H, Yang M, Wan C, Yi L-X, Tang F, Zhu H-Y, et al. Renal histopathological analysis of 26 postmortem findings of patients with COVID-19 in China. *Kidney Int* 2020;98:219–27.
- [38] Rossi GM, Delsante M, Pilato FP, Gnetti L, Gabrielli L, Rossini G, et al. Kidney biopsy findings in a critically ill COVID-19 patient with dialysis-dependent acute kidney injury: a case against “SARS-CoV-2 Nephropathy”. *Kidney International Reports* 2020 Jul 1;5.
- [39] Peleg Y, Kudose S, D’Agati V, Siddall E, Ahmad S, Nickolas T, et al. Acute kidney injury due to collapsing glomerulopathy following COVID-19 infection. *Kidney Inter Reports* 2020;5:940–5.
- [40] Wichmann D, Sperhake JP, Lütgehetmann M, Steurer S, Edler C, Heinemann A, et al. Autopsy findings and venous thromboembolism in patients with COVID-19: a prospective cohort study. *Ann Intern Med* 2020;173:268–77.
- [41] Hosier H, Farhadian S, Morotti R, Deshmukh U, Lu-Culligan A, Campbell K, et al. SARS-CoV-2 infection of the placenta. *J Clin Invest* 2020.
- [42] Shanes ED, Mithal LB, Otero S, Azad HA, Miller ES, Goldstein JA. Placental pathology in COVID-19. *Am J Clin Pathol* 2020;154:23–32.
- [43] Dolhnikoff M, Duarte-Neto AN, de Almeida Monteiro RA, da Silva LFF, de Oliveira EP, Saldiva PHN, et al. Pathological evidence of pulmonary thrombotic phenomena in severe COVID-19. *J Thromb Haemostasis* 2020;18:1517–9.
- [44] Varga Z, Flammer AJ, Steiger P, Haberecker M, Andermatt R, Zinkernagel AS, et al. Endothelial cell infection and endotheliitis in COVID-19. *Lancet* 2020;395:1417–8.
- [45] Magro C, Mulvey JJ, Berlin D, Nuovo G, Salvatore S, Harp J, et al. Complement associated microvascular injury and thrombosis in the pathogenesis of severe COVID-19 infection: a report of five cases. *Transl Res* 2020;220:1–13.
- [46] Li H, Liu L, Zhang D, Xu J, Dai H, Tang N, et al. SARS-CoV-2 and viral sepsis: observations and hypotheses. *Lancet* 2020;395:1517–20.
- [47] Barbareschi M, Facchetti F, Frassetto F, Sapino A. What are the priorities of pathologists’ activities during COVID-19 emergency? *Pathologica* 2020:1–2.
- [48] Barth RF, Xu X, Buja LM. A call to action: the need for autopsies to determine the full extent of organ involvement associated with COVID-19. *Chest* 2020;158:43–4.
- [49] Paniz-Mondolfi A, Bryce C, Grimes Z, Gordon RE, Reidy J, Lednický J, et al. Central nervous system involvement by severe acute respiratory syndrome coronavirus-2 (SARS-CoV-2). *J Med Virol* 2020;92:699–702.
- [50] Grimes Z, Bryce C, Sordillo E, Gordon R, Reidy J, Paniz-Mondolfi AE, et al. Fatal pulmonary thromboembolism in SARS-CoV-2-infection. *Cardiovasc Pathol* 2020;48:107227.
- [51] Dhama K, Khan S, Tiwari R, Sircar S, Bhat S, Malik YS, et al. Coronavirus disease 2019-COVID-19. *Clin Microbiol Rev* 2020;33:e00028-20.