DOI: 10.1002/rcr2.830

CASE REPORT

A case of epithelioid cell granulomas arising at the margin of lung resection, with high accumulation on 18F-fluorodeoxyglucosepositron emission tomography

Shinnosuke Yokotsuka¹ | Shugo Uematsu² | Momoka Okada² | Shinnosuke Takamiya² | Shinichi Ohashi² | Yoko Tanaka² | Kosuke Suzuki² | Akihiko Kitami² | Tetsuo Nemoto³

¹Department of Medicine, Showa University School of Medicine, Tokyo, Japan

²Respiratory Disease Center, Showa University Northern Yokohama Hospital, Yokohama, Japan

³Pathology and Laboratory Medicine, Showa University Northern Yokohama Hospital, Yokohama, Japan

Correspondence

Shugo Uematsu, Respiratory Disease Center, Showa University Northern Yokohama Hospital, 35-1 Chigasakichuo, Tsuzuki-ku, Yokohama, Kanagawa 224-8503, Japan. Email: suematsu@med.showa-u.ac.jp

Associate Editor: Coenraad Koegelenberg

Abstract

It is important to distinguish tumour recurrence from other conditions that could show high accumulation on 18F-fluorodeoxyglucose-positron emission tomography (FDG-PET). We describe the case of a 78-year-old woman who underwent partial resection of the left lower lung lobe for carcinoid treatment 20 years previously. Five years earlier, chest radiography revealed an abnormal shadow, and chest computed tomography (CT) showed partial atelectasis in the left S8. Periodical CT showed that the atelectasis had developed into a mass. The patient was referred to our hospital. A mass of 45 mm diameter was detected on CT and it had a maximum standardized uptake value of 8.91 on FDG-PET. We suspected recurrence and performed surgery. Pathological examination revealed epithelioid cell granuloma (maximum diameter, 25 mm) with necrosis. Tissue culture showed no evidence of *Mycobacterium tuberculosis*. However, serum anti-MAC antibody level was elevated, suggesting epithelioid cell granuloma caused by non-tuberculous Mycobacterium infection.

K E Y W O R D S

granuloma, high FDG-PET accumulation, margin of lung resection, Mycobacterium tuberculosis, recurrence

INTRODUCTION

Malignant tumour recurrence should be suspected when a mass arising at the dissection margin of lung resection for a malignant tumour shows high accumulation on 18F-fluorodeoxyglucosepositron emission tomography (FDG-PET). However, it is critical to acknowledge that several other diseases, besides malignancy, present with high accumulation on FDG-PET.¹ We experienced a case where epithelioid cell granulomas that were identified as areas with hyper-accumulation on FDG-PET were detected near the resection margin of pulmonary carcinoids.

CASE REPORT

We describe a 78-year-old woman who underwent partial resection of the left lower lobe due to lung carcinoid

20 years previously. Details of the surgery were unavailable. Five years before the time of this report, when she underwent an annual medical check-up, an abnormal shadow was noted in the left lower lung on chest radiography. A chest computed tomography (CT) scan revealed partial atelectasis in the left S8. Two years later, CT showed similar findings (Figure 1A). CT was repeated 2 years subsequently and it showed no obvious changes (Figure 1B). However, CT performed 1 month before the patient presented to our hospital revealed that the atelectasis had developed into a mass, suggesting malignancy. Thus, she was referred to our hospital for further investigation and treatment. In our institution, a CT scan showed a $45 \times 37 \times 32$ mm mass with fine calcification in the left S8 (Figure 1C). Contrast-enhanced CT showed enhancement around the mass (Figure 1D). There were no suspicious findings of malignancy or infection in other lung fields or other organs. The patient had no

This is an open access article under the terms of the Creative Commons Attribution License, which permits use, distribution and reproduction in any medium, provided the original work is properly cited.

© 2021 The Authors. Respirology Case Reports published by John Wiley & Sons Australia, Ltd on behalf of The Asian Pacific Society of Respirology.

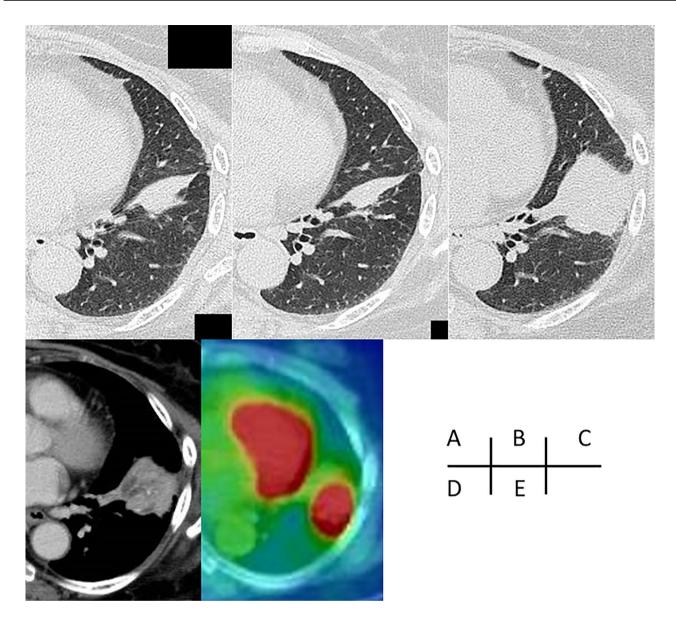

FIGURE 1 Temporal changes to the mass on chest computed tomography (CT) (A, 3 years previously; B, 1 year previously; C, preoperative image). Preoperative CT shows a mass, $45 \times 37 \times 32$ mm, and contrast effects are seen on the margins of the mass (C, D). The mass shows a maximum standardized uptake value of 8.91 on 18F-fluorodeoxyglucose-positron emission tomography (E)

subjective symptoms or previous episodes of pneumonia or other infections. White blood cell count and C-reactive protein level were within normal limits, and the levels of tumour markers for lung cancer (carcinoembryonic antigen, cytokeratin 19 fragment and pro-gastrin-releasing peptide) were also within normal limits. Bronchoscopy was unable to visualize the mass due to B8 obstruction. FDG-PET/CT showed accumulation consistent with the mass, with a maximum standardized uptake value (SUVmax) of 8.91 (Figure 1E). Based on these results, we performed surgery to confirm pulmonary malignant tumour, including the recurrence of carcinoid, although it had been a long time since carcinoid resection was performed. After intraoperative diagnosis through fine-needle biopsy, the mass was suspected to be epithelioid cell granuloma; thus, the S8 segment was resected. Pathological examination revealed a large mass of 25 mm diameter and a 10-mm suture granuloma centred on the suture (Figure 2A). Histologically, the mass was an epithelioid cell granuloma with necrosis (Figure 2B,C). No fungi were detected by periodic acid-Schiff or Grocott's methenamine-silver staining. Although no organism was identified by acid-fast staining of tissue sections and no acid-fast bacillus was cultured, it was suspected that the granuloma formation was due to an atypical acid-fast bacillus infection because of a high serum anti-MAC antibody level. The suture granuloma, with a braided non-absorbent suture at its core, was formed by minimal inflammatory cell infiltration, without an abscess (Figure 2D). The epithelioid cell and suture granulomas were discontinuous.

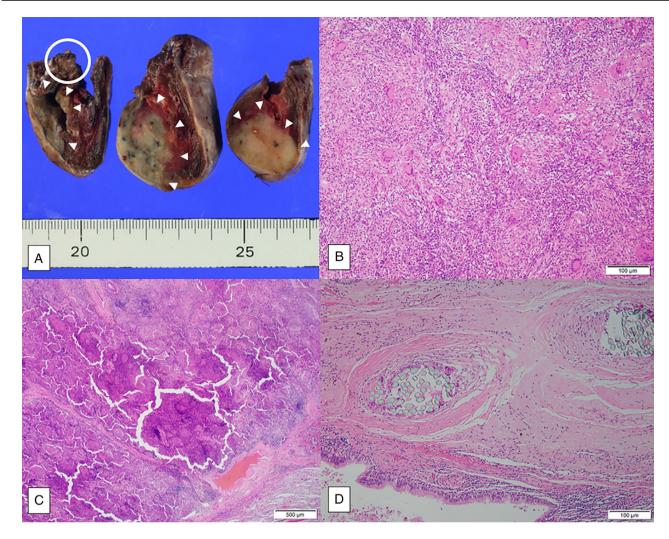

FIGURE 2 Gross findings indicate a 25×18 mm mass (arrowhead) and sutures (white circle). These two lesions are discontinuous (A). Histological examination shows that the mass was formed by epithelioid cell granulomas, which are composed of multinucleated giant cells, and foamy histiocytic infiltration (B), and necrosis can also be detected (C). The suture formed a 10-mm suture granuloma (D)

DISCUSSION

Besides malignant tumours, some clinical conditions can show high FDG-PET accumulation. These include sarcoidosis, rheumatoid nodules, chronic granulomatous disease, tuberculosis and opportunistic infections.¹ The average SUVmax of non-tuberculous mycobacteriosis suspected to be caused by a primary pulmonary malignant tumour was 4.9.² However, some cases of higher accumulation have been reported, and it is difficult to differentiate malignant tumours from benign lesions using FDG-PET/CT.¹

When a mass appears at the margin of a lung tumour resection, it is especially crucial to distinguish tumour recurrence from changes associated with the surgery. In recent years, granuloma formation at the stump of lung resection that was performed via stapling has been reported.^{3,4} Differences in the shape of shadows arising from the staple line³ and evaluation using diffusion-weighted magnetic resonance imaging $(DWI)^4$ have been considered helpful for differentiating tumour recurrence from surgery-related

granulomas. DWI may be useful for differentiating masses arising from margins of resection when stapling was not performed, as in this case.

There are only a few reports on the occurrence of suture granuloma after lung resection. It is assumed that the surgeon carefully selects the suturing material and the lung tissue is not prone to excessive foreign body reaction to the suture material. However, in a previous case, abscess formation was clinically significant, suggesting suture infection, excessive foreign body reaction and infection through the bronchi connected to the surgical site.⁵ Conventionally, it is assumed that stapling would cause less foreign body reaction than suturing. However, it was suggested that foreign body reaction to staple material, anatomical tissue changes caused by stapling and impairment of ventilation and blood flow might cause granuloma formation.³ In this case, the suture granuloma was discontinuous with the epithelioid cell granuloma; thus, we assumed that the anatomical changes and the impairment of ventilation and blood

flow might have solely influenced the formation of the epithelioid cell granulomas.

In this case, we initially suspected pulmonary carcinoid recurrence. Therefore, we did not perform preoperative diagnosis using fine-needle biopsy because of the risk of haemorrhage. It was reasonable to perform intraoperative diagnosis because of the lower risk of uncontrolled bleeding. Because high accumulation on FDG-PET might be confused with the presence of a malignant tumour, we believe this case has educational value.

ACKNOWLEDGMENT

We would like to thank Editage (www.editage.com) for English Language editing.

CONFLICT OF INTEREST

None declared.

AUTHOR CONTRIBUTION

Shinnosuke Yokotsuka wrote the draft and Shugo Uematsu revised the manuscript. Momoka Okada, Shinnosuke Takamiya, Shinichi Ohashi, Yoko Tanaka, Kosuke Suzuki, Akihiko Kitami and Tetsuo Nemoto contributed substantially to critical review, and Tetsuo Nemoto contributed to the pathological diagnosis. All authors reviewed and approved the final version of the manuscript.

ETHICS STATEMENT

Appropriate written informed consent was obtained for publication of this case report and accompanying images.

ORCID

Shugo Uematsu Dhttps://orcid.org/0000-0002-3713-6986

REFERENCES

- Rahman WT, Wale DJ, Viglianti BL, Townsend DM, Manganaro MS, Gross MD, et al. The impact of infection and inflammation in oncologic (18)F-FDG PET/CT imaging. Biomed Pharmacother. 2019;117:109168.
- Hong SJ, Kim TJ, Lee JH, Park JS. Nontuberculous mycobacterial pulmonary disease mimicking lung cancer: clinicoradiologic features and diagnostic implications. Medicine (Baltimore). 2016;95(26):e3978.
- Mizukami Y, Takahashi Y, Adachi H. Pulmonary staple-stump granuloma after segmentectomy: two case reports and comparison with cases of stump recurrence. Am J Case Rep. 2019;20:1049–56.
- Usuda K, Iwai S, Yamagata A, Iijima Y, Motono N, Matoba M, et al. Differentiation between suture recurrence and suture granuloma after pulmonary resection for lung cancer by diffusion-weighted magnetic resonance imaging or FDG-PET/CT. Transl Oncol. 2021;14(2):100992.
- Nonaka M, Arai T, Inagaki K, Morita T, Yano M, Miyazawa H. Intra-pulmonary suture abscess with hemoptysis after partial resection – concerning to the pathogenesis of the suture abscess. Nihon Kyobu Geka Gakkai Zasshi. 1991;39(11):2088–91. (in Japanese).

How to cite this article: Yokotsuka S, Uematsu S, Okada M, Takamiya S, Ohashi S, Tanaka Y, et al. A case of epithelioid cell granulomas arising at the margin of lung resection, with high accumulation on 18F-fluorodeoxyglucose-positron emission tomography. Respirology Case Reports. 2021;9:e0830. https://doi.org/10.1002/rcr2.830