

# Defining acute Essex-Lopresti injuries is problematic and variable: a systematic review

## B Kooistra<sup>1</sup>, M van den Bekerom<sup>2</sup>, S Priester-Vink<sup>2</sup> and R Barco<sup>3</sup> on behalf of the ESSKA Elbow and Forearm Committee

<sup>1</sup>Department of Orthopaedic Surgery, Medische Kliniek Velsen, Velsen-Noord, the Netherlands <sup>2</sup>Department of Orthopaedic Surgery, Onze Lieve Vrouwe Gasthuis, Amsterdam, the Netherlands <sup>3</sup>Department of Orthopaedic Surgery, La Paz University Hospital, Madrid, Spain

- *Purpose:* The aim of this study was to systematically review clinical studies on the employed definitions of longitudinal forearm instabilities referred to as Essex-Lopresti (EL) injuries, interosseous membrane (IOM) injuries or longitudinal radioulnar dissociation.
- *Methods:* A systematic literature search was performed in MEDLINE, Embase, CINAHL, Web of Science and Cochrane databases, adhering to PRISMA guidelines. All data on diagnosis and treatment were collected.
- *Results:* In total, 47 clinical studies involving 266 patients were included. Thirty-nine of 47 studies did not mention an IOM lesion as part of the EL injury. The amount of preoperative positive ulnar variance varied from >1 to >12 mm. Nine studies used some form of dynamic pre-operative or intraoperative test of longitudinal radioulnar instability.
- *Conclusions:* There is no accepted definition of EL injury in the literature. In order to prevent underdetection of acute EL injury, a radial head fracture in a patient with wrist and/or forearm pain should raise awareness of the possibility of an EL injury. In this case, comparative radiographic studies and some form of dynamic assessment of longitudinal radioulnar stability should be performed.

Correspondence should be addressed to B Kooistra **Email** b.w.kooistra@mkvelsen.nl

#### Keywords

- ▶ forearm instability
- Essex-Lopresti
- longitudinal radioulnar dissociation

EFORT Open Reviews (2022) **7**, 727–733

#### Introduction

Forearm joint stability is thought to be conferred by three constraints (1): the proximal radioulnar joint (PRUJ), the interosseous membrane (IOM) and the distal radioulnar joint (DRUJ). With the forearm thus considered as a single anatomical, articulating unit, a traumatic longitudinal instability of this 'joint' was first described by Peter Essex-Lopresti in 1951 (2). It is caused by a usually high-energy, longitudinal compression vector that dissipates through the three joints of the forearm, resulting in a complex of lesions that probably starts with a transverse rupture of the central band of the IOM (3). While the IOM is a group of multiple ligaments including the accessory band, distal oblique bundle, proximal oblique cord and the dorsal oblique accessory cord, the central band is considered to be the part which most strongly resists longitudinal and transverse radioulnar forces (4).

According to Soubeyrand's locker-based classification, lesions of two of the three forearm constraints (PRUJ, IOM and DRUJ) lead to a transverse radioulnar instability, with resultant loss of forearm rotations if both lesions are not addressed properly (5). Examples of such lesions include Galeazzi's fracture (distal radial shaft fracture with DRUJ dislocation), Monteggia's fracture (proximal ulnar fracture with PRUJ and radiocapitellar joint dislocation) and crisscross injuries (concomitant PRUJ dislocation and DRUJ dislocation with intact forearm bones and intact IOM) (6). However, longitudinal forearm instability only results when there is a lesion of all three constraints.

Unfortunately, missing the initial diagnosis in the latter situation can lead to a chronic, progressive, proximal radial migration and DRUJ dislocation that is hard to treat while harboring substantial functional deficits (7, 8). Therefore, exactly defining Essex-Lopresti (EL) injury is very important, especially in the acute setting. However, while EL injury has been given considerable attention in the recent orthopedic literature (9), diagnostic criteria do not seem to be used uniformly throughout the literature, probably due to its rarity in clinical practice.

We aimed to systematically review clinical studies on the employed definitions of longitudinal forearm instabilities referred to as EL injuries, IOM injuries or longitudinal radioulnar dissociation (LRUD). Additionally, we aimed to establish if the definition used affected reported outcome 1 year after surgical treatment. For uniformity in



**7**:10

the present paper, we will refer to the abovementioned forearm injuries as EL injuries.

#### Methods

The review process was conducted according to the Preferred Reporting Items for Systematic Reviews and Meta-Analyses (PRISMA) guidelines (10). The review was not registered.

#### Study selection

Studies eligible for this systematic review examined acute (<4 weeks old) and chronic (>4 weeks old) (11) longitudinal instabilities of the forearm. Inclusion criteria were (1) original studies involving clinical patients, (2) studies reporting on EL injury, LRUD or IOM injury resulting in longitudinal instability, (3) studies reporting on some form of diagnostic or treatment modality and (4) studies published in English, Dutch, French, Spanish or German language. Biomechanical studies, consensus statements and surveys were excluded. For clarity, only cases with proximal longitudinal forearm instability, that is, with proximal 1/3 radial shaft bony pathology as part of the cause of the instability, were included. Importantly, patients with only transverse radioulnar instability, such as Galeazzi fractures, Monteggia fractures and crisscross lesions, were excluded. Also, patients with multiple traumatic lesions of the forearm other than osteoligamentous structures, such as tendon injuries, were excluded.

#### Search strategy

A systematic literature search was performed with the help of a medical librarian (SPV) in PubMed, Embase/ Ovid, Cochrane Database of Systematic Reviews/Wiley, Cochrane Central Register of Controlled Trials/Wiley, CINAHL/Ebsco and Web of Science/Clarivate Analytics, using the search terms mentioned in Supplementary Appendix 1 (see section on supplementary materials given at the end of this article), from inception until October 1, 2020. The search was rerun/updated on January 4, 2022. The updated search strategy was consistent with the original search. The obtained titles and abstracts were independently screened by two reviewers (BK and MB). The full-text papers were examined by three authors (BK, MB and RB), and in case of disagreement, a final decision on inclusion was made by discussion. Additionally, the bibliographies of all potentially eligible full-text articles, including those of review papers, were hand-searched.

#### Study quality assessment for clinical studies

For clinical studies reporting on patient outcomes, the risk of bias was evaluated using the modified Coleman

methodology score (12), which is a 15-item questionnaire with scores ranging from 0 to 100. Scores of 85–100 are considered excellent, 70–84 good, 55–69 fair and less than 55 poor. It was designed for quality assessment of surgical studies.

#### Data collection

Data concerning study design, authors' definition of EL injury, time since injury, baseline patient details, treatment type and treatment outcomes were collected in a predefined database by three authors (BK, MB and RB). In case of missing data, the authors were contacted.

Reported EL injury definitions were subdivided based on anatomy, preoperative clinical tests, preoperative radiographic characteristics, intraoperative tests (e.g. the joystick test) (13) and nomenclature (e.g. 'EL injury' or 'LRUD'). We recorded employed treatments for all studies. We noted reported outcomes of studies with a minimum of 1 year of follow-up.

#### Outcome measures

All outcome measures reported in the studies were extracted and assessed. Additionally, complications, reoperations and radiological outcomes (specifically, ulnar variance, when possible) were noted.

#### Results

#### Description of included articles

Our initial search revealed 47 eligible articles (6, 7, 11, 14, 15, 16, 17, 18, 19, 20, 21, 22, 23, 24, 25, 26, 27, 28, 29, 30, 31, 32, 33, 34, 35, 36, 37, 38, 39, 40, 41, 42, 43, 44, 45, 46, 47, 48, 49, 50, 51, 52, 53, 54, 55) (Fig. 1), of which 27 were case reports and 20 were case series. Twenty-three studies involved acute patients.

#### Quality of studies

The methodological quality of included studies was generally poor. In fact, the Coleman score was less than 55 for all studies. Studies that had been published in the last 10 years had higher mean Coleman scores when compared to older studies (25.9 and 15.8, respectively).

#### Description of included patients

We included 266 patients with a mean age of 40 years. A total of 89 patients were female and 103 cases were acute cases (<4 weeks old). Overall, the mean time from injury to the first operative treatment of EL injury was 57 weeks.

#### Definitions

The most frequently stated definition was EL injury without further elaboration (n = 24 studies, Table 1). Notably, 39 of

TRAUMA

**7**:10

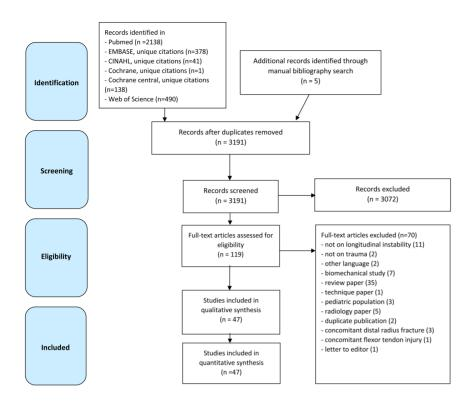

47 studies did not mention an IOM lesion as part of the EL injury.

The most commonly stated clinical criterion for both acute and chronic EL injury was wrist pain in the presence of a radial head fracture (Table 2).

Table 1	Nomenclature and definitions of EL injury used in the
literature	•

	Acute studies (n)	Chronic studies (n)	Total studies (n)
Essex-Lopresti injury without further elaboration	15	9	24
Essex-Lopresti injury Radial head fracture IOM rupture	3	6	9
DRUJ dislocation/dissociation/lesion Essex-Lopresti injury Radial head fracture DRUJ dislocation/dissociation/	1	3	4
lesion Essex-Lopresti injury Radial head fracture Proximal migration of radial shaft Optional DPUH dislocation	1	0	1
Optional: DRUJ dislocation Essex-Lopresti injury Radial head fracture IOM rupture Radial shortening >1 mm compared to contralateral	1	0	1
Longitudinal radio ulnar dissociation	2	2	4
Longitudinal forearm instability	1	0	1
Interosseous membrane injury	0	1	1
Proximal translation of the radius	0	1	1
No nomenclature used	2	0	2

Figure 1 PRISMA chart of study selection process.

The most commonly used radiographic preoperative criterion for EL injury was a positive ulnar variance of >3 mm, compared to the contralateral side (three studies, Table 3). However, this cutoff was highly variable among studies, if stated at all. Furthermore, ultrasound (US) was used to detect IOM ruptures in eight studies.

A dynamic assessment was used in eight studies (Table 3): one study used the axial stress test using US, three studies used the intraoperative joystick test and seven studies used the intraoperative radius pull test.

#### Treatment types

Reported operative treatments are summarized in Table 4. Studies on acute patients most often reported radial head osteosynthesis/replacement and DRUJ pinning, whereas studies on chronic patients most often reported radial head arthroplasty, IOM reconstruction and ulnar shortening osteotomy.

#### Treatment outcomes

Due to the high heterogenicity of patients and combinations of treatments, we were unable to summarize outcomes for specific patient subgroups.

#### Discussion

The objective of the current review was to assess the heterogenicity of definitions of EL lesions and to evaluate

 Table 2
 Clinical criteria for EL injury used in the literature in patients with a known radial head fracture.

	Acute studies (n)	Chronic studies (n)	Total studies (n)
Wrist pain	6	8	14
Restricted forearm rotations	2	3	5
DRUJ instability	4	1	5
Forearm (compressive) pain	1	2	3

if this heterogenicity influences the outcome of treatment. Based on our comprehensive search, there is an absolute lack of agreement on both nomenclature, clinical definitions and radiological definitions of EL injury in the literature.

In our review, more than half of the studies did not mention any definition and 39 of 49 studies did not mention an IOM lesion as part of the injury. This is considered remarkable, because tardy treatment of these injuries leads to substantially worse outcomes compared to early treatment (22, 52, 56). Treatment of acute cases typically involves stabilization of the proximal radius (osteosynthesis or arthroplasty) and of the DRUJ. There is currently insufficient evidence regarding an additive effect of IOM repair/reconstruction in these cases (9).

Due to high variability not only in definitions of EL injury but also in the outcome measures, assessment of whether there was a relation between definition and outcome was unrealistic. Part of the observed high variability in the employed definitions (especially the cutoff value for positive ulnar variance) may be caused by authors reporting on actual observations instead of reporting on upfront-stated definitions. While this confounding factor

 Table 3
 Radiographic preoperative and intraoperative criteria for EL injury used in the literature.

	Acute studies (n)	Chronic studies (n)	Total studies (n)
Preoperative			
Radiographic positive ulnar variance			
>1 mm	1	0	1
>2 mm	2	0	2
>3 mm	1	2	3
>4mm	0	2	2
>6 mm	1	1	2
>10 mm	0	2	2
>12 mm	0	1	1
Ultrasound			
IOM rupture	1	3	4
Axial stress test	1	0	1
Muscle hernia sign	3	0	3
MRI			
IOM edema/rupture	2	0	2
DRUJ abnormalities*	1	1	2
Muscle hernia sign	1	0	1
Intraoperative			
Radius pull test	5	2	7
Joystick test	3	0	3

\*Abnormalities: edema, triangular fibrocartilage complex (TFCC) rupture, incongruity.

Table 4 Treat	tment types used	throughout the	e included studies.
---------------	------------------	----------------	---------------------

	Acute studies (n)	Chronic studies (n)	Total studies (n)
Elbow procedures			
Radial head osteosynthesis	11	3	14
Radial head arthroplasty	10	12	22
Forearm procedures			
IOM repair (tightrope)	3	2	5
IOM reconstruction (graft)	1	8	9
Wrist procedures			
DRUJ pinning	8	2	10
DRUJ reconstruction	2	3	5
Ulnar shortening osteotomy	4	14	18

may be a limitation of our review, it even more delineates a lack of consensus and possibly a lack of understanding on (early) clinical diagnosis of EL injury.

For the latter, more knowledge on distinguishing clinical features of EL injury is paramount, especially in the acute phase. In those studies reporting on clinical features (less than half of the studies), most patients had some form of forearm or DRUJ-derived pain on clinical examination, and these signs merit further investigations. In the setting of a proximal radial fracture, Fontana *et al.* used the C-Fingers comparative test for diagnosing IOM rupture and the tilt test for diagnosing DRUJ instability (56). To more specifically appreciate the value of these signs, we would recommend future authors to report the clinical features of their EL injury patients in detail.

In case of clinical suspicion, longitudinal instability may be detected by observing radial shortening on elbow radiographs (contact between radial neck and capitellum) and comparative wrist radiographs (positive ulnar variance) and DRUJ incongruency on wrist radiographs. As is evident from our review, a cutoff value for the amount of ulnar shortening at the level of the wrist is unknown and is further obscured by the variability of ulnar variance among patients. Therefore, we recommend (i) to take bilateral wrist radiographs and (ii) to also specifically look for DRUJ widening. Still, in the acute setting, there may be no radiographic signs of radioulnar incongruency, while in fact longitudinal radioulnar instability is present.

Static instability can indirectly be assessed on MRI. The pitfall is that IOM and/or DRUJ injury may be mistaken for longitudinal radioulnar instability. For example, Hausman *et al.* found partial IOM lesions in 9 of 14 patients with Mason 1 radial head fractures, with good results after early mobilization (57). So, not all additional injuries as diagnosed on MRI do need surgical treatment. However, Grassman *et al.* have suggested that rupture of the IOM merits K-wire DRUJ stabilization in addition to

**7**:10

radial head fracture treatment, even if there is no radial shortening radiographically. They reported good results using this protocol (58). Still, it is formally unknown if these patients really had a dynamic longitudinal instability and, so, if some of these patients could be at risk of being overtreated.

A more dynamic way to detect longitudinal instability is US. As infrequently reported as MRI by different authors, US is mostly used to detect IOM tears, similar to MRI. However, Fontana *et al.* reported the use of a US axial stress test to assess for dynamic instability in case of the absence of static radial proximal migration (56). As MRI detects injury and US detects instability, we would opt for studying the diagnostic value of both MRI and dynamic US (axial stress test) in patients with radial head fractures and wrist pain.

The gold standard for longitudinal radioulnar instability is an intraoperative radius pull test, even though the defined cutoff value of radial shortening ( $\geq$ 3 mm, during a 20 lb longitudinal pull) is based solely on a cadaveric study (59).

Quite surprisingly, although regarded as a golden standard, the test was only reported in 5 of 19 studies on acute cases. The radius joystick test was only used in three papers, while reported to have a high diagnostic accuracy (13). Although the term LRUD suggests that they key issue is longitudinal instability, the joystick test mainly assesses transversal instability. Yet, it could be a more sensitive test (3).

The variability in treatment strategies was even higher in studies reporting on chronic cases, while more recent studies tended to employ IOM reconstructions and some form of DRUJ reduction in addition to the radial head treatment. Unfortunately, with the multitude of clinical definitions and the quite inconsistent reporting of outcome measures (Supplementary Appendix 2), we were unable to make any comparisons between treatments. For future studies, we recommend reporting at least on range of motion of the elbow, forearm and wrist, and patient's satisfaction.

In conclusion, there is no clear and accepted definition of EL injury in the literature. In order to prevent underdetection of acute EL injury, a radial head fracture in a patient with wrist and/or forearm pain should raise awareness of the possibility of an EL injury. Comparative radiographic studies and some form of dynamic assessment of longitudinal radioulnar stability should be performed to complete the assessment and avoid late diagnosis and treatment.

#### Supplementary materials

#### **ICMJE Conflict of Interest Statement**

The authors declare that there is no conflict of interest that could be perceived as prejudicing the impartiality of the research reported.

#### **Funding Statement**

This work did not receive any specific grant from any funding agency in the public, commercial or not-for-profit sector.

#### References

**1. Soubeyrand M, Lafont C, De George R & Dumontier C**. Pathologie traumatique de la membrane interosseuse de l'avantbras. *Chirurgie de la Main* 2007 **26** 255–277. (https://doi.org/10.1016/j.main.2007.09.004)

2. Essex-Lopresti P. Fractures of the radial head with distal radio-ulnar dislocation; report of two cases. *Journal of Bone and Joint Surgery: British Volume* 1951 **33B** 244–247.

3. Wegmann K, Engel K, Burkhart KJ, Ebinger M, Holz R, Brüggemann GP & Müller LP. Sequence of the Essex-Lopresti lesion – a high-speed video documentation and kinematic analysis. *Acta Orthopaedica* 2014 **85** 177–180. (https://doi.org/10.3109/1 7453674.2014.887952)

4. Meglic U, Szakacs N, Menozzi M, Barco R, Alentorn-Geli E & Colozza A. Role of the interosseous membrane in post-traumatic forearm instability: instructional review. International Orthopaedics 2021 45 2619–2633. (https://doi.org/10.1007/s00264-021-05149-4)

**5.** Soubeyrand M, Wassermann V, Hirsch C, Oberlin C, Gagey O & Dumontier C. The middle radioulnar joint and triarticular forearm complex. *Journal of Hand Surgery, European Volume* 2011 **36** 447–454. (https://doi.org/10.1177/1753193410396976)

6. Leung YF, Ip SP, Ip WY, Kam WL & Wai YL. The crisscross injury mechanism in forearm injuries. Archives of Orthopaedic and Trauma Surgery 2005 125 298–303. (https://doi.org/10.1007/s00402-005-0805-7)

7. Jungbluth P, Frangen TM, Arens S, Muhr G & Kälicke T. The undiagnosed Essex-Lopresti injury. *Journal of Bone and Joint Surgery: British Volume* 2006 **88** 1629–1633. (https://doi.org/10.1302/0301-620X.88B12.17780)

**8. Heijink A, Morrey BF, van Riet RP, O'Driscoll SW & Cooney WP**. Delayed treatment of elbow pain and dysfunction following Essex-Lopresti injury with metallic radial head replacement: a case series. *Journal of Shoulder and Elbow Surgery* 2010 **19** 929–936. (https://doi.org/10.1016/j.jse.2010.03.007)

**9. Sheth M, Mitchell S, Bell B & Wu C**. Essex-Lopresti lesions and longitudinal radioulnar instability: a narrative review. *JBJS Reviews* 2022 **10** e21.00212 . (https://doi.org/10.2106/JBJS.RVW.21.00212)

10. Page MJ, McKenzie JE, Bossuyt PM, Boutron I, Hoffmann TC, Mulrow CD, Shamseer L, Tetzlaff JM, Akl EA, Brennan SE, *et al.* The PRISMA 2020 statement: an updated guideline for reporting systematic reviews. *BMJ* 2021 **372** n71. (https://doi. org/10.1136/bmj.n71)

**11. Marcotte AL & Osterman AL**. Longitudinal radioulnar dissociation:identification and treatment of acuteand chronic injuries. *Hand Clinics* 2007 **23** 195–208. (https://doi.org/10.1016/j.hcl.2007.01.005)

**12. Coleman BD, Khan KM, Maffulli N, Cook JL & Wark JD**. Studies of surgical outcome after patellar tendinopathy: clinical significance of methodological deficiencies and guidelines for future studies. Victorian Institute of Sport Tendon Study Group. *Scandinavian Journal of Medicine and Science in Sports* 2000 **10** 2–11. (https://doi.org/10.1034/j.1600-0838.2000.010001002.x)

This is linked to the online version of the paper at https://doi.org/10.1530/EOR-22-0066.

## EFORT OPEN neviews

 Soubeyrand M, Ciais G, Wassermann V, Kalouche I, Biau D, Dumontier C & Gagey O. The intra-operative radius joystick test to diagnose complete disruption of the interosseous membrane. *Journal of Bone and Joint Surgery: British Volume* 2011 93 1389–1394. (https://doi.org/10.1302/0301-620X.93B10.26590)

**14. Daecke W & Martini AK**. Secondary treatment for undetected Essex-Lopresti lesion. *Zeitschrift fur Orthopadie und Ihre Grenzgebiete* 2004 **142** 235–240. (https://doi.org/10.1055/s-2004-823087)

**15. Capuano L, Craig N, Ashcroft GP & Maffulli N**. Distraction lengthening of the radius for radial longitudinal instability after distal radio-ulnar subluxation and excision of the radial head: a case report. *Scandinavian Journal of Plastic and Reconstructive Surgery and Hand Surgery* 2001 **35** 331–335. (https://doi.org/10.1080/028443101750523285)

**16. Doser A, Markmiller M, Strohm PC & Südkamp NP**. Diagnosis and treatment of the Essex-Lopresti lesion. Literature review and four case reports. *Unfallchirurg* 2006 **109** 593–599. (https://doi.org/10.1007/s00113-006-1113-6)

**17. Duckworth AD, Clement ND, Aitken SA, Ring D & McQueen MM**. Essex-Lopresti lesion associated with an impacted radial neck fracture: interest of ulnar shortening in the secondary management of sequelae. *Journal of Shoulder and Elbow Surgery* 2011 **20** e19–e24. (https://doi.org/10.1016/j.jse.2011.02.017)

 Duckworth AD, Watson BS, Will EM, Petrisor BA, Walmsley PJ, Court-Brown CM & McQueen MM. Radial shortening following a fracture of the proximal radius. *Acta Orthopaedica* 2011 82 356–359. (https://doi.org/10.3109/17453674.2011. 574563)

**19. Edwards Jr GS & Jupiter JB**. Radial head fractures with acute distal radioulnar dislocation. Essex-Lopresti revisited. *Clinical Orthopaedics and Related Research* 1988 **234** 61–69.

**20. Erickson BJ, Fillingham YA, Cvetanovich GL, Szatkowski JP & Milburn MW**. A rare case of an Essex–Lopresti injury secondary to a gunshot wound. *Polish Orthopedics and Traumatology* 2014 **79** 97–101.

**21. Gaspar MP, Kane PM, Pflug EM, Jacoby SM, Osterman AL & Culp RW**. Interosseous membrane reconstruction with a suture-button construct for treatment of chronic forearm instability. *Journal of Shoulder and Elbow Surgery* 2016 **25** 1491–1500. (https://doi.org/10.1016/j.jse.2016.04.018)

22. Gaspar MP, Adams JE, Zohn RC, Jacoby SM, Culp RW, Osterman AL & Kane PM. Late reconstruction of the interosseous membrane with bone-patellar tendonbone graft for chronic Essex-Lopresti injuries: outcomes with a mean follow-up of over 10 years. *Journal of Bone and Joint Surgery: American Volume* 2018 **100** 416–427. (https:// doi.org/10.2106/JBJS.17.00820)

**23. Gaspar MP, Kearns KA, Culp RW, Osterman AL & Kane PM**. Single- versus double-bundle suture button reconstruction of the forearm interosseous membrane for the chronic Essex-Lopresti lesion. *European Journal of Orthopaedic Surgery and Traumatology* 2018 **28** 409–413. (https://doi.org/10.1007/s00590-017-2051-4)

**24. Gong HS, Chung MS, Oh JH, Lee YH, Kim SH & Baek GH**. Failure of the interosseous membrane to heal with immobilization, pinning of the distal radioulnar joint, and bipolar radial head replacement in a case of Essex-Lopresti injury: case report. *Journal of Hand Surgery* 2010 **35** 976–980. (https://doi.org/10.1016/j.jhsa.2010.03.004)

**25. Hargadon EJ & Porter ML**. The Essex-Lopresti injury: a variation. *Journal of Hand Surgery* 1988 **13** 450–452. (https://doi.org/10.1016/0266-7681(88)90177-5)

**26. Sloots CE & Frölke JP**. Pijn aan de pols na een radiuskopfractuur door bijkomende scheuring van de membrana interossea (laesie van Essex-Lopresti). (Wrist pain following

**7**:10

radial head fracture caused by a tear in the interosseous membrane (Essex-Lopresti lesion)). *Nederlands Tijdschrift voor Geneeskunde* 2007 **151** 248–252.

**27.** Quebradas MJ, Antuña SA & Barco R. Long-term outcome of surgical reconstruction of the interosseous membrane after chronic Essex-Lopresti injury. *Global Surgical Case Reports* 2020 **2** 2–5.

**28. Ramzi Z, Juanos Cabans J & Jennart H**. Terrible triad of the elbow with an ipsilateral Essex-Lopresti injury: case report. *Journal of Surgical Case Reports* 2020 **2020** rjaa103. (https://doi.org/10.1093/jscr/rjaa103)

**29.** Rodriguez-Martin J, Pretell-Mazzini J & Vidal-Bujanda C. Unusual pattern of Essex-Lopresti injury with negative plain radiographs of the wrist: a case report and literature review. *Hand Surgery* 2010 **15** 41–45. (https://doi.org/10.1142/S0218810410004497)

**30. Rubin TA, Gluck MJ & Hausman MR.** A novel algorithmic approach to chronic forearm longitudinal instability. *Techniques in Hand and Upper Extremity Surgery* 2018 **22** 81–88. (https://doi.org/10.1097/BTH.000000000000195)

**31. Sabo MT & Watts AC**. Reconstructing the interosseous membrane: a technique using synthetic graft and endobuttons. *Techniques in Hand and Upper Extremity Surgery* 2012 **16** 187–193. (https://doi.org/10.1097/BTH.0b013e3182634ce4)

32. Schnetzke M, Porschke F, Hoppe K, Studier-Fischer S, Gruetzner PA & Guehring T. Outcome of early and late diagnosed Essex-Lopresti injury. *Journal of Bone and Joint Surgery: American Volume* 2017 **99** 1043–1050. (https://doi.org/10.2106/JBJ5.16.01203)

**33. Smith NC, Sivakumar BS, Tremblay DM, Bellity JP & Lawson RD**. Interosseous membrane reconstruction utilizing flexor digitorum superficialis autograft. *Techniques in Hand and Upper Extremity Surgery* 2019 **23** 122–127. (https://doi. org/10.1097/BTH.00000000000237)

**34. Szabo RM, Hotchkiss RN & Slater Jr RR**. The use of frozen-allograft radial head replacement for treatment of established symptomatic proximal translation of the radius: preliminary experience in five cases. *Journal of Hand Surgery* 1997 **22** 269–278. (https://doi.org/10.1016/S0363-5023(97)80163-3)

**35. Thomason K, Burkhart KJ, Wegmann K & Müller LP**. The sequelae of a missed Essex-Lopresti lesion. *Strategies in Trauma and Limb Reconstruction* 2013 **8** 57–61. (https://doi.org/10.1007/s11751-013-0153-z)

**36. Venouziou AI, Papatheodorou LK, Weiser RW & Sotereanos DG**. Chronic Essex-Lopresti injuries: an alternative treatment method. *Journal of Shoulder and Elbow Surgery* 2014 **23** 861–866. (https://doi.org/10.1016/j.jse.2014.01.043)

**37. Verhiel SHWL, Özkan S, Langhammer CG & Chen NC**. The serially-operated Essex-Lopresti injury: long-term outcomes in a retrospective cohort. *Journal of Hand and Microsurgery* 2020 **12** 47–55. (https://doi.org/10.1055/s-0039-3401380)

**38. Wallace AL, Walsh WR, Herbert TJ & Sonnabend DH**. Difficulties in the salvage of forearm stability in radio-ulnar dissociation. *Australian and New Zealand Journal of Surgery* 1998 **68** 154–157. (https://doi.org/10.1111/j.1445-2197.1998.tb04731.x)

**39. Wong BL, Rama KB & Kumar A**. Simultaneous dislocation of proximal and distal radio-ulnar joints: a case report. *Journal of Orthopaedic Surgery* 2013 **21** 106–109. (https://doi.org/10.1177/230949901302100127)

**40.** Auyeung J & Broome G. The Essex-Lopresti lesion: a variant with a bony distal radioulnar joint injury. *Journal of Hand Surgery* 2006 **31** 206–207. (https://doi.org/10.1016/j.jhsb.2005.10.009)

41. Bigazzi P, Marenghi L, Biondi M, Zucchini M & Ceruso M. Surgical treatment of chronic Essex-Lopresti lesion: interosseous membrane reconstruction and radial head

prosthesis. *Techniques in Hand and Upper Extremity Surgery* 2017 **21** 2–7. (https://doi.org/10.1097/BTH.00000000000143)

42. Brin YS, Palmanovich E, Bivas A, Sagiv P, Kotz E, Nyska M & Kish BJ. Treating acute Essex-Lopresti injury with the TightRope device: a case study. *Techniques in Hand and Upper Extremity Surgery* 2014 **18** 51–55. (https://doi.org/10.1097/BTH.0000000000000036)

**43. Roberts C, Lee TS, Rooney J, Jovanovic A & Creer R**. Convergent dislocation of the elbow: report of three cases. *Journal of Shoulder and Elbow Surgery* 2008 **17** e9–e13. (https://doi.org/10.1016/j.jse.2007.07.014)

**44. Helmerhorst GT & Ring D**. Subtle Essex-Lopresti lesions: report of 2 cases. *Journal of Hand Surgery* 2009 **34** 436–438. (https://doi.org/10.1016/j.jhsa.2008.10.031)

**45. Hutchinson S, Faber KJ & Gan BS**. The Essex-Lopresti injury: more than just a pain in the wrist. *Canadian Journal of Plastic Surgery* 2006 **14** 215–218. (https://doi.org/10.1177/229255030601400410)

**46. Jones CM & Beredjiklian PK**. Radial head arthroplasty understuffing in the setting of longitudinal radioulnar dissociation: a case report. *JBJS Case Connector* 2016 **6** e81. (https://doi.org/10.2106/JBJS.CC.15.00258)

**47. Kazuki K, Miyamoto T & Ohzono K.** A case of traumatic divergent fracturedislocation of the elbow combined with Essex-Lopresti lesion in an adult. *Journal of Shoulder and Elbow Surgery* 2005 **14** 224–226. (https://doi.org/10.1016/j.jse.2004.06.004)

**48. Meals CG, Forthman CL & Segalman KA**. Suture-button reconstruction of the interosseous membrane. *Journal of Wrist Surgery* 2016 **5** 179–183. (https://doi.org/10.1055/s-0036-1584547)

**49. Miller AJ, Naik TU, Seigerman DA & Ilyas AM**. Anatomic interosseus membrane reconstruction utilizing the biceps button and screw tenodesis for Essex-Lopresti injuries. *Techniques in Hand and Upper Extremity Surgery* 2016 **20** 6–13. (https://doi.org/10.1097/BTH.000000000000107)

**50. Oberlin C, Belkheyar Z, Soubeyrand M, Welby F & Degeorges R**. Semitendinosus ligamentoplasty of the forearm interosseous membrane in a case of Essex-Lopresti syndrome. *European Journal of Orthopaedic Surgery and Traumatology* 2006 **16** 164–168. (https://doi.org/10.1007/s00590-005-0047-y) **51.** Adams JE, Culp RW & Osterman AL. Interosseous membrane reconstruction for the Essex-Lopresti injury. *Journal of Hand Surgery* 2010 **35** 129–136. (https://doi.org/10.1016/j.jhsa.2009.10.007)

**52.** Barret H, Favard L, Mansat P, Winter M, Clavert P, Sirveaux F, Chammas M & Coulet B. Results of radial head prostheses implanted during Essex-Lopresti syndrome in multicentric study. *International Orthopaedics* 2021 **45** 1549–1557. (https://doi. org/10.1007/s00264-021-04987-6)

**53. Charlotte G, Honecker S, Xavier F, Facca S, Lazarus P & Liverneaux P**. Acute Essex-Lopresti syndrome: about a case of brachioradialis tendon transfer. *Journal of Wrist Surgery* 2022 **11** 76–80. (https://doi.org/10.1055/s-0041-1729759)

**54. Salazar LM, Ghali A, Gutierrez-Naranjo JM, Hand TL & Dutta AK**. An unusual terrible triad variant associated with an Essex-Lopresti injury. *Case Reports in Orthopedics* 2021 **2021** 8522303. (https://doi.org/10.1155/2021/8522303)

**55.** Shinohara I, Takahara S, Uefuji A, Inui A, Mifune Y, Ichimura K, Nishihara H, Kishimoto K, Aoki K, Takayama H, *et al.* Floating forearm associated with terrible triad injury and Essex-Lopresti injury: a case report and literature review. *JSES International* 2021 **5** 320–327. (https://doi.org/10.1016/j.jseint.2020.09.017)

56. Fontana M, Cavallo M, Bettelli G & Rotini R. Diagnosis and treatment of acute Essex-Lopresti injury: focus on terminology and review of literature. *BMC Musculoskeletal Disorders* 2018 **19** 312. (https://doi.org/10.1186/s12891-018-2232-2)

**57. Hausmann JT, Vekszler G, Breitenseher M, Braunsteiner T, Vécsei V & Gäbler C**. Mason type-I radial head fractures and interosseous membrane lesions – a prospective study. *Journal of Trauma* 2009 **66** 457–461. (https://doi.org/10.1097/TA.0b013e31817fdedd)

58. Grassmann JP, Hakimi M, Gehrmann SV, Betsch M, Kröpil P, Wild M, Windolf J & Jungbluth P. The treatment of the acute Essex-Lopresti injury. Bone and Joint Journal 2014 96-B 1385–1391. (https://doi.org/10.1302/0301-620X.96B10.33334)

**59. Smith AM, Urbanosky LR, Castle JA, Rushing JT & Ruch DS**. Radius pull test: predictor of longitudinal forearm instability. *Journal of Bone and Joint Surgery: American Volume* 2002 **84** 1970–1976.

**7**:10