**Open Access** 

# Thoracoscopic surgery using omental flap for bronchopleural fistula



Hideki Endoh<sup>1\*</sup>, Ryohei Yamamoto<sup>1</sup>, Nobuhiro Nishizawa<sup>1</sup> and Yukitoshi Satoh<sup>2</sup>

## Abstract

**Background:** A bronchopleural fistula (BPF) can lead to empyema and death after pulmonary resection. A minor leakage from a BPF has been reported to be successfully closed endobronchially, although thoracoplasty is usually needed.

**Case presentation:** A case of successful thoracoscopic BPF closure using an omental flap in a 74-year-old man with emphysema who developed a BPF after right lower lobectomy for lung cancer is reported. Reoperation was performed to close the BPF using an omental flap. After successful closure of the BPF, the empyema resolved with intravenous antibiotics.

**Conclusions:** Thoracoscopic single-stage omentoplasty without thoracotomy might be a useful treatment method when a BPF is diagnosed early.

Keywords: Bronchopleural fistula, VATS, Omental flap

## Background

A bronchopleural fistula (BPF) is one of the most difficult complications after major lung surgery because it can decrease patients' activities and quality of life and predispose them to severe infections, such as pyothorax and pneumonia, which have a high mortality. In cases that develop pyothorax/intrathoracic infections, fenestrations in the chest wall are usually created by resection of several ribs to allow drainage, and plastic surgery is required more than 6 months after the first re-operation.

A case of successful management of a BPF by a single-stage closure with an omental flap through video-assisted thoracic surgery (VATS), which enabled control of a *Pseudomonas aeruginosa* infection with antibiotic treatment for 2 weeks, is reported.

## **Case presentation**

A 74-year-old man was admitted for right lower lobectomy with lower mediastinal and hilar lymph node dissection for squamous cell carcinoma. He had pulmonary emphysema secondary to smoking more than 50 packyears. He had no diabetes mellitus, no history of steroid

\* Correspondence: hidend0509@yahoo.co.jp

<sup>1</sup>Department of Thoracic Surgery, Saku Central Hospital Advanced Care Center, 3400-28 Nakagomi, Saku, Nagano 385-0051, Japan Full list of author information is available at the end of the article intake, and had not received chemotherapy or radiotherapy.

On postoperative day (POD) 10, the patient had pyrexia (38.4 °C), and C-reactive protein (CRP) was increased to 16.22 mg/dL. On POD 12, he developed subcutaneous emphysema. A BPF was suspected because of increasing air leakage through the chest tube and the broken appearance of the bronchial stump on chest computed tomography (Fig. 1).

## Operation

On POD 13, reoperation was performed under general anesthesia. First, thoracoscopy in the lateral decubitus position confirmed the presence of the BPF, which was about 6–7 mm in diameter; the adhesions could be removed easily. Next, with the patient in the supine position, laparotomy was performed through a 7-cm skin incision; the right side of the omentum with a preserved right gastroepiploic artery was detached from the stomach for the omental flap. Lastly, with the patient back in the lateral position, the omental flap was led through the anterior mediastinum below the sternum and sutured above and below the bronchial fistula using two nonabsorbable mattress sutures. It was then fixed using three sutures to the parietal pleura without using fibrin sealant. A water test was not done, because the middle lobe



© The Author(s). 2019 **Open Access** This article is distributed under the terms of the Creative Commons Attribution 4.0 International License (http://creativecommons.org/licenses/by/4.0/), which permits unrestricted use, distribution, and reproduction in any medium, provided you give appropriate credit to the original author(s) and the source, provide a link to the Creative Commons license, and indicate if changes were made.

Endoh et al. Surgical Case Reports (2019) 5:5

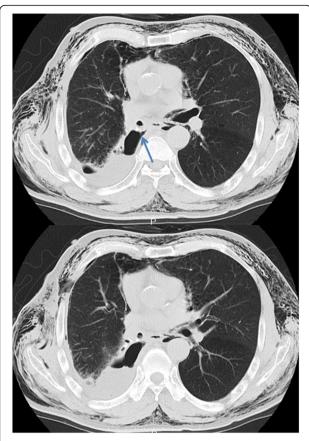

**Fig. 1** CT image before re-operation, on POD 12 following the primary operation (i.e., right lower lobectomy). The arrow shows the broken appearance of the bronchial stump. CT computed tomography, POD postoperative day

held to the omental flap naturally and was expected to adhere soon. The fistula was covered with omentum and was not sutured directly for closure. Because the thoracic cavity had been narrowed due to inflammatory adhesions, and the working space was limited, the suturing technique was not straightforward. Finally, the BPF was covered with an omental flap. All procedures were done by VATS (Fig. 2). The thoracic space was washed using 2 L of saline, and the wound was closed with placement of an indwelling chest tube. The total surgical time was 4 h and 41 min, and blood loss was 100 mL.

After the reoperation, no air leakage was observed, and the chest drainage tube was removed on POD 4. The clinical decision was made based on the small quantity of drainage and the patient's afebrile status, while still considering re-drainage if needed. Ceftazidime was administered intravenously for 2 weeks to treat the *P. aeruginosa* infection that was detected by cultures of the pleural effusion. The increased CRP level of 16.22 mg/dL before reoperation decreased to 7.19 mg/dL on POD 7 and to 1.64 mg/dL on POD 14. Although the patient complained of anorexia and pain for several days after

the reoperation, his general condition was relatively better, and he was discharged 19 days after the reoperation (Fig. 3). At 2 years, he remained free from recurrence of cancer and infection.

### Discussion

The incidence of a BPF after lobectomy or pneumonectomy has been reported to be 1 to 4% [1, 2], and it carries a high risk of mortality or prolonged hospital stay. Uramoto and Hanagiri reported that primary closure of a BPF was successful in only 15.8% of cases, and the mortality rate was 57.9% [2]. Schneiter et al. reported the treatment outcomes of 75 patients with postpneumonectomy empyema, including 44 patients with a BPF [3]. The success rate after the first treatment was 86.7%, although the median number of interventions until final closure was 3.

Early diagnosis and early repair of BPFs are important. Although treatment options, such as endoscopic closure, have been reported [4], the usual choice of operation has been fenestration with open thoracotomy and partial resection of two to three ribs in order to control the empyema [5, 6]. In such cases, the gauze dressing needs to be changed after fenestration. The operator then needs to select between either suturing and closing the BPF or re-stapling the central bronchus of the fistula, resulting in pneumonectomy or bi-lobectomy; both methods need a muscle flap for closure. Park et al. reported the use of a serratus anterior musculocutaneous flap for BPF closure, with a mean operation time of 5 h and 32 min [6].

The omentum, rather than the intercostal muscle or latissimus dorsi muscle, has been considered to be better for flaps, not only because it promotes angiogenesis and healing, but also because of its anti-inflammatory role. Some surgeons recommend that omentoplasty be done as the first choice for empyema with/without a BPF [3, 7]. It should be noted that some patients complain of abdominal complications, such as diarrhea, anorexia, distention, and ileus, after omentoplasty [7]. Because the remodeling stage of healing begins 2–3 weeks after the onset of the lesion [8], an adequate drainage period after a second operation should be considered.

Nakajima et al. reported that single-stage closure may be appropriate when using a musculocutaneous flap [9]. They reported that single-stage closure without open treatment could be used in cases of good infection control by antibiotic administration and tube drainage. We believe that single-stage closure is appropriate for localized and early infections.

## Conclusions

Single-stage thoracoscopic omentoplasty without open thoracotomy (VATS omentoplasty) might be suitable for modern salvage surgery when treating acute empyema

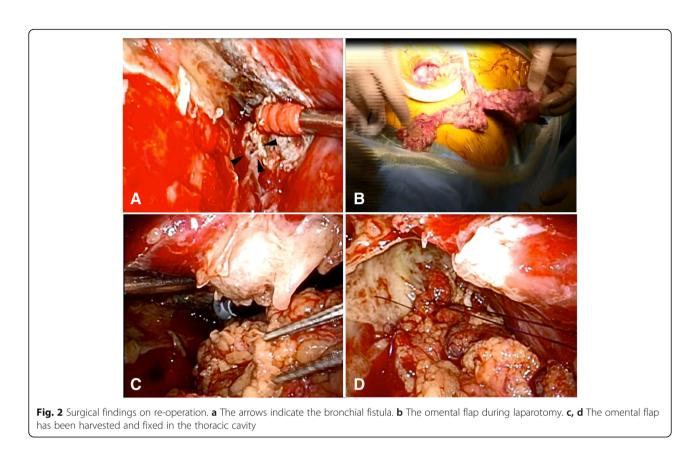

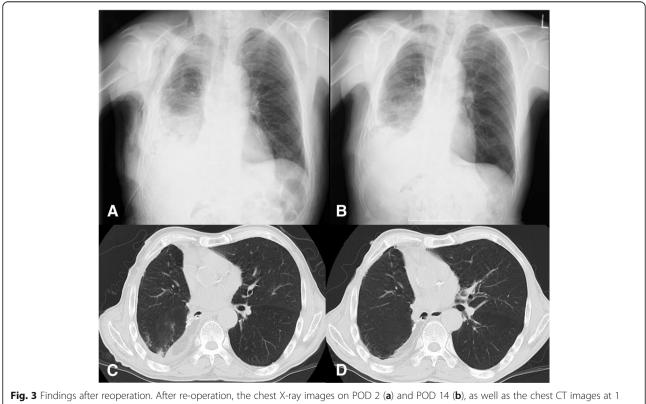

Fig. 3 Findings after reoperation. After re-operation, the chest X-ray images on POD 2 (**a**) and POD 14 (**b**), as well as the chest CT images at 1 month (**c**) and at 3 months (**d**), are shown. CT computed tomography, POD postoperative day

with a BPF after VATS lobectomy. The outcomes have fortunately been good, and although postsurgical drainage must be done more cautiously, this technique is appropriate in cases of BPFs that are diagnosed early and in those with a limited space affected by empyema.

#### Abbreviations

BPF: Bronchopleural fistula; CRP: C-reactive protein; POD: Postoperative day; VATS: Video-assisted thoracic surgery

#### Acknowledgements

The authors would like to thank Forte Science Communications (Tokyo, Japan) for English language editing by a native English speaker.

#### Funding

Not applicable.

#### Authors' contributions

HE and RY designed the surgical concept and performed the surgery. HE and YS drafted the manuscript. HE wrote the paper, including the first draft, under the supervision of NN and YS. All authors have read and approved the final manuscript for submission.

#### Ethics approval and consent to participate

The present study was conducted in accordance with the ethical standards of our institution.

#### Consent for publication

The patient provided informed consent for publication of this case report and the accompanying images.

#### **Competing interests**

The authors declare that they have no competing interests.

#### **Publisher's Note**

Springer Nature remains neutral with regard to jurisdictional claims in published maps and institutional affiliations.

#### Author details

<sup>1</sup>Department of Thoracic Surgery, Saku Central Hospital Advanced Care Center, 3400-28 Nakagomi, Saku, Nagano 385-0051, Japan. <sup>2</sup>Department of Thoracic Surgery, Kitasato University School of Medicine, 1-15-1 Kitasato Minami-ku,, Sagamihara, Kanagawa 252-0374, Japan.

#### Received: 14 August 2018 Accepted: 3 January 2019 Published online: 14 January 2019

#### References

- Asamura H, Kondo H, Tsuchiya R. Management of the bronchial stump in pulmonary resections: a review of 533 consecutive recent bronchial closures. Eur J Cardiothorac Surg. 2000;17:106–10.
- Uramoto H, Hanagiri T. The development of bronchopleural fistula in lung cancer patients after major surgery: 31 years of experience with 19 cases. Anticancer Res. 2011;31:619–24.
- Schneiter D, Grodzki T, Lardinois D, Kestenholz PB, Wojcik J, Kubisa B, et al. Accelerated treatment of postpneumonectomy empyema: a binational long-term study. J Thorac Cardiovasc Surg. 2008;136:179–85.
- Varoli F, Roviaro G, Grignani F, Vergani C, Marciocco M, Rebuffat C. Endoscopic treatment of bronchopleural fistulas. Ann Thorac Surg. 1998;65: 807–9.
- Tanaka S, Yajima T, Mogi A, Kuwano H. Successful management of a large bronchopleural fistula after lobectomy: report of a case. Surg Today. 2011; 41:1661–4.
- Park JS, Eom JS, Choi SH, Kim YH, Kim EK. Use of a serratus anterior musclocutanous flap for surgical obliteraction of a bronchopleural fistula. Interact Cardiovasc Thorac Surg. 2015;20:569–74.
- Okumura Y, Takeda S, Asada H, Inoue M, Sawabata N, Shiono H, et al. Surgical results for chronic empyema using omental pedicled flap: longterm follow-up study. Ann Thorac Surg. 2005;79:1857–61.

- Gonzalez AC, Costa TF, Andrade ZA, Medrado AR. Wound healing—a literature review. As Bras Dermatol. 2016;91:614–20.
- Nakajima Y, Akiyama H, Kinoshita H, Inoue T, Hamahata A, Uramoto H. Two cases of single-stage closure of a bronchopleural fistula using latissimus dorsi musculocutaneous flaps after lung surgery. Ann Thorac Cardiovasc Surg. 2015;21:496–9.

## Submit your manuscript to a SpringerOpen<sup>®</sup> journal and benefit from:

- Convenient online submission
- ► Rigorous peer review
- Open access: articles freely available online
- High visibility within the field
- Retaining the copyright to your article

Submit your next manuscript at **>** springeropen.com