



Cerebral pyogranulomatous encephalitis caused by *Cladophialophora bantiana* in a 15-week-old domestic shorthair kitten

Elise B Russell¹, Marcus N Gunew², Michelle M Dennis³ and Catriona L Halliday⁴

Journal of Feline Medicine and Surgery
Open Reports
1–6

© The Author(s) 2016
Reprints and permissions:
sagepub.co.uk/journalsPermissions.nav
DOI: 10.1177/2055116916677935
jfmsopenreports.com

This paper was handled and processed by the European Editorial Office (ISFM) for publication in JFMS Open Reports



Abstract

Case summary A case of cerebral phaeohyphomycosis caused by *Cladophialophora bantiana* is described in a 15-week-old domestic shorthair kitten.

Relevance and novel information Cerebral phaeohyphomycosis is a rare condition in cats caused by dematiaceous fungi. This report describes the clinical and histopathological findings in the youngest case documented in a feline, provides a brief review of aetiology, diagnosis, treatment and prognosis of cerebral phaeohyphomycosis and demonstrates the importance of molecular diagnostics in accurate mycotic species identification.

Accepted: 3 October 2016

Introduction

Phaeohyphomycosis is an infection caused by dematiaceous fungi, a group of fungi that have melanin pigment in their cell walls. Dematiaceous fungi are ubiquitous and found in soil worldwide.¹ Taxonomy is confusing, with frequent name changes reflecting new information in this emerging area of mycoses. The agent in this case, *Cladophialophora bantiana*, has gone through several taxonomical changes in the past, previously named *Cladosporium bantianum*, *Cladosporium trichoides* and *Xylohypha bantiana*.

Several clinical manifestations of phaeohyphomycosis have been reported in cats, most frequently subcutaneous infections.^{2–14} Central nervous system (CNS),^{15–23} pulmonary,²⁴ renal,^{25,26} nasal²⁷ and disseminated^{28–30} infections have also been reported.

CNS phaeohyphomycosis is a rare condition with 11 reported cases in cats.^{15–23,28} Clinical signs of CNS phaeohyphomycosis depend on the location of the infection; they include seizures, vertical nystagmus, cranial nerve deficits, altered mentation, ataxia, head tilt and paresis. Thus far, the youngest reported cases of CNS phaeohyphomycosis in cats have involved 6-month-old cats.^{15,18} The following report is the youngest feline case of phaeohyphomycosis documented to date.

Case description

An approximately 13-week-old, male, entire, domestic shorthair kitten weighing 1.59 kg was surrendered to a Brisbane clinic. Physical examination was unremarkable. After a 1 week isolation period, the kitten was castrated, microchipped, treated for parasites, vaccinated and adopted by a member of the public.

Six days later the kitten presented to the clinic with a 1 day history of vomiting, anorexia and lethargy.

The kitten had lost 170 g since adoption and was subdued. Anisocoria was noted with a mydriatic right pupil. No other significant abnormalities were identified. The

¹The Cat Clinic, Prahran, Australia

²The Cat Clinic, Brisbane, Australia

³QML Vetnostics, Brisbane, Australia and Department of Biomedical Sciences, Ross University School of Veterinary Medicine, Basseterre, St Kitts

⁴Clinical Mycology Reference Laboratory, Centre for Infectious Diseases and Microbiology, ICPMR – Pathology West, Westmead Hospital, Sydney, Australia

Corresponding author:

Elise B Russell BVSc, MACVSc (Feline), The Cat Clinic, 1 Miller Street, Prahran, Victoria 3121, Australia
Email: elisecatdoctor@gmail.com



kitten was started on once-daily subcutaneous amoxicillin/clavulanate (Clavulox; Pfizer) injections at 8.75 mg/kg.

Results of haematological and biochemical testing, pre- and postprandial serum bile acid concentrations and in-house urinalysis are presented in Tables 1 and 2. Absolute lymphopenia and moderate monocytosis were identified. Testing for feline leukaemia virus antigen and feline immunodeficiency virus antibodies was negative (SNAP FIV/FeLV Combo Test; IDEXX).

On day 3 of hospitalisation the kitten developed vertical nystagmus and ataxia, and was euthanased.

Necropsy demonstrated a 1.5 × 1.5 cm dark brown-to-black soft area that predominantly involved the left parietal lobe and extended across the longitudinal fissure to include a 0.5 × 0.5 cm region of the right parietal lobe of the cerebrum (Figure 1). On cut surface the lesion extended 1 cm into subcortical white matter. The left cerebral hemisphere was swollen with flattening and widening of gyri in comparison. The meninges were diffusely slightly reddened. No other gross lesions were identified on examination of the nasal cavity, sinuses, thoracic or abdominal cavities. Histopathology was performed on the brain.

Histological examination (Figures 2 and 3) showed fulminating, focal, pyogranulomatous meningoencephalitis with intralesional pigmented fungus, consistent with phaeohyphomycosis. Leptomeninges and Virchow–Robin spaces were expanded by severe infiltrate of macrophages, lesser neutrophils, lymphocytes, multinucleate giant cells and occasional plasma cells. Leukocytes were often centred on golden-brown pigmented fungi, present extracellularly and within the cytoplasm of macrophages and multinucleate giant cells. Fungal hyphae were 2–5 µm in diameter, poorly septate, sparsely and non-dichotomously branched, and had thin, slightly bulbous walls. Conidiophores were 2–10 µm, oval, present in chains (pseudohyphae), and sometimes showed a thin, translucent capsule. In severely affected areas, leukocytes extended into the adjacent white or grey matter parenchyma. Such regions occasionally showed gliosis, gemistocytic astrocytes, rarefaction and malacia. Rare meningeal veins had fibrin thrombi, rarely containing fungal elements.

Brain tissue was plated on Sabouraud agar and incubated at 28°C for 28 days, until growth of an olivaceous-to-greyish-green woolly fungus was detected. The microscopic morphology showed dark septate hyphae with conidiophores producing long chains of oval conidia. The fungus was given a presumptive identification of *Cladosporium* species and referred for molecular identification.

DNA sequence analysis of the internal transcribed spacer (ITS) 1, 5.8S and ITS2 regions, and the D1/D2 region of the 28S (large subunit) ribosomal DNA gene cluster, using published primers and standard

sequencing methodologies³¹ identified the fungus as *C. bantiana*. The isolate's sequence was compared with those in the ISHAM ITS database and the CBS database using the BLASTn search tool and showed >99.8% identity to MITS1144 and CBS118738, respectively.

Discussion

The most frequently isolated fungus in CNS phaeohyphomycosis in cats has been *C. bantiana*;^{15,17,23,26} however, there have been single case reports of *Verruconis gallopava*,²² *Phoma eupyrena*¹⁶ and *Exophiala jeanselmei*.²⁸ Similarly, in human beings *Cladophialophora* species are responsible for 48% of cases of CNS phaeohyphomycosis.³² *C. bantiana* is regarded as being neurotropic,^{1,33,34} however, there have been two feline cases caused by *C. bantiana* with renal²⁶ and systemic²⁹ involvement without CNS lesions.

This is the youngest feline case of phaeohyphomycosis documented to date. Previously, the youngest have both involved 6-month-old cats.^{15,18} While *C. bantiana* is typically associated with chronic and slowly progressive infections in human³⁵ and veterinary literature,³⁶ it may also cause acute infections.³³ Two reported cases of phaeohyphomycosis in human neonates, who developed clinical signs at 6³⁷ and 7³⁸ days old, respectively, after presumed postnatal infection, illustrate how rapidly clinical infection can develop.

The method of infection is incompletely understood and in most cases the route of entry is not identified. CNS infections are thought to occur via the respiratory route.¹ Ocular²³ and aural³⁹ routes of entry have also been suggested. In this case no gross pulmonary, sinus, aural or skin wounds were identified, and the route of infection was undetermined. Given the strong localisation of the infection to the meninges and the presence of meningeal venous thrombi, meningeal haematogenous entry was considered most likely. Unfortunately, owing to cost constraints, in this case histopathology was only performed on the brain. Histopathology of other tissues such as the nasal cavity, sinuses, hilar lymph nodes, lung and gastrointestinal tract may have better helped define the route of entry and it is recommended that, where possible, gross and histopathological examination of all tissues is performed at necropsy in future cases.

Most feline cases have not identified an underlying cause; however, there have been cases associated with corticosteroid administration¹⁹ and lymphocytic leukaemia.²⁶ Cerebral phaeohyphomycosis has also been described in a dog with persistent lymphopenia.⁴⁰ Risk factors in humans include HIV infection, solid organ and bone marrow transplantation, corticosteroid therapy and trauma; however, over half of human patients do not have an underlying disease or risk factor identified.³² This reflects the ability of dematiaceous fungi to act as primary pathogens. In the present case absolute lymphopenia was identified.

Table 1 Haematological, biochemistry, bile acid and endocrine test results

Parameter	Result	Reference interval
Haematology		
RBC ($\times 10^{12}/l$)	8.2	4.9–10.0
Haemoglobin (g/l)	111	77–156
Haematocrit (l/l)	0.33	0.25–0.48
Reticulocyte (%)	0.1	0.0–0.4
Reticulocyte ABS ($\times 10^9/l$)	8	3–50
MCV (fl)	40	43–55
MCH (pg)	14	13–17
MCHC (g/l)	336	282–333
Platelet count ($\times 10^9/l$)	89 (clumped and adequate)	300–800
WBC ($\times 10^9/l$)	11.8	5.5–19.0
Neutrophils (%)	89	–
Neutrophils ($\times 10^9/l$)	10.5	2.0–13.0
Lymphocytes (%)	0	
Lymphocytes ($\times 10^9/l$)	0.0	0.9–7.0
Monocytes (%)	10	
Monocytes ($\times 10^9/l$)	1.2	0.0–0.6
Eosinophils (%)	1	
Basophils (%)	0	
Blood smear examination	Red cell and white cell morphology normal	
Biochemistry		
Sodium (mmol/l)	147	144–158
Potassium (mmol/l)	4.6	3.7–5.4
Chloride (mmol/l)	113	106–123
Bicarbonate (mmol/l)	17	12–24
Na:K ratio	32	>29.0
Anion gap (mmol/l)	21.6	15.0–31.0
Glucose, serum (mmol/l)	5.1	3.2–7.5
Urea (mmol/l)	8.7	5.0–15.0
Creatinine (mmol/l)	0.07	0.08–0.20
Calcium (mmol/l)	2.3	2.1–2.8
Phosphate (mmol/l)	2.8	1.0–2.3
Ca:P ratio	0.8	1.1–2.3
Protein, total (g/l)	64	60–84
Albumin (g/l)	30	25–38
Globulin (g/l)	34	31–52
A:G ratio	0.9	0.5–1.1
Bilirubin, total ($\mu\text{mol/l}$)	4	0–7
Alkaline phosphatase (IU/l)	69	5–50
Aspartate aminotransferase (IU/l)	42	2–62
Alanine transaminase (IU/l)	111	19–100
Creatinine kinase (IU/l)	192	64–400
Cholesterol (mmol/l)	3.5	2.2–5.5
Bile acids		
Fasting ($\mu\text{mol/l}$)	1	<11
Postprandial ($\mu\text{mol/l}$)	1	<21
Endocrinology		
T4 total (nmol/l)	34	10–60

Entries in bold are outside the reference interval.

RBC = red blood cells; ABS = absolute; MCV = mean cell volume; MCH = mean cell haemoglobin; MCHC = mean cell haemoglobin concentration; WBC = white blood cells; T4 = thyroxine

Table 2 Results of in-house urinalysis

Parameter	Result
Urine-specific gravity	1.042
pH	6.0
Protein	1+
Glucose	Negative
Ketones	Negative
Urobilinogen	1+
Bilirubin	Negative
Blood	Negative

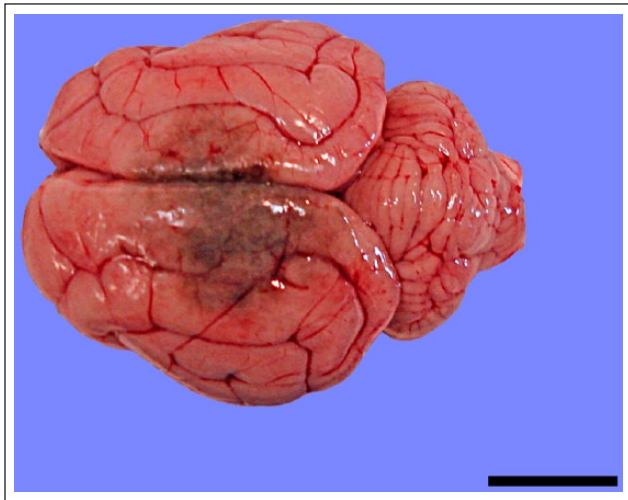

Figure 1 The meninges are reddened and the gyri are swollen and flattened, especially on the left side. There is a dark brown region, which spans the parietal lobes of both hemispheres. Bar = 1.5 cm

Possible explanations for this include stress leukogram, an infection associated, spurious laboratory result or a primary immunodeficiency such as severe combined immunodeficiency, which has been described in human neonates, foals, dogs and mice.⁴¹ The significance of the lymphopenia is unknown.

Standard haematological and biochemical testing in patients with CNS phaeohyphomycosis are generally within reference intervals. In this case monocytosis was considered to be a component of a stress leukogram. Other haematological and biochemical aberrations were considered unlikely to be of clinical significance.

There are no serological tests to diagnose *C bantiana* infection. CT and MRI may reveal changes consistent with intracranial abscessation, ependymitis or meningitis; however, diagnosis relies on biopsies and fungal culture.^{16,25} In the present case the culture isolate was initially incorrectly identified as *Cladosporium* species, despite *Cladophialophora* species' distinctive microscopic morphology. This emphasises the important role of reference laboratories for accurately identifying these rare mycoses and the benefits of sequencing as the gold standard.

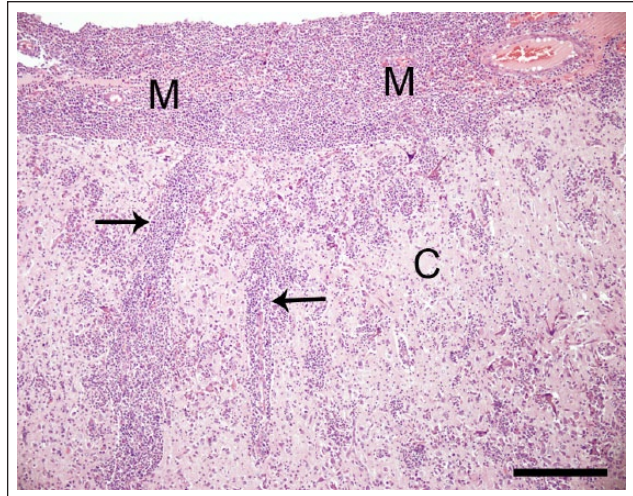

Figure 2 The meninges (M) are markedly expanded by pyogranulomatous leukocyte infiltrate, which extends along Virchow–Robin spaces (arrows) and into the cortical grey matter (C). Haematoxylin and eosin. Bar = 250 µm

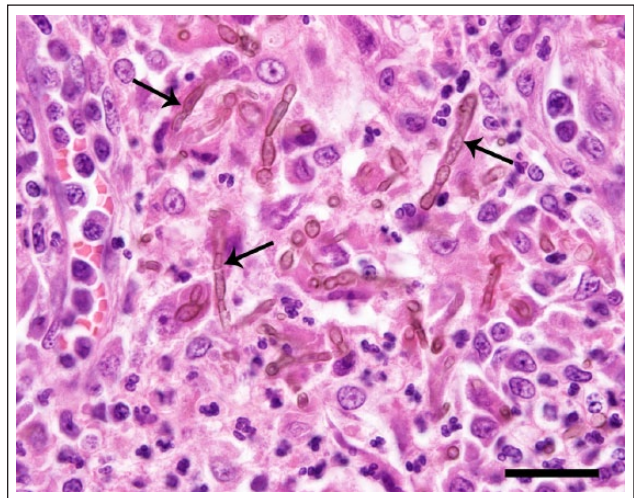

Figure 3 Leukocyte infiltrate predominantly consists of macrophages, and lesser multinucleate giant cells, neutrophils, lymphocytes and plasma cells. The leukocytes are centered on intra- and extracellular fungal hyphae and pseudohyphae (arrows). Haematoxylin and eosin. Bar = 25 µm

Only one feline case⁴² has been diagnosed antemortem; this was achieved by craniectomy subsequent to MRI. In dogs, diagnosis has been achieved antemortem by CT-guided biopsy⁴³ and craniotomy with excisional biopsy following MRI.⁴⁴ Cerebrospinal fluid (CSF) analysis is generally regarded as being non-specific,⁴⁵ but may demonstrate CNS inflammation by increased protein or pleocytosis. In one human case fungal hyphae and conidia were observable cytologically in CSF, and culture grew *C bantiana*.³⁷

There is no standard treatment for CNS phaeohyphomycosis and many different combinations of surgical and

antifungal regimens have been reported. Response to therapy is unpredictable, and in vitro sensitivities may not correlate with in vivo results.^{38,46} Published experience even in the human field is too small to reach definitive conclusions about which antifungal agents are most effective, but a recent review showed treatment with combined itraconazole, flucytosine and amphotericin B to be most effective.³² In this study surgery was not associated with an improved outcome; however, cases where complete excision of brain abscesses was achieved had lower mortality rates than those who underwent therapeutic aspiration or partial excision. Prognosis was reported as poor, with overall mortality rates of 73% in humans, and 100% in untreated cases mortality rates were 100% (as referring to previous study in humans). Two veterinary cases with successful treatment have been reported; one in a dog⁴⁴ and one a cat.⁴² Both were treated with surgical debulking and fluconazole initially, and the dog was changed to voriconazole long-term.

Conclusions

This case report describes a CNS infection with *C bantiana* in a kitten. Cerebral phaeohyphomycosis should not be excluded from the differential list of cats presenting with neurological signs, regardless of age, rapidity of clinical course or immune status. Antemortem diagnosis requires advanced imaging and biopsy in most cases, and correct identification to the species level may be aided by the use of molecular techniques. Despite high mortality rates in humans and cats, long-term survival is possible with aggressive treatment.

Acknowledgements The authors thank colleagues at The Cat Clinic, Brisbane and QML Laboratories.

Funding The authors received no financial support for the research, authorship, and/or publication of this article.

Conflict of interest The authors declared no potential conflicts of interest with respect to the research, authorship, and/or publication of this article.

References

- Reiss E, Shadomy HJ and Lyon GM. **Phaeohyphomycosis**. In: Mindy O-M (ed). *Fundamental medical mycology*. Hoboken NJ: Wiley, 2011, pp 493–512.
- McKenzie RA, Connole MD, McGinnis MR, et al. **Subcutaneous phaeohyphomycosis caused by *Moniliella suaveolens* in two cats**. *Vet Pathol* 1984; 21: 582–586.
- Dye CJE and Gruffydd-Jones TJ. ***Alternaria* species infection in nine domestic cats**. *J Feline Med Surg* 2009; 11: 332–336.
- Fondati A, Gallo GM, Romano E, et al. **A case of feline phaeohyphomycosis due to *Fonsecaea pedrosoi***. *Vet Dermatol* 2001; 12: 297–301.
- McKay JS, Cox CL and Foster AP. **Cutaneous alternariosis in a cat**. *J Small Anim Pract* 2001; 42: 75–78.
- Overy DP, Martin C, Muckle A, et al. **Cutaneous phaeohyphomycosis caused by *Exophiala attenuata* in a domestic cat**. *Mycopathologia* 2015; 180: 281–287.
- Abramo F, Bastelli F, Nardoni S, et al. **Feline cutaneous phaeohyphomycosis due to *Cladophialophora bantiana***. *J Feline Med Surg* 2002; 4: 157–163.
- Maeda H, Shibuya H, Yamaguchi Y, et al. **Feline digital phaeohyphomycosis due to *Exophiala jeanselmei***. *J Vet Med Sci* 2008; 70: 1395–1397.
- Sisk DB and Chandler FW. **Phaeohyphomycosis and cryptococcosis in a cat**. *Vet Pathol* 1982; 19: 554–556.
- Beccati M, Vercelli A, Peano A, et al. **Phaeohyphomycosis by *Phialophora verrucosa*: first European case in a cat**. *Vet Rec* 2005; 157: 93–94.
- Knights CB, Lee K, Rycroft AN, et al. **Phaeohyphomycosis caused by *Ulocladium* species in a cat**. *Vet Rec* 2008; 162: 415–416.
- Roosje PJ, de Hoog GS, Koeman JP, et al. **Phaeohyphomycosis in a cat caused by *Alternaria infectoria***. *E. G. Simmons. Mycoses* 1993; 36: 451–454.
- Outerbridge CA, Myers SL and Summerbell RC. **Phaeohyphomycosis in a cat**. *Can Vet J* 1995; 36: 629–630.
- Hill JR, Migaki G and Phemister RD. **Phaeomycotic granuloma in a cat**. *Vet Pathol* 1978; 15: 559–561.
- Bouljihad M, Lindeman CJ and Hayden DW. **Pyogranulomatous meningoencephalitis associated with dematiaceous fungal (*Cladophialophora bantiana*) infection in a domestic cat**. *J Vet Diagn Invest* 2002; 14: 70–72.
- Lapointe JM, Higgins RJ and Sturges B. **Phaeohyphomycotic ependymitis in a cat**. *J Vet Diagn Invest* 1998; 10: 202–204.
- Shinwari MW, Thomas AD and Orr JS. **Feline cerebral phaeohyphomycosis associated with *Cladosporium bantianum***. *Aust Vet J* 1985; 62: 383–384.
- Julian AF. **Cerebral phaeohyphomycosis in a Birman kitten**. *New Zealand Vet J* 2004; 52: 50.
- Foster SF, France MP and Malik R. **Cerebral phaeohyphomycosis in a cat**. *Aust Vet Pract* 1999; 29: 28–30.
- Dillehay DL, Ribas JL, Newton JJC, et al. **Cerebral phaeohyphomycosis in two dogs and a cat**. *Vet Pathol* 1987; 24: 192–194.
- Mariani CL, Platt SR, Scase TJ, et al. **Cerebral phaeohyphomycosis caused by *Cladosporium* spp. in two domestic shorthair cats**. *J Am Anim Hosp Assoc* 2002; 38: 225–230.
- Padhye AA, Amster RL, Browning M, et al. **Fatal encephalitis caused by *Ochroconis gallopavum* in a domestic cat (*Felis domesticus*)**. *J Med Vet Mycol* 1994; 32: 141–145.
- Jang SS, Biberstein EL, Rinaldi MG, et al. **Feline brain abscesses due to *Cladosporium trichoides***. *Med Mycol* 1977; 15: 115.
- Evans N, Gunew M, Marshall R, et al. **Focal pulmonary granuloma caused by *Cladophialophora bantiana* in a domestic short haired cat**. *Med Mycol* 2011; 49: 194–197.
- Coldrick O, Brannon CL, Kydd DM, et al. **Fungal pyelonephritis due to *Cladophialophora bantiana* in a cat**. *Vet Rec* 2007; 161: 724–727.
- Reed C, Fox JG and Campbell LH. **Leukaemia in a cat with concurrent *Cladosporium* infection**. *J Small Anim Pract* 1974; 15: 55.
- Kettlewell P, McGinnis MR and Wilkinson GT. **Phaeohyphomycosis caused by *Exophiala spinifera* in two cats**. *J Med Vet Mycol* 1989; 27: 257–264.

- 28 Helms SR and McLeod CG. **Systemic *Exophiala jeanselmei* infection in a cat.** *J Am Vet Med Assoc* 2000; 217: 1858–1861.
- 29 Elies L, Balandraud V, Boulouha L, et al. **Fatal systemic phaeohyphomycosis in a cat due to *Cladophialophora bantiana*.** *J Am Vet Med Assoc* 2003; 50: 50–53.
- 30 Zambelli AB and Griffiths CA. **South African report of first case of chromoblastomycosis caused by *Cladosporium* (syn *Cladophialophora*) *carrionii* infection in a cat with feline immunodeficiency virus and lymphosarcoma.** *J Feline Med Surg* 2015; 17: 375–380.
- 31 White T, Bruns T, Lee S, et al. **Amplification and direct sequencing of fungal ribosomal RNA genes for phylogenetics.** In: Innis M, Gelfand D, Sninsky J, et al (eds). PCR protocols: a guide to methods and applications. New York: Academic Press, 1990, pp 315–322.
- 32 Revankar SG, Sutton DA and Rinaldi MG. **Primary central nervous system phaeohyphomycosis: a review of 101 cases.** *Clin Infect Dis* 2004; 38: 206–216.
- 33 Horre R and de Hoog GS. **Primary cerebral infections by melanized fungi: a review.** *Stud Mycol* 1999; 43: 176–193.
- 34 Perfect JR, Alexander BD and Schell WA. **Phaeohyphomycoses (brown-black moulds).** In: Kauffman CA, Pappas PG, Sobel JD, et al (eds). Essentials of clinical mycology. 2nd ed. New York: Springer-Verlag, 2011, pp 305–317.
- 35 Sutton DA, Rinaldi MG and Sanche SE. **Dematiaceous fungi.** In: Anaissie EJ, McGinnis MR and Pfaller MA (eds). Clinical mycology. 2nd ed. Edinburgh: Churchill Livingstone/Elsevier, 2009, pp 329–354.
- 36 Carter GR and Wise DJ. **Subcutaneous and inoculation mycoses.** Essentials of veterinary bacteriology and mycology. 6th ed. Ames, IA: Iowa State Press, 2004, p 264.
- 37 Banerjee TK, Patwari AK, Dutta R, et al. ***Cladosporium bantianum* meningitis in a neonate.** *Indian J Pediatr* 2002; 69: 721–723.
- 38 Moore ML, Collins GR, Hawk BJ, et al. **Disseminated *Bipolaris spicifera* in a neonate.** *J Perinatol* 2001; 21: 399.
- 39 Kwon-chung KJ and Bennett JE. **Phaeohyphomycosis.** In: Cann C (ed). *Medical mycology*. Malvern, PA: Lea & Febiger, 1992, pp 620–677.
- 40 Migaki G, Casey HW and Bayles WB. **Cerebral phaeohyphomycosis in a dog.** *J Am Vet Med Assoc* 1987; 191: 997–998.
- 41 Bell TG, Butler KL, Sill HB, et al. **Autosomal recessive severe combined immunodeficiency of Jack Russell terriers.** *J Vet Diagn Invest* 2002; 14: 194–204.
- 42 Lavelly J and Lipsitz D. **Fungal infections of the central nervous system in the dog and cat.** *Clin Tech Small Anim Pract* 2005; 20: 212–219.
- 43 Añor S, Sturges BK, Lafranco L, et al. **Systemic phaeohyphomycosis (*Cladophialophora bantiana*) in a dog: clinical diagnosis with stereotactic computed tomographic-guided brain biopsy.** *J Vet Intern Med* 2001; 15: 257–261.
- 44 Bentley RT, Faissler D and Sutherland-Smith J. **Successful management of an intracranial phaeohyphomycotic fungal granuloma in a dog.** *J Am Vet Med Assoc* 2011; 239: 480–485.
- 45 Richardson MD and Warnock DW. **Phaeohyphomycosis.** Fungal infection: diagnosis and management. 4th ed. Chichester: Wiley-Blackwell, 2012, pp 383–395.
- 46 Grooters AM and Foil CS. **Miscellaneous fungal infections.** In: Greene CE (ed). Infectious diseases of the dog and the cat. 4th ed. St Louis, MO: Elsevier/Saunders, 2012, pp 685–688.