# Schwannoma of the breast presenting as a painful lump

# A case report

Han Shin Lee, MD<sup>a</sup>, Eun Jung Jung, MD, PhD<sup>a,\*</sup>, Jae Myung Kim, MD<sup>b</sup>, Ju Yeon Kim, MD<sup>b</sup>, In Kyeong Kim, MD<sup>a</sup>, Jae Ri Kim, MD<sup>a</sup>, Tae Han Kim, MD<sup>a</sup>, Jae Yool Jang, MD<sup>a</sup>, Jung Woo Woo, MD<sup>a</sup>, JinKwon Lee, MD<sup>a</sup>, Taejin Park, MD<sup>a</sup>, Sang Ho Jeong, MD<sup>a</sup>, Eun Cho, MD<sup>c</sup>, Dae Hyun Song, MD<sup>d</sup>

#### Abstract

**Rationale:** Schwannoma in the breast parenchyma is very unusual. It usually develops on the head, neck, and extensor surfaces of the upper and lower extremities.

**Patient concerns:** We report a case of a 60-year-old woman with a palpable and painful mass. Clinically, she experienced neuropathic pain at the mass site.

Diagnoses: The tumor was a 1 cm, well-circumscribed mass, and revealed schwannoma on core needle biopsy

Interventions: The patient underwent wide excision.

Outcomes: No postoperative complications were observed. A six-month follow-up revealed no recurrence

**Lessons subsections:** Although breast schwannoma is a very rare tumor, it is a very important consideration in case of a Breast Imaging-Report and Data System 4A lesion with a painful and palpable mass.

**Abbreviation:** BI-RADS = Breast Imaging-Report and Data System.

Keywords: breast, painful mass, schwannoma

Editor: Maya Saranathan.

The authors have no funding and conflicts of interest to disclose.

Ethical Statement: The authors are accountable for all aspects of the work in ensuring that questions related to the accuracy or integrity of any part of the work are appropriately investigated and resolved. All procedures performed in studies involving human participants were in accordance with the ethical standards of the institutional and/or national research committee(s) and with the Helsinki Declaration (as revised in 2013). Written informed consent was obtained from the patient for publication of this case report and accompanying images. A copy of the written consent is available for review by the editorial office of this journal.

Data sharing not applicable to this article as no datasets were generated or analyzed during the current study.

<sup>a</sup> Department of Surgery, Gyeongsang National University College of Medicine and Gyeongsang National University Changwon Hospital, Changwon, Korea, <sup>b</sup> Department of Surgery, Gyeongsang National University College of Medicine and Gyeongsang National University Hospital, Jinju, Korea, <sup>c</sup> Department of Radiology, Gyeongsang National University College of Medicine and Gyeongsang National University Changwon Hospital, Changwon, Korea, <sup>d</sup> Department of Pathology, Gyeongsang National University College of Medicine and Gyeongsang National University Changwon Hospital, Changwon, Korea.

\* Correspondence: Eun Jung Jung, Department of Surgery, Gyeongsang National University College of Medicine and Gyeongsang National University Changwon Hospital, Changwon, Korea, 11, Samjeongja-ro, Seongsan-Gu, Changwon 51472, Republic of Korea (e-mail: drjej@gnu.ac.kr).

Copyright © 2021 the Author(s). Published by Wolters Kluwer Health, Inc. This is an open access article distributed under the Creative Commons Attribution License 4.0 (CCBY), which permits unrestricted use, distribution, and reproduction in any medium, provided the original work is properly cited.

How to cite this article: Lee HS, Jung EJ, Kim JM, Kim JY, Kim IK, Kim JR, Kim TH, Jang JY, Woo JW, Lee J, Park T, Jeong SH, Cho E, Song DH. Schwannoma of the Breast presenting as a painful lump: a case report. Medicine 2021;100:49(e27903).

Received: 30 August 2021 / Received in final form: 28 October 2021 / Accepted: 3 November 2021

http://dx.doi.org/10.1097/MD.000000000027903

# 1. Introduction

Schwannomas are usually benign, slow-growing, and relatively rare tumors that develop on the head, neck, and extensor surfaces of the upper and lower extremities.<sup>[1]</sup> They can arise from Schwann cells of any nerve in any organ.<sup>[1]</sup> However, intramammary schwannomas are extremely rare, accounting for only 2.6% of all schwannomas.<sup>[2]</sup> A review of schwannoma cases in the literature is limited.<sup>[2]</sup> Herein, we present a case of a 60-year-old woman with a palpable and painful schwannoma in the breast.

Medicine

# 2. Case report

# 2.1. Clinical summary

A 60-year-old woman with no relevant medical history and no von Recklinghausen disease visited our department because of left breast pain. The pain site was the left lower outer quadrant breast, and a palpable, movable mass was observed. When the mass was touched, she felt weak nervous pain like an electronic shock at the left shoulder area and at that site. There were no palpable axillary lymph nodes in either axillae. Mammography showed a circumscribed, oval, and hyper-dense nodule at the left 4 o'clock position (Fig. 1A). Sonography revealed a 6-mm round, hypoechoic nodule with internal vascularity, for which ultrasound-guided core needle biopsy was recommended (Fig. 1B). As the lesion fell under the category of Breast Imaging-Report and Data System (BI-RADS) 4A, it was suspected to be malignant. An ultrasound-guided core biopsy was performed, and the specimen revealed a schwannoma. The patient underwent excisional biopsy, and the well-encapsulated mass was completely excised (Fig. 2). As of the patient's latest clinic visit 1 year after surgery, she had no pain or complications.

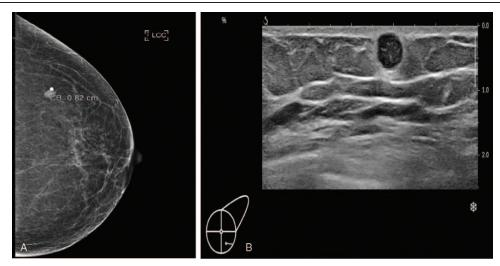

Figure 1. (A) Mammography shows a 0.8 cm circumscribed oval hyper-dense nodule at left breast. (B) Sonography shows a 0.6 cm round hypo-echoic nodule with posterior acoustic shadow at left breast.

#### 2.2. Methods

As this case report does not involve a prospective or retrospective study, the consent of the patient was sufficient, and ethical approval was not required. Thus, we decided to publish only the age, image findings, and pathological images in the case report, and we have received written consent from the patient for the same.

#### 2.3. Pathological findings

The tumor size was 1.0 cm, with a well-circumscribed negative margin (Fig. 3A). The final pathologic diagnosis was schwannoma (Fig. 3B). Immunohistochemical staining of the schwan-

noma revealed the presence of the following: Calponin-1 (+), epidermal growth factor receptor (EGFR) (–), tumor protein 63 (P63) (–), and S-100 (+) (Fig. 4).

# 3. Discussion

Schwannomas are derived from Schwann cells that form the myelin sheath of nerves, which facilitates the transmission of an impulse.<sup>[3]</sup> A schwannoma is a slow-growing tumor that develops in the peripheral nerves or spinal roots.<sup>[3]</sup> Any part of the body can be affected, but intramammary localization is rare. Breast schwannomas account for only 2.6% of all schwannomas, with an incidence of 0.2% of all breast cancer cases.<sup>[1]</sup> A review of the

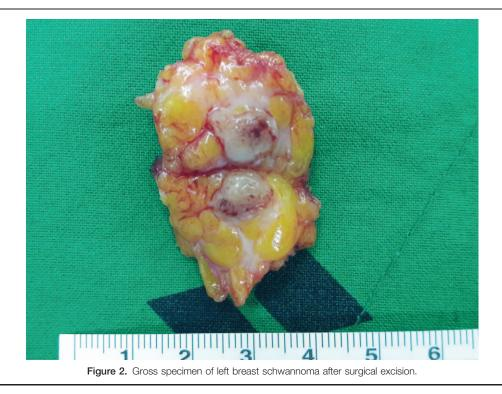

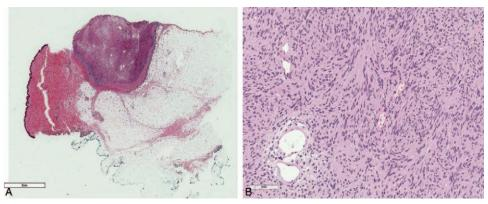

Figure 3. (A) There is a well-circumscribed nodule in subcutaneous area (H&E × 1). (B) The nodule is composed of mainly benign spindle cells and scattered dilated medium sized vessels. There are several areas with vague palisading pattern that looks like a Verocay body of spindle tumor cells (H&E × 200).

English literature shows that there are only few reported cases.<sup>[1]</sup> Only 3 cases have been reported in Korea.<sup>[4]</sup> In all of these cases, for most tumors, the size ranged from 7 to 11 cm and they were located in the upper outer quadrant.<sup>[4]</sup> In the present case, the tumor size was 1 cm, and the tumor was located in the left lower outer quadrant.

Pathologically, schwannomas have 2 components, known as Antoni A tissue and B tissue, in variable proportions, and these spindle cells show nuclear palisading and parallel arrays are known as Verocay bodies.<sup>[3]</sup> In addition, schwannomas express S-100 protein on immunochemistry findings. Similarly, on cytological diagnosis of the present schwannoma case, the spindle cell was a vague palisading pattern that resembled a Verocay body and S-100 was positive. However, the Antoni A and Antoni B areas were not definite. The breast is mostly supplied by 2 nerves, the anterior and lateral cutaneous branches of the thoracic intercostal nerves, while also being innervated by the cervical plexus. Breast schwannoma is a peripheral nerve sheath tumor (PNST) in these nerves. Ogose et al<sup>[5]</sup> reported that only 5/99 (5%) patients with benign schwannomas experienced pain at rest. In contrast, 94/99 (95%) patients with benign PNST had pain induced by pressure. In the present case, the patient experienced pain during mechanical stimulation of the mass. In other case reports, it can be very difficult to distinguish a schwannoma from other benign or malignant tumors on imaging findings.<sup>[4]</sup>

Clinically, a breast schwannoma is considered a BI-RADS 4A lesion that has a very low risk of malignant transformation.<sup>[6]</sup> Therefore, core-needle biopsy should be performed for pathological diagnosis and for the purpose of treatment because of the recurrent nature of the breast tumor. Surgical excision is the treatment of choice for breast schwannomas and has a good prognosis.<sup>[7,8]</sup> Therefore, benign schwannoma should be considered when a breast mass is palpable and painful with BI-RADS 4A lesions. The mass should be subjected to core-needle biopsy or excisional biopsy.

In conclusion, we report a case of breast schwannoma, which is a rare tumor and its characteristics. This neoplasm is very difficult to differentiate due to its morphological features and location. It is important to recognize this tumor based on physical

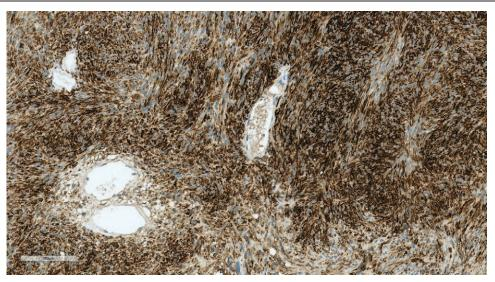

Figure 4. The spindle tumor cells show strong reactivity with the S100 immunohistochemical stain (S-100 ×200).

examination and imaging findings. Above all, pathologic findings should confirm the type of tumor.

# **Author contributions**

Conceptualization: Han Shin Lee, Eun Jung Jung

Data curation: Han Shin Lee

Formal analysis: Han Shin Lee

Investigation: Han Shin Lee, Eun Cho, Dae Hyun Song

Methodology: Ju Yeon Kim

Project administration: Jae Myung Kim

Resources: Han Shin Lee, Eun Cho, Dae Hyun Song

Supervision: Eun Jung Jung

Validation: Jae Ri Kim, Tae Han Kim, Jae Yool Jang, Jung Woo Woo, JinKwon Lee, Taejin Park, Sang Ho Jeong

Writing - original draft: Han Shin Lee, Eun Jung Jung

Writing - review & editing: Eun Jung Jung

# References

- Uchida N, Yokoo H, Kuwano H. Schwannoma of the breast: report of a case. Surg Today 2005;35:238–42.
- [2] Gupta TKD, Brasfield RD, Strong EW, Hajdu SI. Benign solitary schwannomas (neurilemomas). Cancer 1969;24:355–66.
- [3] Dabbs DJ. Breast Pathology E-Book. Elsevier Health Sciences, 2016; Chap 31:663–717.
- [4] Lee EK, Kook SH, Kwag HJ, Park YL, Bae WG. Schwannoma of the breast showing massive exophytic growth: a case report. Breast 2006;15:562–6.
- [5] Ogose A, Hotta T, Morita T, et al. Tumors of peripheral nerves: correlation of symptoms, clinical signs, imaging features, and histologic diagnosis. Skeletal Radiol 1999;28:183–8.
- [6] Nayler S, Leiman G, Omar T, Cooper K. Malignant transformation in a schwannoma. Histopathology 1996;29:189–92.
- [7] Gupta RK, Naran S, Lallu S, Fauck R. Fine needle aspiration cytodiagnosis of primary squamous cell carcinoma of the gallbladder. Report of two cases. Acta Cytol 2000;44:467–71.
- [8] Galant C, Mazy S, Berlière M, Mazy G, Wallon J, Marbaix E. Two schwannomas presenting as lumps in the same breast. Diagn Cytopathol 1997;16:281–4.