

Case Report

A Case Series of Gastrointestinal Tuberculosis in Renal Transplant Patients

Pedro Azevedo,¹ Cristina Freitas,¹ Hugo Silva,¹ Pedro Aguiar,¹ Pedro Farrajota,² Manuela Almeida,¹ Sofia Pedroso,¹ La Salette Martins,¹ Leonídio Dias,¹ José Ramón Vizcaíno,² António Castro Henriques,¹ and António Cabrita¹

¹ Department of Nephrology, Centro Hospitalar do Porto, Santo António Hospital, 4099-001 Porto, Portugal

² Department of Pathology, Centro Hospitalar do Porto, Santo António Hospital, 4099-001 Porto, Portugal

Correspondence should be addressed to Pedro Azevedo; pedronunesazevedo@gmail.com

Received 6 January 2013; Accepted 26 January 2013

Academic Editors: S. K. Agarwal, G. V. R. Prasad, and W. Sulowicz

Copyright © 2013 Pedro Azevedo et al. This is an open access article distributed under the Creative Commons Attribution License, which permits unrestricted use, distribution, and reproduction in any medium, provided the original work is properly cited.

Tuberculosis is a disease relatively frequent in renal transplant patients, presenting a wide variety of clinical manifestations, often involving various organs and potentially fatal. Gastrointestinal tuberculosis, although rare in the general population, is about 50 times more frequent in renal transplant patients. Intestinal tuberculosis has a very difficult investigational approach, requiring a high clinical suspicion for its diagnosis. Therapeutic options may be a problem in the context of an immunosuppressed patient, requiring adjustment of maintenance therapy. The authors report two cases of isolated gastro-intestinal tuberculosis in renal transplant recipients that illustrates the difficulty of making this diagnosis and a brief review of the literature on its clinical presentation, diagnosis, and therapeutic approach.

1. Introduction

Mycobacterium tuberculosis (MT) is a common infectious agent, particularly in developing countries, with a reported incidence of 18.9 cases/100.000 inhabitants/year in general population [1–3]. The prevalence of tuberculosis (TB) in Portugal is high (34 cases per 100.000 inhabitants/year), corresponding to three times the average in Western Europe [4].

In transplanted patients the incidence of this opportunistic agent is even more frequent, with 512 cases/100.000 inhabitants/year and it is often linked to adverse outcomes [1–3].

In transplant recipients, MT infection can be due to primary infection, reactivation of latent TB foci favored by immunosuppression (IS), or, in a lesser extent (4%), it can be transmitted by the allograft [3, 5, 6].

In most cases, the disease involves the lungs. However, unlike general population, in renal transplant (RT) patients, extrapulmonar (occurring in 15%) and disseminated diseases

(33–49%) are very frequent [1–3, 7]. In these patients atypical presentation is the rule and it requires a high clinical suspicion for its diagnosis [8]. Therapeutic options may be a problem in the context of an immunosuppressed patient, requiring frequent adjustment of maintenance therapy.

Delayed diagnosis of TB and drug interactions may contribute to extremely high mortality in RT recipients [7].

The authors report two cases of isolated gastrointestinal (GI) TB in RT recipients that illustrates the difficulty of its diagnosis and do a brief review of the literature on this topic.

2. Case 1

A 53-year-old man with end-stage renal failure (ESRD) of unknown etiology was on hemodialysis (HD) since 1999. He underwent a first RT in 2000, with cyclosporine (CyA), mycophenolate mofetil (MMF), and prednisolone as immunosuppressive therapy. Renal graft was lost after 3 days, due to renal artery thrombosis. Second deceased

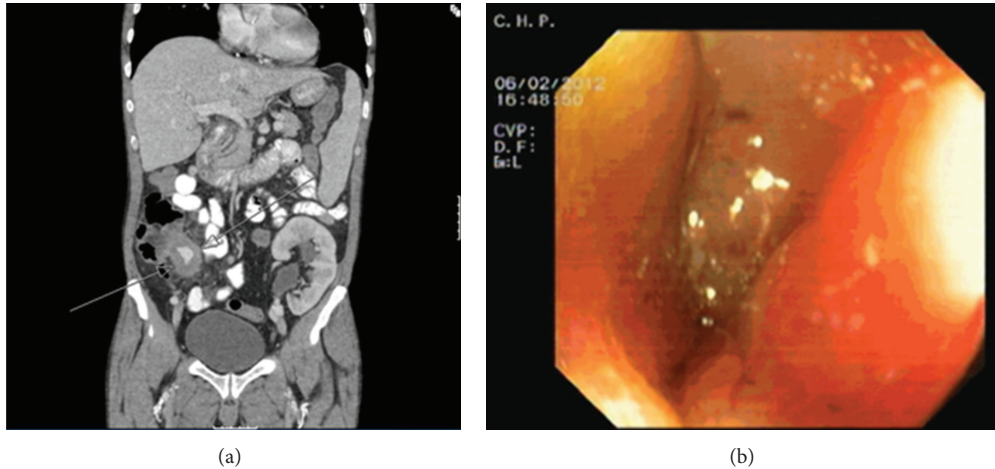

FIGURE 1: (a) Abdominal CT showing terminal ileitis. (b) Colonoscopy showing congestion and hyperemia of ileocecal valve.

kidney transplantation was performed in 2007. Both were from cytomegalovirus (CMV) positive donors and the recipient was CMV positive as well. Initial immunosuppressive therapy was daclizumab, prednisolone, MMF, and tacrolimus (TAC). In the immediate posttransplant period, there were no surgical or infectious complications, delayed graft function, or acute rejection episodes. Five months after RT, the patient had a CMV infection treated with ganciclovir with success.

Two years later, obstructive acute kidney injury was diagnosed, requiring a urological approach. Graft function stabilized to a serum creatinine (Cr) 2.3 mg/dL.

Five years after RT, in February 2012, he was admitted with mild fever, profuse night sweating, and weight loss of 10% of his body weight, with three months of evolution. In the week prior to admission, he complained of pain in the right iliac fossa. The patient had no diarrhea, urinary symptoms, graft pain or other complaints. He had no recent travel history or known TB exposure. Analytical study revealed an elevated C-reactive protein (CRP = 70 mg/L), no anemia or leukocytosis, acute graft dysfunction, or other abnormalities. Serological study was negative, including viral hepatitis and HIV. Tuberculin skin testing was negative. Chest and abdominal X-ray and abdominal ultrasonography showed no abnormalities. Abdominal tomography (CT) was performed and showed terminal ileitis (Figure 1(a)). Colonoscopy revealed congestion and hyperemia of the ileocecal valve (ICV) with two small erosions (Figure 1(b)). ICV biopsy showed large bowel mucosa with irregularities of the surface epithelium and focal erosions, edema and congestion of the corium with mild to moderate inflammatory infiltrate.

No viral inclusions, granulomas, or other morphological changes were identified, and Ziehl-Neelsen was negative. Polymerase chain reaction (PCR) for the diagnosis of TB on the biopsy tissue was positive.

Antituberculosis (anti-TB) therapy was started with rifampicin, isoniazid, pyrazinamide, and ethambutol, with clinical improvement. There was a need to increase by 7 times

the dose of TAC, after the introduction of Rifampicin, without rejection episodes.

Nine months later, the patient is asymptomatic and the examination of the small bowel transit and colonoscopy showed no abnormalities and no evidence of reinfection.

3. Case 2

A 53-year-old woman, inactive carrier of hepatitis B and ESRD secondary to membranoproliferative glomerulonephritis, was on HD since 1984. She underwent a deceased kidney transplantation in 2007, (CMV donor+/recipient+). Initial immunosuppressive therapy was daclizumab, prednisolone, MMF, and TAC. There were no delayed graft function, acute rejection episodes, and surgical or infectious complications and renal allograft function remained normal.

Three years after RT, in February 2010, an episode of intestinal obstruction was documented and assumed as secondary to adhesions. Laparotomy was performed and showed few small bowel and colon loops with a whitish appearance and nodular structures of 5 mm in diameter along the ICV. Partial resection of the ileum was done. Histological examination revealed nonnecrotizing epithelioid granulomas in the ileum's subserosa (Figures 2(a) and 2(b)) and a mesenteric nodule showed a necrotizing nongranulomatous inflammation, and Ziehl-Neelsen was negative. After a short period of paucity of abdominal complaints, the patient suffered low-grade fever, pain in the lower abdomen, alternating constipation, and no hemorrhagic diarrhea.

Two months later, in April 2010, she was readmitted with high fever (38.8°C), anorexia, and diffuse abdominal tenderness, especially at the right iliac fossa. Analytic study revealed leukocytosis (12.750/ μ L), elevated CRP (58 mg/L), without renal graft dysfunction or other abnormalities. Prior pathologic analysis of the intestine was reviewed and PCR analysis was positive for MT. A quadruple therapy consisting of rifampicin, isoniazid, pyrazinamide and ethambutol was started, with favorable evolution. There was a need to

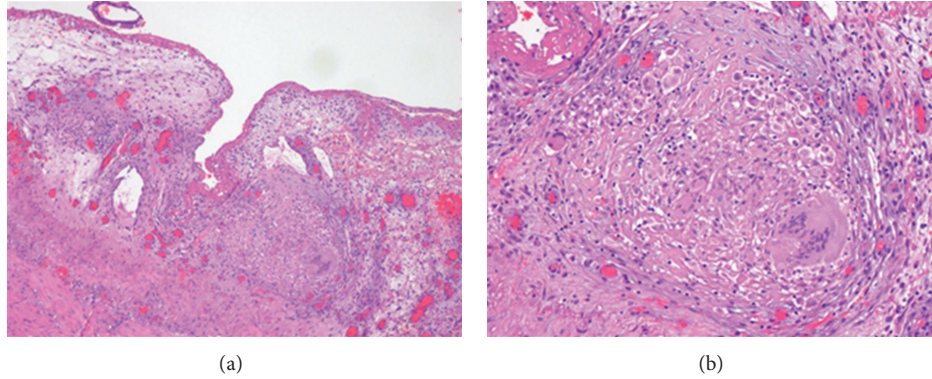

FIGURE 2: (a) Nonnecrotizing epithelioid granulomas in the ileum (subserosa). (b) Nonnecrotizing epithelioid granulomas in the ileum (subserosa).

increase dose of TAC by 5 times, with no rejection episodes. Six months after anti-TB therapy, small bowel transit and colonoscopy showed no pathological changes. After anti-TB therapy suspension, the patient is asymptomatic, with no signs of reinfection.

4. Discussion

Mycobacterium tuberculosis, with a prevalence of 0.3–1.7% in United States and Western Europe, is a well-known opportunistic agent following RT [9]. As previously described, pulmonary disease is the most frequent, but in RT recipients extra-pulmonary and disseminated disease are common and occur in one-third to half of cases [7].

Gastro-intestinal tuberculosis (GITB) is an infrequent manifestation of TB but a potentially lethal one [9]. The prevalence of GITB in RT patients is about 0.2–0.6% (in developing countries), occurring about 50 times more frequently than in general population [8, 10]. It has a higher frequency during the first post-transplant year (32–57% of all cases) [1, 9] and may be related to higher doses of IS used in initial period and during episodes of acute rejection [9]. However, like in our cases, there are reports of GITB occurring several years after RT. Singh and Paterson [1] attribute the lower IS used in RT, compared to other solid organ transplantation, as a reason for this later presentation. Other authors defend that late presentation may be due to a delay in the diagnosis, as nonspecific symptoms, imaging [9], and difficult differential diagnosis (e.g., with Crohn's disease) [11] may be confounders.

In nontransplant population, the most common symptoms of GITB are abdominal pain, anorexia, fever, and change in bowel habits, reflecting a pattern of inflammatory presentation [12]. However, in RT recipients gastrointestinal bleeding, fever, and abdominal pain are the most frequent complaints revealing a predominant ulcerative feature of the disease and reflecting the decreased inflammatory response in immunocompromised patients [12]. Intestinal obstruction, as presented in case 2, is an extremely rare presentation of

GITB in RT patients [11], reflecting an indolent evolution leading to late diagnosis.

Radiological findings of GITB include mucosal nodularity or ulceration, particularly of the terminal ileum. CT may demonstrate inflammation, ascites, and lymphadenopathy [13, 14]. These radiographic features are nonspecific and may mimic neoplastic, inflammatory or infectious diseases caused by nontuberculous bacteria, virus, or parasites [1, 13]. As described in our patients, the ileocecal region is the most frequently affected in GITB, with the ileocecal and jejunoileal regions comprising >75% of GITB in the general population [1, 13].

Definitive diagnosis of TB involves the isolation of MT but microbiological confirmation is often hard to accomplish, due to difficulty in obtaining suitable tissue samples, low sensitivity of direct microbiological examination, and prolonged time for cultural results (up to six weeks) [15].

In immunosuppressed patients (such as transplant candidates on dialysis or RT recipients), skin anergy is frequent, tuberculin skin testing is often negative [16], and the use of invasive diagnostic techniques, such as bronchoscopy and tissue biopsy, is almost universal. Colonoscopy is less invasive and allows observation of the mucosa and biopsy of suspicious lesions. Colonoscopic findings include ulcers with variable dimensions (from a few millimeters to several centimeters) [17], small diverticula (3–5 mm), sessile polyps, nodules, and mucosal strictures [12, 18].

Endoscopic distinction between GITB and Crohn's disease is extremely difficult and PCR may be useful in differential diagnosis [19]. PCR may be used to identify MT in blood, urine [18], stool cultures [20] and tissue samples. DNA amplification using PCR allows rapid and accurate diagnosis of infections due to organisms that require cellular or complex medium culture, prolonged incubation times or for those in which culture is too insensitive [17]. However, these are expensive techniques that require expertise and may not differentiate between an active infection and a latent or dead MT organism during antibiotic treatment [21].

Several risk factors have been associated with GITB in immunocompromised RT patients [9]. Longer time on

HD (due to immunosuppressive effects of ESRD and HD) [22–24], pretransplant diabetes mellitus, and chronic liver disease [6, 25] have been pointed as risk factors for developing post-transplant TB. Opportunistic infections (such as caused by CMV, *Pneumocystis jiroveci*, and *Nocardia*) [6, 26] after RT and the presence [22, 25] and number [23] of acute rejection episodes (with IS augmentation) were also associated with increased risk of TB.

Immunosuppressive therapy, by tapering the function of cell-mediated immunity, may contribute to reactivation of latent infections. The use of CyA during the first posttransplant year [6, 25] and the newer IS agents, such as monoclonal and polyclonal antibodies [27–30], have been associated with TB reactivation.

Several risk factors were identified in our patients. In both, induction therapy with daclizumab (anti-CD25 monoclonal antibody), immunosuppressive regimen that included calcineurin inhibitors in both patients, and infectious complications (CMV infection in case 1 and hepatitis B in case 2) may have contributed to increased risk of TB. Additionally, in case 2, a long time on dialysis prior to RT (24 years) predisposed her to MT infection.

In immunosuppressed patients, TB is frequent and rapidly disseminates. Anti-TB therapy should be instituted as early as possible, when there is a high degree of clinical suspicion, even in the absence of isolation of MT [31]. The TB treatment proposed for kidney transplant patients is the same initial quadruple therapy used in general population, comprising the administration of isoniazid, rifampicin, ethambutol and pyrazinamide for 2 months, followed by administration of isoniazid and rifampicin for a minimum period of 4 months [1, 31–34].

Anti-TB treatment involves risks and toxic hepatitis is one of the major problems [35]. Rifampicin, a first-line antimycobacterial agent, is an inducer of the cytochrome P450 (CYP450) enzyme and increases calcineurin-inhibitor metabolism [32]. Rifampicin association may decrease by 2–5-fold cyclosporine [33] and by 4–10-fold TAC [34] serum concentrations and predispose RT recipients to acute rejection. A careful monitoring and adjustment of calcineurin inhibitors trough concentrations is warranted to avoid rejection and toxicity. Quinolones have been used as a viable alternative to Rifampicin, with the advantage of avoiding increases in the dose of immunosuppressants, and, consequently, increases in the costs of therapy [27].

Although treatable, GITB is potentially lethal [1]. In RT, mortality associated with GITB is extremely high and varies between 20% and 30% [1, 35]. Early diagnosis is fundamental for successful treatment.

In conclusion, the difficulty to make the diagnosis of GITB and the high mortality associated with this infectious disease in RT patients require that rigorous diagnostic investigation should be conducted, in order to allow the early institution of anti-TB therapy. Tuberculosis colitis must always be taken into account when treating RT patients with gastro-intestinal symptoms, especially in the presence of other comorbidities and risk factors.

References

- [1] N. Singh and D. L. Paterson, “*Mycobacterium tuberculosis* infection in solid-organ transplant recipients: impact and implications for management,” *Clinical Infectious Diseases*, vol. 27, no. 5, pp. 1266–1277, 1998.
- [2] O. Len and A. Pahissa, “Infecciones transmitidas por el donante,” *Enfermedades Infecciosas y Microbiología Clínica*, vol. 25, no. 3, pp. 204–212, 2007.
- [3] American Society of Transplantation, “*Mycobacterium tuberculosis*,” *American Journal of Transplantation*, vol. 4, no. S10, pp. 37–41, 2004.
- [4] J. Perdigão, R. Macedo, C. Silva et al., “Tuberculosis drug-resistance in Lisbon, Portugal: a 6-year overview,” *Clinical Microbiology and Infection*, vol. 17, no. 9, pp. 1397–1402, 2011.
- [5] F. J. De Paula, L. S. Azevedo, L. B. Saldanha, L. E. Ianhez, and E. Sabbaga, “Tuberculosis in renal transplant patients,” *Revista do Instituto de Medicina Tropical de Sao Paulo*, vol. 29, no. 5, pp. 268–275, 1987.
- [6] G. T. John, V. Shankar, A. M. Abraham, U. Mukundan, P. P. Thomas, and C. K. Jacob, “Risk factors for post-transplant tuberculosis,” *Kidney International*, vol. 60, no. 3, pp. 1148–1153, 2001.
- [7] J. Eastwood, C. Corbishley, and J. Grange, “Tuberculosis and the kidney,” *Journal of the American Society of Nephrology*, vol. 12, pp. 1307–1314, 2001.
- [8] M. R. Ardalán, M. M. Shoja, and K. Ghabili, “Concomitant pulmonary tuberculosis and tuberculous appendicitis in a recipient of a renal transplant: a case report,” *Journal of Medical Case Reports*, vol. 5, article 191, 2011.
- [9] O. Jarrett, S. A. Grim, E. Benedetti, and N. M. Clark, “Gastrointestinal tuberculosis in renal transplant recipients: case report and review of the literature,” *Transplant Infectious Disease*, vol. 13, no. 1, pp. 52–57, 2011.
- [10] W. Y. Qunibi, M. B. Al-Sibai, S. Taher et al., “Mycobacterial infection after renal transplantation—report of 14 cases and review of the literature,” *Quarterly Journal of Medicine*, vol. 77, no. 282, pp. 1039–1060, 1990.
- [11] N. Sikalias, K. Alexiou, L. Mountzalia, V. Triantafyllis, G. Efstathiou, and G. Antsaklis, “Acute abdomen in a transplant patient with tuberculous colitis: a case report,” *Cases Journal*, vol. 2, no. 12, article 9305, 2009.
- [12] K. D. Horvath and R. L. Whelan, “Intestinal tuberculosis: return of an old disease,” *American Journal of Gastroenterology*, vol. 93, no. 5, pp. 692–696, 1998.
- [13] E. Yilmaz, A. Balci, S. Sal, and H. Cakmakci, “Tuberculous ileitis in a renal transplant recipient with familial mediterranean fever: gray-scale and power Doppler sonographic findings,” *Journal of Clinical Ultrasound*, vol. 31, no. 1, pp. 51–54, 2003.
- [14] A. Mohapatra, G. Basu, I. Sen et al., “Tuberculosis in a renal allograft recipient presenting with intussusception,” *Indian Journal of Nephrology*, vol. 221, no. 1, pp. 52–56, 2012.
- [15] M. Niewczasz, J. Ziolkowski, Z. Rancewicz et al., “Tuberculosis in patients after renal transplantation remains still a clinical problem,” *Transplantation Proceedings*, vol. 34, no. 2, pp. 677–679, 2002.
- [16] K. F. Woeltje, A. Mathew, M. Rothstein, S. Seiler, and V. J. Fraser, “Tuberculosis infection and anergy in hemodialysis patients,” *American Journal of Kidney Diseases*, vol. 31, no. 5, pp. 848–852, 1998.

- [17] S. Shah, V. Thomas, M. Mathan et al., "Colonoscopic study of 50 patients with colonic tuberculosis," *Gut*, vol. 33, no. 3, pp. 347–351, 1992.
- [18] P. Martínez Tirado, M. López De Hierro Ruiz, R. Martínez García et al., "Intestinal tuberculosis. A diagnostic challenge," *Journal of Gastroenterology and Hepatology*, vol. 26, no. 6, pp. 351–354, 2003.
- [19] H. T. Gan, Y. Q. Chen, Q. Ouyang, H. Bu, and X. Y. Yang, "Differentiation between intestinal tuberculosis and Crohn's disease in endoscopic biopsy specimens by polymerase chain reaction," *American Journal of Gastroenterology*, vol. 97, no. 6, pp. 1446–1451, 2002.
- [20] A. El Khéchine, M. Henry, D. Raoult, and M. Drancourt, "Detection of *Mycobacterium tuberculosis* complex organisms in the stools of patients with pulmonary tuberculosis," *Microbiology*, vol. 155, no. 7, pp. 2384–2389, 2009.
- [21] S. Honoré-Bouakline, J. P. Vincensini, V. Giacuzzo, P. H. Lagrange, and J. L. Herrmann, "Rapid diagnosis of extrapulmonary tuberculosis by PCR: impact of sample preparation and DNA extraction," *Journal of Clinical Microbiology*, vol. 41, no. 6, pp. 2323–2329, 2003.
- [22] A. Basiri, S. M. Hosseini-Moghaddam, N. Simforoosh et al., "The risk factors and laboratory diagnostics for post renal transplant tuberculosis: a case-control, country-wide study on definitive cases," *Transplant Infectious Disease*, vol. 10, no. 4, pp. 231–235, 2008.
- [23] A. Basiri, S. M. Hosseini Moghaddam, N. Simforoosh et al., "Risk factors and laboratory diagnostics for post renal transplant tuberculosis: a case-controlled, country-wide study on definitive cases," *Tanaffos*, vol. 5, no. 1, pp. 19–24, 2006.
- [24] R. Ram, G. Swarnalatha, N. Prasad, and K. V. Dakshinamurty, "Tuberculosis in renal transplant recipients," *Transplant Infectious Disease*, vol. 9, no. 2, pp. 97–101, 2007.
- [25] C. H. Chen, J. D. Lian, C. H. Cheng, M. J. Wu, W. C. Lee, and K. H. Shu, "*Mycobacterium tuberculosis* infection following renal transplantation in Taiwan," *Transplant Infectious Disease*, vol. 8, no. 3, pp. 148–156, 2006.
- [26] G. T. John, V. Shankar, G. Talaulikar et al., "Epidemiology of systemic mycoses among renal-transplant recipients in India," *Transplantation*, vol. 75, no. 9, pp. 1544–1551, 2003.
- [27] P. Muñoz, C. Rodríguez, and E. Bouza, "*Mycobacterium tuberculosis* infection in recipients of solid organ transplants," *Clinical Infectious Diseases*, vol. 40, no. 4, pp. 581–587, 2005.
- [28] F. Mencarelli and S. Marks, "Non-viral infections in children after renal transplantation," *Pediatric Nephrology*, vol. 27, pp. 1465–1476, 2012.
- [29] R. B. Ettenger, "Antibody therapy as an induction regimen in pediatric renal transplantation," *Transplantation Proceedings*, vol. 31, no. 6, pp. 2677–2678, 1999.
- [30] D. P. Puliyaanda, D. M. Stablein, and V. R. Dharnidharka, "Younger age and antibody induction increase the risk for infection in pediatric renal transplantation: a NAPRTCS report," *American Journal of Transplantation*, vol. 7, no. 3, pp. 662–666, 2007.
- [31] J. Lopes, J. Guerra, A. Santana et al., "Tuberculose em doentes transplantados renais," *Revista Portuguesa de Nefrologia e Hipertensão*, vol. 19, no. 3, pp. 163–168, 2005.
- [32] C. K. Finch, C. R. Chrisman, A. M. Baciewicz, and T. H. Self, "Rifampin and rifabutin drug interactions: an update," *Archives of Internal Medicine*, vol. 162, no. 9, pp. 985–992, 2002.
- [33] Y. H. Kim, Y. R. Yoon, Y. W. Kim, J. G. Shin, and I. J. Cha, "Effects of rifampin on cyclosporine disposition in kidney recipients with tuberculosis," *Transplantation Proceedings*, vol. 30, no. 7, pp. 3570–3572, 1998.
- [34] R. Y. Chenhsu, C. C. Loong, M. H. Chou, M. F. Lin, and W. C. Yang, "Renal allograft dysfunction associated with rifampin-tacrolimus interaction," *Annals of Pharmacotherapy*, vol. 34, no. 1, pp. 27–31, 2000.
- [35] A. Yıldız, M. S. Sever, and A. Türkmen, "Tuberculosis after renal transplantation: experience of one Turkish centre," *Nephrology Dialysis Transplantation*, vol. 13, pp. 1872–1875, 1998.