

http://dx.doi.org/10.3346/jkms.2016.31.3.397 • J Korean Med Sci 2016; 31: 397-402

Ultrasonographic Characteristics of the Follicular Variant Papillary Thyroid Cancer according to the Tumor Size

Eon Ju Jeon,¹ Young Ju Jeong,² Sung Hwan Park,² Chang Ho Cho,³ Ho Sang Shon,¹ and Eui Dal Jung¹

¹Department of Internal Medicine, Catholic University of Daegu School of Medicine, Daegu, Korea; ²Department of Surgery, Catholic University of Daegu School of Medicine, Daegu, Korea; ³Department of Pathology, Catholic University of Daegu School of Medicine, Daegu, Korea

Received: 27 May 2015 Accepted: 9 November 2015

Address for Correspondence: Eui Dal Jung, MD Department of Internal Medicine, Catholic University of Daegu School of Medicine, 33 Duryugongwon-ro 17-gil, Nam-gu, Daegu 42472, Korea E-mail: jed15@cu.ac.kr Follicular variant papillary thyroid cancer (FVPTC) is the second most common subtype after conventional PTC. We compared ultrasonographic (US) features of FVPTC to those of conventional PTC according to tumor size. We reviewed US findings, pathologic reports, and medical charts of 249 PTC patients with surgically proven disease (83 FVPTCs, 166 conventional PTCs) at our institution from January 2007 to December 2012. FVPTCs were divided into PTC-like and follicular neoplasm (FN)-like based on sonographic characteristics. PTC-like features were defined as having at least one malignant feature (taller-than-wide shape, infiltrative margin, marked hypoechogenicity, and micro-calcifications), whereas FN-like cancers showed oval solid features without malignant features. FVPTCs showed a higher rate of FN-like features than conventional PTCs. Of 166 conventional PTCs, 13 (7.8%) had FN-like features and 153 (92.2%) had PTC-like features, whereas of the 83 FVPTCs, 31 (37.3%) had FN-like features and 52 (62.7%) had PTC-like features. Macro-FVPTCs showed a higher rate of FN-like features than micro-FVPTCs (P < 0.001). Of 21 macro-FVPTCs, 18 (85.7%) had FN-like features and 3 (14.3%) had PTC-like features, whereas of the 62 micro-FVPTCs, 13 (21%) had FN-like features and 49 (79%) had PTC-like features. There were no differences in multifocality, extrathyroidal invasion, and lymph node metastasis between PTC-like FVPTCs and FN-like FVPTCs. FVPTCs showed fewer sonographic malignant features than conventional PTCs. In particular, FVPTCs larger than 1 cm had a more frequent benign sonographic appearance. Therefore, if fine-needle aspiration result is suspicious for PTC in a nodule larger than 1 cm with no suspicious US features, the possibility of FVPTC might be considered.

Keywords: Follicular Variant; Papillary; Thyroid Neoplasms

INTRODUCTION

Thyroid nodules are a common clinical problem, and differentiated thyroid cancer is becoming increasingly prevalent (1). Approximately 90% of thyroid cancer cases are well differentiated, and are usually classified as papillary thyroid carcinoma (PTC) or follicular thyroid carcinoma based on the predominant histology (2). Many variants of PTC have been described, including oncocytic, tall-cell, columnar-cell, diffuse-sclerosing, encapsulated, and follicular variants (3). Follicular variant PTC (FVPTC) is the second most common variant of PTC and variably accounts for 9% to 50% of all PTCs following conventional PTC, which is the most common type of thyroid cancer (4-6). FVPTC is composed predominantly of follicular architecture, which is lined by cells with nuclear features of PTC (7). Nevertheless, because it behaves clinically like PTC, it is classified as a subtype of PTC in the International Histological Classification of Tumors by the World Health Organization (8).

With the increasing incidence of thyroid cancer, FVPTC has been increasingly diagnosed in recent years. This increase in

incidence may be due largely to increased detection of small nonpalpable nodules by thyroid US or other imaging modalities. Therefore, the incidence of papillary thyroid microcarcinoma (PTMC), defined as a PTC with a maximum diameter of 1 cm or less, has increased rapidly and a similar increase in micro-FVPTC is expected. However, the clinical behavior and outcomes of FVPTC remain controversial (4,6,9-14). In addition, cytologic diagnosis of FVPTC using fine-needle aspiration (FNA) can be difficult owing to the paucity of nuclear changes of PTC and overlapping features with other follicular-derived lesions (15).

Many clinical studies have reported relatively consistent sonographic findings of thyroid malignancy, especially for PTCs (16-18); however, the sonographic features of FVPTC are not established. Some studies reported that FVPTC has a relatively benign appearance and is more similar to a follicular neoplasm than PTC on ultrasonography (US) (19-21). To date, there are few studies of US features of FVPTC according to tumor size.

Therefore, in this study, we compared US features of FVPTC to those of conventional PTC according to tumor size.

MATERIALS AND METHODS

Subjects

All patients who underwent thyroidectomy and were finally diagnosed with PTC at our hospital between January 2007 and December 2012 were searched and a total of 249 cases (83 FVPTCs, 166 conventional PTCs) were included in statistical analysis for this study. A propensity score matching method was used for matching with age and sex as confounding variables, and logit was used to indicate the maximum width of the caliper for which matching should be done. The caliper size was 0.145 and the matching ratio was 1:2.

Thyroid ultrasonography

The sonographic findings of these thyroid nodules were retrospectively reviewed and clinical information was obtained from the medical records. The US images were analyzed retrospectively in a review by one endocrinologist (J.E.D.) with 10 years of experience in evaluating thyroid nodules. Ultrasound examinations were performed with a Philips HD 11 ultrasound system (Philips Healthcare, USA) equipped with a 5- to 12-MHz linear array transducer. The scanning protocol for all cases included both transverse and longitudinal real-time imaging of the thyroid nodules.

Each lesion was described using the sonographic features, including echogenicity, margin, shape, and presence of calcifications. The echogenicity of the tumor was compared with that of adjacent thyroid parenchyma. Malignant sonographic features were defined as marked hypoechogenicity (echogenicity lower than that of the surrounding strap muscle), irregular margins, a taller-than-wide shape (greater in the anteroposterior dimension than the transverse dimension in any plane), and microcalcification (tiny, punctate echogenic foci of 1 mm or less either with or without posterior shadowing). We classified

the nodules as malignant even if only one of these suspicious sonographic features was present (16). Clinicopathologic variables such as tumor size, extrathyroidal invasion, and lymph node metastasis were evaluated. PTMC was defined as a tumor that measured ≤ 1 cm in diameter. Follicular neoplasm (FN)like nodules were defined as having no accepted malignant feature (Fig. 1). PTC-like nodules were defined as having at least one accepted malignant feature (Fig. 2). The tumor-node-metastasis (TNM) stage of the tumor was determined using criteria from the 7th edition of the American Joint Committee on Cancer staging manual (22).

Statistical analysis

Comparison of mean values for the two groups was performed with *t*-test or Mann-Whitney U-test, as appropriate. The categorical variables are presented as numbers and percentages, and were compared using the chi-square test or Fisher exact test. P < 0.05 was considered statistically significant. All statistical analyses were performed using SPSS version 18.0 for Windows (SPSS Inc., Chicago, IL, USA).

Ethics statement

The institutional review board of the Daegu Catholic University Hospital reviewed and approved the protocol of this study (IRB approval number; CR-15-027). The need for informed consent was waived by the board.

RESULTS

Comparisons of clinicopathologic findings of FVPTC and conventional PTC

Clinicopathologic characteristics of FVPTCs and conventional PTCs are summarized in Table 1. A total of 249 patients were included, 83 patients in the FVPTC group and 166 in the con-

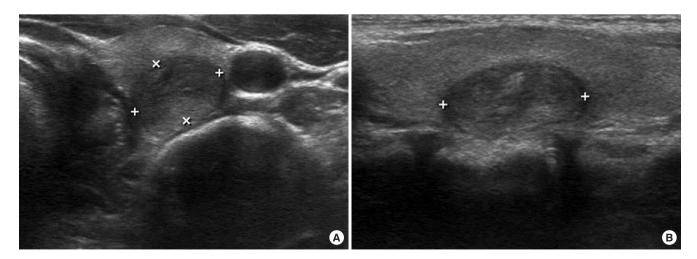

Fig. 1. Ultrasonographic findings of thyroid in a 35-year-old woman with FN-like follicular variant papillary thyroid cancer. The nodule shows no malignant suspicious US findings in transverse view (A) and longitudinal view (B).

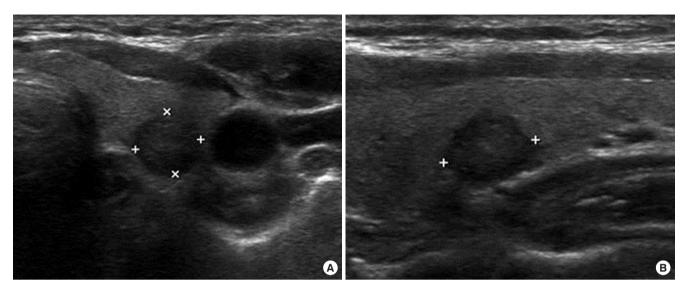

Fig. 2. Ultrasonographic findings of thyroid in a 55-year-old woman with PTC-like follicular variant papillary thyroid cancer. The nodule shows marked hypoechogenicity and irregular infiltrated margin in transverse view (A) and longitudinal view (B).



Variables	FVPTC (n = 83)	Conventional PTC (n = 166)	P value
Age, yr	46.70 ± 9.42	46.93 ± 10.20	0.861
Gender, M/F	10 (12.0)/73 (88.0)	24 (14.5)/142 (85.5)	0.602
Tumor size, cm	0.90 ± 1.11	0.74 ± 0.67	0.236
Micro/Macro PTC	62 (74.7)/21 (25.3)	134 (80.7)/32 (19.3)	0.274
AJCC TNM staging Stage I Stage II Stage III	74 (89.2%) 2 (2.4%) 7 (8.4%)	122 (73.5%) 0 (0.0%) 44 (26.5%)	0.001
FNAC result (follicular lesion or atypical/PTC)	23 (27.7)/60 (72.3)	21 (12.7)/145 (87.3)	0.003
Multiplicity	16 (19.3)	36 (21.7)	0.659
Extrathyroidal invasion	5 (6.0)	40 (24.1)	< 0.001
Central LN Mets	8 (9.6)	61 (36.7)	< 0.001
Distant Mets	0 (0.0)	0 (0.0)	NA
Hashimoto's thyroiditis	8 (9.6)	21 (12.7)	0.485

Data are mean ± standard deviation. n, number of patients; AJCC, American Joint Committee on Cancer; FNAC, fine-needle aspiration cytology; LN, lymph node; Mets, metastasis; FV, follicular variant; PTC, papillary thyroid cancer; NA, non available.

ventional PTC group. There was no significant difference in age and gender between the two groups. The size of the tumor was not significantly different between the two groups: 0.90 ± 1.11 cm in FVPTC patients and 0.74 ± 0.67 cm in PTC patients (P =0.236). Micro- PTC was more common than macro-PTC in both groups (74.7% vs. 80.7%, P = 0.274). The conventional PTC group had significantly higher central lymph node metastasis (36.7% vs. 9.6%, P < 0.001) and extrathyroidal invasion (24.1% vs. 6.0%, P < 0.001) than the FVPTC group. The majority of FVPTCs (72.3%) were defined as suspicious for PTC by FNA.

Comparisons of sonographic findings of FVPTC and conventional PTC

Sonographic features of an irregular margin (40.4% vs. 19.3%, P = 0.001) and marked hypoechogenicity (84.9% vs. 60.2%, P < 0.001) were more frequent in conventional PTCs than FVPTCs

Table 2. Comparisons of sonographic findings of FVPTC and conventional PTC

Variables	FVPTC (n = 83)	Conventional PTC (n = 166)	P value
Sonographic			
Marked hypoechogenicity	50 (60.2)	141 (84.9)	< 0.001
Irregular margin	16 (19.3)	67 (40.4)	0.001
Taller than wide shape	8 (9.6)	16 (9.6)	0.582
Calcification	11 (13.3)	38 (22.9)	0.071
FN-like/PTC-like	31 (37.3)/52 (62.7)	13 (7.8)/153 (92.2)	0.001

n, number of patients; FN, follicular neoplasm; FV, follicular variant; PTC, papillary thyroid cancer.

(Table 2). An irregular margin was less common in FVPTCs than conventional PTCs (19.3% vs. 40.4%, P = 0.001). Taller-than-wide shape (9.6% vs. 9.6%, P = 0.582) and microcalcification (13.3% vs. 22.9%, P = 0.071) were not significantly different between FVPTCs and conventional PTCs. A total 31 of 83 FVPTCs (37.3%) did not have sonographic malignant features, compared with

Variables	No. (%) of FV PTC (n = 83)		<i>P</i> value
Vallabies	Micro- (n = 62)	Macro- (n = 21)	r value
Sonographic			
Marked hypoechogenicity	48 (77.4)	2 (9.5)	< 0.001
Irregular margin	15 (24.2)	1 (4.8)	0.060
Microcalcification	11 (17.7)	0 (0.0)	0.058
Taller than wide shape	8 (12.9)	0 (0.0)	0.193
FN-like/PTC-like	13 (21.0)/49 (79.0)	18 (85.7)/3 (14.3)	< 0.001

Table 3-1. Sonographic findings of FVPTC according to tumor	size
---	------

n, number of patients; FN, follicular neoplasm; FV, follicular variant; PTC, papillary thyroid cancer.

Table 3-2. Sonographic findings of conventional PTC according to tumor size

Variables	No. (%) of conventional PTC (n = 166)		<i>P</i> value
Variables	Micro- (n = 134)	Macro- (n = 32)	r value
Sonographic			
Marked hypoechogenecity	118 (88.1)	23 (71.9)	0.026
Irregular margin	48 (35.8)	19 (59.4)	0.015
Microcalcification	25 (18.7)	13 (34.2)	0.008
Taller than wide shape	14 (10.4)	2 (6.3)	0.368
FN-like/PTC-like	10 (19.0)/124 (81.0)	3 (9.4)/29 (90.6)	0.475

n, number of patients; FN, follicular neoplasm; FV, follicular variant; PTC, papillary thyroid cancer.

only 13 of 166 conventional PTCs (7.8%, P = 0.001).

Ultrasonographic features according to the size of the tumor

We evaluated the US features of FVPTCs according to the size of the tumor in a pathologic diagnosis. In the patients with macro-FVPTC (i.e., tumors larger than 1 cm) the sonographic feature of marked hypoechogenicity was significantly less common than for micro-FVPTC (9.5% vs. 77.4%, P < 0.001; Table 3-1). Sonographic features of irregular margin (24.2% vs. 4.8%, P = 0.060), microcalcification (17.7% vs. 0.0%, P = 0.058), and taller-thanwide (12.9% vs. 0.0%, P = 0.193) were not significantly different between the groups. Of the 62 micro-FVPTCs, 13 (21%) had FNlike features and 49 (79%) had PTC-like features. Of the 21 macro-FVPTCs, 18 (85.7%) had FN-like features and 3 (14.3%) had PTC-like features. However, in the comparison of US features of PTCs according to the size of the tumor, 124 of the 134 micro-PTCs (81%) and 29 of the 32 macro-PTCs (90.6%) had PTC-like features (Table 3-2). Unlike the results for FVPTCs, the conventional PTC group showed PTC-like features in US regardless of the size of the tumor.

Comparisons of clinicopathologic characteristics of FNlike and PTC-like FVPTC

There were 31 patients in the FV-like group and 52 patients in the PTC-like group of FVPTCs (Table 4). Multifocality, extrathyroidal invasion, and lymph node metastasis were not significantly different between PTC-like FVPTCs and FN-like FVPTCs. Table 4. Comparisons of clinicopathologic of FN-like and PTC-like FVPTC

Variables	FN-like (n = 31)	PTC-like (n = 52)	P value
Multiplicity	7 (22.6)	9 (17.3)	0.556
Extrathyroidal invasion	1 (3.2)	4 (7.7)	0.379
Central LN Mets	2 (6.5)	6 (11.6)	0.364
Distant Mets	0 (0.0)	0 (0.0)	NA

n, number of patients; LN, lymph node; Mets, metastasis FN, follicular neoplasm; FV, follicular variant; PTC, papillary thyroid cancer; NA, non available.

DISCUSSION

In the present study, FVPTCs showed a lower frequency of sonographically malignant features than conventional PTCs. Especially, FVPTCs larger than 1 cm had a more common benign sonographic appearance. As a very common variant of PTC, FVPTC has been increasingly diagnosed with the dramatic increasing incidence of PTC (1). This may be due to the increased use of neck US and early diagnosis (23). Despite the high incidence, the clinical behavior and outcomes of FVPTC remain controversial, making it challenging to establish a standard treatment strategy (4,6,9-14). Most published studies involved a small sample size and a short mean duration of follow-up. In a recent large population-based study, Yu et al. (14) reported that the clinical behavior of FVPTC larger than 1 cm is unique and represents an intermediate entity with clinical features that are between those of conventional PTC and follicular thyroid carcinoma (FTC). Interestingly, despite the variations in clinical behavior, the long-term outcome of these patients remains excellent and similar to that of conventional PTC. In addition, total thyroidectomy and radioiodine ablation significantly improved the disease-specific survival in patients with conventional PTC, but did not benefit the survival of FVPTC and FTC patients (14). Based on current evidence, the overall management and prognosis of FVPTC would be assumed to be similar to that of conventional PTC. However, it is still important to diagnose and differentiate FVPTC clinically and pathologically until any consensus is reached.

As mentioned earlier, FVPTC is known to have a relatively benign appearance on ultrasonography, more similar to that of follicular neoplasm than PTC (19-21). However, there are few studies comparing the sonographic characteristics of FVPTC with those of conventional PTC. Yoon et al. (24) attempted to establish the sonographic findings of FVPTC and assess the role of preoperative FNA biopsy. The common sonographic findings of FVPTC were hypoechoic (51.9%), well-defined margins (51.9%), an oval shape (63%), and no microcalcifications (85.2%). Nevertheless, most lesions were correctly classified as malignant by both US and FNA biopsy. In our study, the sonographic findings of FVPTC patients were hypoechoic (60.2%), well-defined margins (80.7%), an oval shape (90.4%), and no microcalcifications (86.7%) (Table 2). Kim et al. (25) reported the sonographic features of FVPTC in comparison with conventional PTCs. The sonographic features of a taller-than-wide shape (5% vs. 22%), a spiculated margin (7% vs. 32%), marked hypoechogenicity (5% vs. 38%), and microcalcification (7% vs. 24%) were less common in FVPTCs than in conventional PTCs (all P < 0.05). In this study, marked hypoechogenicity was observed in the majority of FVPTCs and conventional PTCs (60.2% vs. 84.9%, P < 0.001).

At the present time, the incidence of PTMC (defined as thyroid tumor ≤ 1 cm in diameter) has increased. Therefore, we performed a comparison of US features between micro- and macro-FVPTC. Among the patients with FVPTC, the sonographic feature of marked hypoechogenicity was significantly less frequent in macro- than micro-FVPTCs (9.5% vs. 77.4%, P < 0.001). In the patients with macro-FVPTC, the FVPTCs were relatively lower when malignant components are present (14.3% vs. 79.0%, P < 0.001). In contrast, the conventional PTC group showed PTClike features in US regardless of the size of the tumor (81% in micro-PTC vs. 90.6% in macro-PTC, P = 0.475). Based on this result, it may be hard to find differences among FVPTCs on US in cases of microcarcinoma.

In the most recent study, Rhee et al. (26) reported that patients with FVPTC with malignant US features (taller-than-wide shape, infiltrative margin, marked hypoechogenicity, and micro- or macrocalcifications) have a worse prognosis (e.g., lymph node metastasis, higher stage) than patients with FVPTC without malignant US features. FVPTCs were divided into PTC-like and FN-like groups based on US findings. PTC-like nodules were defined as having at least one accepted malignant feature. These authors suggested that US might help to predict the behavior of FVPTC. However, in our data, multifocality, extrathyroidal invasion, and lymph node metastasis were not significantly different between PTC-like FVPTCs and FN-like FVPTCs.

Our study had some limitations. First, this retrospective analysis was limited by the small sample size. In addition, the prevalence of PTC variants in Korea was previously reported as 6.7% (27,28). A large-scale prospective study would overcome these limitations. Second, although cytology specimens were evaluated by experienced pathologists, they did not use the defined criteria of the Bethesda System for Reporting Thyroid Cytopathology (29). This system can promote uniformity in the reporting of thyroid aspirates and is associated with defined risks of malignancy, allowing standardized management algorithms for each diagnosis. Third, FVPTCs were not divided into encapsulated and unencapsulated groups. It may differ from characteristics between two groups on US. Two distinct types of FVPTC are the common (or encapsulated) follicular variant with a less aggressive course and prognosis apparently similar to classical PTC, and the widely invasive (diffuse or multinodular) follicular variant (diffuse FVPTC) with a more aggressive course (30). Therefore, further distinction of US findings of the tumor may

be helpful in order to define the clinical management strategy and prognosis.

In conclusion, FVPTCs showed fewer sonographically malignant features compared with conventional PTCs. In particular, FVPTCs larger than 1 cm had a more common benign sonographic appearance. Our data suggest that the possibility of FVPTC should be considered if the FNA result is suspicious for PTC in a nodule larger than 1 cm with no suspicious US features.

DISCLOSURE

There are no potential conflicts of interest relevant to this article to report.

AUTHOR CONTRIBUTION

Conception and coordination of the study: Jung ED. Consideration of ethical issues: Jeon EJ, Cho CH. Data collection and analysis: Jung ED, Shon HS, Park SW. Statistical analysis: Jeon EJ, Jung YJ. Manuscript approval: all authors.

ORCID

Eon Ju Jeon http://orcid.org/0000-0002-8858-5343 Young Ju Jeong http://orcid.org/0000-0002-7005-0850 Sung Hwan Park http://orcid.org/0000-0002-7225-1250 Chang Ho Cho http://orcid.org/0000-0003-2708-6011 Ho Sang Shon http://orcid.org/0000-0002-7443-9206 Eui Dal Jung http://orcid.org/0000-0003-2905-5382

REFERENCES

- Cooper DS, Doherty GM, Haugen BR, Kloos RT, Lee SL, Mandel SJ, Mazzaferri EL, McIver B, Pacini F, Schlumberger M, et al. Revised American Thyroid Association management guidelines for patients with thyroid nodules and differentiated thyroid cancer. *Thyroid* 2009; 19: 1167-214.
- Jossart GH, Clark OH. Well-differentiated thyroid cancer. *Curr Probl Surg* 1994; 31: 933-1012.
- 3. Kumar PV, Talei AR, Malekhusseini SA, Monabati A, Vasei M. Follicular variant of papillary carcinoma of the thyroid. A cytologic study of 15 cases. *Acta Cytol* 1999; 43: 139-42.
- Zidan J, Karen D, Stein M, Rosenblatt E, Basher W, Kuten A. Pure versus follicular variant of papillary thyroid carcinoma: clinical features, prognostic factors, treatment, and survival. *Cancer* 2003; 97: 1181-5.
- Tielens ET, Sherman SI, Hruban RH, Ladenson PW. Follicular variant of papillary thyroid carcinoma. A clinicopathologic study. *Cancer* 1994; 73: 424-31.
- Lang BH, Lo CY, Chan WF, Lam AK, Wan KY. Classical and follicular variant of papillary thyroid carcinoma: a comparative study on clinicopathologic features and long-term outcome. *World J Surg* 2006; 30: 752-8.
- Rosai J, Carcangiu ML, Delellis RA, eds. Atlas of tumor pathology. Tumors of the thyroid gland. Washington, D.C.: Armed Forces Institute of Pathol-

ogy, 1992, p42-121.

- Hedinger C, Williams ED, Sobin LH, eds. Papillary carcinoma. In: Histological typing of thyroid tumours: World Health Organization international histological classification of tumours. 2nd ed. Berlin: Springer-Verlag, 1988, p9-10.
- 9. Chang HY, Lin JD, Chou SC, Chao TC, Hsueh C. Clinical presentations and outcomes of surgical treatment of follicular variant of the papillary thyroid carcinomas. *Jpn J Clin Oncol* 2006; 36: 688-93.
- Cardenas MG, Kini S, Wisgerhof M. Two patients with highly aggressive macrofollicular variant of papillary thyroid carcinoma. *Thyroid* 2009; 19: 413-6.
- 11. Liu L, Venkataraman G, Salhadar A. Follicular variant of papillary thyroid carcinoma with unusual late metastasis to the mandible and the scapula. *Pathol Int* 2007; 57: 296-8.
- Passler C, Prager G, Scheuba C, Niederle BE, Kaserer K, Zettinig G, Niederle B. Follicular variant of papillary thyroid carcinoma: a long-term follow-up. *Arch Surg* 2003; 138: 1362-6.
- Burningham AR, Krishnan J, Davidson BJ, Ringel MD, Burman KD. Papillary and follicular variant of papillary carcinoma of the thyroid: initial presentation and response to therapy. *Otolaryngol Head Neck Surg* 2005; 132: 840-4.
- 14. Yu XM, Schneider DF, Leverson G, Chen H, Sippel RS. Follicular variant of papillary thyroid carcinoma is a unique clinical entity: a populationbased study of 10,740 cases. *Thyroid* 2013; 23: 1263-8.
- 15. Baloch ZW, Gupta PK, Yu GH, Sack MJ, LiVolsi VA. Follicular variant of papillary carcinoma. Cytologic and histologic correlation. *Am J Clin Pathol* 1999; 111: 216-22.
- Moon WJ, Jung SL, Lee JH, Na DG, Baek JH, Lee YH, Kim J, Kim HS, Byun JS, Lee DH. Benign and malignant thyroid nodules: US differentiation-multicenter retrospective study. *Radiology* 2008; 247: 762-70.
- 17. Chan BK, Desser TS, McDougall IR, Weigel RJ, Jeffrey RB Jr. Common and uncommon sonographic features of papillary thyroid carcinoma. *J Ultrasound Med* 2003; 22: 1083-90.
- Hoang JK, Lee WK, Lee M, Johnson D, Farrell S. US Features of thyroid malignancy: pearls and pitfalls. *Radiographics* 2007; 27: 847-60.
- 19. Komatsu M, Hanamura N, Tsuchiya S, Seki T, Kuroda T. Preoperative diagnosis of the follicular variant of papillary carcinoma of the thyroid: discrepancy between image and cytologic diagnoses. *Radiat Med* 1994; 12:

293-9.

- 20. Rago T, Di Coscio G, Basolo F, Scutari M, Elisei R, Berti P, Miccoli P, Romani R, Faviana P, Pinchera A, et al. Combined clinical, thyroid ultrasound and cytological features help to predict thyroid malignancy in follicular and Hupsilonrthle cell thyroid lesions: results from a series of 505 consecutive patients. *Clin Endocrinol (Oxf)* 2007; 66: 13-20.
- Baloch ZW, Tam D, Langer J, Mandel S, LiVolsi VA, Gupta PK. Ultrasoundguided fine-needle aspiration biopsy of the thyroid: role of on-site assessment and multiple cytologic preparations. *Diagn Cytopathol* 2000; 23: 425-9.
- 22. Edge SB, Byrd DR, Compton CC, Fritz AG, Greene FL, Trotti A 3rd, eds. AJCC cancer staging manual. 7th ed. New York, NY: Springer, 2010.
- 23. Leenhardt L, Bernier MO, Boin-Pineau MH, Conte Devolx B, Maréchaud R, Niccoli-Sire P, Nocaudie M, Orgiazzi J, Schlumberger M, Wémeau JL, et al. Advances in diagnostic practices affect thyroid cancer incidence in France. *Eur J Endocrinol* 2004; 150: 133-9.
- 24. Yoon JH, Kim EK, Hong SW, Kwak JY, Kim MJ. Sonographic features of the follicular variant of papillary thyroid carcinoma. *J Ultrasound Med* 2008; 27: 1431-7.
- 25. Kim DS, Kim JH, Na DG, Park SH, Kim E, Chang KH, Sohn CH, Choi YH. Sonographic features of follicular variant papillary thyroid carcinomas in comparison with conventional papillary thyroid carcinomas. *J Ultrasound Med* 2009; 28: 1685-92.
- 26. Rhee SJ, Hahn SY, Ko ES, Ryu JW, Ko EY, Shin JH. Follicular variant of papillary thyroid carcinoma: distinct biologic behavior based on ultrasonographic features. *Thyroid* 2014; 24: 683-8.
- 27. Park JY, Lee JI, Tan AH, Jang HW, Shin HW, Oh YL, Shin JH, Kim JK, Son YL, et al. Clinical differences between classic papillary thyroid carcinoma and variants. *J Korean Endocr Soc* 2009; 24: 165-73.
- 28. Kim KW. Clinical characteristics of papillary thyroid cancer in Korea. *J Korean Thyroid Assoc* 2010; 3: 111-5.
- 29. Cibas ES, Ali SZ. The Bethesda system for reporting thyroid cytopathology. *Thyroid* 2009; 19: 1159-65.
- 30. Ivanova R, Soares P, Castro P, Sobrinho-Simões M. Diffuse (or multinodular) follicular variant of papillary thyroid carcinoma: a clinicopathologic and immunohistochemical analysis of ten cases of an aggressive form of differentiated thyroid carcinoma. *Virchows Arch* 2002; 440: 418-24.