Expression of CD99 in Pleomorphic Carcinomas of the Lung

Pleomorphic carcinoma of the lung (PCL) is characterized by a mixture of sarcomatoid and carcinoma components, and a poor prognosis. However, no immunophenotype of tumor markers has been characterized in PCL. To charaterize the immunophenotype for CD99 in PCL, we performed an immunohistochemical evaluation of PCLs for thyroid transcription factor-1 (TTF-1), cytokeratin (CK) 7 and 20, and for CD99. CD99 was found to be expressed in both carcinomatous (47%) and sarcomatous components such as spindle cells (92%) and giant cells (57%). In the case of spindle cells, CK7 was expressed in 6 cases (46%) and TTF-1 in 2 cases (15%), whereas for giant cells CK7 was expressed in 8 cases (57%) and TTF-1 in one case (7%). However, CK20 was not expressed in either the carcinomatous or sarcomatous components in any case. Thus, CD99 was found to be widely expressed in both sarcomatous and carcinoma component in PCL. A clinicopathological analysis showed no direct correlation between the expression of CD99 and the clinical indices (stage, survival rate, invasion) of PCL.

Key Words : Pleomorphic Carcinoma; Lung Neoplasms; CD99 Protein, Human

INTRODUCTION

Pleomorphic carcinoma of the lung (PCL) is a rare tumor, which constitutes approximately 0.1-0.4% of all lung cancers, and has a poor clinical outcome (1-3). Histologically PCLs exhibit characteristic tumor components, i.e., malignant epithelial and homologous sarcomatoid spindle/giant cells. The recently updated WHO classification defined pleomorphic carcinoma as "a poorly differentiated non-small cell carcinoma, namely, as a squamous cell carcinoma, adenocarcinoma or large cell carcinoma, containing spindle cells and/or giant cells, or as a carcinoma consisting only of spindle cells and giant cells and added that the pleomorphic component should comprise at least 10% of the neoplasm" (4). The co-expression of cytokeratin and vimentin is helpful in the diagnosis of PCL (5-9). The immunoreactivity of epithelial and mesenchymal markers in PCL suggests that PCL is a malignant neoplasm of epithelial origin (10-13). However, a variety of morphologic features in PCL suggest the possibility that PCL might be a heterogeneous group of tumors rather than an epithelial cell-derived malignant tumor.

CD99 is a transmembrane protein encoded by the *MIC-2* gene and is characteristically expressed in the Ewing family of tumors/PNETs, a group of small cell tumors of childhood and adolescence with a specific *EWS/ETS* gene rearrangement (14-16). In addition, its expression also has been reported in lymphoblastic lymphoma/leukemia and some epithelial tumors (17-19). Recently CD99 was found to be a critical mo-

Seong-Ho Yoo, Jungho Han*, Tae Jin Kim*, Doo Hyun Chung

Department of Pathology and Xenotransplantation Research Center Seoul National University College of Medicine, Seoul; *Department of Pathology, Sungkyunkwan University School of Medicine, Seoul, Korea

Received : 27 May 2004 Accepted : 20 September 2004

Address for correspondence

Doo Hyun Chung, M.D. Department of Pathology, Seoul National University College of Medicine, 28 Yongon-dong, Jongno-gu, Seoul 110-799, Korea Tel : +82.2-2072-2552, Fax : +82.2-743-5530 E-mail : doohyun@plaza.snu.ac.kr

*This work was supported by Korea Research Foundation Grant (KRF-2000-015-FP0039).

lecule that contributes to the regulation of apoptosis and the cell cycle in malignant cells (20). Nevertheless, to the best of our knowledge no study of the expression pattern and biological role of CD99 has been undertaken in PCL. Thus, the aim of this study was to evaluate the expression of CD99/MIC-2 protein in a series of PCLs and to investigate whether this expression is related to morphological differentiation or prognostic implications.

MATERIALS AND METHODS

Patients and samples

Formalin-fixed paraffin-embedded blocks of 21 cases of pleomorphic carcinomas undergoing surgical resection (14 pneumonectomies, 7 lobectomies) between January 1, 1991 and July 30, 2002 were retrieved from the histopathology files at Seoul National University Hospital and at Samsung Medical Center, Seoul, Korea. Each tumor was reevaluated with regard to staging and histologic types of tumor component. Tumor staging was performed using the TNM classification system of the International Union Against Cancer. Follow-up data were obtained from medical records.

Immunohistochemistry

Tissue samples were processed using a heat-induced antigen

CD99 Expression in Pleomorphic Carcinomas of the Lung

retrieval procedure and immunostained using the conventional streptavidin-ABC technique. Tissues were treated with mouse monoclonal anti-CD99 antibody (clone YG32, Di-NonA, Seoul, Korea) at a dilution of 1:250. Other antibodies used were; anti-cytokeratin 7 (clone OV-TL 12/30, Dako, Glostrup, Denmark; dilution 1:100), anti-EMA (clone E29, Dako, Glostrup, Denmark; dilution 1:100), anti-vimentin (clone V9, Dako, Glostrup, Denmark; dilution 1:50) and anti-TTF-1 (clone 8G7G3/1, Dako, Glostrup, Denmark; dilution 1:100). As a negative control, primary antibodies were replaced by irrelevant isotype-matched antibodies. Samples were determined as immunoreactive for CD99 if cell membrane staining or granular intracytoplasmic dotting was observed, for TTF-1 if nuclear staining was present, and for the other if cytoplasmic staining was observed. Tissues were deemed as negative if staining was either completely absent or observed in less than 10% of neoplastic cells.

Statistical analysis

Correlations between immunohistochemical profiles and the patients' clinical and pathological characteristics were analyzed using the chi-square test or Fisher's exact test (2sided) using SPSS version 10.0. p values for p<0.05 were taken to be statistically significant.

RESULTS

Clinical findings

As summarized in Table 1, a total of 21 patients were in-

 Table 1. Clinicopathological details of the cases

cluded in the study. They included 20 men and 1 woman and ranged in age from 50 to 91 yr at the time of surgery (mean age 65 yr). A large number of patients had a tumor onset age of >60 yr (12 patients, 57.1%). Pathological staging was performed according to the TNM classification of the International Union Against Cancer. Of the 21 patients, 3 patients were at Stage IIA, 9 patients at Stage IIB, 6 patients at Stage IIIA, and 3 patients at Stage IIIB. Follow-up of these patients revealed that 12 patients (57.1%) died of PCL.

Pathologic and immunohistochemical findings

Microscopically, 15 cases contained non-small cell carcinoma combined with sarcomatous components, whereas 6 cases showed only sarcomatous areas without evidence of carcinoma. The carcinomas in these 15 cases were large cell carcinoma in 8 cases, adenocarcinoma in 4, and squamous cell carcinoma in 3. All 21 cases contained spindle cells or giant cells or a mixture of these cell types (Fig. 1A, B).

Of the 21 cases, 7 were composed exclusively of spindle cells that were arranged in long fascicles and resembled either leiomyosarcoma or fibrosarcoma. Eight cases consisted of pleomorphic cells with abundant cytoplasm and multinucleated giant cells. Six cases contained a mixture of spindle cells and giant cells. Of 6 cases with only sarcomatous components, 3 showed pure spindle cell elements, and 3 demonstrated a mixture of two sarcomatous components. Because of the morphologic difference between spindle cells and giant cells in PLC, it was speculated that the expression patterns of various proteins on these cells might differ and be correlated with the clinicopathological characteristics of PCL. Thus, we examined

Case	Age (yr)	Sex	Site	Sarcomatous component (%)	Sarcomatous component	Epithelial component	Stage	Patients status
1	50	М	LUL	20	spindle cells	large	IIA	dead
2	61	М	LLL	50	giant cells	large	IIB	dead
3	66	Μ	RUL	100	mixed	none	IIB	dead
4	75	Μ	LLL	40	giant cells	large	IIIA	dead
5	58	М	RLL	40	spindle cells	adeno	IIIB	dead
6	91	М	LUL	100	mixed	none	IIB	dead
7	82	Μ	LUL	100	giant cells	none	IIIA	alive
8	62	М	LUL	40	spindle cells	large	IIB	missing
9	60	М	LUL	40	spindle cells	squamous	IIB	missing
10	57	М	RUL	80	spindle cells	adeno	IIA	dead
11	73	Μ	LLL	90	mixed	large	IIIB	dead
12	59	Μ	RUL	50	mixed	adeno	IIIA	alive
13	79	F	LUL	80	giant cells	large	IIIB	missing
14	65	М	RUL	60	spindle cells	squamous	IIA	dead
15	59	Μ	RUL	100	giant cells none		IIB	alive
16	77	М	RUL	100	giant cells none		IIB	alive
17	64	М	LUL	40	giant cells	large	IIIA	alive
18	72	М	LUL	100	mixed	none	IIIA	dead
19	55	Μ	RML	20	giant cells	large	IIIA	dead
20	58	Μ	LUL	30	spindle cells	squamous	IIB	alive
21	51	М	RUL	70	mixed	adeno	IIB	dead

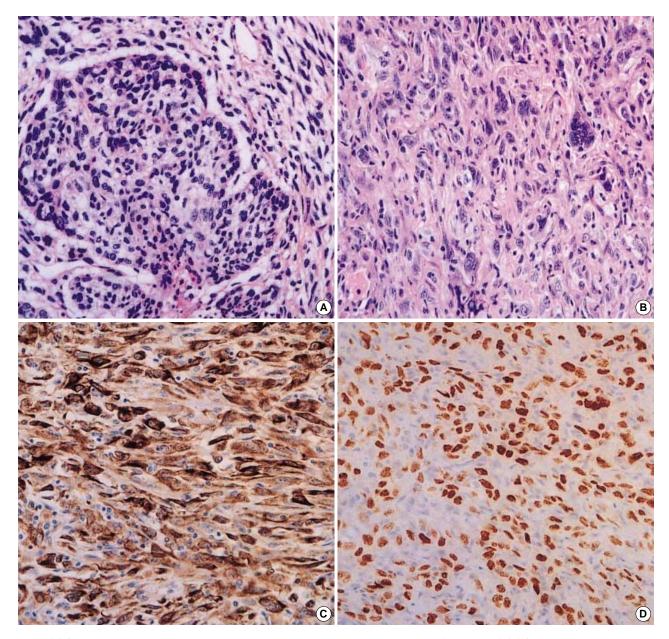

Fig. 1. (A) Spindle cells of sarmocomatous areas whirled around carcinomatous component (H&E, \times 200). (B) Giant cells are admixed with spindle cell components (H&E, \times 200). (C) Spindle cells show immunoreactivity for cytokeratin 7 (\times 400). (D) TTF-1 nuclear stainings are detected in spindle cells in sarcomatous area (\times 400).

the expression pattern of CD99 on the spindle and giant cells of PLC, respectively.

The immunohistochemistry result of the present study are summarized in Table 2. In 15 cases containing carcinomas, all carcinomatous components were immunoreactive for cytokeratin 7, and epithelial membrane antigen (EMA), whereas cytokeratin 20 was not expressed on any carcinomatous or sarcomatous component. The sarcomatous components of all 21 cases were positive for vimentin. Of 13 cases containing spindle cells, CK7 was expressed on spindle cells in 6 cases (43%), TTF-1 in 2 (15%), and CD99 in 11 (85%). Of 14 cases containing giant cells as a sarcomatous component, six cases (57%) were immunoreactive for CK7, 2 (14%) for TTF-1, and 9 (64%) for CD99. TTF-1 was expressed in 5 of 15 cases containing a carcinomatous component, 3 of which were adenocarcinomas and 2 were large cell carcinomas. However, the components of squamous cell carcinoma in three PLCs were negative for TTF-1.

The expression of CD99 in carcinoma was observed in 7 of 15 PCLs. These were as large cell carcinomas in 3 cases, adenocarcinomas in 2, and squamous cell carcinoma in 2 (Fig. 2A). Immnoreactivity for CD99 in sarcomatoid components

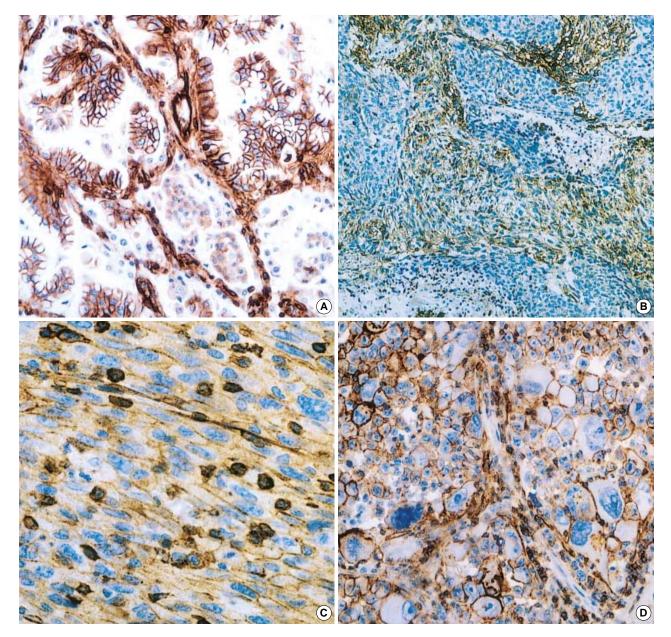

Fig. 2. (A) Carcinoma component of PCL showing CD99 surface expression on tumor cells (×200). (B, C) CD99 immunoreacitivity was detected on spindle cells (B: ×200, C: ×400). (D) CD99 is observed on giant cells (×400).

was intense and diffuse on the cell membrane (Fig. 2B-D). The expression patterns of TTF-1 and CD99 were not statistically related to clinical or pathological parameters, such as histological subtype and staging of PCL.

DISCUSSION

The CD99 protein is ubiquitously expressed in a variety of human normal tissues and malignant cells (21-24). In normal tissue CD99 is highly expressed in cortical thymocytes, pancreatic islet cells, granulosa cells of the ovary, Sertoli's cells and ependymal cells. It is also expressed on fibroblasts, endothelial cells, smooth muscle cells and respiratory epithelial cells in which the level of expression is relatively low (24, 25). Even though CD99 is known to be a specific marker for Ewing/ PNET, it is expressed in a variety of tumors (20-22, 24-26). With respect to neoplasms of the lung, CD99 is expressed in 25% of pulmonary neuroendocrine tumors and is preferentially confined to typical carcinoids (19). It is generally accepted that CD99 is not a specific marker for a particular subset of neoplasms. The present study demonstrates that CD99 expression is not only shown by spindle cells and giant cells in PCL, rather all cases containing a carcinomatous compo-

Case	CK7-G	CK7-S	CK7-EP	TTF1-G	TTF1-S	TTF1-EP	CK20	CD99-G	CD99-S	CD99-EP
1	_	Р	Р	_	Ν	Ν	Ν	_	Р	Р
2	Р	-	Р	Ν	-	Р	Ν	Ν	-	Ν
3	Р	Р	Р	Ν	Р	-	Ν	Ν	Ν	-
4	Ν	_	Ν	Ν	_	Ν	Ν	Р	-	Р
5	-	Р	Р	-	Ν	Р	Ν	-	Р	Р
6	Ν	Ν	Ν	Ν	Ν	-	Ν	Ν	Р	-
7	Ν	_	-	Ν	_	-	Ν	Ν	-	-
8	-	Ν	Р	-	Ν	Ν	Ν	_	Р	Ν
9	-	Ν	Ν	-	Ν	Ν	Ν	_	Р	Р
10	-	Р	Р	-	Ν	Р	Ν	-	Р	Ν
11	Р	Р	Р	Ν	Ν	Ν	Ν	Ν	Р	Ν
12	Ν	Ν	Ν	Ν	Ν	Ν	Ν	Ν	Р	Р
13	Р	-	Р	Ν	-	Р	Ν	Р	-	Р
14	-	Р	Ν	Ν	-	Ν	Ν	Р	-	Р
15	Р	-	-	Ν	-	-	Ν	Р	-	-
16	Р	-	-	Ν	-	-	Ν	Р	-	-
17	Р	-	Ν	Ν	-	Ν	Ν	Р	-	Ν
18	Ν	Ν	Ν	Ν	Ν	-	Ν	Р	Р	-
19	Р	-	Р	Ν	_	Ν	Ν	Р	-	Ν
20	-	Ν	Ν	-	Ν	Ν	Ν	-	Р	Ν
21	Ν	Ν	Р	Р	Р	Р	Ν	Р	Р	Ν

Table 2. Immunohistochemistry results

P, positive; -, absence of these component; N, negative; S, spindle cell component; G, giant cell component; EP, epithelial cell component.

nent showed various degrees of CD 99 positivity. In terms of sarcomatous component, the percentage of CD99-positive cells was higher in spindle cells than in giant cells. Our results support the concept that CD99/MIC-2 is not a specific marker for distinguishing a particular subset of human tumors. Moreover, it has been reported that CD99 plays critical role in the invasion, motility, and proliferation of malignant cells (27-33). Pelosi et al. reported a statistically significant relationship between the number of CD99 positive cells and the presence of local invasion and/or distant metastasis, and the Ki-67 index in gastrointestinal and pulmonary neuroendocrine tumors (19). These findings suggest that CD99 may be involved in cell-to-cell adhesion of neuroendocrine tumor cells and in downregulation of their proliferative activity. Thus, to explore the biological implication of CD99 in PCL we analyzed patient clinico-pathologic data. However, CD99 expression in PCL was not found to be correlated with patient prognostic parameters. These findings suggest that the expression of CD99 in PCL does not contribute to the anti-proliferation PCL tumor cells.

Although the histogenesis of PCL has not been clearly explored, several groups have suggested the possibility that PCL is a carcinoma with divergent sarcomatous differentiation, rather than being a collision neoplasm. Recently Rossi et al. studied 58 cases of PCL that showed immunoreactivity for CK7 and TTF-1 in the epithelial and sarcomatous elements (34). In addition, three groups have demonstrated that the epithelial and sarcomatous components of PCL show the same genetic abnormalities by microdissection analysis (35-37). These findings support the concept that the sarcomatous com-

ponents of PCL might be derived from epithelial components. Like CK7, CD99 was also expressed on spindle and/or giant cells as well as PCL carcinomas in the present study. However, these findings inadequately support the concept that spindle and giant cells are derived from carcinoma because CD99 is more widely expressed on human mesenchymal components and sarcomas than carcinomas. Thus, it is more likely that the expression of CD99 on sarcomatous component of PLC reflects tumor cell mesenchymal differentiation status.

In summary, CD 99 was found to be widely expressed in both sarcomatoid and epithelial components in PCL, like other epithelial markers. Although the biological implications of its expression in PCL remain unclear, the clinicopathological analysis demonstrated no direct correlation between the expressions of CD99 in PCL and the clinical indices of PCL patients.

REFERENCES

- Brambilla E, Travis WD, Colby TV, Corrin B, Shimosato Y. The new World Health Organization classification of lung tumours. Eur Respir J 2001; 18: 1059-68.
- 2. Travis WD. Pathology of lung cancer. Clin Chest Med 2002; 23: 65-81.
- 3. Travis WD, Travis LB, Devesa SS. Lung cancer. Cancer 1995; 75: 191-202.
- Travis WD, Colby TV, Corrin B. Histopathological Typing of Lung and Pleural Tumours. New York: Springer Verlag, 1999.
- Addis BJ, Corrin B. Pulmonary blastoma, carcinosarcoma and spindle-cell carcinoma: an immunohistochemical study of keratin intermediate filaments. J Pathol 1985; 147: 291-301.

CD99 Expression in Pleomorphic Carcinomas of the Lung

- Battifora H. Spindle cell carcinoma: ultrastructural evidence of squamous origin and collagen production by the tumor cells. Cancer 1976; 37: 2275-82.
- Berho M, Moran CA, Suster S. Malignant mixed epithelial/mesenchymal neoplasms of the lung. Semin Diagn Pathol 1995; 12: 123-39.
- Cagle PT, Alpert LC, Carmona PA. Peripheral biphasic adenocarcinoma of the lung: light microscopic and immunohistochemical findings. Hum Pathol 1992; 23: 197-200.
- Chang YL, Lee YC, Shih JY, Wu CT. Pulmonary pleomorphic (spindle) cell carcinoma: peculiar clinicopathologic manifestations different from ordinary non-small cell carcinoma. Lung Cancer 2001; 34: 91-7.
- Attanoos RL, Papagiannis A, Suttinont P, Goddard H, Papotti M, Gibbs AR. Pulmonary giant cell carcinoma: pathological entity or morphological phenotype? Histopathology 1998; 32: 225-31.
- Fishback NF, Travis WD, Moran CA, Guinee DG Jr, McCarthy WF, Koss MN. Pleomorphic (spindle/giant cell) carcinoma of the lung. A clinicopathologic correlation of 78 cases. Cancer 1994; 73: 2936-45.
- Nakajima M, Kasai T, Hashimoto H, Iwata Y, Manabe H. Sarcomatoid carcinoma of the lung: a clinicopathologic study of 37 cases. Cancer 1999; 86: 608-16.
- Nappi O, Glasner SD, Swanson PE, Wick MR. Biphasic and monophasic sarcomatoid carcinomas of the lung. A reappraisal of 'carcinosarcomas' and 'spindle-cell carcinomas'. Am J Clin Pathol 1994; 102: 331-40.
- 14. Ambros IM, Ambros PF, Strehl S, Kovar H, Gadner H, Salzer-Kuntschik M. MIC2 is a specific marker for Ewing's sarcoma and peripheral primitive neuroectodermal tumors. Evidence for a common histogenesis of Ewing's sarcoma and peripheral primitive neuroectodermal tumors from MIC2 expression and specific chromosome aberration. Cancer 1991; 67: 1886-93.
- Kovar H, Dworzak M, Strehl S, Schnell E, Ambros IM, Ambros PF, Gadner H. Overexpression of the pseudoautosomal gene MIC2 in Ewing's sarcoma and peripheral primitive neuroectodermal tumor. Oncogene 1990; 5: 1067-70.
- 16. Delattre O, Zucman J, Melot T, Garau XS, Zucker JM, Lenoir GM, Ambros PF, Sheer D, Turc-Carel C, Triche TJ, Aurias A, Thomas G. The Ewing family of tumors--a subgroup of small-round-cell tumors defined by specific chimeric transcripts. N Engl J Med 1994; 331: 294-9.
- Ozdemirli M, Fanburg-Smith JC, Hartmann DP, Azumi N, Miettinen M. Differentiating lymphoblastic lymphoma and Ewing's sarcoma: lymphocyte markers and gene rearrangement. Mod Pathol 2001; 14: 1175-82.
- Costa MJ, Ames PF, Walls J, Roth LM. Inhibin immunohistochemistry applied to ovarian neoplasms: a novel, effective, diagnostic tool. Hum Pathol 1997; 28: 1247-54.
- Pelosi G, Fraggetta F, Sonzogni A, Fazio N, Cavallon A, Viale G. CD99 immunoreactivity in gastrointestinal and pulmonary neuroendocrine tumours. Virchows Arch 2000; 437: 270-4.
- Jung KC, Kim NH, Park WS, Park SH, Bae Y. The CD99 signal enhances ces Fas-mediated apoptosis in the human leukemic cell line, Jurkat. FEBS Lett 2003 20; 554: 478-84.
- 21. Fisher C. Synovial sarcoma. Ann Diagn Pathol 1998; 2: 401-21.
- 22. Gordon MD, Corless C, Renshaw AA, Beckstead J. CD99, keratin,

and vimentin staining of sex cord-stromal tumors, normal ovary, and testis. Mod Pathol 1998; 11: 769-73.

- Shin YK, Lee GK, Kook MC, Jung KC, Kim JR, Song HG, Park SH, Chi JG. Reduced expression of CD99 and functional disturbance in anencephalic cortical thymocytes. Virchows Arch 1999; 434: 443-9.
- Matias-Guiu X, Pons C, Prat J. Mullerian inhibiting substance, alphainhibin, and CD99 expression in sex cord-stromal tumors and endometrioid ovarian carcinomas resembling sex cord-stromal tumors. Hum Pathol 1998; 29: 840-5.
- Weidner N, Tjoe J. Immunohistochemical profile of monoclonal antibody O13: antibody that recognizes glycoprotein p30/32MIC2 and is useful in diagnosing Ewing's sarcoma and peripheral neuroepithelioma. Am J Surg Pathol 1994; 18: 486-94.
- Granter SR, Renshaw AA, Fletcher CD, Bhan AK, Rosenberg AE. CD99 reactivity in mesenchymal chondrosarcoma. Hum Pathol 1996; 27: 1273-6.
- 27. Jung KC, Park WS, Bae YM, Hahn JH, Hahn K, Lee H, Lee HW, Koo HJ, Shin HJ, Shin HS, Park YE, Park SH. *Immunoreactivity of* CD99 in stomach cancer. J Korean Med Sci 2002; 17: 483-9.
- Lee EJ, Lee HG, Park SH, Choi EY, Park SH. CD99 type II is a determining factor for the differentiation of primitive neuroectodermal cells. Exp Mol Med 2003; 35: 538-47.
- Lee IS, Kim SH, Song HG, Park SH. The molecular basis for the generation of Hodgkin and Reed-Sternberg cells in Hodgkin's lymphoma. Int J Hematol 2003; 77: 330-5.
- 30. Lee HJ, Kim E, Jee B, Hahn JH, Han K, Jung KC, Park SH, Lee H. Functional involvement of src and focal adhesion kinase in a CD99 splice variant-induced motility of human breast cancer cells. Exp Mol Med 2002; 34: 177-83.
- Lee IS, Shin YK, Chung DH, Park SH. LMP-1 induced downregulation of CD99 molecules in Hodgkin's and Reed-Sternberg cells. Leuk Lymphoma 2001; 42: 587-94.
- 32. Sohn HW, Choi EY, Kim SH, Lee IS, Chung DH, Sung UA, Hwang DH, Cho SS, Jun BH, Jang JJ, Chi JG, Park SH. Engagement of CD99 induces apoptosis through calcineurin-independent pathway in Ewing's sarcoma cells. Am J Pathol 1998; 153: 1937-45.
- 33. Kim SH, Choi EY, Shin YK, Kim TJ, Chung DH, Chang SI, Kim NK, Park SH. Generation of cells with Hodgkin's and Reed-Sternberg phenotype through downregulation of CD99 (MIC2). Blood 1998; 92: 4287-95.
- 34. Rossi G, Cavazza A, Sturm N, Migaldi M, Facciolongo N, Longo L, Maiorana A, Brambilla E. Pulmonary carcinomas with pleomorphic, sarcomatoid, or sarcomatous elements: a clinicopathologic and immunohistochemical study of 75 cases. Am J Surg Pathol 2003; 27: 311-24.
- Dacic S, Finkelstein SD, Sasotomi E, Swalsky PA, Yousem SA. Molecular pathogenesis of pulmonary carcinosarcoma as determined by microdisection-based allelotyping. Am J Surg Pathol 2002; 26: 510-6.
- 36. Holst VA, Finkelstein S, Colby TV, Myers JL, Yousem SA. p53 and K-ras mutational genotyping in pulmonary carcinosarcoma, spindle cell carcinoma, and pulmonary blastoma: implication for histogenesis. Am J Surg Pathol 1997; 21: 801-11.
- Thompson L, Chang B, Barsky SH. Mononclonal origins of malignant mixed tumors (carcinosarcomas): evidence for a divergent histogenesis. Am J Surg Pathol 1996; 20: 277-85.