SNI: Neuro-Oncology

**OPEN ACCESS** 

For entire Editorial Board visit : http://www.surgicalneurologyint.com

Ekkehard Kasper, M.D., Harvard Medical School, Boston, MA, USA

## Image Report

# Polyostotic craniofacial fibrous dysplasia with bizarre radiologic finding: Mandible, anterior skull base, frontal, temporal, parietal, and occipital bones involvement

Alireza Tabibkhooei, Morteza Taheri, Sadra Rohani, Alireza Azimi

Department of Neurosurgery, Rasool Akram Hospital, Tehran, Iran

 $E-mail: Alireza\ Tabibkhooei-alireza. tabibkhooei@gmail.com; *Morteza\ Taheri-drtaheri38@yahoo.com; Sadra\ Rohani-sadra.rohani@yahoo.com; Alireza\ Azimi-alirezaazimi20009@gmail.com$ 

Received: 24 February 17 Accepted: 27 May 17 Published: 01 August 17

A 30-year-old man presented with progressive blurred vision and cosmetic facial problems within 2 years ago. Neurological examination demonstrated impaired visual acuity and constricted visual field associated with both forehead and right side craniofacial deformity in the general examination. The craniofacial computed tomography (CT) scan showed expansion and thickening in right mandible, anterior skull base (including sphenoid, orbital roof, and ethmoidal bones), clival part of the occipital bone, right temporal, frontal, and parietal bones and also left frontal bone [Figures 1 and 2]. Figure 1c revealed narrowing of the optic canal and nerve entrapment. He advised for surgical intervention, but denied the surgery.

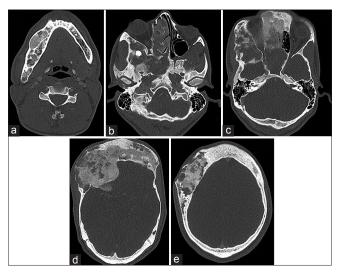

Figure I: Demonstrated the axial view of CT scan (a) right mandible bone, (b and c) right skull base involvement, (d and e) right and left frontal bone involement

## **DISCUSSION**

Fibrous dysplasia (FD) is an uncommon benign disorder with unknown etiology, although variety causative factors explained. It divides into two primary types. First, monostotic type involves one bone and the second, polyostotic type that involves more than one bone. [3] In this developmental disorder, the normal bone displaced with abnormal fibrous tissue that contains small and irregular bone trabeculae. [2] So, it results to expansion, thickening, and sclerosis of the involved bones. [2] Seventy percent of the FD throughout the body is monostotic type and 70–90% of the craniofacial FD is polyostotic type. Skull and facial bones involve in 10% of the monostotic cases

This is an open access article distributed under the terms of the Creative Commons Attribution-NonCommercial-ShareAlike 3.0 License, which allows others to remix, tweak, and build upon the work non-commercially, as long as the author is credited and the new creations are licensed under the identical terms.

| Access this article online |  |
|----------------------------|--|
| Quick Response Code:       |  |
|                            | Website:<br>www.surgicalneurologyint.com |
|                            | <b>DOI:</b> 10.4103/sni.sni_87_17        |

**How to cite this article:** Tabibkhooei A, Taheri M, Rohani S, Azimi A. Polyostotic craniofacial fibrous dysplasia with bizarre radiologic finding: Mandible, anterior skull base, frontal, temporal, parietal, and occipital bones involvement. Surg Neurol Int 2017;8:160.

http://surgical neurology int.com/Polyostotic-craniofacial-fibrous-dysplasia-with-bizarre-radiologic-finding:-Mandible,-anterior-skull-base,-frontal,-temporal,-parietal,-and-occipital-bones-involvement/

<sup>\*</sup>Corresponding author

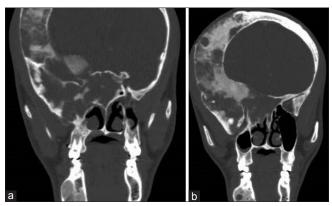

Figure 2: (a and b) the coronal view of the craniofacial CTscan revealed the multiple bones involvement

and 50–100% of polyostotic cases.<sup>[1]</sup> In the skull, FD can involve any bone but the most common site is the frontal bone followed by sphenoid, parietal, ethmoid, temporal, and occipital bones.<sup>[1]</sup> The genetic etiology of FD consist mutation over chromosome 20q13. This mutation cause increase in interleukin 6 (IL6); a cytokine which is involved in osteoclast differentiation.<sup>[5]</sup> Histopathology demonstrated fibrous and osseous components, that substitute normal marrow space. Fibrous component contain benign fibroblastic tissue and show spindle cells with low mitotic activity. The osseous component contain spicules of woven bone with typical osteoblasts embedded within fibrous component.<sup>[5]</sup>

Clinically FD result to pain, deformity, fracture, and nerve entrapments, [4] but it usually depends on which bone is involved and consist of: Propetosis, facial pain, vertigo, facial asymmetry, headache, cranial nerve dysfunction, auditory impairment and visual impairment, and disturbance. [1] The most important differential diagnoses of FD include Paget's disease, hyperparathyroidism, local reaction to meningioma, osteoma, eosinophilic granuloma, osteochondroma, and sarcomatous neoplasm. [3]

## Financial support and sponsorship

### **Conflicts of interest**

There are no conflicts of interest.

### **REFERENCES**

- Bowers CA, Taussky P, Couldwell WT. Surgical treatment of craniofacial fibrous dysplasia in adults. Neurosurg Rev 2014;37:47-53.
- Guruprasad Y, Prabhakar C. Craniofacial polyostotic fibrous dysplasia. Contemp Clin Dent 2010;1:177-9.
- Júnior SV, Andrade EC, Didoni ALS, Jorge JC, Filho SN, Yoshimoto FR. Displasia fibrosa do osso temporal: Relato de caso e revisão da literatura. Braz J Otorhinolaryngol 2004;70:828-3 I
- Mrabet D, Rekik S, Sahli H, Ben Amor M, Meddeb N, Sellami S. An extensive hemimelic polyostotic fibrous dysplasia: A case report. Rheumatol Int 2012;32:1075-8.
- Swain SK, Sahu MC. An extensive Fibrous dysplasia of anterior skull base area of a 12-year-old boy – A case report. Pediatria Polska 2016;91:636-9.