

Prognostic prediction of troponins in cardiac myxoma: case study with literature review

Previsão de prognóstico de troponinas em mixoma cardíaco: estudo de caso e revisão da literatura

Shi-Min Yuan¹, MMed, PhD

DOI: 10.5935/1678-9741.20140087

RBCCV 44205-1642

Abstract

Objective: It was supposed that troponins in cardiac myxoma patients might be in a same fashion as in the conditions without myocardial injury. In order to verify this hypothesis, troponins in cardiac myxoma patients were discussed by presenting a comprehensive retrieval of the literature with incorporating the information of a recent patient.

Methods: Postoperative detections of troponin I, creatine kinase isoenzyme MB (CK-MB) and N-terminal pro-B-type natriuretic peptide revealed elevated troponin I and CK-MB and normal N-terminal pro-B-type natriuretic peptide. Postoperative troponin I and CK-MB shared a same trend, reaching a peak value at postoperative hour 2, gradually decreased on postoperative day 1, and reached a plateau on postoperative days 7 and 13. A significant correlation could be noted between the postoperative values of the two indicators ($Y=0.0714X + 0.6425$, $r^2=0.9111$, $r=0.9545$, $P=0.0116$). No significant linear correlation between troponin I and N-terminal pro-B-type natriuretic peptide were found. Literature review of troponins in cardiac myxoma patients revealed the uncomplicated patients had a normal or only slightly elevated troponin before open heart surgery. However, the complicated patients (with cerebral or cardiac events) showed a normal preoperative troponin in 3 (23.1%) and an elevated troponin in 10 (76.9%) patients ($\chi^2=7.54$, $P=0.0169$, Fisher's exact test). The overall quantitative

result of troponin I was 2.45 ± 2.53 $\mu\text{g/L}$, and that of troponin T was 3.10 ± 4.29 mg/L , respectively.

Conclusion: Troponins are not necessarily elevated in patients with a cardiac myxoma without coronary syndrome. By contrast, patients with a cardiac myxoma with an elevated troponin may herald the presence of an associated coronary event. An old cerebral infarct does not necessarily cause an elevation of troponin or B-type natriuretic peptide, or new neurological events, but might lead to a delayed awakening.

Descriptors: Brain. Myxoma. Natriuretic Peptides. Troponin.

Resumo

Objetivo: Supunha-se que troponinas em pacientes com mixoma cardíaco poderiam estar em uma mesma forma que naqueles sem lesão miocárdica. Para verificar essa hipótese, as troponinas em pacientes com mixoma cardíaco foram discutidas, em uma revisão abrangente da literatura com a incorporação das informações de um paciente recente.

Métodos: Detecções pós-operatórias de troponina I, creatina quinase isoenzima MB (CK-MB) e peptídeo natriurético tipo B N-terminal revelaram troponina I e CK-MB elevadas e pró-peptídeo natriurético tipo B N-terminal normais. Troponina I e CK-MB no pós-operatório tiveram a mesma tendência, chegando a

¹The First Hospital of Putian, Teaching Hospital, Fujian Medical University, Putian, China.

This study was carried out at First Hospital of Putian, Teaching Hospital, Fujian Medical University, Putian, Fujian Province, People's Republic of China.

No financial support.

Correspondence address:

Shi-Min Yuan
Longdejing Street, 389 - Chengxiang District, Putian, Fujian Province, People's Republic of China
E-mail: shi_min_yuan@yahoo.com

Article received on March 28th, 2014

Article accepted on June 29th, 2014

Abbreviations, acronyms & symbols	
BNP	Brain natriuretic peptide
CK-MB	Creatine kinase isoenzyme MB
NT-proBNP	N-terminal pro-B-type natriuretic peptide
NYHA	New York Heart Association
POD	Postoperative day
POH	Postoperative hour

um valor de pico na 2ª hora de pós-operatório, diminuindo gradualmente no primeiro dia pós-operatório, chegando a um patamar nos dias 7 e 13 do pós-operatório. Correlação significativa pode ser observada entre os valores pós-operatórios de dois indicadores ($Y=0,6425 + 0,0714X$, $r^2=0,9111$, $r=0,9545$, $P=0,0116$). Nenhuma correlação linear significativa entre troponina I e pró-peptídeo natriurético tipo B N-terminal foi encontrada. A revisão da literatura de troponina em pacientes com mixoma cardíaco revelou que os pacientes sem complicações tiveram troponina normal ou

apenas ligeiramente elevada antes da cirurgia de coração aberto. No entanto, nos pacientes com complicações (com eventos cerebrais ou cardíacos) três (23,1%) estavam com troponina normal e 10 (76,9%) com troponina elevada no pré-operatório ($\chi^2=7,54$, $P=0,0169$, teste exato de Fisher). O resultado quantitativo global de troponina I foi $2,45\pm 2,53$ $\mu\text{g/L}$, e o de troponina T foi $3,10\pm 4,29$ mg/L , respectivamente.

Conclusão: As troponinas não são necessariamente elevadas em pacientes com mixoma cardíaco sem síndrome coronariana. Por outro lado, em pacientes com mixoma cardíaco a troponina elevada pode ser preditora de um evento coronariano associado. Um infarto cerebral antigo não necessariamente causa elevação de troponina, do peptídeo natriurético tipo B, ou novos eventos neurológicos, mas pode levar a um atraso no despertar.

Descritores: Encéfalo. Mixoma. Peptídeos Natriuréticos. Troponina.

INTRODUCTION

Troponins are a type of contractile protein produced in cardiac and skeletal muscles. They are composed of troponin subunits I, C and T, with the former two subunits being highly sensitive and specific for myocardial damage, especially implicated in the diagnosis of acute coronary syndrome^[1]. Dynamics of troponins have been sufficiently described as to start to increase a few hours after myocardial ischemic damage, reach a plateau after 10-15 hours, and recover gradually to the baseline level^[2]. Elevations of troponins T and I were also found in patients without myocardial injury. These situations included severe renal dysfunction^[3], acute neurological events (with a peak troponin I value of 3.43 ± 3.22 $\mu\text{g/L}$)^[4], hepatic cirrhosis and portal hypertension^[5], stroke, pulmonary embolism and sepsis^[6].

Troponins were sporadically reported in cardiac myxoma patients. However, these results were actually anecdotal without being taken into a through investigation. It was supposed that troponins in cardiac myxoma patients might be in a same fashion as in the conditions without myocardial injury. In order to verify this hypothesis, a patient with cardiac myxoma, whose clinical and histopathological aspects have been reported elsewhere^[7,8], is to be presented in terms of her serum troponin studies along with creatine kinase isoenzyme MB (CK-MB) and N-terminal pro-B-type natriuretic peptide (NT-proBNP) by incorporating the results based on a comprehensive retrieval of the literature.

CLINICAL OBSERVATIONS

Six months prior to current admission, a 51-year-old female had abrupt loss of vision and consciousness. She was in a state of cardiogenic shock, which was revealed to be a

result of multiple cerebral infarcts with a diagnosis of “top of the basilar” syndrome due to a left atrial myxoma. Later, she also developed multiple segmental embolism of her lower extremities involving the bilateral anterior tibial, bilateral posterior tibial, right popliteal and bilateral dorsal arteries. Left atrial myxoma resection was performed under cardiopulmonary bypass. During the operation, the myxoma was found to be originated from the free wall of the left atrium. The myxoma was resected en bloc, and the iatrogenic atrial free wall defect was repaired with an autologous pericardial patch. She had a delayed awakening until postoperative hour (POH) 13.5 without any new neurological sequelae. She had an uneventful postoperative course and was discharged home on postoperative day (POD) 19. Histopathology of the resected myxoma showed a glandular cardiac myxoma.

On admission, her C-reaction protein was 41.66 (normal range, 0-10) mg/L , hypersensitive C-reaction protein was >5 (normal range, 0-1) mg/L , and CK-MB 7.6 (normal range, 0-40) U/L . Her condition was gradually stable after prolonged treatment. She was recently referred to this hospital for surgical treatment of left atrial myxoma. After admission, the diagnosis of left atrial myxoma was confirmed by echocardiography and chest computed tomography. Her preoperative troponin I and NT-proBNP values were normal.

Postoperative detections revealed elevated troponin I and CK-MB and normal NT-proBNP (Table 1). Troponin I values were moderately elevated at POH 2 and POD 1. Postoperative CK-MB showed a same trend with cardiac troponin I, which reached a peak value at POH 2 (POD 0.08), gradually decreased on POH 24 (POD 1), and reached a plateau on PODs 7 and 13. The only difference between the two indicators was CK-MB recovered to normal values since POD 7, whereas troponin I did not, but

were 0.43 µg/L and 0.32 µg/L at PODs 7 and 13 (Figure 1). A significant correlation could be noted between the postoperative values of the two indicators ($Y=0.0714X + 0.6425$, $r^2=0.9111$, $r=0.9545$, $P=0.0116$) (Figure 2). Ran-

dom NT-proBNP values were 243 and 448 pg/mL at POH 2 and on POD 7. No significant linear correlation between troponin I and NT-proBNP were found ($Y=-0.0251X + 11.2760$, $r^2=0.2846$, $r=-0.5335$, $P=0.6418$) (Figure 3).

Table 1. Determinations of serum cardiac biomarkers.

Biomarker	Normal range	Preoperation	Postoperative day			
			0.08	1	7	13
Troponin I (µg/L)	0-0.1	0	9.47	3.74	0.43	0.32
CK-MB (U/L)	0-40	7.6	126	15	1	1
N-terminal pro-B-type natriuretic peptide (pg/mL)	0-900	261	243	--	448	--

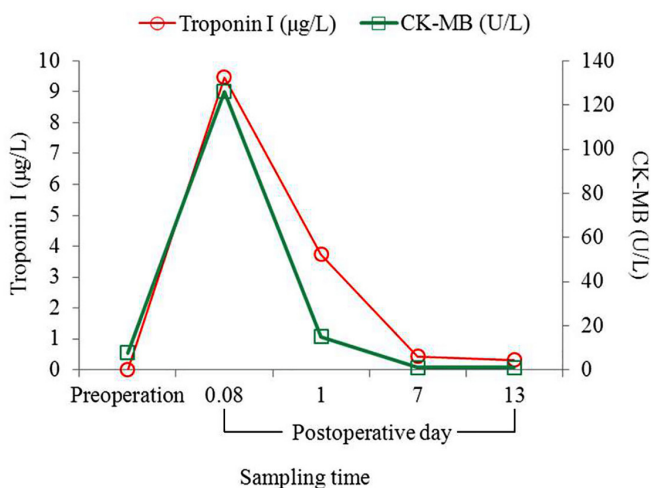

Fig. 1 - A similar changing trend of troponin I and creatine kinase isoenzyme MB. CK-MB=creatine kinase isoenzyme MB.

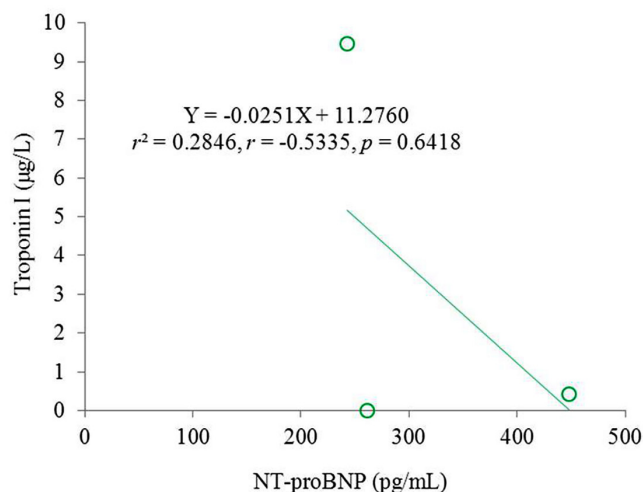

Fig. 3 - Linear correlation between troponin I and N-terminal pro-B-type natriuretic peptide (NT-proBNP). NT-proBNP=N-terminal pro-B-type natriuretic peptide.

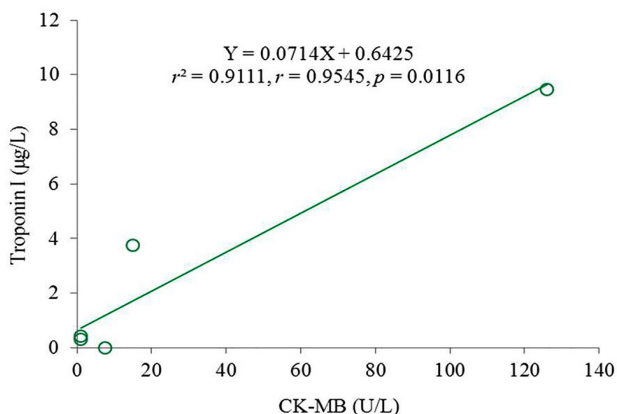

Fig. 2 - Linear correlation between troponin I and creatine kinase isoenzyme MB. CK-MB=creatine kinase isoenzyme MB.

DISCUSSION

Troponin I is a popularly recognized sensitive biomarker in the diagnosis of postoperative myocardial damage and perioperative myocardial infarction^[9]. Clinical observations revealed that troponin I, CK and CK-MB values peaked between POHs 6 and 18, troponin T between POHs 18 and 42, and myoglobin at the surgical closure. The values of all markers were higher in patients undergoing coronary surgery compared to those undergoing valve surgery^[10]. Yuan et al.^[11] discovered significant elevated serum troponin I during the early days after the onset or surgical repair of myocardial rupture, and they advocated the troponin I was valuable in judging the prognosis of the patients with myocardial injury. Troponin I (as well as NT-BNP) can be helpful in the evaluation of the functions of the vital organs including heart

subjected to perioperative drug use, such as oral prophylactic metoprolol^[12] and high-dose aprotinin^[13].

Troponin levels in cardiac myxoma were reported in 18 sporadic patients^[14-31], totally 19 patients including the present one (Table 2). Of them, 12 (63.2%) were troponin I and 7 (36.8%) were troponin T. Six (31.6%) patients were uncomplicated, and 13 (68.4%) were complicated ($\chi^2=5.16$, $P=0.0502$, Fisher's exact test). Of the complicated patients, acute myocardial infarction developed in 10 (76.9%) patients, and ventricular fibrillation arrest, pulmonary embolism, and ischemic stroke developed in 1 (7.7%) patient, each ($\chi^2=21.17$, $P=0.0001$, Fisher's exact test). The uncomplicated

patients had a normal or only slightly elevated troponin before open heart surgery. However, the complicated patients showed a normal preoperative troponin in 3 (23.1%) and an elevated troponin in 10 (76.9%) patients ($\chi^2=7.54$, $P=0.0169$, Fisher's exact test). The overall quantitative result of preoperative troponin I was 2.45 ± 2.53 (range, 0.0189-5.91; median, 1.47) $\mu\text{g/L}$ ($n=7$), and that of troponin T was 3.10 ± 4.29 (range, 0.31-9.37; median, 1.36) mg/L ($n=4$), respectively. The troponin I was somewhat higher than the baseline value of coronary artery disease patients ($1.0\pm 6 \mu\text{g/L}$)^[9] or the baseline value of the patients with coronary and/or valvular disorders ($0.16\pm 0.05 \mu\text{g/L}$)^[10] reported in the literature.

Table 2. Preoperative troponin levels in the patients with a cardiac myxoma.

Year	Author	Age (year)	Sex	Location of cardiac myxoma	Complication	Troponin I ($\mu\text{g/L}$)	Troponin T (mg/L)
1. 2003	Gurlertop et al. [14]	90	f	Left ventricular outflow tract myxoma	A history of anterior myocardial infarction (2 years ago)		Positive
2. 2005	Demir et al. [15]	55	f	Left atrial myxoma	Myocardial infarction		0.31
3. 2006	Balami et al. [16]	82	f	Left atrial myxoma	Transient ischemic attack and acute coronary syndrome	0.071	
4. 2008	Özdoğan et al. [17]	38	m	Left atrial myxoma			Negative
5. 2009	Yadav et al. [18]	62	f	Left atrial myxoma	Acute unheralded neurological compromise, acute pulmonary edema, severe impairment of left ventricular function, total occlusion of abdominal aorta		2.4
6. 2009	Dalzell et al. [19]	59	m	Left atrial myxoma, recurrent	Ventricular fibrillation arrest	4.5	
7. 2010	Albouaini et al. [20]	70	m	Left atrial myxoma	Myocardial infarction		9.37
8. 2010	Shimada et al. [21]	68	f	Left atrial myxoma			Slightly increased
9. 2011	Agarwal et al. [22]	22	f	Left atrial myxoma	Ischemic stroke (middle cerebral artery and posterior inferior cerebellar artery)	4.8	
10. 2011	Vogel et al. [23]	43	f	Left atrial myxoma	Systemic embolization (acute posterior circulation territory ischemia) and myocardial infarction		0.32
11. 2011	Weiss et al. [24]	14	m	Calcified right atrial myxoma		Normal	
12. 2012	Marta et al. [25]	57	f	Left atrial myxoma	Non-ST elevation acute myocardial infarction	0.0189	
13. 2012	Stępień et al. [26]	75	m	Left atrial myxoma	Critical stenosis of several coronary arteries	5.91	
14. 2013	Haffner et al. [27]	58	f	Left atrial myxoma	Myocardial infarction	1.47	
15. 2013	Jung et al. [28]	76	f	Right atrial myxoma	Pulmonary embolism	0.38	
16. 2013	Lazaros et al. [29]	35	f	Left atrial myxoma		Normal	
17. 2013	Leo et al. [30]	58	f	Left atrial myxoma		Normal	
18. 2013	Sadeghpour et al. [31]	73	f	Left atrial myxoma	Acute ST segment elevation, inferolateral myocardial infarction, multiple emboli		Very high
19.	Present	51	f	Left atrial myxoma with glandular structures		0	

The functional atrioventricular valve obstruction and embolic phenomena predisposing to myocardial infarction in the presence of a cardiac myxoma might be the explanations of the remarkable rise of the baseline troponin values^[25].

It was proposed that troponin I levels measured on POD 1 may predict short-, medium- and long-term mortality. Troponin I levels of alive patients was 2.01 (range, 1.01-3.65) and 4.26 (range, 2.18-8.37) $\mu\text{g/L}$ at POH 2 and on POD 1, while those of the deceased were 3.63 (range, 1.62-8.26) and 11.85 (range, 5.59-23.96) $\mu\text{g/L}$, respectively^[14]. In a patient with a cardiac myxoma and associated coronary artery stenosis, his troponin I was 3.56 $\mu\text{g/L}$ on POD 13^[26]. The present patient with old cerebral infarct had an uneventful recovery after the resection of cardiac myxoma. She had compatible troponin I values during the early postoperative period to the maximal value of the survived surgical patients as reported by Croal et al.^[32]. In addition, this patient had significantly decreased troponin I values on PODs 7 and 13, much lower than those of the patient reported by Stępień's et al.^[26]. This could be interpreted by the associated coronary artery disease in the latter patient^[26].

Comparative studies between troponins and CK-MB have already been stated some decades ago. There were little differences among troponins I and T, and CK-MB after cardiac operation to diagnose myocardial damage^[33]. However, troponins have a more prolonged release than CK-MB when the patient is subjected to myocardial damage; it is therefore more sensitive than CK-MB in indicating myocardial necrosis. A troponin I concentration $<15 \mu\text{g/L}$ within PODs 1-2 was highly suggestive of the absence of perioperative myocardial necrosis^[34]. The dynamic changes of troponin I and CK-MB in the present patient were quite identical. The incidental finding was a peak value at POH 2 and a gradual decrease on POD 1, contrary to a delayed peak appearing on POD 1 as reported by Croal et al.^[32]. The disconformity warranted further investigations.

NT-proBNP is a pre-propeptide synthesized in the cardiomyocytes. When it is secreted, it splits into two parts: physiologically active brain natriuretic peptide (BNP) and biologically inactive NT-proBNP. Both can be significantly elevated when the patient is with an acute or congestive heart failure^[35]. The normal range of BNP was $<200 \text{ pg/mL}$ ^[36]. Increased BNP values were discovered to be related to acute cerebrovascular events^[37]. BNP $>140 \text{ pg/mL}$ could be helpful in distinguishing cardiogenic from non-cardiogenic embolism^[38]. Clinical observations revealed BNP levels were loosely correlated with New York Heart Association (NYHA) functional class^[36]. In the patients undergoing cardiac surgery including one patient with atrial myxoma, BNP was $62.8 \pm 68.1 \text{ pg/mL}$ ^[39]. Patients with congestive heart failure had a mean BNP concentration of $1076 \pm 138 \text{ pg/mL}$, while the non-congestive heart failure patients had a mean BNP concentration of $38 \pm 4 \text{ pg/mL}$ ^[40]. Links between BNP and

cardiac myxoma have rarely been discussed. Factors associated with high BNP levels other than congestive heart failure were age, gender, renal failure, lung disease and myocardial infarction; meanwhile, atrial myxoma was determined as a factor accounting for low BNP levels with congestive heart failure^[41]. Plasma BNP level in 17 consecutive adult patients (including one patient with a left atrial myxoma) during the perioperative period were detected. Plasma BNP remained unchanged until 12, 24 and 48 hours after the termination of cardiopulmonary bypass, which were $149.5 \pm 43.0 \text{ pg/mL}$, $175.2 \pm 93.6 \text{ pg/mL}$ and $146.2 \pm 59.4 \text{ pg/mL}$, respectively^[42]. In a patient with right heart enlargement and severe pulmonary hypertension free of congestive heart failure, her BNP was $5,613.4 \text{ pg/mL}$ ^[30]. A 53-year-old man with a large left atrial myxoma presented with biventricular heart failure. His BNP was as high as $4,800 \text{ pg/mL}$ ^[43]. Lack of elevations of BNP has been reported in the event of acute congestive heart failure or with ventricular inflow obstruction (hypertrophic obstructive cardiomyopathy, mitral stenosis, or atrial myxoma)^[36].

Top of the basilar artery refers to a 2-cm territory surrounding the five-forked junction at the top of the basilar artery formed by 2 posterior cerebral arteries, 2 superior cerebellar arteries and the top of basilar artery^[44]. Cerebral infarction involving the rostral brainstem and cerebral hemisphere that are supplied by the distal basilar artery causes a clinical syndrome, known as rostral brainstem infarction or "top of the basilar" syndrome, characterized by visual, oculomotor, and behavioral abnormalities, often with insignificant motor dysfunction^[45]. "Top of the basilar" syndrome occurs when the top of the basilar artery is subjected to thromboembolic occlusions, and results in bilateral thalamic ischemia due to occlusion of perforator vessels. Transient ischemic attack and stroke can present in 80% of patients with a cardiac myxoma^[46]. Unexplained transient ischemic attack, cerebral infarction and syncope are common neurologic manifestations^[47]. Clinical observations demonstrated that the patients with preoperative cerebral infarct took longer time to awaken than those without ($6.5 \pm 5.0 \text{ hours}$ vs. $4.6 \pm 2.9 \text{ hours}$, $P < 0.05$)^[48]. The incidence of confusion and cerebral infarction after operation in the preoperative infarct patients was higher than those without^[48]. The anesthetic awareness in the present patient was 13.5 hours, even longer than reported. This phenomenon implicated that an old cerebral infarct may interfere anesthetic awareness, but not necessarily complicated with new postoperative sequelae. The normal postoperative BNP values of the present patient offered a strong support to this argument.

CONCLUSION

Troponins are not necessarily elevated in patients with a cardiac myxoma without coronary syndrome. By contrast, cardiac myxoma patients with an elevated troponin may herald the presence of an associated coronary event. An old

cerebral infarct does not necessarily cause an elevation of troponin or BNP, or new neurological events, but might lead to a delayed awakening.

Author role & responsibility	
SMY	Main Author

REFERENCES

1. Lum G, Solarz DE, Farney L. False positive cardiac troponin results in patients without acute myocardial infarction. *Lab Med.* 2006;37(9):546-50.
2. Hammarsten O. Small changes in cardiac troponin levels are common in patients with myocardial infarction: diagnostic implications. *Conf Pap Med.* 2013;2013:Article ID 583175, 5 pages.
3. Hamm CW, Giannitsis E, Katus HA. Cardiac troponin elevations in patients without acute coronary syndrome. *Circulation.* 2002;106(23):2871-2.
4. Dixit S, Castle M, Velu RP, Swisher L, Hodge C, Jaffe AS. Cardiac involvement in patients with acute neurologic disease: confirmation with cardiac troponin I. *Arch Intern Med.* 2000;160(20):3153-8.
5. Wiese S, Mortensen C, Götze JP, Christensen E, Andersen O, Bendtsen F, et al. Cardiac and proinflammatory markers predict prognosis in cirrhosis. *Liver Int.* 2014;34(6):e19-30.
6. Agewall S, Giannitsis E, Jernberg T, Katus H. Troponin elevation in coronary vs. non-coronary disease. *Eur Heart J.* 2011;32(4):404-11.
7. Yuan SM. Cerebral infarction due to cardiogenic emboli originating from atrial myxoma: a case report. *Changhua J Med.* 2014;12(2):87-92.
8. Yuan SM. Glandular cardiac myxoma: case report with literature review. *Folia Morphol (Warsz).* 2014;73(3):374-82.
9. Oliveira MA, Botelho PH, Brandi AC, Santos CA, Soares MJ, Zaiantchick M, et al. The importance of troponin I in the diagnosis of myocardial infarction in the postoperative of coronary artery bypass graft surgery. *Rev Bras Cir Cardiovasc.* 2009;24(1):11-4.
10. Di Stefano S, Casquero E, Bustamante R, Gualis J, Carrascal Y, Bustamante J, et al. Plasma troponins as markers of myocardial damage during cardiac surgery with extracorporeal circulation. *Tohoku J Exp Med.* 2007;213(1):63-9.
11. Yuan SM, Jing H, Lavee J. The implications of serum enzymes and coagulation activities in postinfarction myocardial rupture. *Rev Bras Cir Cardiovasc.* 2011;26(1):7-14.
12. Rossi Neto JM, Gun C, Ramos RF, Almeida AF, Issa M, Amato VL, et al. Myocardial protection with prophylactic oral metoprolol during coronary artery bypass grafting surgery: evaluation by troponin I. *Rev Bras Cir Cardiovasc.* 2013;28(4):449-54.
13. Ferreira CA, Vicente WV, Evora PR, Rodrigues AJ, Klamt JG, Carlotti AP, et al. High-dose aprotinin does not affect troponin I, N-Terminal pro-B-type natriuretic peptide and renal function in children submitted to surgical correction with extracorporeal circulation. *Rev Bras Cir Cardiovasc.* 2009;24(4):519-32.
14. Gurlertop Y, Yilmaz M, Erdogan F, Acikel M, Kose N. Left ventricular outflow tract myxoma. *Eur J Echocardiogr.* 2003;4(4):339-41.
15. Demir M, Akpınar O, Acarturk E. Atrial myxoma: an unusual cause of myocardial infarction. *Tex Heart Inst J.* 2005;32(3):445-7.
16. Balami JS, Jones HW, Alp N, Dwight J, Casser C, Martin A, et al. Atrial myxoma presenting as transient ischaemic attack and acute coronary syndrome in an octogenarian. *Age Ageing.* 2006;35(6):644.
17. Özdoğru İ, Duran M, Şarlı B, Oğuzhan A. Left atrial myxoma supplied by the circumflex coronary artery arising from the right sinus of Valsalva. *Türk Kardiyol Dern Arş.* 2008;36(8):549-51.
18. Yadav S, Alvarez JM. Catastrophic presentation of atrial myxoma with total occlusion of abdominal aorta. *Interact Cardiovasc Thorac Surg.* 2009;9(5):913-5.
19. Dalzell JR, Jackson CE, Castagno D, Gardner RS. Histologically benign but clinically malignant: an unusual case of recurrent atrial myxoma. *QJM.* 2009;102(3):229-30.
20. Albouaini K, Boghossian S, Alkarmi A. Myocardial infarction as an alert to the presence of left atrial myxoma. *Eur J Gen Med.* 2010;7(4):440-2.
21. Shimada Y, Maeda K, Ogawa K, Oe H, Matsumura Y, Yoshiyama M. Three dimensional echocardiography of tako-tsubo cardiomyopathy with atrial myxoma. *BMJ Case Rep.* 2010;2010. pii: bcr0720080544.
22. Agarwal S. A 22-year-old woman with ischemic stroke and left ventricular dysfunction. Case Presentation - October 2011 [Cited Nov 6 2014]. Available from: <http://my.clevelandclinic.org/heart/medical-professionals/case-studies/ischemic-stroke.aspx>
23. Vogel B, Thomas D, Mereles D, Rottbauer W, Katus HA. Systemic embolization and myocardial infarction due to clinically unrecognized left atrial myxoma. *Case Rep Med.* 2011;2011:159024.

24. Weiss SL, Russell HM, Lay A, Backer CL. Calcified right atrial myxoma in an adolescent. *World J Pediatr Congenit Heart Surg.* 2011;2(3):523-5.
25. Marta L, Peres M, Alves M, Ferreira da Silva G. Giant left atrial myxoma presenting as acute myocardial infarction. *Rev Port Cardiol.* 2012;31(12):815-9.
26. Stępień E, Grudzień G, Andres M, Jakóbczyk M, Czapczak D, Kapusta P, et al. A new clonal chromosomal aberration (47, XY, +21) in atrial myxoma from an elderly male patient. *Cardiogenetics.* 2012;2:e3.
27. Haffner PAM, Neves VCM, Lins G, Torres EML, Martins WA, et al. Myocardial infarction and myxoma in the left atrium. *Arq Bras Cardiol: imagem cardiovasc.* 2013;26(4):315-9.
28. Jung J, Hong YS, Lee CJ, Lim SH, Choi H, Lee S. Successful surgical treatment of a right atrial myxoma complicated by pulmonary embolism. *Korean J Thorac Cardiovasc Surg.* 2013;46(1):63-7.
29. Lazaros G, Masoura C, Brili S, Stavropoulos G, Kafiri G, Stefanadis C. Large left atrial myxoma in an oligosymptomatic young woman. *Hellenic J Cardiol.* 2013;54(1):60-3.
30. Leo S, Yang K, Weng C, Liang Z. Large atrial myxoma mimicking severe mitral stenosis associated with right heart enlargement and severe pulmonary hypertension. *Cardiovasc Diagn Ther.* 2013;3(1):52-4.
31. Sadeghpour A, Alizadehasl A. Showering emboli of an atrial mass: a fatal phenomenon. *Res Cardiovasc Med.* 2013;2(2):77-8.
32. Croal BL, Hillis GS, Gibson PH, Fazal MT, El-Shafei H, Gibson G, et al. Relationship between postoperative cardiac troponin I levels and outcome of cardiac surgery. *Circulation.* 2006;114(14):1468-75.
33. Bonnefoy E, Filley S, Kirkorian G, Guidollet J, Roriz R, Robin J, et al. Troponin I, troponin T, or creatine kinase-MB to detect perioperative myocardial damage after coronary artery bypass surgery. *Chest.* 1998;114(2):482-6.
34. Alyanakian MA, Dehoux M, Chatel D, Seguret C, Desmots JM, Durand G, et al. Cardiac troponin I in diagnosis of perioperative myocardial infarction after cardiac surgery. *J Cardiothorac Vasc Anesth.* 1998;12(3):288-94.
35. Palazzuoli A, Gallotta M, Quatrini I, Nuti R. Natriuretic peptides (BNP and NT-proBNP): measurement and relevance in heart failure. *Vasc Health Risk Manag.* 2010;6:411-8.
36. B-type natriuretic peptide (BNP), plasma [Cited Nov 6 2014]. Available from: <http://www.mayomedicallaboratories.com/test-catalog/Clinical+and+Interpretive/83873>
37. Kim SH, Lee JY, Park SH, Jang HC, Lim EJ, Chang SJ, et al. Plasma B-type natriuretic peptide level in patients with acute cerebral infarction according to infarction subtype and infarction volume. *Int J Med Sci.* 2013;10(1):103-9.
38. Sakai K, Shibasaki K, Kimura K, Aoki J, Kobayashi K, Fujii S, et al. Brain natriuretic peptide as a predictor of cardioembolism in acute ischemic stroke patients: brain natriuretic peptide stroke prospective study. *Eur Neurol.* 2013;69(4):246-51.
39. Doyama K, Fukumoto M, Takemura G, Tanaka M, Oda T, Hasegawa K, et al. Expression and distribution of brain natriuretic peptide in human right atria. *J Am Coll Cardiol.* 1998;32(7):1832-8.
40. Maisel A. B-type natriuretic peptide measurements in diagnosing congestive heart failure in the dyspneic emergency department patient. *Rev Cardiovasc Med.* 2002;3 Suppl 4:S10-7.
41. Ahn MS, Yoo BS. Serial monitoring of B-type natriuretic peptide in heart failure patients. *Korean Circ J.* 2007;37(9):393-8.
42. Morimoto K, Ishiguro S, Kuroda H. Release of brain natriuretic peptide during the perioperative period of cardiac surgery. *Yonago Acta Med.* 1997;40(1):1-11.
43. Hodkinson EC, Dixon LJ, Dalzell GW. Multimodal imaging of an atypical left atrial myxoma. *QJM.* 2015;108(1):51-3.
44. Sato M, Tanaka S, Kohama A. "Top of the basilar" syndrome: clinico-radiological evaluation. *Neuroradiology.* 1987;29(4):354-9.
45. Caplan LR. "Top of the basilar" syndrome. *Neurology.* 1980;30(1):72-9.
46. Ugurlu B, Oto Ö, Okutan H, Kutluk K, Silistreli E, Sariosmanoğlu N, et al. Stroke and myxoma. *Asian Cardiovasc Thorac Ann.* 2000;8(2):130-3.
47. Yufe R, Karpati G, Carpenter S. Cardiac myxoma: a diagnostic challenge for the neurologist. *Neurology.* 1976;26(11):1060-5.
48. Cao L, Bi Q, Zhang Z. Neurologic dysfunction in the patients complicated with cerebral infarction after cardiac surgery. *Beijing Med.* 2002;24(5):301-3.