

Diagnostic utility of PAX8 in differentiation of mullerian from non-mullerian tumors

Mitra Heidarpour, Zahra Tavanafar

Department of Pathology, Isfahan University of Medical Sciences, Isfahan, Iran

Abstract

Background: Considering the high prevalence of female genital tract neoplasms, non-specific nature of the initial symptoms, higher possibility of metastasis by the time of diagnosis, importance of differentiating metastatic Mullerian tumors or metastatic breast cancer in the female genital tract, especially in the ovary, and lack of diagnostic markers with high sensitivity and specificity, the purpose of the current study was to evaluate the utility of Paired box protein8 (PAX8) expression in Mullerian and non-Mullerian neoplasms.

Materials and Methods: In this descriptive–analytic, cross-sectional study, paraffin-embedded tissues of patients with definitive pathologic diagnosis of Mullerian and non-Mullerian tumors were selected. PAX8 immunohistochemical (IHC) staining was performed for all selected blocks. Immunopositivity of the slides for PAX8 was reviewed. It was defined as the presence of nuclear staining in at least 10% of the tumor cell nuclei.

Results: Thirty-seven Mullerian (including 18 ovarian epithelial tumors, 17 endometrial carcinoma and two endocervical adenocarcinoma) and 37 non-Mullerian tumors were studied for PAX8 expression. Twenty-nine of 37 (78.4%) and one of 37 (2.7%) of the Mullerian and non-Mullerian tumors were positive for PAX8, respectively. The sensitivity and specificity of PAX8 by IHC for differentiation of Mullerian from non-Mullerian tumors was 78.4% and 97.3%, respectively.

Conclusion: Our findings indicated that PAX8 could be used as a useful IHC marker for diagnosing Mullerian tumors. It has moderate to high sensitivity, but high specificity, for diagnosing carcinomas of Mullerian origin.

Key Words: Female, genital tract, immunohistochemical staining, mullerian, PAX8, tumor

Address for correspondence:

Dr. Zahra Tavanafar, Department of Pathology, Isfahan University of Medical Sciences, Isfahan, Iran. E-mail: Dr.zahra57@yahoo.com

Received: 19.05.2012, Accepted: 08.07.2012

INTRODUCTION

Neoplasms of the female genital tract are considered as the third most common malignancy in women, with

a high rate of morbidity and mortality.^[1] These groups of tumors are mostly diagnosed in an advanced stage of the disease and, therefore, the survival rate is low. On the other hand, pathologic features of these tumors are similar to other tumors, especially breast metastatic cancers. Differentiating metastatic female genital tract tumors, especially ovarian cancers from breast cancer or metastatic breast cancer that metastase to ovary, from primary ovarian tumor is one of the most important issues in this field.^[2] It seems that an appropriate tumor staging and management could be achieved only if the primary and metastatic type of the tumor was determined properly.

Access this article online	
Quick Response Code:	Website: www.advbiores.net
	DOI: 10.4103/2277-9175.129366

Copyright: © 2014 Heidarpour. This is an open-access article distributed under the terms of the Creative Commons Attribution License, which permits unrestricted use, distribution, and reproduction in any medium, provided the original author and source are credited.

How to cite this article: Heidarpour M, Tavanafar Z. Diagnostic utility of PAX8 in differentiation of mullerian from non-mullerian tumors. Adv Biomed Res 2014;3:96.

Many immunohistochemical (IHC) markers are identified to determine the primary origin of the tumors, but most of them have relatively low sensitivity and specificity. Regarding the carcinomas of Mullerian origin, few specific IHC markers have been identified. Markers such as CA-125, ER, PR and WT-1 are often used in combination with other IHC markers to determine the possible Mullerian origin and the primary type of the tumors,^[3-5] but they have limited value in this field because of low sensitivity and specificity.

Recent evidences support the utility of PAX8 factor in this regard, especially in determining Mullerian tumors.^[6-8] Differentiation of ovarian metastatic tumors (especially with breast origin) from primary ovarian tumors can also be performed based on this IHC staining.

PAX8 is a member of the paired-box family of genes. It is expressed during organogenesis of the thyroid gland, Mullerian tract and kidney. The expression of PAX8 has been reported in renal, thyroid and ovarian neoplasms.^[9,10] Recent studies reported that PAX8 was considered as a surrogate marker for carcinoma of Mullerian origin.^[11,12]

Considering the high prevalence of female genital tract neoplasms, non-specific nature of the initial symptoms, higher possibility of metastasis by the time of diagnosis and lack of diagnostic markers with high sensitivity and specificity, the purpose of the current study was to evaluate the utility of IHC PAX8 expression in Mullerian and non-Mullerian neoplasms.

MATERIALS AND METHODS

In this descriptive-analytic, cross-sectional study, paraffin-embedded tissues of 37 patients with definitive pathologic diagnosis of epithelial tumors of ovary, uterus and endocervical adenocarcinomas (Mullerian tumors) and 37 tissue sections from patients with definite diagnosis of non-Mullerian tumors (except for renal and thyroid) were retrieved from the pathology archives of Alzahra Hospital in Isfahan-Iran, from March 2008 to March 2010. All sections were selected by the simple sampling method.

The Medical Ethics Committee of the Isfahan University of Medical Sciences approved the study protocol (research project number; 390098).

PAX8 IHC staining was performed for all selected blocks. IHC-stained slides were prepared for all specimens. The slides were evaluated by a pathologist

using light microscopy. Immunopositivity for PAX8 was defined as the presence of nuclear staining in at least 10% of the tumor cell nuclei.

PAX8 immunohistochemistry staining method

PAX8 IHC staining was done manually according to the proposed manufacturer protocol (abcam-Ab53490-UK) with the mouse polyclonal antibody.

In brief, 4- μ m-thick paraffin-embedded sections were made and processed on the poly-L-lysine-coated slides. These slides were sunk in xylene and then in alcohol and finally in Tris-EDTA buffer with a pH of nearly 9 (at a temperature of 95°C and for 20 min) for deparafinization and antigen retrieval. The next steps for staining were as follows:

1. Incubation in 3% hydrogen peroxide for 10 min
2. Incubation in mouse anti-PAX8 polyclonal antibody (1/200 dilution) for 25 min
3. Coating the slides with polymer EnVision for 20 min
4. Incubation in diaminobenzidine (DAB) chromogen substrate solution for 5 min
5. Counter staining with hematoxylin.

Positive controls included normal endometrium. Negative controls were obtained by omitting the primary monoclonal antibody.

Statistical analysis

The data obtained were analysed using SPSS version 17 for windows software.

RESULTS

In this study, 37 Mullerian tumors, including 18 ovarian epithelial tumors (11 papillary serous carcinoma, three mucinous carcinoma, two endometrioid carcinoma, two clear-cell carcinoma), 15 endometrioid carcinoma of uterine corpus, one malignant mixed Mullerian tumor of uterine corpus, one papillary serous carcinoma of uterine and two endocervical adenocarcinoma and 37 non-Mullerian tumors, including 14 breast carcinoma, seven colon, five gastroesophageal, five lung, three pancreas and three bladder carcinomas were retrieved from the pathology archives of the Alzahra Hospital.

Expression of PAX8, by IHC, in Mullerian and non-Mullerian tumors is presented in Table 1 and Figures 1-3.

In total, in 29/37 tumors from the Mullerian tumors and in one of 37 tumors from the non-Mullerian tumors, the expression of PAX8 was positive. The sensitivity and specificity of PAX8 by IHC for differentiation of Mullerian from non-Mullerian tumors was 78.4% and 97.3%, respectively.

Table 1: Expression of PAX8 in Mullerian and non-Mullerian tumors

Primary site and histology type	Case number	Positive PAX8 staining by IHC (%)
Mullerian tumors		
-Ovary		
Papillary serous carcinoma	11	9 (81.8)
Mucinous carcinoma	3	0 (0)
Endometrioid carcinoma	2	2 (100)
Clear-cell carcinoma	2	2 (100)
-Uterine corpus		
Endometrioid carcinoma	15	14 (93.3)
Malignant mixed Mullerian tumor	1	1 (100)
Papillary serous carcinoma	1	1 (100)
-Cervix		
Endocervical adenocarcinoma	2	0 (0)
Non-mullerian tumors		
-Breast	14	0 (0)
-Colon	7	0 (0)
-Gastroesophageal	5	0 (0)
-Lung	5	0 (0)
-Bladder	3	1 (33.3)
-Pancreas	3	0 (0)

DISCUSSION

In this study, the expression of PAX8 was determined in Mullerian and non-Mullerian tumors. Our findings indicated that PAX8 could be used as a useful IHC marker for the diagnosis Mullerian tumors with acceptable sensitivity and specificity.

The expressions of transcription factors including PAX8 have been reported in female genital tract neoplasms in recent studies. Tacha *et al.* have investigated the IHC expression of PAX8 in 1100 cases of normal and neoplastic tissues. They indicated that in ovarian cancers, PAX8 stained 79% (181/229) of all ovarian carcinomas. PAX8 was positive in 92% (101/109) of serous adenocarcinomas, 83% (49/59) of endometrioid carcinomas, 100% (3/3) of clear cell carcinomas and 50% (27/54) of mucinous cystadenocarcinomas. They concluded that it could be a useful marker in a histopathology laboratory setting for diagnosing the primary type of female genital tract tumors.^[13]

Ozcan and colleagues in a comprehensive IHC study have studied the expression of PAX8 in non-neoplastic tissues, primary tumors and metastatic tumors. According to their findings, 238/267 (89%) Mullerian-type neoplasms were positive for PAX8, and they concluded that PAX8 is a sensitive and specific marker for both primary and metastatic renal, Mullerian and thyroid tumors.^[14]

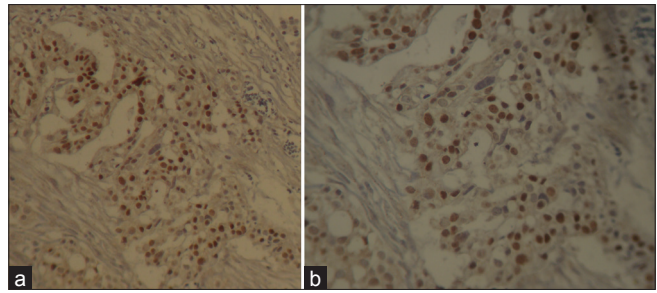

Figure 1: (a) Ovarian serous adenocarcinoma demonstrating PAX8 nuclear staining ($\times 100$) (b) Ovarian serous adenocarcinoma demonstrating PAX8 nuclear staining ($\times 400$)

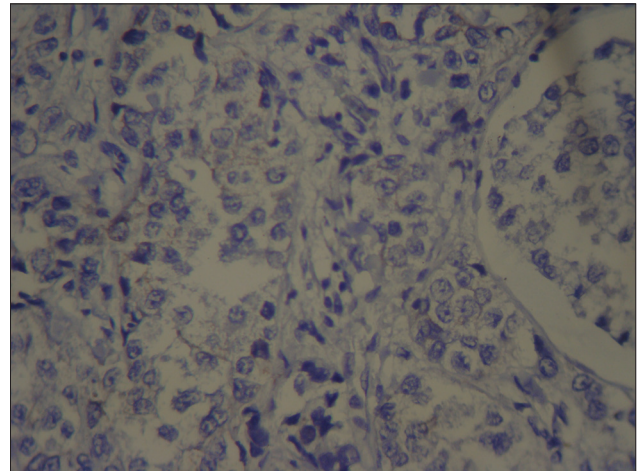

Figure 2: Invasive breast carcinoma with negative PAX8 staining

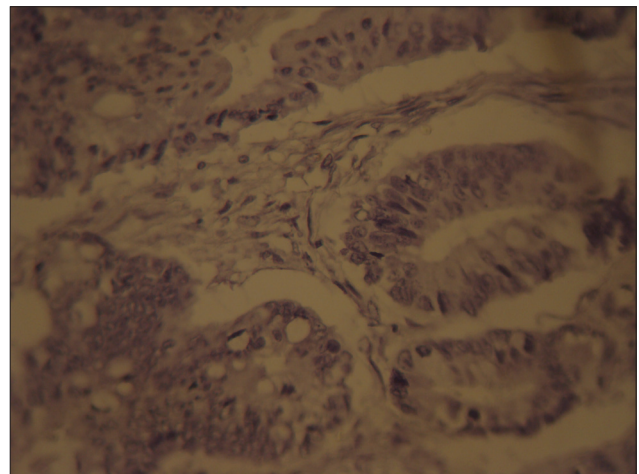

Figure 3: Colon carcinoma with negative PAX8 staining

In this study, we investigated the IHC expression of PAX8 in determining the type and origin of the primary tumors. The utility of IHC in this field has been mentioned in previous studies.^[15]

Recently, PAX8 expression in the Mullerian system has received considerable interest in the clinical and research fields. Many studies have reported positive expression of PAX8 in fallopian tube secretory cells,

in distinguishing serous ovarian carcinoma from breast carcinoma and many ovarian/pelvic serous tumors.^[11,12,16] Some other studies have reported its expression in non-serous ovarian tumors, the endometrium and also the cervix.^[17]

In this study, PAX8 was positive in the mentioned tumors and was negative in mucinous ovarian carcinomas and endocervical adenocarcinoma. In accordance to our study, Laury *et al.* have reported relatively low expression (40%) of PAX8 in primary mucinous ovarian carcinomas.^[17] Lower expression of PAX8 in endocervical adenocarcinoma has been reported in other studies also. Tong and colleagues have reported similar results regarding mucinous ovarian carcinomas and endocervical adenocarcinoma.^[8] However, the absence of PAX8 does not mean that the tumor is not ovarian or Mullerian in origin. The causes of such findings need further investigations.

In accordance with the study of Tong *et al.*, in all types of the studied uterine carcinomas, PAX8 expression were positive, which may be related to the diffuse positive PAX8 staining in the normal endometrium.

Overall, these findings confirm the suggestions of previous studies regarding the sensitivity of this marker. The results of this study were similar to those of Tong *et al.* and Bowen *et al.*^[8,11]

In this study, we determined the specificity of PAX8 by investigating its expression in non-Mullerian tumors. It was positive only in one case with bladder cancer. Our results showed that PAX8 was negative in 97.3% of non-Mullerian tumors (except for thyroid and renal carcinomas), which indicates its higher specificity in this regard. Our results were consistent with the reports of Wiseman *et al.* and Nonaka *et al.*^[7,11] It seems that a better conclusion would be achieved if we had studied a wider variety of non-Mullerian tumors.

In summary, PAX8 could be used as a useful IHC marker for diagnosing Mullerian tumors (except for mucinous adenocarcinoma of the ovary and adenocarcinoma of the cervix). It has moderate to high sensitivity, but a high specificity, for diagnosing carcinomas of Mullerian origin.

ACKNOWLEDGMENT

We are genuinely grateful to Isfahan University of Medical Sciences for financial support (Research project NO.390098)

REFERENCES

- Micci F, Weimer J, Haugom L, Skotheim RI, Grunewald R, Abeler VM *et al.* Reverse painting of microdissected chromosome 19 markers in ovarian carcinoma identifies a complex rearrangement map. *Genes Chromosomes Cancer* 2009;48:184-93.
- Goff BA, Mandel LS, Melancon CH, Muntz HG. Frequency of symptoms of ovarian cancer in women presenting to primary care clinics. *JAMA* 2004;291:2705-12.
- Zhu W, Michael CW. WT1, monoclonal CEA, TTF1, and CA125 antibodies in the differential diagnosis of lung, breast, and ovarian adenocarcinomas in serous effusions. *Diagn Cytopathol* 2007;35:370-5.
- Lee BH, Hecht JL, Pinkus JL, Pinkus GS. WT1, estrogen receptor, and progesterone receptor as markers for breast or ovarian primary sites in metastatic adenocarcinoma to body fluids. *Am J Clin Pathol* 2002;117:745-50.
- Köbel M, Kalloger SE, Carrick J, Huntsman D, Asad H, Oliva E, *et al.* A limited panel of immunomarkers can reliably distinguish between clear cell and high-grade serous carcinoma of the ovary. *Am J Surg Pathol* 2009;33:14-21.
- Ozcan A, Liles N, Coffey D, Shen SS, Truong LD. PAX2 and PAX8 expression in primary and metastatic müllerian epithelial tumors: A comprehensive comparison. *Am J Surg Pathol* 2011;35:1837-47.
- Wiseman W, Michael CW, Roh MH. Diagnostic utility of PAX8 and PAX2 immunohistochemistry in the identification of metastatic Müllerian carcinoma in effusions. *Diagn Cytopathol* 2011;39:651-6.
- Tong GX, Devaraj K, Hamele-Bena D, Yu WM, Turk A, Chen X, Wright JD, *et al.* Pax8: A marker for carcinoma of Müllerian origin in serous effusions. *Diagn Cytopathol* 2011;39:567-74.
- Chi N, Epstein JA. Getting your Pax straight: Pax proteins in development and disease. *Trends Genet* 2002;18:41-7.
- Poleev A, Fickenscher H, Mundlos S, Winterpacht A, Zabel B, Fidler A, *et al.* PAX8, a human paired box gene: Isolation and expression in developing thyroid, kidney and Wilms' tumors. *Development* 1992;116:611-23.
- Bowen NJ, Logani S, Dickerson EB, Kapa LB, Akhtar M, Benigno BB, *et al.* Emerging roles for PAX8 in ovarian cancer and endosalpingeal development. *Gynecol Oncol* 2007;104:331-7.
- Nonaka D, Chiriboga L, Soslow RA. Expression of pax8 as a useful marker in distinguishing ovarian carcinomas from mammary carcinomas. *Am J Surg Pathol* 2008;32:1566-71.
- Tacha D, Zhou D, Cheng L. Expression of PAX8 in normal and neoplastic tissues: A comprehensive immunohistochemical study. *Appl Immunohistochem Mol Morphol* 2011;19:293-9.
- Ozcan A, Shen SS, Hamilton C, Anjana K, Coffey D, Krishnan B, *et al.* PAX 8 expression in non-neoplastic tissues, primary tumors, and metastatic tumors: A comprehensive immunohistochemical study. *Mod Pathol* 2011;24:751-64.
- McCluggage WG, Young RH. Immunohistochemistry as a diagnostic aid in the evaluation of ovarian tumors. *Semin Diagn Pathol* 2005;22:3-32.
- Li J, Abushahin N, Pang S, Xiang L, Chambers SK, Fadare O, *et al.* Tubal origin of 'ovarian' low-grade serous carcinoma. *Mod Pathol* 2011;24:1488-99.
- Laury AR, Perets R, Piao H, Krane JF, Barletta JA, French C, *et al.* A comprehensive analysis of PAX8 expression in human epithelial tumors. *Am J Surg Pathol* 2011;35:816-26.

Source of Support: Nil, Conflict of Interest: None declared.