A Case of Apocrine Carcinoma Arising in a Sebaceous Naevus: Detection of HRAS G13R Mutation

Shiho KATSUIE¹, Yukiko KINIWA¹*, Asuka MIKOSHIBA¹, Keisuke GOTO²⁻⁸ and Ryuhei OKUYAMA¹

¹Department of Dermatology, Shinshu University School of Medicine. 3-1-1 Asahi, Matsumoto, Nagano 390-8621, ²Department of Pathology, Tokyo Metropolitan Cancer and Infectious Diseases Center Komagome Hospital, ³Department of Pathology, Itabashi Central Clinical Laboratory, ⁴Department of Anatomic Pathology, Tokyo Medical University, Tokyo, ⁵Department of Diagnostic Pathology, Shizuoka Cancer Center Hospital, Sunto, ⁶Department of Diagnostic Pathology and Cytology, Osaka International Cancer Institute, ⁷Department of Diagnostic Pathology, Osaka National Hospital, Osaka and ⁸Department of Dermatology, Hyogo Cancer Center, Akashi, Japan. *E-mail: ykiniwa@shinshu-u.ac.jp Accepted Apr 8, 2022; Epub ahead of print Apr 8, 2022

Acta Derm Venereol 2022; 102: adv00697. DOI: 10.2340/actadv.v102.2034

RAS mutations are known pathogenic genomic alterations in a sebaceous naevus (SN) (1). Secondary tumours of SN are mostly follicular tumours and adnexal gland tumours (2), and some carry *RAS* mutations (1). We describe here a case of apocrine carcinoma (AC) with an *HRAS* mutation that developed as a secondary tumour of a latent SN. and arises sporadically or originates from specific conditions, such as apocrine adenomas, accessory breast tissues, or SN. AC on the scalp should be differentiated from metastatic breast cancer. Moreover, it is necessary to determine whether AC on the scalp developed from an SN, because wide resection including the SN is desir-

CASE REPORT

A 68-year-old man was referred to our hospital because of a nodule on the occipital scalp where he had a hairless patch after childhood trauma. The tumour was a pink pedunculated nodule measuring 28×25 mm (Fig. 1A). Yellow-orange hairless patches were not observed in the surrounding area. Excision was performed. Histopathology revealed a polymorphous ductal structure consisting of tumour cells with nuclear atypia in the dermis (Fig. 1B, C). In addition, decapitation was observed on the luminal surface of the ductal nests. Immunohistochemical study revealed oestrogen receptor (-), progesterone receptor (-), androgen receptor (+), GCDFP15 (+), cytokeratin 7 (+), HER-2 (2+) and S-100 (-). In addition, the tumour cells were negative for p63 expression (Fig. 1D). Whole-body computed tomography did not reveal any tumour that could metastasize to the skin. Based on these findings, the tumour was diagnosed as AC. Moreover, hyperplastic apocrine glands were observed on the lateral margin of the specimen independently from AC, and p63 was positive in the peripheral layer of the glands (Fig. 1E, F), suggesting collision or association with an SN. Subsequently, wide resection revealed BCC and additional malformed apocrine glands in the surrounding area. To clarify whether the AC developed from an SN, genotyping of RAS was performed. DNA was extracted from paraffin-embedded tissue sections of AC, hyperplastic apocrine glands and BCC, followed by DNA sequencing of exon 2 of HRAS and KRAS. A heterozygous mutation in HRAS, p.Gly13Arg (G13R), was identified in the AC and hyperplastic apocrine glands, but not in BCC (Fig. 2). The KRAS Gly12 residue was wild type (data not shown). Immunohistochemical study using anti-RAS G13R antibody also confirmed RAS G13R in the AC and hyperplastic apocrine glands (Fig. 2). Consequently, the AC in this patient was thought to have developed from an SN. For additional materials and methods, see Appendix S1.

DISCUSSION

AC is a rare adnexal carcinoma that develops mainly on the scalp, face, trunk and genitalia,

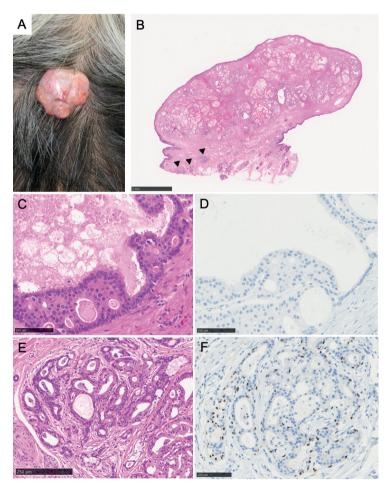

Fig. 1. Clinical presentation and histopathology of the tumour. (A) Clinical image showing a pink pedunculated nodule on the occipital scalp. (B) Loupe statue showing an exophytic tumour with tubular structures in the dermis. Hyperplastic tubular structures (*arrowheads*) are present in the lateral margin of the tumour (haematoxylin and eosin (HE) staining; *scale bar=*5 mm). (C) Tumour nests show tubular formation with a monolayer of cuboidal cells. Decapitation is observed (HE staining, *scale bar=*100 µm). (D) p63 immunohistochemical staining in the tumour nests. p63 is negative in the nuclei of the tumour cells (*scale bars=*100 µm). (E) Hyperplasia of tubular structures with wide lumens in the lateral margin of the tumour (HE staining, *scale bar=*250 µm). (F) p63 immunohistochemical staining in the hyperplastic tubular structures. p63 is positive in the peripheral layer of the glands (*scale bars=*100 µm).

1/2

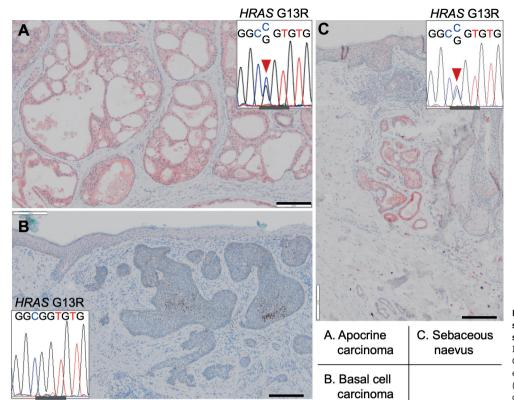

Fig. 2. Immunohistochemical staining of Ras G13R and DNA sequencing of *HRAS* exon 2. Immunohistochemical staining of G13R and DNA sequencing of *HRAS* exon 2 in: (A) the apocrine carcinoma, (B) sebaceous naevus, and (C) basal cell carcinoma. *Scale bars*=200 µm.

able. To distinguish between apocrine glands in SN and secondary AC by immunohistochemistry, p63 staining is useful, since loss of p63 expression in the tumours reflects the loss of myoepithelial cells associated with the carcinogenesis of apocrine lesions (3). In SN, genetic alterations occur in HRAS, KRAS, TP53 and NOTCH2 (1, 3, 4). Among these, *HRAS* G13R is the most common somatic mutation and it activates MAPK/PI3K pathways. DNA sequencing and immunohistochemical staining are available to detect this mutation. Many secondary tumours also have the same mutations as the original lesions (1, 4, 5). However, in the 3 cases of sporadic AC that we examined (Table SI), no mutations in exon 2 of HRAS (Fig. S1) or KRAS were found. Although this study has some limitations, it suggests that it is useful to perform genetic analysis in order to clarify whether SN exists as a precursor lesion when adnexal tumours secondary to SN are suspected.

ACKNOWLEDGEMENTS

The authors thank Aya Uchiyama for technical assistance.

This work was supported by JSPS KAKENHI grant number 20K08667 (Y.K.).

The study was approved by the ethics committee of the Shinshu University School of Medicine (approval number 687).

The authors have no conflicts of interest to declare.

REFERENCES

- Grosser L, Herschberger E, Ruetten A, Ruivenkamp C, Lopriore E, Zutt M, et al. Postzygotic HRAS and KRAS mutations cause nevus sebaceous and Schimmelpening syndrome. Nat Genetics 2012; 44: 783–787.
- Idriss MH, Elston DM. Secondary neoplasms associated with nevus sebaceus of Jadassohn: a study of 707 cases. J Am Acad Dermatol 2014; 70: 332–337.
- Tramm T, Kim JY, Tavassoli FA. Diminished number or complete loss myoepithelial cells associated with metaplastic and neoplastic apocrine lesions of the breast. Am J Surg Pathol 2011; 35: 202–211.
- Levinsohn JL, Tian LC, Boyden LM, McNiff JM, Narayan D, Loring ES, et al. Whole-exome sequencing reveals somatic mutations in HRAS and KRAS, which cause nevus sebaceus. J Invest Dermatol 2013; 133: 827–830.
- Minowa T, Kamiya T, Hida T, Okura M, Kato J, Idogawa M, et al. Genetic analyses of a secondary poroma and trichoblastoma in a HRAS-mutated sebaceous nevus. J Dermatol 2021; 48: 1268–1272.

ActaDV