

Original Article

Check for updates

A Case Series of *Staphylococcus lugdunensis* Infection in Cancer Patients at an Academic Cancer Institute in the United States

Dae Hyun Lee ^[b], Olga Klinkova², Jong-Wook Kim ^[b], Sowmya Nanjappa ^[b], and John N. Greene ^[b]

¹Department of General Internal Medicine, Morsani College of Medicine, University of South Florida, Tampa, FL, USA

²Division of Infectious Disease, Department of General Internal Medicine, University of South Florida, Morsani College of Medicine, Tampa, FL, USA

³Division of International Medicine, Department of General Internal Medicine, Morsani College of Medicine, University of South Florida, Tampa, FL, USA

⁴Department of Internal Medicine and Oncologic Sciences, H. Lee Moffitt Cancer Center, Morsani College of Medicine University of South Florida, Tampa, FL, USA

⁵Infectious Diseases and Hospital Epidemiologist, Moffitt Cancer Center and Research Institute, Tampa, FL, USA

ABSTRACT

Background: *Staphylococcus lugdunensis* is a coagulase-negative staphylococcus (CoNS) that is a part of the normal human skin flora. Even though it belongs to CoNS family, it can cause severe and destructive infections in a similar fashion to *Staphylococcus aureus*. Skin and soft tissue infections (SSTI), bacteremia and endocarditis are amongst the most common clinical presentations. Diagnosis and clinical presentation of infections caused by *S. lugdunensis* in cancer patients is limited.

Materials and Methods: We performed a retrospective chart review of 24 patients who had cultures positive for *S. lugdunensis*. Out of 24 patients, 14 patients were diagnosed with a true infection and 10 other patients were considered to be colonized with this pathogen. We analyzed clinical manifestation, treatment and response to therapy.

Results: SSTI was the most common presentation in our study patients. All patients diagnosed with SSTI had a prior surgery or an invasive procedure at the affected site. Five urinary tract infections (UTIs), one catheter-associated bloodstream infection, and a deep pelvic abscess were other reported infections in our study. We observed that *S. lugdunensis* remains susceptible to a variety of antibiotics, with all isolates susceptible to vancomycin and linezolid and most remain susceptible to fluoroquinolone and trimethoprim/ sulfamethoxazole. All 14 patients received antibiotics and improved.

Conclusions: In our case series, SSTI was common and diagnosed in 50% of the patients with clinically significant isolates for *S. lugdunensis*. This is consistent with prior studies indicating that *S. lugdunensis* is a significant pathogen in SSTIs. UTI was the second most common infection type in our patient population.

Keywords: *Staphylococcus lugdunensis*; Coagulase-negative *Staphylococcus*; Bacteremia; Infection; Cancer

OPEN ACCESS

Received: Nov 27, 2018 Accepted: Feb 6, 2019

Corresponding Author: John N. Greene, MD

Infectious Diseases and Hospital Epidemiology, Moffitt Cancer Center and Research Institute, 12902 Magnolia Drive, FOB-3, Tampa, FL 33612-9497, USA. Tel: +813-745-8565 Fax: +813-745-8468 E-mail: John.Greene@moffitt.org

Copyright © 2019 by The Korean Society of Infectious Diseases and Korean Society for Antimicrobial Therapy

This is an Open Access article distributed under the terms of the Creative Commons Attribution Non-Commercial License (https:// creativecommons.org/licenses/by-nc/4.0/) which permits unrestricted non-commercial use, distribution, and reproduction in any medium, provided the original work is properly cited.

ORCID iDs

Dae Hyun Lee https://orcid.org/0000-0001-8141-0404 Jong-Wook Kim https://orcid.org/0000-0002-0258-8157 Sowmya Nanjappa https://orcid.org/0000-0002-2204-4640 John N. Greene https://orcid.org/0000-0002-9828-8545

Conflict of Interest

No conflicts of interest.



Author Contributions

Conceptualization: JG. Data curation: DHL, OK. Formal analysis: DHL, OK. Investigation: DHL, OK, JWK. Methodology: DHL, OK. Project administration: DHL, OK, JG. Supervision: JG, OK. Writing - original draft: DHL, OK, JWK. Writing - review & editing: DHL, OK, JWK, SN, JG.

INTRODUCTION

Staphylococcus lugdunensis is a coagulase-negative staphylococcus (CoNS) that is a part of the normal human skin flora. Even though it belongs to CoNS family, it is known to cause more severe infections in a similar fashion to *Staphylococcus aureus* [1-3]. Therefore, isolation of this pathogen on culture should be considered as a true pathogen, rather than a contaminant, especially if isolated from sterile site cultures. It is a known etiology of skin and soft tissue infections [4], bacteremia and native valve endocarditis [1, 5]. Other sites of infections caused by *S. lugdunensis* include bone and prosthetic joint [6], catheter and other device-associated infections, as well as the central nervous system [2, 7]. It is unusual to cause urinary tract infection [2, 8].

The available data on the diagnosis and clinical characteristics of *S. lugdunensis* infection in patients with underlying malignancy is limited. Nesher et al. recently published a retrospective review of 45 cases from a comprehensive cancer center and studied the characteristics of *S. lugdunensis* infections in cancer patients[9]. Skin and soft tissue infections were the most common entities; a significant number of patients had a history of surgical procedures or an implanted medical device [9]. Noguchi et al. made an interesting observation that group D clones of *S. lugdunensis* may be associated with colon carcinoma [10]. However, *S. lugdunensis* is not well studied in cancer populations.

The objective of this study was to better understand and recognize the infection caused by *S. lugdunensis* in cancer patients.

MATERIALS AND METHODS

We retrospectively reviewed all patients with cultures positive for S. lugdunensis between January 2000 and January 2018 using the H. Lee Moffitt Cancer Center and Research Institute institutional database system. Inclusion criteria for chart review were adults above age 18 who had a positive culture (blood, urine, wound, abscess, cerebrospinal fluid) for S. lugdunensis. All culture samples were analyzed in the microbiology laboratory at the Moffitt Cancer Center and organism identification was performed through standardized microbiological testing methods: first, we perform coagulase test which will be negative, then we use VITEK2 machine with the GP ID Card (BioMerieux, Durham, NC, USA). An automated culture method was used to confirm the identification and susceptibilities of S. lugdunensis. General patient characteristics including age, gender, and underlying cancer diagnosis were included in the analysis. Patient cases were classified into either having a true S. lugdunensis infection versus a colonization/contamination when positive culture for S. lugdunensis was not considered to be clinically significant. For body fluid aspirates or wound cultures positive for S. lugdunensis, a true infection was diagnosed when local (e.g., erythema, wound drainage) and/or systemic symptoms (e.g., fever, leukocytosis) were present in addition to a positive culture. For urine cultures positive for S. lugdunensis, a true infection was diagnosed when urinary symptoms (e.g., frequency or burning with urination, hematuria) were present in addition to a positive culture. A true infection of the bloodstream or central nervous system was suspected only when clinically relevant symptoms were present in addition to a positive culture. Informed consent was waived due to the retrospective nature of this work and deidentified chart review. The methods of this study were approved by the University of South Florida Institutional Review Board (Approval #: Pro00034756) and Moffitt Cancer Center



Scientific Review Committee. Quantitative description was used for summarizing the data. Microsoft Excel (Sacramento, CA, USA) was used to summarize data in mean (± standard deviation) or number (percentage).

RESULTS

A total of 24 patients had a positive culture for *S. lugdunensis* at the H. Lee Moffitt Cancer Center and Research Institute within the study period. General characteristics of the patients are shown in **Table 1**. The ages of the patients ranged between 29 to 79 years (Mean age 60.9 ± 12.4 years). Thirteen patients were male and eleven patients were female. Underlying malignancies were also analyzed: 20 patients (83.3%) had solid malignancies, and 4 patients (16.7%) had hematologic malignancy such as acute myelogenous leukemia, chronic myelogenous leukemia and plasma cell leukemia. Among 20 patients with solid malignancies, 8 patients (37.5%) had urogenital cancers (three renal cell carcinomas among others), 7 patients (33.3%) had skin cancers (squamous cell carcinoma and melanoma), and 5 patients had other cancers such as colorectal, breast, or lung cancer (**Table 1**). None of the patients had neutropenia defined as an absolute neutrophil count less than 500 neutrophils per microliter of blood.

The source of cultures was analyzed (**Table 2**). Culture specimens were obtained from a body fluid aspirate or a wound in 12 patients (50%), 7 (29.2%) urine, four (16.7%) blood, and one cerebrospinal fluid. Based on clinical manifestation, 14 of the 24 patients (58.3%) were treated as a true infection, and the remainder as a contamination or colonization (10 out of 24 patients; 41.7%). In the group of patients diagnosed with a true infection, seven out of 14 (50%) were diagnosed with SSTI, one with a pelvic abscess (7%), one patient (7%) had a catheter-associated bloodstream infection, and five patients (35.7%) had a UTI. In patients diagnosed with a true infection, three cultures were polymicrobial. Two urine cultures grew

Table 1. General characteristics (age, gender, type of matignancy) of the patients included in the case series						
	All patients (N = 24)	True infection group (N = 14)	Colonization group (N = 10)			
Age, mean ± SD, years	60.9 ± 12.4	60.7 ± 14	61.1 ± 8.1			
Gender, No.						
Male	13	8	5			
Female	11	6	5			
Underlying malignancy						
Solid tumors, No.	20	12	8			
Urogenital cancer	8	5	3			
Skin cancer	7	3	4			
Other ^a	5	4	1			
Hematologic malignancy, No.	4	2	2			

Table 1. General characteristics (age, gender, type of malignancy) of the patients included in the case series

^aInclude cases of colorectal, breast, lung cancer, and dermatofibrosarcoma.

Table 2. Culture sc	ource in all patients	and in the patients	diagnosed with	true infection
---------------------	-----------------------	---------------------	----------------	----------------

	No. (%)	
	Number of patients	True infection
No. of patients	24 (100)	14 (62.5)
Blood, No. (%)	4 (16.7)	2 (14.3)
Urine, No. (%)	7 (29.2)	5 (35.7)
Wound or body fluid, No. (%)	12 (50.0)	7 (50)
CSF, No. (%)	1 (4.2)	0 (0)
CSE corebrospinal fluid		

CSF, cerebrospinal fluid.

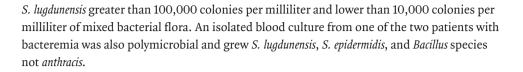

1C Infection & Chemotherapy

Characteristics of the patients that were diagnosed with a true infection versus colonization group are described in **Table 3** and **Table 4** respectively.

Out of 14 patients that had a culture positive for S. lugdunensis, seven (50%) were diagnosed with skin and soft tissue infection (SSTI) based on a positive wound or fluid aspirate culture and clinical presentation in six patients. One of the seven patients diagnosed with SSTI had polymicrobial bacteremia as described above. Polymicrobial nature of the isolated blood culture raised a possibility of a contamination. However, the patient had a dehisced wound with infected hardware near the thoracic spine, which was thought to be a potential source of patient's bacteremia. Among patients with SSTI, two patients had infection at the groin site, two in the thigh area, one in the abdominal wall, one at the prior thoracic region surgical site, and one patient had an infection at a prior below the knee amputation site. Of note, all seven patients with SSTIs had a prior history of surgery, such as a tumor resection, lymph node dissection, ventral hernia repair, or kyphoplasty. The most common presentation for patients with SSTI was pain at the surgical site in five patients, fever in three patients, purulent drainage from the wound in one patient, erythema at the surgical site in one patient, and wound dehiscence in one patient. All seven patients were treated with antibiotics as described below; in addition, image-guided aspiration or drainage was utilized in five out of seven patients. All patients improved after the treatment.

One patient was diagnosed with a deep pelvic abscess based on the clinical presentation and a positive intraoperative deep wound culture. This patient had a history of a prior pelvic surgery and underwent image-guided fluid drainage as described in **Table 3**. He was treated with antibiotics and subsequently improved.

Four patients out of 24 in our study had blood culture samples positive for *S. lugdunensis*. One patient had an intra-vascular device in place and was diagnosed with the catheter-associated blood-stream infection. In the second patient (as described above), the likely source of bacteremia was a spinal wound infection with infected hardware, therefore, this patient was included in the subgroup of patients diagnosed with SSTI. Based on their chart review, neither one of them was diagnosed with endocarditis, however, only the second patient had an echocardiography performed at the time of the diagnosis. In that particular patient, a transthoracic echocardiography was performed four days after bacteremia onset and was negative for any valvular changes to suggest a diagnosis of endocarditis. The above two patients were treated with intravenous antibiotics and improved. In the two remaining cases, blood culture contamination was diagnosed and treatment was not prescribed due to the lack of evidence of a clinically significant infection. Bacteremia did not re-occur in any of the patients.

Seven patients had positive urine culture for *S. lugdunensis* in a significant quantity, greater than 100,000 colonies per milliliter. Five patients were diagnosed with a true infection based on the presence of symptoms such as dysuria. As described earlier, two out of five patients with UTI had polymicrobial urine culture with *S. lugdunensis* isolated in a significant range greater than 100,000 colonies per milliliter; mixed bacterial flora was present in a non-significant range less than 10,000 colonies per milliliter. All five patients had significant

Case Gender Age	Underlying Malignancy	Specimen	Diagnosis/ Possible Source	Presentation/ Clinical Symptoms	Prior Procedures	CVC or Other Device	Time to Diagnosis of Infection ^a	Antibiotic Treatment	Other Treatment Intervention
 55 1	Urothelial cancer	Wound culture (deep abdominal wound)	Abdominal-pelvic subcutaneous abscess	Fever, chills, abdominal pain	Repair of large ventral hernia with primary closure	°N N	28 days	Cephalexin for 14 days	I&D of abdominal abscesses, Wound Vacuum placement
68	Poorly differentiated chordoma of the foot	Superficial wound culture	Below-knee amputation site soft tissue infection and fluid collection	Pain and burning at prior amputation site	Right below knee amputation	No	8 months and 26 days	Doxycycline and Ciprofloxacin for 14 days	none
67 1	Prostate cancer	Prostate cancer Body fluid aspirate culture	Pelvic abscess	Fever, chills	Robotic radical prostatectomy	oZ	2 months and 14 days	Linezolid for 14 days, followed by Sulfamethoxazole/ Trimethoprim for 28 days	CT-guided drainage of pelvic fluid collection
29	Dermatofibro- sarcoma	Body fluid aspirate culture	Left groin fluid collection at prior surgical site	Left groin pain	Inguinal mass resection	oZ	23 days	Amoxicillin/Clavulanate for 14 days	US-guided fluid collection aspiration
73 1	Metastatic penile cancer	Body fluid aspirate culture	Left thigh fluid collection	Left thigh erythema and pain	Total urethrectomy, peritoneal urethrostomy, bilateral groin lymph node dissection	Port	1 month and 29 days	Cephalexin for 28 days	US-guided drainage
47	Melanoma of the thigh	Body fluid aspirate culture	Left thigh abscess	Fever, pain at abscess site	Left thigh melanoma excision with groin LN dissection	No	2 months and 11 days	Vancomycin and Ampicillin/ Sulbactam for 3 days, transitioned to oral doxycycline on discharge for 14 more days	CT-guided drainage of abscess
1 1	Melanoma of the buttock	Body fluid culture (JP drain)	Groin surgical site infection (wound infection/cellulitis)	Fever, Purulent drainage from wound	Melanoma site resection and right groin lymphadenectomy	oZ	31 days	Amoxicillin/Clavulanate and ciprofloxacin for 10 days	JP drainage
64	AML, s/p allogeneic HSCT	Blood culture (one culture positive)	Bacteremia, possibly CVC-associated	Fatigue, leukopenia	None	Yes (Hickman catheter)	N/A	Vancomycin IV for 10 days	CVC removal
78	Renal cell carcinoma	Blood Culture (one culture positive, polymicrobial)	Bacteremia, from prior surgical wound infection/dehiscence	Wound dehiscence	Spinal instrumentation and fusion	No	1 month and 18 days	Vancomycin IV and oral Ciprofloxacin for 42 days	Spinal hardware removal
64 0 1 0	Germ cell testicular cancer	Urine culture	Ш	Dysuria, UA pyuria WBC >100/hpf, abdominal pain	None	Left ureteral stent	3 months and 27 days	Ciprofloxacin for 14 days	none
64	Renal cell carcinoma	Urine culture	UTI	Urinary retention, UA pyuria WBC >100/hpf	Left open radical nephrectomy	Intermittent straight cath- eterizations	26 days	Ciprofloxacin for 10 days	none
20	Metastatic breast cancer	Urine culture	5	UTI symptoms, not other specified, UA pyuria WBC >100/ hpf	none	Implantable port	N/A	Nitrofurantoin for 14 days	none
5	Metastatic colorectal cancer	Urine culture	ITU	Urinary frequency, pain with urination, UA WBC >100/hpf	none	none	N/A	Trimethoprim-sulfamethoxazole for 14 days	none
62	Chronic lymphocytic leukemia	Urine culture	UTI	Frequent urination, UA WBC >100/hpf	none	none	N/A	Ciprofloxacin for 7 days	none





Staphylococcus lugdunensis infection in cancer patients

ase	Gender	Age	Underlying malignancy	Specimen	Diagnosis/ Possible Source	Presentation/ Clinical Symptoms	Prior Procedures	CVC or Other Device	Antibiotic Treatment	Other Treatment Intervention
1	F	60	Squamous cell carcinoma of skin/ hand	Wound	Colonization	Chronic non-healing radiation ulcer	Surgical resection of radiation ulcer	None	Not treated	None
2	М	43	Metastatic melanoma	CSF	Contamination	None	Intrathecal cytarabine injection	Ommaya reservoir	Not treated	None
3	Μ	59	Chronic lymphocytic leukemia	Wound	Colonization	Non-healing scalp wound	Wound debridement, scalp flap	Port	Cephalexin given post- operatively after flap placed; wound was not suspected to be infected	None
4	М	69	Bladder cancer	Urine	Colonization	None	Cystourethroscopy	None	Prophylactic Bactrim	None
5	F	65	Squamous cell carcinoma of skin	Wound	Colonization	Painful nodule	Recent excision of cancer	None	Not treated	None
6	F	58	Squamous cell carcinoma of skin	Wound	Colonization	Pain and erythema	Recent excision of cancer	None	Not treated	None
7	F	72	Cervical cancer	Urine	Colonization	Hematuria	None	None	Not treated	None
8	М	58	Squamous cell carcinoma of lung	Wound	Colonization	Erythema of skin	None	None	Not treated	None
9	Μ	68	Renal cell carcinoma	Blood	Colonization	Hypotension	None	None	Vancomycin initially, then discontinued as culture was felt to be contaminant, hypotension was attributed to volume depletion	None
10	F	59	Plasma cell leukemia	Blood	Colonization	Fever, diarrhea, vomiting	None	None	Vancomycin initially, then discontinued as symptoms were attributed to other diagnosis	None

Table 4. Characteristics of the patients diagnosed with a colonization or contamination

CVC, central venous catheter; F, female; M, male; CSF, cerebrospinal fluid.

pyuria on urinalysis, defined as a presence of 100 or more white blood cells (WBC) per high power field (hpf). One patient had a ureteral stent in place and one patient used intermittent straight catheterizations on a regular basis. All five patients received antibiotic treatment as indicated in **Table 3** and all five improved. There were two patients diagnosed with asymptomatic *S. lugdunensis* bacteriuria. One of those two patients received antibiotics (trimethoprime/sulfamethoxazole [TMP/SMX]) in view of a scheduled urologic procedure.

All 14 patients that were diagnosed with a true infection were treated with antibiotics (**Table 3**). One patient diagnosed with asymptomatic *S. lugdunensis* bacteriuria was treated in view of an upcoming invasive urologic procedure. The most common regimens included ciprofloxacin in 3 (21%) patients, followed by cephalexin in 2 patients (14.3%). Other antimicrobials such as linezolid, amoxicillin/clavulanate, sulfamethoxazole/trimethoprim, nitrofurantoin as well as combination therapy was used as indicated in **Table 3**. The duration of therapy varied from one week to 6 weeks. Both patients with bacteremia were treated with intravenous therapy. All patient had resolution of their infectious process.

Susceptibility data confirmed that *S. lugdunensis* was susceptible to most of the antibiotics except for penicillin G, which showed 100% resistance in our patient population (**Table 5**). Susceptibility to oxacillin was 86.96%. For the antibiotics gentamicin, linezolid, rifampin, synercid, tigecycline, vancomycin and nitrofurantoin, *S. lugdunensis* showed 100% susceptibility. To other antibiotics, *S. lugdunensis* showed 80-90% susceptibility as indicated in **Table 4**.



Table 5.	Antibiotic	susceptibility	data

Antibiotic Susceptibility data	0
Antibiotic Type	Sensitivity (%)
Ciprofloxacin	90.9
Clindamycin	95.2
Erythromycin	90.9
Gentamicin	100
Levofloxacin	90.9
Linezolid	100
Oxacillin	87.0
Penicillin G	0
Rifampin	100
Synercid	100
Tetracycline	95.2
Tigecycline	100
TMP-SMX	80
Vancomycin	100
Nitrofurantoin	100

TMP/SMX, trimethoprim-sulfamethoxazole.

DISCUSSION

S. lugdunensis is a Gram-positive, catalase-positive, CoNS that is a part of the normal skin flora [7]. It most commonly colonizes the perineal and groin areas of the body [7]. Although *S. lugdunensis* is part of CoNS group, it is considered virulent and can cause destructive disease, therefore, isolation of this organism in culture should be taken seriously. Immunocompromised patients may be more vulnerable; however, limited data is available on *S. lugdunensis* infections in cancer patients. We performed a retrospective chart review of the patients with positive cultures for this organism. True infection was diagnosed in 14 out of 24 patients (58.3%). Of these, 11 cultures were monomicrobial and positive only for *S. lugdunensis*, and three cultures were polymicrobial as described above.

In our case series, skin and soft tissue infection was common and diagnosed in 7 patients (50%) with clinically significant isolates for *S. lugdunensis*. This is consistent with prior studies indicating that *S. lugdunensis* is a common pathogen of SSTI in the general population [4, 11, 12]. A recent study characterizing *S. lugdunensis* infections in cancer patients from MD Anderson Cancer Center Institute found skin and soft tissue infection in 80% of the cases [9]. Of note, all of these patients had recent surgery or an invasive intervention in the area where infection developed.

Four patients out of 24 in our study had blood culture samples positive for *S. lugdunensis*. Clinically significant bacteremia was established in 2 patients and was treated; blood contamination with *S. lugdunensis* was diagnosed in the other two patients. Even though *S. lugdunensis* is a part of the normal skin flora and its isolation in blood cultures can represent contamination, the detection of this organism even in a single blood culture should be thoroughly evaluated as *S. lugdunensis* bacteremia can be associated with an aggressive infection such as endocarditis [3, 13, 14]. A small study by Fadel et al. found that clinically significant bacteremia occurred in 16 out of 29 (45%) patients with single *S. lugdunensis*positive blood cultures [15]. None of the patients in their study experienced bacteremia relapse; no cases of endocarditis were reported either [15]. The study by Zinkernagel et al. reported a 50% incidence of infective endocarditis in patients with *S. lugdunensis* bacteremia; all of the cases with endocarditis were community-acquired [13]. Most of the other cases of clinically significant *S. lugdunensis* bacteremia, especially if health-care associated, were



known to be associated with central venous catheters [13, 16, 17]. Of note, our study had very few patients with underlying hematological malignancies (16.7%), whereas most had a solid malignancy as an underlying diagnosis. This could be explained by a common use of prophylactic antibiotics such as fluoroquinolones and TMP/SMX in patients with hematologic malignancies and neutropenia. Both fluoroquinolones and TMP/SMX have high activity against *S. lugdunensis*, potentially preventing the majority of infections caused by this organism but not by other CoNS species in this particular patient population.

In our study, 7 patients were found to have urine cultures positive for *S. lugdunensis*. Five out of seven patients were diagnosed with UTI and were treated with antibiotics. In addition, one out of two patients in the colonized group received antibiotics due to an upcoming invasive urologic procedure. Our study shows a much higher rate of diagnosis of *S. lugdunensis*-associated UTI compared to other case series. In the study by Haile et al., only 9 out of 30 patients (30%) with a urine culture positive for *S. lugdunensis* were thought to be clinically significant and treated for UTI [8]. A recent article by Nesher et al. characterizing *S. lugdunensis* infections in cancer patients at the MD Anderson Cancer Institute reported a very low rate of *S. lugdunensis* genito-urinary infections in only 2 out of 45 patients [9]. Based on the prior literature review, *S. lugdunensis* is considered an infrequent cause of UTI, despite its common colonization of the groin and perineum.

Prior studies confirm that *S. lugdunensis* remains susceptible to a variety of antimicrobial agents [1, 2]. In our study, resistance to penicillin G was universal at 100% and about 10% of all the isolates were resistant to oxacillin. A study by Kleiner et al. reported only 1 out of 35 isolates (3%) being resistant to oxacillin [11]. Another study of Tan et al., reported only 5% resistance to oxacillin in 106 analyzed isolated [18]. Penicillin and oxacillin resistance in our case series appear to be higher than has been reported in the literature, likely reflecting prior antibiotic exposure in our specific patient population.

Our case series indicate that, similar to the general population, *S. lugdunensis* most commonly causes skin and soft tissue infections in cancer patients, but unlike prior studies we saw more patients with UTIs. The incidence of clinically significant bacteremia was low with no cases of endocarditis in our study. We observed that *S. lugdunensis* remains susceptible to a variety of antibiotics, with all isolates susceptible to vancomycin and linezolid and most remain susceptible to fluoroquinolone and TMP/SMX. The limitation of our study is its retrospective nature and small sample size. In conclusion, *S. lugdunensis*, an organism that belongs to CoNS group, has a tendency to cause clinically significant and even aggressive infections, compared to other CoNS species. However, none of our patients had life-threatening infections and all recovered with appropriate antibiotic therapy.

REFERENCES

- Argemi X, Hansmann Y, Riegel P, Prévost G. Is *Staphylococcus lugdunensis* significant in clinical samples? J Clin Microbiol 2017;55:3167-74.
 PUBMED | CROSSREF
- Frank KL, Del Pozo JL, Patel R. From clinical microbiology to infection pathogenesis: how daring to be different works for *Staphylococcus lugdunensis*. Clin Microbiol Rev 2008;21:111-33.
 PUBMED | CROSSREF



- Choi SH, Chung JW, Lee EJ, Kim TH, Lee MS, Kang JM, Song EH, Jun JB, Kim MN, Kim YS, Woo JH, Choi SH. Incidence, characteristics, and outcomes of *Staphylococcus lugdunens*is bacteremia. J Clin Microbiol 2010;48:3346-9.
 PUBMED | CROSSREF
- Böcher S, Tønning B, Skov RL, Prag J. Staphylococcus lugdunensis, a common cause of skin and soft tissue infections in the community. J Clin Microbiol 2009;47:946-50.
- Liu PY, Huang YF, Tang CW, Chen YY, Hsieh KS, Ger LP, Chen YS, Liu YC. *Staphylococcus lugdunensis* infective endocarditis: a literature review and analysis of risk factors. J Microbiol Immunol Infect 2010;43:478-84.

PUBMED | CROSSREF

- Sampathkumar P, Osmon DR, Cockerill FR 3rd. Prosthetic joint infection due to *Staphylococcus lugdunensis*. Mayo Clin Proc 2000;75:511-2.
 PURMED L CROSSREF
- 7. Becker K, Heilmann C, Peters G. Coagulase-negative staphylococci. Clin Microbiol Rev 2014;27:870-926. PUBMED | CROSSREF
- Haile DT, Hughes J, Vetter E, Kohner P, Snyder R, Patel R, Cockerill FR 3rd. Frequency of isolation of *Staphylococcus lugdunensis* in consecutive urine cultures and relationship to urinary tract infection. J Clin Microbiol 2002;40:654-6.
 PUBMED | CROSSREF
- Nesher L, Tarrand J, Chemaly RF, Rolston KV. *Staphylococcus lugdunensis* infections, filling in the gaps: a 3-year retrospective review from a comprehensive cancer center. Support Care Cancer 2017;25:1063-9.
 PUBMED | CROSSREF
- Noguchi N, Fukuzawa M, Wajima T, Yokose K, Suzuki M, Nakaminami H, Kawai T, Moriyasu F, Sasatsu M. Specific clones of *Staphylococcus lugdunensis* may be associated with colon carcinoma. J Infect Public Health 2018;11:39-42.
 PUBMED | CROSSREF
- Kleiner E, Monk AB, Archer GL, Forbes BA. Clinical significance of *Staphylococcus lugdunensis* isolated from routine cultures. Clin Infect Dis 2010;51:801-3.
 PUBMED | CROSSREF
- Papapetropoulos N, Papapetropoulou M, Vantarakis A. Abscesses and wound infections due to *Staphylococcus lugdunensis*: report of 16 cases. Infection 2013;41:525-8.
 PUBMED | CROSSREF
- Zinkernagel AS, Zinkernagel MS, Elzi MV, Genoni M, Gubler J, Zbinden R, Mueller NJ. Significance of *Staphylococcus lugdunensis* bacteremia: report of 28 cases and review of the literature. Infection 2008;36:314-21.
 PUBMED | CROSSREF
- Non LR, Santos CA. The occurrence of infective endocarditis with *Staphylococcus lugdunensis* bacteremia: a retrospective cohort study and systematic review. J Infect 2017;74:179-86.
 PUBMED | CROSSREF
- Fadel HJ, Patel R, Vetter EA, Baddour LM. Clinical significance of a single *Staphylococcus lugdunensis*-positive blood culture. J Clin Microbiol 2011;49:1697-9.
 PUBMED | CROSSREF
- Ebright JR, Penugonda N, Brown W. Clinical experience with *Staphylococcus lugdunensis* bacteremia: a retrospective analysis. Diagn Microbiol Infect Dis 2004;48:17-21.
- Yeh CF, Chang SC, Cheng CW, Lin JF, Liu TP, Lu JJ. Clinical features, outcomes, and molecular characteristics of community- and health care-associated *Staphylococcus lugdunensis* infections. J Clin Microbiol 2016;54:2051-7.
 PUBMED | CROSSREF
- Tan TY, Ng SY, He J. Microbiological characteristics, presumptive identification, and antibiotic susceptibilities of *Staphylococcus lugdunensis*. J Clin Microbiol 2008;46:2393-5.
 PUBMED | CROSSREF