


## CASE REPORT

# Simultaneous intraocular and cutaneous extranodal NK/T-cell lymphoma refractory to multiple therapies including pembrolizumab

Peter Mallal<sup>1</sup>  | Benhur Ammanuel<sup>2</sup> | Rohen White<sup>3</sup> | Chris Kennedy<sup>4</sup> | Chan Yoon Cheah<sup>1,5,6</sup>

<sup>1</sup>Department of Haematology, Sir Charles Gairdner Hospital, Nedlands, WA, Australia

<sup>2</sup>Department of Anatomical Pathology, Pathwest Laboratory Medicine, Nedlands, WA, Australia

<sup>3</sup>Department of Radiation Oncology, Sir Charles Gairdner Hospital, Nedlands, WA, Australia

<sup>4</sup>St John of God Eye Clinic, Subiaco, WA, Australia

<sup>5</sup>Department of Haematology, Pathwest Laboratory Medicine, Nedlands, WA, Australia

<sup>6</sup>Medical School, University of Western Australia, Crawley, WA, Australia

## Correspondence

Peter Mallal, Department of Haematology, Sir Charles Gairdner Hospital, Hospital Avenue, Nedlands, WA, Australia.  
Email: petermallal93@gmail.com

## Funding information

There was no funding for the writing of this case report.

## Key Clinical Message

Floater or visual disturbance in a patient with ENKL should prompt evaluation for possible vitreoretinal involvement. Lymphoma with ocular involvement should be treated aggressively and in most cases heralds CNS involvement.

## KEYWORDS

ENKL, ENKTL, hematology, lymphoma, ocular lymphoma, pembrolizumab

## 1 | INTRODUCTION

An 80-year-old woman underwent vitrectomy for recurrent uveitis, demonstrating lymphocytic vitreous fluid. Less than a month later, skin biopsy confirmed the diagnosis of extranodal NK/T-cell lymphoma. Chemotherapy with SMILE (steroid—dexamethasone, methotrexate, ifosfamide, L-asparaginase, and etoposide) was poorly tolerated despite reduced doses, while pembrolizumab was ineffective.

Extranodal NK/T-cell nasal type lymphoma (ENKL) is an aggressive malignancy, which presents with a midline destructive lesion in the upper respiratory tract in 60 to 90% of patients.<sup>1-4</sup> ENKL is most common in Asian and Hispanic populations where it accounts for approximately 5% of lymphoma;

however, it is rare in Western populations.<sup>5,6</sup> The characteristic features of the disease are expression of NK cell markers (CD2, CD3, and CD56), cytotoxic molecules (granzyme B, perforin, TIA1), EBV infection of the neoplastic cells, and angiocentric growth pattern with vascular wall necrosis.<sup>1,7</sup>

The prognosis of ENKL is poor, with 5-year overall survival rates with traditional anthracycline containing regimens (eg, CHOP) ± radiotherapy of 20%-50%.<sup>3,4</sup> Part of the reason for the poor prognosis is the lack of efficacy of anthracyclines due to excretion from ENKL cells by P-glycoprotein. Chemotherapy regimens incorporating L-asparaginase such as SMILE (steroid—dexamethasone, methotrexate, ifosfamide, L-asparaginase, and etoposide) have shown more promise.<sup>8</sup>

This is an open access article under the terms of the Creative Commons Attribution-NonCommercial-NoDerivs License, which permits use and distribution in any medium, provided the original work is properly cited, the use is non-commercial and no modifications or adaptations are made.

© 2021 The Authors. *Clinical Case Reports* published by John Wiley & Sons Ltd.

Extra-nasal ENKL represents approximately one quarter of cases.<sup>4</sup> The most common extranasal primary sites described in the International Peripheral T-Cell Lymphoma Project were the intestine (37%), skin (26%), testis (17%), and lung (14%).<sup>4</sup> CNS involvement in ENKL is rare and concomitant CNS, and extranasal ENKL is particularly uncommon, with no prior reported cases to our knowledge. Here, we report a patient with concomitant CNS and cutaneous ENKL who was refractory to multiple lines of therapy.

## 2 | CASE REPORT

An 80-year-old Italian-born woman presented with floaters in both visual fields. An initial diagnosis of bilateral anterior uveitis was made, and she was treated with multiple courses of topical steroids. Six months later, she was referred to a subspecialist ophthalmologist due to suboptimal clinical response. At this time, she had 6/12+ visual acuity in her right eye and less than 6/15 in her left eye. Ocular pressures were normal. On slit lamp examination, there were bilateral pigmented keratic precipitates, with many bilateral vitreous cells and extensive inflammatory debris. Recent investigations for the cause of the uveitis had been negative, and the ophthalmologist at this time was suspicious of intraocular lymphoma. A diagnostic-therapeutic vitrectomy of the left eye was performed. Microscopy showed scattered small lymphocytes,

and there were inadequate cell numbers for flow cytometry, as commonly occurs in cases of intraocular lymphoma. The visual acuity of the left eye improved from less than 6/15 to 6/7.5 two weeks later.

Shortly after, tender erythematous left leg nodules, unintentional weight loss, and night sweats emerged. She was treated with antibiotics without improvement. The rash progressed to involve the trunk and fresh skin biopsy of this lesion was performed (Figure 1).

### 2.1 | Histology

Histological examination shows moderate dermal and subcutaneous infiltrate of abnormal intermediate-sized lymphocytes with irregular, hyperchromic nuclei. Epidermotropism is negligible. The subcutaneous infiltrate is reminiscent of lobular panniculitis; however, there is no significant fat rimming or necrosis. In areas, the infiltrate is predominantly peri-adnexal and perivascular with focal angioinvasion and perineural spread but without associated fibrinoid necrosis of vessel walls (Figure 2A-B).

### 2.2 | Immunohistochemistry

The lymphoma cells express CD2, CD3 (cytoplasmic), CD4 (partial), CD56, GATA3, TIA1, granzyme B, perforin, and



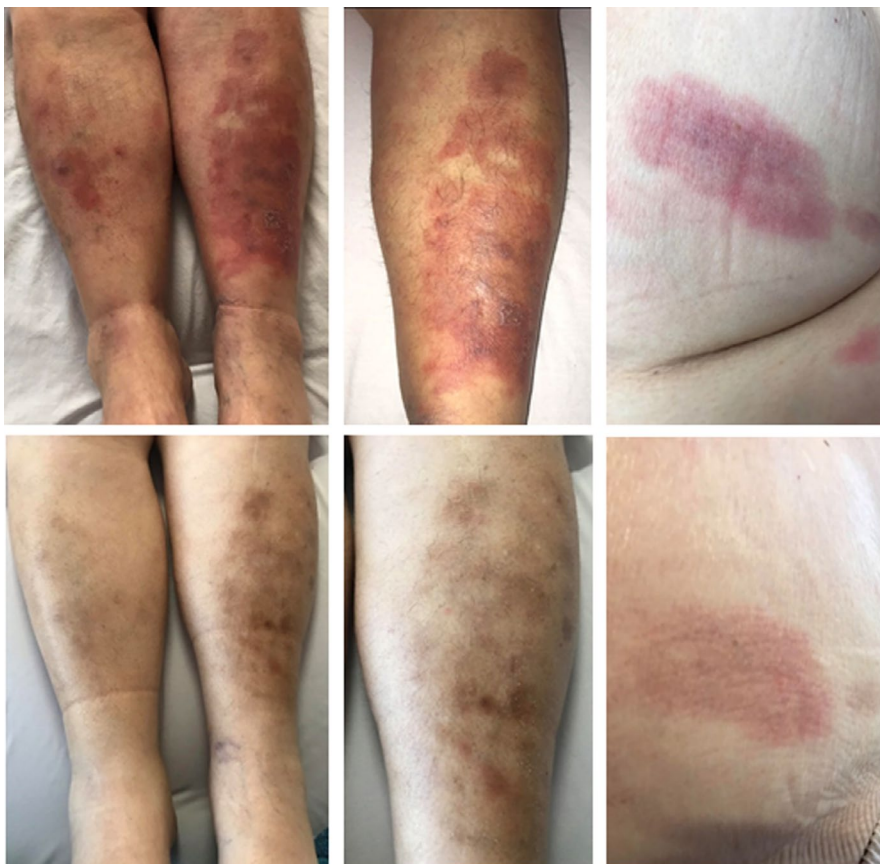

**FIGURE 1** Multiple confluent erythematous nodules and plaques in the lower legs and lower back at presentation (upper panel). Resolution of skin lesions with residual pigmentation following 2 cycles of SMILE chemotherapy (lower panel)

**FIGURE 2** Skin biopsy histopathology and immunochemistry (A) Diffuse dermal and subcutaneous infiltrate of lymphoma cells (H and E, x20). (B) Higher magnification demonstrating medium to large in size pleomorphic lymphoma cells with hyperchromatic nuclei and irregular nuclear outlines (H and E x400). (C) Prominent involvement of the subcutaneous fat in a pattern reminiscent of lobular panniculitis. (D) Epstein-Barr Virus Encoded RNA (EBER) expression of lymphoma cells, with perivascular (red arrow) and perineurial (blue arrow) distribution. (E) Diffuse nuclear expression of GATA3 by the lymphoma cells in the subcutis. (F) Strong expression of cytotoxic proteins including granzyme (demonstrated here), TIA-1, and perforin



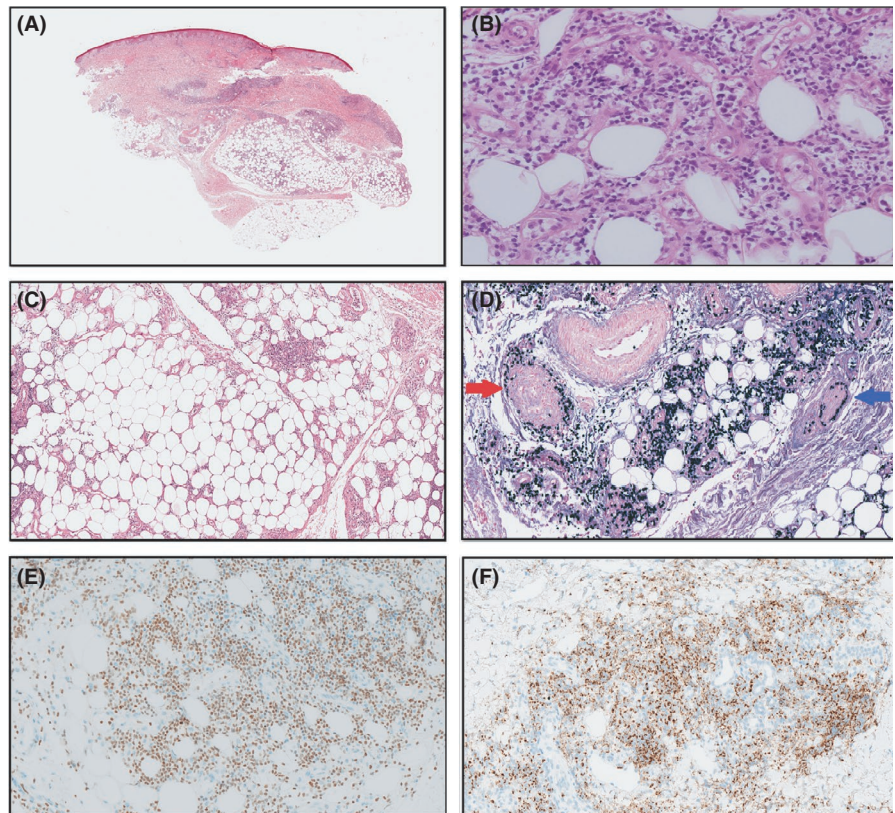

EBER but not for CD7, CD8, CD5, CD30, LMP1, PD1, CD303, MPO, or CD68 (Figure 2C-F).

The patient underwent  $^{18}\text{F}$ -fluorodeoxyglucose (FDG) positron emission tomography with computed tomography (PET-CT) scan, demonstrating mostly cutaneous disease in the legs with a single mildly FDG avid mildly prominent lymph node in the left inguinal region. There was no evidence of visceral or bone marrow involvement on PET/CT, although bone marrow biopsy was not performed as she was considered to be stage IVB on the basis of CNS (intraocular) involvement. Lumbar puncture was performed, and initial cerebrospinal fluid (CSF) cytology was reported as suspicious for leptomeningeal involvement although flow cytometry was negative. She was treated with three doses of intrathecal methotrexate, and subsequent CSF samples were negative for malignancy.

Apart from an elevated lactate dehydrogenase (2.2 x upper limit of normal), the remainder of the baseline blood tests was within normal limits and HIV and hepatitis B and C serology were negative.

The patient was treated with 2 cycles of SMILE chemotherapy, with 50% reduced doses of methotrexate, ifosfamide, and etoposide complicated by fluid overload, atrioventricular nodal re-entry tachycardia requiring accessory pathway ablation, ifosfamide encephalopathy, and subsegmental pulmonary embolism in the context of L-asparaginase therapy despite antithrombin 3 replacement.

PET-CT post 2 cycles SMILE chemotherapy demonstrated resolution of lower leg cutaneous and left inguinal lymph-node activity. Repeat lumbar puncture demonstrated no evidence of residual leptomeningeal lymphoma. There was clinical response of the cutaneous disease with residual skin pigmentation (Figure 1). Due to cumulative toxicity of therapy, there was a substantial decline in performance status precluding further administration of reduced dose SMILE. As the chemotherapy administered to that point was considered insufficient to eradicate intraocular disease, binocular radiotherapy (20 Gray in 10 fractions) was administered. A highly conformal volumetric arc megavoltage external beam radiotherapy technique was utilized. Therapy was well tolerated with temporary eye dryness, which responded to topical lubricant. A subjective improvement in vision was noted by the second-week posttherapy (she regained the ability to read).

Unfortunately, six weeks following completion of SMILE, new cutaneous lesions emerged on the back, biopsy confirmed as ENKL recurrence. Treatment with four cycles of 100mg of intravenous pembrolizumab at 3 weekly intervals failed to achieve a clinical response. Third-line chemotherapy with P-GEMOX (pegaspargase, gemcitabine, and oxaliplatin) resulted in reduction in the skin lesions, however, after three cycles the patient developed confusion, seizures and new focal neurological deficits. Lumbar puncture showed recurrent leptomeningeal ENKL; the patient was offered palliative care and died four days later.

### 3 | DISCUSSION

Extranodal NK/T-cell lymphoma (ENKL) is a rare and aggressive form of lymphoma accounting for approximately 10% of peripheral T-cell lymphoma cases internationally and 1% of lymphoma overall.<sup>4</sup> The typical clinical presentation is of a destructive lesion in the upper aerodigestive tract, usually in patients of Asian descent, responding well to radiotherapy in the early stages. Important adverse prognostic factors for ENKL treated with nonanthracycline-based regimens are age greater than 60 years, stage III or IV disease, distant lymph-node involvement, non-nasal type disease and detectable EBV viral DNA titer.<sup>9</sup> While localized nasal disease typically responds to initial treatment with chemoradiotherapy, extranasal disease has consistently been shown to confer a worse prognosis and is generally treated with intensive chemotherapy.<sup>9,10</sup> This case describes an Australian woman of Italian ancestry who presented with cutaneous and ocular ENKL, without any nasal disease. The histology and immunohistochemistry are consistent with classically described cases, with NK cell markers, EBV positivity, cytotoxic profile, and angioinvasion all present. CD3 positivity on immunohistochemistry in this case reflects cytoplasmic CD3 epsilon expression which unlike surface CD3 is usually positive in ENKL.<sup>1</sup>

Primary cutaneous ENKL is rare, fewer than 100 cases have been described in the literature with the majority of these being Asian patients.<sup>11–15</sup> The dermatological findings are varied and include subcutaneous nodules, erythematous papules, cellulitis, and ulcerations which can occur at any site but appear more common at the extremities.<sup>11–15</sup> Radiotherapy alone is a successful treatment in localized cutaneous disease, with 80% of patients responding. For more advanced stage cutaneous disease, radiotherapy is not feasible and systemic chemotherapy is indicated.<sup>11</sup> The skin manifestations in this case were consistent with those described in previous case reports of primary cutaneous ENKL, with erythematous nodules and plaques predominantly in the legs. There was widespread skin involvement in more than two noncontiguous skin regions, conferring a T3 designation on the TNM staging system and significantly worse prognosis.<sup>14</sup>

ENKL with ocular involvement is extremely rare, and only four biopsy-proven case reports were identified in the medical literature.<sup>16–19</sup> There have been other cases described which likely represent ocular involvement, without histological evidence.<sup>20,21</sup> All cases described have occurred in patients with nasal ENKL as opposed to extranasal. Uveitis was the primary finding in all cases of previously described ocular ENKL, with or without retinal/choroidal detachments.<sup>16–22</sup> In the current case, the patient presented with recurrent uveitis and vitreous hypercellularity, with no other causes found.

True CNS ENKL is extremely rare, and the optimal therapy is unknown. The use of CNS penetrating agents such as high-dose methotrexate and cytarabine is the mainstay of therapy in B-cell lymphoma with CNS involvement, although these agents are challenging to deliver in very elderly patients, as highlighted by this report.

The frontline management of ENKL has moved toward asparaginase-based chemotherapy.<sup>23–27</sup> SMILE was evaluated in a phase 2 trial of 38 patients with stage IV, relapsed or refractory ENKL demonstrating a complete response rate of 45% after 2 cycles and 1 year OS of 55%.<sup>28</sup> SMILE results in considerable toxicity and is challenging to deliver in elderly patients.<sup>28,29</sup> There is emerging evidence of the efficacy and safety of other asparaginase containing regimens such as DDGP (cisplatin, dexamethasone, gemcitabine, and pegaspargase) and P-GEMOX (pegaspargase, gemcitabine, and oxaliplatin) in the treatment of ENKL.<sup>29–34</sup> A recent randomized trial showing superior disease control and favorable toxicity for DDGP relative to SMILE represents a welcome advance for patients with this aggressive disease.<sup>35</sup>

The management of refractory ENKL is challenging in any patient, but particularly so in the very elderly. We elected to use the immune checkpoint inhibitor pembrolizumab on the basis of encouraging data from case reports and small case series.<sup>36–38</sup> Unfortunately, our patient did not derive benefit from the agent and was effectively refractory to every therapeutic intervention apart from a brief symptomatic improvement from binocular radiotherapy. Reduced dose SMILE was poorly tolerated and limited therapy to two cycles. Based on recent randomized trial data, DDGP appears both more active and better tolerated and should be considered a preferred frontline approach. Further trials incorporating novel agents such as pembrolizumab are required to improve outcomes for patients with ENKL.

### DISCLOSURES

CYC: consulting/advisory/honoraria—Roche, Janssen, MSD, Gilead, Ascentage Pharma, Acerta, Loxo Oncology, TG therapeutics; research funding—Celgene, Roche, Abbvie; travel expenses—Roche.

### CONFLICT OF INTEREST

None declared.

### AUTHOR CONTRIBUTIONS

Dr Benhur Ammanuel: contributed the pathology section and second figure. Dr Rohen White: contributed the radiotherapy section. Dr Chris Kennedy: contributed the ophthalmology section. Dr Peter Mallal and Professor Chan Cheah: completed the remainder of the case report and the editing.

## ETHICAL STATEMENT

Written informed consent was obtained from the patient for writing and publication of this case report. Consent was taken from the patient's next of kin following their death.

## DATA AVAILABILITY STATEMENT

Data sharing not applicable to this article as no datasets were generated or analyzed during the current study.

## ORCID

Peter Mallal  <https://orcid.org/0000-0001-9571-9779>

## REFERENCES

1. Swerdlow SHCE, Harris NL, et al. *World health organization classification of tumours of haematopoietic and lymphoid tissues*. Lyon: IARC Press; 2008.
2. Pagano L, Gallamini A, Trape G, et al. NK/T-cell lymphomas 'nasal type': an Italian multicentric retrospective survey. *Ann Oncol*. 2006;17(5):794-800.
3. Lee J, Suh C, Park YH, et al. Extranodal natural killer T-cell lymphoma, nasal-type: a prognostic model from a retrospective multicenter study. *J Clin Oncol*. 2006;24(4):612-618.
4. Au WY, Weisenburger DD, Intragumtornchai T, et al. Clinical differences between nasal and extranasal natural killer/T-cell lymphoma: a study of 136 cases from the International Peripheral T-Cell Lymphoma Project. *Blood*. 2009;113(17):3931-3937.
5. Au WY, Ma SY, Chim CS, et al. Clinicopathologic features and treatment outcome of mature T-cell and natural killer-cell lymphomas diagnosed according to the World Health Organization classification scheme: a single center experience of 10 years. *Ann Oncol*. 2005;16(2):206-214.
6. Laurini JA, Perry AM, Boilesen E, et al. Classification of non-Hodgkin lymphoma in Central and South America: a review of 1028 cases. *Blood*. 2012;120(24):4795-4801.
7. Elenitoba-Johnson KS, Zarate-Osorno A, Meneses A, et al. Cytotoxic granular protein expression, Epstein-Barr virus strain type, and latent membrane protein-1 oncogene deletions in nasal T-lymphocyte/natural killer cell lymphomas from Mexico. *Mod Pathol*. 1998;11(8):754-761.
8. Yoshimori M, Takada H, Imadome K, et al. P-glycoprotein is expressed and causes resistance to chemotherapy in EBV-positive T-cell lymphoproliferative diseases. *Cancer Med*. 2015;4(10):1494-1504.
9. Kim SJ, Yoon DH, Jaccard A, et al. A prognostic index for natural killer cell lymphoma after non-anthracycline-based treatment: a multicentre, retrospective analysis. *Lancet Oncol*. 2016;17(3):389-400.
10. Kim SJ, Yang DH, Kim JS, et al. Concurrent chemoradiotherapy followed by L-asparaginase-containing chemotherapy, VIDL, for localized nasal extranodal NK/T cell lymphoma: CISL08-01 phase II study. *Ann Hematol*. 2014;93(11):1895-1901.
11. Ahn HK, Suh C, Chuang SS, et al. Extranodal natural killer/T-cell lymphoma from skin or soft tissue: suggestion of treatment from multinational retrospective analysis. *Ann Oncol*. 2012;23(10):2703-2707.
12. Berti E, Recalcati S, Girgenti V, Fanoni D, Venegoni L, Vezzoli P. Cutaneous extranodal NK/T-cell lymphoma: a clinicopathologic study of 5 patients with array-based comparative genomic hybridization. *Blood*. 2010;116(2):165-170.
13. Choi YL, Park JH, Namkung JH, et al. Extranodal NK/T-cell lymphoma with cutaneous involvement: 'nasal' vs. 'nasal-type' subgroups—a retrospective study of 18 patients. *British J Dermatol*. 2009;160(2):333-337.
14. Lee WJ, Jung JM, Won CH, et al. Cutaneous extranodal natural killer/T-cell lymphoma: a comparative clinicopathologic and survival outcome analysis of 45 cases according to the primary tumor site. *J Am Acad Dermatol*. 2014;70(6):1002-1009.
15. Vasconcelos PD, Ferreira C, Soares-Almeida L, Filipe P. Multifocal primary cutaneous extranodal NK/T lymphoma nasal type. *An Bras Dermatol*. 2016;91(2):219-221.
16. Cimino L, Chan C-C, Shen D, et al. Ocular involvement in nasal natural killer T-cell lymphoma. *Int Ophthalmol*. 2009;29(4):275-279.
17. Lee HS, Lee SM, Shin SH, Kim YS, Joo Y-D. Nasal Type NK/T Cell Lymphoma with Cutaneous and Ocular Involvement: A Case Report. *Blood*. 2007;110(11):4434.
18. Türker B, Uz B, Işık M, et al. Nasal Natural Killer/T-cell Lymphoma with Skin, Eye, and Peroneal Nerve Involvement. *Turkish J Hematol*. 2012;29(4):413-419.
19. Yoo JH, Kim SY, Jung KB, Lee JJ, Lee SJ. Intraocular involvement of a nasal natural killer T-cell lymphoma: a case report. *Korean J Ophthalmol*. 2012;26(1):54-57.
20. Hughes E, Fogarty H, Fortune A, Keegan D. Ocular presentation of natural killer/T-cell lymphoma in a Caucasian man. *BMJ Case Rep*. 2016;2016.
21. Zhang F, Duan X, Liu K. A case report of an extranodal NK/T-cell lymphoma nasal type, occurring primarily in eyes with masquerade syndrome. *Medicine (Baltimore)*. 2019;98(11):e14836.
22. Meel R, Dhiman R, Wadhvani M, Kashyap S, Sharma S, Gogia A. Isolated extranodal natural killer T-Cell lymphoma of the orbit in a young patient: Complete regression with the SMILE Regimen. *Ocular Oncol Pathol*. 2017;3(1):45-48.
23. Jiang M, Zhang L, Xie L, et al. A phase II prospective study of the "Sandwich" protocol, L-asparaginase, cisplatin, dexamethasone and etoposide chemotherapy combined with concurrent radiation and cisplatin, in newly diagnosed, I/II stage, nasal type, extranodal natural killer/T-cell lymphoma. *Oncotarget*. 2017;8(30):50155-50163.
24. Liang R, Gao GX, Chen JP, et al. A phase 2 study of methotrexate, etoposide, dexamethasone, and pegaspargase chemotherapy for newly diagnosed, relapsed, or refractory extranodal natural killer/T-cell lymphoma, nasal type: a multicenter trial in Northwest China. *Hematol Oncol*. 2017;35(4):619-629.
25. Xu PP, Xiong J, Cheng S, et al. A Phase II Study of methotrexate, etoposide, dexamethasone and pegaspargase sandwiched with radiotherapy in the treatment of newly diagnosed, Stage IE to IIE Extranodal Natural-Killer/T-Cell Lymphoma, Nasal-Type. *EBioMedicine*. 2017;25:41-49.
26. Yoon DH, Kim SJ, Jeong SH, et al. Phase II trial of concurrent chemoradiotherapy with L-asparaginase and MIDDLE chemotherapy for newly diagnosed stage I/II extranodal NK/T-cell lymphoma, nasal type (CISL-1008). *Oncotarget*. 2016;7(51):85584-85591.
27. Liang JH, Wang L, Peter Gale R, et al. Efficacy of pegaspargase, etoposide, methotrexate and dexamethasone in newly diagnosed advanced-stage extra-nodal natural killer/T-cell lymphoma with the analysis of the prognosis of whole blood EBV-DNA. *Blood Can J*. 2017;7(9):e608.
28. Yamaguchi M, Kwong YL, Kim WS, et al. Phase II study of SMILE chemotherapy for newly diagnosed stage IV, relapsed,

- or refractory extranodal natural killer (NK)/T-cell lymphoma, nasal type: the NK-Cell Tumor Study Group study. *J Clin Oncol*. 2011;29(33):4410-4416.
29. Li X, Cui Y, Sun Z, et al. DDGP versus SMILE in newly diagnosed advanced natural Killer/T-Cell Lymphoma: A randomized controlled, multicenter, open-label study in China. *Clin Cancer Res*. 2016;22(21):5223-5228.
  30. Zhang L, Li S, Jia S, et al. The DDGP (cisplatin, dexamethasone, gemcitabine, and pegaspargase) regimen for treatment of extranodal natural killer (NK)/T-cell lymphoma, nasal type. *Oncotarget*. 2016;7(36):58396-58404.
  31. Zhao Q, Fan S, Chang Y, et al. Clinical efficacy of cisplatin, dexamethasone, gemcitabine and pegaspargase (DDGP) in the initial treatment of advanced stage (stage III-IV) extranodal NK/T-cell lymphoma, and its correlation with Epstein-Barr virus. *Can Manag Res*. 2019;11:3555-3564.
  32. Jing XM, Zhang ZH, Wu P, et al. Efficacy and tolerance of pegaspargase, gemcitabine and oxaliplatin with sandwiched radiotherapy in the treatment of newly-diagnosed extranodal nature killer (NK)/T cell lymphoma. *Leuk Res*. 2016;47:26-31.
  33. Wang JH, Wang L, Liu CC, et al. Efficacy of combined gemcitabine, oxaliplatin and pegaspargase (P-gemox regimen) in patients with newly diagnosed advanced-stage or relapsed/refractory extranodal NK/T-cell lymphoma. *Oncotarget*. 2016;7(20):29092-29101.
  34. Wei W, Wu P, Li L, Zhang ZH. Effectiveness of pegaspargase, gemcitabine, and oxaliplatin (P-GEMOX) chemotherapy combined with radiotherapy in newly diagnosed, stage IE to IIE, nasal-type, extranodal natural killer/T-cell lymphoma. *Hematology*. 2017;22(6):320-329.
  35. Wang X, Zhang L, Liu X, et al. Efficacy and survival in newly diagnosed advanced extranodal natural killer/T-Cell lymphoma: a randomized, controlled, multicenter and open-labeled study with ddgp regimen versus SMILE Regimen. *Blood*. 2019;134(Supplement\_1):463.
  36. Asif S, Begemann M, Bennett J, Fatima R, Masood A, Raza S. Pembrolizumab in newly diagnosed EBV-negative extranodal natural killer/T-cell lymphoma: A case report. *Molec Clin Oncol*. 2019;10(3):397-400.
  37. Kwong YL, Chan TSY, Tan D, et al. PD1 blockade with pembrolizumab is highly effective in relapsed or refractory NK/T-cell lymphoma failing l-asparaginase. *Blood*. 2017;129(17):2437-2442.
  38. Li X, Cheng Y, Zhang M, et al. Activity of pembrolizumab in relapsed/refractory NK/T-cell lymphoma. *J Hematol Oncol*. 2018;11(1):15.

**How to cite this article:** Mallal P, Ammanuel B, White R, Kennedy C, Cheah CY. Simultaneous intraocular and cutaneous extranodal NK/T-cell lymphoma refractory to multiple therapies including pembrolizumab. *Clin Case Rep*. 2021;9:e04194. <https://doi.org/10.1002/ccr3.4194>