Original Article | Musculoskeletal Imaging

eISSN 2005-8330 https://doi.org/10.3348/kjr.2018.0453 Korean J Radiol 2019;20(5):801-811



Monitoring Response to Neoadjuvant Chemotherapy of Primary Osteosarcoma Using Diffusion Kurtosis Magnetic Resonance Imaging: Initial Findings

Chenglei Liu, MD¹, Yan Xi, MM¹, Mei Li, PhD¹, Qiong Jiao, MM², Huizhen Zhang, MD², Qingcheng Yang, PhD³, Weiwu Yao, PhD¹

Departments of ¹Radiology, ²Pathology, and ³Orthopedics, Shanghai Jiao Tong University Affiliated Sixth People's Hospital, Shanghai, China

Objective: To determine whether diffusion kurtosis imaging (DKI) is effective in monitoring tumor response to neoadjuvant chemotherapy in patients with osteosarcoma.

Materials and Methods: Twenty-nine osteosarcoma patients (20 men and 9 women; mean age, 17.6 ± 7.8 years) who had undergone magnetic resonance imaging (MRI) and DKI before and after neoadjuvant chemotherapy were included. Tumor volume, apparent diffusion coefficient (ADC), mean diffusivity (MD), mean kurtosis (MK), and change ratio (Δ X) between preand post-treatment were calculated. Based on histologic response, the patients were divided into those with good response (\leq 90% necrosis, n = 12) and those with poor response (\leq 90% necrosis, n = 17). Several MRI parameters between the groups were compared using Student's t test. The correlation between image indexes and tumor necrosis was determined using Pearson's correlation, and diagnostic performance was compared using receiver operating characteristic curves.

Results: In good responders, MD_{post}, ADC_{post}, and MK_{post} values were significantly higher than in poor responders (p < 0.001, p < 0.001, and p = 0.042, respectively). The Δ MD and Δ ADC were also significantly higher in good responders than in poor responders (p < 0.001 and p = 0.01, respectively). However, no significant difference was observed in Δ MK (p = 0.092). MD_{post} and Δ MD showed high correlations with tumor necrosis rate (p = 0.669 and p = 0.622, respectively), and MD_{post} had higher diagnostic performance than p = 0.037 and MK_{post} (p = 0.037). Similarly, p = 0.0370 also showed higher diagnostic performance than p = 0.0330 and p = 0.0330 and

Conclusion: MD is a promising biomarker for monitoring tumor response to preoperative chemotherapy in patients with osteosarcoma.

Keywords: Bone neoplasm; Functional MRI; Diffusion; Treatment

INTRODUCTION

Osteosarcoma is the most common primary malignant bone tumor in childhood and adolescence. Since neoadjuvant chemotherapy was introduced in the 1970s, patients' long-term survival rates have dramatically improved (1). Combined surgery and chemotherapy leads to long-term, disease-free survival in approximately 60% of patients with a localized extremity lesion (2). To date, more than 90% of chemotherapy-induced tumor necrosis in osteosarcoma has been considered as the most reliable predictive indicator of survival (3). However, histological

Received July 17, 2018; accepted after revision November 11, 2018.

This study was supported by Shanghai Scientific Research Plan Project (No. 16511101100, No. 16511101101), National Natural Science Foundation of China (No. 81771790), and Shanghai key discipline of medical imaging (No. 2017ZZ02005). They have no role in study design, data collection, analysis, interpretation or in writing the manuscript.

Corresponding author: Weiwu Yao, PhD, Department of Radiology, Shanghai Jiao Tong University Affiliated Sixth People's Hospital, 600 Yi shan Road, Shanghai 200233, China.

• Tel: (86) 18930177504 • Fax: (86) 021-64368290 • E-mail: yaoweiwuhuan@163.com

This is an Open Access article distributed under the terms of the Creative Commons Attribution Non-Commercial License (https://creativecommons.org/licenses/by-nc/4.0) which permits unrestricted non-commercial use, distribution, and reproduction in any medium, provided the original work is properly cited.



tumor necrosis can only be assessed postoperatively. In clinical practice, knowledge of tumor necrosis *in vivo* is very important to allow physicians to modify chemotherapy regimens during the course of chemotherapy and to allow surgeons to individualize surgical planning (limb-sparing or amputation); ineffective chemotherapy may potentially increase the risk of iatrogenic toxicity or formation of resistant clones (4). Patients' subjective responses and clinical examinations have proven less than satisfactory (5). Therefore, it would be desirable to have an imaging surrogate to monitor response to neoadjuvant chemotherapy prior to surgical resection.

To overcome these limitations, several modalities, including radiography, computed tomography (CT), and conventional magnetic resonance imaging (MRI), have been used to monitor tumor chemotherapy response. However, these anatomical imaging modalities are insufficient to monitor tumor necrosis due to the overlap of different morphological features resulting from chemotherapy, such as edema, granulation tissue, and fibrosis (6). Several recent studies have reported on the usefulness of dynamic MRI for the assessment of tumor necrosis after chemotherapy (5, 7). However, the routine use of dynamic MRI has been limited by its time-consuming nature and heavy workload for post-processing.

Diffusion weighted imaging (DWI) is a non-invasive, functional MRI modality. Mounting evidence has shown that DWI could directly monitor tumor therapeutic response and that apparent diffusion coefficient (ADC) values were closely related to tumor necrosis (8-14). However, this imaging modality assumes that water diffusion in tissue follows Gaussian diffusion behavior. In fact, water diffusion is heterogeneous because of the presence of various barriers and compartments in the tissue microstructure, especially in bone tumors. Diffusion kurtosis imaging (DKI) offers a method of evaluating diffusional heterogeneity and structural connectivity in complex biological tissues, which may potentially augment conventional diffusion techniques for better monitoring of response to treatment. In previous studies. DKI has been used to monitor treatment response in patients with locally advanced rectal cancer and advanced nasopharyngeal carcinoma (15, 16). However, to our knowledge, there is no published study regarding the application of DKI for monitoring chemotherapy response in patients with osteosarcoma. Therefore, our goal was to determine whether DKI has the power to further monitor tumor necrosis in patients with osteosarcoma.

MATERIALS AND METHODS

Patients

Our prospective study was approved by the Ethics Committee of Shanghai Sixth People's Hospital (YS-2016-064), and the written informed consent was obtained from all patients in this study. The inclusion criteria for patients were as follows: 1) newly pathological diagnosis of primary high-grade extremity osteosarcoma and no treatment before the MRI scan; 2) completion of neoadjuvant chemotherapy and surgery; 3) MRI scans obtained before and after the completion of neoadjuvant chemotherapy, with a time interval between the first MRI and the initiation of neoadjuvant chemotherapy of no more than 2 weeks, and a time interval between follow-up MRI and surgery of no more than 2 weeks. Thirty-two consecutive patients were prospectively registered between March 2016 and February 2017. Three patients were excluded due to serious motion artifacts after neoadjuvant chemotherapy. Thus, 29 patients (women, n = 9; men, n = 20; age range, 7–34 years; mean age, 17.6 ± 7.8 years) were enrolled in this study. All patients received four cycles of chemotherapy at intervals of 2-3 weeks. The chemotherapy regimen was a combination of cisplatin at a dose of 40 mg/m² and doxorubicin at a dose of 25 mg/m² for 3 days.

MRI Protocols

All studies were performed using a 3T superconducting magnetic resonance (MR) scanner (MAGNETOM Verio, Siemens Healthineers, Erlangen, Germany) with a dedicated eight-channel body array coil. Conventional MR sequence included fat-saturated T2-weighted sequences (repetition) time [TR]/echo time [TE], 4000 msec/104 msec; field of view [FOV], 380 mm; image matrix, 384 x 384; section thickness, 5 mm) in the coronal, sagittal and axial planes and a coronal T1-weighed sequence (TR/TE 600 msec/20 msec; FOV, 380 mm; image matrix, 384 x 384; section thickness, 5 mm). Contrast-enhanced MRI was performed using fat-saturated T1-weighted sequences in the coronal, sagittal, and transverse planes after injection of 0.1 mmol/ kg diethylenetriaminepentaacetic acid (Magnevist, Bayer AG, Berlin, Germany) into the median cubital vein. The scan parameters were identical to those described above.

DKI was obtained before contrast material injection. DKI (with b values of 0, 500, 1000, 1500, 2000, and 2500 sec/mm²) was performed in the axial plane using an echo planar sequence with fat-suppression (TR/TE, 3400



msec/72 msec; FOV, 380 mm; image matrix, 384 x 384; section thickness, 5 mm; flip angle, 180° ; voxel size, $2.0 \times 2.0 \times 5 \text{ mm}^3$; acquisition time, 4 minutes 37 seconds). The diffusion gradients were encoded in three orthogonal directions.

MR Image Analysis

The parameter maps of both DKI and DWI were obtained using the prototype post-processing software "Body Diffusion Toolbox" created with MATLAB (Math Works, Natick, MA, USA) (17). An ADC map was calculated using a monoexponential model (with b values of 0 and 1000 sec/mm²) based on the following equation: $\ln(S) = \ln(S0) - b \cdot ADC$, where S is the signal intensity at diffusion-weighting value b, and SO is signal intensity at b = 0. The kurtosis and diffusivity maps were calculated from DKI with b values of 0, 500, 1000, 1500, 2000, and 2500 sec/mm² based on the DKI equation: $\ln(S) = \ln(S0) - b \cdot D + 1/6 \cdot b^2 \cdot D^2 \cdot K$, where S is the signal at b value, SO is the baseline signal without diffusion gradient, K is kurtosis, and D is diffusivity.

DKI was imported into the software to obtain the final fitted images (ADC map, mean diffusivity [MD] map, and mean kurtosis [MK] map). The region of interest (ROI) of pre-chemotherapy was manually drawn on the axial plane encompassing the largest area of tumor on the b0 image

while simultaneously avoiding encircling distortion artifacts and macroscopically visible necrotic, cystic, and hemorrhagic areas using the T2-weighted images (T2WI) and enhanced T1-weighted image (T1WI) as a guide (10). The largest area of the tumor was selected by two musculoskeletal radiologists, each with 20 years of diagnostic imaging experience, in consensus, and who were blinded to the patients' histologic information. The ROI was automatically matched on diffusivity maps and kurtosis maps. The pixel-based mean value was calculated, and ADC, MD, and MK values were obtained by the software. An example of an ROI is shown in Figure 1. For patients with good response after chemotherapy, the ROI was drawn on the same area that was initially used in the pre-chemotherapy MRI.

The tumor volume was independently calculated by two musculoskeletal radiologists. The maximal intramedullary extension of each lesion was measured from the coronal plane on T1WI, while the widths and depths were measured from the axial plane on fat-saturated T2WI. When these two reviewers found more than 10% discrepancy in tumor volume, the tumors were re-measured, and agreement was reached by consultation. The tumor volume was then calculated using the standard mathematical formula for an ellipsoid (0.52 x length x width x depth) (18).

We defined change ratio (ΔX) in the ADC, MD, and MK values and tumor volume using following formula (14):

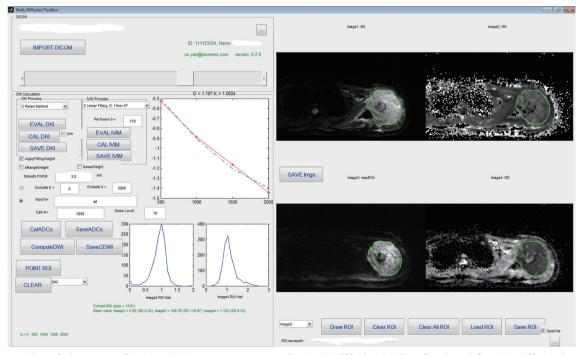

Fig. 1. Screenshot of placement of ROI, and DKI parameter maps using Body Diffusion Toolbox (Mathworks). DKI = diffusion kurtosis imaging, ROI = region of interest



 $\Delta ADC = (ADC_{post} - ADC_{pre}) / ADC_{pre}, \ \Delta MD = (MD_{post} - MD_{pre}) / MD_{pre}, \ \Delta MK = (MK_{post} - MK_{pre}) / MK_{pre}, \ \Delta Volume = (Volume_{post} - Volume_{pre}) / Volume_{pre}.$

Histopathologic Evaluation

The resected specimen in at least two of the largest longitudinal sections and in various axial sections was

Table 1. Summary of Clinicopathological Characteristics of All Patients

Characteristics	Good Responder (n = 12)	Poor Responder (n = 17)	Р		
Age	14.5 ± 6.1	19.9 ± 8.3	0.259		
Sex					
Male	8	12	0.822		
Female	4	5			
AJCC stage					
II A	3	1	0.470		
II B	7	12			
III	1	1			
IV A	1	3			
Pathologic subtypes					
Osteoblastic	11	15	0.678		
Chondroblastic	0	1			
Small cell	1	1			
Tumor locations					
Femur	9	14	0.658		
Tibia	1	2			
Fibula	1	0			
Humerus	1	1			

Student's t test for age and chi-squared test for categorical variables. AJCC = American Joint Committee on Cancer

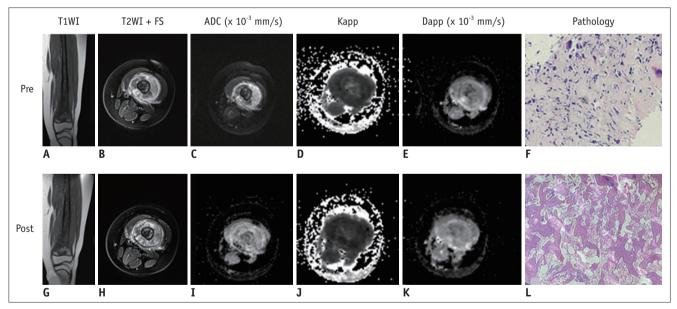

Fig. 2. Nine-year-old female with osteosarcoma in left femur and histopathology of poor responder.

Images before **(A-F)** and after **(G-L)** chemotherapy are shown. **A.** Coronal T1WI shows tumor located in metaphysis of left distal femur and extended to diaphysis. **B.** Axial T2WI with FS shows tumor heterogeneity. **C.** ADC map shows hyperintense tumor (ADC = 0.97 x 10⁻³ mm²/s). **D.** MK map shows mixed high and low signal intensity tumor (MK = 0.85). **E.** MD map shows mixed high and low signal intensity tumor (MD = 1.37 x 10⁻³ mm²/s). **F.** Photomicrography (HE, x 200) confirms osteosarcoma. **G.** Coronal T2WI shows no significant change in intramedullary extension. **H.** Axial T2WI with FS magnetic resonance image shows changes in tumor structure compared to that of pre-chemotherapy. **I.** ADC value increased after chemotherapy (ADC = 1.43 x 10⁻³ mm²/s). **J.** MK value decreased after chemotherapy (MK = 0.61). **K.** MD value also increased after chemotherapy (MD = 1.87 x 10⁻³ mm²/s). **L.** Photomicrography (HE, x 200) shows viable cellular areas. Necrosis was found in 60% of tumor. ADC = apparent diffusion coefficient, Dapp = diffusivity map, FS = fat saturation, HE = hematoxylin and eosin stain, Kapp = kurtosis map, MD = mean diffusivity, MK = mean kurtosis, T1WI = T1-weighted imaging, T2WI = T2-weighted imaging



examined by two experienced pathologists, and the tumor necrosis rate was determined. Tumor necrosis was graded as grade I for 0–49% necrosis, grade II for 50–89% necrosis, grade III for 90–99% necrosis, and grade IV for 100% (19). Patients with grade III or IV (\geq 90% necrosis) were considered good responders, while those with grade I or II (< 90% necrosis) were considered poor responders.

Statistical Analysis

Statistical software packages (SPSS 16.0, SPSS Inc., Chicago, IL, USA; and MedCalc 14.0, MedCalc, Mariakerke, Belgium) were used to perform the statistical analyses. Two radiologists' measurements of ADC, MK, and MD values were analyzed using the interclass correlation coefficient (ICC). All data were first subjected to normal distribution using the Kolmogorov-Smirnov test. The differences between good responders and poor responders in various MRI parameters were compared using a two-tailed Student's *t* test. The relationship between tumor necrosis and various MRI parameters was determined by Pearson's correlation analysis. The diagnostic performances of various MRI parameters were analyzed using receiver operating characteristics and the best threshold, sensitivity, and specificity were calculated. The area under the curve (AUC) of various MRI parameters

were compared using the nonparametric statistical methods proposed by DeLong et al. (20). *P* values less than 0.05 were considered to be statistically significant.

RESULTS

Subject Characteristics

The characteristics of all patients are summarized in Table 1. In the present study, 2 patients underwent amputation, while the others underwent segmental resection and prosthetic replacement. Based on tumor size, a mean of 24 (range, 14–41 pieces) resected specimens from each patient was used to assess tumor response to neoadjuvant chemotherapy. Seventeen patients showed poor response, and 12 patients showed good response (Figs. 2, 3). There was a similar age and sex composition between groups (p = 0.259 and p = 0.822, respectively), and no significant difference was observed in the tumor American Joint Committee on Cancer stages and pathologic subtypes (p = 0.470 and p = 0.678, respectively).

Reproducibility and Changes in MRI Parameters Based on the Histologic Response

The ICC of the two radiologists' measurements were 0.891 (95% confidence interval [CI]: 0.555, 0.977), 0.951 (95%

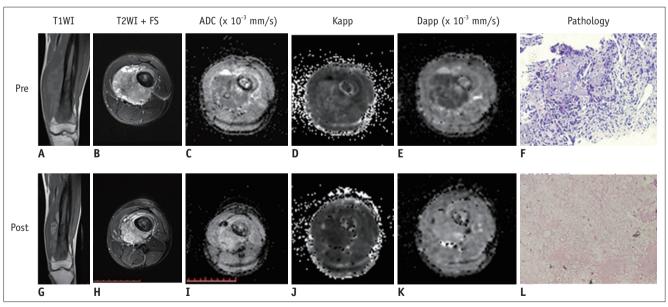

Fig. 3. Nineteen—year-old male with osteosarcoma and histopathology of good responses to neoadjuvant chemotherapy. Images before (A-F) and after (G-L) chemotherapy are shown. Compared to pre-chemotherapy, tumor size decreased on axial fat-saturated T2WI (B-H) whereas intramedullary extension changed little on coronal T1WI (A, G). ADC value significantly increased from 0.89 x 10⁻³ mm²/s to 1.72 x 10⁻³ mm²/s (C, I), whereas MK values significantly decreased from 0.93 to 0.53 (D, J). MD value also significantly increased from 1.26 x 10⁻³ mm²/s to 2.33 x 10⁻³ mm²/s (E, K). F. Photomicrography (HE, x 200) showed osteosarcoma with CT-guided biopsy before chemotherapy. L. Photomicrography (HE, x 200) depicts tumor necrosis rate of approximately 95% after chemotherapy.



CI: 0.782, 0.990), and 0.936 (95% CI: 0.720–0.986) for MD_{pre}, MK_{pre}, and ADC_{pre}, respectively. The ICC for MD_{post}, MK_{post}, and ADC_{post} were 0.890 (95% CI: 0.553, 0.976), 0.826 (95% CI: 0.359, 0.962), and 0.926 (95% CI: 0.682, 0.984), respectively. There was good reproducibility for DKI-derived parameter analysis.

MD_{pre/post}, MK_{pre/post}, and ADC_{pre/post} values and tumor volume_{pre/post} exhibited normal distributions in both groups (Table 2). MD_{post} and ADC_{post} values were significantly higher in good responders (p < 0.001 for both), and MK_{post} values were lower in poor responders (p = 0.042). MD and ADC increased by 55.5 \pm 26.1% and 47.2 \pm 43.2%, respectively, while MK decreased by -20.6 \pm 26.8% in good responders relative to the baseline. The Δ MD and Δ ADC in good responders were significantly higher than those in poor responders (p < 0.001 and p = 0.01, respectively). However, no significant difference was observed in Δ MK (p = 0.092). Tumor volume_{post} and Δ tumor volume between groups also did not reach statistical significance (p = 0.706 and p = 0.068, respectively) (Fig. 4, Table 2).

Relationship between Tumor Necrosis and Imaging Indexes, and Diagnostic Performance Analyses

The correlation between tumor necrosis rate and MRI indexes are summarized in Table 3. MD_{post} and Δ MD showed high correlation (r=0.669 and r=0.622, respectively) with tumor necrosis rate (Fig. 5). ADC_{post} and Δ ADC were positively correlated with tumor necrosis rate (r=0.462 [p=0.012] and r=0.447 [p=0.015], respectively), while MK_{post} and Δ MK showed no significant correlation (p=0.121

and p = 0.171, respectively).

Table 4 shows various MRI parameters to access good response to chemotherapy. MD_{post} resulted in the highest AUC of 0.91 (95% CI: 0.753, 0.986. p < 0.001), with the optimal cutoff at 1.61 x 10^{-3} mm²/s (sensitivity, 100%; specificity, 70.6%). For comparison of MD_{post}, ADC_{post}, and MK_{post}, MD_{post} had higher diagnostic performance than ADC_{post} (p = 0.037) and MK_{post} (p = 0.011). ADC_{post} and MK_{post} had a similar diagnostic performance (p = 0.058). For comparison of ΔMD, ΔADC, and ΔMK, ΔMD presented the highest AUC of 0.92 (95% CI: 0.759, 0.988. p < 0.001), with the optimal cut off at 13.5% (sensitivity, 100%; specificity, 70.6%). Similarly, ΔMD showed higher diagnostic performance than ΔADC (p = 0.033) and ΔMK (p = 0.037). No significant difference was observed in the diagnostic performance of ΔADC and ΔMK (p = 0.434) (Fig. 6).

DISCUSSION

Our initial findings showed that MD may potentially serve as an optimal surrogate imaging biomarker for histological tumor necrosis in patients with osteosarcoma.

Until now, there has been no agreement on the relationship between histological tumor necrosis and ADC values. Uhl et al. (21) and Hayashida et al. (14) confirmed the ability of DWI to distinguish good and poor responders based on a short series. However, with a larger series of osteosarcoma patients, Oka et al. (13) and Bajpai et al. (12) found no significant difference between good and poor responders in terms of ADC measured at the end

Table 2. Comparison of Various MRI Parameters between Good Responders and Poor Responders

Variable -	Pre-Treatment		Post-Treatment		Change Ratio (%)		
	Good Responder	Poor Responder	Good Responder	Poor Responder	Good Responder	Poor Responder	
MD (x 10 ⁻³ mm ² /s)	1.29 ± 0.23	1.29 ± 0.21	1.97 ± 0.21	1.39 ± 0.39	55.5 ± 26.1	7.0 ± 25.2	
р	0.982		< 0.001		< 0.001		
p*	0.980	0.841	0.975	0.731	0.887	0.990	
MK	0.92 ± 0.25	0.91 ± 0.14	0.68 ± 0.14	0.86 ± 0.26	-20.6 ± 26.8	-5.2 ± 20.8	
р	0.857		0.042		0.092		
p*	0.178	0.999	0.964	0.538	0.941	0.860	
ADC (x $10^{-3} \text{ mm}^2/\text{s}$)	0.98 ± 0.20	0.91 ± 0.17	1.39 ± 0.24	1.00 ± 0.31	47.2 ± 43.2	10.1 ± 28.8	
р	0.309		0.001		0.010		
p*	0.999	0.714	0.538	0.674	0.871	0.848	
Tumor volume	425.63 ± 390.94	316.23 ± 151.46	379.59 ± 372.49	339.05 ± 196.67	-0.1 ± 0.1	0.1 ± 0.4	
р	0.373		0.706		0.068		
p*	0.538	0.945	0.257	0.991	0.892	0.965	

Data are mean ± standard deviation. Tumor volume is given in cm³. *p value for normality test. ADC = apparent diffusion coefficient, MD = mean diffusivity, MK = mean kurtosis



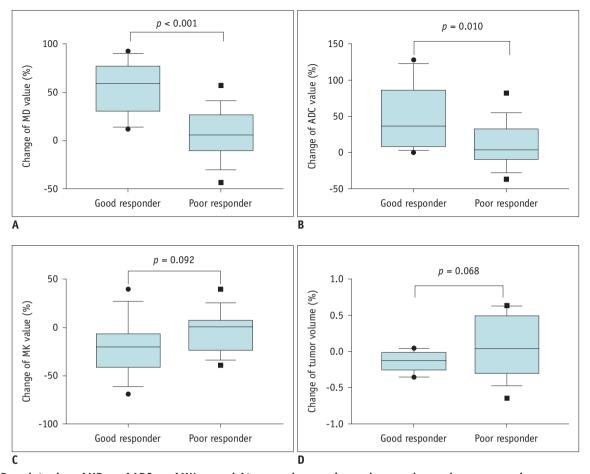

Fig. 4. Box plots show ΔMD_{10th} , ΔADC_{10th} , ΔMK_{10th} , and $\Delta tumor$ volume_{10th} in good responders and poor responders. A. Compared to poor responders, there was statistically significant difference in ΔMD of good responders (p < 0.001). B. ΔADC was significantly higher in good responders than in poor responders (p = 0.010). C. No significant difference in ΔMK was observed between good responders and poor responders (p = 0.092). D. There was also no significant difference in $\Delta tumor$ volume (p = 0.068). $\Delta X = change ratio$

of the chemotherapy. In our present study, the results showed a significant difference in MD_{post} and ΔMD between patients with good and poor responses. Compared to MD_{post} and ΔMD in poor responders, those in good responders were significantly increased, which may be due to post-chemotherapeutic changes, such as cell and intracellular membrane injury or cell death, or a decrease in tumor cell density could cause an expansion of the extracellular space and lead to free diffusion of extracellular water.

Compared to Δ ADC, Δ MD showed higher diagnostic performance and higher correlation with tumor necrosis. These may be explained as follows: first, the DWI model supposed that water diffusion in tissue was normally distributed and that signal intensity presented linear decay as the b values increased, whereas the DKI model analyzed the water diffusion as a non-Gaussian phenomenon by a polynomial model. MD is the corrected diffusion coefficient accounting for non-Gaussian behavior, which could better

Table 3. Correlation between Tumor Necrosis Rate and Diffusion-Weighted MRI Parameters

Variable	r	Р
MD_{pre} (x 10^{-3} mm ² /s)	0.171	0.375
MK_{pre}	-0.197	0.306
ADC_{pre} (x 10^{-3} mm ² /s)	0.283	0.137
Tumor volume _{pre} (cm³)	-0.119	0.540
MD_{post} (x 10^{-3} mm ² /s)*	0.669	< 0.001
MK_{post}	-0.294	0.121
ADC_{post} (x 10^{-3} mm ² /s)	0.462	0.012
Tumor volume _{post} (cm³)	-0.193	0.316
ΔMD*	0.622	< 0.001
ΔΜΚ	-0.261	0.171
ΔADC	0.447	0.015
ΔTumor volume	-0.197	0.306

^{*}High correlation (r > 0.6) is demonstrated at 0.005 level (2-tailed). $\Delta X =$ change ratio

reflect water diffusivity. Second, the ADC measurement only reflects the degree of water molecular diffusion hindered in extracellular space, and easily influenced by tissue



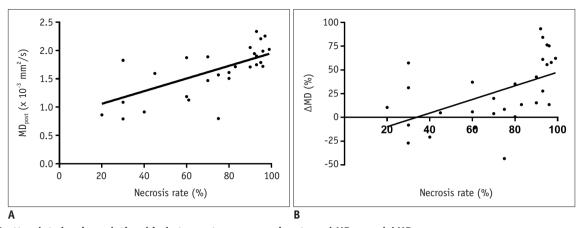

Fig. 5. Scatterplot showing relationship between tumor necrosis rate and MD_{post} and Δ MD.

A. MD_{post} was positively correlated with necrosis rate (r = 0.669, p < 0.001). B. Δ MD also showed positive correlation with necrosis rate (r = 0.622, p < 0.001).

Table 4. Diagnostic Performance for Diffusion-Weighted MRI Indexes in Assessing Good Response

•		-	-	•			
Variables	Cutoff Value	AUC	Sensitivity (%)	Specificity (%)	LR+	LR-	Р
$\overline{MD_{pre}}$	≤ 1.08	0.52 (0.327-0.708)	25.0 (5.5-57.2)	88.2 (63.6-98.5)	2.12	0.85	0.86
MK_{pre}	≤ 0.93	0.56 (0.368-0.746)	83.3 (51.6-97.9)	47.1 (23.0-72.2)	1.57	0.35	0.58
ADC_{pre}	> 0.78	0.61 (0.420-0.791)	91.7 (61.5-99.8)	35.3 (14.2-61.7)	1.42	0.24	0.28
Tumor volume _{pre} (cm³)	> 393.92	0.52 (0.327-0.708)	41.7 (15.2-72.3)	82.4 (56.6-96.2)	2.36	0.71	0.87
MD _{post} *	> 1.61	0.91 (0.753-0.986)	100.0 (73.5-100.0)	70.6 (44.0-89.7)	3.40	0.00	< 0.001
MK _{post} *	≤ 0.80	0.72 (0.524-0.870)	91.7 (61.5-99.8)	47.1 (23.0-72.2)	1.73	0.18	0.02
ADC _{post} *	> 1.16	0.80 (0.621-0.930)	91.7 (61.5-99.8)	70.6 (44.0-89.7)	3.12	0.12	< 0.001
Tumor volume _{post} (cm ³)	≤ 255.93	0.54 (0.345-0.725)	58.3 (27.7-84.8)	58.8 (32.9-81.6)	1.42	0.71	0.73
ΔMD*	> 13.50	0.92 (0.759-0.988)	100.0 (73.5-100.0)	70.6 (44.0-89.7)	3.40	0.00	< 0.001
ΔMK*	≤ -1.36	0.72 (0.519-0.867)	91.7 (61.5-99.8)	52.9 (27.8-77.0)	1.95	0.16	0.034
ΔADC*	> 6.30	0.78 (0.587-0.911)	91.7 (61.5-99.8)	58.8 (32.9-81.6)	2.23	0.14	0.001
ΔTumor volume	≤ 0.01	0.64 (0.444-0.810)	91.7 (61.5–99.8)	58.8 (32.9-81.6)	2.23	0.14	0.19

Data in brackets are 95% confidence intervals. MD and ADC are given in $mm^2/s \times 10^{-3}$. *p < 0.05. AUC= area under curve, LR = likelihood ratio

architectural properties such as vessel and extracellular space tortuosity (22). In contrast, MD could reflect water's molecular heterogeneous properties at the nanoscopic level including its polar nature and 3-dimensional array (23). Third, ADC could not specifically reflect cellular density on water motion; it was influenced by the presence of a greater concentration of macromolecules and increased viscosity (24).

In contrast to MD_{post}, MK_{post} in poor responders was higher than that in good responders. Studies showed that higher MK values indicated increased irregularity and heterogeneity of tissue microstructure as well as the amount of interface of cellular tissues (25). In poor responders, tumors were insensitive or resistant to chemotherapy; the toxicity of anti-tumor chemotherapeutics may induce mitochondrial and organelle swelling, increase the nuclear-cytoplasmic ratio of

tumor cells, or induce mitosis of tumor cells and proliferate and form new colonies. Moreover, after chemotherapy, slight necrosis, hemorrhage, granulation tissue formation, and fibrosis further increase structural complexity (26). Surprisingly, no significant difference was observed in ΔMK between good and poor responders. On one hand, this may be related to the small number of subjects. On the other hand, in some areas of chemotherapy-induced viscous or turbid fluid, MD was reduced while MK was not increased. Moreover, compared to ADC_{nost}, ΔADC, and MK_{nost}, ΔMK had lower specificity, which may be related to the intrinsic nature of osteosarcoma. Compared with other tissues, bone tumors may exhibit faster signal decays as b values increase (27). Furthermore, in good responders, there was extensive inflammatory cell infiltration, interstitial fibrosis, and granulation tissue in the bone marrow cavity with the



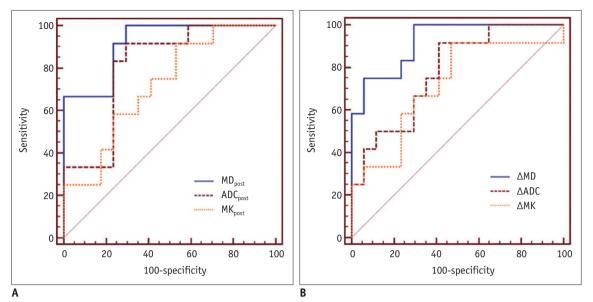

Fig. 6. A. ROC curves showing diagnostic performance of MD_{post}, ADC_{post}, and MK_{post} in assessing good response to neoadjuvant chemotherapy. MD_{post} resulted in highest AUC of 0.91 (95% CI: 0.753, 0.986. p < 0.001), and MD_{post} had higher diagnostic performance than ADC_{post} (p = 0.037) and MK_{post} (p = 0.011). **B.** ROC curves showing diagnostic performance of ΔMD, ΔADC, and ΔMK. ΔMD presented highest AUC (0.92, 95% CI: 0.759, 0.988, p < 0.001), with optimal cutoff value at 13.5% (sensitivity, 100%; specificity, 70.6%), and ΔMD showed higher diagnostic performance than ΔADC (p = 0.033) and ΔMK (p = 0.037). AUC = area under curve, CI = confidence interval, ROC = receiver operating characteristic

tumor necrosis. This may partially explain our findings.

Our study also showed no significant difference in the change in tumor volumes between good responders and poor responders. Although the change in tumor size remains the standard modality for monitoring response to treatment in current international therapy optimization trials, our findings confirmed that this is not sufficient to monitor tumor regression. This is mainly because chemotherapy-induced response in intraosseous or mineralized tumor partitions can leave imprints that lead to only a little change in tumor volumes, especially in tumors with little or no soft tissue component (6). Moreover, in some patients with good response, tumor volume was stable or even larger than pre-chemotherapy due to cystic degeneration (12).

There are several potential limitations in our study. First, the number of subjects was small, which may result in biased conclusions. Second, the follow-up period was relatively short, and we could not analyze the relationship between survival rate and DKI parameters. Third, DKI required a relatively long acquisition time, which may have increased motion artifacts. Fourth, irregular tumor shapes may not fit well into an ellipsoid formula, which may cause under- or over-estimation of tumor volume. Fifth, CT-guided biopsy pre-chemotherapy may slightly affect tumor composition and measurement in MD, MK, and ADC values. Sixth, the minimal b value of 0 for DKI was used in our study, which might

have increased the intravoxel incoherent motion effects. Finally, early mid-therapy and the time course of DWI kinetic parameter changes should be explored further.

In summary, MD is a promising biomarker for monitoring tumor response to preoperative chemotherapy in patients with osteosarcoma, and MD $_{post}$ and Δ MD were found to serve as potentially optimal surrogate imaging biomarkers for histological tumor necrosis, which will contribute to decisions regarding individual surgical planning, additional treatment, and follow-up strategies.

Conflicts of Interest

The authors have no potential conflicts of interest to disclose.

Acknowledgments

The manuscript had been edited by American Journal Experts.

ORCID iDs

Weiwu Yao

https://orcid.org/0000-0002-1536-9324 Chenglei Liu

https://orcid.org/0000-0002-5671-8236 Yan Xi

https://orcid.org/0000-0001-6143-3107



Mei I

https://orcid.org/0000-0003-1674-9270 Qiong Jiao

https://orcid.org/0000-0002-7782-7917

Huizhen Zhang

https://orcid.org/0000-0002-8760-4178 Qingcheng Yang

https://orcid.org/0000-0002-8948-4296

REFERENCES

- de Baere T, Vanel D, Shapeero LG, Charpentier A, Terrier P, di Paola M. Osteosarcoma after chemotherapy: evaluation with contrast material-enhanced subtraction MR imaging. *Radiology* 1992;185:587-592
- Bielack SS, Hecker-Nolting S, Blattmann C, Kager L. Advances in the management of osteosarcoma. F1000Res 2016;5:2767
- Davis AM, Bell RS, Goodwin PJ. Prognostic factors in osteosarcoma: a critical review. J Clin Oncol 1994;12:423-431
- 4. Denecke T, Hundsdorfer P, Misch D, Steffen IG, Schonberger S, Furth C, et al. Assessment of histological response of paediatric bone sarcomas using FDG PET in comparison to morphological volume measurement and standardized MRI parameters. Eur J Nucl Med Mol Imaging 2010;37:1842-1853
- Kubo T, Furuta T, Johan MP, Adachi N, Ochi M. Percent slope analysis of dynamic magnetic resonance imaging for assessment of chemotherapy response of osteosarcoma or Ewing sarcoma: systematic review and meta-analysis. Skeletal Radiol 2016;45:1235-1242
- Brisse H, Ollivier L, Edeline V, Pacquement H, Michon J, Glorion C, et al. Imaging of malignant tumours of the long bones in children: monitoring response to neoadjuvant chemotherapy and preoperative assessment. *Pediatr Radiol* 2004;34:595-605
- Wakabayashi H, Saito J, Taki J, Hashimoto N, Tsuchiya H, Gabata T, et al. Triple-phase contrast-enhanced MRI for the prediction of preoperative chemotherapeutic effect in patients with osteosarcoma: comparison with (99m)Tc-MIBI scintigraphy. Skeletal Radiol 2016;45:87-95
- Lang P, Wendland MF, Saeed M, Gindele A, Rosenau W, Mathur A, et al. Osteogenic sarcoma: noninvasive in vivo assessment of tumor necrosis with diffusion-weighted MR imaging. *Radiology* 1998;206:227-235
- Wang CS, Du LJ, Si MJ, Yin QH, Chen L, Shu M, et al. Noninvasive assessment of response to neoadjuvant chemotherapy in osteosarcoma of long bones with diffusionweighted imaging: an initial in vivo study. *PLoS One* 2013;8:e72679
- 10. Byun BH, Kong CB, Lim I, Choi CW, Song WS, Cho WH, et al. Combination of 18F-FDG PET/CT and diffusion-weighted MR imaging as a predictor of histologic response to neoadjuvant chemotherapy: preliminary results in osteosarcoma. J Nucl

- Med 2013:54:1053-1059
- 11. Baunin C, Schmidt G, Baumstarck K, Bouvier C, Gentet JC, Aschero A, et al. Value of diffusion-weighted images in differentiating mid-course responders to chemotherapy for osteosarcoma compared to the histological response: preliminary results. *Skeletal Radiol* 2012;41:1141-1149
- Bajpai J, Gamnagatti S, Kumar R, Sreenivas V, Sharma MC, Khan SA, et al. Role of MRI in osteosarcoma for evaluation and prediction of chemotherapy response: correlation with histological necrosis. *Pediatr Radiol* 2011;41:441-450
- 13. Oka K, Yakushiji T, Sato H, Hirai T, Yamashita Y, Mizuta H. The value of diffusion-weighted imaging for monitoring the chemotherapeutic response of osteosarcoma: a comparison between average apparent diffusion coefficient and minimum apparent diffusion coefficient. Skeletal Radiol 2010;39:141-146
- Hayashida Y, Yakushiji T, Awai K, Katahira K, Nakayama Y, Shimomura O, et al. Monitoring therapeutic responses of primary bone tumors by diffusion-weighted image: initial results. Eur Radiol 2006;16:2637-2643
- 15. Yu J, Xu Q, Song JC, Li Y, Dai X, Huang DY, et al. The value of diffusion kurtosis magnetic resonance imaging for assessing treatment response of neoadjuvant chemoradiotherapy in locally advanced rectal cancer. Eur Radiol 2017;27:1848-1857
- Wang D, Li YH, Fu J, Wang H. Diffusion kurtosis imaging study on temporal lobe after nasopharyngeal carcinoma radiotherapy. *Brain Res* 2016;1648:387-393
- 17. Zhu L, Pan Z, Ma Q, Yang W, Shi H, Fu C, et al. Diffusion kurtosis imaging study of rectal adenocarcinoma associated with histopathologic prognostic factors: preliminary findings. *Radiology* 2017;284:66-76
- Bieling P, Rehan N, Winkler P, Helmke K, Maas R, Fuchs N, et al. Tumor size and prognosis in aggressively treated osteosarcoma. J Clin Oncol 1996;14:848-858
- Rosen G, Caparros B, Huvos AG, Kosloff C, Nirenberg A, Cacavio A, et al. Preoperative chemotherapy for osteogenic sarcoma: selection of postoperative adjuvant chemotherapy based on the response of the primary tumor to preoperative chemotherapy. *Cancer* 1982;49:1221-1230
- 20. DeLong ER, DeLong DM, Clarke-Pearson DL. Comparing the areas under two or more correlated receiver operating characteristic curves: a nonparametric approach. *Biometrics* 1988;44:837-845
- 21. Uhl M, Saueressig U, Koehler G, Kontny U, Niemeyer C, Reichardt W, et al. Evaluation of tumour necrosis during chemotherapy with diffusion-weighted MR imaging: preliminary results in osteosarcomas. *Pediatr Radiol* 2006;36:1306-1311
- 22. Rosenkrantz AB, Padhani AR, Chenevert TL, Koh DM, De Keyzer F, Taouli B, et al. Body diffusion kurtosis imaging: basic principles, applications, and considerations for clinical practice. J Magn Reson Imaging 2015;42:1190-1202
- Le Bihan D. The 'wet mind': water and functional neuroimaging. Phys Med Biol 2007;52:R57-R90



- 24. Jensen JH, Helpern JA, Ramani A, Lu H, Kaczynski K.
 Diffusional kurtosis imaging: the quantification of nonGaussian water diffusion by means of magnetic resonance imaging. *Magn Reson Med* 2005;53:1432-1440
- 25. Jensen JH, Helpern JA. MRI quantification of non-Gaussian water diffusion by kurtosis analysis. *NMR Biomed* 2010;23:698-710
- 26. Pan G, Raymond AK, Carrasco CH, Wallace S, Kim EE, Shirkhoda A, et al. Osteosarcoma: MR imaging after preoperative chemotherapy. *Radiology* 1990;174:517-526
- 27. Subhawong TK, Jacobs MA, Fayad LM. Diffusion-weighted MR imaging for characterizing musculoskeletal lesions. *Radiographics* 2014;34:1163-1177