ORIGINAL ARTICLE

Changes with time in skin temperature of the shoulders in healthy controls and a patient with shoulder-hand syndrome

YOICHI KOIKE¹, HIROTAKA SANO², ITARU IMAMURA¹, MASAKO GOTO¹, MASAMIZU OOYAMA¹ & ATUSHI KITA¹

¹Department of Orthopaedic Surgery, Japanese Red Cross Sendai Hospital, Yagiyama Honcyo, Taihaku-Ku, Sendai, Miyagi, Japan, and ²Department of Orthopaedic Surgery, Tohoku University School of Medicine, 1-1, Seiryo, Aoba-Ku, Sendai, Miyagi, Japan

Abstract

Background. Abnormal skin temperature in the shoulder is caused by various diseases. A thermography is unable to capture temperature changes over time. In contrast, a Thermocron is an effective measuring device to monitor temperature changes over time.

Purposes. The purposes of this study employing a Thermocron were to measure shoulder skin temperature over time in healthy subjects and to detect shoulder skin temperature abnormalities in a patient with shoulder-hand syndrome.

Subjects and methods. Subjects comprised 10 healthy volunteers (20 shoulders; 4 men and 6 women, mean age 54 years). For measurements, a Thermocron was attached on both shoulders. Measurements were made from 21.00 to 07.00 the following morning at 15-minute intervals.

Results. Gradual difference in right and left shoulder skin temperature was observed with the timing of measurements but no significant difference was apparent, i.e. dominant side $34.9 \pm 0.8^{\circ}$ C, non-dominant side $34.9 \pm 0.9^{\circ}$ C (P = 0.28).

Presentation of a case with shoulder-hand syndrome. A 54-year-old woman with the diagnosis of rotator cuff tear underwent surgical treatment of rotator cuff repair, but the pain of the operated shoulder persisted due to phase 1 shoulder-hand syndrome. In postoperative week 3, skin temperature measurement using Thermocrons demonstrated a significant decrease in temperature on the operated side (affected side $34.3 \pm 0.4^{\circ}$ C, healthy side $35.2 \pm 0.3^{\circ}$ C; P < 0.05).

Conclusion. The changing of the skin temperature during night-time was successfully recorded both in the healthy subjects and a case with shoulder-hand syndrome using a Thermocron.

Key words: Complications, reflex sympathetic dystrophy (RSD), rotator cuff surgery, shoulder-hand syndrome (SHS), skin temperature

Introduction

Various shoulder diseases cause abnormal skin temperature in the shoulder. Skin temperature of the shoulder is reportedly decreased in rotator cuff tendonitis, frozen shoulder, and reflex sympathetic dystrophy (RSD) (1–3). In contrast, skin temperature is reported to be normal in shoulders with rotator cuff tears (3).

To our knowledge, thermography has been widely used for the diagnosis of abnormal skin temperature (1,2,4,5). However, thermography measurements are

limited to a short time and so have the disadvantage of being unable to capture temperature changes over time. In contrast, the Thermocron (Maxim Integrated Products, Sunnyvale, CA, USA) is an effective measurement device for monitoring temperature changes over time (6) (Figure 1).

The purposes of this study employing the Thermocron were: 1) to measure shoulder skin temperature over time in a healthy group; and 2) to detect shoulder skin temperature abnormalities in a patient with shoulderhand syndrome (SHS) (a subtype of RSD) (4,7).

Correspondence: Yoichi Koike, Department of Orthopaedic Surgery, Japanese Red Cross Sendai Hospital, 2-43-3, Yagiyama Honcyo, Taihaku-Ku, Sendai, Miyagi, Japan, 982-8501. Fax: +81 22 243 1101. E-mail: yokoike@gmail.com



Figure 1. The Thermocron (Maxim Integrated Products, Inc., Sunnyvale, CA, USA) is 15 mm in diameter and is equipped with a temperature sensor, memory, and battery.

Subjects and methods

As a healthy group, subjects comprised 10 volunteers (20 shoulders) with no shoulder complaints, including 4 men and 6 women. Mean age was 54 years, and all were right-handed. Medical histories included leg fracture in five, foot fracture in three, and hallux valgus in two. Measurements were made in all subjects during hospitalization for removal of metal implants from the leg. A case with shoulder-hand syndrome was also evaluated and reported as a case presentation.

For measurements, the Thermocron was attached 5 cm below the anterolateral edge of both acromions. Insulating tape (Nitoms Inc., Tokyo, Japan) was applied to the surface of the Thermocron, and an adhesive sheet (PERME-ROLL, Nitto Medical Co. Osaka, Japan) was placed over that surface to avoid peeling off from the skin.

Serial measurements were made from 21.00 to 07.00 the following morning, during what was assumed to be a time at rest. Measurements were made at 15-minute intervals. Another Thermocron was attached to a room wall to monitor temperature and humidity. After measurements, all Thermocrons were removed and the data were collected.

Statistics

A paired t test was used in statistical analysis, and a comparison was made between the dominant and non-dominant shoulders. PASW Statistics v. 18 software (SPSS, Chicago, IL, USA) was used, with a significance level of P = 0.05.

Ethics

The protocol of this study was approved by the ethics board of Japanese Red Cross Sendai Hospital (Registration number R1000245, approved on 20 June 2009) and was conducted in accordance with the Declaration of Helsinki. All patients gave informed consent to participate in this study.

Results

Temperature changes in both shoulders in the healthy group are shown in Figure 2. Skin temperature of both shoulders was observed to drop from about 22.00. A temporary rise in skin temperature occurred from about 02.00 to 04.00. The skin temperature of both shoulders remained low until about 05.00 and subsequently increased from about 05.00 to 07.00 (Figure 2).

A gradual difference in right and left shoulder skin temperature was observed, reaching a maximum of 0.6° C (Figure 2, arrow). However, rhythms of the decline and rises in skin temperature were similar in both shoulders, and no significant difference was apparent: dominant side $34.9 \pm 0.8^{\circ}$ C, non-dominant side $34.9 \pm 0.9^{\circ}$ C (mean \pm standard deviation; P = 0.28).

During the experimental period, the temperature and humidity of the room remained constant, indicating a stable environment (temperature: mean 26.2°C, maximum 26.4°C, minimum 26.1°C; humidity: mean 58%, maximum 59%, minimum 57%).

Case presentation

The patient was a 54-year-old woman who had fallen 10 years earlier on an icy road and injured her right shoulder. At that time, she was diagnosed with a sprain of the acromioclavicular joint and underwent conservative treatment, after which she had no shoulder complaints. Then, without any inciting causes, she had begun to feel pain on the right shoulder starting 6 months before the current presentation.

Physical examinations identified limited range of motion in abduction, external rotation, and extension of the right shoulder. Decreased muscle strength in abduction and external rotation was also identified only in the right shoulder. The shoulder was positive for impingement sign (8) and in the block test (9).

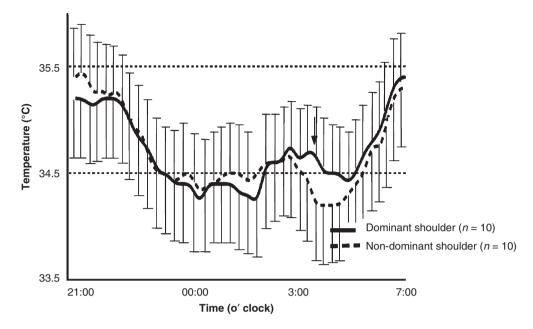

Figure 2. Temperature changes in both shoulders in the healthy group. A gradual difference in dominant (solid line) and nondominant (broken line) shoulder skin temperature was observed with the timing of measurements, reaching a maximum of 0.6° C (arrow). However, rhythms of the decline and rises in skin temperature were similar in both shoulders. Bar: standard deviation.

On the visual analogue pain scale (0–10 numeric pain intensity scale) (10), day-time pain was 4 and nighttime pain was 9. The score on the Japanese Orthopaedic Association scale (JOA score, maximum 100 points) (11,12) was 48.5 (pain 5, function 9.5, range of motion (ROM) 14, X-ray 5, stability 15). The score on the Disabilities of the Arm, Shoulder and Hand scale (DASH score, maximum 100 points) (13) was 75. Radiologically, osteosclerosis of the distal end of the clavicle and a cyst in the subchondral bone were seen on plain radiographs (Figure 3). Magnetic resonance imaging (MRI) demonstrated a presence of rotator cuff tear in the supraspinatus tendon with the collection of joint effusion (Figure 4).

The clinical diagnosis was rotator cuff tear concomitant with degenerative arthritis of the

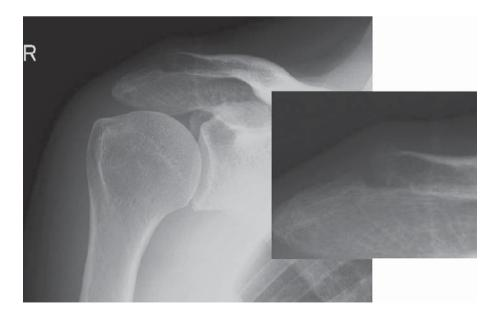

Figure 3. Case presentation. Plain radiographs showing osteosclerosis of the distal end of the clavicle and a cyst in the subchondral bone indicate degenerative arthritis of the acromioclavicular joint.

In postoperative week 3, skin temperature of the shoulder was measured using a Thermocron. A striking decline in temperature on the operated side was seen from about 22.00, lasting until 03.00 the following morning (Figure 5). Skin temperature on the affected side decreased significantly in comparison with the healthy side (affected side $34.3 \pm 0.4^{\circ}$ C, healthy side $35.2 \pm 0.3^{\circ}$ C; P < 0.05). The patient was awakened by pain at about 03.00. Temperature was elevated by placing a hot pack (As-one Corporation, Osaka, Japan) on the right shoulder (Figure 5, broken line).

Under the running diagnosis of postoperative RSD, oral vitamin C (ascorbic acid, 1500 mg per day) (14) and neurotropin (an extract from cutaneous tissue of rabbit inoculated with vaccinia virus, 4 units per day) (15,16) were prescribed. Additionally, 3.3 mg of dexamethasone (Merck & Co. Inc., Whitehouse Station, NJ, USA) and 50 mg of lidocaine were administered for suprascapular nerve block (17). Swelling (Figure 6) and pain occurred in the hand on the affected side in postoperative week 4, and finally the patient was diagnosed with phase 1 SHS (18).

A gradual decrease in pain was achieved from about postoperative week 6. JOA score in postoperative week 12 was 64 and continued to improve to 81 in

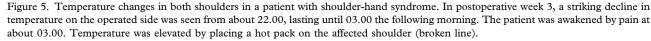

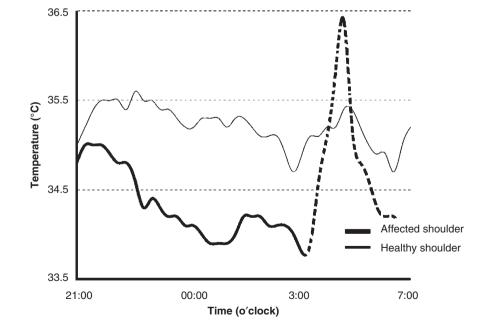

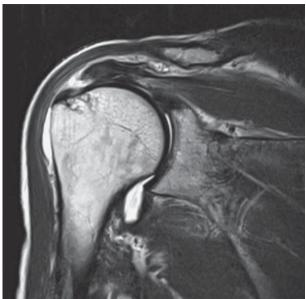

Figure 4. Case presentation. Magnetic resonance image (T2WI) of

a shoulder showing rotator cuff tear and glenohumeral effusion.

acromioclavicular joint. Surgical treatment was per-

formed, including arthroscopic rotator cuff repair and

Unfortunately, early postoperative course was poor

in this case; pain during passive movement of the right

shoulder and at night-time persisted. Subacromial

injection of 50 mg lidocaine (AstraZeneca plc,

resection of the distal end of the clavicle.

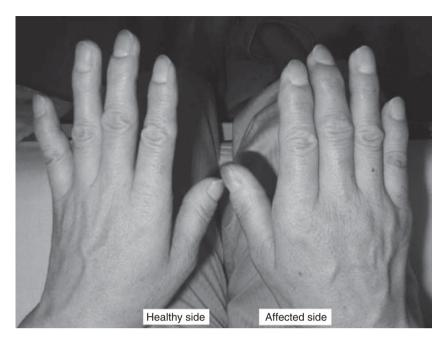

Figure 6. Case presentation. Swelling occurred in the hand on the affected side (right hand) in postoperative week 4, a characteristic and a definitive finding for the diagnosis of phase 1 shoulder-hand syndrome.

week 24. No findings of re-tear in the repaired rotator cuff were identified on MRI in week 24.

Discussion

Body temperature in the healthy population is known to show circadian fluctuations. The characteristics of these circadian fluctuations are a decrease in body temperature after going to sleep and an elevation after awakening (19,20). The decrease in skin temperature of the shoulder observed at night in the healthy group in this study is also thought to have been affected by circadian fluctuations. Other factors that affect the maintenance of body temperature are referred to as 'the masking factors', which include the heat generated by muscle contraction (21,22). Activity in the arms from turning over during the night produces contraction of the shoulder muscle group, which may cause an elevation in the skin temperature of the shoulder.

In the assessment of the temperature on the surface of the shoulder joint, Vecchio et al. defined a rightleft difference of $<0.5^{\circ}$ C as a normal range (2). However, they did not discuss reasons for the right-left difference. The present results suggest that the circadian fluctuation is one factor producing a right-left difference.

To determine the abnormal temperature differences between right and left shoulders, the possibility of false-positive bias (18) must be excluded with the use of statistical techniques. To decrease the risk of bias, it is better to collect data on multiple occasions from measurements made over time. In fact, a comparison of mean values of the skin temperature for both shoulders during the measurement period showed no significant differences in the healthy group.

SHS is reported as painful swelling of the hand that occurs following stroke, myocardial infarction, or trauma (7), and is currently classified as a subtype of RSD. The characteristics of RSD are abnormalities of autonomic nervous regulation in the affected limb (4,5). Abnormalities in autonomic nervous regulation are probably accompanied by abnormal skin temperature. We consider the decreased skin temperature of the shoulder in postoperative week 3 to be the first finding indicating the onset of SHS. The swelling of the hand that occurred in postoperative week 4 was a further characteristic and a definitive finding for the diagnosis of SHS.

This study has several limitations. First, there is a concern about the possibility that skin temperature of the shoulder was affected by undiagnosed neurovascular lesions or bone, joint, or muscle disease. Second, such factors as age, sex, and body fat percentage were not investigated for their effect on skin temperature of the shoulder. Third, only 1 patient with SHS was investigated in the current study. Data should be collected from a larger number of SHS patients following rotator cuff repair to clarify the true diagnostic roles of this method. **Declaration of interest**: The authors report no conflicts of interest. The authors alone are responsible for the content and writing of the paper.

References

- Jeracitano D, Cooper RG, Lyon LJ, Jayson MI. Abnormal temperature control suggesting sympathetic dysfunction in the shoulder skin of patients with frozen shoulder. Br J Rheumatol. 1992;3:539–42.
- Vecchio PC, Adebajo AO, Chard MD, Thomas PP, Hazleman BL. Thermography of frozen shoulder and rotator cuff tendinitis. Clin Rheumatol. 1992;1:382–4.
- Miyakoshi N, Itoi E, Sato K, Suzuki K, Matsuura H. Skin temperature of the shoulder: circadian rhythms in normal and pathologic shoulders. J Shoulder Elbow Surg. 1988;7:625–8.
- Atkins RM. Complex regional pain syndrome. J Bone Joint Surg Br. 2003;85:1100–6.
- Harden RN, Bruehl SP. Diagnosis of complex regional pain syndrome: signs, symptoms, and new empirically derived diagnostic criteria. Clin J Pain. 2006;22:415–9.
- Masaki M, Koshimoto C, Tsuchiya K, Nishiwaki A, Morita T. Body temperature profile of the Korean field mouse Apodemus peninsulae during winter aggregation. Mammal Study. 2005;30:33–40.
- Steinbrocker O. The shoulder-hand syndrome: present perspective. Arch Phys Med Rehabil. 1968;49:388–95.
- Jobe FW, Bradley JP. The diagnosis and nonoperative treatment of shoulder injuries in athletes. Clin Sports Med. 1989;8: 419–38.
- Caliş M, Akgün K, Birtane M, Karacan I, Caliş H, Tüzün F. Diagnostic values of clinical diagnostic tests in subacromial impingement syndrome. Ann Rheum Dis. 2000;59:44–7.

- Breivik H, Borchgrevink PC, Allen SM, Rosseland LA, Romundstad L, Hals EK, et al. Assessment of pain. Br J Anaesth. 2008;101:17–24.
- Hirooka A, Yoneda M, Wakaitani S, Isaka Y, Hayashida K, Fukushima S, et al. Augmentation with a Gore-Tex patch for repair of large rotator cuff tears that cannot be sutured. J Orthop Sci. 2002;7:451–6.
- The Journal of the Shoulder Joint Editorial Committee. Manual for evaluation of the shoulder (JOA Score). Katakansetsu (The Shoulder Joint). 2005;29:747–8.
- Schuind FA, Mouraux D, Robert C, Brassinne E, Rémy P, Salvia P, et al. Functional and outcome evaluation of the hand and wrist. Hand Clin. 2003;19:361–9.
- Zollinger PE, Tuinebreijer WE, Breederveld RS, Kreis RW. Can vitamin C prevent complex regional pain syndrome in patients with wrist fractures? A randomized, controlled, multicenter dose-response study. J Bone Joint Surg Am. 2007;89: 1424–31.
- Toda K, Muneshige H, Ikuta Y. Antinociceptive effects of neurotropin in a rat model of painful peripheral mononeuropathy. Life Sci. 1998;62:913–21.
- Okada M, Suzuki K, Hidaka T, Shinohara T, Kataharada K, Takada K, et al. Complex regional pain syndrome type I induced by pacemaker implantation, with a good response to steroids and neurotropin. Intern Med. 2002;41:498–501.
- Matsumoto D, Suenaga N, Oizumi N, Hisada Y, Minami A. New suprascapular nerve block procedure—a cadaver study. Katakansetsu (The Shoulder Joint). 2007;31:425–428. (Japanese)
- Sackett DL, Haynes RB, Guyatt GH, Tugwell P. The interpretation of diagnositic data. In: Clinical epidemiology: a basic science for clinical medicine. 2nd ed. Boston, MA, USA: Little, Brown and Company; 1991. p. 69–152.
- Scales WE, Vander AJ, Brown MB, Kluger MJ. Human circadian rhythms in temperature, trace metals, and blood variables. J Appl Physiol. 1988;65:1840–6.
- Kräuchi K, Wirz-Justice A. Circadian rhythm of heat production, heart rate, and skin and core temperature under unmasking conditions in men. Am J Physiol. 1994;267:R819–29.
- Rietveld WJ, Minors DS, Waterhouse JM. Circadian rhythms and masking: an overview. Chronobiol Int. 1993;10:306–12.
- Bogh M, Minors DS, Waterhouse JM. Can insulated skin temperature act as a substitute for rectal temperature when studying circadian rhythms? Chronobiol Int. 1994;11:332–9.