

Case Report

DOI: 10.22114/ajem.v0i0.196

Large Laryngeal Lipoma with Extra Laryngeal Component Mimics Mixed Form Laryngocele: A Case Report

Ahmad Rezaee Azandaryani¹, Mohamadmehdi Eftekharian^{1*}, Mehrdad Taghipour²

1. Department of Radiology, Hamadan University of Medical Sciences, Besat Hospital, Hamadan, Iran.

2. Department of General Surgery, Hamadan University of Medical Sciences, Besat Hospital, Hamadan, Iran.

*Corresponding author: Mohamadmehdi Eftekharian; Email: mehdiief@gmail.com

Published online: 2019-07-28

Abstract

Introduction: Lipomas are the most common benign neoplasms, occurring in any part of the body where fat is present. Their occurrence in the head and neck is not common. Here, we report a large laryngeal lipoma with extra laryngeal component, mimicking mixed form of laryngocele.

Case presentation: A 47-year-old man presented with a 3-year history of hoarseness, intermittent dyspnea and mass sensation in the neck. The patient was submitted to indirect laryngoscopy; a large submucosal mass obliterating the left side of the supraglottic larynx and partially obstructing the airway was found. Enhanced computed tomography (CT) scan demonstrated non-enhancing homogeneous hypodense fat density mass lesion measured 55*45*32 mm, extending through the thyroid membrane to parapharyngeal space and showing extra laryngeal component with an intact laryngeal mucosa lesion. Open surgery of the submucosal mass was performed. Pathology examination confirmed the diagnosis of lipoma.

Conclusion: Neck lipomas are also typically asymptomatic, but can compress nearby structures, causing symptoms such as hoarseness, dyspnea and dysphagia. When symptomatic, they should be removed via surgery.

Keywords: Case reports; Head and neck neoplasms; Laryngeal neoplasms; Lipoma

Cite this article as: Rezaee-Azandaryani A, Eftekharian M, Taghipour M. Large Laryngeal Lipoma with Extra Laryngeal Component Mimics Mixed Form Laryngocele; a Case Report. Adv J Emerg Med. 2019;3(4):e45.

INTRODUCTION

Lipomas are slow growing, well circumscribed and benign tumors, which is one of the most common benign neoplasms, appearing in any part of the body, where fat is present. Lipomas are more commonly found in males and their peak incidence is in the fourth and fifth decade of life (1). They occur commonly on the extremities, which are areas of high subcutaneous fat. Their occurrence in the head and neck is not common, and approximately 15% of lipomas are found in this region (1, 2). Posterior cervical triangle is the most common location of the neck, which is involved, and it comprises about 0.6% of benign neoplasms of the larynx and hypopharynx. Lipomas in the neck are typically asymptomatic, but can compress nearby structures, causing symptoms such as hoarseness, dyspnea and dysphagia (2-5). Here, we report a large laryngeal lipoma with an extra laryngeal component, mimicking mixed form of laryngocele.

CASE PRESENTATION

A 47-year-old man presented with a 3-year

history of hoarseness, intermittent dyspnea and mass sensation in the neck. He had no special past medical history, smoking or alcohol abuse. In physical examination, a soft mass in the left cervical region near trachea was palpable. The patient was submitted to indirect laryngoscopy, and a large submucosal mass obliterating the left side of the supraglottic larynx and partially obstructing the airway was found. At the next step, endoscopy showed a large mass arising from the left supraglottic and glottic region. Contrast enhanced computed tomography (CT) scan images demonstrated non-enhancing homogeneous hypodense fat density mass lesion (average density was -86 HU) measured 55*45*32 mm, extending through the thyroid membrane to parapharyngeal space, and showing an extra laryngeal component with an intact laryngeal mucosa lesion, appearing as hypodense as air and mimicking a large laryngocele in paranchymal window (Figure 1). In the lung window, image differentiation of lesion density and air is completely visualized (Figure 2, 3). Open surgery

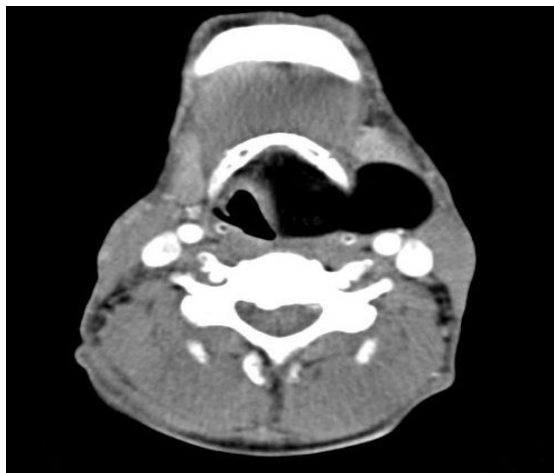

Figure 1: Axial soft tissue window image shows homogenous hypodense mass lesion in the left supraglottic area, extending to parapharyngeal space resembling a large laryngocele

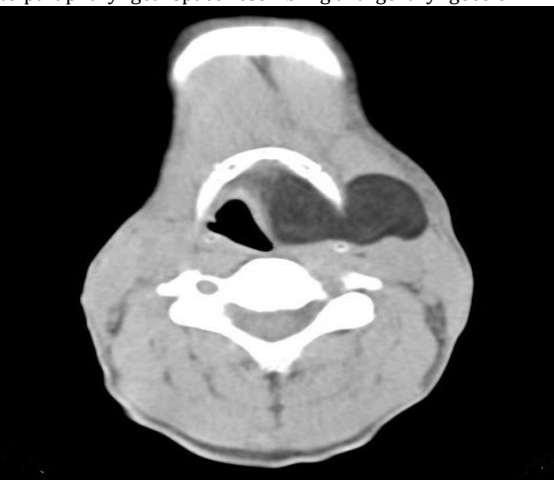

Figure 2: Axial lung window image demonstrated non-enhancing homogenous hypodense fat density mass lesion (average density -86 HU) measured 55*45*32 mm, extending through the thyroid membrane to parapharyngeal space



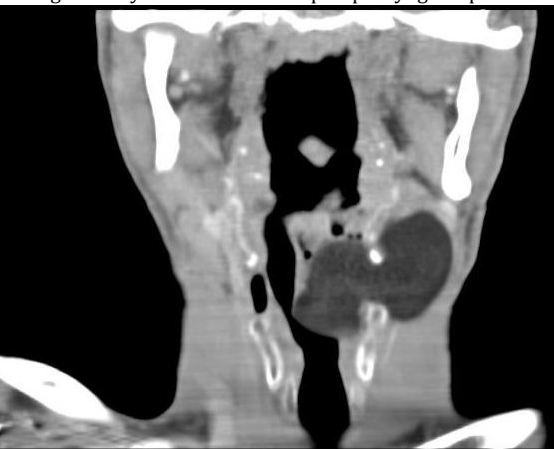

Figure 3: Reconstructed coronal lung window image

of the submucosal mass was performed. Pathology examination revealed an eight-centimeter

encapsulated tumor containing uniform, mature adipocytes at microscopic exam, and confirming the diagnosis of lipoma.

The patient was discharged the day after excision of the lipoma. He was symptom-free upon discharge. He was followed up in the clinic after two months and again at six months, and reported complete resolution of his symptoms.

DISCUSSION

Lipomas could be categorized into extrinsic and intrinsic types. Extrinsic lipomas, arising from the posterior surface of arytenoid, lingual surface of the epiglottis and pharyngeal wall, were more common than true intrinsic laryngeal lipomas (77% versus 23%). This is due to the presence of small amounts of adipose tissue in the larynx, found at the aryepiglottic fold, false cords and epiglottis. Lipoma occurs much less frequently in true vocal cords, which has a scant amount of fat tissue (4, 6). In our case, both intrinsic and extrinsic components were appeared. Intrinsic component originated from aryepiglottic fold and supraglottic region, extending through the thyroid membrane to parapharyngeal space and showed an extra laryngeal component with an intact laryngeal mucosa. The location of the lipoma can affect signs and symptoms. Commonly, the symptom of sensation of a mass in the throat is present, as well as dysphagia or dyspnea in larger lesions. If the lesion is an intrinsic type, it can directly influence the vocal cord function, leading to hoarseness and voice change. Our case had three years' history of symptoms, which was aggravated gradually. Our case represents both intrinsic and extrinsic components, causing symptoms of hoarseness, intermittent dyspnea, and sensation of a mass in the throat.

CT scan has a role in terms of evaluating the size and extent of the tumor. Laryngeal lipomas appear frequently as a single hypodense non-enhancing mass, with density ranging from -60 to -120 Hounsfield Unit (HU). Magnetic resonance imaging (MRI), if performed, would help for exact demarcation. It shows a high intensity lesion on T1 weighted images and T2 weighted fast spin echo sequences (6). Surgical excision, whether endoscopic or open, is the preferred treatment of symptomatic lipomas in the head and neck, for minimizing the recurrence chance (7).

CONCLUSIONS

Neck lipomas are also typically asymptomatic, but can compress nearby structures, causing symptoms such as hoarseness, dyspnea and

dysphagia. When symptomatic, they should be removed via surgery.

International Committee of Medical Journal Editors (ICMJE).

ACKNOWLEDGEMENTS

None.

CONFLICT OF INTEREST

None declared

AUTHORS' CONTRIBUTION

All the authors fulfilled the criteria of authorship based on the recommendations of the

FUNDING

None declared

REFERENCES

1. Paparo F, Massarelli M, Giuliani G. A rare case of parotid gland lipoma arising from the deep lobe of the parotid gland. *Ann Maxillofac Surg*. 2016;6(2):308-10.
2. Deutsch PG, O'Connell J. Laryngeal lipoma: a rare cause of acute intermittent airway obstruction. *BMJ Case Rep*. 2016;2016:bcr2016215506.
3. Mendez Saenz MA, Villagomez Ortiz VJ, Villegas González MJ, Jr., Gonzalez Andrade B, Liñan Arce MA, Soto-Galindo GA, et al. Dyspnea and dysphagia associated to hypopharyngeal fibrolipoma: A case report. *Ann Med Surg (Lond)*. 2017;16:30-3.
4. Nader S, Nikakhlagh S, Rahim F, Fatehizade P. Endolaryngeal lipoma: case report and literature review. *Ear Nose Throat J*. 2012;91(2):E18-21.
5. Nada G, Omezzine JS, Maher D, Nouha BH, Hssine H. Laryngeal lipoma: a rare cause of dysphonia. *The Pan African Med J*. 2017;26:9.
6. Khorsandi Ashtiani MT, Yazdani N, Saeedi M, Amali A. Large lipoma of the larynx: a case report. *Acta medica Iranica*. 2010;48(5):353-6.
7. Özmen C, Nazaroglu H, Yildirim M, Akay H, Bayrak A. A Rare Cause of Dysphonia: Laryngeal Lipoma: Differential Diagnosis. *Türkiye Klinikleri J Med Sci*. 2009;29(6):1789-91.