

Research article

## Dynamic contrast-enhanced magnetic resonance imaging of the sarcopenic muscle

Elena Nicolato, Paolo Farace, Roberto M Asperio, Pasquina Marzola, Ernesto Lunati, Andrea Sbarbati\* and Francesco Osculati

Address: Dipartimento di Scienze Morfologico-Biomediche, Sezione di Anatomia ed Istologia, Università di Verona, Verona, I-37194, Italy

E-mail: Elena Nicolato - enicolato@mail.univr.it; Paolo Farace - pfarace@mail.univr.it; Roberto M Asperio - aspyvet@libero.it; Pasquina Marzola - pmarzola@mail.univr.it; Ernesto Lunati - lunati@fisicavolta.univpv.it; Andrea Sbarbati\* - sbarbati@borgoroma.univr.it; Francesco Osculati - francesco.osculati@univr.it

\*Corresponding author

Published: 5 June 2002

Received: 30 August 2001

BMC Medical Imaging 2002, 2:2

Accepted: 5 June 2002

This article is available from: <http://www.biomedcentral.com/1471-2342/2/2>

© 2002 Nicolato et al; licensee BioMed Central Ltd. Verbatim copying and redistribution of this article are permitted in any medium for any purpose, provided this notice is preserved along with the article's original URL.

### Abstract

**Background:** Studies about capillarity of the aged muscle provided conflicting results and no data are currently available about the magnetic resonance imaging (MRI) *in vivo* characteristics of the microvascular bed in aged rats. We have studied age-related modifications of the skeletal muscle by *in vivo* T2-relaxometry and dynamic contrast-enhanced magnetic resonance imaging (CE-MRI) at high field intensity (4.7 T). The aim of the work was to test the hypothesis that the ageing process involves microvessels in skeletal muscle.

**Methods:** The study was performed in 4-month-old (n = 6) and 20-month-old (n = 6) rats.

**Results:** At MRI examination, the relaxation time T2 of the gastrocnemius muscle showed no significant difference between these two groups. The kinetic of contrast penetration in the tissue showed that in 4-month-old rats the enhancement values of the signal intensity at different time-points were significantly higher than those found in senescent rats.

**Conclusion:** The reported finding suggests that there is a modification of the microcirculatory function in skeletal muscle of aged rats. This work also demonstrates that CE-MRI allows for an *in vivo* quantification of the multiple biological processes involving the skeletal muscle during aging. Therefore, CE-MRI could represent a further tool for the follow up of tissue modification and therapeutic intervention both in patients with sarcopenia and in experimental models of this pathology.

### Background

The process of reduction of the muscle mass and strength in the elderly populations, called sarcopenia, is widely considered as a part of normal aging [1,2]. The etiology of sarcopenia is unclear but several important factors have been identified [3]. Neurological, metabolic, hormonal,

nutritional, and physical activity-related changes with age are likely to contribute to the loss of muscle mass [4,5].

Conflicting results about capillarity of the aged muscle have been reported in the literature. Studies performed using traditional methods have found little or no age-related

decline in blood flow capacity in the healthy elderly [6,7]. In human biopsy studies, capillarization has been reported to be maintained [8–10] or reduced [11–13] with increasing age. However, studies in aged mice showed a significant higher capillary-to-muscle fiber ratio and capillary density [14].

At the best of our knowledge, no data are available about the MRI-*in vivo* characteristics of the microvascular bed in aged-rats. Some reports suggest that magnetic resonance imaging (MRI)-based techniques can detect age-related changes in skeletal muscle [15,16]. In the present work, we have studied age-related modification of the skeletal muscle by *in vivo* T2-relaxometry and dynamic contrast-enhanced MRI (CE-MRI) at high field intensity (4.7 T). The latter method allows for measuring the kinetics of penetration of a contrast agent in a tissue and for evaluating functional parameters of the microvascular bed [17]. CE-MRI seems to be a promising approach to test the hypothesis that age-related modifications involve microvessels in skeletal muscle.

### Material and Methods

For MRI evaluations, a 4-months-old group ( $n = 6$ ) and a 20-months-old group ( $n = 6$ ) of male Wistar rats (Harlan-Nossan, Italy) were anaesthetized with an inhaled mixture of O<sub>2</sub> and air containing 1%-2% halothane. Clinical examination performed at the end of the MRI evaluation revealed that hypothermia was not induced by gas anesthesia in rats. All MRI experiments were carried out using a Biospec System (Bruker, Karlsruhe, Germany) equipped with a 4.7 Tesla (T) Oxford Magnet, 33 cm bore and a SMIS (Surrey Medical Imaging System Ltd., UK) gradient insert. A 72 mm. i.d. birdcage coil was used.

After a pilot scout, coronal and axial multislice T2 weighted (T2W) spin-echo (SE) images were acquired with the following parameters: slice thickness = 2 mm, TE = 60 ms, TR = 2000 ms, 128 × 128 matrix, field of view (FOV) = 8 × 8 cm. In coronal images, the best slice to observe hindlimbs was localized. A dynamic acquisition of twenty coronal T1-weighted (T1W) SE images was started with evolution delay of 1 sec. During the time interval between the first and the second acquisition, a bolus of Gd-DTPA (100 μmol/kg) was injected through the tail vein. In this case, parameters were: slice thickness = 2 mm, TE = 10 ms, TR = 100 ms, 64 × 64 matrix, FOV = 8 × 8 cm corresponding to an acquisition time of 6.4 sec.

T2 parametric maps were obtained for all rats. Such maps were calculated by a coronal T2W multi-echo single slice SE image acquired with the following parameters: TE = 20–120 ms, TR = 1200 ms, echoes number = 6, 128 × 128 matrix, FOV = 8 × 8 cm. On T2W images, a regions-of-interest (ROI) was selected (5 × 5 mm<sup>2</sup>) in the central por-

tion of the gastrocnemius muscles. On these ROIs, the mean T2 values were calculated.

The kinetic of contrast agent penetration in the leg was studied in serial images by calculating, on a pixel-by-pixel basis, the parameter  $\Delta SI(t)$ :

$$\Delta SI(t) = 100 \{ [SI(t) - SI_{pre}] / SI_{pre} \}$$

At different time points the average  $\Delta SI(t)$  values were evaluated on the selected ROIs; values were expressed as mean ± SEM.

The volume of muscle and adipose tissue was measured as follows: five transversal contiguous slices were selected within the leg region starting at a distance of 10 mm from the ankle; an operator defined ROI was manually traced on muscle or adipose tissue and the corresponding volume was calculated. These values were then averaged over the five slices for each rat and for left and right leg.

### Data analysis

An unpaired t test was used to determine the significance of the difference between the signal intensities in the two groups of rats. The correlation between data from the right and left leg of each rat has been also calculated. A t test was also performed to determine the significance of the difference of hindlimb volume between young and old rats.

### Results

At clinical examination, aged (twenty-month-old) rats showed an evident reduction of skeletal muscle tissue. Fig. 1 shows coronal and axial slices acquired for three rats belonging to the young and old group. This figure clearly shows that old rats showed less muscle tissue and more adipose tissue. This finding is confirmed by quantitative data shown in Table 1 and 2 where the average volume (expressed in cm<sup>3</sup>) of the muscle and adipose tissue measured in the hindlimbs are reported. No significant difference between left and right leg is observed for both young and old rats. On the contrary, the difference between the same leg of the young and old group is highly significant ( $P < 0.05$ ) for both muscle and adipose tissue.

No significant difference of the relaxation time T2 of the muscle was found between these two groups (four-month-old rats: 34.6 ± 1.6 ms in the left muscle and 33.9 ± 1.1 ms in the right one; twenty-month-old rats: 33 ± 0.5 ms in the left and 33.2 ± 1 ms in the right muscle).

In Fig. 2 we show the time dependence of the SI enhancement in the two groups of rats. The kinetics of contrast penetration in the muscle tissue showed a different pattern. In 4-month-old ones, the analysis of the enhancement at different time-points showed significantly higher



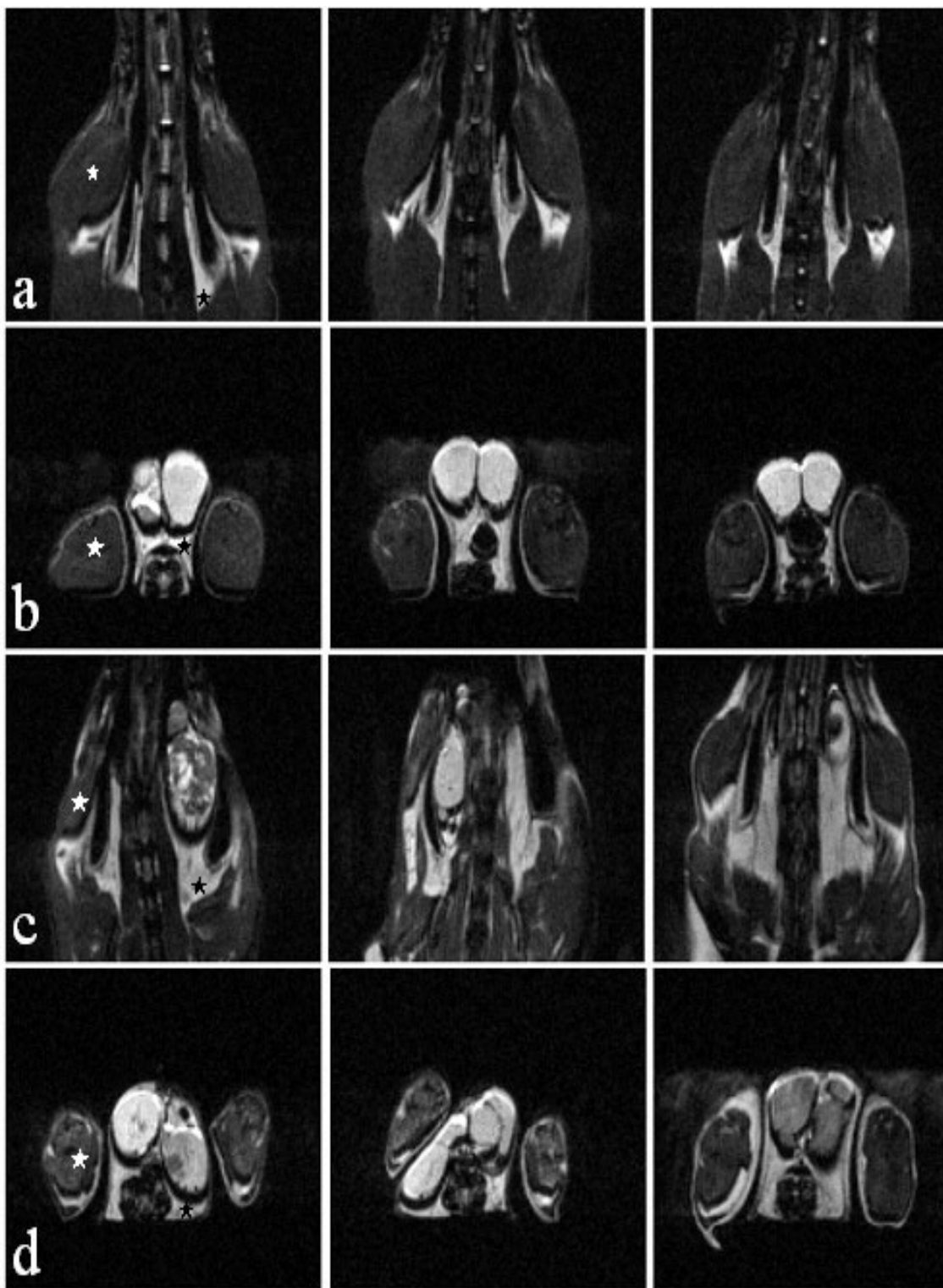

**Figure 1**  
Coronal and axial images (TR/TE = 1200/20) of hindlimbs of three young (a and b) and three old (c and d) rats. FOV = 8 × 8 cm and 128 × 128 matrix. Adipose tissue (black stars) and skeletal muscle (white stars) are shown.

**Table 1: Average volume (cm<sup>3</sup>) of the muscle of the hindlimb.**

	4-MONTH-OLD		20-MONTH-OLD	
	LEFT	RIGHT	LEFT	RIGHT
1	27,6	30,5	19,7	21,4
2	28,9	30,1	15,5	16,0
3	28,2	34,5	22,3	20,5
4	32,8	32,5	21,3	20,0
5	32,1	34,6	23,0	23,0
6	29,1	30,7	21,1	22,1
<b>MEAN</b>	<b>29,7</b>	<b>32,1</b>	<b>20,4</b>	<b>20,5</b>
<b>SD</b>	<b>1,9</b>	<b>1,8</b>	<b>2,4</b>	<b>2,2</b>

**Table 2: Average volume (cm<sup>3</sup>) of the adipose tissue of the hindlimb.**

	4-MONTH-OLD		20-MONTH-OLD	
	LEFT	RIGHT	LEFT	RIGHT
1	6,0	5,0	12,0	13,0
2	5,0	6,0	13,0	12,0
3	5,0	4,0	10,0	11,0
4	7,0	6,0	8,0	11,0
5	5,0	5,0	12,0	11,0
6	4,0	5,0	18,0	17,0
<b>MEAN</b>	<b>5,3</b>	<b>5,1</b>	<b>12,1</b>	<b>12,5</b>
<b>SD</b>	<b>0,9</b>	<b>0,6</b>	<b>3,0</b>	<b>2,1</b>

values than those found in senescent rats. In aged rats, the analysis of the enhancement curves shows a clear alteration of the first phase, which mainly expresses a retard of contrast medium arrival in the tissue. The maximal difference between young and senescent rats occurred at about 98 sec after injection of the contrast agent (scan 14). In Table I we have reported the enhancement of the signal intensity measured at the point of maximal difference (scan 14). Data obtained from the legs of each rat showed high correlation in young rats ( $r^2 = 0.98$ ) and a worse correlation ( $r^2 = 0.59$ ) in senescent rats. Unpaired t-test performed on these data confirms a significant difference ( $P < 0.05$ ) between old and young rats on both legs.

**Table 3: Dynamic percentage of enhancement at about 2 minutes after contrast injection.**

	4-MONTH-OLD		20-MONTH OLD	
	LEFT	RIGHT	LEFT	RIGHT
1	82,4	80,9	21,9	28,9
2	42,4	41,1	48,1	38,3
3	50,4	49,7	45,8	50
4	50,9	46,6	24,4	32,5
5	49,5	48,8	28	25,7
6	63,4	67,6	45,8	29,1
<b>MEAN</b>	<b>56,5</b>	<b>55,8</b>	<b>35,7</b>	<b>34,1</b>
<b>SD</b>	<b>14,4</b>	<b>15,2</b>	<b>12,1</b>	<b>8,9</b>
<b>CORRELATION LEFT-RIGHT</b>				
		<b>0,98</b>	<b>0,59</b>	



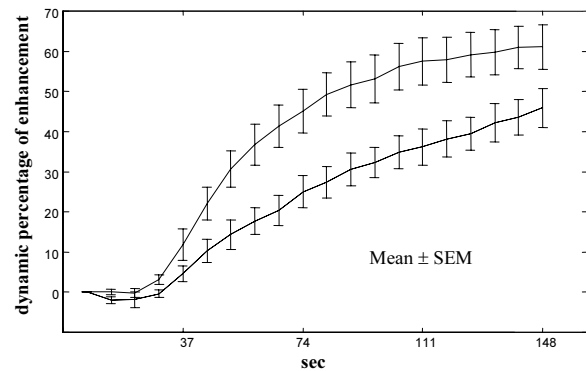

**Figure 2**  
Dynamic percentage of enhancement  $\Delta S(t) = 100\{[SI(t) - SI_{pre}]/SI_{pre}\}$  on the ROIs selected on the gastrocnemius of the 4-moth-old (solid line) and on the 20-moth-old (dotted line). Values and error-bars represent mean  $\pm$  SEM of both legs. Each dynamic scan was 7.4 sec long. The maximal difference between the two groups was around the 14<sup>th</sup> scan (at about 2 minutes after contrast injection).

**Discussion**

Magnetic resonance imaging (MRI) has the ability to discriminate between various soft tissues in vivo [18]. Both cross-sectional and longitudinal studies on human have shown age-related changes in body composition: with advancing age, elderly men and women tend to become more obese, their amount of visceral fats tends to increase, and their skeletal muscle mass declines [19–21].

Our quantitative data show that MRI can detect body composition change with age, in particular hindlimb composition change, with increase in adipose tissue and decline in skeletal muscle, also in small laboratory species. Increase in adipose tissue is probably due to a process of differentiation of myoblasts into adipocyte [22]. Previous study shows that myoblasts isolated from mouse hindlimb skeletal muscle demonstrate increased adipogenic potential as a function of age. This change suggests that a default program may be activated in mesenchymal cells with increasing age resulting in a more adipogenic-like phenotype. However, whether this change in differentiation potential contributes to the increased adiposity in muscle with age remains to be determined [23].

Furthermore, muscle modifications we found are quantitative as well as qualitative.

Data of CE-MRI show that the enhancement of the signal intensity in muscle is significantly higher in young rats than in old rats. This finding has never been described in the literature and demonstrates that a modification of the vasculo-stromal component of the muscle occurs in elderly. The tissue determinants of such modification are not clear because several parameters may change MRI-signal enhancement: the blood volume, the blood flow, the permeability of the microcirculatory bed, the axial area or number of microvessels and the extracellular volume. In the sarcopenic muscle, all these parameters are probably altered. Data about age-related changes in vascular permeability of the rat skeletal muscle have not been reported yet; however data obtained on humans demonstrated high amount of water in the skeletal muscle of elderly population [16]. About blood volume, a meta-analysis of literature suggests that a certain degree of reduction in capillarization can exist in elderly also if data are discordant. Reduced capillary density and reduced blood flow have been reported in some studies [7,24]. Alteration in heart rate and cardiac output with age such as the decrease of basal metabolic rate (BMR) acquired with aging could be factors affecting the hemodynamic pattern, while an age-related increased collagen concentration could modify the MRI characteristics of the muscle. It has been found that the anaesthesia could also induce a lower blood flow in many tissues of the elderly rat compared to the adult, but data for the skeletal muscle are not in trend with the other organs [25].

The above reported considerations show that tissue modification of the sarcopenic muscle is very complex and, taken together, they seem to suggest that the age-related impairment of the signal enhancement is a multifactorial event. However, in aged rats, the analysis of the enhancement curves shows a clear alteration of the first phase, which mainly expresses a retard of contrast arrival in the

tissue. Therefore, *in vivo* data, also if not conclusive, seem to suggest a reduction in blood flow in the sarcopenic muscle, whose possible origin from macroangiopathy should be excluded since the dynamics are quite different from those we have recently described in experimental arterial occlusion [17]. Instead, the pattern that we have found in aged animals is quite similar to that described in an experimental model of myocardium ischemia [26], where neo-angiogenesis by VEGF gene transfer significantly increased functional performances of the organ and magnetic resonance mapping demonstrated benefits of VEGF-induced myocardial angiogenesis.

Data obtained from the two different legs of each animal showed a greater homogeneity in young with respect to senescent rats. This finding seems to be in accordance with the existence of a microangiopathy, which may differently involve the left and right hindlimb.

### Conclusion

Our functional MRI-findings suggest the existence of an alteration of the microcirculatory function in skeletal muscle of aged animals. Further studies, using MRI on longitudinal observation, will allow to show if the microcirculatory alteration we described are foregoing or subsequent to the process of differentiation of myoblasts into adipocyte.

Moreover, further studies will be necessary to evaluate the tissue determinants of CE-MRI modification that we have detected in the muscle of aged animals. It could be hypothesised that such a modification could be the expression of multiple biological processes involving the sarcopenic skeletal muscle. This work clearly demonstrates that these events are quantifiable *in vivo* and that CE-MRI could represent a further tool for following up tissue modification and therapeutic intervention both in patients with sarcopenia and in experimental models of this pathology.

### Author's contribution

Author1: Conceived of the study, carried out the experiments and drafted the manuscript.

Author 2: Participated in analysis of data and manuscript writing.

Author 3: Veterinary advice.

Author 4: Conceived of the study, set up MRI sequences.

Author 5: Participated in analysis of data and manuscript writing.

Author 6: Laboratory sponsor who participated in experiment design. Wrote the final version of the manuscript.

Author 7: Laboratory sponsor who conceived and coordinated the overall study.

### Competing interests

None declared.

### Acknowledgements

This work was supported by Ministero dell'Università e della Ricerca Scientifica e Tecnologica, MURST grant 9805406803, to Francesco Osculati.

### References

- Nair KS: **Age-related changes in muscle.** *Mayo Clin Proc* 2000, **75(Suppl)**:S14-18
- Roubenoff R: **Sarcopenia and its implications for the elderly.** *Eur J Clin Nutr* 2000, **54(Suppl 3)**:S40-47
- Short KR, Nair KS: **Mechanisms of sarcopenia of aging.** *J Endocrinol Invest* 1999, **22(5)**:95-105
- Navarro A, Lopez-Cepero JM, Sánchez del Pino MJ: **Skeletal muscle and aging.** *Front Biosci* 2001, **6**:26-44
- Roubenoff R, Hughes VA: **Sarcopenia: current concepts.** *J Gerontol A Biol Sci Med Sci* 2000, **55(12)**:716-724
- Irion GL, Vasthare US, Tuma RF: **Preservation of skeletal muscle hyperemic response to contraction with aging in female rats.** *Exp Gerontol* 1988, **23**:183-188
- McCully KK, Posner JD: **The application of blood flow measurements to the study of aging muscle.** *J Gerontol Ser A* 1995, **50A**:130-136
- Denis C, Chatard JC, Dormois D, Linossier MT, Geysant A, Lacour JR: **Effects of endurance training on capillary supply of human skeletal muscle on two age groups (20 and 60 years).** *J Physiol Paris* 1986, **81**:379-383
- Grimby G, Danneskiold-Samsøe B, Hvid K, Saltin B: **Morphology and enzymatic capacity in arm and leg muscles in 78-81 year old men and women.** *Acta Physiol Scand* 1982, **115**:125-134
- Jakobsson F, Borg K, Edstrom L: **Fibre-type composition, structure and cytoskeletal protein location of fibres in anterior tibial muscle. Comparison between young adults and physically active aged humans.** *Acta Neuropathol (Berl)* 1990, **80**:459-468
- Coggan AR, Spina RJ, King DS, et al: **Histochemical and enzymatic comparison of the gastrocnemius muscle of young and elderly men and women.** *J Gerontol* 1992, **47**:B71-76
- Frontera WR, Hughes VA, Fielding RA, Fiatarone MA, Evans WJ, Roubenoff R: **Aging of skeletal muscle: a 12-yr longitudinal study.** *J Appl Physiol* 2000, **88**:1321-1326
- Parizkova J, Eiselt E, Sprynarova S, Wachtlova M: **Body composition, aerobic capacity and density of muscle capillaries in young and old men.** *J Appl Physiol* 1971, **31**:323-325
- Davidson YS, Clague JE, Horan MA, Pendleton N: **The effect of aging on skeletal muscle capillarization in a murine model.** *J Gerontol A Biol Sci Med Sci* 1999, **54(10)**:B448-451
- Heymsfield SB, Gallagher D, Visser M, Nunez C, Wang ZM: **Measurement of skeletal muscle: laboratory and epidemiological methods.** *J Gerontol A Biol Sci Med Sci* 1995, **50(Spec No)**:23-29
- Tsubahara A, Chino N, Akaboshi K, Okajima Y, Takahashi H: **Age-related changes of water and adipose tissue content in muscles estimated by magnetic resonance (MR) imaging.** *Disabil Rehabil* 1995, **17(6)**:298-304
- Asperio RM, Nicolato E, Marzola P, Farace P, Lunati E, Sbarbati A, Osculati F: **Delayed muscle injuries in arterial insufficiency: a contrast-enhanced MRI and <sup>31</sup>P spectroscopy study in rats.** *Radiology* 2001, **220**:413-419
- Tang H, Vasselli JR, Wu EX, Boozer CN, Gallagher D: **High resolution magnetic resonance imaging tracks changes in organ and tissue mass in obese and aging rats.** *Am J Physiol Regul Integr Comp Physiol* 2002, **282(3)**:R890-9
- Santana H, Zoico E, Turcato E, Tosoni P, Bissoli L, Olivieri M, Bosello O, Zamboni M: **Relation between body composition, fat distribution, and lung function in elderly men.** *Am J Clin Nutr* 2001, **73**:827-31
- Kyle UG, Genton L, Hans D, Karsegard VL, Michel JP, Slosman DO, Pichard C: **Total body mass, fat mass, fat-free mass, and skeletal muscle in older people: cross-sectional differences in 60-year-old persons.** *J Am Geriatr Soc* 2001, **49(12)**:1633-40
- Ryan AS, Nicklas BJ: **Age-related changes in fat deposition in mid-thigh muscle in women: relationships with metabolic cardiovascular disease risk factors.** *Int J Obes Relat Metab Disord* 1999, **23(2)**:126-32
- Ross SE, Hemati N, Longo KA, Bennet CN, Lucas PC, Erickson RL, MacDougald OA: **Inhibition of adipogenesis by Wnt signaling.** *Science* 2000, **289**:950-953
- Taylor-Jones JM, McGehee RE, Rando TA, Lecka-Czernik B, Lipschitz DA, Peterson CA: **Activation of an adipogenic program in adult myoblasts with age.** *Mech Ageing Dev* 2002, **123(6)**:649-61
- Irion GL, Vasthare US, Tuma RF: **Age-related change in skeletal muscle blood flow in the rat.** *J Gerontol* 1987, **42**:660-665
- Tuma RF, Irion GL, Vasthare US, Heinel LA: **Age-related changes in regional blood flow in the rat.** *Am J Physiol* 1985, **249**:H485-491
- Pearlman JD, Hibberd MG, Chuang ML, Harada K, Lopez JJ, Gladstone SR, Friedman M, Sellke FW, Simons M: **Magnetic resonance mapping demonstrates benefits of VEGF-induced myocardial angiogenesis.** *Nat Med* 1995, **1(10)**:1085-1089

### Pre-publication history

The pre-publication history for this paper can be accessed here:

<http://www.biomedcentral.com/1471-2342/2/2/prepub>

Publish with **BioMed Central** and every scientist can read your work free of charge

"BioMedcentral will be the most significant development for disseminating the results of biomedical research in our lifetime."

Paul Nurse, Director-General, Imperial Cancer Research Fund

Publish with **BMC** and your research papers will be:

- available free of charge to the entire biomedical community
- peer reviewed and published immediately upon acceptance
- cited in PubMed and archived on PubMed Central
- yours - you keep the copyright



Submit your manuscript here:

<http://www.biomedcentral.com/manuscript/>

[editorial@biomedcentral.com](mailto:editorial@biomedcentral.com)