



Multifocal Recurrent Osteomyelitis and Hemophagocytic Lymphohistiocytosis in a Boy with Partial Dominant IFN-γR1 Deficiency: Case Report and Review of the Literature

Aidé Tamara Staines-Boone¹, Caroline Deswarte², Edna Venegas Montoya^{3,4}, Luz María Sánchez-Sánchez³, Jorge Alberto García Campos⁵, Teodoro Muñiz-Ronquillo⁶, Jacinta Bustamante², Francisco J. Espinosa-Rosales^{4*} and Saul Oswaldo Lugo Reyes⁴

OPEN ACCESS

Edited by:

Raffaele Badolato, University of Brescia, Italy

Reviewed by:

Antonio Condino-Neto, University of São Paulo, Brazil Laurence E. Cheng, University of California San Francisco, USA

*Correspondence:

Francisco J. Espinosa-Rosales espinosa_fancisco@yahoo.com.mx

Specialty section:

This article was submitted to Pediatric Immunology, a section of the journal Frontiers in Pediatrics

Received: 17 December 2016 Accepted: 28 March 2017 Published: 03 May 2017

Citation:

Staines-Boone AT, Deswarte C, Venegas Montoya E, Sánchez-Sánchez LM, García Campos JA, Muñiz-Ronquillo T, Bustamante J, Espinosa-Rosales FJ and Lugo Reyes SO (2017) Multifocal Recurrent Osteomyelitis and Hemophagocytic Lymphohistiocytosis in a Boy with Partial Dominant IFN-yR1 Deficiency: Case Report and Review of the Literature. Front. Pediatr. 5:75. doi: 10.3389/fped.2017.00075 ¹ Immunology Department, UMAE 25 IMSS, Monterrey, Mexico, ²Laboratory of Human Genetics of Infectious Diseases, Necker Branch, Institut Imagine, Paris, France, ³ Pediatrics Department, UMAE 25 IMSS, Monterrey, Mexico, ⁴ Immunodeficiencies Research Unit, National Institute of Pediatrics, Mexico City, Mexico, ⁵ Infectious Disease Department, UMAE 25 IMSS, Monterrey, Mexico, ⁶ Oncology Department, UMAE 25 IMSS, Monterrey, Mexico

Mutations in the genes coding for cytokines, receptors, second messengers, and transcription factors of interferon gamma (IFN- γ) immunity cause Mendelian susceptibility to mycobacterial disease (MSMD). We report the case of a 7-year-old male patient with partial dominant (PD) IFN- γ receptor 1 deficiency who had suffered from multifocal osteomyelitis attributable to bacille Calmette–Guérin vaccination since the age of 18 months. He developed hemophagocytic lymphohistiocytosis (HLH), a hyper-inflammatory complication, and died with multiorgan dysfunction, despite having been diagnosed and treated relatively early. Patients with PD IFN- γ R1 deficiency usually have good prognosis and might respond to human recombinant subcutaneous IFN- γ . Several monogenic congenital defects have been linked to HLH, a catastrophic "cytokine storm" that is usually ascribed to lymphocyte dysfunction and thought to be triggered by interferon gamma. This is the sixth patient with both MSMD and HLH of whom we are aware. The fact that patients with macrophages that cannot respond to IFN- γ still develop HLH, bring these assumptions into question.

Keywords: interferon gamma receptor 1 deficiency, Mendelian susceptibility to mycobacterial disease, bacille Calmette–Guérin vaccine, osteomyelitis, hemophagocytic lymphohistiocytosis, human recombinant interferon gamma, macrophage activation syndrome, multiorgan dysfunction

INTRODUCTION

Primary immunodeficiencies (PIDs) are a group of more than 350 rare congenital diseases with increased susceptibility to infection, autoimmunity, malignancy, allergy, and hyperinflammation. Patients with a subgroup of PID defects, known as Mendelian susceptibility to mycobacterial disease (MSMD), carry mutations in one of several genes coding for cytokines, receptors, second

Abbreviations: BCG, bacille Calmette-Guérin; HLH, hemophagocytic lymphohistiocytosis; MSMD, Mendelian susceptibility to mycobacterial disease; IFNG, interferon gamma; PID, primary immunodeficiency.

messengers, and transcription factors of interferon gamma (IFN- γ) immunity, maintained by interacting T-lymphocytes and macrophages (1, 2). Said mutations render those patients vulnerable to mycobacteria, mainly adverse reactions to the *bacille Calmette–Guérin* (BCG) vaccine, and environmental low-pathogenic mycobacteria (EM), but also to *Mycobacterium tuberculosis*, salmonella, and a few other intra-macrophagic bacteria (2, 3).

Hemophagocytic lymphohistiocytosis (HLH), also known as macrophage activating syndrome, is a hyperinflammatory condition resulting from any of various disorders that affect macrophages, lymphocytes, and/or natural killer cells. The pathophysiology is described as a systemic "cytokine storm" of IL-1, TNF α , IFN- γ , and IL-6, among others, with "rogue" unleashed macrophages engulfing hematopoietic cells (4). HLH is characterized by high-grade fever, lymphadenopathy, splenomegaly (with or without hepatomegaly), and cytopenias; with hyperferritinemia, hypertriglyceridemia, and hypofibrinogenemia. Here, we present the case of a 7-year-old boy who died of HLH after having been stable for 3 years, under treatment for partial dominant (PD) IFN-yR1 deficiency. The association of these two rare conditions, MSMD and HLH, has only been recognized recently; we include a review of five other cases found in the literature (Table 1).

CASE REPORT

A 4-year-old boy was referred to our care in 2010, for a history of multifocal osteomyelitis. The patient was born in Denver, CO, USA, from Mexican non-consanguineous parents, and lived in Veracruz, Mexico. He was immunized with the BCG vaccine 1 month after birth, with no apparent adverse reactions.

At the age of 18 months, he first started with persistent high fever (around 39°C) and difficulty standing up.

On physical examination, there was limited motion of the legs and left shoulder. X-rays revealed numerous osteolytic lesions over the right femur, left tibia, frontal bone, and right clavicle (**Figure 1A**). Three bone biopsies obtained purulent material, although no isolate was recovered. A fourth (femoral) biopsy confirmed chronic osteomyelitis and grew *Staphylococcus aureus*, for which he was started on intravenous antibiotics (vancomycin) for 4 weeks, with partial improvement.

The initial laboratory work-up reported mild anemia, leukocytosis with neutrophilia, and thrombocytosis. IgG 1,592 mg/ dl, IgM 163, IgA 237 mg/dl, IgE 43 IU/ml (within normal range for age). C3 122 mg/dl, C4 26 mg/dl. The nitro-blue tetrazolium reduction assay was normal at 45% (local lab lower limit: 40%).

An abdominal ultrasound showed hepatomegaly. A computed tomography scan from neck to pelvis found bilateral cervical, supraclavicular, and axillar lymphadenopathies, as well as a 5.5×4.5 cm presacral mass with lytic features, involving S2 and S3 (**Figure 1C**). A biopsy specimen obtained during exploratory laparotomy was described as granulomatous, after which he was started on antimycobacterial antibiotics.

After 1 year of clinical and radiological improvement (**Figures 1B,D**), the multidrug regime was shifted to maintenance phase, but 6 months later the patient complained of pain in the left arm, again showing radiographic signs of osteomyelitis and abscess on physical examination (**Figure 2**). Genomic DNA amplification with the polymerase chain reaction and automated Sanger sequencing revealed a monoallelic small deletion in exon 6 of *IFNGR1* (818del4) (**Figure 3**). He was kept on high-dose anti-tuberculous antibiotics, monthly IVIG, and bi-annual IV zoledronic acid for 3 years.

	P1	P2	P3	P4	P5 ^a	P6
Sex	Female	Female	Male	Female	Male	Male
Age	2 months	4 years	8 years	16 years	7 years	8 years
Origin	Portugal	China	Mexico	Mexico	Mexico	Mexico
Gene	IFNGR2	IFNGR1	IL12RB1	IL12RB1	STAT1-GOF	IFNGR1
Exon	Homozygous 2	Homozygous	Homozygous 3	Homozygous	Homozygous	Heterozygous
Mutation	c.74_216del	c.655G>A p.G219R	c.182A>G	r.700_701ins TTGGTTTG GTTCTGAT TGCAG	c.208C>T p.R70C	818del4
Onset	2 months	4 years	5 years	14 years	5 years	18 months
Presentation	Impetiginized eczema, HLH	Fever, mediastinal mass, HLH	Recurrent ankle abscess	Systemic lupus erythematosus	Intestinal and lymph node TB	Multifocal recurrent osteomyelitis
Infections	CMV	Pulmonary tuberculosis, EBV, MTB	Lymphadenitis, pneumonia, meningitis	Pneumonia, retinal granuloma, osteomyelitis, meningitis	Sepsis	Osteomyelitis, sepsis, pneumonia
Isolate	Mycobacterium bovis	MTB	Mycobacterium gordonae	M. bovis	MTB	Staphylococcus aureus
Status	Dead	Dead	Alive	Alive	Alive	Dead
Reference	JACI 2014	JACI 14	JoCI 2016	JoCl 2016	JoCl 2016	This report

^aPatient 5 from Mexico was later diagnosed with STAT1-GOF, not MSMD.

CMV, cytomegalovirus; EBV, Epstein-Barr virus; HLH, hemophagocytic lymphohistiocytosis; MTB, Mycobacterium tuberculosis.

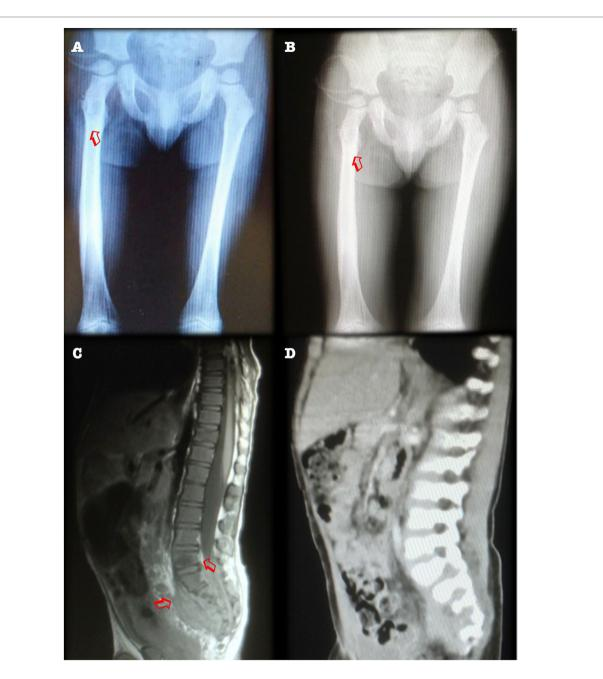

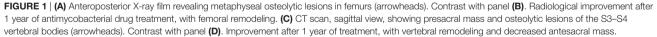

At age 7, he developed high fever, massive hepato-splenomegaly, multiple lymphadenopathies, severe hemolytic anemia and lymphopenia (Hb 5 g/dl, WBC 6840, ANC 5,800, lymphocytes 700/mm³, platelets 213,000), with serum ferritin 5,540 µg/l, and triglycerides 366 mg/dl. A bone marrow aspirate confirmed hemophagocytosis (**Figure 4**; Figure S1 in Supplementary Material), and Epstein–Barr virus (EBV) serology identified high viral titers and viral load (691–5,000 copies/ml). The patient fulfilled five of eight Histiocyte Society criteria (5) for HLH (namely: fever, splenomegaly, cytopenias, hyperferritinemia, and hemophagocytosis in bone marrow). While still on a quadruple antimycobacterial regime, he received the HLH-04 chemoimmunotherapy protocol that includes etoposide, dexamethasone, and cyclosporine, with complete clinical and laboratorial recovery.

Five months later, however, he again developed fever, respiratory distress, and bone pain. Image evaluation showed new lumbar and pelvic osteolytic lesions, left psoas abscess, and multifocal pneumonia, with a fistulizing chest wall abscess, despite continued

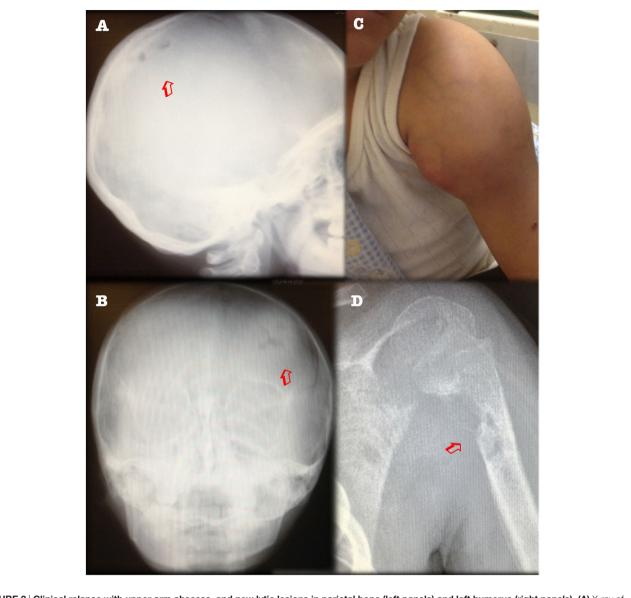

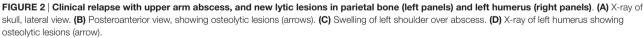

prophylactic treatment (**Figure 4**). The patient was started on IV broad-spectrum antibiotics, gammaglobulin, and rituximab (to treat his recurrent EBV-associated HLH), despite which his condition deteriorated progressively, with massive lung bleeding and multiorgan dysfunction, leading to irreversible cardiac arrest. An autopsy found multifocal pneumonia, fistulized chest wall abscess, numerous septic thrombi, and soft tissue abscesses.

DISCUSSION

We report the case of a school-age boy who suffered from multiple recurrent osteomyelitis and systemic lymphadenopathy due to mycobacterial infection. Despite an early diagnosis, after initial improvement, he developed HLH and died. Primary immunodeficiency was suspected in this patient because of the early, recurrent, unusual infections. The diagnosis of MSMD was pursued once it was clear that the osteomyelitis, abscesses, and granulomata had been caused by mycobacteria. *IFNGR1* was a strong contender for genetic etiology, as the severe clinical presentation of multifocal osteomyelitis following BCG vaccination has been consistently reported in the context of IFN- γ R deficiency (2, 6–8). The PD genotype correlates with a less severe clinical presentation than the autosomal recessive complete deficiency (2). The mutation found in this patient, 818del4, is in a hotspot for small deletions (4). The IFN- γ receptor chain lacks its intracytoplasmic recycling domain, and the truncated nonfunctional IFN- γ R1proteins accumulate at the cell surface (8), interfering with the function of the wild-type receptors. Patients

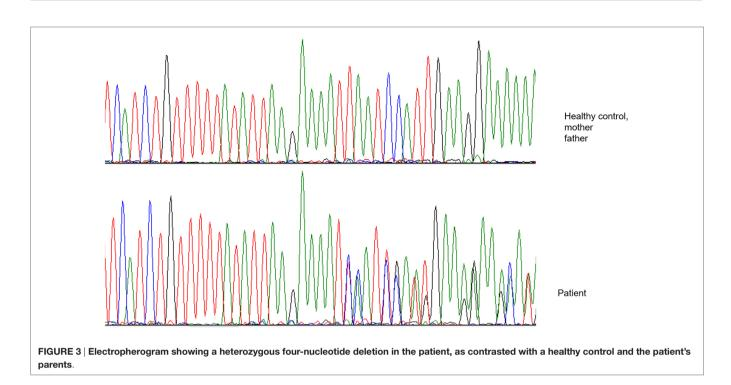

with PD IFN- γ R deficiency are usually treated with prolonged systemic antibiotic therapy (four to five oral anti-tuberculosis drug regime) (2), and they might respond well to high doses of human recombinant IFN- γ (50 µg/m²/dose, up to 200 µg/m²/dose, three times a week for 2–3 years), before considering a gradual decrease of both IFN- γ and anti-tuberculosis drugs, according to clinical and imaging improvement. Hematopoietic stem cell transplantation is not generally indicated.

Hemophagocytic lymphohistiocytosis has been increasingly reported as an infectious (viral or bacterial) complication in PID defects, including chronic granulomatous disease (X-linked and autosomal recessive), severe-combined immunodeficiency, Wiskott-Aldrich syndrome, DiGeorge anomaly, X-linked agammaglobulinemia, Hyper-IgD syndrome, ectodermal dysplasia with immunodeficiency, autoimmune lymphoproliferative syndrome (FAS-ALPS), cyclic neutropenia, tumor necrosis factor-1 receptor associated periodic syndrome (TRAPS), familial Mediterranean fever, NLRC4; and thus far five patients with defects in the IFN- γ circuit (9, 10). In addition, several monogenic PID diseases have been linked to HLH (11), including the four known genes causing familial HLH (PRF1, UNC13D, STX11, STXBP2), and other defects considered as predisposing to HLH: the partial albinism syndromes with an "accelerated phase": Griscelli syndrome type 2 (RAB27A), Chediak Higashi syndrome (LYST), the Hermansky Pudlak syndrome type 2 (AP3B1); and the X-linked lymphoproliferative diseases (both SAP and XIAP deficiencies, caused by SH2D1A and BIRC4 mutations, respectively). These defects affect either lytic granules traffic or antiapoptotic proteins in lymphocytes (natural killer/ cytotoxic cells). Finally, a few autoimmune diseases may develop HLH as the macrophage activation syndrome: systemic lupus erythematosus, juvenile arthritis.

The pathogenic mechanism of HLH is not clear. It is generally considered a T-cell disorder of impaired activation (11), to depend on activated NK cells (9), and to be driven by elevated IFN- γ , TNF α , and IL-6 (4). However, IFN- γ receptors are located on macrophages (and elsewhere). If macrophages are unresponsive, as they are in IFNGR mutations, how can they overreact to the point of becoming hemophagocytic histiocytes? From mouse models, we know that HLH can also be induced by excess IL-4 (12) or by TLR9 overstimulation (13). TLR9s are intracellular receptors, present in macrophages and other innate immune cells, that recognize CpG motifs in DNA sequences. Mycobacteria are strong inducers of toll-like receptors (TLR2, 4, and 9) (14). We can only speculate as to how in these patients, chronic mycobacterial infection might overstimulate macrophages through TLR9 (10). A small but significant proportion of patients with PID have mutations in more than one gene. To rule out a bigenic disease in this patient, we need to perform whole-exome sequencing in the proband and his parents.

Implications for clinical practice of this case include to delay the administration of the BCG vaccine in apparently healthy newborns without risk factors and to suspect IFN- γ R1 deficiency in patients with multiple osteomyelitis. For newborns with a family history of MSMD, the BCG vaccine is formally contraindicated. And, secondary (infectious) HLH, also known as the macrophage activation syndrome, must be suspected early and treated aggressively in patients with PID.

ETHICS STATEMENT

The author subscribes the 1964 Declaration of Helsinki for Medical research involving human subjects. The study of this

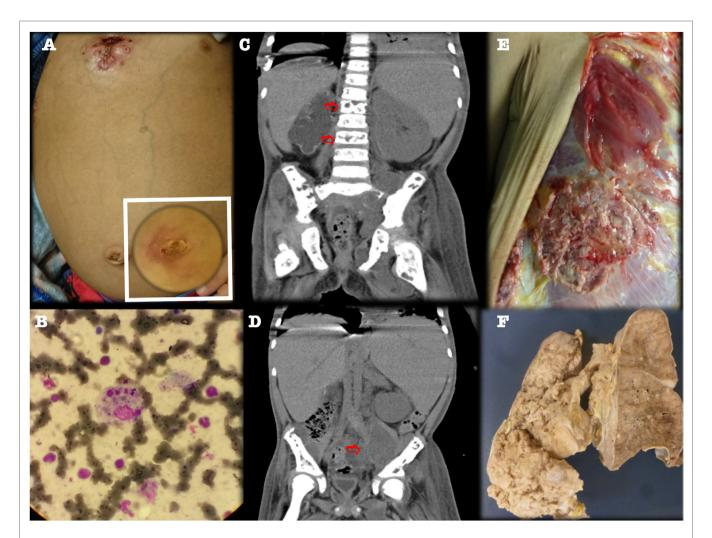

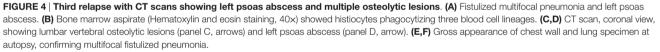

patient was preceded by informed consent from the patient's family. His and his family identity are protected. Case reports are exempt from our Institutional Review Board approval on account of the study design.

AUTHOR CONTRIBUTIONS

ATSB clinically diagnosed and treated the patient, conceived of the report, and reviewed and approved the final version for publication. CD: data analysis and interpretation, critical review, and final approval for publication. JB: data analysis and interpretation, critical revision and final approval of the version to be published. LS-S: data collection, clinical care, critical review, and final approval. JC and TR: clinical care, data collection, critical review, and final approval. EM: clinical care, data collection, figure editing, fact checking, critical review, and final approval. FE-R: critical review and final approval. SR: conception of the work, drafting the article, and discussion.

ACKNOWLEDGMENTS

The authors thank Dr. Mario Ernesto Cruz Muñoz, Ph.D., who reviewed the manuscript for clarity and correction; and FUMENI, AC., for support with diagnostic and treatment-related endeavours.

SUPPLEMENTARY MATERIAL

The Supplementary Material for this article can be found online at http://journal.frontiersin.org/article/10.3389/fped.2017.00075/ full#supplementary-material.

REFERENCES

- Dorman SE, Picard C, Lammas D, Heyne K, Van Dissel JT, Baretto R, et al. Clinical features of dominant and recessive interferon gamma receptor 1 deficiencies. *Lancet* (2004) 364(9451):2113–21. doi:10.1016/ S0140-6736(04)17552-1
- Bustamante J, Boisson-Dupuis S, Abel L, Casanova JL. Mendelian susceptibility to mycobacterial disease: genetic, immunological, and clinical features of inborn errors of IFN-gamma immunity. *Semin Immunol* (2014) 26(6):454–70. doi:10.1016/j.smim.2014.09.008
- Boisson-Dupuis S, Bustamante J, El-Baghdadi J, Camcioglu Y, Parvaneh N, El Azbaoui S, et al. Inherited and acquired immunodeficiencies underlying tuberculosis in childhood. *Immunol Rev* (2015) 264(1):103–20. doi:10.1111/ imr.12272
- 4. Ishii E. Hemophagocytic lymphohistiocytosis in children: pathogenesis and treatment. *Front Pediatr* (2016) 4(47):1–9. doi:10.3389/fped.2016.00047
- Henter JI, Horne A, Aricó M, Egeler RM, Filipovich AH, Imashuku S, et al. HLH-2004: diagnostic and therapeutic guidelines for hemophagocytic lymphohistiocytosis. *Pediatr Blood Cancer* (2007) 48:124–31. doi:10.1002/ pbc.21039
- Obinata K, Lee T, Niizuma T, Kinoshita K, Shimizu T, Hoshina T, et al. Two cases of partial dominant interferon-gamma receptor 1 deficiency that presented with different clinical courses of bacille Calmette-Guerin multiple osteomyelitis. J Infect Chemother (2013) 19(4):757–60. doi:10.1007/ s10156-012-0493-5
- Sharma VK, Pai G, Deswarte C, Lodha R, Singh S, Kang LW, et al. Disseminated *Mycobacterium avium* complex infection in a child with partial dominant interferon gamma receptor 1 deficiency in India. *J Clin Immunol* (2015) 35(5):459–62. doi:10.1007/s10875-015-0173-1
- Jouanguy E, Lamhamedi-Cherradi S, Lammas D, Dorman SE, Fondanèche M-C, Dupuis S, et al. A human IFNGR1 small deletion hotspot associated with dominant susceptibility to mycobacterial infection. *Nat Genet* (1999) 21(4):370–8. doi:10.1038/7701
- 9. Muriel-Vizcaino R, Yamazaki-Nakashimada M, López-Herrera G, Santos-Argumedo L, Ramírez-Alejo N. Hemophagocytic lymphohistiocytosis as a

complication in patients with MSMD. J Clin Immunol (2016) 36(5):420-2. doi:10.1007/s10875-016-0292-3

- Tesi B, Sieni E, Neves C, Romano F, Cetica V, Cordeiro AI, et al. Hemophagocytic lymphohistiocytosis in 2 patients with underlying IFNgamma receptor deficiency. *J Allergy Clin Immunol* (2015) 135(6):1638–41. e5. doi:10.1016/j.jaci.2014.11.030
- Bode SFN, Ammann S, Al-Herz W, Bataneant M, Dvorak CC, Gehring S, et al. The syndrome of hemophagocytic lymphohistiocytosis in primary immunodeficiencies: implications for differential diagnosis and pathogenesis. *Haematologica* (2015) 100(7):978–88. doi:10.3324/haematol.2014. 121608
- Milner JD, Orekov T, Ward JM, Cheng L, Torres-Velez F, Junttila I, et al. Sustained IL-4 exposure leads to a novel pathway for hemophagocytosis, inflammation, and tissue macrophage accumulation. *Blood* (2010) 116(14):2476–83. doi:10.1182/blood-2009-11-255174
- Canna SW, Wrobel J, Chu N, Kreiger PA, Paessler M, Behrens EM. Interferon-γ mediates anemia but is dispensable for fulminant toll-like receptor 9-induced macrophage activation syndrome and hemophagocytosis in mice. *Arthritis Rheum* (2013) 65(7):1764–75. doi:10.1002/art.37958
- Basu J, Shin D-M, Jo E-K. Mycobacterial signaling through toll-like receptors. *Front Cell Infect Microbiol* (2012) 2:145. doi:10.3389/fcimb.2012.00145

Conflict of Interest Statement: The authors declare that the research was conducted in the absence of any commercial or financial relationships that could be construed as a potential conflict of interest.

Copyright © 2017 Staines-Boone, Deswarte, Venegas Montoya, Sánchez-Sánchez, García Campos, Muñiz-Ronquillo, Bustamante, Espinosa-Rosales and Lugo Reyes. This is an open-access article distributed under the terms of the Creative Commons Attribution License (CC BY). The use, distribution or reproduction in other forums is permitted, provided the original author(s) or licensor are credited and that the original publication in this journal is cited, in accordance with accepted academic practice. No use, distribution or reproduction is permitted which does not comply with these terms.