[CASE REPORT]

Clinical and Endoscopic Characteristics of Pyogenic Granuloma in the Small Intestine: A Case Series with Literature Review

Yukie Hayashi¹, Naoki Hosoe², Kaoru Takabayashi², Kenji JL Limpias Kamiya¹, Makoto Mutaguchi², Ryoichi Miyanaga¹, Kenro Hirata¹, Seiichiro Fukuhara², Yohei Mikami¹, Tomohisa Sujino¹, Yohei Masugi³, Makoto Naganuma¹, Haruhiko Ogata² and Takanori Kanai¹

Abstract:

Pyogenic granuloma (PG) generally appears in the skin or oral cavity, but rarely occurs in the small intestine, where it can cause bleeding. To date, only 35 cases of small intestinal PG have been reported in the English literature. We retrospectively collected information from the clinical records of seven cases of small intestinal PG that were managed in our hospital and summarized the characteristics. Further information on the clinical characteristics was obtained from the literature. Capsule endoscopy, useful for identifying the source of hemorrhage in obscure gastrointestinal bleeding, can detect PGs. Treatment can often be accomplished with endoscopic mucosal resection.

Key words: pyogenic granuloma, obscure gastrointestinal bleeding, capsule endoscopy

(Intern Med 59: 501-505, 2020) (DOI: 10.2169/internalmedicine.3745-19)

Introduction

Pyogenic granuloma (PG) is a capillary hemangioma first reported in 1897 by Poncet et al. (1) who called it Botryomycosis humaine; however, in 1904, Hartzell (2) named it as pyogenic granuloma. PGs generally occur on the skin or in the oral cavity. In contrast, they are rarely reported in the digestive tract (3).

Small intestinal bleeding is uncommon, accounting for only approximately 4% of all cases of gastrointestinal hemorrhage. Angiodysplasias and tumors are the most common causes of small intestinal bleeding (4). There are few reports of bleeding caused by PG in the small intestine (35 case reports). We herein describe a series of cases of small intestinal PG, and review the clinical and endoscopic features of our patients and those reported in the literature.

Case Report

Material and Methods

This was a single-center, retrospective, observational case series of seven patients with small intestinal PG who were admitted to Keio University Hospital (Tokyo, Japan) between April 2010 and January 2018. We retrospectively collected information from their medical records, including age, sex, comorbidities, symptoms, blood test results, endoscopic data, and treatment.

Results

Among the seven cases, there were eight PGs, as one patient had two metachronous lesions (Table 1). The average age was 69.1 years, and there were four men and three

Received: July 31, 2019; Accepted: August 27, 2019; Advance Publication by J-STAGE: October 15, 2019 Correspondence to Dr. Naoki Hosoe, nhosoe@z5.keio.jp

¹Division of Gastroenterology and Hepatology, Department of Internal Medicine, Keio University School of Medicine, Japan, ²Center for Diagnostic and Therapeutic Endoscopy, Keio University School of Medicine, Japan and ³Department of Pathology, Keio University School of Medicine, Japan

Case no	Age	Sex	Presentation	Hb (g/dL)	Fe (µg/dL)	MCV (fl)	Ferritin (ng/mL)	Comorbidity	Use of anticoagulant / antiplatelet drug
1	82	F	Hematochezia	8.6	18	93	18	None	None
2	68	М	Anemia	11.7	-	92	-	Alcoholic liver disease, hepatocellular carcinoma	None
3	53	М	Melena, Anemia	7.7	48	84	41	Chronic hepatitis B/C, chronic glomerulonephritis (under hemodialysis), angina	None
4	66	М	Anemia	13.9	80	91	27	Brain infarction	Cilostazol
5	79	М	Anemia	6.6	24	97	40	Atrial fibrillation, heart failure, renal failure, diabetes	Warfarin
6	66	F	Hematochezia	8	-	96	94	Chronic renal failure (under hemodialysis), diabetes	Low dose aspirin
7	70	F	Anemia	7.5	36	87	73	Non-alcoholic fatty liver	None

Table 1. Characteristics of 7 Patients with Pyogenic Granulomas.

Hb: hemoglobin, MCV: mean corpuscular volume

Case no	Location	Size (mm)	Form	Treatment	Endoscopic procedures
1	ileum	6	Semipedunculated	EMR	CE, SBE
2	ileum	5	Semipedunculated	Surgery	CE, SBE
3-1	ileum	4	Semipedunculated	EMR	CE, SBE
3-2	jejunum	6	Semipedunculated	Surgery	CE, SBE
4	duodenum	8	Semipedunculated	EMR	EGD
5	ileum	7	Semipedunculated	EMR	CE, SBE
6	ileum	6	Semipedunculated	EMR	CE, SBE
7	ileum	5	Semipedunculated	EMR	CE, SBE

Table 2.	Endoscopic	Characteristics of	the 8	Pvogenic	Granulomas.
----------	------------	--------------------	-------	----------	-------------

SBE: single-balloon enteroscopy, CE: capsule endoscopy, EGD: esophagogastroduodenoscopy

women. Anemia, hematochezia, and melena were the main presenting signs. Laboratory examination revealed iron deficiency anemia in many cases, with an average hemoglobin level of 9.14 g/dL. Comorbidities included liver disease in three patients and renal disease in three patients, two of whom were on dialysis. Three patients were taking anticoagulant or antiplatelet drugs.

The endoscopic characteristics of the eight lesions are summarized in Table 2. Three-quarters (6/8) of the PGs were located in the ileum. Patient 3 had two metachronous lesions at different sites, so the second was not thought to be a recurrence of the first polyp, which had been treated with endoscopic mucosal resection (EMR). The average tumor size was 5.9 mm, all PGs were <10 mm in size and semi-pedunculated. Although single capsule endoscopy (CE) localized the lesions in some cases, in other cases, repeat CE and/or single-balloon enteroscopy (SBE) was needed before the PG was found. CE found the lesions in half of the cases. Six PGs were treated with EMR, and two were surgically resected. In Patient 2, CE detected bleeding from a 5mm semi-pedunculated polyp in the ileum (Fig. 1a), which was also seen on SBE (Fig. 1b). Endoscopic ultrasonography (EUS) showed that the muscle layer and tumor could not be clearly distinguished (Fig. 1c). Thus, the lesion was tattooed with black ink and was subsequently removed surgically. Surgery was performed in the other case because, when EMR was attempted, the tumor did not lift after submucosal injection. The pathology findings from Patient 2 are shown in Fig. 2. Hematoxylin and Eosin staining showed increased, lobulated, and enlarged capillaries and desquamated epithelium, indicating epithelial erosion (Fig. 2a). Immunostaining with CD34, a marker of vascular endothelial cells, showed capillary proliferation (Fig. 2b).

Discussion

PG is a painless, capillary-proliferative lesion that can cause gastrointestinal hemorrhage if located in the digestive tract. It is commonly dark black or bright red, often in the form of stalked or semi-pedunculated polyps. The surface frequently becomes ulcerated. The etiology is thought to be infection or irritation-induced granulation, with 38-70.5% of patients reported to have a history of trauma or infection. In the oral cavity, many patients have a history of chronic irritation from ill-fitting dentures, bites, or sharp teeth. Chronic irritation, such as mucosal damage from fish bones or exposure to gastric acid is reportedly a cause of PG in the gastrointestinal tract. On the other hand, there are also reports of some cases sin which PG developed without trauma or a specifically identified trigger (5). Histopathologically, PG is a hemangioma characterized by lobule-like growth of capillaries with enlarged vascular endothelial cells and inflamma-

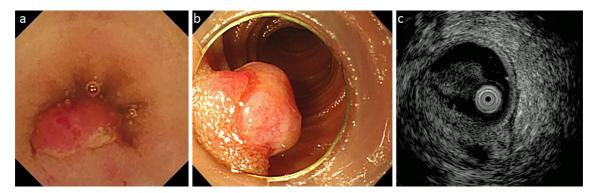

Figure 1. Endoscopic and ultrasonic images of a pyogenic granuloma (Patient 2). The endoscopic findings from Patient 2. (a) Capsule endoscopy detected bleeding from a 5-mm semi-pedunculated polyp in the ileum. (b) The lesion was also seen on single-balloon enteroscopy. (c) On endoscopic ultrasonography (EUS), the muscle layer and tumor could not be clearly distinguished.

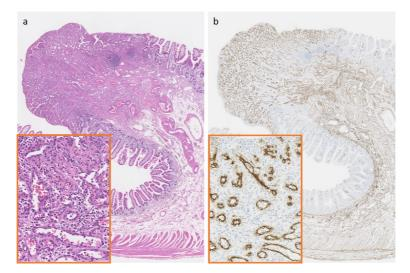

Figure 2. Hematoxylin and Eosin (H&E) (a) and anti-CD34 staining (b) of a pyogenic granuloma (Patient 2). The pathology findings from Patient 2 (Low magnification: ×12, High magnification: ×240). (a) H&E staining showed increased, lobulated, and enlarged capillaries and desquamated epithelium, indicating epithelial erosion. (b) Immunostaining with CD34, a marker of vascular endothelial cells, showed capillary proliferation.

tory cell infiltration in the stroma.

PG in the small intestine is rare. Our search of the Pub-Med database yielded only 35 reported cases of small intestinal PG (3, 5-37); ours is the first case series of small bowel PG. The characteristics of the patients in previously reported cases [male, n=15 (42.8%); female, n=20 (57.1%); average age, 55.6 years (2-86 years)] are summarized in Table 3. Melena was the most frequent presenting sign, followed by anemia. Three patients presented with hematochezia. Data on hemoglobin and comorbidities were available for nearly half of the cases. The average hemoglobin level was 7.96 g/dL. A range of comorbidities were observed, including renal disease (n=3) liver disease (n=3), inflammatory bowel disease (n=2), heart disease (n=2), hypertension (n=1), and brain disease (n=1). As in those reported cases, our series did not indicate that PG was associated with any particular disease.

Table 4 summarizes the tumor characteristics in the reported cases. The most common location was in the ileum [n=21 (60.0%)], followed by the jejunum [n=11 (31.4%)]and the duodenum [n=3 (8.6%)]. The median tumor size was 10.0 mm (3-60 mm), with no particular form predominating [sessile polyps, n=10 (34.5%), semi-pedunculated polyps, n=10 (37.9%), and pedunculated polyps, n=8 (27.6%)]. Surgery was performed in 23 cases (65.7%), while EMR was performed in 9 (25.7%). The endoscopic and morphologic characteristics of our case series were similar to those reported in the literature; however, we were able to remove the lesion endoscopically in the majority of our patients. Although there is no guideline on the endoscopic resection of small intestinal polyps, semi-pedunculated- or pedunculated-type PG without a non-lifting sing is considered to be an indication for endoscopic treatment, because the risk of perforation is relatively low. In symptomatic pa-

Table 3.	Patient	Characteristics	of	35	Reported
Cases of P	yogenic (Franuloma.			

Item	Result			
Gender (35/35 cases)				
Male	15(42.8%)			
Female	20(57.1%)			
Age (35/35 cases)	Average 55.6±20.8			
<40	7(20.0%)			
40-60	11(31.4%)			
60-80	14(40.0%)			
>80	3(8.6%)			
Presentation (34/35 cases)				
Melena	17(50.0%)			
Anemia	8(23.5%)			
Hematochezia	3(8.8%)			
Abdominal pain	2(5.9%)			
Palpitation	1(2.9%)			
Fecal occult blood positive	1(2.9%)			
None	2(5.9%)			
Hemoglobin(g/dL) (18/35 cases)	Average 7.96±3.17			
<6	5(27.8%)			
6-8	5(27.8%)			
8-10	4(22.2%)			
>10	4(22.2%)			
Comorbidities (18/35 cases)				
Renal disease	3			
Liver disease	3			
IBD(Inflammatory bowel dis- ease)	2			
Heart disease	2			
Hypertension	1			
Brain disease	1			
None	6			

tients, such as those with occult and overt obscure gastrointestinal bleeding (OGIB), PG should be removed as a diagnostic treatment. Motohashi et al. (5) reported a PG that invaded the lower serosal layer via connective tissue in the muscle layers. Thus, preoperative EUS is also recommended so that incomplete endoscopic resection can be avoided. In addition, one of our cases experienced oozing bleeding, which was difficult to stop after a biopsy before endoscopic resection. Since PG is a polyp with abundant capillaries on its surface, in cases in which PG is suspected, EMR should be applied as a diagnostic therapy without biopsy.

The Japan Gastroenterological Endoscopy Society guidelines for OGIB (38) recommend dynamic computed tomography (CT) as the initial approach. However, when the source of the hemorrhage is a small lesion such as a PG, it is often not detectable on CT. CT did not demonstrate PG in any of our cases, whereas CE did. Moreover, CE provides a good estimation of the location of the bleeding point in the small intestine, indicating where the treating enteroscope should be inserted. Although CT is effective for detecting small intestinal stenosis, which allows the avoidance of CE retention, small lesions like PG can be difficult to detect without direct visualization with a modality like CE. In our

Table 4.Tumor Characteristics of 35 Reported Cases of Pyogenic Granuloma.

Characteristics	Result
Location (35/35 cases)	
Duodenum	3(8.6%)
Jejunum	11(31.4%)
Ileum	21(60.0%)
Size(mm) (28/35 cases)	Median 10.0 (3-60)
<10	11(39.3%)
10-20	8(28.6%)
20-30	5(17.9%)
>30	4(14.3%)
Form (29/35 cases)	
Sessile	10(34.5%)
Semipedunculated	11(37.9%)
Pedunculated	8(27.6%)
Therapy (35/35 cases)	
Surgery	23(65.7%)
EMR	9(25.7%)
APC	1(2.9%)
Laser therapy	1(2.9%)
Follow up	1(2.9%)
EMR: endoscopic mucosal re	esection APC: argon plas

EMR: endoscopic mucosal resection, APC: argon plasma coagulation

cases, there were more lesions of <10 mm in size in comparison to previous reports. Thus, we couldn't detect the bleeding sources with CT. Moreover, when CE was performed, half of the first CE examinations did not detect PGs. If the bleeding source cannot be identified by a single CE examination, repeated CE should be considered to obtain a definitive diagnosis. Several studies have reported that if overt bleeding, such as melena or hematochezia, is observed, then urgent CE within 24 hours increased the rate at which the bleeding source was detected from 44.2-56% to 87-92.3% (39-41). Consequently, urgent CE is one option to identify OGIB sources.

In conclusion, PG is a possible, albeit rare, cause of OGIB. CE is the modality that is most likely to successfully detect PG. EMR should be the first-line approach in therapy; however, an EUS examination is recommended to minimize the chance of incomplete resection.

The authors state that they have no Conflict of Interest (COI).

References

- 1. Poncet A, Dor L. Botruomycose humaine. Rev Chir 18: 996, 1897.
- 2. Hartzell MB. Granuloma pyogenicum. J Cutan Dis 22: 520-523, 1904.
- Moffatt DC, Warwryko P, Singh H. Pyogenic granuloma: an unusual cause of massive gastrointestinal bleeding from the small bowel. Can J Gastroenterol 23: 261-264, 2009.
- Lewis BS. Small intestinal bleeding. Gastroenterol Clin North Am 29: 67-95, vi, 2000.
- 5. Motohashi Y, Hisamatsu T, Ikezawa T, et al. [A case of pyogenic granuloma in the small intestine]. Nihon Shokakibyo Gakkai

Zasshi 96: 1396-1400, 1999 (in Japanese).

- Payson BA, Karpas CM, Exelby P. Intussusception due to pyogenic granuloma of ileum. N Y State J Med 67: 2135-2138, 1967.
- Meuwissen SG, Willig AP, Hausman R, Starink TM, Mathus-Vliegen EM. Multiple angiomatous proliferations of ileal stoma following *Campylobacter enteritis*. Effect of laser photocoagulation. Dig Dis Sci 31: 327-332, 1986.
- Iwakubo A, Tsuda T, Kubota M, Wakabayashi J, Kobayashi K, Morita K. [Diagnostic ^{99m}Tc-labeled red blood cells scintigraphy in gastrointestinal tract bleeding from an intestinal pyogenic granuloma]. Kaku Igaku 26: 1439-1443, 1989 (in Japanese, Abstract in English).
- Hizawa K, Iida M, Matsumoto T, Kohrogi N, Yao T, Fujishima M. Neoplastic transformation arising in Peutz-Jeghers polyposis. Dis Colon Rectum 36: 953-957, 1993.
- Yao T, Nagai E, Utsunomiya T, Tsuneyoshi M. An intestinal counterpart of pyogenic granuloma of the skin. A newly proposed entity. Am J Surg Pathol 19: 1054-1060, 1995.
- Hirakawa K, Aoyagi K, Yao T, Hizawa K, Kido H, Fujishima M. A case of pyogenic granuloma in the duodenum: successful treatment by endoscopic snare polypectomy. Gastrointest Endosc 47: 538-540, 1998.
- van Eeden S, Offerhaus GJ, Morsink FH, van Rees BP, Busch OR, van Noesel CJ. Pyogenic granuloma: an unrecognized cause of gastrointestinal bleeding. Virchows Arch 444: 590-593, 2004.
- Shirakawa K, Nakamura T, Endo M, Suzuki K, Fujimori T, Terano A. Pyogenic granuloma of the small intestine. Gastrointest Endosc 66: 827-828, 2007discussion 828.
- 14. Chou JW, Lai HC, Lin YC. Image of the month. Pyogenic granuloma of the small bowel diagnosed by capsule endoscopy and double-balloon enteroscopy. Clin Gastroenterol Hepatol 7: A26, 2009.
- **15.** Stojsic Z, Brasanac D, Kokai G, et al. Intestinal intussusception due to a pyogenic granuloma. Turk J Pediatr **50**: 600-603, 2008.
- 16. Kuga R, Furuya CK Jr., Fylyk SN, Sakai P. Solitary pyogenic granuloma of the small bowel as the cause of obscure gastrointestinal bleeding. Endoscopy 41 (Suppl 2): E76-E77, 2009.
- 17. Nagoya H, Tanaka S, Tatsuguchi A, et al. Rare cause of obscure gastrointestinal bleeding due to pyogenic granuloma in the ileum detected by capsule endoscopy and treated with double balloon endoscopy. Dig Endosc 22: 71-73, 2010.
- Yamashita K, Arimura Y, Saito M, et al. Pyogenic granuloma of the small bowel. Endoscopy 45 (Suppl 2 UCTN): E9-E10, 2013.
- Kikuchi A, Sujino T, Yamaoka M, et al. Pyogenic granuloma of the ileum diagnosed by double-balloon enteroscopy. Intern Med 53: 2057-2059, 2014.
- 20. Hirata K, Hosoe N, Imaeda H, et al. Obscure gastrointestinal bleeding: resection of a pyogenic granuloma of the ileum via double-balloon enteroscopy. Clin J Gastroenterol 7: 397-401, 2014.
- Misawa S, Sakamoto H, Kurogochi A, et al. Rare cause of severe anemia due to pyogenic granuloma in the jejunum. BMC Gastroenterol 15: 126, 2015.
- 22. Iravani A, Law A, Millward M, Warner M, Sparrow S. Bleeding small intestine pyogenic granuloma on ¹⁸F-FDG PET/CT. Clin Nucl Med 40: 869-870, 2015.
- 23. Katsurahara M, Kitade T, Tano S, et al. Pyogenic granuloma in the small intestine: a rare cause of obscure gastrointestinal bleeding. Endoscopy 47 (Suppl 1 UCTN): E133-E134, 2015.
- 24. Kawasaki K, Kurahara K, Matsumoto T. Pyogenic granuloma of the ileum depicted by small-bowel radiography, capsule endoscopy and double balloon endoscopy. Dig Liver Dis 47: 436, 2015.

- 25. Mizutani Y, Hirooka Y, Watanabe O, et al. Pyogenic granuloma of the small bowel treated by double-balloon enteroscopy. Gastrointest Endosc 81: 1023-1024, 2015.
- Korc P, McHenry L. An uncommon cause of chronic upper GI bleeding. Gastrointest Endosc 84: 524, 2016.
- 27. Romero Mascarell C, García Pagán JC, Araujo IK, Llach J, González-Suárez B. Pyogenic granuloma in the jejunum successfully removed by single-balloon enteroscopy. Rev Esp Enferm Dig 109: 152-154, 2016.
- 28. Castela J, Mao de Ferro S, Ferreira S, Cabrera R, Dias Pereira A. Pyogenic granuloma of the jejunum: an unusual cause of anemia. J Gastrointest Surg 22: 1795-1796, 2018.
- 29. Moreira Silva H, Silva G, Costa E, Lima R, Pereira F. Pyogenic granuloma of the ampulla of Vater: unexpected cause of gastrointestinal bleeding. Clin J Gastroenterol 12: 34-37, 2019.
- 30. Zhang D, Glover SC, Liu W, Liu X, Lai J. Small bowel pyogenic granuloma with cytomegalovirus infection in a patient with Crohn's disease (report of a case and review of the literature). In Vivo 33: 251-254, 2019.
- Kim YS, Chun HJ, Jeen YT, Um SH, Kim CD, Hyun JH. Small bowel capillary hemangioma. Gastrointest Endosc 60: 599, 2004.
- 32. Sasaki M, Nakamura F, Koyama S, Fujiyama Y, Bamba T, Okabe H. Case report: haemangioma of the small intestine complicated by protein-losing gastroenteropathy. J Gastroenterol Hepatol 13: 387-390, 1998.
- 33. Kavin H, Berman J, Martin TL, Feldman A, Forsey-Koukol K. Successful wireless capsule endoscopy for a 2.5-year-old child: obscure gastrointestinal bleeding from mixed, juvenile, capillary hemangioma-angiomatosis of the jejunum. Pediatrics 117: 539-543, 2006.
- 34. Wardi J, Shahmurov M, Czerniak A, Avni Y. Clinical challenges and images in GI. Capillary hemangioma of small intestine. Gastroenterology 132: 1656, 2084, 2007.
- 35. Wang B, Lou Z, Zheng W, Zhang J, Liu J. Capillary hemangioma in the ileum: obscure small-bowel bleeding in an elderly person. Turk J Gastroenterol 29: 520-521, 2018.
- **36.** Santos J, Ruiz-Tovar J, Lopez A, Arroyo A, Calpena R. Simultaneous massive low gastrointestinal bleeding and hemoperitoneum caused by a capillary hemangioma in ileocecal valve. Int J Colorectal Dis **26**: 1363-1364, 2011.
- 37. Lee MH, Yen HH, Chen YY, Chen CJ, Soon MS. Combined capillary hemangioma and angiodysplasia of the ileum: an unusual cause of obscure gastrointestinal bleeding with preoperative localization by double-balloon endoscopy. Am J Surg 200: e30-e32, 2010.
- 38. Yamamoto H, Ogata H, Matsumoto T, et al. Clinical practice guideline for enteroscopy. Dig Endosc 29: 519-546, 2017.
- 39. Pennazio M, Santucci R, Rondonotti E, et al. Outcome of patients with obscure gastrointestinal bleeding after capsule endoscopy: report of 100 consecutive cases. Gastroenterology 126: 643-653, 2004.
- 40. Carey EJ, Leighton JA, Heigh RI, et al. A single-center experience of 260 consecutive patients undergoing capsule endoscopy for obscure gastrointestinal bleeding. Am J Gastroenterol 102: 89-95, 2007.
- **41.** Handa O, Naito Y, Okayama T, et al. Endoscopic diagnosis of small intestinal diseases. Clin J Gastroenterol **6**: 94-98, 2013.

The Internal Medicine is an Open Access journal distributed under the Creative Commons Attribution-NonCommercial-NoDerivatives 4.0 International License. To view the details of this license, please visit (https://creativecommons.org/licenses/ by-nc-nd/4.0/).

© 2020 The Japanese Society of Internal Medicine Intern Med 59: 501-505, 2020