

Progressive Early Breakdown of Retinal Pigment Epithelium Function in Hyperglycemic Rats

Danielle M. Desjardins, Phil W. Yates,* Mohammad Dahrouj, Yueying Liu, Craig E. Crosson, and Zsolt Ablonczy

Department of Ophthalmology, Medical University of South Carolina, Charleston, South Carolina, United States

Correspondence: Zsolt Ablonczy, Department of Ophthalmology, Medical University of South Carolina, Storm Eye Institute, Room 518E, 167 Ashley Avenue, Charleston, SC 29425, USA; ablonczy@musc.edu.

*Deceased January 30, 2016

Submitted: October 13, 2015

Accepted: April 13, 2016

Citation: Desjardins DM, Yates PW, Dahrouj M, Liu Y, Crosson CE, Ablonczy Z. Progressive early breakdown of retinal pigment epithelium function in hyperglycemic rats. *Invest Ophthalmol Vis Sci*. 2016;57:2706-2713. DOI:10.1167/iops.15-18397

PURPOSE. Diabetic macular edema (DME), an accumulation of fluid in the subretinal space, is a significant cause of vision loss. The impact of diabetes on the breakdown of the inner blood-retina barrier (BRB) is an established event that leads to DME. However, the role of the outer BRB in ocular diabetes has received limited attention. We present evidence that the breakdown of normal RPE function in hyperglycemia facilitates conditions conducive to DME pathogenesis.

METHODS. Brown Norway rats (130–150 g) were injected intraperitoneally with streptozotocin (STZ; 60 mg/kg) to induce hyperglycemia. After 4 weeks, Evans blue (EB) dye was injected intravenously to determine whether there was leakage of albumin into the retina. Subretinal saline blebs (0.5–1 μ L) were placed 4 and 9 weeks after STZ injection, and time-lapse optical coherence tomography tracked the resorption rate. In a subset of rats, intravitreal bevacizumab, a humanized monoclonal antibody targeted to VEGF, was given at 5 weeks and resorption was measured at 9 weeks.

RESULTS. The ability of the RPE to transport fluid was reduced significantly after 4 and 9 weeks of hyperglycemia with a reduction of over 67% at 9 weeks. No EB dye leakage from inner retinal vessels was measured in hyperglycemic animals compared to control. The intravitreal administration of bevacizumab at week 5 significantly increased the rate of fluid transport in rats subjected to hyperglycemia for 9 weeks.

CONCLUSIONS. These results demonstrate that chronic hyperglycemia altered RPE fluid transport, in part dependent on the actions of VEGF. These results support the idea that RPE dysfunction is an early event associated with hyperglycemia that contributes to fluid accumulation in DME.

Keywords: RPE, DME, hyperglycemia, diabetes, VEGF

Loss of vision is of significant cost to the quality of life and productivity in patients with diabetic retinopathy (DR). There are over 128 million diabetics worldwide and approximately 28% of those patients have some symptoms of DR, while a further 4.4% live with vision-threatening DR.¹ Diabetic macular edema (DME) is one manifestation of DR and the most frequent cause of vision loss among diabetic working-age adults in the developed world.² In DME, extracellular fluid accumulates within the layers of the neural retina, threatening the supply of nutrients and exchange of waste between the photoreceptors and the RPE. The resulting disruption of communication between the photoreceptors and blood supply leads to a loss of visual acuity, and if the disease persists, to eventual blindness. The consequences of DME often are more severe than other forms of DR because the location of the disease lesion is the macula, the area of the retina responsible for high-acuity daylight color vision. Compounding the situation, a new insulin regime in patients previously on oral medications often leads to a worsening of DME symptoms.³

Maintenance of the two blood retinal barriers (BRBs) is essential for retina homeostasis and disruption of one or both of the BRBs can result in fluid accumulation in the subretinal space. The inner BRB is formed by tight junctions between the

endothelial cells of the inner retinal vessels. The outer BRB is made up of tight junctions between adjacent RPE cells, separating the neural retina from the choroid.^{4–6} In addition to forming a passive barrier, the RPE is also responsible for active fluid resorption from the retina.^{7–9} The rupture of the inner BRB by VEGF most often is cited as the source of fluid leakage in the diabetic neuroretina; however, several recent studies indicate that the breakdown of the RPE barrier could have an equally detrimental role in the pathogenesis of DR.^{10–15}

Vascular endothelial growth factor has a vital role in the pathogenesis of DME,^{16,17} and anti-VEGF agents are used in the clinics to treat the condition.¹⁸ Our laboratory recently has developed a new method to assess RPE fluid transport in rabbits, allowing the assessment of RPE responses to subretinally-injected VEGF,¹⁰ and following 48-hour incubation with intravitreally-injected glycated-albumin.¹⁹ In both of these acute rabbit models, we found a dramatic reduction in bleb resorption rates.

Although the use of rabbits is preferential for isolating RPE function from any influence of the inner retina vasculature, the avascular rabbit retina is far removed from human ocular anatomy. Therefore, to demonstrate a direct link between hyperglycemia, the functional deficiency of the RPE, and the

development of DME, we chose to use streptozotocin (STZ)-induced hyperglycemic diabetic rats that are a better model of human diabetes. The results presented in this manuscript provide evidence that in hyperglycemic Brown Norway rats, RPE fluid transport is reduced significantly at 4 and 9 weeks after STZ injection. In this model, RPE dysfunction is apparent early in the course of chronic systemic hyperglycemia and mediated at least in part by the endogenous release of VEGF.

METHODS

Animals

Common Procedures. Brown Norway rats (Jackson Laboratories, Bar Harbor, ME, USA) weighing 130 to 150 g were anesthetized using intraperitoneal ketamine (20 mg/kg) and xylazine (2 mg/kg; both from Butler Schein, Columbus, OH, USA), with additional aliquots administered as needed during extended experiments. The pupils were dilated using 10% phenylephrine hydrochloride (Bausch & Lomb, Tampa, FL, USA) and atropine (Bausch & Lomb) drops, administered topically. For local anesthesia, proparacaine hydrochloride (0.5%; Bausch & Lomb) drops were administered topically before and during the intravitreal or subretinal injection. Animal handling was performed in accordance with the ARVO Statement for the Use of Animals in Ophthalmic and Vision Research, and the study protocol was approved by the Animal Care and Use Committee at the Medical University of South Carolina.

Hyperglycemic Animals. Brown Norway rats were injected intraperitoneally with streptozotocin (60 mg/kg dissolved in sterile citrate buffer at 10 mg/mL, pH 4.5) and housed with 10% sucrose water ad libitum for 24 hours. Glucose levels were established after 1 week and animals with glucose > 250 mg/dL were considered hyperglycemic. Bleb resorption experiments were performed at 4 and 9 weeks after STZ injection.

RPE Fluid Transport

Optical Coherence Tomography (OCT). One subretinal bleb per eye was generated using an injection of sterile PBS with methods similar to those reported previously.^{10,19} In short, after systemic anesthesia with 50/50 ketamine/xylazine and local anesthesia with proparacaine, 5% iodine solution was used to sterilize the sclera. A 26-gauge needle was inserted 1 to 2 mm posterior to the limbus and a 35-gauge blunt needle was advanced through the opening in the sclera under the guidance of a Spectralis OCT instrument (Heidelberg Engineering, Heidelberg, Germany). Upon reaching the sub-retinal space, 0.5 to 2 μ L of sterilized PBS was injected gently to produce a bleb. Infrared fundus images and OCT tomographs (transverse and sagittal planes), as well as full volume scans were taken every 5 minutes over the course of 20 to 30 minutes using the OCT instrument. Rates of bleb resorption were calculated using Prism 6 (Graphpad Software, Inc., La Jolla, CA, USA) and Microsoft Excel (Microsoft, Redmond, WA, USA) software using linear regression analysis of the changes in bleb volume, as described previously.¹⁰

Anti-VEGF Treatment. Rats at 5 weeks after STZ induction were anesthetized as described above, and the humanized monoclonal antibody against VEGF, bevacizumab (1 μ L of a 1.25 mg/50 μ L solution in PBS; from Genentech, San Francisco, CA, USA), was injected intravitreally. Specifically, the sclera was punctured using a 26-gauge needle approximately 1 mm posterior to the limbus and a 30-gauge needle was inserted to

inject the bevacizumab solution into the vitreous. Animals injected with sterile saline served as controls.

Fluid Leakage

Fluorescein Angiography. Rats were injected intraperitoneally (IP) with 60 mg/kg fluorescein dissolved in sterile saline (100 mg/mL) and imaged using the Spectralis OCT instrument. Images were collected every minute for the first 5 minutes after injection and compared for evidence of leakage.

Evans Blue Assays. Evans blue (EB) dye covalently links to albumin and serves as a sensitive indicator of albumin leakage into the retina from the vasculature.^{20,21} Evans blue dye was injected intravenously (30 mg/mL; 30 mg/kg) through the femoral vein of the rats. After 1 hour, rats were killed and the neural retina was removed and weighed. Retinas were incubated with formamide (120 μ L) for 18 hours at 70°C, and then were centrifuged for 70 minutes, 14,000g at 4°C. For positive control rats, after anesthesia, eyes were injected with 1 ng VEGF-E 1 hour before EB injection; animals remained anesthetized for the remainder of the experiment. Absorbance of each sample was read in duplicate at 620 nm and EB content in the retina was calculated using a standard curve.

Tissue Culture

Common Procedures. We obtained ARPE19 cells from the American Type Culture Collection (Manassas, VA, USA). Confluent monolayers were established and maintained on permeable membrane inserts and transepithelial electrical resistance (TEER) measurements were assessed as described previously.^{12,13} Only confluent monolayer cultures with stable TEER values (40–50 Ω cm²) were used in the experiments.

Treatments. Cultures were treated apically with 100 ng/mL of rat VEGF (PeproTech, Rocky Hill, NJ, USA) diluted in PBS. Change in TEER was followed at the time of administration and for 6 hours after VEGF administration. In selected experiments, the anti-VEGF humanized antibody bevacizumab (1.25 mg/mL) was added apically to the cells 10 min before rat VEGF.

Immunoblotting

Recombinant human VEGF (ThermoFisher Scientific, Waltham, MA, USA) and rat VEGF were resuspended in PBS and serially diluted. One microliter of solution was blotted on nitrocellulose membrane, blocked with Super Block (ScyTek Laboratories, Logan, UT, USA), and incubated with bevacizumab (250 μ g/mL). After washing the membrane with *tris*-buffered saline, the membrane was incubated with a goat anti-human IgG horseradish peroxidase conjugated antibody (1:5000; Thermo Fisher Scientific). The blot then was incubated with Super-Signal West Femto Maximum Sensitivity Substrate (Thermo Fisher Scientific) and imaged.

Immunohistochemistry

Rats were killed with Fatal Plus (Vortech Pharmaceuticals, Ltd., Dearborn, MI, USA), eyes were enucleated and fixed in ice-cold 4% paraformaldehyde for 30 minutes to fix the sclera, and the cornea then was punctured and fixed for an additional 2 hours on ice. Eyes then were washed with PBS. Flat mounts were permeabilized and blocked with 3% BSA, 3% normal goat serum, and 0.3% Triton X-100 in PBS for 1 hour at room temperature. Fluorescein isothiocyanate-conjugated ZO1 primary antibody (1:200; ThermoFisher Scientific) was added to permeabilization buffer and incubated overnight at 4°C. Flat mounts were washed with PBS, mounted, and visualized on a

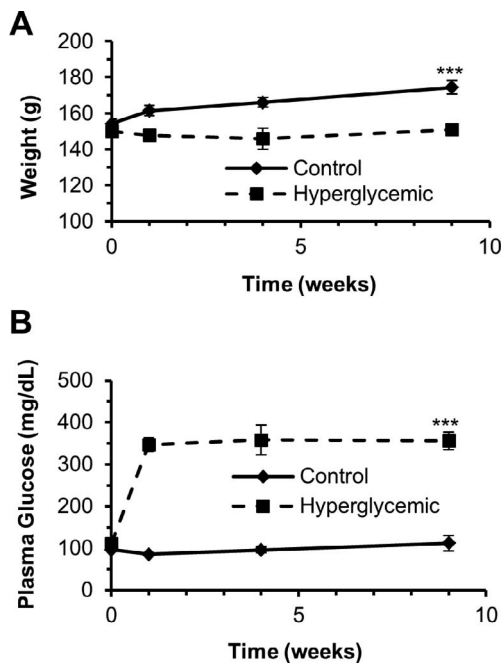

FIGURE 1. Plasma glucose and weights of Brown Norway rats. Weight and plasma glucose levels were measured at baseline and 1, 4, and 9 weeks after STZ or vehicle injection. (A) While control animals gained weight throughout the experiments, hyperglycemic animals did not exhibit any significant change in weight after an initial weight loss. (B) After initial STZ injection, glucose levels quickly increased in hyperglycemic animals and remained consistently high throughout the experiment. Error bars: SEM, $n = 11$ to 33 rats. $***P < 0.001$.

Zeiss LSM 880 NLO confocal microscope (Carl Zeiss, Jena, Germany) and processed using the public domain Fiji Software.

Statistical Analysis

All values represent a mean of at least 6 independent experiments \pm SEM. Pairwise data were analyzed using Student's *t*-test and were considered statistically significant at $P < 0.05$. Where multiple comparisons were required, results were compared with 1-way ANOVA, Bartlett's post-test ($\alpha = 0.05$) using Prism 6 (Graphpad Software, Inc.).

RESULTS

Lack of Vascular Leakage After 4 and 9 Weeks of Hyperglycemia

Rats were injected once with STZ (60 mg/kg) to lyse pancreatic β cells, resulting in insulin deficiency. At 1, 4, and 9 weeks after STZ injection, weight and plasma glucose levels were measured and compared to baseline measurements. At 1 week after STZ injection, average glucose levels were 347.12 ± 16.48 mg/dL, while age-matched control rats had plasma glucose levels within normal limits (85.95 ± 3.31 mg/dL; Fig. 1). These levels were maintained throughout the duration of the study.

Weights were measured to assess the overall health of the animals. Average baseline weight of the control group was 154.35 ± 2.39 g with the hyperglycemic animals weighing on average 148.88 ± 1.95 g (Fig. 1A). At 9 weeks after STZ injection, the average weight of hyperglycemic animals was

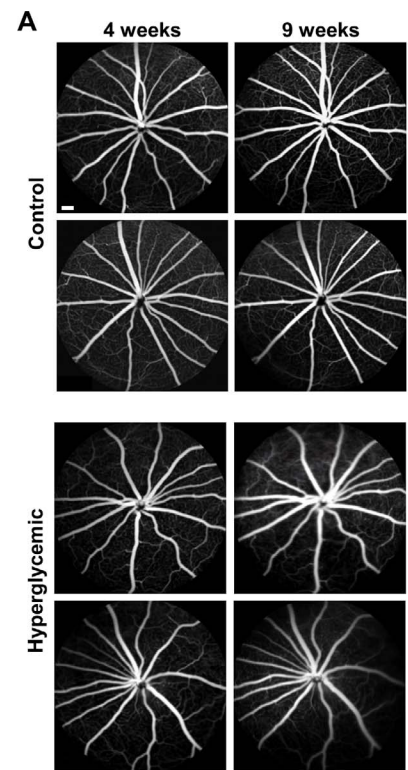

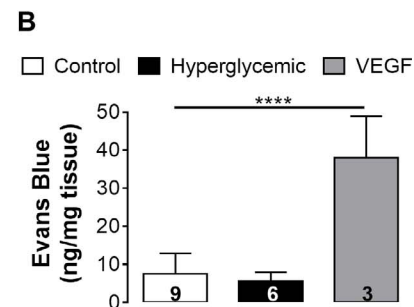

FIGURE 2. The BRB early in diabetes. (A) Fluorescein was injected IP into diabetic and age-matched control rats at 4 and 9 weeks after STZ injection; representative images are shown. (B) Evans Blue dye (EB; 30 mg/kg), which conjugates to albumin, was injected intravenously into rats at 4 weeks. Evans Blue dye was extracted from diabetic and control neural retinas and compared to retinal weight; eyes injected with recombinant VEGF were used as positive controls. $n = 3$ to 4 rats. $****P < 0.0001$. Error bar: 1 mm.

150.98 ± 3.11 g, while the control group weight had significantly increased to 174.38 ± 3.77 g (Fig. 1B).

Animals were injected intraperitoneally with 60 mg/kg fluorescein, and fundus images were collected using the Spectralis OCT instrument. There was no appreciable increase of fluorescence or apparent vascular deformities in the retinas of hyperglycemic rats at 4 and 9 weeks after induction of diabetes compared to control rats as seen on fluorescein angiography (Fig. 2A).

To further quantify any potential leakage, EB dye was injected into 4-week hyperglycemic animals and controls to assess leakage of albumin into the retina of these animals. Quantification of EB dye uncovered no appreciable leakage from the inner or outer BRBs in control (7.48 ± 5.4 ng/mg) and hyperglycemic (5.59 ± 2.4 ng/mg) rats. Vascular endothelial growth factor-E injected positive control eyes indicated significant leakage of albumin into the retina ($37.9 \pm$

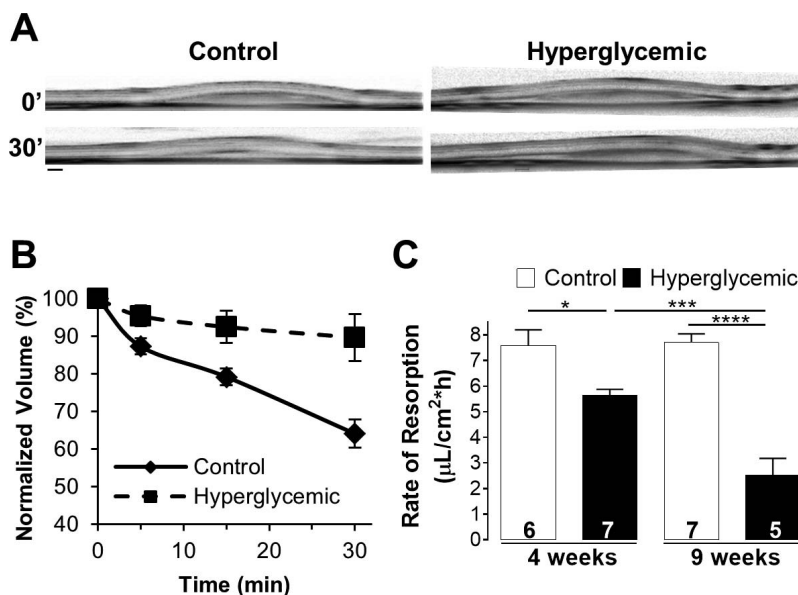

FIGURE 3. Subretinal saline bleb injection. (A) Representative OCT images of subretinal blebs at 9 weeks. (B) Normalized bleb volumes after 9 weeks of hyperglycemia compared to control. (C) Rates of subretinal bleb resorption were calculated for each bleb (one per animal) by linear regression; average resorption rates for control and hyperglycemic rats are shown at 4 and 9 weeks after STZ injection and expressed as $\mu\text{L}/\text{cm}^2\cdot\text{h}$. Error bars: SEM, $n = 5$ to 7 rats. * $P < 0.05$, *** $P < 0.001$, **** $P < 0.0001$, ANOVA. Scale bar: 200 μm .

10.9 ng/mg; Fig. 2B). Additional studies using FITC-labeled albumin in 9-week hyperglycemic animals found no albumin leakage (data not shown).

To assess if hyperglycemia resulted in retina thickening, the thickness of the retina was measured by means of segmentation in the Spectralis OCT and compared to baseline measurements for each study animal. Hyperglycemic rats exhibited an average thickness increase of $3.2 \pm 2.4\%$ at 4 weeks and $3.8 \pm 0.6\%$ at 9 weeks compared to the thickness at STZ injection. Control rats showed a lesser increase of $1.6 \pm 2.0\%$ over the original thickness at the beginning of the studies; however, there was no statistically significant difference between the hyperglycemic and control animals.

Early RPE Dysfunction in Hyperglycemia

To measure RPE fluid transport, we used the Spectralis OCT instrument to visualize and determine the resorption of subretinally-injected blebs in the cross section of the retina. Figure 3A displays representative blebs from a control and hyperglycemic rat. The control bleb exhibited a 50% to 60% reduction in volume by 30 minutes. However, the bleb volume was only slightly reduced at 9 weeks in the hyperglycemic rat. Quantitation of the bleb volume over time (Fig. 3B) showed that by 30 minutes the volumes were reduced by 36% in controls compared to only 10% in the bleb of the hyperglycemic rats. As displayed in Figure 3C, the average rate of bleb resorption in the control animals was $7.6 \pm 0.6 \mu\text{L}/\text{cm}^2\cdot\text{h}$. In rats that had been hyperglycemic for 4 weeks, the average rate of bleb resorption was significantly ($P < 0.05$) reduced to $5.7 \pm 0.2 \mu\text{L}/\text{cm}^2\cdot\text{h}$; and following 9 weeks of hyperglycemia, the average rate was reduced further to $2.5 \pm 0.7 \mu\text{L}/\text{cm}^2\cdot\text{h}$ ($P < 0.01$).

VEGF Mediates RPE Dysfunction in Hyperglycemia

To assess the involvement of VEGF in the response of the RPE to chronic hyperglycemia, we tested the ability of the anti-VEGF humanized monoclonal antibody, bevacizumab, to attenuate the dysfunction of the RPE in this rat model.

Bevacizumab was administered via intravitreal injection to hyperglycemic rats 5 weeks after STZ induction of hyperglycemia, and rates were determined at 9 weeks (Fig. 4A). Eyes receiving bevacizumab showed a significant ($P < 0.05$) increase in the rate of fluid transport ($5.16 \pm 1.47 \mu\text{L}/\text{cm}^2\cdot\text{h}$) when compared to nontreated eyes ($2.43 \pm 1.34 \mu\text{L}/\text{cm}^2\cdot\text{h}$).

As bevacizumab is a humanized antibody, dot blots were performed to determine if bevacizumab indeed binds to rat VEGF. As shown in Figure 4B, bevacizumab reacted to human and rat VEGF; however, the affinity for rat VEGF was approximately 100-fold less when compared to human VEGF. To confirm that bevacizumab can functionally block the activity of rat VEGF, the effects of rat VEGF in the presence and absence of bevacizumab (1.25 mg/mL) were evaluated in monolayer cultures of the human RPE cell line, ARPE19. Transepithelial electrical resistance measured 4 hours after rat VEGF administration was reduced by 10%, indicating cross-reactivity between rat VEGF and the human VEGF receptor system. Cells cotreated with bevacizumab (1.25 mg/mL) reversed the decreased TEER, providing further evidence that the humanized antibody has an ability to block the actions of rat VEGF (Fig. 4C).

Disruption of RPE Tight Junctions by Hyperglycemia and VEGF

To investigate the effects of hyperglycemia on the tight junctional integrity of the RPE, flat mounts were prepared and the localization of zona occludens-1 (ZO-1) was visualized by immunohistochemistry (Fig. 5). In hyperglycemic rats, a significant disruption of the RPE tight junctions was observed, evident in the appearance of large holes between the cells (white arrows in Fig. 5B). In age-matched sham-treated animals these holes were not present (Fig. 5A). As we have found that VEGF is at least in part responsible for the breakdown of RPE fluid transport in hyperglycemia, we also determined whether VEGF by itself can damage RPE tight junction integrity. Following intravitreal incubation with 100 ng VEGF for 24 hours, the ZO-1 staining pattern exhibited a similar appearance to that observed in hyperglycemic rats, albeit with smaller

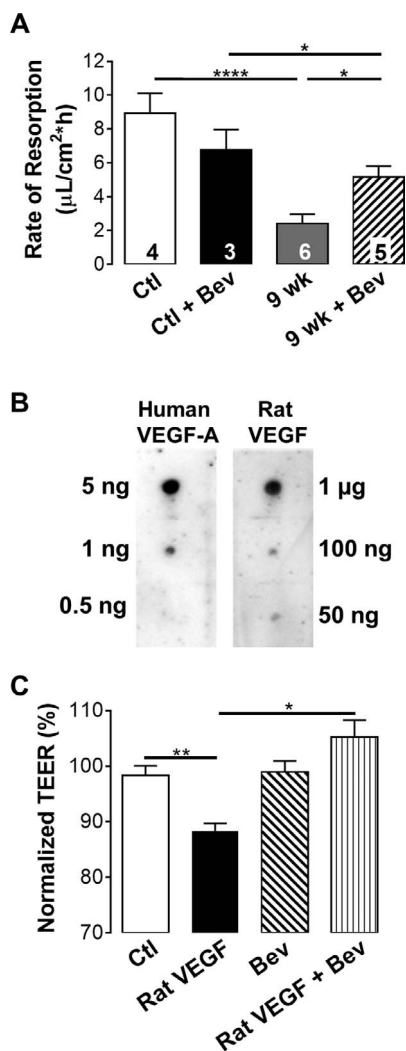

FIGURE 4. Bevacizumab (*Bev*) partially rescues dysfunction in diabetic rats. (A) At 9 weeks after STZ injection (9 wk), animals injected with bevacizumab at week 5 exhibited partially restored rates of subretinal bleb resorption. Rates are expressed as $\mu\text{L}/\text{cm}^2\cdot\text{h}$. (B) Immunoblot showing that bevacizumab binds to rat VEGF with lower affinity compared to the human VEGF. (C) Transepithelial electrical resistance of ARPE19 cells treated with 100 ng/mL rat VEGF and bevacizumab (1.25 mg/mL). Bevacizumab blocks the reduction in TEER seen with rat VEGF alone. $n = 4$; * $P < 0.05$, ** $P < 0.01$, **** $P < 0.0001$, ANOVA. Ctl, control.

holes (Fig. 5D). Again, controls (saline injected rats) did not present a ZO-1 staining pattern different from normal contiguous tight junctions (Fig. 5C).

DISCUSSION

Research in ocular diabetes has largely focused on microvascular injury and subsequent neovascularization leading to fluid accumulation and neural retinal damage.²² Though it is known that the RPE is a vital component of the BRB,^{7,23} little work has been done directly with the RPE to uncover its contribution to the pathogenesis of ocular disorders associated with diabetes. Electron micrographs taken in the early 1980s show that the RPE microstructure changes drastically just weeks after STZ injection into rats.^{24,25} To corroborate these data, electroretinogram c-wave measurements show a rapidly declining RPE

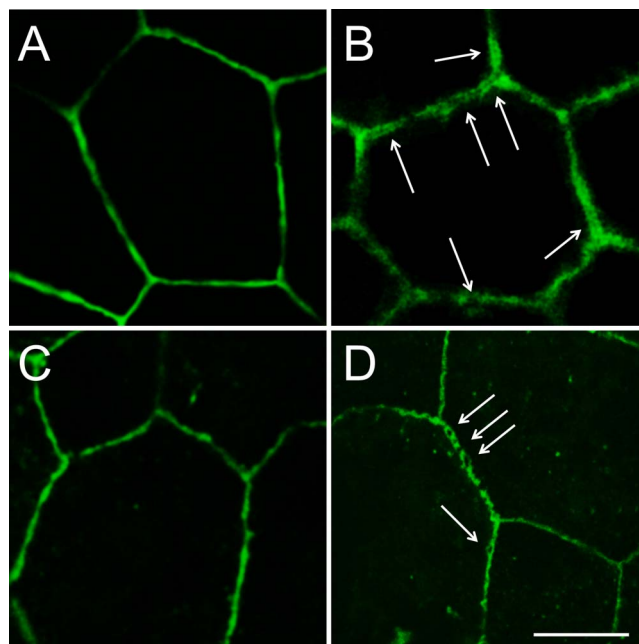

FIGURE 5. Tight junction morphology. Immunohistochemical staining of ZO-1 (green) in flat mount RPE-choroid from Brown Norway rats 9 weeks after STZ injection in control (A) and age-matched hyperglycemic rats (B). Retinal pigment epithelium from rat eyes intravitreally injected for 48 hours with saline (C) and 100 ng/mL VEGF (D). Holes (white arrows) appeared between the cells in the eyes from hyperglycemic animals or those treated with VEGF.

health in diabetic retinas.^{26,27} More recently, Xu et al.¹⁵ and Rizzolo et al.²³ provided evidence of the breakdown of RPE tight junctions in diabetes. Other studies indicate the failing health of the neuroretina and the vascular endothelium in hyperglycemic animals^{4,28}; however, a more direct link between ocular diabetes, the functional deficiency of the RPE function, and DME, has not been demonstrated.

In seeking methods to answer this question, our lab first developed an in vivo rabbit model using exogenous subretinal VEGF to directly measure changes in RPE function.¹⁰ Subsequent studies demonstrated that intravitreal administration of glycated-albumin (an advanced glycation end-product receptor agonist) to rabbits also induces RPE dysfunction.¹⁹ Although these experiments showed that acute ocular exposure of the retina to VEGF and glycated-albumin can lead to a significant dysfunction of the RPE, they did not model the chronic diabetic disease state. The model used in the current study extends these previous observations into chronically hyperglycemic animals.

Although the use of diabetic rabbits would be preferential for isolating RPE function from any influence of the inner retina vasculature, the avascular rabbit retina is a model far removed from human ocular pathology. Therefore, we chose to use STZ-induced hyperglycemic rats. These rats are used regularly to study diabetes and diabetic sequelae, which benefits us with a solid basis to compare our studies to the results in the literature. In normal Brown Norway rats, rates of bleb resorption ($7.6 \pm 0.6 \mu\text{L}/\text{cm}^2\cdot\text{h}$) were similar to the ones ($8.2 \pm 0.59 \mu\text{L}/\text{cm}^2\cdot\text{h}$) measured previously in Dutch belted rabbits.^{10,19} As is shown in Figure 3, this resorptive ability of the RPE was significantly reduced as early as 4 weeks after induced hyperglycemia ($5.7 \pm 0.2 \mu\text{L}/\text{cm}^2\cdot\text{h}$), and the defect became more severe as the animals aged. After 9 weeks of hyperglycemia, the average rate of bleb reabsorption was

reduced to $2.5 \pm 0.7 \mu\text{L}/\text{cm}^2\text{h}$ ($P < 0.01$), a reduction in the rate of resorption of over 67%.

Although microvascular changes have been reported early in diabetes^{29,30} using STZ-induced diabetic nonpigmented Wistar rats, most studies use a longer time frame (16 weeks) to study the disease, particularly in pigmented rats, which seem to be somewhat protected from early ocular symptoms.³⁰ In our hands, no apparent leakage, retinal thickening, or obvious vascular deformities were observed via four independent modalities in the hyperglycemic animals (Fig. 2).³⁰ Neither *in vivo* angiography with fluorescein, nor EB assays exhibited appreciable leakage into the retinal space, though other groups have reported leakage measured by EB in diabetic rats soon after STZ injection.³¹ As there were no appreciable vascular abnormalities at the time points investigated in this study, nor was there any significant increase in retinal thickness, we concluded that the reduced rates of RPE fluid reabsorption in our hyperglycemic rats still were sufficient to maintain fluid balance in the neuroretina. Unfortunately, the development of diabetic cataracts after 10 weeks of hyperglycemia prevented any further *in vivo* measurements to determine whether functional deficits in RPE alone are sufficient to produce retinal edema in hyperglycemic rats.

In rabbits, where the inner retinal vasculature does not obscure the fluid dynamics of the retina, we found that VEGF-induced loss of the ability of the RPE to transport fluid was associated with the breakdown of the RPE barrier.¹⁰ Consistent with this idea, in hyperglycemic rats the significant reduction in RPE fluid transport was paralleled with the disruption of tight junctions (Fig. 5). Moreover, intravitreal VEGF induced the formation of similar but smaller holes between the cells of the RPE, supporting the result that VEGF, at least partially, mediated the breakdown of RPE fluid transport. Hyperglycemia often results in vascular leakage in the eye.³² Disruption of the RPE tight junctions in response to apically applied serum was first reported *in vitro* almost 2 decades ago.³³ Vascular endothelial growth factor, which is present in the serum, may have had a role in that process. Certainly, VEGF can induce RPE dysfunction, as it has been demonstrated *in vitro* and *in vivo* by this lab and others.^{10,12,34} The most compelling evidence being the RPE breakdown observed in VEGF^{hyper} transgenic animals.^{35,36} A similar process is consistent with diabetes, where ocular VEGF is known to be induced.³⁷

As diabetes is associated with increased VEGF in the vitreous,^{16,38} it is likely that in our Brown Norway rat model diabetes induced increases in VEGF leading to the observed (Fig. 5) RPE tight junction breakdown. As we have shown here, blocking VEGF using bevacizumab intravitreally in rats partially rescues the effect of chronic hyperglycemia (Fig. 4A). It has been reported that bevacizumab (a humanized anti-VEGF antibody) should not be able to bind rat VEGF.³⁹ However, other studies have shown efficacy in blocking the actions of VEGF and reducing VEGF presence in rat models of corneal neovascularization.^{40,41} It is possible that the pharmacodynamics of bevacizumab make it less effective when administered systemically, but if it is applied locally as in the corneal model, and here intravitreally, then it is able to bind rat VEGF, albeit with a lower affinity. This is probably reflected best in the result that the administered concentration of bevacizumab, which is effective clinically in humans, was only able to partially restore RPE function in rats. Since global anti-VEGF therapy in the eye was able to attenuate the effects of chronic hyperglycemia on RPE function, it follows that at least part of this process is due to the deleterious effects of VEGF. However, in rabbits, we found that a high concentration of subretinal VEGF is required to induce RPE failure.¹⁰ Therefore, RPE function seems to be more affected by local compared to global levels of VEGF. Our studies open the way for a more

systematic analysis for the role of tissue-specific VEGF release in the future, potentially using transgenic mice with retina-tissue-specific VEGF knockdowns.

To better link the *in vivo* and *ex vivo* studies, future experiments also should include a more thorough exploration of the relationship between RPE tight junction integrity and fluid transport function during the progression of hyperglycemia. The passive movement of fluid in the outer retina is governed by the difference of hydrostatic and oncotic pressure gradients between the vasculature and intraocular environment. To keep the retina dehydrated, the RPE regulates the concentrations of cations through the Na^+/K^+ ATPase pumps, which is followed by passive water movement through aquaporin-1 channels.^{6,7,9} Our previous study, which covers the various parameters of RPE fluid transport extensively, provided evidence that the breakdown of RPE fluid transport following exposure to VEGF is linked to the breakdown of the RPE barrier.¹⁰ Therefore, we concluded that tight junctions are crucial to proper RPE functioning against VEGF-induced breakdown. As seen in Figure 5, the RPE tight junctions are defective in pathologic conditions, a behavior similar to endothelial cells.^{4,28} Thus, dysfunctional tight junctions appear to be the reason for the breakdown of RPE fluid transport. Similar observations were presented previously by Le et al.,^{14,15} showing RPE barrier breakdown in diabetes.

Targeted anti-VEGF therapy is successful for the treatment of DR and DME. However, the mechanisms by which anti-VEGF therapy is effective are not clear. Previous studies in ARPE19 cells have shown Akt/PKC β signaling to be upregulated in response to high glucose media.⁴² Further studies in animals have shown PKC β to have a role via PKC β /HuR/VEGF, upregulated early after STZ-induced diabetes. In this pathway, HuR stabilizes VEGF mRNA, increasing VEGF protein production and secretion.⁴³ Additional studies in endothelial cells and pericytes show that PGE₂ signaling increases inflammatory cytokine production, including VEGF.⁴⁴ In this context, anti-VEGF agents (bevacizumab, aflibercept, or ranibizumab) block a positive feedback loop wherein VEGF increases phospholipase A2 downstream of an initial activation of RAGE.⁴⁵ These studies focused on the inner BRB but damage to the outer BRB contributes to diabetic lesions as well.¹⁵ The first experiments in our RPE models with VEGF, RAGE, and hyperglycemia confirmed the importance of the RPE in ocular diabetes. The new model presented in the current study provides us with a unique opportunity to investigate how these potentially-relevant pathways contribute to outer BRB dysfunction in hyperglycemia.

In conclusion, from these results and previous work performed in our laboratory,^{11,12,19} we hypothesize that the loss of RPE function has a vital role in the deterioration of the retina early in hyperglycemia. Streptozotocin-induced, hyperglycemic rats pose difficulties for studying retinal edema because they: (1) do not have a macular region and (2) do not have edema as a result of hyperglycemia before diabetic cataracts become established. The experiments described in the current study do not represent a direct model of human edema. However, they do indicate that fundamental properties of the RPE responsible for fluid homeostasis are significantly impaired by even a few weeks of hyperglycemia. Thus, the role of the RPE in the development of DME should not be overlooked when addressing the pathogenesis of this disease.

Acknowledgments

The authors thank Luanna Bartholomew for editorial assistance.

Supported by National Institutes of Health (NIH; Bethesda, MD, USA) Grants EY019065 (ZA) and EY021368 (CEC); the Ola B.

Williams Foundation (CEC); NIH Training and Fellowship Grants UL1 TR000062, T32 HL726037, F30 EY025465 (DD), the Medical Scientist Training Program at MUSC providing Grant NIH/NIGMS T32 GM008716 (MD); and an unrestricted grant to the Department of Ophthalmology, Medical University of South Carolina, from Research to Prevent Blindness, New York, NY.

Disclosure: **D.M. Desjardins**, None; **P.W. Yates**, None; **M. Dahrouj**, None; **Y. Liu**, None; **C.E. Crosson**, None; **Z. Ablonczy**, None

References

- Zheng Y, He M, Congdon N. The worldwide epidemic of diabetic retinopathy. *Indian J Ophthalmol*. 2012;60:428-431.
- National Eye Institute. *Facts About Diabetic Eye Disease*. 2015. Available at: <https://nei.nih.gov/health/diabetic/retinopathy>.
- Sugimoto M, Cutler A, Shen B, et al. Inhibition of EGF signaling protects the diabetic retina from insulin-induced vascular leakage. *Am J Pathol*. 2013;183:987-995.
- Erickson KK, Sundstrom JM, Antonetti DA. Vascular permeability in ocular disease and the role of tight junctions. *Angiogenesis*. 2007;10:103-117.
- Cunha-Vaz J. The blood-retinal barriers. *Doc Ophthalmol*. 1976;41:287-327.
- Simó R, Villarroel M, Corraliza L, Hernández C, Garcia-Ramírez M. The retinal pigment epithelium: something more than a constituent of the blood-retinal barrier-implications for the pathogenesis of diabetic retinopathy. *J Biomed Biotechnol*. 2010;2010:190724.
- Marmor M. Mechanisms of fluid accumulation in retinal edema. *Doc Ophthalmol*. 1999;97:239-249.
- Marmor M. Control of subretinal fluid: experimental and clinical studies. *Eye (Lond)*. 1990;4:340-344.
- Hamann S. Molecular mechanisms of water transport in the eye. *Int Rev Cytol*. 2002;215:395-431.
- Dahrouj M, Alsarraf O, McMillin JC, Liu Y, Crosson CE, Ablonczy Z. Vascular endothelial growth factor modulates the function of the retinal pigment epithelium in vivo. *Invest Ophthalmol Vis Sci*. 2014;55:2269-2275.
- Dahrouj M, Alsarraf O, Liu Y, Crosson C, Ablonczy Z. C-type natriuretic peptide protects the retinal pigment epithelium against advanced glycation end product-induced barrier dysfunction. *J Pharmacol Exp Ther*. 2013;344:96-102.
- Ablonczy Z, Crosson C. VEGF modulation of retinal pigment epithelium resistance. *Exp Eye Res*. 2007;85:762-771.
- Ablonczy Z, Dahrouj M, Tang P, et al. Human retinal pigment epithelium cells as functional models for the RPE in vivo. *Invest Ophthalmol Vis Sci*. 2011;52:8614-8620.
- Xu HZ, Song Z, Fu S, Zhu M, Le YZ. RPE barrier breakdown in diabetic retinopathy: seeing is believing. *J Ocul Biol Dis Infor*. 2011;4:83-92.
- Xu HZ, Le YZ. Significance of outer blood-retina barrier breakdown in diabetes and ischemia. *Invest Ophthalmol Vis Sci*. 2011;52:2160-2164.
- Boulton M, Foreman D, Williams G, McLeod D. VEGF localisation in diabetic retinopathy. *Br J Ophthalmol*. 1998;72:561-568.
- Bandello F, Berchicci L, La Spina C, Battaglia Parodi M, Iacono P. Evidence for anti-VEGF treatment of diabetic macular edema. *Ophthalmic Res*. 2012;48:16-20.
- Stewart MW. Anti-VEGF therapy for diabetic macular edema. *Curr Diab Rep*. 2014;14:510.
- Dahrouj M, Desjardins DM, Liu Y, Crosson CE, Ablonczy Z. Receptor mediated disruption of retinal pigment epithelium function in acute glycated-albumin exposure. *Exp Eye Res*. 2015;137:50-56.
- Wang K, Wang Y, Gao L, Li X, Li M, Guo J. Dexamethasone inhibits leukocyte accumulation and vascular permeability in retina of streptozotocin-induced diabetic rats via reducing vascular endothelial growth factor and intercellular adhesion molecule-1 expression. *Biol Pharm Bull*. 2008;31:1541-1546.
- Bucolo C, Leggio GM, Drago F, Salomone S. Eriodictyol prevents early retinal and plasma abnormalities in streptozotocin-induced diabetic rats. *Biochem Pharmacol*. 2012;84:88-92.
- Khan ZA, Chakrabarti S. Cellular signaling and potential new treatment targets in diabetic retinopathy. *Exp Diabetes Res*. 2007;2007:31867.
- Rizzolo LJ, Peng S, Luo Y, Xiao W. Integration of tight junctions and claudins with the barrier functions of the retinal pigment epithelium. *Prog Retin Eye Res*. 2011;30:296-323.
- Grimes PA, Laties AM. Early morphological alteration of the pigment epithelium in streptozotocin-induced diabetes: increased surface area of the basal cell membrane. *Exp Eye Res*. 1980;30:631-639.
- Blair NP, Tso MO, Dodge JT. Pathologic studies of the blood-retinal barrier in the spontaneously diabetic BB rat. *Invest Ophthalmol Vis Sci*. 1984;25:302-311.
- Pautler EL, Ennis SR. The effect of induced diabetes on the electroretinogram components of the pigmented rat. *Invest Ophthalmol Vis Sci*. 1980;19:702-705.
- Samuels IS, Bell BA, Pereira A, Saxon J, Peachey NS. Early retinal pigment epithelium dysfunction is concomitant with hyperglycemia in mouse models of type 1 and type 2 diabetes. *J Neurophysiol*. 2015;113:1085-1099.
- Antonetti DA, Barber AJ, Khin S, Lieth E, Tarbell JM, Gardner TW. Vascular permeability in experimental diabetes is associated with reduced endothelial occludin content: vascular endothelial growth factor decreases occludin in retinal endothelial cells. Penn State Retina Research Group. *Diabetes*. 1998;47:1953-1959.
- Schröder S, Palinski W, Schmid-Schönbein GW. Activated monocytes and granulocytes, capillary nonperfusion, and neovascularization in diabetic retinopathy. *Am J Pathol*. 1991;139:81-100.
- Zhang SX, Ma JX, Sima J, et al. Genetic difference in susceptibility to the blood-retina barrier breakdown in diabetes and oxygen-induced retinopathy. *Am J Pathol*. 2005;166:313-321.
- Wang YL, Wang K, Yu SJ, et al. Association of the TLR4 signaling pathway in the retina of streptozotocin-induced diabetic rats. *Graefes Arch Clin Exp Ophthalmol*. 2015;253:389-398.
- Ablonczy Z, Prakasam A, Fant J, Fauq A, Crosson C, Sambamurti K. Pigment epithelium-derived factor maintains retinal pigment epithelium function by inhibiting vascular endothelial growth factor-R2 signaling through gamma-secretase. *J Biol Chem*. 2009;284:30177-30186.
- Chang C, Wang X, Caldwell RB. Serum opens tight junctions and reduces ZO 1 protein in retinal epithelial cells. *J Neurochem*. 1997;69:859-867.
- Hartnett ME, Lappas A, Darland D, McColm JR, Lovejoy S, D'Amore PA. Retinal pigment epithelium and endothelial cell interaction causes retinal pigment epithelial barrier dysfunction via a soluble VEGF-dependent mechanism. *Exp Eye Res*. 2003;77:593-599.
- Ablonczy Z, Dahrouj M, Marneros AG. Progressive dysfunction of the retinal pigment epithelium and retina due to increased VEGF-A levels. *FASEB J*. 2014;28:2369-2379.

36. Marneros AG. NLRP3 inflammasome blockade inhibits VEGF-A-induced age-related macular degeneration. *Cell Rep.* 2013;4:945-958.
37. Gupta N, Mansoor S, Sharma A, et al. Diabetic retinopathy and VEGF. *Open Ophthalmol J.* 2013;7:4-10.
38. Kakehashi A, Inoda S, Mameuda C, et al. Relationship among VEGF, VEGF receptor, AGEs, and macrophages in proliferative diabetic retinopathy. *Diabetes Res Clin Pract.* 2008;79:438-445.
39. Lin YS, Nguyen C, Mendoza JL, Escandon E. Preclinical pharmacokinetics, interspecies scaling, and tissue distribution of a humanized monoclonal antibody against vascular endothelial growth factor. *J Pharmacol Exp Ther.* 1999;288:371-378.
40. Kim EC, Lee WS, Kim MS. The inhibitory effects of bevacizumab eye drops on NGF expression and corneal wound healing in rats. *Invest Ophthalmol Vis Sci.* 2010;51:4569-4573.
41. Manzano RP, Peyman GA, Khan P, et al. Inhibition of experimental corneal neovascularisation by bevacizumab (Avastin). *Br J Ophthalmol.* 2007;91:804-807.
42. Kim D-I, Lim S-K, Park M-J, Han H-J, Kim G-Y, Park S. The involvement of phosphatidylinositol 3-kinase/Akt signaling in high glucose-induced downregulation of GLUT-1 expression in ARPE cells. *Life Sci.* 2007;80:626-632.
43. Amadio M, Bucolo C, Leggio GM, Drago F, Govoni S, Pascale A. The PKC/HuR/VEGF pathway in diabetic retinopathy. *Biochem Pharmacol.* 2010;80:1230-1237.
44. Lupo G, Motta C, Giurdanella G, et al. Role of phospholipases A2 in diabetic retinopathy: In vitro and in vivo studies. *Biochem Pharmacol.* 2013;86:1603-1613.
45. Giurdanella G, Anfuso C, Olivieri M, et al. Aflibercept, bevacizumab and ranibizumab prevent glucose-induced damage in human retinal pericytes in vitro, through a PLA2/COX-2/VEGF-A pathway. *Biochem Pharmacol.* 2015;96:278-287.