

Case Report



Meconium Peritonitis: A Rare Treatable Cause of Non-Immune Hydrops

Usha Devi Rajendran , Jeyanthi Govindarajan , Umamaheswari Balakrishnan ,
Ashok Chandrasekaran , and Prakash Amboiram

Department of Neonatology, Sri Ramachandra Institute of Medical Sciences, Porur, Chennai, India

OPEN ACCESS

Received: Nov 28, 2018

Revised: Feb 1, 2019

Accepted: Feb 26, 2019

Correspondence to

Usha Devi Rajendran

Department of Neonatology, Sri Ramachandra Institute of Higher Education & Research, Sri Ramachandra Nagar, Porur, Chennai 600 116, India.

E-mail: dr.ushaa@gmail.com

Copyright © 2019 by The Korean Society of Pediatric Gastroenterology, Hepatology and Nutrition

This is an open-access article distributed under the terms of the Creative Commons Attribution Non-Commercial License (<https://creativecommons.org/licenses/by-nc/4.0/>) which permits unrestricted non-commercial use, distribution, and reproduction in any medium, provided the original work is properly cited.

ORCID iDs

Usha Devi Rajendran

<https://orcid.org/0000-0002-9487-4651>

Jeyanthi Govindarajan

<https://orcid.org/0000-0002-5924-0952>

Umamaheswari Balakrishnan

<https://orcid.org/0000-0002-8132-9574>

Ashok Chandrasekaran

<https://orcid.org/0000-0001-7200-018X>

Prakash Amboiram

<https://orcid.org/0000-0003-1487-836X>

Conflict of Interest

The authors have no financial conflicts of interest.

ABSTRACT

Meconium peritonitis as a cause of non-immune hydrops in neonates is rarely reported. Here we report such a rare occurrence. In our case, a routine antenatal scan at 25 weeks revealed isolated ascites. By 31 weeks of gestation, all features of hydrops were observed in scans. However, antenatal workup for immune and non-immune hydrops was negative. Subsequently, a preterm hydropic female baby was delivered at 32 weeks. She required intubation and ventilator support. An X-ray revealed calcification in the abdomen suggestive of meconium peritonitis. Ultrasound showed gross ascites, a giant cyst compressing the inferior vena cava, and minimal bilateral pleural effusion. Emergency laparotomy revealed meconium pellets and perforation of the ileum. Double-barrel ileostomy was performed, and the edema resolved and activity improved. The baby was discharged after 3 weeks. Ileostomy closure was done at follow-up. The baby is growing well.

Keywords: Hydrops fetalis; Ascites; Newborn; Meconium; Peritonitis

INTRODUCTION

Non-immune hydrops occur in approximately 3 out of 10,000 births and is associated with a high perinatal mortality rate of 50–98% [1]. Despite extensive investigations, the etiology of non-immune hydrops remains unknown in 15–25% of these cases [1]. Though non-immune hydrops carry a poor prognosis, several etiologies can be treated with potentially good results. One easily treatable but very rare condition is meconium peritonitis. Among fetuses with meconium peritonitis, antenatal finding of hydrops very rarely occurs. Early diagnosis and intervention is associated with good postnatal outcomes. Only a few cases of hydrops have been reported in the literature. We report the extensive work up of a non-immune hydropic fetus, who was postnatally found to have meconium peritonitis and surgically managed.

CASE REPORT

A 32-year-old multigravida woman, married nonconsanguineously, came to us for counselling at 31 weeks of gestation. Antenatal scan at 25 weeks was suggestive of isolated

ascites with an abdominal circumference >95th percentile. The mother was Rh positive and the Doppler middle cerebral artery peak systolic velocity was normal, ruling out the possibility of incompatibility or anemia. Amniocentesis was performed. The sample was sent for karyotyping and Toxoplasmosis, Others (Syphilis, Varicella-zoster, parvovirus B19), Rubella, Cytomegalovirus and Herpes infection workup. However, the reports came back normal. Similarly, the fetal echo was normal with no other structural abnormalities. Subsequent scan at 31 weeks of gestation showed features of hydrops fetalis like polyhydramnios, pleural effusion, gross ascites, and skin and scalp edema. Bilateral lungs were hypoplastic, secondary to an elevated diaphragm. The small bowel was echogenic and matted. Internal echoes were present in the ascites. There was a history of perinatal asphyxia and developmental delay in the previous baby. Therefore, metabolic causes for hydrops fetalis were also a possibility.

A 2,300 g hydropic female baby was delivered by caesarean section at 32 weeks of gestation suspecting preterm premature rupture of membranes. The baby did not cry at birth and required resuscitation in the form of positive pressure ventilation and intubation. The baby had scalp edema, generalized skin edema, ascites, and vulvar edema (**Fig. 1**). Her birth weight and head circumference were >90th percentile, and length was between the 10th–50th percentile according to the Fenton's growth chart.

Abdominal radiograph revealed intra-abdominal calcification scattered over the bilateral hypochondrium and flanks (**Fig. 2**). Abdomen ultrasound revealed massive ascites with internal echoes suggestive of calcification and inferior vena cava compression. Based on these findings, meconium peritonitis was maintained as a working diagnosis. Emergency laparotomy and exploration were performed on the first day of life. Intra-operatively, there was a 10-cm perforation proximal to the ileocecal valve with matted bowel forming an abdominal cocoon with interloop adhesions. Meconium pellets were seen in the proximal ileum with calcifications over the liver, spleen, and bowel (**Fig. 3**). Ileal resection was

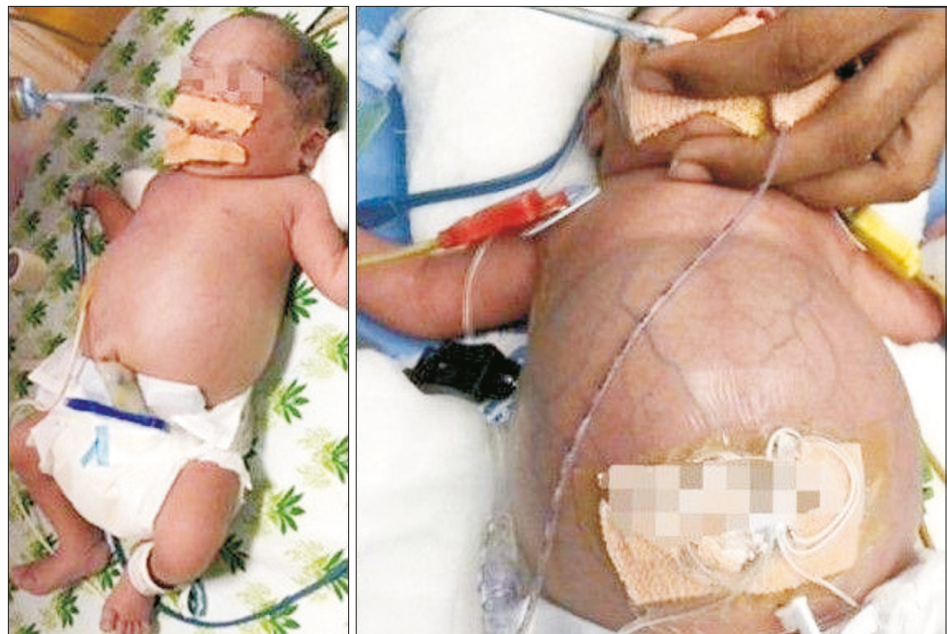

Fig. 1. Hydropic neonate at admission.

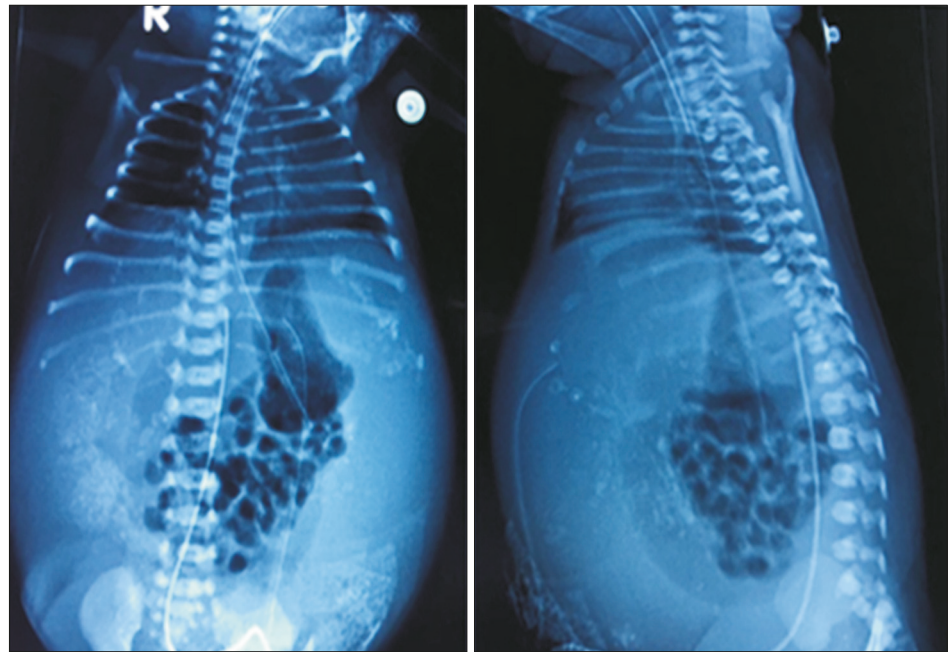

Fig. 2. X-ray showing intra-abdominal calcifications.

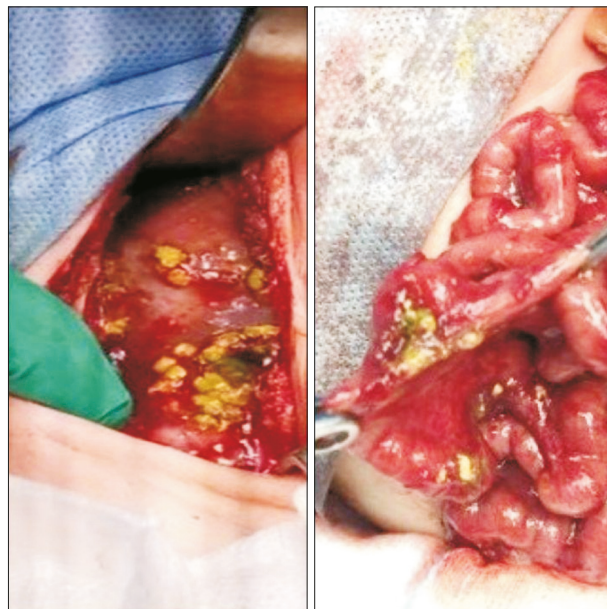

Fig. 3. Intra-operative finding of meconium pellets over the peritoneum.

performed with a double-barrel ileostomy. Histopathology of the resected bowel revealed the healed perforation with granulation tissue. Immunoreactive trypsinogen level was normal.

There is a very low incidence of cystic fibrosis in our local population and the parents in this case did not consent to further cystic fibrosis genetic workup.

Ileostomy started functioning. Feeds were initiated and gradually increased to full feeds by 7 days of life. The baby also had inguinal hernia and was subsequently operated on. She

started gaining weight steadily and was discharged home. Ileostomy closure was performed at the 5-month follow-up. Her condition is good and at 8 months, she is developmentally appropriate based on the Developmental assessment scales for Indian infants [2].

DISCUSSION

The widespread use of immunoprophylaxis for red cell isoimmunization has reduced the occurrence of immune hydrops. Consequently, non-immune hydrops fetalis accounts for most cases. Meconium peritonitis has been reported as one of the etiologies of non-immune hydrops. Increasing number of fetuses with meconium peritonitis are being prenatally diagnosed by ultrasound. However, very few of them present with hydrops and only approximately 25 cases have been reported previously [3-7].

Meconium is a sterile chemical peritonitis resulting from small bowel perforation *in utero*. The intense inflammatory reaction leads to the formation of a dense, adherent membrane that effectively seals off the intestine at the site of perforation. However, if the perforation is not completely sealed, a thick-walled cystic cavity forms, and meconium will continue to enter this cystic space. Any cause of small bowel ischemic lesion or associated mechanical obstruction such as intestinal atresia, idiopathic bowel perforation, volvulus, intussusception, congenital bands, and meconium plug syndrome, as in cystic fibrosis, may result in meconium peritonitis. In the case series by Tsai et al. [3], 1 out of 10 babies with meconium peritonitis had associated intussusception anomaly. Though meconium ileus, secondary to cystic fibrosis, accounts for 25–40% of meconium peritonitis cases according to the literature, none of the 20 fetuses in a case series of *in utero* meconium peritonitis in an Asian population had cystic fibrosis [4,8]. Our case also did not have any associated intestinal anomaly and was subsequently thriving well. Immunoreactive trypsinogen screening during the neonatal period was also negative.

According to ultrasound findings *in utero*, prenatally diagnosed meconium peritonitis is classified into three types: 1 (massive meconium ascites), 2 (giant pseudocyst), and 3 (calcification and/or small pseudocyst) [4]. In previous reports of meconium peritonitis presenting as hydrops, all cases were of type 2 (giant cyst) [5]. The likely cause of hydrops in type 2 meconium peritonitis is that the large giant cyst compromises venous return by obstructing the inferior vena cava, thereby increasing umbilical venous pressure [6]. A similar mechanism may explain hydrops in our case.

Ascites are usually the first ultrasound abnormality noted in prenatally diagnosed meconium peritonitis cases and some of the type 2 varieties progress to hydrops in later gestation [3]. In our case, isolated ascites were initially present and eventually progressed to hydrops by 31 weeks. Among the previous case reports, 4 fetuses with hydropic meconium peritonitis were suspected prenatally, whereas in another four, diagnosis was only made after birth [3-6]. All these babies had intra-abdominal calcification after birth similar to our case. We also did not suspect meconium peritonitis prenatally and diagnosis was made postnatally.

In the study by Wang et al. [9], 4 out of 14 cases with meconium peritonitis *in utero* were managed conservatively and did not require postnatal surgery. Mean gestation age at diagnosis in these 4 cases was 23 weeks. Thus, early detection of meconium peritonitis correlated with a low rate of postnatal surgery and resulted in favorable neonatal outcome.

They hypothesized that the perforated intestine can heal spontaneously *in utero* if the prenatal period is long enough [9]. Our baby had abnormal ultrasound findings at 25 weeks and was delivered prematurely at 32 weeks. Although she required postnatal surgery, she had a favorable outcome similar to that in the case series.

Thus, if the fetus already has isolated ascites with internal echoes and progresses to hydrops, meconium peritonitis needs to be considered as it is treatable and associated with good outcomes.

REFERENCES

1. Steurer MA, Peyvandi S, Baer RJ, MacKenzie T, Li BC, Norton ME, et al. Epidemiology of live born infants with nonimmune hydrops fetalis-insights from a population-based dataset. *J Pediatr* 2017;187:182-8.e3.
[PUBMED](#) | [CROSSREF](#)
2. Patni B. Developmental assessment scales for Indian infants (DASII). *Ind J Pract Pediatr* 2012;14:409-12.
3. Tsai MH, Chu SM, Lien R, Huan HR, Luo CC. Clinical manifestations in infants with symptomatic meconium peritonitis. *Pediatr Neonatol* 2009;50:59-64.
[PUBMED](#) | [CROSSREF](#)
4. Kamata S, Nose K, Ishikawa S, Usui N, Sawai T, Kitayama Y, et al. Meconium peritonitis *in utero*. *Pediatr Surg Int* 2000;16:377-9.
[PUBMED](#) | [CROSSREF](#)
5. Dillard JP, Edwards DK, Leopold GR. Meconium peritonitis masquerading as fetal hydrops. *J Ultrasound Med* 1987;6:49-51.
[PUBMED](#) | [CROSSREF](#)
6. Mayock DE, Hickok DE, Guthrie RD. Cystic meconium peritonitis associated with hydrops fetalis. *Am J Obstet Gynecol* 1982;142(6 Pt 1):704-5.
[PUBMED](#) | [CROSSREF](#)
7. Fukushima K, Morokuma S, Fujita Y, Tsukimori K, Satoh S, Ochiai M, et al. Short-term and long-term outcomes of 214 cases of non-immune hydrops fetalis. *Early Hum Dev* 2011;87:571-5.
[PUBMED](#) | [CROSSREF](#)
8. Reynolds E, Douglass B, Bleacher J. Meconium peritonitis. *J Perinatol* 2000;20:193-5.
[PUBMED](#) | [CROSSREF](#)
9. Wang CN, Chang SD, Chao AS, Wang TH, Tseng LH, Chang YL. Meconium peritonitis *in utero*---the value of prenatal diagnosis in determining neonatal outcome. *Taiwan J Obstet Gynecol* 2008;47:391-6.
[PUBMED](#) | [CROSSREF](#)