

## **Erratum**



## Erratum: Correction of Figure 1: The asthma and chronic obstructive pulmonary disease overlap syndrome in tertiary care setting Thailand

## Theerasuk Kawamatawong,<sup>1,2</sup> Sanruethai Charoenniwassakul,<sup>1</sup> and Ticha Rerkpattanapipat<sup>1,3</sup>

<sup>1</sup>Department of Medicine, Faculty of Medicine, Ramathibodi Hospital, Mahidol University Bangkok 10400, Thailand

<sup>2</sup>Division of Pulmonary and Critical Care Medicine, Department of Medicine, Faculty of Medicine, Ramathibodi Hospital, Mahidol University Bangkok 10400, Thailand

<sup>3</sup>Division of Allergy Immunology and Rheumatology, Department of Medicine, Faculty of Medicine, Ramathibodi Hospital, Mahidol University Bangkok 10400, Thailand

► This corrects the article "The asthma and chronic obstructive pulmonary disease overlap syndrome in tertiary care setting Thailand" in volume 7 on page 227.



Copyright © 2018. Asia Pacific Association of Allergy, Asthma and Clinical Immunology. This is an Open Access article distributed under the terms of the Creative Commons Attribution Non-Commercial License (https://creativecommons.org/licenses/by-nc/4.0/) which permits unrestricted non-commercial use, distribution, and reproduction in any medium, provided the original work is properly cited.

https://doi.org/10.5415/apallergy.2017.7.4.227

Asia Pac Allergy 2017;7:227-233

In this paper, Figure 1 was misprinted unintentionally. The corrected Figure 1 should be as follows:

## Corrected Figure 1

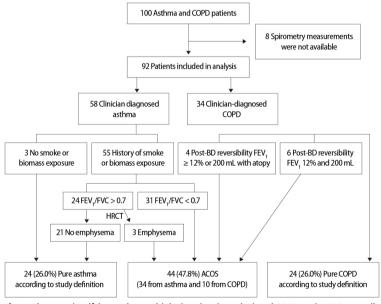

**Fig. 1.** Diagram classifying patients with isolated asthma, isolated COPD and ACOS according to study definition. COPD, chronic obstructive pulmonary disease; ACOS, asthma and COPD overlap syndrome; BD, bronchodilator; FEV<sub>1</sub>, forced expiratory volume in 1 second; FVC, forced vital capacity; HRCT, high resolution computed tomography.