Impact of neoadjuvant chemotherapy on thrombus viability in patients with Wilms tumour and caval extension: systematic review with meta-analysis

T. D. Boam^{1*}, M. Gabriel ², R. Shukla³ and P. D. Losty^{4*}

¹Department of Paediatric Surgery, Chelsea and Westminster Hospital, London, UK

²Department of Paediatric Surgery, Norfolk and Norwich Hospital, Norwich, UK

³Department of Pathology, Alder Hey Children's Hospital, Liverpool, UK

⁴Alder Hey Children's Hospital NHS Foundation Trust, School of Health and Life Science, University of Liverpool, UK

*Correspondence to: (T.D.B.) Department of Paediatric Surgery, Chelsea and Westminster Hospital, London, L12 2 AP, UK (e-mail: Tristanboam@doctors.org.uk); (P.D.L.) Alder Hey Children's Hospital NHS Foundation Trust, School of Health and Life Science, University of Liverpool, UK (e-mail: paul.losty@liverpool.ac.uk)

Abstract

Background: Inferior vena cava (IVC) tumour thrombus in children with Wilms tumour is typically managed with neoadjuvant chemotherapy with the intention of achieving thrombus regression in order to minimize the risks associated with complex vascular surgery.

Methods: A systematic review of Medline and Embase databases was undertaken to identify all eligible studies with reference to thrombus viability in Wilms tumour index cases with caval/cardiac extension. A meta-analysis of proportions was utilized for pooled thrombus viability data across studies. Logistic regression was used to analyse the relationship between thrombus viability and duration of chemotherapy.

Results: Thirty-five eligible observational studies and case reports met inclusion criteria describing a total of 236 patients with thrombus viability data. The pooled proportion of patients with viable tumour thrombus after neoadjuvant chemotherapy was 0.53 (0.43–0.63). Logistic regression analysis of 54 patients receiving either a standard (4–6 weeks) or extended (more than 6 weeks) course of neoadjuvant chemotherapy resulted in an odds ratio of 3.14 (95 per cent c.i. 0.97 to 10.16), P = 0.056, with extended course therapy trending towards viable tumour thrombus.

Conclusion: Preoperative chemotherapy is successful in achieving non-viability of caval and cardiac thrombi in around 50 per cent of children, without added benefit from extended cycles of neoadjuvant chemotherapy. Risks *versus* benefits of extirpative vascular surgery must be considered, therefore, for these high-risk patients.

Introduction

Intravascular thrombus extension is a recognized hallmark of Wilms tumour, with extension into the inferior vena cava (IVC) in 4-10 per cent of cases¹ and intracardiac lesions observed in 1-3 per cent of cases²⁻⁴. The thrombus in most cases is neoplastic, containing malignant cells disseminated from primary tumour growth. The Daum staging system classifies disease based on its level above or below the hepatic veins, intimal vessel involvement and whether there is right atrial or ventricular tumour extension, to aid surgeons in planning successful resection^{3,5}. Patients with supradiaphragmatic extension often require cardiopulmonary bypass (CPB) or deep hypothermic circulatory arrest to extract thrombi^{1,3,4,6}. For others, proximal and distal IVC occlusion alone may be sufficient^{1,7-9}. Both the National Wilms Tumour Study (NWTS) Group and The International Society of Paediatric Oncology (SIOP) protocols advocate preoperative chemotherapy to reduce perioperative complications and induce thrombus regression prior to radical nephrectomy to obviate the need for direct caval surgery or CPB^{1,4,10-12}.

Thrombectomy is undertaken for oncological control to achieve a complete resection, but may be required urgently to prevent complications from its haemodynamic effects, including tumour embolus and hepatic and cardiac failure^{13–16}.

Mobile tumour thrombi are cleared by cavotomy and thrombectomy, but when thrombus is densely adherent to the vein wall, intimal dissection may be needed for total 'piecemeal' extraction^{8,17,18}. This risks caval narrowing and secondary thrombotic occlusion^{1,6,17}. Where thrombectomy is not feasible or the IVC is totally occluded by thrombus, partial or full cavectomy may be tolerated due to collateral venous flow^{3,4,19–21}. Caval repair can be undertaken by direct suturing or with bovine or autologous pericardial patches or synthetic grafts as necessary^{4,15,20}. Cavectomy carries significant added risk to the patient, relating to the increased complexity of the operation; potential inadequate collaterals with venous pooling in lower extremities, refractory ascites and direct hazards to the contralateral kidney¹⁷. Some, but not all, patients require caval reconstruction, depending on their haemodynamic response when the IVC is clamped at

Received: January 06, 2021. Accepted: February 19, 2021

[©] The Author(s) 2021. Published by Oxford University Press on behalf of BJS Society Ltd.

This is an Open Access article distributed under the terms of the Creative Commons Attribution License (http://creativecommons.org/licenses/by/4.0/), which permits unrestricted reuse, distribution, and reproduction in any medium, provided the original work is properly cited.

the suprahepatic level, reflecting the adequacy of the collateral circulation¹⁷. When the left kidney is left *in situ*, rich collaterals may develop from the gonadal, adrenal, ascending phrenic and lumbar veins as well as the azygos system^{19,22}. Where the right kidney is left behind, a renoportal shunt may be required. Massive haemorrhage and death are well recognized, and likely under-reported, complications of caval and cardiac surgery^{4,9,20}.

Wilms tumour patients with caval or cardiac extension (CCE) have comparable survival outcomes to those without vascular invasion and, although results of the third and fourth National Wilms Tumour Study (NWTS) showed the incidence of overall surgical complications to be decreasing, children with CCE are still categorized as a high-risk group^{1,23–25}. It remains controversial whether removal of tumour thrombus is necessary in those patients where doing so would pose a significant risk to life. Preoperative chemotherapy and adjuvant postoperative radiotherapy may conceivably be sufficient to achieve oncological control of malignant thrombus.

This study therefore investigated the effect of neoadjuvant chemotherapy on thrombus viability, in order to determine if complete thrombectomy is essential to achieve macro- and microscopically clear resection margins.

Methods

Systematic review

A systematic review was undertaken in accordance with the Preferred Reporting Items for Systematic reviews and Meta-Analysis (PRISMA) guidelines²⁶. Medline and Embase (Ovid[®]) databases were searched using the terms: Wilms, nephroblastoma, caval, vena cava, IVC, thrombus, intra-atrial, intracaval, intracardiac, intravascular, vascular, atrial, and atrium. Limits were set at human subjects, English language publications, patient ages 0-18 years and studies from 1990 onwards. Searches were undertaken in April and May 2020. Title and/or abstract screening was undertaken independently by two study authors to identify original case reports, observational series and randomized trials including Wilms tumour with intravascular extension. Full texts were then retrieved and searched by a single author for references to paediatric Wilms tumour with intravascular extension beyond the renal vein, which received neoadjuvant chemotherapy, then nephrectomy and thrombectomy with subsequent full histological analysis of thrombus. Patients who did not receive neoadjuvant chemotherapy or who did not require thrombectomy were excluded. Eligible conference abstracts were also included. Where information about chemotherapy or thrombus histology was incomplete, authors of these studies were contacted directly by email. Tumour thrombi were classified as 'viable' if any active tumour cells were reported on histology examination. Reports of complete necrosis of the thrombus with no active tumour cells were classified as 'non-viable'. Consensus agreement between all three study authors was used where data reporting was unclear. The most recent study was selected where there were multiple reports from the same institution. Reference lists of all included studies were manually searched

Statistical analysis

StatsDirect software (StatsDirect Ltd Liverpool, UK) was used. A meta-analysis of proportions analysed pooled thrombus viability data across studies and a random effects model was applied. Logistic regression was used to analyse the relationship between thrombus viability and duration of chemotherapy, using data from individual patients where complete and amenable to comparison. Patients were then categorized by the duration of neoadjuvant chemotherapy as: short course, less than 4 weeks; standard course, 4–6 weeks; or extended course, more than 6 weeks²⁷. Where the duration of neoadjuvant chemotherapy was reported in terms of cycles, courses, doses or protocols, standardized Wilms tumour regimens for the same agents were used to convert these terms to weeks, for adequate comparisons to be made.

Results

Systematic review

The initial search strategy yielded 734 studies after removal of duplicates (Fig. 1). After title and abstract screening, 177 articles were retrieved, 36 of which were conference abstracts with 13 studies identified through manual bibliography searching. Sixty-seven authors were also directly contacted with 30 further responses. Twelve articles were unavailable. This resulted in the identification of a total of 35 eligible studies, including five conference abstracts that met the final inclusion criteria. Of these, 20 studies required direct correspondence with study authors to verify and update information (*Table 1*). All included studies on the theme topic were observational, the majority were case reports or small case series, with only four study series involving more than 20 patients. There were no prospective trials comparing interventions for CCE in Wilms tumour.

Thrombus viability data were available for a total of 236 patients with CCE. All patients received preoperative chemotherapy, mostly in line with SIOP and NWTS regimens involving actinomycin D and vincristine with or without doxorubicin.

Eight studies with a total of 86 patients described alternative agents and in two studies preoperative radiotherapy was administered to a total of six patients. In two studies it was not possible to separate histology results fully where the thrombus had regressed to the renal vein, and therefore did not require extensive caval thrombectomy^{35,42}. One study report included two patients with non-Wilms histology¹⁵, and another publication described the use of transarterial chemoembolization on the primary tumour, in addition to systemic neoadjuvant chemotherapy³⁷. These studies were excluded from the sensitivity analysis.

Meta-analysis

After qualitative synthesis, it was deemed that the studies were similar enough ($l^2 = 46$ per cent, moderate heterogeneity) with regards to the outcome of thrombus viability to pool patient data in a meta-analysis. The pooled proportion of patients with viable tumour thrombus after neoadjuvant chemotherapy was 0.53 (0.43–0.63) (Fig. 2). A sensitivity analysis, which excluded the five studies that included patients that had neoadjuvant radiotherapy, renal vein thrombi and non-Wilms tumours, yielded similar results to the original analysis, with a proportion of viable tumour thrombus of 0.49 (0.36–0.61) (Fig. S1). In the absence of moderate-sized studies, funnel plots indicated significant heterogeneity and asymmetry, suggesting risk of bias (Fig. S2).

A total of 54 patients from 21 studies were included in the logistic regression, having had either standard or extended courses of chemotherapy. Short-course neoadjuvant chemotherapy was described in only two patients, both of whom had viable tumour thrombus, so these were therefore excluded. In total, 36 patients received a standard chemotherapy course. Of these, 12 had viable tumour thrombus. The remaining 18 patients received an

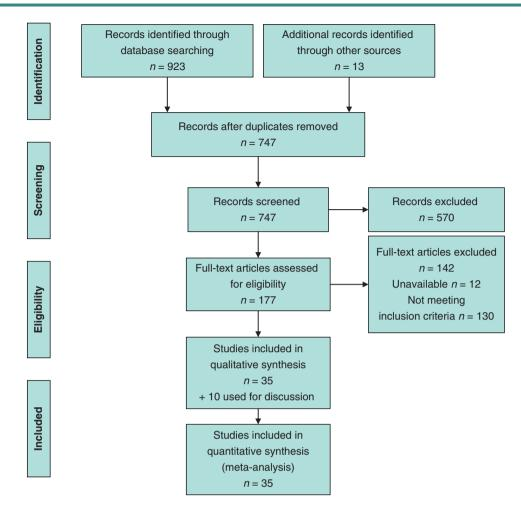

Fig. 1 PRISMA flow diagram

extended course of chemotherapy with 11 cases having viable tumour thrombus. Logistic regression resulted in an odds ratio of 3.14 (95 per cent c.i. 0.97 to 10.16), P = 0.056, trending towards extended courses of chemotherapy having viable tumour thrombus (*Table 2*).

Discussion

This study has provided a comprehensive systematic review of thrombus viability after chemotherapy for Wilms tumour using PRISMA methodology. Limitations are acknowledged, reflecting the available literature on this topic. It is highly likely that that the positive outcomes reported by some authors are indicative of publication bias. There are no prospective studies or RCTs specifically focused on surgical or other interventions in management of CCE in Wilms tumour.

The present systematic review did not include a formal assessment of study quality, as there are few validated tools available for the evaluation of case series and case reports and the outcome of interest was specific and not related to overall quality of a study. In addition, a significant number of results were obtained by directly contacting study authors, allowing for an in-depth appraisal of the available literature on this rare condition.

Several common themes were identified related to reporting Wilms tumour with CCE. In several series, the focus was on the thrombus, with the management and outcomes of several types of tumour being described, making it difficult to extrapolate wholly accurate data. Neoadjuvant chemotherapy protocols were often specified but lacked details that might have indicated deviation from regulatory practice. Interpretation of these studies was therefore reliant on direct author contact and comparisons with the standardized regimens. Most studies did not accurately detail radiological or macroscopic tumour response to chemotherapy prior to surgery. It was also not possible to define fully how neoadjuvant radiotherapy influenced thrombus viability or to separate these patients from the series where they were reported, which made exclusion of these studies from the sensitivity analysis necessary. Resection margins were not often discussed, and it remains unclear whether incomplete thrombectomy increases the risk of disease relapse^{1,2,14,15,24,43,51}. Adjuvant radiotherapy was usually given in these situations as mandated by tumour-staging protocols, but postoperative chemotherapy, relapse and mortality outcomes were often generalized, and it was difficult to define fully relationships between these and thrombus response and viability. Future studies would benefit from a standardized reporting structure for Wilms tumour patients harbouring CCE, to address these issues and allow greater clarity and comparability of outcomes. This should include a standard system for macroscopic/radiological thrombus response reporting using an existing staging system such as those described by Daum or Hinman^{5,17}.

Meta-analysis was considered appropriate as there was sufficient similarity between the included studies with a binary

es
:=
σ
E
ŝ
_
്ന്
ч
ъ
0
S
=
5
24
άJ
õ
Ц
Ч
~
Ð
Ъ.
ന

ButyTakeNumber of personanceData of the personanceData	Table 1 Details of all studies						
	Study	Date	Number of patients receiv- ing preoperative chemotherapy	Number with viable tumour thrombus on resection	Duration of chemotherapy (weeks)	Chemotherapy regimen	Notes
	Elayadi et al. ²⁵	2020	31	20	6-12	VCR/ActD/doxorubicin	
2019 2 Not specified Not specified Not specified 2019 1 0 6 VCR/AcD 2013 11 0 6 VCR/AcD 2013 11 0 4-7 downbicin 2014 10 9 5 (median) VCR/AcD /downubicin 2015 20 13 Not specified Not specified 2014 1 1 6 VCR/AcD /downubicin 2014 1 1 0 VCR/ACD /downubicin 2014 1 1 0 VCR/ACD /downubicin 2014 1 <th>Viswanathan et al.¹³</th> <th>2019</th> <th>7</th> <th>1</th> <th></th> <th>VCR/ActD</th> <th></th>	Viswanathan et al. ¹³	2019	7	1		VCR/ActD	
2019 1 0 6 VCR/Act/D CCR/Act/D/dozorubicin 6 VCR/Act/D CCR/Act/D/dozorubicin 6 VCR/Act/D CCR/Act/D/dozorubicin 6 VCR/Act/D CCR/Act/D/dozorubicin 6 2018 11 0 6 VCR/Act/D/dozorubicin advanubicin 2018 VCR/Act/D/dozorubicin advanubicin 2018 VCR/Act/D/dozorubicin advanubicin 2019 VCR/Act/D/dozorubicin advanubicin 2014 VCR/Act/D/dozorubicin advanubicin 2014 VCR/Act/D/dozorubicin advanubicin 2014 VCR/Act/D/dozorubicin advanubicin 2014 VCR/Act/D/dozorubicin advanubicin 2014 VCR/Act/D/dozorubicin advanubicin 2014 VCR/Act/D/dozorubicin advanubicin 2014 VCR/Act/D/dozorubicin 2014 VCR/Act/D/dozorubicin 20	Altwaeel et al. ^{28*}	2019	7	2	Not specified	Not specified	
2019 1 0 6 Instant-frame/carboptatin/ferbostate avanshi ^{11,1} 2018 1 0 6 VCS/AccD/Joscorubicin 2018 11 0 6 VCS/AccD/Joscorubicin 0 2018 11 9 5 (median) VCS/AccD/Joscorubicin 0 2018 11 9 5 (median) VCS/AccD/Joscorubicin 0 2017 10 8 7 (median) VCS/AccD/Joscorubicin 0 2016 20 13 Not specified NCS/AccD/Joscorubicin 2016 20 13 Not specified NCS/AccD/Joscorubicin 2011 2014 1 0 5 Not specified 2013 1 0 7 NCS/AccD/Joscorubicin 2014 3 0 NCS/AccD/Joscorubicin 2014 1 0 NCS/AccD/Joscorubicin 2014 1 0 NCS/AccD/Joscorubicin 2014 1 0 NCS/AccD/Joscorubicin <t< th=""><th>Imle et al</th><th>2019</th><th>-</th><th>0</th><th>4</th><th>VCK/ActD</th><th></th></t<>	Imle et al	2019	-	0	4	VCK/ActD	
wanshi ^{1,1} 2018 1 0 6 VCKActD/doxorubicin (XCActD/doxorubicin about doxorubicin 2018 1 0 6 VCKActD/doxorubicin doxorubicin doxorubicin 2018 11 9 5 (median) VCKActD/doxorubicin doxorubicin 2018 11 9 5 (median) VCKActD/doxorubicin doxorubicin 2014 10 8 7 (median) VCKActD/doxorubicin doxorubicin 2014 1 6 VCKActD/doxorubicin 2014 1 0 9 5 (median) 2014 1 0 9 14.0 VCKActD/doxorubicin 2014 1 0 9 15 VCKActD/doxorubicin 2014 1 0 9 17.6° VCKActD/doxorubicin 2014 1 0 9 17.6° VCKActD/doxorubicin 2014 1 0 9 17.6° VCKActD/doxorubicin 2013 201 1 0 17.6° VCKActD/doxorubicin 2014 1 <	Tekin et al.	2019	Ļ	0	9	Ifosfamide/carboplatin/etoposide	
varabilit ¹⁰ 2018 1 0 6 VCRVActD/AccrUbicin 2018 7 0 4-7 Caracubicin 2018 11 9 5 (median) VCRVActD/doxorubicin 2018 11 9 5 (median) VCRVActD/doxorubicin 2013 10 8 7 (median) VCRVActD/doxorubicin 2014 1 6 VCRVActD/doxorubicin doxorubicin 2014 1 6 VCRVActD/doxorubicin doxorubicin 2014 1 6 VCRVActD/doxorubicin doxorubicin 2014 1 0 6+16 VCRVActD/doxorubicin 2014 1 0 7 doxorubicin 2014 1 0 7 doxorubicin 2013 1 1 6 VCRVActD/doxorubicin 2014 1 0 0 4+9 VCRVActD/doxorubicin 2013 1 1 1 0 VCRVActD/doxorubicin 2011	John et al. ^{30*}	2018	←	0	9	VCR/ActD/doxorubicin	
$ \begin{array}{llllllllllllllllllllllllllllllllllll$	Sekhon and Suryavanshi ^{31*}	2018	-	0	9	VCR/ActD	
$ \begin{array}{llllllllllllllllllllllllllllllllllll$	Tan et al. ^{32*}	2018	2	0	Not specified	VCR/ActD/doxorubicin	
$ \begin{array}{lcccccccccccccccccccccccccccccccccccc$	Dong et al. ^{33*} †	2018	7	0	4–7	Ifosfamide/etoposide/VCR/ActD/	
Eadl 2015 10 8 7 (median) Vext. ActD/downbine 2016 20 13 Not specified Not specified Not specified 2015 1 1 6 4 Not specified Not specified 2015 1 1 6 4 Not specified Not specified 2014 1 6 4 0 9+TACE Incg not specified 2014 1 6 44 0 9+TACE Incg not specified 2013 1 0 9+TACE Inconside/priarubicin indoside/priarubicin 2014 1 0 9+TACE Inconside/priarubicin indoside/priarubicin 2013 1 1 0 9+TACE Inconside/priarubicin 2013 1 1 0 0 10 Inconside/priarubicin 2011 2 0 4+6 VCR/ActD/downubicin Inconside/priarubicin 2001 2001 1 0 0	Cov et al 4*	2018	1	σ	(neihen) Z	uoxoruoiciri V/CP/ActD/doxoonihicin	
2016 20 4 National Science National Science National Science National Science 2016 20 13 Not specified 3 drug not specified 3 drug not specified 2014 1 0 9 + TACE VCRActD/cyclophosphamide 2014 1 0 9 + TACE VCRActD/cyclophosphamide 2014 1 0 9 + TACE VCRActD/cyclophosphamide 2013 1 0 9 + TACE VCRActD/cyclophosphamide 2014 3 0 9 + TACE VCRActD/cyclophosphamide 2013 1 1 6 VCRActD/cyclophosphamide 2014 3 1 0 9 + TACE VCRActD/cyclophosphamide 2013 201 1 1 0 VCRActD/coxorubicin 2011 21 0 4 - 6 VCRActD/coxorubicin 2011 21 0 VCRActD/coxorubicin VCRActD/coxorubicin 2005 1 0 VCRActD/coxorubicin VCRActD/coxorubicin <	01 Dish at al 12	2010		n o	7 (median)		
	Solomon et al ^{34*+}	2016	ο	0 7	/ (IIIEulall) Not enerified	V Civ/ Ac (Li/ u0 A01 u01c111 Not snerified	
************************************	Bhagat et al. ³⁵ +	2016	00	÷ ۲	Not specified	3 drug not specified	Includes 2 natients with renal vein thrombi
** 2015 1 1 6 16 VCR/ActD/cyclophosphamide orbett et al. ³⁶⁺ 2014 1 0 9+TACE VCR/ActD/cyclophosphamide 2014 1 0 9+TACE VCR/ActD/cyclophosphamide 2014 1 0 9+TACE VCR/ActD/doscrubicin 2014 3 0 4-9 VCR/ActD/doscrubicin 2013 2014 10 5 Not specified VCR/ActD/doscrubicin at al. ⁴⁰ 2013 31 24 4/+/-6 VCR/ActD/doscrubicin et al. ⁴¹ 2005 29 6 10 VCR/ActD/doscrubicin et al. ⁴² 2005 11 8 1-29 (10 mean) VCR/ActD/doscrubicin . ⁴¹ 2005 11 8 1-29 (10 mean) VCR/ActD/doscrubicin . ⁴¹ 2003 11 10 VCR/ActD/doscrubicin 1 . ⁴¹ 2001 11 10 VCR/ActD/doscrubicin 1 . ⁴¹ 2003 11 10 VCR/ActD/doscrubicin 1 . ⁴⁵ 2001		0101	2)		and more pressing	after chemotherapy
orbett et al. ³⁶⁺ 2014 6 4 6-16 VCR/ActD +/- doxonibicin lestanide/carboplatin/ etopside/pirarubicin/ vindesine 2014 1 0 9+1 ACE' is failuate/carboplatin/ etopside/pirarubicin/ vindesine VCR/ActD +/- doxonibicin etopside/pirarubicin/ vindesine 2014 10 5 Not specified Not specified 2013 10 5 Not specified Not specified 2013 201 2 6,10 VCR/ActD/doxonbicin 2013 2 6,10 VCR/ActD/doxonbicin 21 2010 31 2,4 VCR/ActD/doxonbicin 21 2010 31 2,4 VCR/ActD/doxonbicin 21 2010 31 2,4 VCR/ActD/doxonbicin 21 2005 11 8 1-29(10 mean) VCR/ActD/doxonbicin 21.4 2005 11 8 1-29(10 mean) VCR/ActD/doxonbicin 22 2005 11 8 1-29(10 mean) VCR/ActD/doxonbicin 22 2005 1 1-29(10 mean)	Genc et al. ^{16*}	2015	1	1	9	VCR/ActD/cyclophosphamide	
$ \begin{array}{llllllllllllllllllllllllllllllllllll$	Fawkner-Corbett et al. ^{36*}	2014	9	4	6-16	VCR/ActD +/- doxorubicin	
$ \begin{array}{llllllllllllllllllllllllllllllllllll$	Li et al. ^{37*} †	2014	1	0	$9 + TACE^*$	Ifosfamide/carboplatin/	Also received transarterial chemoembolization
						etoposide/pirarubicin/	
al. ³ 2014 10 5 Not specified Not specified al. ³ 2013 1 1 8 VCR/ActD/doxorubicin et al. ⁴⁰ 2011 2 6 4-6 VCR/ActD/doxorubicin et al. ⁴⁰ 2011 2 6 4-6 VCR/ActD/doxorubicin et al. ⁴⁰ 2010 31 24 6 4-6 VCR/ActD/doxorubicin et al. ⁴² 2005 11 2 4 4,4-6 VCR/ActD/doxorubicin t al. ⁴² 2006 11 2 4 4,4-6 VCR/ActD/doxorubicin t al. ⁴² 2005 11 8 1-29 (10 mean) VCR/ActD/doxorubicin t al. ⁴² 2005 11 8 1-29 (10 mean) VCR/ActD/doxorubicin t al. ⁴³ 2003 1 0 6 VCR/ActD/doxorubicin t al. ⁴⁴ 2001 1 10 VCR/ActD/doxorubicin 1. ⁴⁴ 2001 1 10 VCR/ActD/doxorubicin 1. ⁴⁴ 2001 1 1 10 VCR/ActD/doxorubicin <t< th=""><th>I aa at al ³⁸⁺</th><th>2014</th><th>¢</th><th>C</th><th>4-0</th><th>VIII.uesiiie V/CR/ActD/dovoriihicin</th><th></th></t<>	I aa at al ³⁸⁺	2014	¢	C	4-0	VIII.uesiiie V/CR/ActD/dovoriihicin	
2013118 V_{CR} ActD/doxorubicin2013964-6 V_{CR} ActD/doxorubicin2011226,10 V_{CR} ActD/doxorubicin201124 $(+/-6)$ V_{CR} ActD/doxorubicin20123124 $4(+/-6)$ V_{CR} ActD/doxorubicin200796 $4-6$ V_{CR} ActD/doxorubicin2006118 $1-29(10 \text{ mean})$ V_{CR} ActD/doxorubicin2005204 V_{CR} ActD/doxorubicin2001118 $1-29(10 \text{ mean})$ V_{CR} ActD/doxorubicin20031104 V_{CR} ActD/doxorubicin20011110 V_{CR} ActD/doxorubicin2001110 V_{CR} ActD/doxorubicin200111 V_{CR} ActD/doxorubicin200111 V_{CR} ActD/doxorubicin200111 V_{CR} ActD/doxorubicin200111 V_{CR} ActD/doxorubicin200110 V_{CR} ActD/doxorubicin200110 V_{CR} ActD/doxorubicin200110 V_{CR} ActD/doxorubicin200110 V_{CR} ActD/doxorubicin200110 V_{CR} ActD/doxorubicin200110 V_{CR} ActD/doxorubicin200310 V_{CR} ActD/doxorubicin200310 V_{CR} ActD/doxorubicin200410 $V_{$	I oh et al 17	2011	0 0	o ư	Not snerified	Not snerified	
$ \begin{array}{cccccccccccccccccccccccccccccccccccc$	Parelkar et al. ³⁹	2013	o ←) ←	8	VCR/ActD/doxorubicin	
$ \begin{array}{llllllllllllllllllllllllllllllllllll$	Bader et al. ⁸	2013	6	9	46	VCR/ActD/doxorubicin	
$ \begin{array}{lcccccccccccccccccccccccccccccccccccc$	Khozeimeh <i>e</i> t al. ⁴⁰	2011	2	2	6, 10	VCR/ActD/doxorubicin	
20079 6 $4-6$ $VCR/ActD$ 20061181-29 (10 mean) $VCR/ActD/doxorubicin$ 2005204 $VCR/ActD/doxorubicin$ 2003106 $VCR/ActD/doxorubicin$ 20011110 $VCR/ActD/doxorubicin$ 20011110 $VCR/ActD/doxorubicin$ 20011110 $VCR/ActD/doxorubicin$ 20011110 $VCR/ActD/doxorubicin$ 20011110 $VCR/ActD/doxorubicin$ 20011110 $VCR/ActD/doxorubicin$ 200111 $VCR/ActD/doxorubicin$ 2001110 $VCR/ActD/doxorubicin$ 2001110 $VCR/ActD/doxorubicin$ 20011012 $VCR/ActD/doxorubicin$ 20011010 $VCR/ActD/doxorubicin$ 2003101 $VCR/ActD/doxorubicin$ 20031001200310020031002003100200310020031002003100200410020051002005100200510020051002005100200510 <th>Hadley et al.⁴¹</th> <th>2010</th> <th>31</th> <th>24</th> <th>4 (+/- 6</th> <th>VCR/ActD (+/- epirubicin)</th> <th></th>	Hadley et al. ⁴¹	2010	31	24	4 (+/- 6	VCR/ActD (+/- epirubicin)	
2007 9 6 4-6 VCR/ActD 2006 11 8 1-29 (10 mean) VCR/ActD/doxorubicin 2005 2 0 4 VCR/ActD/doxorubicin 2003 1 0 6 VCR/ActD/doxorubicin 2001 1 1 10 VCR/ActD/doxorubicin 2001 1 1 10 VCR/ActD/doxorubicin 2001 1 1 NCR/ActD/doxorubicin 2001 1 1 10 VCR/ActD/doxorubicin 2000 1 1 0 VCR/ActD/doxorubicin 2000 1 1 0 VCR/ActD/doxorubicin 2000 1 1 0 VCR/ActD/doxorubicin	:				Epirubicin)		
2006 11 8 1–29 (10 mean) VCR/ActD/doxorubicin 2005 2 0 4 VCR/ActD 2003 1 0 6 VCR/ActD/doxorubicin 2001 1 1 10 VCR/ActD/doxorubicin 2001 1 1 Not specified VCR/ActD/doxorubicin 2001 1 1 Not specified VCR/ActD/doxorubicin 2001 42 22 8 (median) VCR/ActD/doxorubicin 2001 1 1 Not specified VCR/ActD/doxorubicin 2001 1 1 10 VCR/ActD/doxorubicin 2001 1 1 Not specified VCR/ActD/doxorubicin 2000 1 1 10 VCR/ActD/doxorubicin 2000 1 1 1 VCR/ActD/doxorubicin 2000 1 0 1 VCR/ActD/doxorubicin 2000 1 1 VCR/ActD/doxorubicin VCR/ActD/doxorubicin 2000 1	Cristofani et al. ⁴²	2007	6	9	4–6	VCR/ActD	Includes 2 patients with renal vein thrombi
2005 2 0 4 VCR/ActD 2003 1 0 6 VCR/ActD/epirubicin 2001 1 1 0 6 VCR/ActD/doxorubicin 2001 1 1 0 6 VCR/ActD/doxorubicin 2001 1 1 Not specified VCR/ActD/doxorubicin 2001 42 22 8 (median) VCR/ActD/doxorubicin 2000 1 1 6 VCR/ActD/doxorubicin 2000 1 0 12 VCR/ActD/doxorubicin 2000 1 0 12 VCR/ActD/doxorubicin 2000 1 0 1 VCR/ActD/doxorubicin 2000 1 0 1 VCR/ActD/doxorubicin 2000 1 0 1	Murthi et al. ¹⁵	2006	11	∞	1–29 (10 mean)	VCR/ActD/doxorubicin	Includes 1 primitive neuroectodermal tumour (PNET)
$ \begin{array}{cccccccccccccccccccccccccccccccccccc$	c		,	,			and 1 clear cell sarcoma
2003 1 0 6 VCR/ActD/eprubicm 2001 1 10 VCR/ActD/doxorubicin 2001 1 1 Not specified VCR/ActD/doxorubicin 2001 1 1 Not specified VCR/ActD/doxorubicin 2001 42 22 8 (median) VCR/ActD/doxorubicin 2000 1 1 6 VCR/ActD/doxorubicin 2000 1 0 12 VCR/ActD/doxorubicin 1997 1 0 6 VCR/ActD/doxorubicin 1996 1 0 6 VCR/ActD/doxorubicin 1993 3 0 6 VCR/ActD/epirubicin	Akyüz et al. ²	2005	2	0	4	VCR/ActD	
2001 1 1 10 VCKACED/doxorubicin 2001 1 1 Not specified VCR/ACED/doxorubicin 2001 42 22 8 (median) VCR/ACED/doxorubicin 2000 1 1 16 VCR/ACED/doxorubicin 2000 1 1 6 VCR/ACED/doxorubicin 2000 1 1 6 VCR/ACED/cyclophosphamide) 2000 1 1 6 VCR/ACED/doxorubicin 2000 1 0 12 VCR/ACED/doxorubicin 2000 1 0 12 VCR/ACED/doxorubicin 2000 1 0 11 VCR/ACED/doxorubicin 2000 1 0 11 VCR/ACED/doxorubicin 1997 1 0 6 VCR/ACED/epirubicin 1993 3 0 6 VCR/ACED	Szymik-Kantorowicz et al. ⁴³	2003	, 1	0,	9	VCR/ActD/epirubicin	
2001 1 1 Not spectined VCK/ACt//Act//aconduction 2001 42 22 8 (median) VCR/ActD (+/- doxonubicin +/- cyclophosphamide) 2000 1 1 6 VCR/ActD/cyclophosphamide) 2000 1 1 6 VCR/ActD/cyclophosphamide) 2000 1 1 6 VCR/ActD/cyclophosphamide 2000 1 0 12 VCR/ActD/doxorubicin 2000 1 0 12 VCR/ActD/doxorubicin 1997 1 0 11 VCR/ActD/doxorubicin 1993 3 0 6 VCR/ActD/doxorubicin	Renaud et al.	2001			10 	VCK/ActD/doxorubicin	Patient received neoadjuvant radiotherapy
2001 42 22 6 (medial)VCRACU (H- doxorublem +/- cyclophosphamide)2000116VCR/ACD/cyclophosphamide)20001012VCR/ACD/cyclophosphamide20001012VCR/ACD/doxorubicin2000116VCR/ACD/doxorubicin19971011VCR/ACD/doxorubicin1996106VCR/ACD1993306VCR/ACD	Gow et al. ⁴⁵	2001	L Ç	C	Not specified	VCR/ActD/doxorubicin	
2000 1 1 6 VCR/ActD/cyclophosphamide) 2000 1 0 12 VCR/ActD/cyclophosphamide 2000 1 0 12 VCR/ActD/cyclophosphamide 2000 1 1 6 VCR/ActD/doxorubicin 1997 1 0 11 VCR/ActD/doxorubicin 1996 1 0 6 VCR/ActD/doxorubicin 1993 3 0 6 VCR/ActD/epirubicin	Shamberger et al.	1002	47	7.7	s (median)	VCK/ActU (+/- doxorubicin +/-	s patients received neoadjuvant radiotherapy
2000 1 0 12 VCR/ActD/doxrubicin 2000 1 1 6 VCR/ActD/doxrubicin 2000 1 1 6 VCR/ActD/doxrubicin 2000 1 1 6 VCR/ActD/doxrubicin 1997 1 0 11 VCR/ActD/doxrubicin 1996 1 0 6 VCR/ActD/epirubicin 1993 3 0 6 VCR/ActD	Gionnoullio-Vorodono et al 46*		5	~	y	cyclophosphamide) \// ^ ^ + D / ~ ~ ~ ~ ~ ~ ~ ~ ~ ~ ~ ~ ~ ~ ~ ~ ~ ~	
$z = t al^{49}$ (1993) $(19$	\mathbf{I} of the otal 7			- ⊂	10	V CIV ACH/C V CIUPIUO PIIAIIIUC V/CP / Act/) Actovoribicin	
52 et al. ⁴⁹ 1997 1 0 11 VCR/ACID 52 et al. ⁴⁹ 1996 1 0 6 VCR/ACID 1993 3 0 6 VCR/ACID	Sringthi et al 47	2000	+ <) (77	VCIV ActD/dovorubicin	
1996 1 0 6 VCR/ActD/epirubicin 1993 3 0 6 VCR/ActD/epirubicin	Matloub et al. ⁴⁸	1997	⊣ ←	+ C	, E	VCR/ActD	
1993 3 0 6 VCR/ACID	Martìnez-Ibàñez et al ⁴⁹	1996	+ 			V/CR/ActD/aninihicin	Intraonerative hionsy from caval thromhus only
1	Habib et al. ⁵⁰	1993	ι m	0	9	VCR/ActD	minaperante one pol momenta an amondo amp

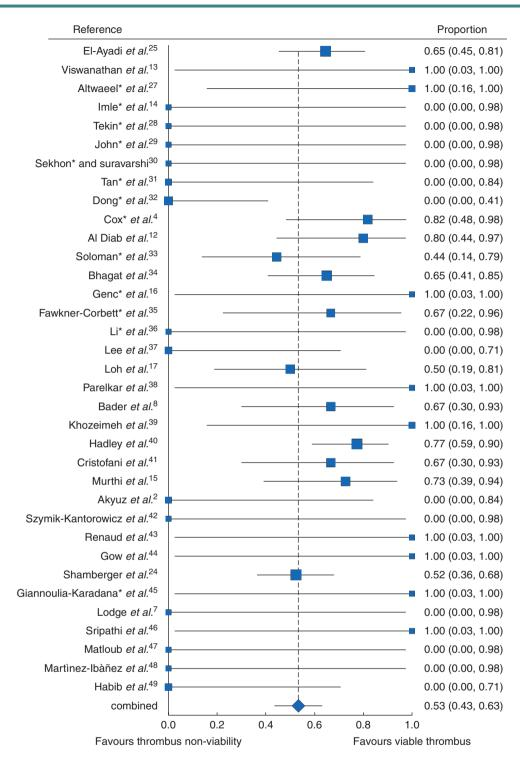

Fig. 2 Forest plot – proportion meta-analysis of thrombus viability.

*Study required additional unpublished information from authors before inclusion

Table 2 Logistic regression: standard and extended course chemotherapy as predictors of thrombus viability

Parameter	Odds ratio (95% c.i.)	Z value	P (> Z)
(intercept)	n/a	-1.960516	0.050
Duration of chemotherapy (two-level dependent variable 0 = standard, 1 = extended course)	3.14 (0.97–10.16)	1.911833	0.056

outcome of interest, whether there was tumour thrombus viability or non-viability. Despite moderate heterogeneity between the included studies, the results of the sensitivity analysis, which excluded studies that described radiotherapy, renal vein thrombi and non-Wilms histology, were similar to those of the main analysis. A previous meta-analysis found no survival benefits to extended courses of chemotherapy in Wilms patients with intravascular extension, confirmed by the present study²⁷. These longer courses of chemotherapy may reflect the lack of radiological regression of thrombus, indicating the absence of macro- or microscopic response, although a single study reported no association between macroscopic appearances and microscopic response²⁵. In the present study, no assumptions were made about the comparability of patients given standard or extended courses of chemotherapy. Of the eight studies detailing patients with extended courses, there was no explanation given for the length of treatment, and there were no obvious clinical descriptors to differentiate them from patients who were given standard courses.

The present systematic review raises several key questions and challenges that would be usefully addressed by future prospective studies. Potential areas for investigation include prediction of thrombus viability from novel imaging or biomarkers, efficacy of novel agents for thrombus regression and surgery-led trials comparing clinical outcome metrics with respect to thrombus extraction *versus* chemotherapy and adjuvant targeted radiotherapy.

This systematic review with meta-analysis has confirmed that neoadjuvant chemotherapy was effective in achieving thrombus non-viability in around 50 per cent of patients with tumour extension into the vena cava. This raises the key issue as to whether complex vascular surgery should be considered mandatory for all such patients. Although it is impossible with current imaging technology to determine whether a thrombus is biologically viable or not before surgery, if this could be determined more accurately with innovative tools then the extent of surgery might well be modified in future.

Supplementary material

Supplementary material is available at BJS Open online.

Acknowledgements

Special thanks are owed to Catrin Tudur, Statistician, University of Liverpool, UK; Surgical Residents Seo-Hwa Chung and David Fawkner-Corbett MRCS.

Disclosure. The authors declare no conflict of interests.

References

- Szavay P, Luithle T, Semler O, Graf N, Fuchs J. Surgery of cavoatrial tumor thrombus in nephroblastoma: a report of the SIOP/ GPOH study. Pediatr Blood Cancer 2004;43:40–45
- Akyüz C, Emir S, Büyükpamukçu N, Atahan L, Çağlar M, Kutluk T et al. Cavoatrial tumor extension in children with Wilms tumor: a retrospective review of 17 children in a single center. J Pediatr Hematol Oncol 2005;27:267–269
- Abdullah Y, Karpelowsky J, Davidson A, Thomas J, Brooks A, Hewitson J et al. Management of nine cases of Wilms' tumour with intracardiac extension – a single centre experience. J Pediatr Surg 2013;48:394–399
- Cox SG, Davidson A, Thomas J, Brooks A, Hewitson J, Numanoglu A et al. Surgical management and outcomes of 12 cases of Wilms tumour with intracardiac extension from a single centre. Pediatr Surg Int 2018;34:227–235
- 5. Daum R, Roth H, Zachariou Z. Tumor infiltration of the vena cava in nephroblastoma. *Eur J Pediatr Surg* 1994;**4**:16–20

- Aspiazu D, Fernandez-Pineda I, Cabello R, Ramirez G, Alvarez-Madrid A, Agustin JD. Surgical management of Wilms tumor with intravascular extension: a single-institution experience. Pediatr Hematol Oncol 2012;29:50–54
- Lodge AJ, Jaggers J, Adams D, Rice HE. Vascular control for resection of suprahepatic intracaval Wilms' tumor: technical considerations. J Pediatr Surg 2000;35:1836–1837
- Bader MI, Abdelaal K, Rogers T, Arul SG. A surgical approach to Wilms' tumour with retrohepatic vena caval extension. *Pediatr* Surg Int 2013;29:229–232
- Schettini ST, da Fonseca JH, Abib SC, Telles CA, Haber MX, Rizzo MF et al. Management of Wilms' tumor with intracardiac extension. Pediatr Surg Int 2000;16:529–532
- Mushtaq I, Carachi R, Roy G, Azmy A. Childhood renal tumours with intravascular extension. Br J Urol 1996;78:772–776
- Ritchey ML, Kelalis PP, Haase GM, Shochat SJ, Green DM, D'Angio G. Preoperative therapy for intracaval and atrial extension of Wilms tumor. *Cancer* 1993;**71**:4104–4110
- Al Diab A, Hirmas N, Almousa A, Abu-Hijlih R, Aljlouni F, Sultan I et al. Inferior vena cava involvement in children with Wilms tumor. Pediatr Surg Int 2017;33:569–573
- Viswanathan A, Kumar N, Mathew AK, Narendra Babu M, Subramanian AP, Appaji L. Wilms tumor with extensive cardiac thrombus: a multidisciplinary approach. Asian Cardiovasc Thorac Ann 2020;28:101–103
- Imle R, Tosev G, Behnisch W, Schenk JP, Rauch H, Mueller A et al. Intracardiac extension of Wilms tumor: a case of a 2.5-yearold girl presenting with upper venous congestion caused by tumor growth into the right cardiac ventricle. Case Rep Oncol 2019; 12:33–38
- Murthi GV, Kocyildirim E, Sellathury S, Cuckow PM, Wilcox DT, Michalski A et al. Wilms' tumour with persistent intravascular extension: a review of the surgical aspects of management. J Pediatr Urol 2006;2:439–445
- Genc DB, Vural S, Telhan L, Yukcu B, Oner T. Wilms tumor presenting with fulminant hepatic failure and successful initial treatment with cyclophosphamide. *Pediatr Blood Cancer* 2016;63: 177–178
- Loh A, Bishop M, Krasin M, Davidoff AM, Langham MR Jr. Longterm physiologic and oncologic outcomes of inferior vena cava thrombosis in pediatric malignant abdominal tumors. J Pediatr Surg 2015;50:550-555
- Kieran K, Ehrlich PF. Current surgical standards of care in Wilms tumor. Urol Oncol 2016;34:13–23
- Ribeiro RC, Schettini ST, de Campos Vieira Abib S, Palma da Fonseca JH, Cypriano M, da Silva NS. Cavectomy for the treatment of Wilms tumor with vascular extension. J Urol 2006;176: 279.
- Lall A, Pritchard-Jones K, Walker J, Hutton C, Stevens S, Azmy A et al. Wilms' tumor with intracaval thrombus in the UK Children's Cancer Study Group UKW3 trial. J Pediatr Surg 2006; 41:382–387
- McMahon S, Carachi R. Wilms' tumor with intravascular extension: a review article. J Indian Assoc Pediatr Surg 2014;19:195–200
- 22. Trobs RB. Anatomical basis for Wilms tumor surgery. J Indian Assoc Pediatr Surg 2009;**14**:50–54
- Ritchey ML, Shamberger RC, Haase G, Horwitz J, Bergemann T, Breslow NE. Surgical complications after primary nephrectomy for Wilms' tumor: report from the National Wilms' Tumor Study Group. J Am Coll Surg 2001;192:63–68; quiz 146.
- Shamberger RC, Ritchey ML, Haase GM, Bergemann TL, Loechelt-Yoshioka T, Breslow NE et al. Intravascular extension of Wilms tumor. Ann Surg 2001;234:116–121

- Elayadi M, Hammad M, Sallam K, Ahmed G, Ahmed S, Ibrahim A et al. Management and outcome of pediatric Wilms tumor with malignant inferior vena cava thrombus: largest cohort of single-center experience. Int J Clin Oncol 2020;25:1425–1427
- 26. Moher D, Liberati A, Tetzlaff J, Altman D G.Preferred reporting items for systematic reviews and meta-analyses: The PRISMA statement. International Journal of Surgery 2010;**8**:336–341.
- Morris L, Squire R, Sznajder B, Tinteren H, Godzinski J, Powis M. Optimal neoadjuvant chemotherapy duration in Wilms tumour with intravascular thrombus: a literature review and evidence from SIOP WT 2001 trial. *Pediatr Blood Cancer* 2019;**66**:e27930
- 28. Altwaeel H, Kabbani MS, Al Shammari A, Al-Namshan M, Alghamdi AA. Perioperative management of Wilms' tumor with intracardiac extension: report of two cases with review of literature. J Saudi Heart Assoc 2020;32:article 19.
- Tekin A, Yağmur İ, Ergün O, Ayık MF, Atay Y, Ulman İ et al. Excision of the atrial Wilms' tumor thrombus without sternotomy, atriotomy and cardiovascular by-pass. *Turk J Pediatr* 2019; 61:436–439
- John R, Kurian JJ, Sen S, Gupta MK, Jehangir S, Mathew LG et al. Clinical outcomes of children with Wilms tumor treated on a SIOP WT 2001 protocol in a tertiary care hospital in south India. J Pediatr Urol 2018;6:547.e1-547.e7.
- Sekhon V, Suryavanshi M. Nephroureterectomy with inferior vena-caval thrombectomy in post-chemotherapy Wilms' tumour in a child – From the eyes of the surgeon! J Pediatr Urol 2018;14:351–352
- Tan XH, Zhang DY, Liu X, Lin T, He DW, Li XL et al. Retrospective analysis to determine outcomes of patients with bilateral Wilms tumor undergoing nephron sparing surgery: 15-year tertiary single-institution experience. *Pediatr Surg Int* 2018;34: 427–433
- Dong K, Weijin H, Xianmin X, Kai L. S471 Treatment of nephroblastoma with venous thrombus: single-center experience. K. Dong, Children's Hospital of Fudan University, Surgery, 65 *Pediatr Blood Cancer.* Shanghai, China: John Wiley and Sons Inc, 2018.
- 34. Solomon Z, Loveland J, Candy G, Poole J, Wainwright L. Pediatr Blood Cancer. Johannesburg, South Africa: John Wiley and Sons Inc, 2016, S249 Bilateral wilms tumour: A ten year experience in two academic centers. Z. Solomon, University of the Witwatersrand, Chris Hani Baragwanath Academic Hospital, Paediatric Surgery, 63:
- 35. Bhagat M, Qureshi S, Kembhavi S, Vora T, Ramadwar M, Chinnaswamy G. Pediatr Blood Cancer. Mumbai, India: John Wiley and Sons Inc, 2016, S44–S45 Outcomes of surgery for renal tumours with intravascular extension. M. Bhagat, Tata Memorial Hospital, Paediatric Surgery Oncology, 63:
- Fawkner-Corbett DW, Howell L, Pizer BL, Dominici C, McDowell HP, Losty PD. Wilms' tumor – lessons and outcomes – a 25-year single center UK experience. *Pediatr Hematol Oncol* 2014;**31**: 400–408

- 37. Li M, Xu S, Huang Y, Shu Q, Wang J, Lai C. Pediatr Blood Cancer. Hangzhou, China: John Wiley and Sons Inc, 2014, S407 Multimodality therapy for wilms'tumor with inferior vena cava and atrial tumor thrombus. M. Li, Department of Pediatric Surgery, Children's Hospital, Zhejiang University, 61:
- Lee YT, Jacobsen AS, Chui CH. Pediatr Blood Cancer. Singapore, Singapore: John Wiley and Sons Inc, 2014, S406 Management of wilms tumour with inferior vena cava extension: A single-institution experience. Y.T. Lee, Paediatric Surgery, KK Women's and Children's Hospital, 61:
- Parelkar SV, Mundada D, Oak SN, Sanghvi BV, Joshi PB, Kapadnis SP et al. Nonresponsiveness to chemotherapy: a formidable surgical challenge in Wilms' tumor with intracardiac extension. Indian J Surg Oncol 2013;4:362–365
- Khozeimeh N, Sinha P, Dome JS, Guzzetta PC Jr. Strategy for management of retroperitoneal tumors with caval tumor thrombus. J Pediatr Surg 2011;46:2065–2070
- Hadley GP, Sheik-Gafoor MH, Buckels NJ. The management of nephroblastoma with cavo-atrial disease at presentation: experience from a developing country. *Pediatr Surg Int* 2010;**26**:1169–1172
- Cristofani LM, Duarte RJ, Almeida MT, Filho VO, Maksoud JG, Srougi M. Intracaval and intracardiac extension of Wilms' tumor. The influence of preoperative chemotherapy on surgical morbidity. Int Braz J Urol 2007;33:683–689
- Szymik-Kantorowicz S, Urbanowicz W, Malec E, Kordon Z. Right atrial extension of Wilms' tumor. Med Sci Monit 2003;3:CS13-7
- Renaud EJ, Liu D, Pipe SW, Rubin MA, Teitelbaum DH. Inferior vena cavectomy for nonexcisable Wilms' tumor thrombus. J Pediatr Surg 2001;36:526–529
- Gow KW, Dome JS, Iglesias J, Novick WM, Hoffer FA, Davidoff AM. Intraatrial and intracaval Wilms' tumor. J Pediatr Surg 2001; 36:1869–1871
- 46. Giannoulia-Karadana A, Moschovi M, Koutsovitis P, Tolis G, Tzortzatou-Stathopoulou F. Inferior vena cava and right atrial thrombosis in children with nephroblastoma: diagnostic and therapeutic problems. J Pediatr Surg 2000;35:1459–1461
- Sripathi V, Muralidharan KV, Ramesh S, Muralinath S. Wilms' tumor with vena caval, atrial, and middle hepatic vein tumor thrombus. *Pediatr Surg Int* 2000;**16**:447–448
- Matloub YH, Le Gras MD, Rosenberg HC, Dar AR, Girvan D et al. Massive intra-atrial Wilms' tumor: a treatment dilemma. Med Pediatr Oncol 1997;28:149–153
- Martínez-Ibáñez V, Sánchez de Toledo J, De Diego M, Castellote A, Sábado C, Javier G et al. Wilms' tumours with intracaval involvement. Med Pediatr Oncol 1996;26:268–271
- Habib F, McLorie GA, McKenna PH, Khoury AE, Churchill BM, Borden TA. Effectiveness of preoperative chemotherapy in the treatment of Wilms tumor with vena caval and intracardiac extension. J Urol 1993;150:933–935
- Xu S, Sun N, Zhang WP, Song HC, Huang CR. Management of Wilms tumor with intravenous thrombus in children: a single center experience. World J Pediatr 2019;15:476–482