# Two South Indian Children with KCNT1-Related Malignant Migrating Focal Seizures of Infancy – Clinical Characteristics and Outcome of Targeted Treatment with Quinidine

## Abhijit Anil Patil, K. P. Vinayan, Arun Grace Roy

Department of Neurology, Division of Paediatric Neurology, Amrita Institute of Medical Sciences, Kochi, Kerala, India

# Abstract

*KCNT1* gene encodes a sodium-gated potassium channel subunit that plays an important role in regulating excitability in neurons. Quinidine is a partial antagonist of this channel. We report the clinical characteristics of two south Indian children with *KCNT1*-related epileptic encephalopathy. Both of them had very high seizure burden which were resistant to antiepileptic and dietary therapy. Pharmacological response to quinidine in these children is described. Case 1 had 30% reduction in seizure burden at 20 mg/kg/day and 80% reduction at 36 mg/kg/day; case 2 had 30% reduction at 20 mg/kg/day. Serial electrocardiography was used to monitor the cardiotoxicity. Serum quinidine levels were not measured due to nonavailability. A critical review on the current status of targeted treatment of *KCNT1*-related epileptic encephalopathies with quinidine is attempted.

Keywords: Epileptic encephalopathy, KCNT1, quinidine

# INTRODUCTION

Mutations in *KCNT1* gene have been implicated in malignant migrating focal seizures of infancy (MMFSI), autosomal dominant nocturnal frontal lobe epilepsy (ADNFLE) and other types of early-onset epileptic encephalopathies. *KCNT1* related early infantile epileptic encephalopathies may usually present with multifocal migrating seizures.<sup>[1-4]</sup> The seizure burden is usually very high with multiple seizures occurring every hour, which remain resistant to almost all available antiepileptic drugs (AEDs) and also to dietary therapy. The seizure frequency may come down as the affected children become older. However, almost all of them develop significant developmental delay.

Quinidine is a stereoisomer of quinine, which is in clinical use for the last several decades as an antimalarial drug and also as a Class I antiarrhythmic drug. Quinidine has shown to reversibly block rodent KCNT1 channels<sup>[5]</sup> and is considered to be a potential treatment option for this resistant epileptic encephalopathy. There are some recent case reports describing the efficacy of quinidine in children with KCNT1 gain of function mutation-related resistant epileptic encephalopathies.<sup>[2-4]</sup> The usual dosing range of quinidine is 15-60 mg/kg/day. However, the exact dosing in early infancy, for use as a KCNT1 inhibitor is yet to be established. In view of its potential cardiac effects, children need careful monitoring with repeated ECG evaluation for prolongation of corrected QT interval (QTc), and if possible repeated estimation of serum levels. Other side effects included gastrointestinal intolerance, hepatic dysfunction, leukopenia, cinchonism, and hemolytic anemia.

We report the clinical characteristics of two south Indian children with *KCNT1*-related epileptic encephalopathy.

Both of them had very frequent focal seizures, which were resistant to antiepileptic and dietary therapy. Therapeutic response to quinidine in these children is described in detail. A detailed literature search was done on PubMed to identify all reported cases of *KCNT1*-related epileptic encephalopathies after 2000. The available literature on the off-label use of quinidine in *KCNT1*-related epileptic encephalopathies is critically analyzed. This case series has been approved by the Institutional Ethics Committee.

# **CASE REPORTS**

## Case 1

4.5 months old boy, with normal perinatal period had his 1<sup>st</sup> episode of seizure at 15 days of life, which was characterized by clonic jerking of the whole body with blinking of eyes. He was evaluated at a local hospital after 1 month with increased seizure frequency, his magnetic resonance imaging (MRI) and electroencephalography (EEG) were reported to be normal, and he was started on oral phenytoin, with which he had transient improvement. The seizure soon recurred and oral levetiracetam was added and hiked up to 27 mg/kg/day.

Address for correspondence: Dr. K. P. Vinayan, Department of Neurology, Division of Paediatric Neurology, Amrita Institute of Medical Sciences, Kochi - 682 041, Kerala, India. E-mail: vinayankp@aims.amrita.edu

For reprints contact: reprints@medknow.com

DOI: 10.4103/aian.AIAN\_229\_18



This is an open access journal, and articles are distributed under the terms of the Creative Commons Attribution-NonCommercial-ShareAlike 4.0 License, which allows others to remix, tweak, and build upon the work non-commercially, as long as appropriate credit is given and the new creations are licensed under the identical terms.

Later seizure semiology changed to staring look followed by versive head deviation to left with tonic posturing of left upper and lower limbs, which used to last for 1-2 min. He was having 15-20 seizures every day. At 4.5 months of age, the baby was brought to our institute for further evaluation and management. On examination, he was active and alert. He had attained only partial head control with occasional social smile. Video EEG (VEEG) recorded multifocal interictal epileptiform abnormalities and several electroclinical events suggestive of focal seizures of right temporal origin. In view of the persistent onset of seizures from the right temporal region, a resistant structural focal epilepsy due to a cryptogenic lesion was also considered at this stage. 3T MRI brain with contrast did not reveal any structural lesions. The following AEDs were administered: Oxcarbazepine (25.86 mg/kg/day), levetiracetam (43.8 mg/kg/day), clobazam (1.02 mg/kg/day), and phenobarbitone (2.7 mg/kg/day). The frequency of events decreased substantially for initial few days which was followed later by re-emeregence. Repeat VEEG showed very frequent focal seizures arising independently and sequentially from both posterior head regions with frequent migration from one focus to another suggesting MMFSI. Cerebrospinal fluid (CSF) study done was normal (CSF glucose 67.3 mg/dl, CSF protein 45.1 mg/dl, total cells 0), plasma ammonia 56.3 umol/L and plasma lactate 1.2 mmol/L. CSF lactate was 1.3. His seizures continued to be refractory with multiple focal seizures occurring every hour. At 8 months of age, he was initiated on low glycemic index diet according to our institutional protocol and his seizure frequency minimally reduced. Next-generation sequencing identified a heterozygous missense variation in exon 25 of the KCNT1 gene (chr9:138675877; G>G/A; Depth:  $\times$ 41) that results in the amino acid substitution of glutamine for arginine at codon 950 (p.Arg950GIn; ENST0000037 j757). He continued to have 5-10 seizure events per day and was readmitted at 10 months of age for initiation of quinidine. Oral quinidine (Quinidine sulfate 200 mg tablet, Sandoz) was initiated at 5 mg/kg/day in three divided doses, with serial ECG monitoring for prolonged QTc. Existing AEDs were continued. The dose of oral quinidine was hiked up weekly by around 5 mg/kg, to a maximum dose of 36 mg/kg/day. His seizures came down to >60% of baseline seizure frequency by the time the quinidine dosage reached 20 mg/kg/day. QTc was within acceptable limits even with 30 mg/kg/day, as mentioned in Table 1. With the reduction of seizures, there was an overall improvement in the developmental status. At the last follow-up at 13 months of age, his developmental age was around 6 months; he was able to control his head, was saying monosyllables, had eye contact, and was responding to verbal cues. He was on 36 mg/kg/day of quinidine with around 80% reduction in seizure frequency from baseline. Serum AED levels were not done either before or after starting quinidine.

## Case 2

This case was a 2-month-old baby boy, born to parents of nonconsanguineous marriage. Prenatal history was significant for polyhydramnios at the 7<sup>th</sup> month of gestational age and

administration of injection progesterone for per vaginal bleed. The baby was born at term normally. From day 10 of life, mother noticed focal motor seizures which increased in frequency and severity over the subsequent weeks. He was brought to our hospital at the age of 2 months. He had not attained age-appropriate developmental milestones, and on examination, he was floppy, not fixing and following light and had complete head lag along with truncal hypotonia and brisk reflexes. VEEG showed potentially epileptiform interictal abnormalities over right central region. Three electroclinical and two electrographic events were recorded suggestive of focal seizures of right central onset. 3T MRI brain did not reveal any structural lesions. After optimizing AEDs; levetiracetam (26 mg/kg/day), clobazam (0.94 mg/kg/day), phenobarbitone (4.5 mg/kg/day), sodium valproate (42 mg/kg/day), lacosamide (4.25 mg/kg/day), and topiramate (5.3 mg/kg/day), seizure frequency decreased initially for a few days. Repeat VEEG recorded multifocal interictal epileptiform abnormalities and very frequent focal seizures with migrating character arising from multiple foci [Figures 1-4]. At 4 months of age, he was initiated on ketogenic diet according to the hospital protocol, and his seizure frequency reduced for a brief period with re-emergence later. Next-generation sequencing identified a heterozygous missense variation in exon 24 of the KCNT1 gene (chr9:138671275; G>G/A; Depth: 136x) that results in the amino acid substitution of Threonine for Alanine at codon 934 (p. Ala934Thr; ENST00000371757). Oral quinidine (Quinidine sulfate 200 mg tablet, Sandoz) was initiated at a dose of 5 mg/kg/day, with serial ECG monitoring of QTc interval. Existing AEDs were continued. Dose of oral quinidine was hiked up by around 5 mg/kg every week, with weekly monitoring of ECGs. At the dose of 20 mg/kg/day, his seizures came down to around 70% from baseline. However,

Table 1: Corrected QT	interval	during	the	titration	of
quinidine (case 1 and	2)				

Day of quinidine	Dose of quinidine (mg/kg/day)	QTc (ms)	Efficacy and outcome with quinidine	
Case 1				
1	5	437		
4	10	433		
13	15	358		
20	20	351	30% seizure reduction	
57	25	403		
75	25	397		
89	26	376		
103	26	384		
123	31	386		
135	36	403	80% seizure reduction	
Case 2				
1	5	390		
8	10	405		
15	15	380		
29	20	378	30% seizure reduction	

QTc=Corrected QT interval

#### Case Reports

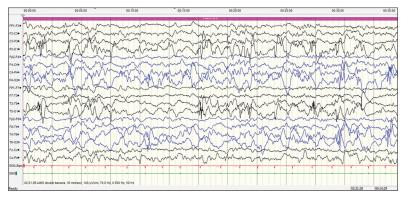

Figure 1: Case 2 interictal electroencephalography showing multifocal, predominantly posterior spike and waves

Events							
00:00:00	00:05:00	00:10:00	00:15:00	00.20.00	00:25:00	00:00:00	00:35:00
	m. and a				and the second		1
F3-C3+ LA AMA A	an man		- Look	and there is	Vo vojore vo	dente de	
AK- 444	and make	and	and marked	a shall		and the second s	Martin and
C3-P3. 10 mpm	with which we	N. V. Marine		they with my	where the state	- manun	in the second se
P3-01+ MM W WM	MAN MAN MAN	and Mar Auna	When were a programme		many many many and	warmen who were the	mound
Fp2-F4•	manne	Narrow	munderp	manpanta	minum		minim
FACCO WWW	manne	min	monthe	minim	munit	Junion	man
CE.PEO 20 MM	mound	NAV	my her with	my my	man	hann	w w
P4-02* WWW	Hundrey Marchard	Winny -	my mom	my myer m	mound m	The second second	m m
PP1-F7. Minun	for my my my	minut	manimumh	monthlym	mummum	the mannen	martin
F7-T3.	my minut	mon	montheman	maggin	manne	Manum	minu
T3-T5. M.M.	mannel	m mmm.	monthe	manumen du	manum	mi	an mar
TS-OTO MANY LAMA	min	ALLAN MA	warmin manny	Manus Annahar	Mangelandarshammen	Nh what me you	William
Fp2-F8+ WV	minin	www	manyamin	minghal		- man and a second	- Print
FETHO Chant	month ?	To Amon	monda	minum			m
T4.T60	mon all	withm	A. MANY	n M	n nm	month	mn
T6-02+	Then the	A Aller .	all white white	Xanalth	march in a	min	~ V~
PECE La Mana	a non the set	X YY	may 1	" 'Ym	~ ~ ~ ~ ~ ~ ~ ~ ~ ~ ~ ~ ~ ~ ~ ~ ~ ~ ~ ~	V	mrV-
CZ-PZ+ UNAMM	and a second	200	A. mala.	man			m
EKG-BIDO	MAN AND	1 run		man have	~~~~~		man man
		- marker					
EMG							
02:21:51 AMS double ba	nana, 30 mm/sed, 100 µV/cm, 70.0 H;	0.500 Hz, 50 Hz	EFTEFFFFFF			T T T T T T T T T T T T T T T T T T T	11111

Figure 2: Ictal onset over the left occipital region

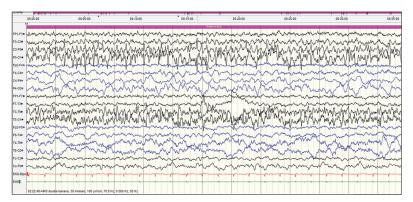

Figure 3: Sixty seconds after onset, well-developed ictal rhythm over the left posterior head regions

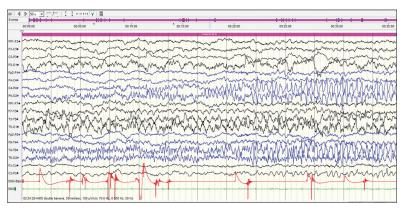

Figure 4: Three minute after the onset. Ictal rhythm is seen, migrating to the right posterior head region

during the last follow-up at 7 months of age, he had only 30% reduction in seizure frequency from baseline on the same dose of quinidine. QTc was within accepted limits [Table 1]. Serum quinidine levels were not checked in view of the lack of availability.

# DISCUSSION

The initial experience of quinidine in two south Indian children with *KCNT1*-related early infantile epileptic encephalopathy is reported here. Both the children had the onset of focal seizures in the neonatal period with a crescendo increase in seizure frequency in the initial few months. Initially, the seizures had a more stable focal network origin, raising the clinical suspicion of an undetected focal cortical lesion. However, later during the course, multifocal origin and migrating nature of the focal seizures became more apparent. The seizures were refractory to all available AED and dietary therapy. Targeted treatment with quinidine was tried based on earlier clinical reports.<sup>[3,4]</sup>

*KCNT1* gene encodes a sodium-gated potassium channel subunit, which plays an important role in regulating excitability in neurons.<sup>[6]</sup> *KCNT1* channels are highly expressed in many regions of the mammalian brain, including the frontal and piriform cortices.<sup>[7]</sup> Missense mutations in *KCNT1* gene result in malfunction of sodium-activated potassium channel, resulting in epileptogenesis. Heterozygous *KCNT1* mutations had initially described in specific epileptic syndromes such as ADNFLE,<sup>[8]</sup> MMFSI,<sup>[9]</sup> and leukoencephalopathy and severe epilepsy.<sup>[10]</sup> However, a spectrum of clinical phenotypes encompassing resistant focal epilepsies, psychiatric disorders, and early onset epileptic encephalopathies was subsequently being reported. Overall, the developmental and seizure outcomes were less favorable in most of the reported cases with earlier onset in infancy.

Quinidine, a stereoisomer of quinine, is in clinical use for the past several decades as an antimalarial drug and also as a Class

I antiarrhythmic drug. On experimental studies, quinidine has shown to be a partial antagonist of KCNT1 channel in addition to alleviating the effects of KCNT1 activating mutation, namely R428Q.<sup>[3]</sup> Quinidine, in clinical use for the treatment of cardiac arrhythmias for decades, reversibly blocks rodent KCNT1 channels.<sup>[5,11]</sup> However, in two recent cases of MMFSI due to KCNT1 mutations reported from USA, quinidine resulted in decreased seizure frequency or freedom from seizures along with improved psychomotor development.<sup>[3,4]</sup> In another case report from Japan, quinidine tried for West syndrome with KCNTI mutation, was found to be effective.<sup>[2]</sup> However, several subsequent reports failed to demonstrate a major efficacy. Chong et al.[12] reported seizure frequency of 103 + 27.7 per month after quinidine administration, compared to 106 + 13.3 for the same period before. Madaan *et al.*<sup>[13]</sup> reported no appreciable reduction in seizure frequency after quinidine in a 6-month-old infant with KCNT1 mutation. The initiation of quinidine at a later age and administration in electroclinical syndromes other than MMFSI are considered to be some of the reasons for the failure of quinidine.<sup>[12]</sup>

Quinidine is not commercially available in India now. Both the children reported here got the quinidine preparations from overseas. There was an appreciable benefit with improvement in seizure frequency after the introduction of quinidine in both the cases. However, the first child had a better response compared to the 2<sup>nd</sup> one and neither became completely seizure free. Both of them tolerated the drug well and were continuing the drug at the time of the last contact. Serum drug level monitoring was not done due to the lack of availability.

The recent case reports available in the literature on the usage of quinidine in KCNTI encephalopathy is listed in Table 2.

## CONCLUSION

*KCNT1* related early infantile epileptic encephalopathy is a really difficult to treat epileptic syndrome with a guarded

Table 2: Use of quinidine in KCNT1 mutation								
Case report	Year of publication	Patient characteristics	Presentation	Number of patient	Mutation	Therapeutic response		
Bearden et al. <sup>[3]</sup>	2014	3 years	Seizure onset at 10 weeks of age	1	KCNT1 (c.1283G>A; p.Arg428Gln)	Effective		
Mikati <i>et al</i> . <sup>[4]</sup>	2015	11 years/female, 3 years/male	11-year female: Seizure onset at 18 months of age 3-year male: Seizure onset since neonatal age	2	11-year female: de novo KCNT1 mutation (NM_020822.1:c.2386T>C; p.[Tyr796His], Y796H) 3-year male: <i>De novo</i> KCNT1 mutation (NM_020822.2:c.1887G>C; p.[Lys629Asn], K629N)	Ineffective for 11-year female Effective for 3-year male, showed 80% seizure reduction		
Chong et al. <sup>[12]</sup>	2016	6 years	Seizure onset 6 weeks of age	1	Heterozygous <i>de novo</i> KCNT1 R428Q mutation	Ineffective		
Fukuoka et al. <sup>[2]</sup>	2017	2.5 years	Seizure onset at 5 month of age	1	KCNT1 Mutation (NM_020822.2:c.1955G>T, NP_065873.2:p.G652V)	Effective		
Madaan et al. <sup>[13]</sup>	2017	2 months/boy	Seizure onset day 3	1	Heterozygous missense mutation in exon 10 of KCNT1 gene (chr9:138650308; c. 808C>C/G (p.Q270E))	Ineffective		

neurodevelopmental outcome. There is a definite need to develop better therapeutic options for this syndrome. This case series adds to the growing literature on the therapeutic outcome of quinidine in *KCNT1* related early infantile epileptic encephalopathies. The response is variable and may be related to the type of mutation. Other compounds such as bryostatin-1, which inhibit the increased potassium currents are also currently under investigation in these disorders.<sup>[14]</sup> Large multicenter registries are needed to prospectively assess the impact of these novel therapies.

### **Declaration of patient consent**

The authors certify that they have obtained all appropriate patient consent forms. In the form the patient(s) has/have given his/her/their consent for his/her/their images and other clinical information to be reported in the journal. The patients understand that their names and initials will not be published and due efforts will be made to conceal their identity, but anonymity cannot be guaranteed.

#### What is known?

Gain-of-function mutations in KCNT1 gene cause early onset infantile epileptic encephalopathies with resistant focal seizures, which might have a migrating character. Targeted treatment with quinidine is reported to benefit these children.

#### What is new?

We report the first clinical series of targeted treatment of KCNT1-related resistant epileptic encephalopathy with quinidine from India. The available literature on the off-label use of quinidine in KCNT1-related epileptic encephalopathies is critically analyzed.

# Financial support and sponsorship Nil.

### **Conflicts of interest**

There are no conflicts of interest.

## REFERENCES

- Ohba C, Kato M, Takahashi N, Osaka H, Shiihara T, Tohyama J, *et al.* De novo KCNT1 mutations in early-onset epileptic encephalopathy. Epilepsia 2015;56:e121-8.
- Fukuoka M, Kuki I, Kawawaki H, Okazaki S, Kim K, Hattori Y, *et al.* Quinidine therapy for west syndrome with KCNTI mutation: A case report. Brain Dev 2017;39:80-3.
- Bearden D, Strong A, Ehnot J, DiGiovine M, Dlugos D, Goldberg EM, et al. Targeted treatment of migrating partial seizures of infancy with quinidine. Ann Neurol 2014;76:457-61.
- Mikati MA, Jiang YH, Carboni M, Shashi V, Petrovski S, Spillmann R, et al. Quinidine in the treatment of KCNT1-positive epilepsies. Ann Neurol 2015;78:995-9.
- Yang B, Gribkoff VK, Pan J, Damagnez V, Dworetzky SI, Boissard CG, et al. Pharmacological activation and inhibition of slack (Slo2.2) channels. Neuropharmacology 2006;51:896-906.
- Bhattacharjee A, Kaczmarek LK. For K+channels, Na+is the new Ca2+. Trends Neurosci 2005;28:422-8.
- Bhattacharjee A, Gan L, Kaczmarek LK. Localization of the slack potassium channel in the rat central nervous system. J Comp Neurol 2002;454:241-54.
- Sarah EH, Katherine RS, Melanie B, Lino N. Missense mutations in the sodium-gated potassium channel gene KCNT1 cause severe autosomal dominant nocturnal frontal lobe epilepsy. Nat Genet 2012;44:1188-90.
- Barcia G, Fleming MR, Deligniere A, Gazula VR, Brown MR, Langouet M, et al. De novo gain-of-function KCNT1 channel mutations cause malignant migrating partial seizures of infancy. Nat Genet 2012;44:1255-9.
- Vanderver A, Simons C, Schmidt JL, Pearl PL, Bloom M, Lavenstein B, et al. Identification of a novel de novo p.Phe932Ile KCNT1 mutation in a patient with leukoencephalopathy and severe epilepsy. Pediatr Neurol 2014;50:112-4.
- 11. Bhattacharjee A, Joiner WJ, Wu M, Yang Y, Sigworth FJ, Kaczmarek LK, *et al.* Slick (Slo2.1), a rapidly-gating sodium-activated potassium channel inhibited by ATP. J Neurosci 2003;23:11681-91.
- 12. Chong PF, Nakamura R, Saitsu H, Matsumoto N, Kira R. Ineffective quinidine therapy in early onset epileptic encephalopathy with KCNT1 mutation. Ann Neurol 2016;79:502-3.
- Madaan P, Jauhari P, Gupta A, Chakrabarty B, Gulati S. A quinidine non responsive novel KCNT1 mutation in an Indian infant with epilepsy of infancy with migrating focal seizures. Brain Dev 2018;40:229-32.
- Delanty N, Cavallleri G. Genomics-guided precise anti-epileptic drug development. Neurochem Res 2017;42:2084-8.