Is there a relation between clinical scores and serum ion levels after MoM-THA? One year results in 383 implants

Francesco Pogliacomi¹, Paolo Schiavi¹, Filippo Calderazzi¹, Massimiliano Leigheb², Marco Domenichini¹, Alessio Pedrazzini³, Francesco Ceccarelli¹, Enrico Vaienti¹

¹Orthopaedic Clinic, Department of Medicine and Surgery, University Hospital of Parma, Italy; ²Department of Health Sciences, University of Eastern Piedmont (UPO) Orthopaedics and Traumatology Unit, "Maggiore della Carità" Hospital, Novara, Italy;

³Orthopaedic Unit, Oglio Po Hospital, Vicomoscano (CR), Italy

Summary. *Background and aim of the work:* Adverse reaction to metal debris is the major cause of the high revision rates of metal on metal hip implants with femoral head size \geq 36mm. Health authorities recommend regular surveillance even for asymptomatic individuals. The main investigations used are Co+ and Cr+ serum levels, x-rays and, eventually, ultrasound and MARS-MRI. Clinic is also assessed. The aim of this study is to identify if there is a relation between ion levels and the clinical scores in order to evaluate the outcome and plan the correct management after this type of implant. *Methods:* 383 subjects were included and divided in 3 groups (serum ion levels >, < and >60 µg/L). Co+, Cr+, HHS and OHS results of 1 year (2017) were analysed in order to show a correlation between ion levels and clinical scores. *Results:* Clinical scores were similar in group 1 and 2. Differences were observed comparing the group 1 and 2 with group 3 for both variables. *Discussion and Conclusions:* Surveillance algorithms have been introduced by health authorities. Nevertheless, the indication to revision surgery is not simple especially in those cases in which a discrepancy between clinic and investigations is present. In this study clinical scores seem to be less important than ion levels in the evaluation of outcomes and in order to plan the correct management in the majority of cases. Larger studies are needed to highlight the real importance of clinical scores in the decision making after these type of implants.

Keywords: hip, prosthesis, metal on metal, ion, clinical scores.

Introduction

Total hip arthroplasty (THA) was first documented in 1891 by Dr. Gluck (1,2) who performed this surgery with an ivory ball and socket affixed with nickel plated screws and it has evolved to become the best surgery of the 21st century (3,4). Great efforts have been made to develop highly wear-resistant materials for bearing surfaces to eliminate or reduce wear and osteolysis after THA.

From the late 1990s to mid-2000s, metal-onmetal (MoM) THA became a popular bearing surface, which at its peak use represented 35% of THA surgeries (5,6). MoM THAs hoped to obtain an implant that will have improved survivorship because of the lack of wear created from traditional polyethylene bearings. The fluid film lubrication theoretically had to allow the 2 surfaces to slide past each other with minimal contact thereby significantly reducing wear (7,8). Furthermore, the increased head-neck ratio in MoM implants provided increased range of motion, decreased potential for femoral neck impingement, and decreased dislocation rates compared to smaller-head metal on polyethylene (MoP) implants (9,10). Second-generation MoM bearings had initially shown good results both in vitro and in vivo. Metasul MoM bearings (Zimmer, Warsaw, IN) produced a 100-fold lower rate of volumetric wear than a conventional MoP bearing, and Grübl et al. reported a 98.6% survival rate at a minimum 10-year follow-up (11).

In reality, the notion of limited wear due to fluid film lubrication was short lived and it was disproven in 2013 (12). Researchers demonstrated that, during normal walking, there were brief periods of time where contact between the metal surfaces was present, thereby exhibiting boundary lubrication instead of fluid film lubrication. The researchers continued to discuss that during more strenuous hip motions such as ascending and descending stairs up to 36% of the gait cycle was under direct contact, or boundary lubrication, thereby increasing frictional stress at the bone implant interface and any modular components (13,14). This MoM higher wearing and touching increased in head diameters \geq 36mm and in implant malposition, thus causing an abnormal release of Co+ and Cr+ ions in serum and synovia.

For these reasons, the use of MoM sharply declined (15-17). Increased metal ion concentrations have shown to have local and systemic consequences including direct cytotoxic effects, thereby causing abductor deficiency, capsular attenuation, and bony reabsorption (1). Approximately 10 years after the peak of its use, numerous revisions became apparent because of these adverse reactions to metal debris (ARMD) (18,19). This debris can result in destruction of the local bone and soft tissues, as well as large invasive pseudotumors, which often bring to revision surgery for implant loosening (Figure 1) (18,20).

Figure 1. Pseudotumor of the right hip after Mom THA. MARS-MRI with pseudotumor (arrows) (A). Intraoperative views with metallosis (B).

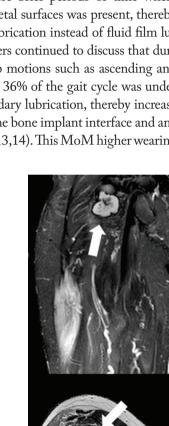

When evaluating a patient with a MoM hip prosthesis, it becomes important to properly review pertinent radiology and lab tests, risk-stratify the patient, and then eventually plan proper surgical intervention. Patients with ARMD may be asymptomatic which can make diagnosis more difficult (18,21), therefore, currently, most MoM THA patients are regularly followed up for life. The main investigations used in surveillance are blood metal ions (Co+ and Cr+ serum levels), conventional radiographs and, eventually, cross-sectional imaging [ultrasound or metal artefact reduction sequence magnetic resonance imaging (MARS-MRI)] (18,22).

When interpreting the results of these investigations pain and functional limitations should be assessed. Patient-reported outcome measures such as the Oxford Hip Score (OHS) and Harris Hip Score (HHS) are reliable and responsive instruments; however, regulatory authorities do not currently provide guidance on clear meaningful thresholds for stratifying MoM THA patients (23).

Few studies in the literature have clearly defined the relation between serum ion levels and functional scores for the operated hip. The aim of this study is to identify if there is a relation between serum ion levels (Cr+ and Co+) and the clinical scores used after a MoM THA in order to evaluate the outcome and to plan the correct management after this type of implant.

Materials and Methods

This study was approved by the local institutional review board and it was proposed by the Emilia Romagna Health Department as part of the national evaluation of MoM THAs program. All included patients signed an informed consent and the study was conducted following the principles of the Declaration of Helsinki. Collected data of 555 patients who underwent primary THA using MoM bearing surfaces between January 2000 and December 2011 were retrospectively reviewed.

Patients older than 60 years of age at the moment of surgery who underwent MoM THAs with head diameter ≥36 mm and without malpositioning in the postoperative x-ray were included; those who were submitted to bilateral THA, hip resurfacing, had previously known renal diseases, died or did not answer to the recall and had BMI>30 were excluded. Proxima Depuy ASR prostheses were also excluded because they were investigated in a previous assessment.

All procedures were performed through a direct lateral approach in the supine position by experienced orthopaedic surgeons with a cement less press-fit technique (Figure 2).

Postoperative rehabilitation was the same in all cases. Partial weight-bearing was allowed with a walker or crutches in the immediate postoperative

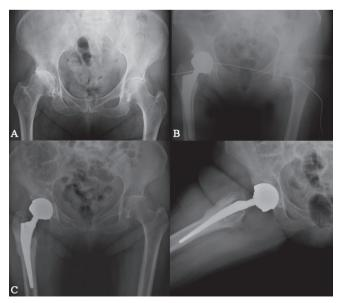

Figure 2. Right hip osteoarthritis. Preoperative x-ray (A), postoperative (B) and 10 years after surgery radiographs (C).

period, and full weight-bearing was allowed as tolerated 6 weeks postoperatively. Patients were clinically and radiographically assessed postoperatively at 1, 3, 6, and 12 months, then annually. Starting from January 2017 all subjects were also recalled in order to undergo to serial blood samples (levels of serum ion Co+ and Cr+), pelvis and hip radiographs and clinical evaluation through Harris (HHS) and Oxford Hip Score (OHS) (23-25). All measurements were performed with an interval of 1 year or 6 months on the basis of the algorithm proposed by the Emilia Romagna Health Department (Figure 3).

Cross sectional imaging (MARS-MRI) was limited to those cases with ion levels (Co+ or Cr+) >7 μ g/L and <60 μ g/L or significant x-rays signs of lysis and/ or mobilization confirmed after the first (T0) and second (6 months later T0) evaluation. Revision surgery was indicated with Co+ or Cr+ levels >60 μ g/L or with cross-sectional imaging positive.

In this study patients were divided in 3 groups:

group 1: serum ion levels <7µg/L

group 2: serum ion levels >7µg/L

group 3: serum ion levels $>60\mu g/L$.

Results of 1 year (2017) were analysed. The registered clinical scores were measured for the three groups and related to serum ions levels. Differences were investigated between each group by the Mann- Whitney U test and the independent t-test. Statistical analysis was performed using the SPSS Statistics version 20.0 (IBM Corp., Armonk, NY). Statistical significance was defined as a p value < .05.

Results

After applying the inclusion and exclusion criteria, 383 patients [268 male (69.97%) and 115 female (30,03%)] (mean age of 73±7 years) were enrolled in the study. The minimum follow-up was 5 years (5-17). The etiology of the cohort was primary osteoarthritis (55.9%), osteonecrosis (22.1%), developmental dysplasia of the hip (15%) and post-traumatic osteoarthritis (7.0%). Mean BMI was 26.9 kg/m² (range 19–30 kg/ m²).

Group 1 included 330 patients (86,6%), group 2 40 (10,44%) and group 3 13 (3,39%).

All serum analyses were performed by an institutional department of pathology and laboratory medicine, which is specialized in musculoskeletal disorders. The registered clinical scores during follow up in 2017 for the three groups and the serum ion levels are summarized in table 1 and 2. Group 1 and 2 had similar HHS and OHS (p>.05) but different Co+ and Cr+ levels (p=0.03). Instead a statistical significance difference for all parameters was found comparing patients with serum ion levels <60 µg/L (group 1+group 2) and patients with serum ion levels >60 µg/L (group 3) (p=0.001 for Co+ and Cr+) (p=0.013 for HHS)

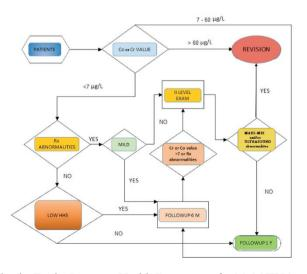

Figure 3. Algorithm proposed by the Emilia Romagna Health Department for MoM THA patients.

	HHS	OHS
Group 1	92,11 ± 11,56	32,1 ± 3,05
Group 2	88,65 ± 17,07	31,5 ± 2,65
Group 3	80,75 ± 22,22	25,2 ± 1,36

Table 1. Mean HHS and OHS in the three groups at follow-up (2017)

Table 2. Mean Co+ and Cr+ in the three groups at follow-up (2017)

	Co+	Cr+
Group 1	$1,30 \pm 1,05$	$1,82 \pm 1,12$
Group 2	9,07 ± 0,64	9,77 ± 1,05
Group 3	66,63 ± 4,36	68,2 ± 3,36

(p=0.01 for OHS). Furthermore, all subjects of group 3 had always concomitant significant x-rays changes.

Discussion

Around the turn of the 21th century there was a re-emergence of MoM hip implants. They became a popular bearing surface, which at its peak use represented 35% of THA surgeries (6). The impetus behind MoM use was the hope for longer implant survival due to decreased wear of the bearings compared to the traditional MoP couplings (26). Approximately 10 years after this peak high failure rates have been reported for most large-diameter MoM THA designs (≥ 36mm), which has led to an almost worldwide cessation of their use (27-30). It has been observed that many MoM THA revisions were performed for ARMD (31,32). This metal debris released from the bearing surface and/or other THA modular implant junctions due to wear and corrosion (33-38) can result in destruction of the local bone and soft tissues, as well as large invasive pseudotumors (a specific type of ARMD, defined as a cystic, solid, or mixed mass communicating with the joint) (20,31,33). Unfortunately, patients with ARMD may be frequently asymptomatic and in these subjects a relation between clinical findings and investigations is absent (21,39).

For all these reasons, Health Authorities introduced follow-up algorithms for MoM patients in order to identify early ARMD (22,40,41), but these guidances are not unique. A recent review showed that follow-up protocols issued by 5 worldwide authorities were extremely variable, not evidence-based and very costly (23). The specific role of each investigation performed and clinical assessment is not clear especially in the decision-making to revise the prosthesis.

The main investigations used in surveillance are blood metal ions measurements, conventional radiographs and, eventually, cross-sectional imaging (ultrasound or MARS-MRI) (18,22); in these patients also clinic has to be assessed.

Cobalt and chromium ions are measured because they constitute the primary elements of the MoM alloy. Wear (normal and excessive) and corrosion of MoM THAs causes release of both insoluble metal particles (found in the synovial fluid and periprosthetic tissues) and soluble metal ions (entering the bloodstream thus allowing measurement) (40). Ninety-seven% of healthy subjects have both blood cobalt and chromium concentrations of 2 μ g/L or less, with little variation observed between individuals (41). In well-functioning MoM THAs, metal ions can enter the bloodstream by day 5 following implantation (42).

It has been suggested that there is a peak ion concentration in the early phase, followed by a gradual decline and a steady state (43). Until now, little is known about the metal ion concentration levels during the long-term follow-up. Few medium-term or longterm follow-up studies evaluate metal ion levels after MoM THA with limited number of cases. Savarino et al. (44) reported a minimum 8-year follow-up showing decreasing metal ion concentrations compared with medium-term follow-up for cementless MoM THA, but the study did not evaluate serum metal ion levels sequentially, only measuring the final ion levels. Bernstein et al. (45) also reported an initial peak of metal ion levels at 4 and 5 years postoperatively, gradually decreasing thereafter in their 7- to 13-year follow-up study. The mean follow-up of their cohort was 8.87 years, so it was not truly an annual follow-up of data over 10 years.

Chan et al (46) reported a "run-in wear period" also in their in vitro study. They showed that increased wear occurred within the first 1 million cycles, followed by a marked decrease in rate of wear to lower, steady-state values. An average wear rate of 0.40 mm³ per million cycles (range, 0.02-1.9) was observed during the run-in period (first million cycles), and once the steady state was reached, an average wear rate of 0.08 mm³ per million cycles was observed. In this study the minimum follow-up was 5 years and for this reason Authors are confident that serum ion levels are not influenced by peak ion concentration of the early phase.

Predictors of raised blood metal ion concentrations can be divided into patient (female sex, young age, time since implantation, BMI>30), implant (design, small femoral HRA components, large femoral MoM THA components, bilateral MoM THAs), and surgical factors (acetabular component malposition, reduced contact patch to rim distance) (18,20,23,35,47,48). These factors were considered in the design of the study in order to have an homogeneous cohort of cases.

There is presently no international consensus on the acceptable metal ion threshold(s) of concern in MoM THA patients. In this study the threshold of concern was 7 μ g/L.

Conventional radiographs provide important information on component position, bone quality, and implant fixation, therefore they can identify signs suggestive of MoM THA failure early (49). However radiographs cannot directly diagnose ARMD or pseudotumors, given that these are predominantly soft-tissue lesions (50). Matharu et al. (51) suggested that radiographic factors predictive of hips with evidence of a pseudotumor included acetabular component malposition (high inclination, and anteversion below 5 degrees), acetabular osteolysis, femoral osteolysis and acetabular loosening. However, it was recommended that radiographs should not be considered a substitute for performing blood metal ions and crosssectional imaging, given that 20% of HRAs revised for pseudotumors had normal radiographs.

Cross sectional imaging modalities instead are essential for the study of soft-tissue lesions. Ultrasound has frequently been used as the initial imaging modality for investigating MoMHA patients (52). Compared with MARS-MRI, the main advantages of ultrasound include being cheaper (53), faster to perform, not being affected by prosthetic artefacts, and being more accessible with fewer patient contraindications (can be used in patients with pacemakers or those with claustrophobia) (54). Ultrasound also permits dynamic imaging, hip aspirations, and biopsies (54). The main disadvantages of ultrasound include the technique being operator dependent, and difficulties when assessing deeper structures or examining larger patients (54,55). In this study cross sectional imaging was limited to those cases with ion levels (Co+ and Cr+) >7 μ g/L and <60 μ g/L or significant x-rays signs of lysis and/or mobilization confirmed after the first (T0) and second (6 months later T0) evaluation. In those cases in which these second level studies were indicated, Authors always performed MARS-MRI as it is not operator dependent, it provides excellent visualization of soft-tissue structures including deeper tissues, and images can be assessed retrospectively, which is helpful when obtaining further opinions or planning revision (54,56).

When interpreting the results of ion levels and imaging performed in MoM THA patients, pain and functional limitations have also to be considered. Although some studies documented the systemic and local risks related to an increase of metal ion levels no clear relation have been yet established with the functional score of an operated hip. Patient-reported outcome measures such as the Oxford Hip Score (OHS) and Harris Hip Score (HHS) are reliable and responsive instruments; however, regulatory authorities do not currently provide guidance on meaningful thresholds for stratifying MoM THA patients (23). Kalairajah and Murray suggested that an OHS less than 34, or an HHS less than 80 (24,25) could be considered suboptimal patient-reported outcome measures following MoM THA that warrant further investigation. Indeed, a recent large cohort study which developed a clinical scoring system for assessing the risk of revision in 1,434 MoM THAs identified the HHS and blood metal ion levels as the most important predictors of revision. The HHS was subsequently categorized into low risk (80–100), moderate risk (70–79), and high risk (< 70) groups (57).

Unfortunately this study does not confirm these results in those patients with serum ion levels <60µg/L and it is in accordance with the one of van der Veen et al. (58) who reported a similar absence of correlation between serum ion levels and OHS and HHS. Authors believe that these observed data may be due to the low number of cases included (383 vs. 1434). For this reason they also believe that patient-reported outcome measures therefore seem important for risk stratifying MoM THA patients who otherwise may not appear to be symptomatic for surveillance and/or further investigation. On the other hand, in those patients with ion levels higher than 60µg/L, especially if associated with important radiographic variations, this correlation has been observed and it is a further help in giving the indication for revision.

Conclusions

Surveillance algorithms have been introduced by health regulatory authorities. Nevertheless, the indication to revision surgery is not simple especially in those cases in which a discrepancy between clinic and investigations is present. In this study clinical scores seem to be less important than ion levels in the evaluation of the outcomes and in order to plan the correct management in the majority of cases. Larger studies are needed to highlight the real importance of clinical scores in the decision making after these type of implants. **Conflict of Interest:** Each Author declares that he or she has no commercial associations (e.g. consultancies, stock ownership, equity interest, patent/licensing arrangement etc.) that might pose a conflict of interest in connection with the submitted article

References

- Law JA, Crawford DA, Adams JB, Lombardi Jr AV. Metalon-Metal Total Hip Revisions: Pearls and Pitfalls. J Arthroplasty 2020 Jun; 35(6S): S68–S72.
- 2. Gomez P, Morcuende J. Early attempts at hip arthroplasty: 1700s to 1950s. Iowa Orthop J 2005; 25: 25e9.
- Rang M. Anthology of Orthopaedics. London: E&S; 1966. p. 243.
- Learmonth ID, Young C, Rorabeck C. The Operation of the Century: total hip replacement. Lancet 2007; 370: 1508e19.
- Crawford DA, Adams JB, Morris MJ, Berend KR, Lombardi AV Jr. Revision of Failed Metal-on-Metal Total Hip Arthroplasty: Midterm Outcomes of 203 Consecutive Cases. J Arthroplasty 2019 Aug; 34(8): 1755–60.
- Bozic KJ, Kurtz S, Lau E, et al. The epidemiology of bearing surface usage in total hip arthroplasty in the United States. J Bone Joint Surg Am 2009; 91: 1614e20.
- Anissian HL, Stark A, Gustafson A, Good V, Clarke IC. Metal-on-metal bearing in hip prosthesis generates 100fold less wear debris than metal-on-polyethylene. Acta Orthop Scand 1999; 70: 578e82.
- Udofia IJ, Jin ZM. Lubrication analysis of metal-on-metal hip joint prostheses in a free pendulum machine. In: Tribology Biomechanical System; 2001. 102e9.
- 9. Smith TM, Berend KR, Lombardi Jr AV, Emerson Jr RH, Mallory TH. Metal-on metal total hip arthroplasty with large heads may prevent early dislocation. Clin Orthop Relat Res 2005; 441: 137e42.
- Li Z, Chen ZF, Liu JX, Liu F. Comparative mid-term follow-up study of primary total hip arthroplasty with metal-on-metal and metal-on-polyethylene bearings. Orthop Surg 2018; 10: 312e20.
- 11. Grübl A, Marker M, Brodner W, et al. Long-term followup of metal-on-metal total hip replacement. J Orthop Res 2007 Jul; 25(7): 841–8.
- Sonntag R, Reinders J, Rieger J, Heitzmann D, Kretzer J. Hard-on-Hard lubrication in the artificial hip under dynamic loading conditions. PLoS One 2013; 8: e71622.
- Vassiliou K, Scholes SC, Unsworth A. Laboratory studies on the tribology of hard bearing hip prostheses: ceramic on ceramic and metal on metal. Proc Inst Mech Eng 2007; 221: 11e20.
- 14. Bishop NE, Hothan A, Morlock MM. High friction moments in large hard-on hard hip replacement bearings in

conditions of poor lubrication. J Orthop Res 2013; 31: 807e13.

- Browne JA, Bechtold CD, Berry DJ, Hanssen AD, Lewallen DG. Failed metal-on metal hip arthroplasties: a spectrum of clinical presentations and operative findings. Clin Orthop Rel Res 2010; 468: 2313e20.
- Levy YD, Ezzet KA. Poor short term outcome with a metal-on-metal total hip arthroplasty. J Arthroplasty 2013; 28: 1212e7.
- 17. Langton DJ, Sidaginamale RP, Avery P, et al. Retrospective cohort study of the performance of the Pinnacle metal on metal (MoM) total hip replacement: a single-centre investigation in combination with the findings of a national retrieval centre. BMJ Open 2016; 6: e007847.
- Matharu GS, Judge A, Eskelinen A, Murray DW, Pandit HG. What is appropriate surveillance for metal-on-metal hip arthroplasty patients? Acta Orthop 2018 Feb; 89(1): 29–39.
- Jacobs J J, Cooper H J, Urban R M, Wixson R L, Della Valle CJ. What do we know about taper corrosion in total hip arthroplasty? J Arthroplasty 2014; 29 (4): 668–9.
- 20. Grammatopoulos G, Pandit H, Kwon Y M, et al. Hip resurfacings revised for inflammatory pseudotumour have a poor outcome. J Bone Joint Surg Br 2009; 91(8): 1019–24.
- Fehring T K, Odum S, Sproul R, Weathersbee J. High frequency of adverse local tissue reactions in asymptomatic patients with metal-on-metal THA. Clin Orthop Relat Res 2014; 472 (2): 517–22.
- Hannemann F, Hartmann A, Schmitt J, et al. European multidisciplinary consensus statement on the use and monitoring of metal-on-metal bearing for total hip replacement and hip resurfacing. Orthop Traumatol Surg Res 2013; 99 (3): 263–71.
- Matharu G S, Mellon S J, Murray D W, Pandit H G. Follow-up of metal on- metal hip arthroplasty patients is currently not evidence based or cost effective. J Arthroplasty 2015; 30 (8): 1317–23.
- 24. Kalairajah Y, Azurza K, Hulme C, Molloy S, Drabu K J. Health outcome measures in the evaluation of total hip arthroplasties: A comparison between the Harris hip score and the Oxford hip score. J Arthroplasty 2005; 20 (8): 1037–41.
- 25. Murray D W, Fitzpatrick R, Rogers K, Pandit H, Beard D J, Carr A J, Dawson J. The use of the Oxford hip and knee scores. J Bone Joint Surg Br 2007; 89 (8): 1010–14.
- 26. Anissian HL, Stark A, Gustafson A, Good V, Clarke IC. Metal-on-metal bearing in hip prosthesis generates 100fold less wear debris than metal-on-polyethylene. Acta Orthop Scand 1999; 70: 578e82.
- 27. Smith A J, Dieppe P, Howard P W, Blom A W, National Joint Registry for England and Wales. Failure rates of metal-on-metal hip resurfacings: Analysis of data from the National Joint Registry for England and Wales. Lancet 2012; 380 (9855): 1759–66.
- 28. Smith A J, Dieppe P, Vernon K, Porter M, Blom A W, National Joint Registry for England and Wales. Failure rates of stemmed metal-on-metal hip replacements: Analysis

of data from the National Joint Registry for England and Wales. Lancet 2012; 379 (9822): 1199–204.

- 29. AOANJRR. Australian Orthopaedic Association National Joint Replacement Registry (AOANJRR) Hip, Knee & Shoulder Arthroplasty Annual Report. 2016; https://aoanjrr.sahmri.com/annual-reports-2016.
- 30. NJR. National Joint Registry (NJR) for England, Wales, Northern Ireland and the Isle of Man 13th Annual Report. 2016; http://www.njrcentre.org.uk/njrcentre/ Portals/0/ Documents/England/Reports/13th Annual Report/07950 NJR Annual Report 2016 ONLINE REPORT.pdf.
- 31. Langton DJ, Jameson SS, Joyce TJ, Hallab NJ, Natu S, Nargol AV. Early failure of metal-on-metal bearings in hip resurfacing and large-diameter total hip replacement: A consequence of excess wear. J Bone Joint Surg Br 2010; 92 (1): 38–46.
- Langton DJ, Jameson SS, Joyce TJ, et al. Accelerating failure rate of the ASR total hip replacement. J Bone Joint Surg Br 2011; 93 (8): 1011–16.
- Pandit H, Glyn-Jones S, McLardy-Smith P, et al. Pseudotumours associated with metal-on-metal hip resurfacings. J Bone Joint Surg Br 2008; 90(7): 847–51.
- 34. Kwon YM, Glyn-Jones S, Simpson DJ, et al. Analysis of wear of retrieved metal-on-metal hip resurfacing implants revised due to pseudotumours. J Bone Joint Surg Br 2010; 92(3): 356–61.
- 35. Langton DJ, Joyce TJ, Jameson SS, et al. Adverse reaction to metal debris following hip resurfacing: The influence of component type, orientation and volumetric wear. J Bone Joint Surg Br 2011; 93 (2): 164–71.
- 36. Matthies A, Underwood R, Cann P, et al. Retrieval analysis of 240 metal-on-metal hip components, comparing modular total hip replacement with hip resurfacing. J Bone Joint Surg Br 2011; 93 (3): 307–14.
- Langton DJ, Sidaginamale R, Lord JK, Nargol AV, Joyce TJ. Taper junction failure in large-diameter metal-on-metal bearings. Bone Joint Res 2012; 1(4): 56–63.
- 38. Jacobs JJ, Cooper HJ, Urban RM, Wixson RL, Della Valle CJ. What do we know about taper corrosion in total hip arthroplasty? J Arthroplasty 2014; 29 (4): 668–9.
- 39. Hart A J, Satchithananda K, Liddle A D, Sabah S A, McRobbie D, Henckel J, Cobb J P, Skinner J A, Mitchell A W. Pseudotumors in association with well-functioning metal-on-metal hip prostheses: A case-control study using three-dimensional computed tomography and magnetic resonance imaging. J Bone Joint Surg Am 2012; 94 (4): 317–25.
- 40. McMinn D. Modern hip resurfacing. London: Springer; 2009. xvi, 430 pp.
- 41. Sidaginamale RP, Joyce TJ, Lord JK, et al. Blood metal ion testing is an effective screening tool to identify poorly performing metal-on-metal bearing surfaces. Bone Joint Res 2013; 2 (5): 84–95.
- 42. Daniel J, Ziaee H, Pynsent P B, McMinn D J. The validity of serum levels as a surrogate measure of systemic exposure

to metal ions in hip replacement. J Bone Joint Surg Br 2007; 89 (6): 736–41.

- 43. Jantzen C, Jørgensen HL, Duus BR, Sporring SL, Lauritzen JB. Chromium and cobalt ion concentrations in blood and serum following various types of metal-on-metal hip arthroplasties: a literature overview. Acta Orthop. 2013 Jun; 84(3): 229–36.
- Granchi D, Savarino LM, Ciapetti G, Baldini N. Biological effects of metal degradation in hip arthroplasties. Crit Rev Toxicol 2018 Feb; 48(2): 170–93.
- 45. Bernstein M, Desy NM, Petit A, Zukor DJ, Huk OL, Antoniou J. Long-term follow-up and metal ion trend of patients with metal-on-metal total hip arthroplasty. Int Orthop 2012 Sep; 36(9): 1807–12.
- 46. Chan FW, Bobyn JD, Medley JB, Krygier JJ, Yue S, Tanzer M. Engineering issues and wear performance of metal on metal hip implants. Clin Orthop Relat Res 1996 Dec; (333): 96–107.
- 47. Lainiala OS, Moilanen TP, Hart AJ, Huhtala HS, Sabah SA, Eskelinen AP. Higher blood cobalt and chromium levels in patients with unilateral metal on-metal total hip arthroplasties compared to hip resurfacings. J Arthroplasty 2016; 31 (6): 1261–6.
- 48. Van Der Straeten C, Grammatopoulos G, Gill H S, Calistri A, Campbell P, De Smet K A. The 2012 Otto Aufranc Award: The interpretation of metal ion levels in unilateral and bilateral hip resurfacing. Clin Orthop Relat Res 2013; 471 (2): 377–85.
- Chen Z, Pandit H, Taylor A, Gill H, Murray D, Ostlere S. Metal-on-metal hip resurfacings: A radiological perspective. Eur Radiol 2011; 21 (3): 485–91.
- Johnston C, Kerr J, Ford S, O'Byrne J, Eustace S. MRI as a problem-solving tool in unexplained failed total hip replacement following conventional assessment. Skeletal Radiol 2007; 36 (10): 955–61.
- 51. Matharu GS, Blanshard O, Dhaliwal K, Judge A, Murray DW, Pandit HG. Patient and radiographic factors help to predict metal-on-metal hip resurfacings with evidence of a pseudotumor. J Bone Joint Surg Am 2017; 99(3): 214–22.
- 52. Nishii T, Sakai T, Takao M, Yoshikawa H, Sugano N. Is ultrasound screening reliable for adverse local tissue reaction after hip arthroplasty? J Arthroplasty 2014; 29 (12): 2239–44.
- 53. Lloyd J, Starks I, Wainwright T, Middleton R. Metal-onmetal resurfacing and the cost to the nation: A conservative

estimate of the unexpected costs required to implement the new metal-on-metal follow-up programme in the UK. In: Knahr K, editor. Total Hip Arthroplasty Tribological Considerations and Clinical Consequences. Berlin Heidelberg: Springer; 2013. p. 45–51.

- 54. Siddiqui IA, Sabah SA, Satchithananda Ket al. A comparison of the diagnostic accuracy of MARS MRI and ultrasound of the painful metal-on-metal hip arthroplasty. Acta Orthop 2014; 85 (4): 375–82.
- 55. Kwon Y M, Lombardi A V, Jacobs J J, Fehring T K, Lewis C G, Cabanela ME. Risk stratification algorithm for management of patients with metal-on metal hip arthroplasty: Consensus statement of the American Association of Hip and Knee Surgeons, the American Academy of Orthopedic Surgeons, and the Hip Society. J Bone Joint Surg Am 2014; 96 (1): e4.
- 56. Liddle AD, Satchithananda K, Henckel J, et al. Revision of metal-on-metal hip arthroplasty in a tertiary center: A prospective study of 39 hips with between 1 and 4 years of follow-up. Acta Orthop 2013; 84 (3): 237–45.
- 57. Hussey DK, Madanat R, Donahue GSet al. Scoring the current risk stratification guidelines in follow-up evaluation of patients after metal-on-metal hip arthroplasty: A proposal for a metal-on-metal risk score supporting clinical decision making. J Bone Joint Surg Am 2016; 98 (22): 1905-12.
- 58. van der Veen HC, Reininga IH, Zijlstra WP, et al. Pseudotumour incidence, cobalt levels and clinical outcome after large head metal-on-metal and conventional metal-on-polyethylene total hip arthroplasty: mid-term results of a randomised controlled trial. Bone Joint J 2015 Nov; 97-B(11): 1481–7.

Received: 10 November 2020 Accepted: 16 November 2020

Correspondence:

Paolo Schiavi Orthopaedic Clinic D

Orthopaedic Clinic, Department of Medicine and Surgery, University Hospital of Parma, Parma, Italy Tel. 0039 3394886940 Email: francesco.pogliacomi@unipr.it