





Citation: Tasneem S, Sarwar MT, Bashir MR, Hussain H, Ahmed J, Pervez S (2018) Expression analysis of cyclooxygenase-2 in patients suffering from esophageal squamous cell carcinoma. PLoS ONE 13(10): e0205508. https://doi.org/10.1371/journal.pone.0205508

Editor: Aamir Ahmad, University of South Alabama Mitchell Cancer Institute, UNITED STATES

Received: June 25, 2018

Accepted: September 26, 2018

Published: October 19, 2018

Copyright: © 2018 Tasneem et al. This is an open access article distributed under the terms of the Creative Commons Attribution License, which permits unrestricted use, distribution, and reproduction in any medium, provided the original author and source are credited.

Data Availability Statement: All relevant data are within the manuscript and its Supporting Information files.

Funding: This work was supported by Higher Education Commission, Pakistan; Project Number: NRPU4222; Grant Recipient: Muhammad Tahir Sarwar. The funders had no role in study design, data collection and analysis, decision to publish, or preparation of the manuscript.

Competing interests: The authors have declared that no competing interests exist.

RESEARCH ARTICLE

Expression analysis of cyclooxygenase-2 in patients suffering from esophageal squamous cell carcinoma

Shahida Tasneem 61°, Muhammad Tahir Sarwar 1°, Muhammad Rizwan Bashir 2,3, Hamid Hussain 4, Jawad Ahmed 1, Shahid Pervez 5

- 1 Institute of Basic Medical Sciences, Khyber Medical University, Peshawar, Pakistan, 2 Department of Pathology, Rehman Medical Institute, Peshawar, Pakistan, 3 Dallah Hospital Laboratory, Riyadh, Kingdom of Saudi Arabia, 4 Institute of Public Health and Social Sciences, Khyber Medical University, Peshawar, Pakistan, 5 Department of Pathology & Laboratory Medicine, Aga Khan University Hospital, Karachi, Pakistan
- These authors contributed equally to this work.
- * shahida_tasneem@hotmail.com

Abstract

Esophageal squamous cell carcinoma (ESCC) is one of the aggressive malignancies and mechanisms underlying its pathogenesis remain unclear. Cyclooxygenase-2 (COX-2) enzyme system plays a crucial role in many gastrointestinal malignancies and is an important regulator of cell growth, proliferation, apoptosis, differentiation and transformation. More precise outcome of COX-2 in ESCC is less investigated. In this study we investigated the risk factors of ESCC and expression of COX-2 in Carcinoma in situ (CIS) and ESCC compared to normal esophageal mucosa. ESCC relationship to clinico-pathological parameters using immunohistochemistry was also part of this investigation. Current study was conducted in the Institute of Basic Medical Sciences, Khyber Medical University, Peshawar, Pakistan. A total of 69 diagnosed patients of ESCC, both Pakistanis and Afghans were enrolled. Various risk factors associated with ESCC were recorded. Mean age at the time of diagnosis was 55 years. Out of 69 patients of ESCC 46 (67%) were users of dipping tobacco (Naswar). Expression of COX-2 was determined in normal esophageal mucosa, CIS and invasive ESCC using Immunohistochemistry (IHC). Differences of mean were computed using ANOVA followed by applying Post Hoc test. Patients were categorized as positive with high expression or negative with low to nil expression. ANOVA showed large differences in expression of COX-2 in normal healthy mucosa compared with CIS and ESCC with the mean difference of -9.529 and -7.370 respectively, p-value being <.05 at 95% confidence interval (CI). No significant difference was noticed in the expression of COX-2 in CIS compared with ESCC with p-value > .05 at 95% CI. Our complete cohort (23-85 years) showed statistically significant difference in the expression of COX-2 gene in ESCC and CIS tissue samples compared with normal healthy mucosa. Results of this study indicate that over-expression of COX-2 is positively associated with ESCC.



Introduction

Esophageal cancer (EC) is a global health concern, ranks eighth among the most common types of cancers and is the 6th most fatal disease worldwide [1–3]. Though significant advances have been made in the treatment of ESCC, yet in many cases, it is still unresponsive to the treatment strategy and has an adverse prognosis, with a five year survival rate of only 10–15% [2, 4]. EC shows marked geographical, ethnic, and gender variation. The most common histological subtype of EC in the high incidence regions such as the greater Iran is ESCC [5, 6], while in the low incidence areas like US, esophageal adenocarcinoma is the most common subtype [7, 8]. In China the incidence of EC accounts for half of the cases all over the world [9]. Male to female ratio of EC mortality is 2:1 [10].

In Pakistan, esophageal cancer is quite common. Highest incidence zone for EC in Pakistan is the Baluchistan plateau in the Northwest of Pakistan where it is the most common malignancy in both males and females [5, 9, 11]. In Karachi, the largest city of Pakistan, EC is ranked 7th and 6th most common cancer in men and women respectively. The predominant type in Karachi, Pakistan is ESCC, in contrast, adenocarcinoma is the most common variety in Western countries [1]. The predominance of ESCC in Karachi needs to be viewed in the context that the large number of people moved to Karachi from Baluchistan and north-west province of Khyber Pakhtunkhwa (KP) [9]. According to the statistics provided by the Shaukat Khanum Memorial Cancer Hospital and Research Center (SKMCH and RC), cancer of the esophagus is almost 1.9 percent of the total malignancies in Pakistan. Majority of patients who were treated in this tertiary care facility belonged to Punjab and KP [1].

Major risk factors of EC include poor socioeconomic status, use of tobacco, naswar (Snuff or nass), use of alcohol, hot beverages and infrequent consumption of raw fruits and vegetables [3]. Globally, different types of smokeless tobacco like chewing tobacco, wet snuff and dried snuff are used. Fire and air cured tobacco is also used in the form of moist snuff (also called snus). All these are used by inserting the substance inside the lips between the buccal mucosa and gingiva [12, 13]. Chewing nass, a smokeless tobacco product, is a mixture of tobacco lime, oil, flavoring and coloring reagent and is used in central parts of Asia and India [12, 14]. An addictive habit like oral and nasal use of naswar is a common practice in Pushtoons of Baluchistan and KP, which many studies have reported to be a risk factor of EC [9, 13].

Precise pathogenic factors and processes leading to EC are still not clear. Molecular studies of ESCC have revealed that genetic alterations such as mutation of Tp53, loss of p16 and an increased expression of CDKN2A play a role in the development of ESCC [15].

The American College of Pathologists classifies ESCC into different grades; well differentiated, moderately and poorly differentiated carcinoma. The Pathological staging (pTNM) is done according to American Joint Committee on Cancer (AJCC)/Union for International Cancer Control (UICC) [16], from stage 0—stage IV, depending upon the status of the primary tumor (T), lymph node invasion (N), metastasis (M), grade and location of the tumor.

Cyclooxygenase system plays a crucial role in the progression of esophageal carcinoma from esophagitis to dysplasia (mild, moderate and high) and invasive carcinoma (ESCC) [17]. High grade dysplasia is called CIS. Two isoforms of cyclooxygenase system are characterized as cyclooxygenase-1 (COX-1) and cyclooxygenase-2 (COX-2). COX-1 is constitutively expressed in most tissues and mediates the synthesis of prostaglandins to control normal physiological functions. COX-2 is an enzyme that mediates the synthesis of prostaglandins and thromboxanes which are the regulators of biological processes like inflammation, proliferation, angiogenesis, tumor growth and transformation [15, 17]. Overexpression of COX-2 has been reported in many pre-malignant and malignant tissues but its mRNA and proteins were either absent or found at a very low level in ordinary tissues. Overexpression of COX-2 was



associated with aggressive nature of the tumor and showed reduced survival in many studies [17–19]. A study involving Chinese patients reported that the levels of *COX*-2 are sufficiently high in ESCC. This raises the possibility that selective inhibitors of *COX*-2 may be useful in the prevention of this disease [20, 21]. Overexpression of *COX*-2 was also seen in other epithelial malignancies, especially in the gastrointestinal tract like stomach & colon and other viscera e.g. lung, bladder and head & neck etc. Prognostic significance is also mentioned in most of the tissues [17, 18].

This study was designed to investigate the risk factors of EC in high risk population of Pakistan and neighboring Afghanistan. Expression of *COX-2* in ESCC was also analyzed and its correlation with clinico-pathological parameters investigated, which has not been explored in depth so far from this region.

Material and methods

This study has been approved by the ethical review committee of Khyber Medical University. A total of 69 cases were collected from the cardiothoracic surgical units of Lady Reading Hospital (LRH) Peshawar and Rehman Medical Institute (RMI) Peshawar from March 2013 to March 2015. Patients included 37 males and 32 females with age range of 55.3±13.73 years. All the patients who had been diagnosed with ESCC on endoscopic biopsy had undergone esophageal resection for malignancy, were included in the study. Patients who had history of EC other than ESCC, had irresectable tumors and those who already had received chemotherapy or radiotherapy were excluded from the study. Patients included in the study were interviewed, after obtaining written consent, to record information regarding age, sex, occupation, address, level of education and personal habits like use of naswar, smoking, use of alcohol, intake of hot beverages / raw fruits / vegetables and the level of proteins in typical diet. For the purpose of staging, CT scan was done and reports of the patients enrolled in the study were collected. In the resected esophagus, site and size of the tumor was recorded. Surgical specimens were collected in 10% buffered formalin. Specimens were grossed and cut into sections which included macroscopically normal esophageal mucosa (n = 40, at a distance of around 5 cm from the tumor), adjacent dysplastic mucosa (n = 19), tumor tissue (n = 69) and any lymph nodes present in the resected specimen. Tissue processing was done for further histopathological evaluation with Haematoxylin and Eosin (H & E) staining to determine the type of tumor, grade, depth of invasion and relevant metastatic lesion in the retrieved lymph nodes, to stage the disease according to CAP protocol 2016 (AJCC staging). [16]. The tumor tissue, dysplastic tissue and normal healthy mucosa were further processed for immuno-histochemical staining with a COX-2 biomarker. Clinico-histopathological results were correlated with COX-2 immunoexpression profile.

Immuno-staining with COX-2 antibody

Immuno-histochemical analysis was performed on representative blocks of every ESCC patient including the normal mucosa, dysplastic mucosa (wherever available) and corresponding tumor tissue showing maximum cellularity. Formalin fixed paraffin embedded 3–4 μ m thick sections of tissues were placed on salinized slides. The sections were de-paraffinized with xylene and rehydrated with descending series of alcohol and subsequently washed with distilled water. For antigen retrieval, de-paraffinized slides were incubated in citrate buffer with pH 6 in a microwave for 20 minutes. Endogenous peroxidase activity was blocked by placing 3% Hydrogen peroxidase on the slides after rinsing the slides with Phosphate Buffer Saline (PBS). Sections were then incubated with commercially available mouse monoclonal antibody to COX-2, clone CX 294 (Dako, Denmark) for 30 minutes, and then treated with secondary



antibody i.e. Flex HRP. After further washing, Diaminobenzidine Tetrachloride (DAB) chromogen was added. Slides were counterstained with Haematoxylin and subsequently washed. The immuno-stained slides were assessed by two Histopathalogists independently. In case of conflicting opinion among the two histopathologists, the cases were reviewed again by a third histopathologist. Appropriate positive control (Smooth muscles of the same tissue) and negative control of the normal healthy mucosa of the same patient (where available) were run with each batch.

Scoring of tumor tissue (ESCC), corresponding CIS and normal healthy mucosa

In this study samples were scored semi-quantitatively by light microscopy with 40x magnification, considering the proportion of stained cells and intensity of staining. In all the cases, 5 High Power Fields (HPF) of representative areas of neoplastic squamous epithelial cells were selected and a minimum of 800–900 cells were counted manually [22]. Proportion of stained cells were scored as 0 (0%), 1(1%), 2(1–10%), 3(11–33%) 4(34–66%), 5(>66%) respectively [23]. Staining intensity was assessed on a scale 0 (negative), 1+ (weak), 2+ (moderate) and 3+ (strong) as reported in other studies [15, 18, 24]. Immuno-histochemical total score (histoscore) was determined with the product of intensity and proportion score. This histoscore has a possible range of 0–15. As reported by Binghua; median was used as a cutoff value for classification of patients into low and high expression [25]. Median of the score was generated independently in tumor tissue, CIS and normal corresponding tissue using SPSS version 20. The histoscore above cutoff value of 6 was categorized as strong expression and equal to or below it as low expression or as negative. The ESCC was compared independently with the corresponding CIS and normal tissue.

Statistical analysis

SPSS version 20 was used for data entry and statistical analysis. To generate the confidence interval of ESCC, corresponding dysplastic (CIS) and normal healthy mucosa with the biomarker *COX-*2 expression, ANOVA Test was applied. Pearson's Chi-square test was applied to assess the correlation of the clinico-pathological variables like age, Pakistani and Afghan population, unhealthy habits i.e. smoking and using naswar, intake of hot beverages and dietary habits, tumor size, pathologic grade, depth of invasion, lymph node metastasis and (AJCC) staging of the disease with *COX-*2 immuno-expression. Differences were found to be statistically significant with a *p*-value of <0.05 as reported in other studies [18].

Results

Clinico-pathological and immuno-histochemical analysis was carried out in ESCC patients to evaluate impact of risk factors in ESCC and COX-2 expression in different stages of cancer development; normal squamous epithelium of 40 patients, dysplastic tissue (CIS) of 19 patients and invasive ESCC of 69 corresponding patients. Out of 69 patients of ESCC, 46 (67%) were users of Naswar (Table 1). Moreover among users, 87% were Afghans and 57% were Pakistani (Fig 1). Out of 69 patients, 67% were Pakistani and 33% were Afghans. Mean age of patients at the time of diagnosis was 55.3 \pm 13.73 years (range 26-85years), 41% were \leq 50 years of age and 59% were more than 50 years of age, consisting of 54% males and 46% females (with a male to female ratio of 1.7:1). In this study we found that dysphagia is the most common complaint in all the patients both for solid and liquid food. Low socioeconomic status was observed in 99% of patients. All the patients belonged to labor class and were mostly consuming vegetables and low protein diet regularly. Rest of the risk factors like smoking, taking alcohol and



Table 1. Frequency of naswar use in esophageal squamous cell carcinoma in Khyber Pakhtunkhwa region of Pakistan.

Tissue type	Na	Total	
	User: N (%)	Non-user: N (%)	N (%)
ESCC	46 (67)	23 (33)	69 (100)

ESCC: Esophageal squamous cell carcinoma.

https://doi.org/10.1371/journal.pone.0205508.t001

consumption of hot beverages was studied which showed no significant correlation with clinco-pathological parameters.

In the current study COX-2 expression in ESCC patients was investigated. In this study out of 69 ESCC patients, strong COX-2 expression was observed in 67% of the tumor tissue of ESCC patients whereas negative COX-2 expression was observed in 33% of patients including both the 80% true negative and 20% weakly positive (Fig 2). In neoplastic epithelial cells immuno-staining was predominant in the peripheral region of the tumor nest compared to the inner cells. High grade dysplasia was found only in 28% of patients; macroscopically the tissue CIS turned out to be mostly tumor which was expected. Among these, 79% showed intense staining with COX-2 in upper $2/3^{\rm rd}$ of dysplastic epithelium while the basal layer was faintly stained (Fig 3A and 3B) and negative expression was observed in 21% of the patients. High expression of COX-2 in CIS tissues (n = 19/69) may be due to relatively small number of paired samples of dysplastic change (CIS) compared to total number of samples of ESCC tissues. Normal healthy mucosa in 40 (100%) of these patients was negative for COX-2 expression.

The correlation of *COX*-2 expression in normal healthy mucosa, corresponding CIS and ESCC was determined using ANOVA test, the comparison of mean difference, significant *p*-value and CI among all the three tissues is shown in Tables 2 and 3. The *COX*-2 immnuno-expression in normal healthy mucosa compared with CIS tissue was significantly different with the mean difference of -9.529, *p*-value 0.001 and 95% (-9.38 to -5.36) CI. Same significant differences were observed when normal tissues were compared with ESCC with the mean

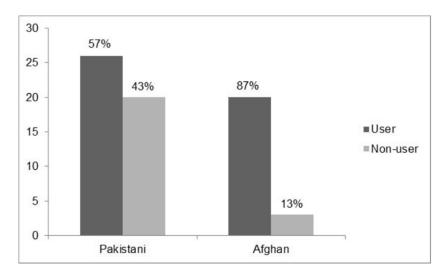

Fig 1. Use of naswar in Pakistani and Afghan patients suffering from esophageal squamous cell carcinoma (ESCC).

https://doi.org/10.1371/journal.pone.0205508.g001

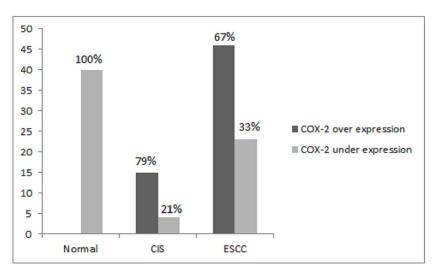

Fig 2. Expression of COX-2 in normal healthy mucosa, CIS and ESCC.

https://doi.org/10.1371/journal.pone.0205508.g002

Table 2. COX-2 IHC Score using ANOVA between groups.

COX-2 IHC Score					
	Sum of Squares	df	Mean Square	F	p-value
Between Groups	1758.16	2	879.078	48.294	0.001

df: degree of freedom, F: ratio of means square.

https://doi.org/10.1371/journal.pone.0205508.t002

difference of -7.370, p-value 0.001, 95% CI of (-9.05–5.69). When the CIS was compared with ESCC, the mean difference was -2.159 with the p-value 0.128 and CI (-4.6 to -4.78) and the difference was insignificant (Table 3).

Strong immuno-expression of COX-2 was observed in 71% of patients in the age group \leq 50 years as compared to 63% of the patients in the age group >50 years. However, with p-value \geq 0.05, the results are statistically insignificant. High expression of COX-2 was seen in 65% user of naswar and 70% among non-users, though the results are statistically

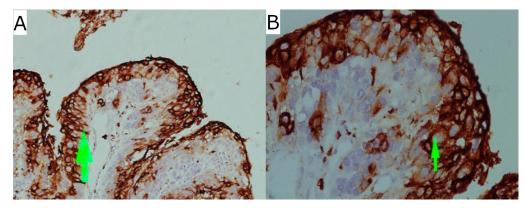

Fig 3. Immuno-histochemical expression of *COX-***2 in carcinoma in situ.** Staining (membranous and cytoplasmic) in upper 2/3rd of mucosa (green arrow head) (A) at low power magnification (10x) (B) at high power magnification (40x).

https://doi.org/10.1371/journal.pone.0205508.g003



Table 3. COX-2 IHC Score Tukey HSD: Multiple comparisons.

Dependent Variable: COX-2 IHC Score Tukey HSD						
(I) Tissue type	(J)Tissue type	Mean Difference (I-J)	p-value	95% Confidence Interval		
				Lower Bound	Upper Bound	
	CIS	-9.529*	0.001	-12.35	-6.71	
Normal	ESCC	-7.370*	0.001	-9.38	-5.36	
	Normal	9.529*	0.001	6.71	12.35	
CIS	ESCC	2.159	0.128	-0.46	4.78	
	Normal	7.370*	0.001	5.36	9.38	
ESCC	CIS	-2.159	0.128	-4.78	0.46	

CIS, Carcinoma in situ; ESCC, Esophageal squamous cell carcinoma.

https://doi.org/10.1371/journal.pone.0205508.t003

insignificant (Table 4). The tumor size of 1–3 cm, 3–7 cm and >7 cm showed strong immuno-expression in 73%, 63% and 69% of the patients respectively, with insignificant p-value. No significant correlation was noted with varying grades of disease, depth of invasion and lymph node metastasis. Mild increase in the expression of COX-2 is observed with advancing stage of the disease albeit insignificant (Table 4).

Discussion

ESCC is one of most lethal malignancies with dismal prognosis. Studies are required to develop specific marker for targeted personalized therapy of ESCC. Increased prostanoid activity is a well-recognized characteristic of gastrointestinal, breast and lung malignancies [23, 26]. Expression of COX-2 has not been explored in ESCC and its association with clinico-pathological parameter is still not properly elucidated. Very few studies have investigated biomarker expression of COX-2 in ESSC. These have reported increased expression of COX-2 in ESCC, deduced through immuno-histochemical staining [27]. Study of the expression pattern of COX-2 in ESCC is important to evaluate the role of this gene in the development of cancer and to determine whether COX-2 selective inhibitors would be beneficial for the targeted therapy or not.

We conducted this study to observe the impact of risk factors in ESCC and to analyze the expression of *COX-2* biomarker in ESCC. Mean age at the time of diagnosis in this study was 55 years while a study from Scotland showed median age at the time of diagnosis as 72 years [28]. This indicates the incidence of ESCC in younger patients in this study, which may have an association with worse prognosis [28]. Though no tumor registry exists in Pakistan, we observed high prevalence of ESCC both in local Pushtoons of KP and Afghans in relation to various demographic characteristics. At other places within Pakistan even higher prevalence has been reported; only Karachi-south coastal city accounts for 5% of all the cancers in Pakistan. Quetta is a city in Northern Pakistan where ESCC is the third most common cancer in men. It is noteworthy that the province of KP and the Quetta city are in close proximity to Afghanistan and Iran where this disease is endemic [28].

In our study all male patients were either farmers or laborers while female patients were mostly housewives. Most of the patients are from socioeconomic deprived areas, the rural areas of KP and Afghanistan. Other studies have also reported that ESCC is higher in socioeconomically deprived localities [8].

There is limited published data that have investigated the impact of naswar in ESCC in Pakistan especially in KP [29]. This study highlights the frequency of naswar in high risk

^{*} Mean difference is significant at the 0.05 level.



Table 4. Correlation of COX immuno-histochemical expression with clinico-pathological parameters.

Clinico-pathological	parameters	Negative expression	Overexpression	Total	p-value
		N (%)	N (%)	N (%)	1
Age	<50	8 (29)	20 (71)	28(100)	0.488
Ü	>50	15 (37)	26 (63)	41(100)	
				69 (100)	
origin	Pakistan	13 22)	33 (78)	46(100)	0.206
	Afghan	10 (25)	13 (75)	23(100)	
				69 (100)	
Naswar	User	16 (35)	30 (65)	46 (100)	0.718
	Nonuser	7 (30)	16 (70)	23(100)	
				69 (100)	
Smoking	Yes	7 (27)	19 (73)	26(100)	0.38
	No	16 (37)	27 (63)	43(100)	
				69 (100)	
Tumor size (cm)	3-Jan	3 (25)	9 (75)	12(100)	0.74
	3.1-7	15 (37)	26 (63)	41(100)	
	>7	5 (31)	11 (69)	16 (100)	
				69 (100)	
Tumor grade	I	9 (35)	17 (65)	26 (100)	0.588
	II	10 (38)	16 (62)	26 (100)	
	III	4 (24)	13 (76)	17(100)	
				69 (100)	
Stage	1	8 (36)	14 (64)	22 (100)	0.541
	2	9 (39)	14 (61)	23 (100)	
	3	6 (29)	15 (71)	21 (100)	
	4	0 (00)	3 (100)	3 (100)	
				69 (100)	
L.N invasion	NX	8(40)	12 (60)	20 (100)	0.547
	N0	10 (38.5)	16 (61.5)	26 (100)	
	N1(1-2)	4 (21)	15(79)	19 (100)	
	N2 (3-6)	1 (25)	3 (75)	4 (100)	
				69 (100)	
Depth of invasion	T1	0(0)	2 (100)	2(100)	0.583
	T2	14 (33)	28 (66)	42(100)	
	T3, T4	9(36)	16 (54)	25(100)	

Key: ESCC, Esophageal Squamous Cell Carcinoma; L.N, Lymph Node; NX, cannot be assessed; N0, no regional lymph node metastasis; N1, regional lymph node metastasis involving 1–2 lymph node; N2, regional lymph node metastasis involving 3–6 lymph node; N, Number; T1, tumor invades lamina propria or submucosa; T2, tumor invades muscularis propria; T3, tumor invades adventitia; T4, tumor invades adjacent structures; Tumor grade, (I: well differentiated, II: moderately differentiated, III: Poorly differentiated, According to AJCC Staging).

https://doi.org/10.1371/journal.pone.0205508.t004

population of KP. Majority of our patients use tobacco in different forms like dipping snuff (naswar) as pinch which is placed under the lip between the gingival and buccal mucosa, snuff inhalation and eating naswar. All naswar users were using naswar as pinch, 8–10 times/day for a long period of time since the age of adolescence. Out of 69 patients of ESCC in our sample, 46 (67%) were users of naswar (Table 1), which is consistent with other published data



[12, 30]. Although use of naswar was greater in patients suffering from ESCC but we could not identify it as risk factor because normal individuals (non ESCC) were not included in this study for comparison. Major carcinogenic constituents of naswar/snuff are N-nitrosamine and nitrites. Others include cadmium, lead, polonium, formaldehyde and phenolic compounds [13, 14]. ESCC may have an association with intensity, duration and cumulative amount of snuff used. Concentration of N-nitrosamine and nitrites increases in fire and air cured processing of loose tobacco leaves. Method of processing of snuff has not been elucidated in this study. Our study deduced that naswar use by the patients in KP and Afghan may be a risk factor of ESCC.

Drinking alcohol is typically not practiced in this part of the world, which is one of the major risk factor in other high risk regions. Almost all of the patients in our study were primarily vegetarians and were not taking hot beverages or spicy food, rather they consumed animal protein, or fruits occasionally. This finding is different from the results reported in other studies, showing a low intake of vegetables (fiber diet) as high risk factor for ESCC [1].

The concept of cancerization in epithelial malignancies was first proposed by Slaughter in 1953. It was proposed that genetic alteration in the progenitor/stem cells results in monoclonal unit of altered cells in the lesion. Expansion of these genetically transformed cells acquires further alteration in the contiguous field replacing the normal mucosa in the pre-neoplastic (dysplastic) lesion [31, 32]. *COX-*2 enzyme overexpression has been noticed in the early pre-neoplastic field of ESCC [33].

Staining pattern of *COX*-2 in CIS (Fig 3A and 3B) and ESCC (Fig 4A and 4B] was both cytoplasmic and membranous. In some of the cases, staining was seen in the cells at the periphery of the tumor cell nests, suggesting that *COX*-2 may be associated with the proliferation of the tumor cells. In some studies, it was revealed that a high expression of *COX*-2 was associated with tumor proliferation and carcinogenesis [27, 34].

This study, using intensity of staining and percentage of stained tumor cells in all the tissue types, found variance of expression in ESCC, CIS and normal healthy mucosa (Table 2). Correlation of gene expression distinguished clearly the tumor and CIS tissue from the non-tumor tissue. Strong COX-2 overexpression was found in 79% of dysplastic mucosa (CIS) and 67% of corresponding invasive ESCC compared to negative expression in normal esophageal mucosa (Fig 2). This suggests that expression of COX-2 may have a pivotal role in the progression of epithelial cell transformation to dysplastic epithelium and invasive cancer in esophageal mucosa. Our findings support the study of Naoki Hashimoto and Zimmermann [20, 21], who

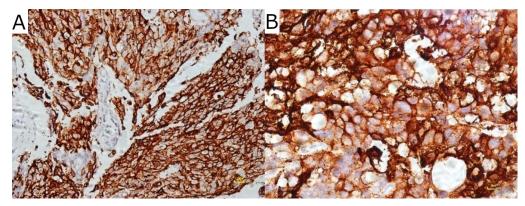

Fig 4. Immuno-histochemical expression of *COX-***2 in esophageal squamous cell carcinoma.** Staining (membranous & cytoplasmic) (A) at low power magnification (10x). (B) at high power magnification [40x].

https://doi.org/10.1371/journal.pone.0205508.g004



also noticed immuno-expression of COX-2 in ESCC in 91% of the cases and suggested that COX-2 derived prostaglandin plays an important role in the regulation and proliferation of tumor cells [20, 21]. Similarly, in the study of Cui COX-2 immuno-expression was noticed in 67% of the ESCC patients. However, the results of that study indicated that COX-2 expression was significantly associated with lymph node metastasis and a poor degree of differentiation [35]. While in another study of Hu et al [18] strong expression was found in 3/4th of the ESCC individuals. These values are quite high than what we found in our study. The variance in the findings could be due to a different sample size and a different ethnicity background of the patients. Out of 46 positive cases of COX-2 expression, corresponding dysplastic epithelium was seen in 19 patients. Out of these 19 patients, in 80%, the upper 2/3rd showed 3+ intensity of staining (Fig 3A and 3B). These results of dysplastic epithelium are different from other studies, in which mostly basal cells or all the dysplastic cells show COX-2 overexpression [23]. Another interesting finding in our study is that high grade dysplasia/carcinoma in-situ (CIS) associated with invasive tumor was intensely stained in 80% of the dysplastic epithelium. This suggests that COX-2 overexpression can also be detected in the early stage of the disease. COX-2 overexpression was also noticed in dysplastic and ESCC tissue in the study of Yu, 2004 [33] compared with normal mucosa, which supports the theory of pre-neoplastic field of cancerization introduced by slaughter in 1953. These results are concordant with the studies carried out by Zhi et al., (2005) [27] and Majidi et al., (2014) [23]. We deduced from our findings that COX-2 expression plays an important role in the progression of the disease that would help the patients to be diagnosed and treated in the early stages of the disease.

A large number of patients below the age of 50 years were found with a high expression of COX-2 which may be associated with the prognosis of the disease. Alidina [28] found that ESCC at the age \leq 55 years influence survival. Those findings are in contrast to the findings of Hu et al [18] who found a high expression of COX-2 in patients aged 50 years or more. Patients of ESCC enrolled in our study showed increase frequency of naswar use. No significant difference of COX-2 expression was noticed among naswar user and nonusers. Though consumption of alcohol is considered as a risk factor in some studies [1], however, our patients had no history of consumption of alcohol. Similarly, smoking history was also correlated but p-values were not significant. Relevant literature also suggests that in less developed countries, smoking does not play a role in high prevalence of ESCC [17].

There was no significant statistical difference found with increasing tumor size, varying grades, lymph node invasion, and depth of invasion, stage of the disease and their expression of *COX-2* (Table 4). The lack of overexpression of *COX-2* with statistically insignificant clinico-pathological variables could be due to lesser number of cases in our study. Our results are similar to those reported by Kuo et al [34] who also found that overexpression of *COX-2* was associated with fewer metastasis and less advanced malignancy. Whereas our results are not consistent with the findings of other studies [27, 36–39], showing *COX-2* overexpression was significantly associated with the tumor invasion and disease stage.

In several other studies it was noticed that *COX*-2 promotes proliferation, angiogenesis and inhibits apoptosis [40]. In current study, overexpression of *COX*-2 in CIS and ESCC tissue may be associated with the progression of the disease. Our findings suggest that *COX*-2 can be used as a potential predictive biomarker. In addition to this, selective inhibitors of *COX*-2 like non-steroidal anti-inflammatory drugs could possibly play a role in the prevention of such malignancies [17].

Two limitations of this study are noteworthy. First, sample size of this study is relatively small, to assess the correlation of *COX*-2 expression with the clinico-pathological parameters. Second, normal individuals i.e. those not suffering from cancer, and use naswar were not



included in the study. Therefore we could not establish a link whether naswar is a risk factor, even though a large number of patients were found to be using naswar.

Conclusion

Naswar use is more common in patients of ESCC in the KP province of Pakistan and is even more prevalent in the neighboring Afghanistan. We observed high prevalence of ESCC despite the high use of vegetable diet and non-use of spicy food and hot beverages. High occurrence of this disease demands aggressive measures to prevent the incidence of this disease. It also highlights the need for improved public health practices to reduce the addiction to tobacco and snuffing. The cohort 23–85 years shows statistically significant difference in expression of COX-2 gene in ESCC and CIS tissue sample compared with normal healthy mucosa. Overexpression of COX-2 is positively associated with ESCC. Further studies on a larger scale are needed to confirm the prognostic and predictive value of COX-2 in this high risk population. High expression of COX-2 in ESCC may be potentially beneficial using COX-2 inhibitors.

Supporting information

S1 Table. SPSS data spread sheet for IHC expression of COX-2. (SAV)

Author Contributions

Conceptualization: Shahida Tasneem, Muhammad Tahir Sarwar, Jawad Ahmed, Shahid Pervez.

Data curation: Shahida Tasneem, Muhammad Rizwan Bashir, Hamid Hussain.

Formal analysis: Shahida Tasneem, Hamid Hussain.

Funding acquisition: Shahida Tasneem.

Investigation: Shahida Tasneem.

Methodology: Shahida Tasneem, Muhammad Tahir Sarwar, Shahid Pervez.

Project administration: Muhammad Tahir Sarwar.

Supervision: Muhammad Tahir Sarwar.

Validation: Shahida Tasneem.
Visualization: Shahida Tasneem.

Writing - original draft: Shahida Tasneem.

Writing – review & editing: Shahida Tasneem, Muhammad Tahir Sarwar, Jawad Ahmed, Shahid Pervez.

References

- Badar F, Anwar N, Mahmood S. Geographical variation in the epidemiology of esophageal cancer in Pakistan. Asian Pac J Cancer Prev. 2005; 6(2):139–42. PMID: <u>16101322</u>
- Zhang H-Z, Jin G-F, Shen H-B. Epidemiologic differences in esophageal cancer between Asian and Western populations. Chinese journal of cancer. 2012; 31(6):281. https://doi.org/10.5732/cjc.011. 10390 PMID: 22507220
- Chen M-Q, Xu B-H, Zhang Y-Y. Analysis of prognostic factors for esophageal squamous cell carcinoma with distant organ metastasis at initial diagnosis. Journal of the Chinese Medical Association. 2014; 77 (11):562–6. https://doi.org/10.1016/j.jcma.2014.05.014 PMID: 25238711



- 4. Mirinezhad SK, Somi MH, Jangjoo AG, Seyednezhad F, Dastgiri S, Mohammadzadeh M, et al. Survival rate and prognostic factors of esophageal cancer in east Azerbaijan province, North-west of Iran. Asian Pacific Journal of Cancer Prevention. 2012; 13(7):3451–4. PMID: 22994776
- Wang F, Xuan X-Y, Yang X, Cao L, Pang L-N, Zhou R, et al. Stathmin is a marker of progression and poor prognosis in esophageal carcinoma. Asian Pacific journal of cancer prevention: APJCP. 2014; 15(8):3613–8. PMID: 24870766
- Lin Y, Totsuka Y, He Y, Kikuchi S, Qiao Y, Ueda J, et al. Epidemiology of esophageal cancer in Japan and China. Journal of epidemiology. 2013; 23(4):233–42. https://doi.org/10.2188/jea.JE20120162 PMID: 23629646
- Ashktorab H, Nouri Z, Nouraie M, Razjouyan H, Lee EE, Dowlati E, et al. Esophageal carcinoma in African Americans: a five-decade experience. Digestive diseases and sciences. 2011; 56(12):3577–82. https://doi.org/10.1007/s10620-011-1853-1 PMID: 21847566
- Coupland V, Lagergren J, Konfortion J, Allum W, Mendall M, Hardwick R, et al. Ethnicity in relation to incidence of oesophageal and gastric cancer in England. British journal of cancer. 2012; 107(11): 1908–14. https://doi.org/10.1038/bjc.2012.465 PMID: 23059745
- 9. Jamal S. Esophageal Cancer in Pakistan. PAFMJ. 2010; 60.
- Vaiphei K, Sinha SK, Kochhar R. Comparative analysis of Oct4 in different histological subtypes of esophageal squamous cell carcinomas in different clinical conditions. Asian Pac J Cancer Prev. 2014; 15(8):3519–24. PMID: 24870750
- Bhurgri Y, Bhurgri A, Nishter S, Ahmed A, Usman A, Pervez S, et al. Pakistan-country profile of cancer and cancer control 1995–2004. Journal of the Pakistan Medical Association. 2006; 56(3):124. PMID: 16696512
- Dar NA, Bhat GA, Shah IA, Iqbal B, Makhdoomi MA, Nisar I, et al. Hookah smoking, nass chewing, and oesophageal squamous cell carcinoma in Kashmir, India. British journal of cancer. 2012; 107(9): 1618–23. https://doi.org/10.1038/bjc.2012.449 PMID: 23033008
- Janbaz KH, Qadir MI, Basser HT, Bokhari TH, Ahmad B. Risk for oral cancer from smokeless tobacco. Contemporary oncology. 2014; 18(3):160–4. https://doi.org/10.5114/wo.2014.40524 PMID: 25520574
- Lyon. smokeless tobacco and some tobacco specific N-Nitrosamines. IARC WORKING GROUP ON THE EVALUATION OF CARCINOGENIC RISKS TO HUMANS:. 89: WHO IARC; 2007.
- 15. Kim GY, Lim S-J, Kim YW. Expression of HuR, COX-2, and survivin in lung cancers; cytoplasmic HuR stabilizes cyclooxygenase-2 in squamous cell carcinomas. Modern Pathology. 2011; 24(10):1336–47. https://doi.org/10.1038/modpathol.2011.90 PMID: 21572400
- 16. pathologist CoA. Protocol for the Examination of Specimens From Patients With Carcinoma of the Esophagus. Protocol applies to all carcinomas of the esophagus, including esophagogastric junction carcinomas Well-differentiated neuroendocrine tumors (carcinoid tumors) are not included. USA: College of American pathologist: 2016.
- Roelofs HM, Te Morsche RH, van Heumen BW, Nagengast FM, Peters WH. Over-expression of COX-2 mRNA in colorectal cancer. BMC gastroenterology. 2014; 14(1):9005.
- 18. Hu D, Zhang M, Wang S, Wang Z. High expression of cyclooxygenase 2 is an indicator of prognosis for patients with esophageal squamous cell carcinoma after Ivor Lewis esophagectomy. Thoracic cancer. 2016; 7(3):310–5. https://doi.org/10.1111/1759-7714.12329 PMID: 27148416
- Devesa SS, Blot WJ, Fraumeni JF. Changing patterns in the incidence of esophageal and gastric carcinoma in the United States. Cancer. 1998; 83(10):2049–53. PMID: 9827707
- Hashimoto N. Expression of COX2 and p53 in Rat Esophageal Cancer Induced by Reflux of Duodenal Contents. ISRN Gastroenterol. 2012; 2012:914824. https://doi.org/10.5402/2012/914824 PMID: 22272378
- Zimmermann KC, Sarbia M, Weber AA, Borchard F, Gabbert HE, Schror K. Cyclooxygenase-2 expression in human esophageal carcinoma. Cancer Res. 1999; 59(1):198–204. PMID: 9892207
- Chakhachiro ZI, Saliba RM, Okoroji GJ, Korbling M, Alousi AM, Betul O, et al. Cytarabine, Ki-67, and SOX11 in patients with mantle cell lymphoma receiving rituximab-containing autologous stem cell transplantation during first remission. Cancer. 2013; 119(18):3318–25. https://doi.org/10.1002/cncr.28219 PMID: 23775587
- Seyedmajidi M, Shafaee S, Siadati S, Khorasani M, Bijani A, Ghasemi N. Cyclo-oxygenase-2 expression in oral squamous cell carcinoma. Journal of cancer research and therapeutics. 2014; 10(4):1024. https://doi.org/10.4103/0973-1482.138205 PMID: 25579548
- Lian Y, Niu X, Cai H, Yang X, Ma H, Ma S, et al. Clinicopathological significance of c-MYC in esophageal squamous cell carcinoma. Tumor Biology. 2017; 39(7):1010428317715804. https://doi.org/10.1177/1010428317715804 PMID: 28671049



- Li B, Feng W, Luo O, Xu T, Cao Y, Wu H, et al. Development and Validation of a Three-gene Prognostic Signature for Patients with Hepatocellular Carcinoma. Scientific Reports. 2017; 7(1):5517. https://doi. org/10.1038/s41598-017-04811-5 PMID: 28717245
- Asting AG, Caren H, Andersson M, Lonnroth C, Lagerstedt K, Lundholm K. COX-2 gene expression in colon cancer tissue related to regulating factors and promoter methylation status. BMC cancer. 2011; 11:238. https://doi.org/10.1186/1471-2407-11-238 PMID: 21668942
- Zhi H, Wang L, Zhang J, Zhou C, Ding F, Luo A, et al. Significance of COX-2 expression in human esophageal squamous cell carcinoma. Carcinogenesis. 2005; 27(6):1214–21. https://doi.org/10.1093/ carcin/bgi304 PMID: 16352617
- 28. Alidina A, Gaffar A, Hussain F, Islam M, Vaziri I, Burney I, et al. Survival data and prognostic factors seen in Pakistani patients with esophageal cancer. Ann Oncol. 2004; 15(1):118–22. PMID: 14679130
- 29. Akhtar S, Sheikh AA, Qureshi HU. Chewing areca nut, betel quid, oral snuff, cigarette smoking and the risk of oesophageal squamous-cell carcinoma in South Asians: a multicentre case—control study. European Journal of Cancer. 2012; 48(5):655–61. https://doi.org/10.1016/j.ejca.2011.06.008 PMID: 21733677
- 30. Abdul M K Oral snuff and carcinoma esophagus. GJM Sciences. 2009; 7:58–61.
- **31.** Elston DM. When Is a Skin Cancer a Cancer: The Histopathologist's View. Non-Surgical Treatment of Keratinocyte Skin Cancer: Springer; 2010. p. 9–14.
- Braakhuis BJ, Tabor MP, Kummer JA, Leemans CR, Brakenhoff RH. A genetic explanation of Slaughter's concept of field cancerization: evidence and clinical implications. Cancer research. 2003; 63(8): 1727–30. PMID: 12702551
- YU HP, SHI LY, LU WH, SU YH, LI YY, XU SQ. Expression of cyclooxygenase-2 (COX-2) in human esophageal cancer and in vitro inhibition by a specific COX-2 inhibitor, NS-398. Journal of gastroenterology and hepatology. 2004; 19(6):638–42. https://doi.org/10.1111/j.1440-1746.2004.03345.x PMID: 15151617
- **34.** KT K. Clinicopathological significance of cyclooxygenase-2 overexpression in esophageal squamous cell carcinoma. Ann Thorac surg, 2003; 76: 909–14. Ann Thorac surg, 2003; 76:909–14. PMID: 12963227
- **35.** Cui Y, Dong C, Wu B-Q, Duan X-C, Shi G, Gong M, et al. Expression of cyclooxygenase-2, vascular endothelial growth factor, and epidermal growth factor receptor in Chinese patients with esophageal squamous cell carcinoma. Journal of cancer research and therapeutics. 2015; 11(5):44.
- **36.** Alici S, Ugras S, Bayram I, Izmirli M. Prognostic factors and COX-2 expression in advanced stage esophageal squamous cell carcinoma. Advances in therapy. 2006; 23(5):672–9. PMID: 17142201
- 37. Takatori H, Natsugoe S, Okumura H, Matsumoto M, Uchikado Y, Setoyama T, et al. Cyclooxygenase-2 expression is related to prognosis in patients with esophageal squamous cell carcinoma. European Journal of Surgical Oncology (EJSO). 2008; 34(4):397–402.
- Zhai XH, Yu JK, Lin C, Wang LD, Zheng S. Combining proteomics, serum biomarkers and bioinformatics to discriminate between esophageal squamous cell carcinoma and pre-cancerous lesion. J Zhejiang Univ Sci B. 2012; 13(12):964–71. https://doi.org/10.1631/jzus.B1200066 PMID: 23225851
- Huang J-X, Xiao W, Chen W-C, Lin M-S, Song Z-X, Chen P, et al. Relationship between COX-2 and cell
 cycle-regulatory proteins in patients with esophageal squamous cell carcinoma. World Journal of
 Gastroenterology: WJG. 2010; 16(47):5975.
- Shamma A, Yamamoto H, Doki Y, Okami J, Kondo M, Fujiwara Y, et al. Up-regulation of cyclooxygenase-2 in squamous carcinogenesis of the esophagus. Clin Cancer Res. 2000; 6(4):1229–38. PMID: 10778945