

ERRATUM

Open Access



Erratum to: Clinical evaluation of a nutraceutical diet as an adjuvant to pharmacological treatment in dogs affected by Keratoconjunctivitis sicca

Simona Destefanis^{1†}, Daniela Giretto^{2†}, Maria Cristina Muscolo^{3†}, Alessandro Di Cerbo^{4†}, Gianandrea Guidetti⁵, Sergio Canello⁵, Angela Giovazzino⁶, Sara Centenaro^{5*} and Giuseppe Terrazzano^{6,7}

Erratum

*n.b. The error described below was mistakenly carried forward by the production team handling this article, and thus was **not** the fault of the authors.*

The original version of this article [1] contained errors in Fig. 2 whereby Fig. 2b, c, d and e were missing the asterisks describing the P value relating to the difference in score between the 'Control' and 'Treatment' groups at the 'Post-treatment' stage.

The article has now been updated to incorporate the correct version of Fig. 2, which now displays these asterisks for each graph where appropriate.

The updated Fig. 2 can be seen below for reference.

Author details

¹Clinica Veterinaria Porta Venezia, via Lambro 12, 20121 Milan, Italy. ²Clinica Veterinaria Cartesio, viale Olanda 3B, Melzo, 20066 Milan, Italy. ³Ambulatorio Veterinario Canonica, via Canonica 36, 20154 Milan, Italy. ⁴School of Specialization in Clinical Biochemistry, "G. d'Annunzio" University, Chieti, Italy. ⁵Research and Development Department, SANYpet S.p.a., Bagnoli di Sopra, Padua, Italy. ⁶Department of Science, University of Basilicata, Via Sauro, 85, 85100 Potenza, Italy. ⁷Department of Translational Medical Sciences, University of Naples Federico II, Via Pansini, 5, 80131 Naples, Italy.

Received: 26 September 2016 Accepted: 29 September 2016

Published online: 05 December 2016

Reference

1. Destefanis S, Giretto D, Muscolo MC, Di Cerbo A, Guidetti G, Canello S, Giovazzino A, Centenaro S, Terrazzano G. Clinical evaluation of a nutraceutical diet as an adjuvant to pharmacological treatment in dogs affected by Keratoconjunctivitis sicca. *BMC Vet Res.* 2016;12:214. doi:10.1186/s12917-016-0841-2.

* Correspondence: sarac@forza10.com

†Equal contributors

⁵Research and Development Department, SANYpet S.p.a., Bagnoli di Sopra, Padua, Italy

Full list of author information is available at the end of the article



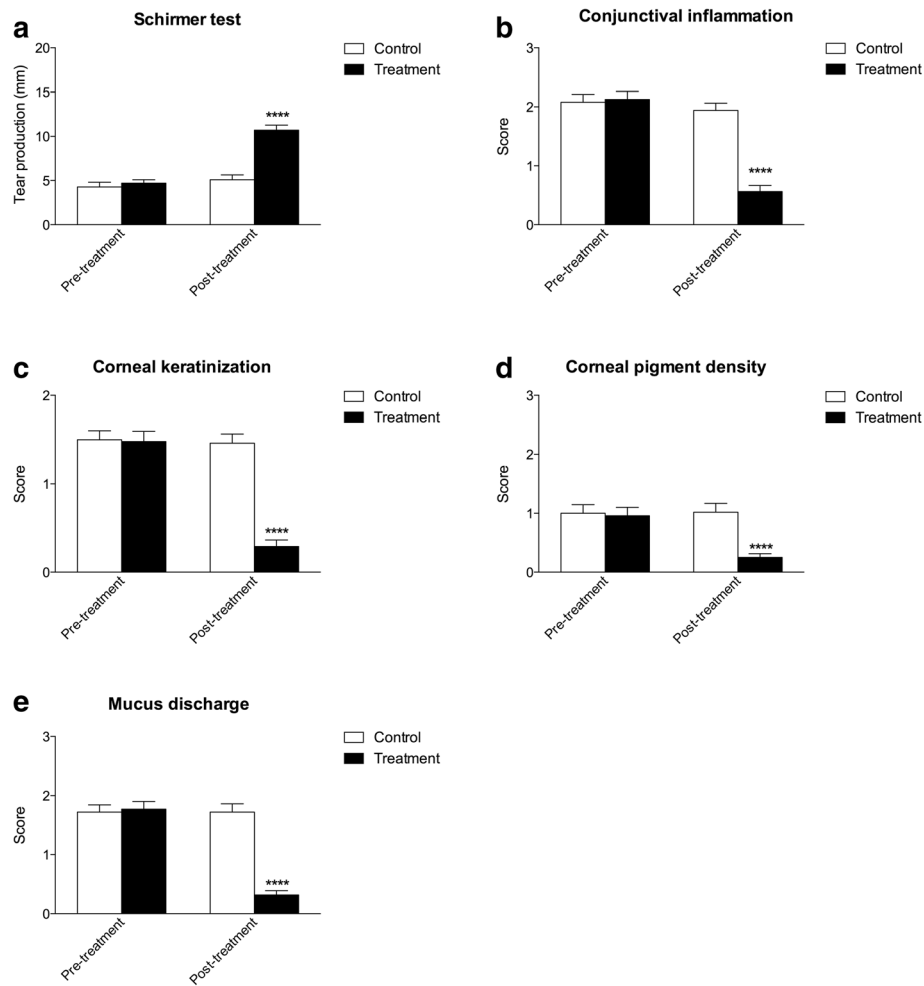

Fig. 2 **a** mean tear production (STT) in mm/min before and after 60 days treatment for ND and SD group, STT values resulted significantly increased ($****P < 0.0001$) in ND group at the end of treatment, **b** Mean conjunctival inflammation scores before and after 60 days treatment for ND and SD group, a significant decrease ($****P < 0.0001$) was observed in ND group at the end of the treatment; **c** mean corneal keratinization scores before and after 60 days treatment for ND and SD group, a significant decrease ($****P < 0.0001$) was observed in ND group at the end of the treatment; **d** mean corneal pigment density scores before and after 60 days treatment for ND and SD group, a significant decrease ($****P < 0.0001$) was observed in ND group at the end of the treatment; **e** mean mucus discharge scores before and after 60 days treatment for ND and SD group, a significant decrease ($****P < 0.0001$) was observed in ND group at the end of the treatment