

Since January 2020 Elsevier has created a COVID-19 resource centre with free information in English and Mandarin on the novel coronavirus COVID-19. The COVID-19 resource centre is hosted on Elsevier Connect, the company's public news and information website.

Elsevier hereby grants permission to make all its COVID-19-related research that is available on the COVID-19 resource centre - including this research content - immediately available in PubMed Central and other publicly funded repositories, such as the WHO COVID database with rights for unrestricted research re-use and analyses in any form or by any means with acknowledgement of the original source. These permissions are granted for free by Elsevier for as long as the COVID-19 resource centre remains active. Contents lists available at ScienceDirect



International Journal of Infectious Diseases



INTERNATIONAL SOCIETY FOR INFECTIOUS DISEASES

journal homepage: www.elsevier.com/locate/ijid

**Case Report** 

# Case report study of the first five COVID-19 patients treated with remdesivir in France



Marie Dubert<sup>a,1,\*</sup>, Benoit Visseaux<sup>b,c,1</sup>, Valentina Isernia<sup>a</sup>, Lila Bouadma<sup>c,d</sup>, Laurène Deconinck<sup>a</sup>, Juliette Patrier<sup>c,d</sup>, Paul-Henri Wicky<sup>c,d</sup>, Diane Le Pluart<sup>a</sup>, Laura Kramer<sup>e</sup>, Christophe Rioux<sup>a</sup>, Quentin Le Hingrat<sup>b,c</sup>, Nadhira Houhou-Fidouh<sup>b</sup>, Yazdan Yazdanpanah<sup>a,c</sup>, Jade Ghosn<sup>a,c,2</sup>, Francois-Xavier Lescure<sup>a,c,2</sup>

<sup>a</sup> AP-HP. Nord, Infectious and Tropical Diseases Department, Bichat-Claude Bernard University Hospital, Paris, France

<sup>b</sup> AP-HP. Nord, Virology Department, Bichat-Claude Bernard University Hospital, Paris, France

<sup>c</sup> University of Paris, French Institute for Health and Medical Research (INSERM), IAME, U1137, Team DesCID, Paris, France

<sup>d</sup> AP-HP. Nord, Medical and Infectious Diseases Intensive Care Unit, Bichat-Claude Bernard University Hospital, Paris, France

<sup>e</sup> AP-HP. Nord, Pharmacy Unit, Bichat-Claude Bernard University Hospital, Paris, France

#### ARTICLE INFO

Article history: Received 12 May 2020 Received in revised form 26 June 2020 Accepted 26 June 2020

Keywords: SARS-CoV-2 viral load Remdesivir Antiviral therapy Viral pneumonia Case reports

# ABSTRACT

Severe acute respiratory syndrome coronavirus 2 (SARS-CoV-2) has been identified as the virus responsible for the coronavirus disease 2019 (COVID-19) outbreak worldwide. Data on treatment are scare and parallels have been made between SARS-CoV-2 and other coronaviruses. Remdesivir is a broad-spectrum antiviral with efficient in vitro activity against SARS-CoV-2. Evidence of clinical improvement in patients with severe COVID-19 treated with remdesivir is controversial. The aim of this study was to describe the clinical outcomes and virological monitoring of the first five COVID-19 patients admitted to the intensive care unit of Bichat-Claude Bernard University Hospital, Paris, France, for severe pneumonia related to SARS-CoV-2 and treated with remdesivir. Quantitative reverse transcription PCR was used to monitor SARS-CoV-2 in blood plasma and the lower and upper respiratory tract. Among the five patients treated, two needed mechanical ventilation and one needed high-flow cannula oxygen. A significant decrease in SARS-CoV-2 viral load in the upper respiratory tract was observed in most cases, but two patients died with active SARS-CoV-2 replication in the lower respiratory tract. Plasma samples were positive for SARS-CoV-2 in only one patient. Remdesivir was interrupted before the initialy planned duration in four patients, two because of alanine aminotransferase elevations (3 to 5 normal range) and two because of renal failure requiring renal replacement. This case series of five COVID-19 patients requiring intensive care unit treatment for respiratory distress and treated with remdesivir, highlights the complexity of remdesivir use in such critically ill patients.

© 2020 The Author(s). Published by Elsevier Ltd on behalf of International Society for Infectious Diseases. This is an open access article under the CC BY license (http://creativecommons.org/licenses/by/4.0/).

Introduction

In December 2019, severe acute respiratory syndrome coronavirus 2 (SARS-CoV-2) was identified as responsible for the coronavirus disease 2019 (COVID-19) outbreak that started in China (Zhu et al., 2020). Treatment options investigated during previous severe acute respiratory syndrome (SARS) and Middle East respiratory syndrome (MERS) epidemics, both caused by other viruses of the *Betacoronavirus* genus (SARS-CoV-1 and MERS-CoV, respectively), have been proposed as possible therapeutic agents for SARS-CoV-2, with controversial results. These agents include ribavirin and interferon alpha 2b (IFN $\alpha$ -2b) (Martinez, 2020), lopinavir/ritonavir (Chu et al., 2004; Arabi et al., 2020), and hydroxychloroquine (Savarino et al., 2006; Chen et al., 2020; Gautret et al., 2020; Wang et al., 2020a).

Remdesivir, a nucleotide analogue prodrug with broadspectrum antiviral activity (Sheahan et al., 2017; Mulangu et al., 2019), has shown promising activity against SARS-CoV-2 in vitro (Wang et al., 2020a). Two case reports (Holshue et al., 2020; Kujawski et al., 2020) and a recent clinical study of 54 patients (Grein et al., 2020) showed encouraging results in COVID-19 patients. Conversely, a randomized study did not show any significant clinical benefit, although it probably lacked power (Wang et al., 2020b).

#### https://doi.org/10.1016/j.ijid.2020.06.093

1201-9712/© 2020 The Author(s). Published by Elsevier Ltd on behalf of International Society for Infectious Diseases. This is an open access article under the CC BY license (http://creativecommons.org/licenses/by/4.0/).

<sup>\*</sup> Corresponding author at: SMIT, Hôpital Bichat-Claude Bernard, 46 Rue Henri Huchard, 75018 Paris, France.

E-mail address: marie.dubert@aphp.fr (M. Dubert).

<sup>&</sup>lt;sup>1</sup> Marie Dubert and Benoit Visseaux contributed equally to this work as first authors.

<sup>&</sup>lt;sup>2</sup> Jade Ghosn and Francois-Xavier Lescure contributed equally to this work as last authors.

Five patients were treated with compassionate-use remdesivir in our centre in Paris, France. Early findings in two of these patients have been described previously (Lescure et al., 2020). Here we describe the complete follow-up, drug tolerance, and virological monitoring of these five patients.

# **Case presentations**

## Participants and sources of data

All patients admitted to the Bichat-Claude Bernard University Hospital, Paris, France, between January 24 and March 1, 2020, diagnosed with COVID-19 and treated with remdesivir (Gilead Sciences), were enrolled. The indication criteria for compassionateuse remdesivir were defined by the French national regulatory authorities and French Ministry of Health: signs of severe illness at diagnosis or subsequent clinical worsening (respiratory symptoms or general signs). Since March 22, all patients requiring antiviral treatment have been enrolled in the Discovery Study (2020-000936-23). The Institutional Review Board of Bichat-Claude Bernard University Hospital approved this report and waived the need for informed consent from individual patients, due to the retrospective chart review design and absence of identifying images or personal/ clinical details that could compromise anonymity.

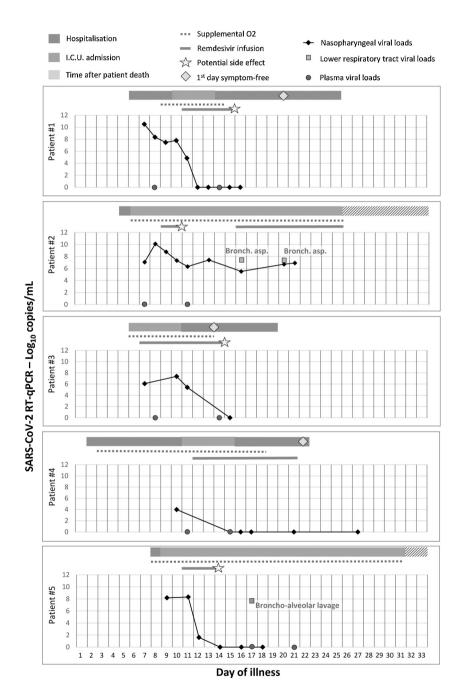

Figure 1. Clinical and viral evolution of the case patients.

For each patient, the type of hospital ward is indicated by the coloured rectangles, supplemental  $O_2$  requirement by the dashed blue line, and remdesivir infusion by the red line. Viral load is shown with black diamonds, nasopharyngeal swabs with a black line, lower respiratory tract samples (when available) with green squares, and plasma samples with red circles. The viral load was estimated by cycle threshold (Ct) values; the lower the Ct value, the higher is the viral load. A sample is negative above a Ct value of 40.

## Procedures

All patients received remdesivir via intravenous infusion with a loading dose of 200 mg and a maintenance daily dose of 100 mg for a maximum duration of 14 days. All nasopharyngeal and bronchoalveolar samples were collected in universal transport medium (Virocult, Sigma) and transported to the laboratory within 24 h. All quantitative reverse transcription PCR (RT-qPCR) tests were performed according to the World Health Organization recommended procedure (Corman et al., 2020) after extraction on MagNA Pure (Total NA Large Volume Kit, Roche Diagnostics) from 200 µl of transport medium and amplification on an ABI 7500 instrument (Life Technologies). Quantification was done using a standardized RNA transcript control obtained from the European Virus Archive programme. Bacterial and mycological investigations were conducted on a separate sample without virological transport medium using the usual procedures for bacterial growth. Bronchoalveolar lavage fluid was also tested with an multiplex PCR assay (FilmArray Pneumonia assay; BioFire, BioMérieux) for virus and bacteria detection, and by fungal culture with mass spectrometry identification for Aspergillus detection. All samples were processed in a biosafety level 3 laboratory (BSL3).

#### **Results (Figure 1)**

# Case 1

A 31-year-old Chinese male originating from Wuhan and reporting flu-like symptoms for 6 days was diagnosed with COVID-19 on January 24, 5 days after arriving in Paris. He was immediately hospitalized with mild lymphopenia  $(1.00 \times 10^9/l)$  and thrombocytopenia ( $1.46 \times 10^9/l$ ); there were no abnormalities on chest Xray. RT-qPCR on nasopharyngeal samples was positive, with a SARS-CoV-2 viral load (VL) of 10.5 log<sub>10</sub> copies/ml. On day 10 of illness, he was transferred to the intensive care unit (ICU) due to worsening oxygen saturation (PO<sub>2</sub> = 58 mmHg; low-flow nasal cannula 4 l/min) and bilateral ground-glass and alveolar opacities on chest computed tomography (CT) scan with no increase in VL. Remdesivir was started on January 29, 2020 (day 11 of illness) and was stopped on day 15, due to alanine aminotransferase (ALT) elevation (195 IU/l versus 46 IU/l before remdesivir administration) and the presence of a maculopapular rash. A rapid decline in VL from a cycle threshold (Ct) value of 27.6 to undetectability was observed on day 2 of remdesivir infusion. The skin and liver abnormalities improved within 3 days after discontinuing treatment. The patient was discharged on February 12.

# Case 2

An 80-year-old tourist originating from Hubei Province, with a past medical history of thyroid cancer, presented on January 25 with fever and diarrhoea of 4-day duration. A chest X-ray showed bilateral alveolar opacities, but he did not fulfil the COVID-19 case definition at that time. Airborne and contact precautions were observed and the diagnosis of COVID-19 was eventually made 3 days later. On January 26, acute respiratory failure with multiple organ failure triggered his admission to the ICU. Broad-spectrum antibiotic therapy was started and adapted for co-infection with a susceptible Acinetobacter baumannii (diagnosed by multiplex PCR and confirmed by tracheal aspirate culture) and Aspergillus flavus (tracheal aspirate culture). Remdesivir was started on January 29, but was discontinued on January 31, as the patient needed renal replacement therapy. The nasopharyngeal VL decreased from a Ct value of 21.0 before infusion to 28.9 on day 2 of infusion. A CT scan performed on January 31 showed bilateral alveolar condensations, ground-glass opacities, and pulmonary cysts. On February 5, because of the disease severity and the persistence of viral detection, remdesivir was re-initiated. Multiple organ failure persisted without any other co-infection identified. He died on February 14.

# Case 3

A 39-year-old male airport worker, who was obese (body mass index =  $33 \text{ kg/m}^2$ ) and had obstructive sleep approved syndrome, was diagnosed with severe COVID-19 and admitted to the ICU on February 26. He had had a cough and fever since February 21. He presented acute respiratory failure (PaO<sub>2</sub> = 74 mmHg; high-flow nasal cannula 40 l/min, 40%) and basal interstitial syndrome on chest X-ray. Remdesivir was started on February 27. Viral RNA levels increased slightly from a Ct value of 32.5 to 28.8 during the first 4 days of infusion, and started to decline on day 5 until undetectability. On March 1, he was referred to the infectious diseases ward, and he was weaned off oxygen on day 13 of illness. His VL was below the RT-qPCR limit of detection on day 14. Remdesivir was discontinued after eight administrations because of ALT elevation (116 IU/l versus 43 IU/l before remdesivir administration) and a maculopapular rash. These symptoms resolved 5 days after remdesivir discontinuation and the patient was discharged on day 20 of illness.

## Case 4

A 76-year-old French male, with a history of chronic kidney injury (creatinine 115  $\mu$ mol/l, normal range 50–70  $\mu$ mol/l), was admitted on February 22 due to a cough and fever of 24-h duration; he was transferred to our centre on February 26 after a diagnosis of COVID-19. The patient presented an SpO<sub>2</sub> of 92% on room air and showed posterior pulmonary ground-glass opacities on chest CT scan. On day 11 of illness, he was transferred to the ICU due to worsening oxygen saturation (PO<sub>2</sub> = 69 mmHg; low-flow nasal cannula 3 l/min). The nasopharyngeal VL was already very low at Ct 38.5, but remdesivir was initiated on March 3 and discontinued on March 12, as the SARS-CoV-2 VL was constantly negative; there were no side effects. The patient was weaned off oxygen on day 19 of illness and he was discharged on day 23.

#### Case 5

A 70-year-old male with a past medical history of chronic obstructive pulmonary disease was diagnosed with COVID-19 on March 1. He had had a cough and fever since February 23 while taking non-steroidal anti-inflammatory drugs for renal lithiasis. He was admitted to the ICU on March 2 with acute respiratory distress syndrome. Remdesivir was started on March 4 (day 11 of illness) and discontinued on March 6 because of acute kidney injury (creatinine level up to 396 µmol/l) needing renal replacement therapy. The VL in nasopharyngeal samples decreased significantly from Ct 26 to undetectability on day 2 of remdesivir infusion. However, the SARS-CoV-2 VL was detectable in bronchoalveolar lavage on March 10. Cefotaxime was initiated because of a Haemophilus influenzae respiratory co-infection. Nevertheless, he developed multiple organ failure and refractory acute respiratory distress syndrome despite prone positioning and adapted mechanical ventilation. Dexamethasone and lopinavir/ritonavir were started on March 12. He died on March 24 (day 31 of illness).

# Discussion

Of this case series of five COVID-19 patients requiring ICU treatment for respiratory distress and treated with remdesivir, three (patients 1, 3, and 4) had a favourable outcome despite the

initial respiratory severity. They were weaned off oxygen between day 14 and day 19 of illness and were discharged between day 20 and day 26 of illness. Patients 2 and 5 died in the ICU on day 25 and day 31 of illness with multi-organ failure. While on remdesivir treatment, we observed a decrease in nasopharyngeal VL in all but patient 2, for whom the treatment was re-introduced after an early interruption, without any additional decrease in VL in the upper or lower respiratory tract. For patient 5, viral replication was still ongoing in the lower respiratory tract despite a concomitant undetectable VL in the nasopharyngeal area, highlighting the discrepancies between viral replication in the upper and lower respiratory tract among the most severe patients. Plasma samples were only positive for SARS-CoV-2 for patient 2.

As described in previous case reports (Grein et al., 2020; Kujawski et al., 2020), four of the five patients experienced major side effects while on remdesivir treatment: two suffered acute renal injury and two had a maculopapular rash with cytolytic hepatitis. Both kidney failure events could have been related either to remdesivir or to the SARS-CoV-2 infection. None of these patients received immunomodulatory drugs. Grein et al. (2020) described 53 COVID-19 patients treated with remdesivir, among whom 30 were on mechanical ventilation. After a median followup of 18 days after remdesivir initiation, a total of 25 (47%) were discharged; seven (13%) died and 10 were still on invasive mechanical ventilation. No virological data were available in that report. A recent randomized controlled study (Wang et al., 2020b) did not show any clinical of benefit for remdesivir treatment, but probably lacked power. Of note, 12% of patients in the remdesivir group discontinued remdesivir due to adverse events (compared with 5% in the placebo group).

In conclusion, the cases of the five patients presented herein highlight some difficulties with remdesivir infusion when administered in most patients with advanced disease. Particular attention should be paid to hepatic and kidney function when administering this treatment.

#### Author contributions

All authors have read and approved the manuscript. MD, VI, YY, JG, and XL wrote the manuscript and took care of the patients in the infectious and tropical diseases department. LD, DLP, and CR took care of the patients in the infectious and tropical diseases department. BV participated to the virological tests and wrote the manuscript. QLH and NHF participated in the virological tests. LB, JP, and PHW took care of the patients in the medical and infectious intensive care unit. LK assisted in obtaining and dispensing the drug.

# Funding

This research did not receive any specific grant from funding agencies in the public, commercial, or not-for-profit sectors.

# Ethical approval and consent to participate

This report was approved by the French Ethics Committee (NCT04262921).

#### **Consent for publication**

The Institutional Review Board of Bichat-Claude Bernard University Hospital approved this report and waived the need for informed consent from individual patients, due to the retrospective chart review design and absence of identifying images or personal/clinical details that could compromise anonymity.

# Availability of data and materials

The datasets used and/or analysed in this study are available from the corresponding author upon reasonable request.

#### **Conflict of interest**

The authors declare that they have no competing interests.

#### References

- Arabi YM, Asiri AY, Assiri AM, Aziz Jokhdar HA, Alothman A, Balkhy HH, et al. Treatment of Middle East respiratory syndrome with a combination of lopinavir/ritonavir and interferon-β1b (MIRACLE trial): statistical analysis plan for a recursive two-stage group sequential randomized controlled trial. Trials 2020;21(January (1)):8.
- Chen Z, Hu J, Zhang Z, Jiang S, Han S, Yan D, et al. Efficacy of hydroxychloroquine in patients with COVID-19: results of a randomized clinical trial. medRxiv 2020; (January) 2020.03.22.20040758.
- Chu CM, Cheng VCC, Hung IFN, Wong MML, Chan KH, Chan KS, et al. Role of lopinavir/ritonavir in the treatment of SARS: initial virological and clinical findings. Thorax 2004;59(March (3)):252–6.
- Corman V, Bleicker T, Brunink S, Drosten C. Diagnostic detection of 2019-nCoV by real-time RT-PCR — protocol and preliminary evaluation as of Jan 17, 2020. 2020 Available from: https://www.who.int/docs/default-source/coronaviruse/protocol-v2-1.pdf?sfvrsn=a9ef618c\_2. [Cited 22 June 2020].
- Mar Gautret P, Lagier J-C, Parola P, Hoang VT, Meddeb L, Mailhe M, et al. Hydroxychloroquine and azithromycin as a treatment of COVID-19: results of an open-label non-randomized clinical trial. Int J Antimicrob Agents 2020;20 (March)105949.
- Grein J, Ohmagari N, Shin D, Diaz G, Asperges E, Castagna A, et al. Compassionate use of remdesivir for patients with severe Covid-19. N Engl J Med 2020; (April).
- Holshue ML, DeBolt C, Lindquist S, Lofy KH, Wiesman J, Bruce H, et al. First case of 2019 novel coronavirus in the United States. N Engl J Med 2020;382(10):929–36.
- Kujawski SA, Wong KK, Collins JP, Epstein L, Killerby ME, Midgley CM, et al. First 12 patients with coronavirus disease 2019 (COVID-19) in the United States. medRxiv 2020;(January) 2020.03.09.20032896.
- Lescure F-X, Bouadma L, Nguyen D, Parisey M, Wicky P-H, Behillil S, et al. Clinical and virological data of the first cases of COVID-19 in Europe: a case series. Lancet Infect Dis 2020;(March).
- Martinez MA. Compounds with therapeutic potential against novel respiratory 2019 coronavirus. Antimicrob Agents Chemother 2020;(March).
- Mulangu S, Dodd LE, Davey RT, Tshiani Mbaya O, Proschan M, Mukadi D, et al. A randomized, controlled trial of ebola virus disease therapeutics. N Engl J Med 2019;381(24):2293–303.
- Savarino A, Di Trani L, Donatelli I, Cauda R, Cassone A. New insights into the antiviral effects of chloroquine. Lancet Infect Dis 2006;6(February (2)):67–9.
- Sheahan TP, Sims AC, Graham RL, Menachery VD, Gralinski LE, Case JB, et al. Broadspectrum antiviral GS-5734 inhibits both epidemic and zoonotic coronaviruses. Sci Transl Med 2017;9(396).
- Wang M, Cao R, Zhang L, Yang X, Liu J, Xu M, et al. Remdesivir and chloroquine effectively inhibit the recently emerged novel coronavirus (2019-nCoV) in vitro. Cell Res 2020a;30(3):269–71.
- Wang Y, Zhang D, Du G, Du R, Zhao J, Jin Y, et al. Remdesivir in adults with severe COVID-19: a randomised, double-blind, placebo-controlled, multicentre trial. Lancet 2020b;(April) Available from: https://www.thelancet.com/journals/ lancet/article/PIIS0140-6736(20)31022-9/abstract. [Cited 12 May 2020].
- Zhu N, Zhang D, Wang W, Li X, Yang B, Song J, et al. A novel coronavirus from patients with pneumonia in China, 2019. N Engl J Med 2020;382(8):727–33.