

Germinoma with Diffuse Subependymal Spread: A Case Report

Evan M. Krueger¹, Darbi L. Invergo¹, Julian J. Lin²

1. Neurosurgery, Advocate Health Care 2. Neurosurgery, University of Illinois College of Medicine at Peoria

✉ **Corresponding author:** Evan M. Krueger, dr.evankrueger@gmail.com
Disclosures can be found in Additional Information at the end of the article

Abstract

A 19-year-old Caucasian male presented with complaints of headaches and syncope. Suspicion of hydrocephalus prompted computed tomography (CT) and magnetic resonance imaging (MRI), which revealed pineal and suprasellar prominences with diffuse, thick, nodular subependymal enhancement of the lateral and third ventricles. Based on imaging, the differential diagnosis consisted primarily of malignancy, such as lymphoma, with inflammatory and infectious etiologies not excluded. Cerebrospinal fluid (CSF) samples were non-specific, and neuroendoscopic tissue biopsy histologically confirmed the diagnosis of pure germinoma. The patient was treated with radiation, and follow-up MRIs at one, three, six, and 12 months demonstrated progressive resolution of tumor burden with marked clinical improvement.

Germinomas are rare germ cell tumors that are more frequently diagnosed in Asian countries. They uncommonly seed into the lateral ventricles, and only two other cases have been described with diffuse subependymal involvement. Unlike other malignant germ cell tumors, germinomas have marker negative CSF samples that are important in the normal diagnostic workup of diffuse subependymal lesions. Histopathologic correlation is required for definitive diagnosis in the United States and can be achieved with endoscopic tissue sampling. Germinomas are highly radio- and chemotherapy sensitive and have a fair prognosis with modern therapeutic techniques. Germinoma should be considered with simultaneous midline and diffuse ventricular lesions.

Categories: Neurosurgery

Keywords: intracranial germinoma, diffuse subependymal, ventricles, suprasellar, pineal

Introduction

The World Health Organization (WHO) categorizes central nervous system (CNS) germ cell tumors (GCTs) as non-germinomas and germinomas [1]. While rare, germinomas are the most common GCT composing 36 - 70% of all cases [2-10]. The incidence of CNS GCTs varies significantly according to geography, accounting for 0.1 - 3.4% of all primary brain tumors in Western countries [2-3, 6, 11-14]. In the United States, the estimated incidence of intracranial germinoma is 0.1/100,000 persons [15], and in Canada, the incidence is 1.06/1,000,000 for those less than 19 years old [3]. In Asian countries, the incidence of CNS GCTs dramatically increases to between 4.8% and 15% of intracranial neoplasms [6, 16-22]. Germinomas have a male to female ratio of 1.8 - 3.5:1, and are diagnosed at a mean age of 11.6 - 12.3 years old [3, 6].

Clinical presentation is variable and dictated by tumor location. A careful history and physical exam detailing any endocrine, circadian rhythm, and cranial nerve abnormalities, as well as

Received 02/27/2016
Review began 03/15/2016
Review ended 06/10/2016
Published 06/15/2016

© Copyright 2016
Krueger et al. This is an open access article distributed under the terms of the Creative Commons Attribution License CC-BY 3.0., which permits unrestricted use, distribution, and reproduction in any medium, provided the original author and source are credited.

How to cite this article

Krueger E M, Invergo D L, Lin J J (June 15, 2016) Germinoma with Diffuse Subependymal Spread: A Case Report. Cureus 8(6): e643. DOI 10.7759/cureus.643

symptoms of increased intracranial pressure, is helpful. Germinomas typically present in the pineal (38 - 57%) or suprasellar regions (34 - 49%), less frequently as a double lesion in the pineal and suprasellar regions synchronously (5-10%), and rarely in other locations (3-5%), including the ventricles [2-3, 6, 23-25]. GCTs have inconsistent radiographic appearances [3, 26-29]. A retrospective analysis of 18 separate cases of germinomas showed all tumors had solid components that enhanced homogeneously in eight (44%) cases and heterogeneously in 10 (56%) cases while eight (44%) cases had cystic components [28].

Case Presentation

A 19-year-old Caucasian male presented to an outside emergency department with a variety of non-specific symptoms, including severe headaches with resultant emesis and syncopal episodes. A review of systems was otherwise essentially negative for constitutional, neurological, and endocrine symptoms. There was no history of prior meningitis, frequent infections, familial cancers, or high-risk behaviors, such as illicit drug usage. The patient's vitals were stable and extensive lab workup was normal, but fundoscopic examination showed optic pallor bilaterally. A computed tomography scan (CT) was ordered for suspected hydrocephalus, which demonstrated a transependymal fluid shift with enlargement of the lateral and third ventricles with nodular densities prominent in the occipital and anterior horns bilaterally (Figure 1). Informed patient consent was obtained for treatment.

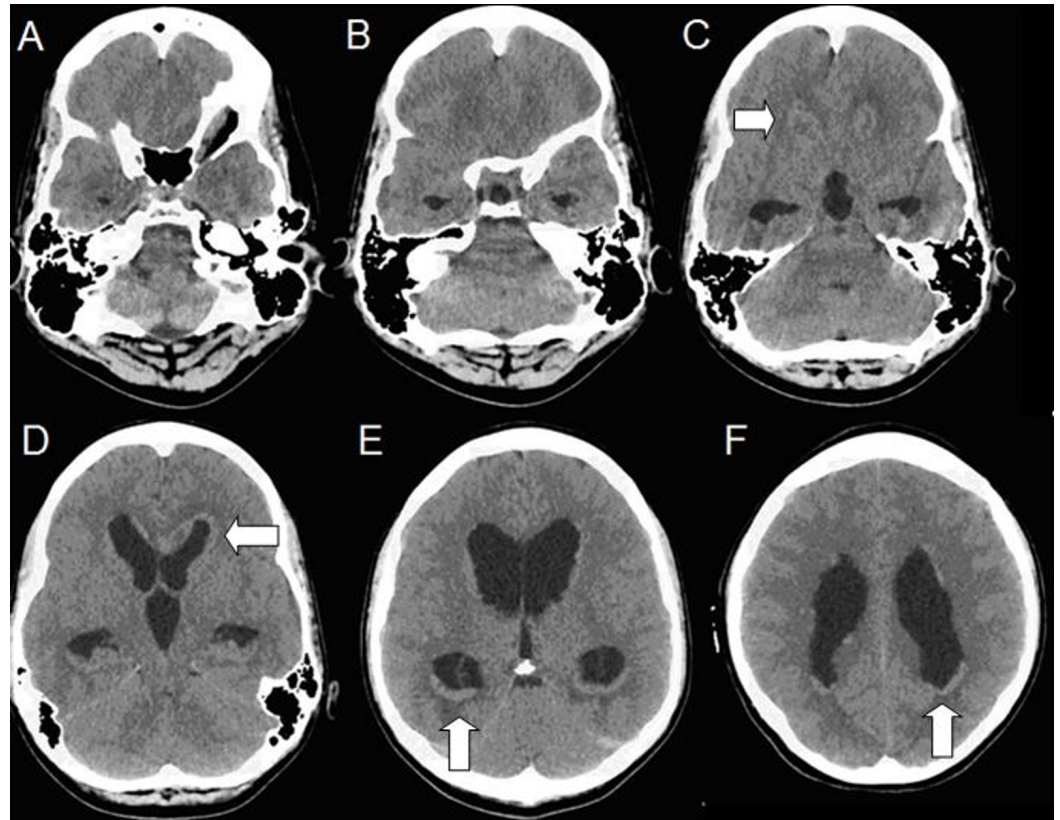

FIGURE 1: Non-contrast-enhanced CT head at initial presentation.

There is transependymal fluid shift with enlargement of the lateral and third ventricles with nodular densities prominent in the occipital and anterior horns bilaterally.

A right occipital ventriculoperitoneal shunt was placed and cerebrospinal fluid (CSF) samples

were sent for cytology with the suspicion of an underlying malignancy, such as lymphoma, inflammatory, or infectious etiology. CSF samples showed a non-specific reactive T-cell lymphocytosis but were otherwise unremarkable for tumor and inflammatory markers, including for alpha-fetoprotein (AFP) and beta-human chorionic gonadotropin (β -hCG).

The patient was then evaluated at a tertiary center where a right frontal endoscopic biopsy was undertaken for definitive diagnosis. Preoperative magnetic resonance imaging (MRI) confirmed extensive subependymal enhancement in a thick, nodular pattern diffusely throughout both lateral ventricles and the pineal region as well as the diffuse involvement of the third ventricle, including the foramen of Monro, suprasellar region, and Sylvian aqueduct, with moderate ventricular and aqueduct dilatation (Figure 2).

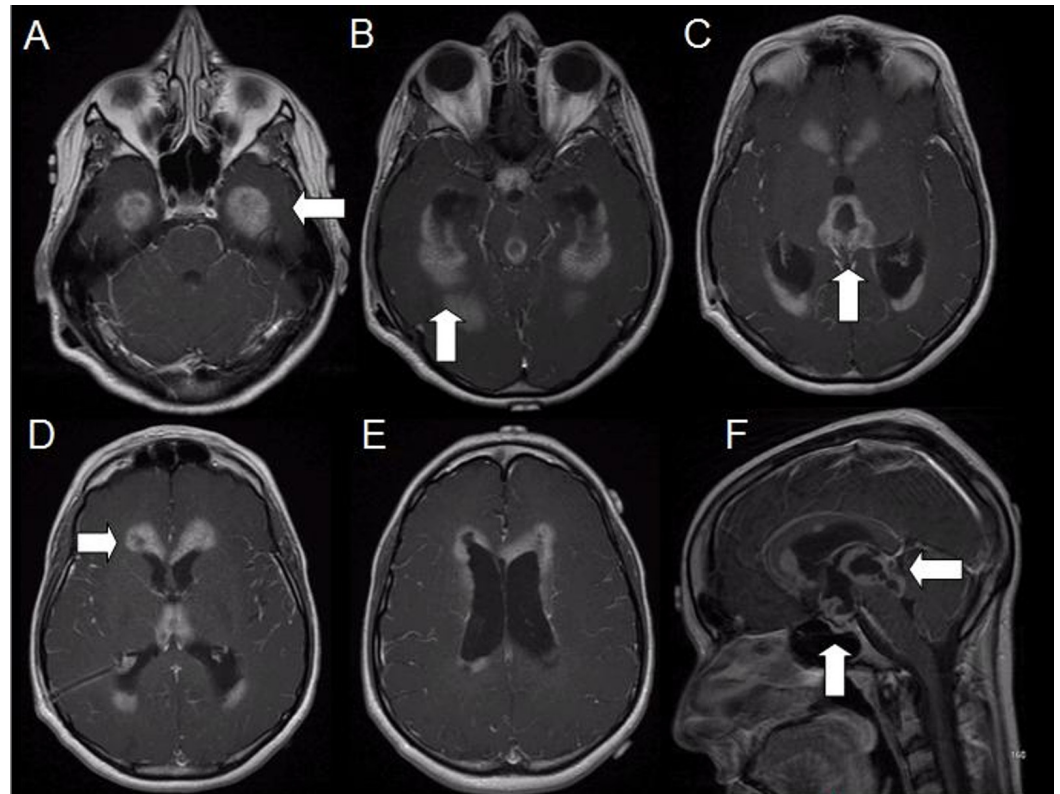

FIGURE 2: Post-contrast axial and sagittal MRI sequences with neuronavigation protocol at diagnosis.

There is diffuse involvement of the lateral and third ventricles, the suprasellar and pineal regions, and the aqueduct with resultant ventriculomegaly.

Tissue samples taken from the right frontal horn of the lateral ventricle were once again negative for AFP and β -hCG but positive for cytoplasmic placental-like alkaline phosphatase (PLAP), confirming the diagnosis of pure CNS germinoma.

The patient was treated with 25.4 Gy radiation to the cranial-spinal axis due to the significant intracranial spread, 36 Gy total whole brain radiation, and 50.4 Gy (in 1.8 Gy or fewer fractions) boosts to the prominent midline and ventricular regions. Follow-up MRIs at one, three, six, and 12 months demonstrated diminishing tumor burden with mild residual lateral ventriculomegaly (Figure 3).

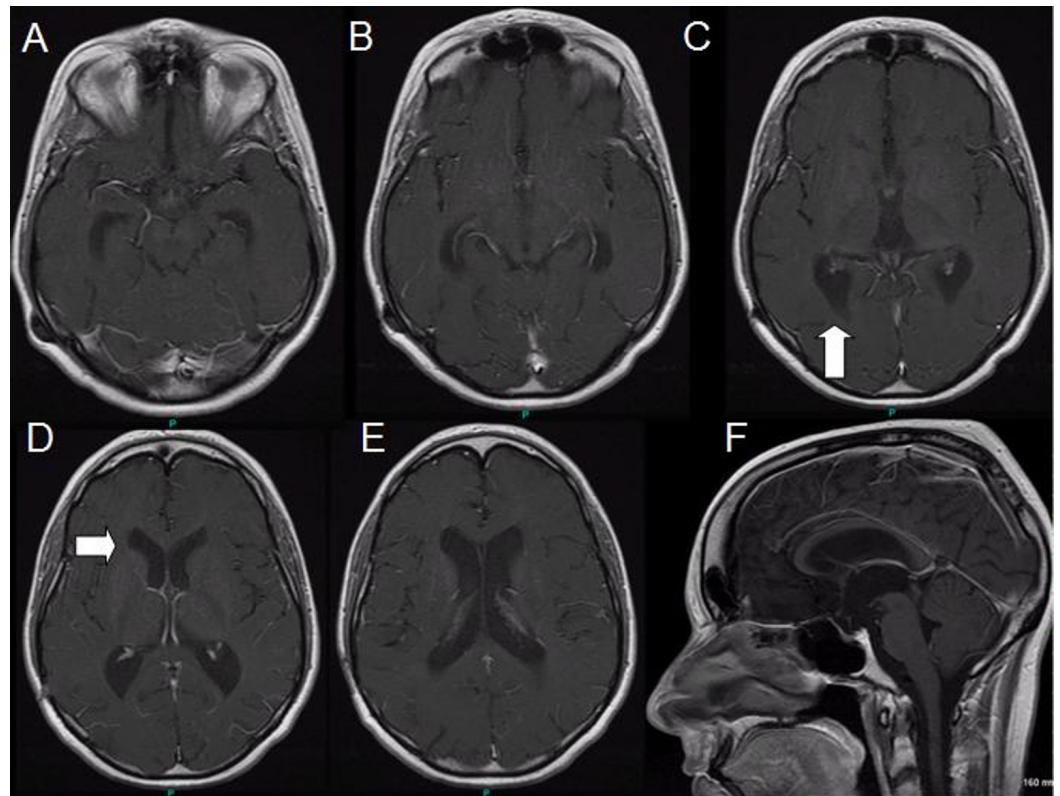

FIGURE 3: Post-contrast axial and sagittal MRI sequences one year after diagnosis and initiation of radiation therapy.

There is resolution of tumor burden with mild residual ventriculomegaly.

At his last visit, the patient was asymptomatic with a resolution of his syncopal episodes and headaches.

Discussion

This patient's imaging characteristics were not typical of any particular lesion; therefore, neoplastic, inflammatory, and infectious etiologies all needed to be considered. For the patient's age and diffuse subependymal involvement of the lateral and third ventricles, lymphoma and metastasis were the main concern. The differential for masses of the ventricular system is vast, and when including the pineal and suprasellar regions as well, the possibilities are immense [30-32]. Germinoma was a far less likely possibility, given the geographic presentation, radiographic appearance, and a few cases in the literature of diffuse subependymal involvement [29, 33-34].

CNS GCTs are categorized based on secreted tumor markers that are most sensitive and reliably measured in CSF [1, 35]. Yolk sac tumors and choriocarcinomas often present with AFP and β -hCG elevation, respectively, while the marker negative CSF samples obtained in our case were suggestive of a diagnosis of germinoma [36]. Current screening controversies surround the sensitivity of CSF sampling and whether ≤ 50 mIU/L CSF β -hCG or ≤ 200 mIU/L CSF β -hCG should be suggestive of a pure germinoma [26]. While CSF sampling and radiographic imaging are helpful, GCTs ultimately require tissue sampling for diagnosis in the United States [26, 29, 37]. Tissues that stain positive for PLAP is pathognomonic for germinoma.

Intracranial germinomas are highly curable tumors with a fair prognosis despite being WHO Grade IV lesions and rapidly fatal, if untreated [1]. Radiation and chemotherapy results in a five-year progression-free survival of 83 - 100% and an overall survival of 89 - 100% [1, 38-39]. A nonrandomized international study for intracranial germinomas comparing craniospinal irradiation versus chemotherapy, plus local radiotherapy, showed there were no differences in five-year event-free overall survival, although the radiotherapy alone arm had improved progression-free survival [40]. The optimal treatment modality remains controversial, and future directions will continue to focus on balancing adverse effects with curative goals [26].

A review of the English literature demonstrated only 17 other reported cases of a germinoma in the lateral ventricles, with a majority of these cases occurring in Asian countries. However, many of these cases had involvement of the ventricles only (Table 1A) [23, 41-44], a presumed midline epicenter involving the lateral ventricles only (Table 1B) [42, 45], reoccurrence along a shunt tube (Table 1C) [46], a presumed midline epicenter with non-diffuse involvement of one or multiple ventricles (Table 1D) [42, 47-49], or a non-pure germinoma with diffuse subependymal involvement (Table 1E) [29]. In 2012, Chen, et al. described their therapeutic experiences treating disseminated germinomas in an Asian country and mentioned two cases involving seeding in multiple ventricles [39]. Although the differences were subtle, we were only able to find two other cases in the literature of a pure intracranial germinoma with extensive seeding of the lateral and third ventricles; however, those cases also involved extensive metastasis resulting in death (Table 1F) [33-34]. Therefore, this case (Table 1G) importantly represents an exceedingly rare occurrence in a Western country of a potentially curable neoplasm that should be included in a differential diagnosis in cases of midline anomalies with diffuse subependymal involvement.

Group	Reference	Age, Sex	Race	Country	Imaging	Primary	Dissemination	Outcome
A	[44]	19, M	-	Japan	Heterogeneous, Enhancing	Septum Pellucidum	Left Lateral Ventricle, Basal Ganglia	-
A	[41]	-	-	South Korea	-	-	Lateral and Third Ventricles	-
A	[42]	28, M	-	Japan	-	Lateral Ventricle	-	No reoccurrence at 13 years
A	[42]	30, M	-	Japan	-	Lateral Ventricle	Third and Fourth Ventricles	No reoccurrence at 7 years
A	[23]	13, M	-	South Korea	-	Septum	Frontal Horn Lateral Ventricle	No reoccurrence at 10 years
A	[43]	25, F	-	Taiwan	Enhancing	Right Frontal Horn Lateral Ventricle	Septum Pellucidum	No reoccurrence at 6 months
B	[42]	18, M	-	Japan	-	Pineal Gland	Lateral Ventricle	No reoccurrence at 13 years

B	[45]	27, M	-	Japan	Low-intensity T1, High-intensity T2, Enhancing	Intraparenchymal	Lateral Ventricle	No reoccurrence at 1 year
C	[46]	38, M	-	Japan	-	Suprasellar	Lateral Ventricle	Reoccurrence at 5 years, twice between years 6 and 7
D	[48]	23, M	Caucasian	Germany	Circumscribed, Multifocal, Homogenously Enhancing	Midline	Anterior Horns Lateral Ventricles	No reoccurrence at 3 months
D	[42]	18, M	-	Japan	-	Suprasellar	Basal Ganglia, Lateral Ventricle	No reoccurrence at 6 years
D	[42]	19, M	-	Japan	-	Midline	Lateral Ventricle	No reoccurrence at 5 years
D	[49]	33, M	African American	United States	Enhancing	Midline	Left Anterior Horn of Lateral Ventricle, Floor of Fourth Ventricle	No reoccurrence at 1 year
D	[47]	17, F	-	United States	Hypointense on T2, Enhancing	Midline	Right Frontal Horn of Lateral Ventricle	No reoccurrence at 1 year
E	[29]	18, M	-	United States	Well-delineated, Hyperdense, Enhancing	Midline	Diffuse. Lateral and Third Ventricles	No reoccurrence at 4 years
F	[33]	24, M	-	United States	Enhancing	-	Meninges, Diffuse Lateral, and Third Ventricles	Death
F	[34]	23, F	-	India	-	Midline	Diffuse Lateral Ventricle and Third Ventricle; Caudate, Fornix, Optic Chiasm, Optic Nerve	Death
G	Present Case	19, M	Caucasian	United States	Enhancing	Midline	Lateral and Third Ventricles	No reoccurrence at 12 months

TABLE 1: English Literature Germinoma in the Lateral Ventricles

Group A: Germinoma in lateral and other ventricles. Group B: Germinoma in lateral ventricles only with midline epicenter. Group C: Germinoma recurrence along shunt tract. Group D: Germinoma with midline epicenter and non-diffuse involvement of one or multiple ventricles. Group E: Non-pure germinoma with diffuse subependymal involvement. Group F: Pure germinoma with diffuse seeding in lateral and third ventricles resulting in death. Group G: present case.

Conclusions

In conclusion, intracranial germinomas are uncommon tumors that primarily affect adolescent males in Asian countries. We present a rare case in a Western country of a pure germinoma in the pineal and suprasellar regions with the atypical radiographic appearance of diffuse spread to the lateral and third ventricles. Unlike other malignant germ cell tumors, germinomas have marker-negative CSF samples that are important in the normal diagnostic workup of diffuse subependymal lesions. Histopathologic correlation is required for definitive diagnosis in the United States and can be achieved with endoscopic tissue sampling. Germinomas are highly radio- and chemotherapy-sensitive and have a fair prognosis with modern therapeutic techniques. A germinoma should be considered with simultaneous midline and diffuse ventricular lesions.

Additional Information

Disclosures

Human subjects: Consent was obtained by all participants in this study.

Acknowledgements

Ajeet Gordhan M.D., Amit Vyas M.D., and the Advocate Health Care Research Committee assisted in revision of this manuscript.

References

1. Louis DN, Ohgaki H, Wiestler OD, Cavenee WK, Burger PC, Jouvett A, Scheithauer BW, Kleihues P: The 2007 WHO classification of tumours of the central nervous system. *Acta Neuropathol.* 2007, 114:97–109. [10.1007/s00401-007-0243-4](https://doi.org/10.1007/s00401-007-0243-4)
2. Packer RJ, Cohen BH, Cooney K: Intracranial germ cell tumors. *Oncologist.* 2000, 5:312–20.
3. Keene D, Johnston D, Strother D, Fryer C, Carret AS, Crooks B, Eisenstat D, Moghrabi A, Wilson B, Brossard J, Mpofu C, Odame I, Zelcer S, Silva M, Samson Y, Hand J, Bouffett E; Canadian Pediatric Brain Tumor Consortium: Epidemiological survey of central nervous system germ cell tumors in Canadian children. *J Neurooncol.* 2007, 82:289–95. [10.1007/s11060-006-9282-2](https://doi.org/10.1007/s11060-006-9282-2)
4. Villano JL, Virk IY, Ramirez V, Propp JM, Engelhard HH, McCarthy BJ: Descriptive epidemiology of central nervous system germ cell tumors: nonpineal analysis. *Neuro Oncol.* 2010, 12:257–64. [10.1093/neuonc/nop029](https://doi.org/10.1093/neuonc/nop029)
5. Bjornsson J, Scheithauer BW, Okazaki H, Leech RW: Intracranial germ cell tumors: pathobiological and immunohistochemical aspects of 70 cases. *J Neuropathol Exp Neurol.* 1985, 44:32–46.
6. Jennings MT, Gelman R, Hochberg F: Intracranial germ-cell tumors: natural history and pathogenesis. *J Neurosurg.* 1985, 63:155–67. [10.3171/jns.1985.63.2.0155](https://doi.org/10.3171/jns.1985.63.2.0155)
7. Matsutani M, Sano K, Takakura K, Fujimaki T, Nakamura O, Funata N, Seto T: Primary intracranial germ cell tumors: a clinical analysis of 153 histologically verified cases. *J Neurosurg.* 1997, 86:446–55. [10.3171/jns.1997.86.3.0446](https://doi.org/10.3171/jns.1997.86.3.0446)
8. Sano K: Pathogenesis of intracranial germ cell tumors reconsidered. *J Neurosurg.* 1999,

- 90:258–64. [10.3171/jns.1999.90.2.0258](https://doi.org/10.3171/jns.1999.90.2.0258)
9. Schild SE, Scheithauer BW, Haddock MG, Wong WW, Lyons MK, Marks LB, Norman MG, Burger PC: Histologically confirmed pineal tumors and other germ cell tumors of the brain . *Cancer*. 1996, 78:2564–71. [10.1002/\(SICI\)1097-0142\(19961215\)78:12<2564::AID-CNCR16>3.0.CO;2-U](https://doi.org/10.1002/(SICI)1097-0142(19961215)78:12<2564::AID-CNCR16>3.0.CO;2-U)
 10. Jooma R, Kendall BE: Diagnosis and management of pineal tumors. *J Neurosurg*. 1983, 58:654–65. [10.3171/jns.1983.58.5.0654](https://doi.org/10.3171/jns.1983.58.5.0654)
 11. Hoffman HJ, Yoshida M, Becker LE, Hendrick EB, Humphreys RP: Experience with pineal region tumours in childhood. *Neurol Res*. 1984, 6:107-12.
 12. Jenkin RD, Simpson WJ, Keen CW: Pineal and suprasellar germinomas. Results of radiation treatment. *J Neurosurg*. 1978, 48:99–107. [10.3171/jns.1978.48.1.0099](https://doi.org/10.3171/jns.1978.48.1.0099)
 13. Nishiyama RH, Batsakis JG, Weaver DK, Simrall JH: Germinal neoplasms of the central nervous system. *Arch Surg*. 1966, 93:342-47. [10.1001/archsurg.1966.01330020134023](https://doi.org/10.1001/archsurg.1966.01330020134023)
 14. Wara WM, Jenkin RD, Evans A, Ertel I, Hittle R, Ortega J, Wilson CB, Hammond D: Tumors of the pineal and suprasellar region: Childrens Cancer Study Group treatment results 1960--1975: a report from Childrens Cancer Study Group. *Cancer*. 1979, 43:698–701. [10.1002/1097-0142\(197902\)43:2<698::AID-CNCR2820430243>3.0.CO;2-Y](https://doi.org/10.1002/1097-0142(197902)43:2<698::AID-CNCR2820430243>3.0.CO;2-Y)
 15. Horowitz MB, Hall WA: Central nervous system germinomas: a review. *Arch Neurol*. 1991, 48:652-57. [10.1001/archneur.1991.00530180110026](https://doi.org/10.1001/archneur.1991.00530180110026)
 16. Wang Y, Zou L, Gao B: Intracranial germinoma: clinical and MRI findings in 56 patients . *Childs Nerv Syst*. 2010, 26:1773–77. [10.1007/s00381-010-1247-2](https://doi.org/10.1007/s00381-010-1247-2)
 17. Matsutani M, Takakura K, Sano K: Primary intracranial germ cell tumors: Pathology and treatment. *Intracranial Tumors in Infancy and Childhood. Basic Research, Diagnosis and Treatment. (Progress in Experimental Tumor Research)*. Kageyama N, Takakura K, Epstein FJ, Hoffman HJ, Schut L (ed): Karger, Basel; 1987. 30:307-312. [10.1159/000413688](https://doi.org/10.1159/000413688)
 18. Sano K: Pinealoma in children. *Childs Brain*. 1976, 2:67–72. [10.1159/000119602](https://doi.org/10.1159/000119602)
 19. Takakura K: Intracranial germ cell tumors. *Clin Neurosurg*. 1985, 32:429-44.
 20. Hoffman HJ, Otsubo H, Hendrick EB, Humphreys RP, Drake JM, Becker LE, Greenberg M, Jenkin D: Intracranial germ-cell tumors in children . *J Neurosurg*. 1991, 74:545–51. [10.3171/jns.1991.74.4.0545](https://doi.org/10.3171/jns.1991.74.4.0545)
 21. Jellinger K: Primary intracranial germ cell tumours. *Acta Neuropathol*. 1973, 25:291–306. [10.1007/BF00691757](https://doi.org/10.1007/BF00691757)
 22. Lin IJ, Shu SG, Chu HY, Chi CS: Primary intracranial germ-cell tumor in children . *Chin Med J (Taipei)*. 1997, 60:259–64.
 23. Phi JH, Cho BK, Kim SK, Paeng JC, Kim IO, Kim IH, Kim DG, Jung HW, Kim JE, Wang KC: Germinomas in the basal ganglia: magnetic resonance imaging classification and the prognosis. *J Neurooncol*. 2010, 99:227–36.
 24. Matsutani M: Clinical management of primary central nervous system germ cell tumors . *Semin Oncol*. 2004, 31:676-83. [10.1053/j.seminoncol.2004.07.010](https://doi.org/10.1053/j.seminoncol.2004.07.010)
 25. Neelima R, Mathew A, Kapilamoorthy TR, Radhakrishnan VV: Germinoma of medulla . *Neurol India*. 2010, 58:768-70. [10.4103/0028-3886.72190](https://doi.org/10.4103/0028-3886.72190)
 26. Finlay J, da Silva NS, Lavey R, Bouffet E, Kellie SJ, Shaw E, Saran F, Matsutani M: The management of patients with primary central nervous system (CNS) germinoma: current controversies requiring resolution. *Pediatr Blood Cancer*. 2008, 51:313–16. [10.1002/pbc.21555](https://doi.org/10.1002/pbc.21555)
 27. Kim JM, Cheong JH, Yi HJ, Bak KH, Kim CH, Oh SJ: Metachronous germinoma after total removal of mature teratoma in the third ventricle: a case report. *J Korean Med Sci*. 2002, 17:287-91. [10.3346/jkms.2002.17.2.287](https://doi.org/10.3346/jkms.2002.17.2.287)
 28. Liang L, Korogi Y, Sugahara T, Ikushima I, Shigematsu Y, Okuda T, Takahashi M, Kochi M, Ushio Y: MRI of intracranial germ-cell tumours. *Neuroradiology*. 2002, 44:382–88. [10.1007/s00234-001-0752-0](https://doi.org/10.1007/s00234-001-0752-0)
 29. Futrell NN, Osborn AG, Cheson BD: Pineal region tumors: computed tomographic-pathologic spectrum. *AJR Am J Roentgenol*. 1981, 137:951–56. [10.2214/ajr.137.5.951](https://doi.org/10.2214/ajr.137.5.951)
 30. Gutmann J, Kendall B: Unusual appearances of primary central nervous system non-Hodgkin's lymphoma. *Clin Radiol*. 1994, 49:696–702. [10.1016/S0009-9260\(05\)82663-7](https://doi.org/10.1016/S0009-9260(05)82663-7)
 31. Saleem SN, Said AH, Lee DH: Lesions of the hypothalamus: MR imaging diagnostic features . *Radiographics*. 2007, 27:1087–1108. [10.1148/rg.274065123](https://doi.org/10.1148/rg.274065123)
 32. Smirniotopoulos JG, Rushing EJ, Mena H: Pineal region masses: differential diagnosis. *Radiographics*. 1992, 12:577–96. [10.1148/radiographics.12.3.1609147](https://doi.org/10.1148/radiographics.12.3.1609147)

33. Yang C, Jagjivan B, Rao K: Germinoma-unusual presentation: a case report. *Conn Med*. 2004, 68:617-19.
34. Suresh TN, Mahadevan A, Santosh V, Shankar SK: Subarachnoid spread of germinoma mimicking tuberculous meningitis. *Neurol India*. 2004, 52:251-53.
35. Echevarría ME, Fangusaro J, Goldman S: Pediatric central nervous system germ cell tumors: a review. *Oncologist*. 2008, 13:690-99. [10.1634/theoncologist.2008-0037](https://doi.org/10.1634/theoncologist.2008-0037)
36. Calaminus G, Bamberg M, Harms D, Jürgens H, Kortmann RD, Sörensen N, Wiestler OD, Göbel U: AFP/ β -HCG secreting CNS germ cell tumors: long-term outcome with respect to initial symptoms and primary tumor resection. Results of the cooperative trial MAKEI 89. *Neuropediatrics*. 2005, 36:71-77. [10.1055/s-2005-837582](https://doi.org/10.1055/s-2005-837582)
37. Reddy AT, Wellons JC 3rd, Allen JC, Fiveash JB, Abdullatif H, Braune KW, Grabb PA: Refining the staging evaluation of pineal region germinoma using neuroendoscopy and the presence of preoperative diabetes insipidus. *Neuro Oncol*. 2004, 6:127-33. [10.1215/S1152851703000243](https://doi.org/10.1215/S1152851703000243)
38. Haas-Kogan DA, Missett BT, Wara WM, Donaldson SS, Lamborn KR, Prados MD, Fisher PG, Huhn SL, Fisch BM, Berger MS, Le QT: Radiation therapy for intracranial germ cell tumors. *Int J Radiat Oncol Biol Phys*. 2003, 56:511-18. [10.1016/S0360-3016\(02\)04611-4](https://doi.org/10.1016/S0360-3016(02)04611-4)
39. Chen YW, Huang PI, Hu YW, Ho DM, Chang KP, Guo WY, Chang FC, Lee YY, Shiau CY, Wong TT, Yen SH: Treatment strategies for initially disseminated intracranial germinomas: experiences at a single institute. *Childs Nerv Syst*. 2012, 28:557-63. [10.1007/s00381-012-1683-2](https://doi.org/10.1007/s00381-012-1683-2)
40. Calaminus G, Kortmann R, Worch J, Nicholson JC, Alapetite C, Garrè ML, Patte C, Ricardi U, Saran F, Frappaz D: SIOP CNS GCT 96: final report of outcome of a prospective, multinational nonrandomized trial for children and adults with intracranial germinoma, comparing craniospinal irradiation alone with chemotherapy followed by focal primary site irradiation for patients with localized disease. *Neuro Oncol*. 2013, 15:788-96. [10.1093/neuonc/not019](https://doi.org/10.1093/neuonc/not019)
41. Hong SW, Choi HY, Koh EJ: Surgery of the tumors in the ventricular system. *J Korean Neurosurg Soc*. 2006, 39:26-31.
42. Shono T, Natori Y, Morioka T, Torisu R, Mizoguchi M, Nagata S, Suzuki SO, Iwaki T, Inamura T, Fukui M, Oka K, Sasaki T: Results of a long-term follow-up after neuroendoscopic biopsy procedure and third ventriculostomy in patients with intracranial germinomas. *J Neurosurg*. 2007, 107:193-98. [10.3171/PED-07/09/193](https://doi.org/10.3171/PED-07/09/193)
43. Yip CM, Hsu SS, Liao WC, Chen JY, Liu SH, Chen CH: Neuroendoscopic management of intraventricular germinoma at the foramen of Monro: case report and review of the literature. *Minim Invasive Neurosurg*. 2011, 54:191-95. [10.1055/s-0031-1285887](https://doi.org/10.1055/s-0031-1285887)
44. Sato K, Nagayama T, Fujimura M, Okamoto K, Kamiya M, Nakazato Y: A case of germinoma in the septum pellucidum manifesting as amnesia and hemiparesis. *Acta Neurochir (Wien)*. 2003, 145:923-26. [10.1007/s00701-003-0110-6](https://doi.org/10.1007/s00701-003-0110-6)
45. Onuma K, Ishikawa E, Matsuda M, Shibata Y, Satomi K, Yamamoto T, Zaboronok A, Takano S, Matsumura A: Navigation-guided endoscopic biopsy for pathological diagnosis for intraparenchymal pure germinoma near the ventricular trigone. *Surg Neurol Int*. 2012, 3:9.
46. Shima H, Nishizaki T, Ishihara H, Moroi J, Fujii M, Suzuki M: Recurrent intracranial germinoma with dissemination along the ventricular catheter: a case report. *J Clin Neurosci*. 2002, 9:708-10. [10.1054/jocn.2001.1068](https://doi.org/10.1054/jocn.2001.1068)
47. Ghosh PS, Tekautz T, Mitra S: Pearls & Oy-sters: Bifocal germinoma of the brain: review of systems is key to the diagnosis. *Neurology*. 2012, 78:e8-10. [10.1212/WNL.0b013e31823efc5a](https://doi.org/10.1212/WNL.0b013e31823efc5a)
48. Reisch N, Kühne-Eversmann L, Franke D, Beuschlein F, Mueller-Lisse UG, Reincke M, Seissler J: Intracranial germinoma as a very rare cause of panhypopituitarism in a 23-year old man. *Exp Clin Endocrinol Diabetes*. 2009, 117:320-23. [10.1055/s-0028-1100418](https://doi.org/10.1055/s-0028-1100418)
49. Hoque R, Menon U, Gonzalez-Toledo E, Gu X, Jaffe SL: CNS germinoma of the pituitary and pineal regions, lateral ventricle, and fourth ventricle presenting in adulthood. *J La State Med Soc*. 2008, 160:319-21.