

CASE REPORT

Cutaneous larva migrans in early infancy: A Ugandan case report

Eria Muwanguzi¹  | Mubaraka Kayiira¹ | Derrick Kasozi¹ | Enos Kigozi²¹Infectious Diseases Institute, Makerere University, Kampala, Uganda²Epicentre Uganda, Medecins Sans Frontieres, Kampala, Uganda**Correspondence**Eria Muwanguzi, Infectious Diseases Institute, Makerere University, Kampala, Uganda.
Email: muwanguzieria@gmail.com**Abstract**

Helminths are an important cause of worm infestation in low-income countries. The majority spread with soil to skin contact. In unusual patients presenting below 1 year, treatment can be challenging. The disease can be self-limiting; however, treatment is believed to reduce progression to more serious disease. Here, we present a case of a 3-month-old with cutaneous larva migrans.

KEYWORDS

cutaneous larva migrans, infancy, topical albendazole, Uganda

1 | INTRODUCTION

Cutaneous larva migrans (CLM) is a clinical syndrome consisting of an erythematous migrating linear or serpiginous cutaneous track.¹

This creeping eruption most frequently occurs as a result of human infection with the larvae of the dog or cat hookworms, *Ancylostoma braziliense* or *Ancylostoma caninum*; it also may be caused by larvae of other animal parasites that are not natural human parasites.² Cutaneous larva migrans also occurs with infective filariform larvae of human hookworms *Ancylostoma duodenalis* and *Necator americanus*.

Hookworm infections are common in the tropics and subtropics. The prevalence of hookworm infection is highest in sub-Saharan Africa. Individuals at greatest risk include travelers, children, swimmers, and laborers whose activities bring their skin in contact with contaminated soil.³

Eggs are passed in the stool, mature into larvae that penetrate the skin on human contact and are carried through the blood vessels to the lungs, where they penetrate into the pulmonary alveoli, ascend the bronchial tree

to the pharynx, and are swallowed. The larvae reach the small intestine, where they reside and mature into adults, which attach to the intestinal wall. The larvae produce an inflammatory reaction along the cutaneous tract of their migration, which may continue for weeks, pulmonary involvement occurs, and intestinal colonization.⁴ This results in allergic severe pulmonary symptoms and anemia and chronic nutritional impairment.

Treatment with anthelmintic therapy is helpful for relieving symptoms and reducing the likelihood of bacterial superinfection. However, the available options are usually contraindicated in infants or hard to find. In this report, we present a different treatment approach in a case of a 3-month-old infant with CLM.

2 | CASE DESCRIPTION

2.1 | Clinical history

Male infant, 3 months of age who was well prior to this incident as reported by the mother, presented with a thread-like path below the skin on the left part of the

This is an open access article under the terms of the Creative Commons Attribution-NonCommercial-NoDerivs License, which permits use and distribution in any medium, provided the original work is properly cited, the use is non-commercial and no modifications or adaptations are made.

© 2021 The Authors. *Clinical Case Reports* published by John Wiley & Sons Ltd.

abdomen. The mother noticed the lesion while bathing the child, and by the time of the clinic visit, it had persisted for 24 h. The lesion had not moved during this time. Mother reported an outing with the child to the garden the previous morning with an estimated 4 h of stay during which time the child had been placed on bare ground. The child had been restless during sleep hours but was still able to breastfeed and had no cough or fever. Mother had not applied anything to the lesion by the time of the clinic visit.

2.2 | Clinical examination

2.2.1 | General examination

Good general condition, irritable, respiratory rate of 28 cycles per minute, pulse rate 93 b/m regular and synchronous in both arms, axillary temperature 37.0°C. No pallor of the conjunctiva, sclera anicteric, no palpable lymphadenopathy and no pedal edema. Weight of 4.8 kg appropriate for age.

2.2.2 | System examination

The abdomen was of normal distension, moving with respiration. There was a single raised, thread-like serpiginous lesion, stationary, with erythema, about 32 cm in length on the left lateral abdomen (lumbar region). No entry point could be identified. Abdomen was soft with no palpable organomegaly. An anal examination revealed no abnormalities.

Chest examination was clear, and heart sounds 1 and 2 were heard with no added sounds (Figure 1).

2.3 | Laboratory investigation

Stool analysis was negative for ova or larvae.

Complete blood count was not done.

2.4 | Management, outcome, and follow-up

10% albendazole applied topically twice daily for 7 days. Three 400 mg tablets were crushed and mixed in the measured 12 g of petroleum jelly.

There was no further change in the position of the lesion 3 days after treatment initiation; lesion disappeared completely by 7 days.

Mother counseled on hygiene.



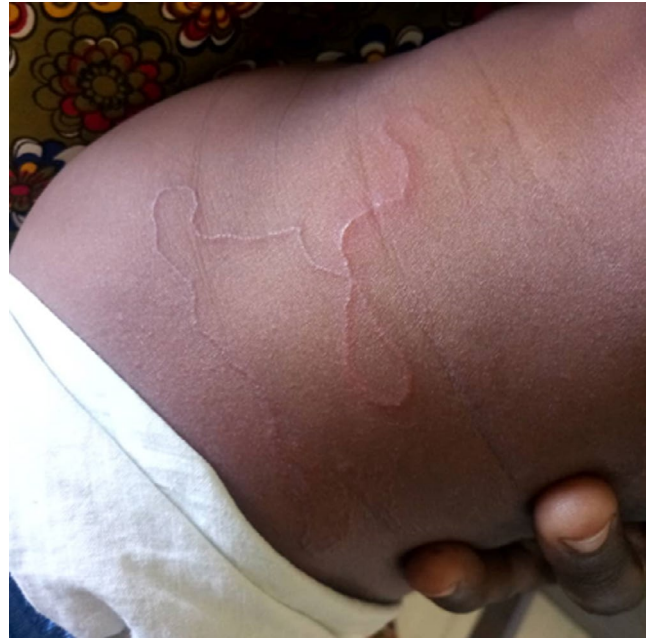

FIGURE 1 Showing a serpiginous CLM

3 | DISCUSSION

Soil-transmitted helminth infections are among the most common infections worldwide and affect the poorest and most deprived communities.⁵ A countrywide description of the distribution of soil-transmitted helminths in Uganda is reported, based on data for 20 185 school children from 271 schools. The overall prevalence of *Ascaris lumbricoides*, *Trichuris trichiura*, and hookworm was 6.3%, 5.0%, and 43.5%, respectively.⁶

The global strategy for the control of soil-transmitted helminthiasis is based on regular anthelmintic treatment as one of the four pillars.⁷

The preferred treatment is ivermectin (200 mcg/kg orally once daily for 1 or 2 days).⁸ Safety data on the use of ivermectin in infants less than 15 kg are still limited,⁹ and the drug is thus not part of the WHO recommendations for treatment of helminths below the above weight category.

Albendazole (400 mg orally with a fatty meal for 3 days) is an alternative treatment. In 2002, a WHO Informal Consultation concluded that albendazole and mebendazole are safe for administration to children aged 12 months and older. There are no data on the use of these drugs in children aged under 12 months. Therefore, children under 12 months of age should not be treated (unless indicated by a physician in a clinical setting).¹⁰

Some guidelines include the use of mebendazole in children as young as 6 months.¹¹ A double-blind, placebo-controlled, randomized trial by Motressor et al., 2002 in children under 24 months showed no statistical significance in the incidence of adverse effects in the treatment

and control groups receiving mebendazole (500 mg).¹² WHO recommends 200 mg in children below 24 months.¹³

Topical agents are an alternative treatment option, though they can be difficult to obtain. A case report of CLM treatment using topical anti-helminth therapy in an infant 2 months of age supports this approach.¹⁴ We treated our patient with clinic made 10% albendazole from three 400 mg tablets mixed in measured 12 g of petroleum jelly. This was done because of limited data on the use of anti-helminth therapy in infants less than 6 months and the need to reduce side effects. This agrees with a case report by Eric Caumes et al.¹⁵ on the efficacy of albendazole ointment on cutaneous larva migrans in two young children.¹⁶

4 | CONCLUSION

Cutaneous larva migrans is a commonly encountered entity in sub-Saharan Africa. However, limited data exist on the safety of existing anti-helminthic therapy in the management of infants especially those below 6 months. Available options are also scarce to find in a low-resource-limited setting posing a challenge to the management of these cases. We presented a case of a 3-month-old infant who attained complete resolution of a cutaneous larva migrans using topical albendazole therapy.

ACKNOWLEDGEMENT

None.

CONFLICT OF INTEREST

The authors declare no conflict of interest.

AUTHOR CONTRIBUTIONS

Eria Muwanguzi wrote this case report. Mubaraka Kayiira, Derrick Kasozi, and Enos Kigozi assisted in writing the discussion.

ETHICAL APPROVAL

Verbal consent was given by the mother, and the identity of both the mother and baby remains concealed.

CONSENT

Published with written consent of the patient.

DATA AVAILABILITY STATEMENT

The data of the child can be found at Luuka Health Centre 4, Luuka.

ORCID

Eria Muwanguzi  <https://orcid.org/0000-0001-5943-299X>

REFERENCES

1. Hookworm-related cutaneous larva migrans - UpToDate. <https://www.uptodate.com/contents/hookworm-related-cutaneous-larva-migrans>. Accessed August 12, 2021.
2. Monsel G, Caumes E. Recent developments in dermatological syndromes in returning travelers. *Curr Opin Infect Dis*. 2008;21(5):495-499.
3. Vos T, Barber RM, Bell B, et al. Global, regional, and national incidence, prevalence, and years lived with disability for 301 acute and chronic diseases and injuries in 188 countries, 1990-2013: a systematic analysis for the global burden of disease study 2013. *Lancet*. 2015;386(9995):743-800.
4. Sherman SC, Radford N. Severe infestation of cutaneous larva migrans. *J Emerg Med*. 2004;26(3):347-349.
5. Tan SK, Liu TT. Cutaneous larva migrans complicated by Löffler syndrome. *Arch Dermatol*. 2010;146(2):210-212.
6. Soil-transmitted helminth infections [Internet]. 2021. Available from: <https://www.who.int/news-room/fact-sheets/detail/soil-transmitted-helminth-infections>. Accessed August 15, 2021.
7. Kabatereine NB, Tukahebwa EM, Kazibwe F, et al. Short communication: soil-transmitted helminthiasis in Uganda: epidemiology and cost of control. *Trop Med Int Health*. 2005;10(11):1187-1189.
8. Mascarini-Serra L. Prevention of soil-transmitted helminth infection. *J Glob Infect Dis*. 2011;3(2):175-182.
9. Schuster A, Lesshaft H, Reichert F, et al. Hookworm-related cutaneous larva migrans in northern Brazil: resolution of clinical pathology after a single dose of ivermectin. *Clin Infect Dis*. 2013;57(8):1155-1157.
10. Levy M, Martin L, Bursztejn A, et al. Ivermectin safety in infants and children under 15 kg treated for scabies: a multicentric observational study. *Br J Dermatol*. 2020;182(4):1003-1006.
11. World Health Organization. *Report of the WHO informal consultation on the use of praziquantel during pregnancy/lactation and albendazole/mebendazole in children under 24 months: Geneva, 8-9 April 2002*. World Health Organization; 2003.
12. Nematode infections - Clinical guidelines [Internet]. 2021. Available from: <https://medicalguidelines.msf.org/viewport/CG/english/nematode-infections-16689807.html>. Accessed August 15, 2021.
13. World Health Organization. *Guideline: preventive chemotherapy to control soil-transmitted helminth infections in at-risk population groups*. World Health Organization; 2017.
14. WHO Deworming in children [Internet]. WHO. World Health Organization; 2021. Available from: http://www.who.int/elena/titles/guidance_summaries/deworming-children/en/. Accessed August 18, 2021.
15. Siddalingappa K, Murthy SC, Herakal K, Kusuma MR. Cutaneous larva migrans in early infancy. *Indian J Dermatol*. 2015;60(5):522.
16. Caumes E. Efficacy of albendazole ointment on cutaneous larva migrans in 2 young children. *Clin Infect Dis*. 2004;38(11):1647-1648.

How to cite this article: Muwanguzi E, Kayiira M, Kasozi D, Kigozi E. Cutaneous larva migrans in early infancy: A Ugandan case report. *Clin Case Rep*. 2021;9:e05080. <https://doi.org/10.1002/ccr3.5080>