

### **CASE REPORT**

# Leukemia Cutis in Chronic Neutrophilic Leukemia Associated with Colony Stimulating Factor 3 Receptor Mutation: Clinical Severity Paralleled with Hematologic **Abnormality**

Osung Kwon, Joonsoo Park, Hyun Chung, Kyung Duck Park<sup>1</sup>

Department of Dermatology, School of Medicine, Daegu Catholic University, <sup>1</sup>Department of Dermatology, School of Medicine, Kyungpook National University, Kyungpook National University Hospital, Daegu, Korea

Cutaneous lesions of leukemia cutis (LC) by chronic neutrophilic leukemia (CNL) have been merely reported due to the rare occurrences of CNL. Furthermore cutaneous lesions in relation to clinical severity have been far less studied. A 70-year-old man presented with multiple violaceous papules and excoriations on both lower extremities. The diagnosis was LC based on histologic and laboratory evaluation and the origin was elaborated as CNL with the confirmation of colony stimulating factor 3 receptor (CSF3R) mutation. Interestingly, the patient presented clinical severity in a parallel manner to the hematologic abnormality. To the best of our knowledge, there has been no reported case of CSF3R confirmed LC in CNL featuring explicit skin eruption in relation to laboratory findings. (Ann Dermatol 31(6) 673 ~ 677, 2019)

## -Keywords-

Colony-stimulating factors 3 receptor, Leukemia cutis, Leukemia, neutrophilic, chronic

Received August 6, 2018, Revised October 16, 2018, Accepted for publication October 18, 2018

Corresponding author: Kyung Duck Park, Department of Dermatology, Kyungpook National University Hospital, 130 Dongdeok-ro, Jung-gu, Daegu 41944, Korea. Tel: 82-53-420-5838, Fax: 82-53-426-0770, E-mail: gdpk1217@knu.ac.kr

ORCID: https://orcid.org/0000-0002-6067-7262

This is an Open Access article distributed under the terms of the Creative Commons Attribution Non-Commercial License (http://creativecommons. org/licenses/by-nc/4.0) which permits unrestricted non-commercial use, distribution, and reproduction in any medium, provided the original work

Copyright © The Korean Dermatological Association and The Korean Society for Investigative Dermatology

## INTRODUCTION

Leukemia cutis (LC) is characterized as infiltration of leukemic cells into the skin resulting in various cutaneous lesions<sup>1</sup>. While the incidence of LC varies on the underlying malignancy, its association with chronic neutrophilic leukemia (CNL) is extremely rare, limited to only a few case reports<sup>2</sup>. Moreover, previous cases of LC undervalued the hematologic correlation to the severity of skin presentation since LC often arises in advanced stages with short survival periods. Although, colony stimulating factor 3 receptor (CSF3R) mutation has further elucidated the nature of CNL, its association with the clinical significance of LC was not underscored<sup>3</sup>. Herein, we report the first case of LC associated with CNL confirmed through CSF3R gene mutation, featuring explicit skin eruption in a paralleled manner to hematologic abnormality.

## **CASE REPORT**

A 70-year-old man presented with multiple erythematous to violaceous papules and excoriations on both lower extremities for two weeks. The lesions started as pea-sized papules on both ankles and had spread to the entire lower extremities. The nature of excoriation occasionally bled and had been macerated. Subsequent oral steroid and empiric antibiotics failed to alleviate the lesions. The patient had no medical condition or family history of skin cancer and was otherwise in good health. Vital signs were stable and numerous non-tender 1 to 2 cm sized papules overlying erythema with pitting edema were present on physical examination (Fig. 1A).

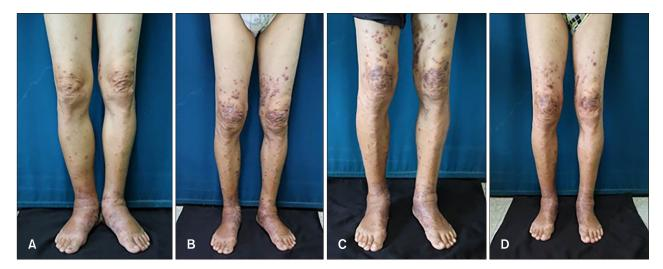

**Fig. 1.** Serial clinical images. (A) Skin lesion at initial visit featuring multiple red to violaceous papules and plaques with severe oozing and edema on the feet, leukocyte count (63,500/mm³) (B) Aggravation of skin lesion after dosage reduction of hydroxyurea (hydroxycarbamide 0.5 g) leukocyte count (113,000/mm³) (C) Aggravation of skin lesion despite initial dosage of hydroxyurea (hydroxycarbamide 1 g) leukocyte count (98,150/mm³) (D) Improvement of skin lesion after double of initial hydroxyurea dosage (hydroxycarbamide 2 g) with concomitant improvement of leukocytosis, leukocyte count (22,000/mm³).

Laboratory results revealed severe leukocytosis (63,500/mm<sup>3</sup>), elevated erythrocyte sedimentary rate (41 mm/h), elevated C-reactive protein (24.3 mg/L) with high turnover markers including alkaline phosphatase (458 U/L) and lactate dehydrogenase (1,067 U/L). Splenomegaly and hepatomegaly were observed on enhanced abdominal computed tomography. Peripheral blood smear revealed major percentages of neutrophils with all stages of neutrophilic precursor cells including promyelocytes, myelocytes and metamyelocytes (Fig. 2A). Counting of peripheral blood smear revealed over 90% of segmental neutrophils with 4.6% of neutrophilic precursor cells. Bone marrow biopsy remarked hypercellular nature with abundant neutrophils and scanty erythroid cells and megakaryocytes (Fig. 2B). Skin biopsy performed on the latest erupted lesion revealed diffuse dermal infiltration of inhomogeneous neutrophils with pustules on scanning magnification (Fig. 2C). Higher magnification showed variable sizes and shapes in nucleus with both mature and immature neutrophilic components. Atypia and mitotic figures were also pronounced (Fig. 2D). Bizarrely large cells with multiple segmented bands are dispersed with heavy infiltration of neutrophils (Fig. 2E). Staining of myeloperoxidase was consistent with the leukemic nature of the infiltrates (Fig. 2F). The patient was initially diagnosed with chronic myelogenous leukemia. However, evaluation of CSF3R gene mutation was performed when negative results were confirmed in BCL-ABR, JAK2, and V617F tests. The pathologic variant was observed at the 1,853th base-sequence, where cytosine was transferred to thymine, leading to subsequent

substitution of threonine to isoleucine (Fig. 3).

Oral hydroxyurea at a dose of 500mg twice a day and daily cefazolin 2 g was given to the patient. After one week, both the leukocyte count and skin lesions improved. Antibiotics were withdrawn and hydroxyurea was reduced to half of the initial dosage. After two weeks, the previously improved skin lesions aggravated in response to marked increase of leukocyte count (Fig. 1B). Hydroxyurea was raised to the initial dosage, however, cutaneous lesions and leukocytosis showed no improvements (Fig. 1C). Dosage of hydroxyurea was doubled for two weeks and the severity of skin lesion mitigated as the level of leukocytosis decreased (Fig. 1D). After two months, the patient was administered with interferon alpha and no further drastic fluctuation in both skin lesion and leukocyte counts were observed since then. All photographic materials for the purpose of publication were displayed with the patient's consent.

## **DISCUSSION**

According to the revised 2016 World Health Organization (WHO) diagnostic criteria for CNL, the addition of *CSFR*T618I or other membrane proximal *CSF3R* mutations play a significant role in redefining of the disease<sup>4,5</sup> (Table 1). Previous diagnostic criteria were limited based on laboratory and clinical characteristics and mainly exclusions of other myeloproliferative diseases<sup>6</sup>. The patient in the case presented features consistent to LC regardless of the *CSF3R* gene analysis.

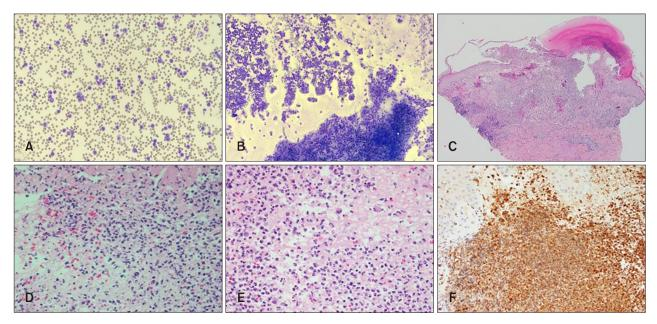

**Fig. 2.** (A) Peripheral blood smear exhibits dominantly abundant nature of segmented and band form neutrophils with all stages of neutrophil precursors including promyelocytes, myelocyte and metamyelocyte. (B) Bone marrow biopsy reveals hypercellularity of cells and red marrow with dominant number of neutrophilic granulocytes bearing normal maturation. Myelobastic cells are less than 5% on the captured microscopic field. (C) Scanning magnification of the skin biopsy revealed diffuse infiltration of inhomogenous neutrophils with pustular formation (H&E, ×40). (D) Higher magnification reveals variable sizes and shapes of both the nucleus and the cells with characteristics (H&E, ×400). (E) Both immature and mature neutrophilic components are shown with low degree of atypia in size and shapes (H&E, ×400). (F) Positive immunohistochemical staining result to myeloperoxidase stain is observed (MPO, ×200).

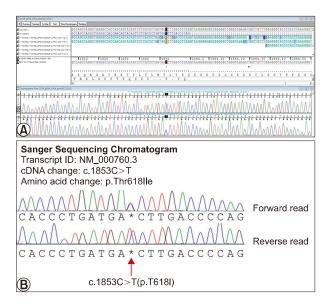

**Fig. 3.** Genetic study of the colony stimulating factor 3 receptor through Sanger gene deoxyribonucleic acid (DNA) sequencing chromatogram analysis. (A) Original transcript of the sequenced data (SCLLAB 20170209-310878). (B) Extracted sequence of the abnormality exhibiting pathologic variant at the 1,853th base-sequence, where cytosine was transferred to thymine, leading to subsequent substitution of threonine to isoleucine (red arrow).

Infectious or reactive natures of the disease was unlikely due to ineffectiveness of steroids and antibiotics therapies. Gradual onset without tenderness were distant from the characteristics of reactive neutrophilic dermatosis, especially that of the Sweet's syndrome. Abnormal laboratory results and pathologic expression to myeloperoxidase staining with good response to chemotherapy were conclusive clues to diagnosing malignant leukemic cells. However instead of further immunohistochemical stains to differentiate the origin from other myeloid disorders, the patient was confirmed directly of CNL with positive mutation finding of the *CSF3R* gene.

While cutaneous presentation in CNL has been seldom reported, usual manifestations are erythematous to violaceous papules on varying parts of the body. A similar case of CNL without evaluation *CSF3R* gene mutation revealed red to violaceous plaques on whole body. Gingival hypertrophy or purpura was also reported but these lesions required differential diagnoses with other myeloid malignancies including leukemic vasculitis and malignancy-associated Sweet's syndrome<sup>3,7</sup>. There are no carefully carried studies regarding cutaneous distinction of LC of CNL. Interestingly, the present case showed some level of paralleled pattern between hematologic abnormality and cuta-

Table 1. WHO 2016 Revised Diagnostic Criteria for chronic neutrophilic leukemia

1. Peripheral blood WBC  $\geq 25 \times 10^9 / L$ 

Segmented neutrophils plus band forms ≥80% of WBC

Neutrophil precursors (promyelocytes, myelocytes, and metamyelocytes) < 10% of WBC

Myeloblasts rarely observed

Monocyte count  $< 1 \times 10^9 / L$ 

No dysgranulopoiesis

2. Hypercellular bone marrow

Neutrophil granulocytes increased in percentage and number

Normal neutrophil maturation

Myeloblasts <5% of nucleated cells

- 3. Not meeting WHO criteria for BCR-ABL1+ CML, PV, ET, or PMF
- 4. No rearrangement of PDGFRA, PDGFRB, or FGFR1, or PCM1-JAK2
- 5. Presence of CSF3RT618I or other activating CSF3R mutation

In the absence of a *CSFR3R* mutation, persistent neutrophilia (at least 3 months), splenomegaly, and no identifiable cause of reactive neutrophilia including absence of a plasma cell neoplasm or, if present, demonstration of clonality of myeloid cells by cytogenetic or molecular studies

WHO: World Health Organization, WBC: white blood cells, CML: chronic myeloid leukemia, PV: polycythemia vera, ET: essential thrombocythemia, PMF: primary myelofibrosis.

neous presentation. As anti-inflammatory regimen including oral systemic steroids was not shown to be effective, direct and a more constant stimulation triggering neutrophilia other than reactive nature was more explanatory regarding this phenomenon. In general, skin manifestations in the context of myeloid malignancy may represent disease progression and often portends a poor prognosis<sup>8</sup>. The correlations are usually manifested through histopathogic evaluation which also signifies leukemic blastic phase and herald the transformation into acute leukemia in cases of myelodysplastic syndrome<sup>8-11</sup>. However, an emphasis on hematologic correlation has been undervalued. The present case underscores the comparative relation between the number of immature leukocytes and its subsequent cutaneous presentation. The nature of this parallelism is usually exhibited in reactive neutrophilic dermatoses such as Sweet's syndrome and pyoderma gangrenosum<sup>12,13</sup>.

Upon the discovery of *CSF3R*, cutaneous lesions in consequence to the downstream effects of *CSF3R* stimulation can be construed. The *CSF3R*, belonging to the granulocytecolony-stimulating-factor-receptor, is critical for neutrophils at both steady and granulopoietic states<sup>14</sup>. Such stimulation were reported to be associated with various cytokines leading to heavy infiltration of neutrophils which resulted in various neutrophilic dermatosis<sup>15</sup>. Recently, the murine model transplanted with *CSF3R*T618I-expressing hematopoietic cells was manifested with granulocytic infiltration of the spleen and liver<sup>16</sup>.

Even though, the precise pathophysiology of genetic role and the distinction between pathogenesis of LC and cutaneous presentations remain to be elucidated, this is the

first case to report the lesions of LC in accordance to the revised 2016 WHO criteria associated with the genetic mutation of CSF3R. Previous case of LC in CNL lacked evaluation of CSF3R and the nature of mature segmented neutrophils was not dominant<sup>6</sup>. As LC in CNL lacks specific clinical distinction, confusing cases demonstrating clinical, hematologic and pathologic correlation may consider the CSF3R gene analysis after all markers of hematologic malignancy fails to reach a diagnosis. Furthermore, elucidation of CSF3R gene analysis limits unnecessary diagnostic measures and inappropriate treatments caused by unwariness of the disease or the diagnosis. Finalized diagnosis with the inclusionary criterion of the gene abnormality with further understanding of the downstream effects may generate a better understanding of the disease and promote sounder treatment options based on causative grounds.

### CONFLICTS OF INTEREST

The authors declare no conflicts of interest.

## **ORCID**

Osung Kwon, https://orcid.org/0000-0001-8527-5270 Joonsoo Park, https://orcid.org/0000-0003-1354-2311 Hyun Chung, https://orcid.org/0000-0001-5300-1339 Kyung Duck Park, https://orcid.org/0000-0002-6067-7262

# **REFERENCES**

1. Cronin DM, George TI, Sundram UN. An updated approach

- to the diagnosis of myeloid leukemia cutis. Am J Clin Pathol 2009;132:101-110.
- Li AW, Yin ES, Stahl M, Kim TK, Panse G, Zeidan AM, et al. The skin as a window to the blood: cutaneous manifestations of myeloid malignancies. Blood Rev 2017;31:370-388.
- 3. Elliott MA, Tefferi A. Chronic neutrophilic leukemia 2016: update on diagnosis, molecular genetics, prognosis, and management. Am J Hematol 2016;91:341-349.
- 4. Maxson JE, Tyner JW. Genomics of chronic neutrophilic leukemia. Blood 2017;129:715-722.
- Arber DA, Orazi A, Hasserjian R, Thiele J, Borowitz MJ, Le Beau MM, et al. The 2016 revision to the World Health Organization classification of myeloid neoplasms and acute leukemia. Blood 2016;127:2391-2405.
- 6. Willard RJ, Turiansky GW, Genest GP, Davis BJ, Diehl LF. Leukemia cutis in a patient with chronic neutrophilic leukemia. J Am Acad Dermatol 2001;44(2 Suppl):365-369.
- Elliott MA, Hanson CA, Dewald GW, Smoley SA, Lasho TL, Tefferi A. WHO-defined chronic neutrophilic leukemia: a long-term analysis of 12 cases and a critical review of the literature. Leukemia 2005;19:313-317.
- 8. Cho-Vega JH, Medeiros LJ, Prieto VG, Vega F. Leukemia cutis. Am J Clin Pathol 2008;129:130-142.
- Patel LM, Maghari A, Schwartz RA, Kapila R, Morgan AJ, Lambert WC. Myeloid leukemia cutis in the setting of myelodysplastic syndrome: a crucial dermatological diag-

- nosis. Int J Dermatol 2012;51:383-388.
- 10. Avivi I, Rosenbaum H, Levy Y, Rowe J. Myelodysplastic syndrome and associated skin lesions: a review of the literature. Leuk Res 1999;23:323-330.
- Kaddu S, Zenahlik P, Beham-Schmid C, Kerl H, Cerroni L. Specific cutaneous infiltrates in patients with myelogenous leukemia: a clinicopathologic study of 26 patients with assessment of diagnostic criteria. J Am Acad Dermatol 1999; 40(6 Pt 1):966-978.
- Rochet NM, Chavan RN, Cappel MA, Wada DA, Gibson LE. Sweet syndrome: clinical presentation, associations, and response to treatment in 77 patients. J Am Acad Dermatol 2013;69:557-564.
- 13. Cohen PR, Holder WR, Tucker SB, Kono S, Kurzrock R. Sweet syndrome in patients with solid tumors. Cancer 1993; 72:2723-2731.
- 14. Manz MG, Boettcher S. Emergency granulopoiesis. Nat Rev Immunol 2014;14:302-314.
- Maalouf D, Battistella M, Bouaziz JD. Neutrophilic dermatosis: disease mechanism and treatment. Curr Opin Hematol 2015;22:23-29.
- Fleischman AG, Maxson JE, Luty SB, Agarwal A, Royer LR, Abel ML, et al. The CSF3R T618I mutation causes a lethal neutrophilic neoplasia in mice that is responsive to therapeutic JAK inhibition. Blood 2013;122:3628-3631.