Check for updates

OPEN ACCESS

EDITED BY Xiaofeng Yang, Temple University, United States

REVIEWED BY Bernhard Maisch, University of Marburg, Germany Paul C. Tang, University of Michigan, United States

*CORRESPONDENCE Lun Li allan7579@163.com

SPECIALTY SECTION

This article was submitted to Cardiovascular Therapeutics, a section of the journal Frontiers in Cardiovascular Medicine

RECEIVED 26 March 2022 ACCEPTED 23 June 2022 PUBLISHED 22 July 2022

CITATION

Li H and Li L (2022) Successful treatment of fulminant myocarditis with intra-aortic balloon pump counterpulsation combined with immunoglobulin and glucocorticoid in a young male adult. *Front. Cardiovasc. Med.* 9:905189. doi: 10.3389/fcvm.2022.905189

COPYRIGHT

© 2022 Li and Li. This is an open-access article distributed under the terms of the Creative Commons Attribution License (CC BY). The use, distribution or reproduction in other forums is permitted, provided the original author(s) and the copyright owner(s) are credited and that the original publication in this journal is cited, in accordance with accepted academic practice. No use, distribution or reproduction is permitted which does not comply with these terms.

Successful treatment of fulminant myocarditis with intra-aortic balloon pump counterpulsation combined with immunoglobulin and glucocorticoid in a young male adult

Huanhuan Li and Lun Li*

Department of Cardiology, Wuhan Fourth Hospital, Wuhan, China

Background: Fulminant myocarditis (FM) is a serious non-specific inflammatory disease of the myocardium. FM tends to occur in adolescents and the course of the disease progresses rapidly. It is prone to cardiogenic shock (CGS) and multiple organ failure (MOF) with high mortality. We report a case of FM with CGS and MOF in a young male who was successfully treated with intra-aortic balloon pump counterpulsation (IABP) combined with intravenous immunoglobulin (IVIG) and glucocorticoid (GC).

Case summary: A 21-year-old previously healthy man presented with fever, headache, and chest tightness. He came to the hospital for emergency treatment. The laboratory data showed that the levels of serum cardiac troponin I (cTnI), N-terminal B-type natriuretic peptide (NT-proBNP), myocardial zymogram, and neutrophils increased. Echocardiography showed pericardial effusion and decreased left ventricular systolic function. ECG showed diffuse ST-segment elevation. He was clinically diagnosed with FM and admitted to the intensive care unit for treatment. Within 48 h of admission, the clinical course of the patient deteriorated rapidly, with CGS accompanied by MOF, high atrioventricular block (AVB), and ventricular tachycardia (VT). After using mechanical circulatory support (MCS) therapy with IABP, IVIG, GC, continuous renal replacement therapy (CRRT), and mechanical ventilation complicated with a temporary cardiac pacemaker, he recovered normal cardiac function. He made a full recovery and was discharged home on day 21.

Discussion: For patients with FM, early diagnosis, close monitoring, timely use of MCS devices, and active comprehensive treatment are very important. MCS devices such as IABP can become lifesaving tools for the treatment of FM.

KEYWORDS

fulminant myocarditis, intra-aortic balloon counterpulsation pump, immunoglobulin, glucocorticoid, cardiogenic shock, multiple organ failure, case report

Introduction

Fulminant myocarditis (FM) is a sudden and lifethreatening myocardial disease, which is characterized by atypical clinical symptoms, rapid disease progression, and a high risk of death without timely treatment (1-3). Viral infection is the most common cause of FM (4). When FM occurs, the virus causes direct damage to the myocardium and a secondary immune response causes indirect damage to the myocardium. These cause rapid and serious damage to the heart, resulting in the rapid decline in cardiac function and serious hemodynamic disorders (5, 6). Mechanical circulatory support (MCS) devices are recommended for patients with FM with poor response to drug therapy (3, 7). We describe a young male FM case of cardiogenic shock complicated with multiple organ failure (MOF), which was successfully treated with intraaortic balloon pump counterpulsation (IABP) combined with intravenous immunoglobulin (IVIG) and glucocorticoid (GC).

Case presentation

On 17 August 2018, a previously healthy 21-year-old man living in Wuhan developed fever, headache, and chest tightness after catching a cold, with a maximum temperature of 39.0°C. He also developed symptoms of dry cough, nausea and vomiting. He did not suffer from syncope, abdominal pain, diarrhea, jaundice, black stool, frequent urination, urgent urination, pain, and other discomforts. He went to the community hospital to see a doctor and was treated with mezlocillin, sulbactam, and diclofenac sodium. The symptoms of headache and chest tightness could not be relieved. At the same time, he had dyspnea and decreased activity. For further treatment, he came to Wuhan Fourth Hospital at 5 p.m. on 21 August 2018. He had no history of heart disease, no family history of heart disease, and no history of food or drug allergies. He did not smoke or drink alcohol and had not undergone any major surgery, trauma, blood transfusion, or intravenous drug abuse before onset.

In the emergency department, his vital signs and physical examination were as follows: body temperature (T) 38.4°C, respiratory rate (RR) 23 beats/min (bpm), blood pressure (BP) 106/72 mm Hg, pulse (P) 98 bpm, oxygen saturation (SpO₂) 98% (indoor air), pupil diameter 2 mm, and sensitive bilateral light reflex. No swelling of superficial lymph nodes is found in the whole body. The breath sounds of both the lungs were thick during auscultation and no dry and wet rales were heard. The heart rate (HR) was 98 bpm, the heart sound was low and dull, and there was no murmur in each valve area. The abdomen was flat and soft, the Murphy sign was negative, the liver, spleen, and subcostal were not reached, there was no edema in both the lower limbs, and the pathological sign was negative. Admission laboratory tests showed (Supplementary Table 1): leukocyte

count 6.75 \times 10^{Λ} 9/L, neutrophils 68.2%, lymphocytes 18.7%, eosinophils 0.3%, amylase 24 U/l, total bilirubin 27.6 µmol/l, direct bilirubin 13.3 µmol/l, blood potassium 3.5 mmol/l, creatinine 107.5 µmol/l, random blood glucose 7.51 mmol/l, cardiac troponin I (cTnI) 38.678 ng/ml, N-terminal B-type natriuretic peptide (NT-proBNP) 8,480 ng/ml, creatine kinase (CK) 1,203 U/l, creatine kinase-MB (CK-MB) 55 U/l, lactate dehydrogenase (LDH) 406 U/l, alanine aminotransferase (ALT) 21 U/l, aspartate aminotransferase (AST) 114 U/l, and procalcitonin (PCT) 0.47 ng/ml. ECG showed: sinus rhythm, right bundle branch block, and ST-segment elevation in leads II, III, aV_F , and V_2-V_6 (diffuse) (Figure 1A). Transthoracic echocardiography showed pericardial effusion [the maximum anterior-posterior diameter of the posterior dark area of the left ventricular posterior wall was 0.8 cm (Figure 2A), the maximum anterior-posterior diameter of the dark area of the left ventricular inferior wall was 1.2 cm (Figure 2B), and the anterior-posterior diameter of the dark area of the xiphoid process was 2.5 cm (Figure 2C)] and the left ventricular systolic function decreased [left ventricular ejection fraction (LVEF) = 42%]. Brain CT showed no abnormality. Chest CT showed a few fibrous foci in both the lungs (Figure 2G). Massive pericardial effusion and blurred pericardial fat space are also present, considering the possibility of inflammatory lesions (Figure 2J). Abdominal CT showed intrahepatic bile duct calculi.

As a result of these clinical findings, he was suspected of being diagnosed with FM and was admitted to the intensive care unit. Anti-infective (piperacillin and sulbactam) and antiviral (astragalus and oseltamivir) treatments were given; vitamin C and coenzyme Q10 were started to be taken. Then, we screened the viruses that may cause myocarditis, namely, coxsackievirus (CV) B3, CV B5, enterovirus, and cytomegalovirus, which were negative. The antimyocardial virus antibody test was negative. Other viral screening tests, such as hepatitis antibody, HIV antibody, and syphilis antibody, were negative (**Supplementary Table 1**).

His clinical course was as follows (Figure 3). His body temperature gradually decreased 24 h after admission, but he still had headache, nausea, and vomiting. The output was significantly less than the input. The vital signs monitoring showed that: temperature 36.5°C, RR 24 bpm, BP 90/60 mm Hg, HR 110 bpm, and SpO₂ 92% (nasal catheter oxygen inhalation). The results of myocardial zymogram and cardiac injury markers increased further: cTnI 36.2786 ng/ml, NTproBNP 13,427 ng/ml, CK 1,694 U/l, CK-MB 90 U/l, LDH 491 U/l, ALT 47 U/l, AST 154 U/l, creatinine 102.3 µmol/l, total bilirubin 25 μ mol/l, direct bilirubin 11.6 μ mol/l, PCT 0.6 mg/dl, and arterial blood gas [pH 7.46, partial pressure of arterial carbon dioxide (PaCO₂) 29 mm Hg, partial pressure of arterial oxygen (PaO₂) 268 mm Hg, bicarbonate (HCO₃⁻) 20.6 mmol/l, alkali residue (BE⁻) 2.2, and lactic acid (Lac) 2.1 mmol/l]. Combined with laboratory examination, FM combined with

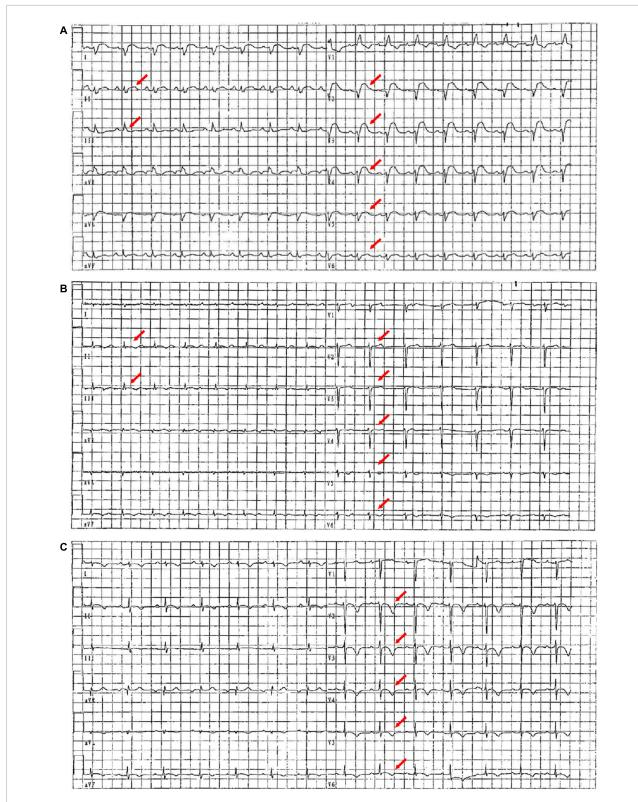

FIGURE 1

ECG images on the first day, the seventh day, and the 20th day of admission. (A) On the first day of admission, ECG showed sinus rhythm, right bundle branch block, and diffuse ST-segment elevation (red arrow). (B) On the seventh day of admission, ECG showed sinus rhythm and diffuse ST-segment elevation that improved significantly (red arrow). (C) On the 20th day of admission, ECG showed sinus rhythm with extensive anterior wall T-wave inversion (red arrow).

03

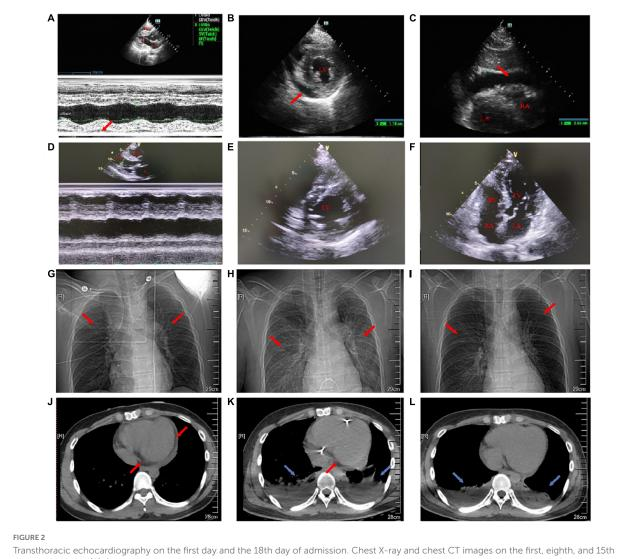

Transthoracic echocardiography on the first day and the 18th day of admission. Chest X-ray and chest CT images on the first, eighth, and 15th day of admission. (A) On the first day of admission, the maximum anterior–posterior diameter of the posterior dark area of the left ventricular posterior wall on the long-axis view of transthoracic echocardiography was 0.8 cm (red arrow). (B) On the first day of admission, the maximum anterior–posterior diameter of the adv of admission, the maximum anterior–posterior diameter of the dark area of the lower wall of the left ventricle on the short-axis view of transthoracic echocardiography was 1.2 cm (red arrow). (C) On the first day of admission, transthoracic echocardiography showed that the anterior–posterior diameter of the dark area of the adv of admission, transthoracic echocardiagraphy was 1.2 cm (red arrow). (C) On the first day of admission, transthoracic echocardiagraphy was 2.5 cm (red arrow). (D) On the 18th day after admission, the pericardial effusion on the long-axis view of transthoracic echocardiography was less than that before. (E) On the 18th day of admission, transthoracic echocardiagraphy was less than that before. (F) On the 18th day of admission, transthoracic echocardiography four-chamber view. (G) On the first day of admission, a chest X-ray showed a few fibrous foci in both the lungs (red arrow). (H) On the eighth day of admission, the chest X-ray showed a little inflammation of the left upper lung (red arrow). (J) On the first day of admission, the cross-section of the chest CT soft-tissue window showed that the pericardial affusion was a large amount of pericardial effusion with bilateral lower lung insufficiency (blue arrow) and a small amount of pericardial effusion (red arrow). (L) On the 15th day of admission, the cross-section of the chest CT soft-tissue window showed bilateral pleural effusion with bilateral lower lung insufficiency (blue arrow) and a small amount of pericardial effusion (red arrow). (L) On the 15th day of admission, the c

acute left heart failure and upper respiratory tract infection was considered. Non-invasive ventilator-assisted respiration (continuous positive airway pressure under 12 cm H₂O to maintain adequate tissue oxygenation) was given and circulating agonists (dopamine 7.5 μ g/kg/min) were added to maintain blood pressure. At the same time, IVIG (40 g/day in the first 2 days and gradually decrease in the next few days) and

intravenous GC (200 mg/day of methylprednisolone in the first 3 days and gradually decreasing in the next few days) treatment started. Furosemide was injected intravenously to optimize intravascular volume.

On the 42nd h of admission, he developed irritability, panting, sitting up, and breathing and the output was still less than the intake. Physical examination suggested: temperature

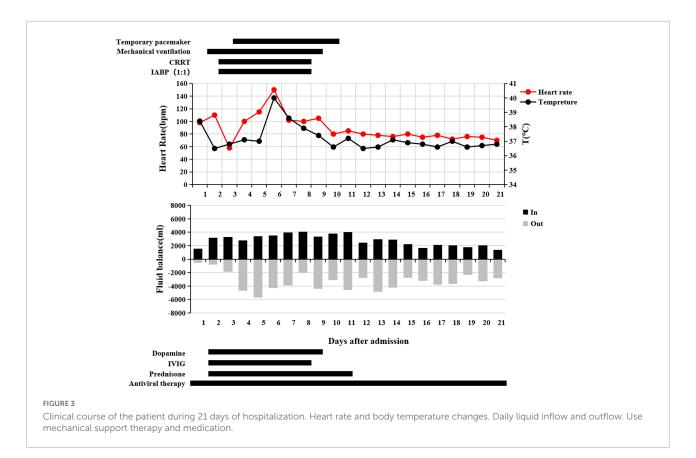

36.8°C, RR 36 bpm, BP 90/42 mm Hg (maintained by 10 µg/kg/min of dopamine), HR 118 bpm, SpO₂ 90% (noninvasive ventilator-assisted respiration), low respiratory sounds in both the lungs, and audible moist rales. Laboratory tests became worse: NT-proBNP 16,163 ng/ml, CK 1,809 U/l, CK-MB 110 U/l, LDH 1,469 U/l, ALT 47 U/l, AST 154 U/l, and the level of anaerobic metabolism in arterial blood is very high (pH 7.20, PaCO₂ 26 mm Hg, PaO₂ 73 mm Hg, HCO₃⁻ 10.2 mmol/l, BE⁻ 13.6, and Lac 10.9 mmol/l). Echocardiography showed pericardial effusion (small to medium volume, the maximum anterior-posterior diameter of the dark area of the lower wall of the left ventricle was 2.0 cm, and the anterior-posterior diameter of the dark area of the inferior xiphoid process was 1.0 cm) and the left ventricular systolic function decreased further (LVEF = 38%). Color Doppler ultrasound of the thoracic cavity showed bilateral pleural effusion (5.9 cm on the left and 6.8 cm on the right). Surgical pericardium and pleural puncture were not performed because there was no safe puncture space. The patient was considered to have CGS combined with MOF and had a poor response to vasoactive drugs. After obtaining informed consent, we immediately gave IABP (counterpulsation pressure 110 mm Hg, counterpulsation ratio 1:1), continuous renal replacement therapy (CRRT), and endotracheal intubation with ventilatorassisted respiration (continuous positive airway pressure under 15 cm H₂O to maintain sufficient tissue oxygenation) and

then the upper gastric tube was given to ensure intestinal nutrition. He developed Adams–Stokes syndrome during CRRT and developed a third-degree atrioventricular block (AVB) after rescue. We gave him temporary pacemaker implantation. Continuous administration of heparin through an infusion pump maintained an activated partial thrombin time of 70–100 s to prevent left ventricular thrombosis. Intermittent transfusion ensured that a hemoglobin level was greater than 90 g/l.

The subsequent days of treatment were maintained using a combination of IABP, CRRT, mechanical ventilation, a temporary pacemaker, and drug support. The patient's body temperature was normal, the urine output also continued to increase, and the water balance gradually tended to be negative (**Figure 3**). Cardiac injury markers such as cTnI (**Figure 4A**), NT-proBNP (**Figure 4B**), and myocardial zymogram tended to improve (**Figure 4E**), leukocyte count (**Figure 4E**), liver function (**Figure 4F**), and renal function (**Figure 4G**). Echocardiography indicates gradual improvement of LVEF (**Figure 4H**) and the level of anaerobic metabolism in arterial blood decreased (pH 7.40, PaCO₂ 30 mm Hg, PaO₂ 77 mm Hg, HCO₃⁻ 18.6 mmol/l, BE⁻ 5.4, and Lac 5.0 mmol/l).

On the sixth day of admission, the patient had a fever again, with a temperature of 40.0°C. Three cases of ventricular tachycardia (VT) and ventricular fibrillation were corrected by electrocardiography and amiodarone.

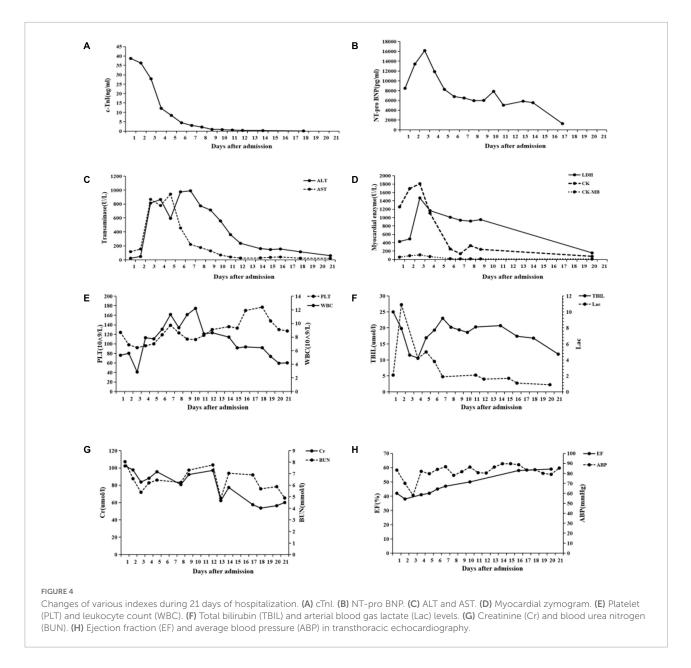

On the seventh day of admission, the patient's body temperature decreased and the level of anaerobic metabolism in arterial blood further decreased (pH 7.43, PaCO₂ 33 mm Hg, PaO₂ 90 mm Hg, HCO_3^- 21.9 mmol/l, BE⁻ 1.9, and Lac 1.9 mmol/l), suggesting that organ perfusion was improved and relevant laboratory indexes tended to be improved (**Figure 4**). ECG showed that sinus rhythm and diffuse ST-segment elevation were significantly improved (**Figure 1B**). Echocardiography showed that the pericardial effusion decreased gradually (less to medium, the maximum anterior-posterior diameter of the dark area of the lower wall of the left ventricle was 0.8 cm) and the left ventricular systolic function was higher than that of front (LVEF = 47%). Color Doppler ultrasound of the thoracic cavity showed bilateral

pleural effusion (2.6 cm on the left and 4.3 cm on the right). Brain CT showed no abnormality. Chest CT showed inflammation in the upper lobe of the left lung and the middle lobe of the right lung (Figure 2H), bilateral pleural effusion and bilateral lower lung insufflation (Figure 2K), and a small amount of pericardial effusion. Abdominal CT showed changes in peritoneal exudation and pelvic effusion. Considering the reduced demand for mechanical support, they stopped CRRT support.

On the ninth day of admission, IABP was pulled out, endotracheal intubation was pulled out, and ventilator treatment was stopped. The patient had no wheezing, dyspnea, and chest tightness. Physical examination showed: temperature 37.4°C, RR 19 bpm, BP 95/52 mm Hg, HR 105 bpm, SpO₂ 97% (nasal catheter oxygen inhalation), the low respiratory sound of both the lungs, and no dry and wet rales. The rest of the physical examination is the same as before. Stop vasoactive pressor drugs and start using low-dose β -receptor blockers (metoprolol 12.5 mg/day) that were used to prevent heart failure and VT.

On the tenth day of admission, the temporary pacemaker and gastric tube were removed. Low doses of angiotensin converting enzyme inhibitors (Astat 2 mg) were added to prevent ventricular remodeling. Subsequently, the patient gradually received active physical rehabilitation and comprehensive oral nutrition.

Before discharge, the patient's body temperature was normal and there was no discomfort such as headache and chest tightness. Re-examination of ECG suggested sinus rhythm and ST-T changes (Figure 1C). Echocardiography indicated that the size of each cardiac cavity was normal, the movement of the ventricular wall was normal, and the ventricular systolic function was normal (LVEF = 59%) (Figures 2D-F). The patient's chest CT showed little inflammation in the upper left lung (Figure 2I), bilateral pleural effusion, and bilateral lower lung insufficiency (Figure 2L). He was discharged from the hospital on the 21st day of admission and returned home without apparent complications. During the 3-year followup period, he had no deterioration of cardiac function, recurrent myocarditis, congestive heart failure, or episodes of ventricular arrhythmias.

During the 21 days of hospitalization, to determine the microbial cause of fever, blood culture, urine culture, stool culture, and fungal D-glucan test were negative and there were no signs of elevated eosinophils and lymphocytes. However, we did not perform an endomyocardial biopsy (EMB) and coronary angiography (CAG) because we failed to obtain the consent of the patient. Due to claustrophobia, the patient failed to undergo a cardiac MR examination. He was diagnosed as an FM case with CGS and MOF.

Discussion

The precursor symptoms of FM, such as fatigue, fever, cough, dyspnea, and chest pain, are usually not significantly different from the common cold (8). The condition deteriorates rapidly within 2 days to 2 weeks after the onset of prodromal symptoms, namely, severe heart failure, refractory arrhythmia, CGS, and MOF. Hemodynamic disorders need to be treated with vasoactive drugs and MCS devices (6, 9). Studies have shown that in adult patients, FM accounts for about 10% of all the cases of myocarditis, but the mortality rate is more than 50% (10, 11). These characteristics make an early diagnosis, close monitoring, and comprehensive treatment that are very important in the diagnosis and treatment of FM.

The most common causes of FM are viral infections, namely, adenovirus and enterovirus (common CV B serotype) (12–14),

cytomegalovirus (15, 16), herpes simplex virus (17), parvovirus B19 (18), H1N1 influenza virus (19), and HIV (20). Due to the lack of specificity and sensitivity, negative serological results cannot exclude possible viral infections. Antiviral therapy is still an important part of FM therapy. Evidence showed that early use of antiviral drugs in patients with viral myocarditis caused by H1N1 could reduce mortality and have a better prognosis (21). Some case reports have shown that antiviral drugs such as oseltamivir and zanamivir had encouraging therapeutic effects (22, 23). The Chinese Society of Cardiology recommended that antiviral treatment can be started as soon as possible for patients with FM (3). In this case, we continued antiviral treatment.

The European Society of Cardiology (ESC) guidelines recommend that the detection of the virus genome by PCR through EMB should be used as the gold standard for the diagnosis of myocarditis (4). EMB could be used to determine specific myocarditis types (such as lymphocytic myocarditis, giant cell myocarditis, and eosinophilic myocarditis) and ruled out cardiac sarcoid, which is of guiding significance for the selection of treatment plan and prognosis of FM (24, 25). A multicenter study showed that only 38% of patients with myocarditis were able to find the viral genome in their EMB samples (26). EMB was at risk of arrhythmia and ventricular perforation due to invasive procedures (27). In this case, due to unstable hemodynamics and lack of available facilities and clinical experience in the early stage of the disease, we decided not to conduct EMB. After the disease was stable, the patient refused to undergo EMB. The ESC myocardial and pericardial disease working group recommends that all the patients with clinically suspected myocarditis should consider CAG. Especially, in the case of CGS, CAG can help guide management strategies (28). In this case, CAG was not performed. The patient had no typical cardiovascular risk factors, no previous history of cardiovascular disease, and extracardiac causes that could explain the symptoms. His left ventricular systolic function and cTnI returned to normal without coronary intervention. In this case, even without available EMB and CAG results, the patient's clinical manifestations met the diagnostic criteria of FM (ECG/cTnI/echocardiography) (29).

In patients with FM with CGS, appropriate vasopressor and mechanical ventilation can ensure adequate perfusion pressure and oxygenation (7). For patients with FM with poor drug treatment effect, it is recommended to use a temporary MCS support device in time (30). The main purpose of using a temporary MCS support device is to prevent multiple organ dysfunction and death through biventricular unloading, ensure systemic and coronary perfusion and venous dredging, and provide a safe bridge for rehabilitation or durable auxiliary device implantation (31). The most common temporary MCS implantation devices are IABP and venous arterial extracorporeal membrane oxygenator (VA-ECMO)

with peripheral cannula (32, 33). IABP inflates and deflates synchronously with systolic and diastolic rhythm through the balloon, which can reduce left ventricular afterload and increase blood flow to the brain and kidney. Compared with the total circulation demand, IABP can provide about 15% additional circulation support. It is the most commercial MCS device for the treatment and the first-line device recommended by some researchers (34, 35). Low-dose inotropic drugs and vasodilators and/or IABP implantation are the most common strategies to reduce cardiac afterload. If IABP cannot sufficiently improve the cycle, VA-ECMO should be considered immediately. VA-ECMO is the preferred temporary MCS option when oxygenation is poor. VA-ECMO can ensure rapid and comprehensive cardiopulmonary assistance. It is an effective method to restore cardiac output and organ perfusion in patients with FM (36). However, VA-ECMO may lead to left ventricular overload and dilation. The increase of left ventricular end-diastolic pressure can reduce coronary blood flow and cause a cardiac electrical storm (37). Therefore, VA-ECMO is best used in combination with IABP, especially for those patients with CGS whose cardiac index is less than 2 l/min/m² or whose blood lactic acid is more than 2 mmol/l. IABP can decrease left ventricular afterload and increase coronary blood flow (38). According to previous reports, the median duration of ECMO was 5-9 days and the therapeutic discharge rate was 55-66% (30, 33, 39). After VA-ECMO implantation, bedside echocardiography was performed everyday to determine whether the ventricular systolic function was restored. Trials of discontinuation could be carried out once there was lasting evidence of cardiac recovery (40, 41). If the cardiac function of patients with FM cannot improve, no matter how many days VA-ECMO supports, durable MCS such as HeartMate II, Heartware HAVAD, and HeartMate 3 LV assist device (VAD) should be considered for treatment. VAD is beneficial to reduce left ventricular load and is a better device to prevent and improve MOF, including liver failure (42, 43). Relevant studies suggested that VAD should be used to replace VA-ECMO when the bilirubin cases rapidly reached more than 3.0 mg/dl (44). In this case, CGS and hypoxia were gradually relieved after using IABP combined with mechanical ventilation and an echocardiographic indication of EF did not decrease further. VA-ECMO was not used.

Whether to use IVIG and steroids in FM is controversial. The position statement of the ESC suggested that immunosuppression therapy should not be started until EMB eliminates viral infection by PCR (4). Studies had shown that early immunosuppression of FM might be the key to hindering the inflammatory process and reduced in-hospital mortality (45, 46). IVIG could eliminate myocardial virus infection faster by targeting specific virus antibodies and reduce cardiac inflammation by regulating the immune response. In the animal model of viral myocarditis, the free immunoglobulin light chain showed antiviral and anti-inflammatory effects, which supported the clinical application of IVIG (47). IVIG could be used for lymphocytic myocarditis in children (48). Several studies have reported that IVIG treatment was effective in the treatment of acute myocarditis and FM (49-51). High-dose intravenous IVIG could significantly improve LVEF and left ventricular end-diastolic diameter (LVEDD) in adult patients with acute myocarditis and FM, reduce the incidence of ventricular tachycardia or fibrillation, and reduce mortality (52-54). Some studies suggested that due to GC-induced immunosuppression, virus infection might worsen and spread and adult lymphocyte FM was a contraindication to immunosuppression (55, 56). A metaanalysis published in 2013 showed that there was no increase in viral replication or disease severity in patients with viral myocarditis treated with GC (57). At the same time, in patients with inflammatory cardiomyopathy and myocarditis with persistent PVB19, the use of immunosuppressive drugs did not aggravate virus replication (58). Studies have shown that the use of GC reduced virus titer by stimulating interferon secretion. In some cases of myocarditis, patients responded well to GC treatment (46, 59). These were evidence of the safety of GC in the treatment of FM. The American Heart Association recently said that if there is a high suspicion of immune-mediated FM, 1 g of methylprednisolone can be taken urgently before biopsy diagnosis or further diagnostic test (7). Ammirati et al. (60) proposed that the combination of immune regulation and MCS using IVIG and GC in FM could help improve circulatory dysfunction and reduce cytokine storm. In this case, we clinically diagnosed the patient as FM, started IVIG and GC treatment for the first time, and the patient responded well to the treatment. It is necessary to carry out large-scale prospective studies to explore the role of immunosuppression in acute and FM, so as to provide evidence for standardized treatment.

In this case, the patient had obvious precursor symptoms of the upper respiratory tract or gastrointestinal virus infection and the symptoms of severe heart failure (rapid deterioration of LVEF and new conduction block) occurred rapidly within 2 weeks of onset. The development of hemodynamic damage was rapid, which required positive inotropic drugs and temporary MCS device implantation support. During hospitalization, his blood bacterial culture and fungal test results were always negative, excluding bacterial or fungal myocarditis. Because eosinophil levels did not rise during hospitalization, he was also less likely to have eosinophilic myocarditis. His left ventricular systolic function and cTnI returned to normal without coronary intervention, which suggests that his myocardial injury was not caused by acute myocardial infarction. Combined with an auxiliary examination (ECG/serum troponin/echocardiography), the patient met the diagnosis of FM. For this FM case, we believe that IABP implantation combined with IVIG, GC, CRRT, and mechanical ventilation is the key to successful treatment.

Conclusion

For young patients with a history of proinfection and no basis of heart disease, who develop heart failure in a short time, doctors should consider the possibility of FM and improve ECG, echocardiography, and blood biochemical examination as soon as possible. Once FM is suspected, we should be alert to the deterioration of symptoms and hemodynamics caused by acute heart failure or CGS. If there are early signs of circulatory failure, it is recommended to transfer to a tertiary medical center with MCS devices and multidisciplinary teams as soon as possible. The improvement of EMB and CAG has a guiding significance for the treatment and differential diagnosis of FM classification. After the diagnosis of FM, actively use antiviral drugs and drugs to improve circulation. Immunosuppressants can be considered. MCS devices such as IABP are recommended as early as possible before the onset or progression of MOF to maintain stable hemodynamics and perfusion of vital organs. If temporary MCS is invalid, VAD therapy and heart transplantation should be actively considered. Temporary MCS can serve as a bridge for resuscitation or heart transplant transport. The prognosis of patients with FM can be improved by carrying out individualized comprehensive treatment to help patients with FM successfully overcome the acute stage.

Data availability statement

The original contributions presented in this study are included in the article/**Supplementary Material**, further inquiries can be directed to the corresponding author.

Ethics statement

Written informed consent was obtained from the participant/s for the publication of this case report. Written informed consent was obtained from the individual(s) for the publication of any potentially identifiable images or data included in this article.

References

1. Ammirati E, Veronese G, Cipriani M, Moroni F, Garascia A, Brambatti M, et al. Acute and fulminant myocarditis: a pragmatic clinical approach to diagnosis and treatment. *Curr Cardiol Rep.* (2018) 20:114. doi: 10.1007/s11886-018-1054-z

2. Maisch B, Ruppert V, Pankuweit S. Management of fulminant myocarditis: a diagnosis in search of its etiology but with therapeutic options. *Curr Heart Fail Rep.* (2014) 11:166–77. doi: 10.1007/s11897-014-0196-6

3. Wang D, Li S, Jiang J, Yan J, Zhao C, Wang Y, et al. Chinese society of cardiology expert consensus statement on the diagnosis and treatment of adult

Author contributions

HL and LL made substantial contributions to conception and design, acquisition of data, or analysis and interpretation of data, took part in drafting the article or revising it critically for important intellectual content, gave final approval of the version to be published, and agreed to be accountable for all the aspects of the manuscript. Both authors contributed to the article and approved the submitted version.

Funding

This study was supported by the Foundation of Wuhan, Hubei Province, China (grant no. WX21Q35).

Conflict of interest

The authors declare that the research was conducted in the absence of any commercial or financial relationships that could be construed as a potential conflict of interest.

Publisher's note

All claims expressed in this article are solely those of the authors and do not necessarily represent those of their affiliated organizations, or those of the publisher, the editors and the reviewers. Any product that may be evaluated in this article, or claim that may be made by its manufacturer, is not guaranteed or endorsed by the publisher.

Supplementary material

The Supplementary Material for this article can be found online at: https://www.frontiersin.org/articles/10.3389/ fcvm.2022.905189/full#supplementary-material

fulminant myocarditis. Sci China Life Sci. (2019) 62:187–202. doi: 10.1007/s11427-018-9385-3

4. Caforio AL, Pankuweit S, Arbustini E, Basso C, Gimeno-Blanes J, Felix SB, et al. Current state of knowledge on aetiology, diagnosis, management, and therapy of myocarditis: a position statement of the European society of cardiology working group on myocardial and pericardial diseases. *Eur Heart J.* (2013) 34:2636–48. doi: 10.1093/eurheartj/eht 210

5. Yajima T. Viral myocarditis: potential defense mechanisms within the cardiomyocyte against virus infection. *Future Microbiol.* (2011) 6:551–66. doi: 10. 2217/fmb.11.40

6. Gupta S, Markham DW, Drazner MH, Mammen PP. Fulminant myocarditis. Nat Clin Pract Cardiovasc Med. (2008) 5:693-706. doi: 10.1038/ncpcardio1331

 Kociol RD, Cooper LT, Fang JC, Moslehi JJ, Pang PS, Sabe MA, et al. Recognition and initial management of fulminant myocarditis: a scientific statement from the American heart association. *Circulation*. (2020) 141:e69–92. doi:10.1161/CIR.000000000000745

8. Wang Z, Wang Y, Lin H, Wang S, Cai X, Gao D. Early characteristics of fulminant myocarditis vs non-fulminant myocarditis: a meta-analysis. *Medicine*. (2019) 98:e14697. doi: 10.1097/MD.000000000014697

9. Schubert S, Opgen-Rhein B, Boehne M, et al. Severe heart failure and the need for mechanical circulatory support and heart transplantation in pediatric patients with myocarditis: results from the prospective multicenter registry "MYKKE". *Pediatr Transplant.* (2019) 23:e13548. doi: 10.1111/petr.13548

10. McCarthy RR, Boehmer JP, Hruban RH, Weigelt A, Wagner R, Muller G, et al. Long-term outcome of fulminant myocarditis as compared with acute (nonfulminant) myocarditis. *N Engl J Med.* (2000) 342:690–5. doi: 10.1111/petr. 13548

11. Lee EY, Lee HL, Kim HT, Lee HD, Park JA. Clinical features and short-term outcomes of pediatric acute fulminant myocarditis in a single center. *Kor J Pediatr.* (2014) 57:489–95. doi: 10.3345/kjp.2014.57.11.489

12. Peretto G, Sala S, Della BP. Diagnostic and therapeutic approach to myocarditis patients presenting with arrhythmias. *G Ital Cardiol.* (2020) 21:187–94. doi: 10.1714/3306.32767

13. Seko Y, Shinkai Y, Kawasaki A, Yagita H, Okumura K, Yazaki Y. Evidence of perforin-mediated cardiac myocyte injury in acute murine myocarditis caused by Coxsackie virus B3. *J Pathol.* (1993) 170:53–8. doi: 10.1002/path.1711700109

14. Iwasaki T, Monma N, Satodate R, Segawa I, Oyama K, Kawana R, et al. Myocardial lesions by Coxsackie virus B3 and cytomegalovirus infection in infants. *Heart Vessels Suppl.* (1985) 1:167–72. doi: 10.1007/BF02072386

15. Roubille C, Brunel AS, Gahide G, Vernhet KH, Le Quellec A. Cytomegalovirus (CMV) and acute myocarditis in an immunocompetent patient. *Intern Med.* (2010) 49:131–3. doi: 10.2169/internalmedicine.49.2313

16. Vanstechelman F, Vandekerckhove H. Cytomegalovirus myocarditis in an immunocompetent patient. *Acta Cardiol.* (2012) 67:257–60. doi: 10.1080/ac.67.2. 2154221

17. Fukae S, Ashizawa N, Morikawa S, et al. A fatal case of fulminant myocarditis with human herpesvirus-6 infection. *Intern Med.* (2000) 39:632–6.

18. Spartalis M, Tzatzaki E, Spartalis E, et al. Parvovirus B19 Myocarditis of Fulminant Evolution. *Cardiol Res.* (2017) 8:172–5. doi: 10.14740/cr580w

19. Lobo ML, Taguchi A, Gaspar HA, Yano K. Fulminant myocarditis associated with the H1N1 influenza virus: case report and literature review. *Rev Bras Ter Intensiva*. (2014) 26:321–6. doi: 10.2169/internalmedicine.39.632

20. Aletti M, Lecoules S, Kanczuga V, Soler C, Maquart M, Simon F, et al. Transient myocarditis associated with acute Zika virus infection. *Clin Infect Dis.* (2017) 64:678–9. doi: 10.1093/cid/ciw802

21. Rodriguez A, Alvarez-Rocha L, Sirvent JM, Zaragoza R, Nieto M, Arenzana A, et al. Recommendations of the INFECTIOUS DISEASES WORK GROUp (GTEI) of the Spanish Society of Intensive and Critical Care Medicine and Coronary Units (SEMICYUC) and the Infections in Critically III Patients Study Group (GEIPC) of the Spanish Society of Infectious Diseases and Clinical Microbiology (SEIMC) for the diagnosis and treatment of influenza A/H1N1 in seriously ill adults admitted to the Intensive Care Unit. *Med Intensiva*. (2012) 36:103–37. doi: 10.1016/j.medin.2011.11.020

22. Mazzitelli M, Garofalo E, Bruni A, Barreca GS, Quirino A, Giancotti A, et al. Severe myocarditis due to influenza A(H1N1)pdm09 viral infection in a young woman successfully treated with intravenous zanamivir: a case report. *Clin Case Rep.* (2019) 7:2336–40. doi: 10.1002/ccr3.2499

23. Morioka I, Nonoyama S, Tanaka-Taya K, Ihara T, Sugaya N, Ueta I, et al. Survey of Japanese infants younger than 3 months who were treated with oseltamivir for influenza: safety of oseltamivir treatment. *Scand J Infect Dis.* (2012) 44:605–9. doi: 10.3109/00365548.2012.66 9844

24. Murphy L, McGuckin M, Giblin G, Keogh A, McGovern B, Fabre A, et al. The role of endomyocardial biopsy in suspected myocarditis in the contemporary era: a 10-year National Transplant Centre experience. *Cardiovasc Pathol.* (2021) 54:107366. doi: 10.1016/j.carpath.2021.107366

25. Cooper LT, Baughman KL, Feldman AM, Frustaci A, Jessup M, Kuhl U, et al. The role of endomyocardial biopsy in the management of cardiovascular disease: a scientific statement from the American Heart Association, the American

College of Cardiology, and the European Society of Cardiology. Circulation. (2007) 116:2216-33. doi: 10.1161/CIRCULATIONAHA.107.186093

26. Bowles NE, Ni J, Kearney DL, Pauschinger M, Schultheiss HP, McCarthy R, et al. Detection of viruses in myocardial tissues by polymerase chain reaction. evidence of adenovirus as a common cause of myocarditis in children and adults. *J Am Coll Cardiol.* (2003) 42:466–72. doi: 10.1016/s0735-1097(03)00648-x

27. Deckers JW, Hare JM, Baughman KL. Complications of transvenous right ventricular endomyocardial biopsy in adult patients with cardiomyopathy: a sevenyear survey of 546 consecutive diagnostic procedures in a tertiary referral center. J Am Coll Cardiol. (1992) 19:43–7. doi: 10.1016/0735-1097(92)90049-s

28. Pankuweit S, Maisch B. Etiology, diagnosis, management, and treatment of myocarditis. Position paper from the ESC working group on myocardial and pericardial diseases. *Herz.* (2013) 38:855–61. doi: 10.1007/s00059-013-3988-7

29. Thygesen K, Alpert JS, Jaffe AS, Chaitman BR, Bax JJ, Morrow DA, et al. Fourth universal definition of myocardial infarction (2018). *Eur Heart J.* (2019) 40:237–69. doi: 10.1093/eurheartj/ehy462

30. Asaumi Y, Yasuda S, Morii I, Kakuchi H, Otsuka Y, Kawamura A, et al. Favourable clinical outcome in patients with cardiogenic shock due to fulminant myocarditis supported by percutaneous extracorporeal membrane oxygenation. *Eur Heart J.* (2005) 26:2185–92. doi: 10.1093/eurheartj/ehi411

31. Esposito ML, Kapur NK. Acute mechanical circulatory support for cardiogenic shock: the "door to support" time. *F1000Res.* (2017) 6:737. doi: 10. 12688/f1000research.11150.1

32. Okai I, Inoue K, Maruyama M, Maruyama S, Komatsu K, Nishizawa H, et al. Transbrachial intra-aortic balloon pumping for a patient with fulminant myocarditis. *Heart Vessels*. (2012) 27:639–42. doi: 10.1007/s00380-012-0231-z

33. Lorusso R, Centofanti P, Gelsomino S, Barili F, Di Mauro M, Orlando P, et al. Venoarterial extracorporeal membrane oxygenation for acute fulminant myocarditis in adult patients: a 5-year multi-institutional experience. *Ann Thorac Surg.* (2016) 101:919–26. doi: 10.1016/j.athoracsur.2015.08.014

34. Unverzagt S, Buerke M, de Waha A, Haerting J, Pietzner D, Seyfarth M, et al. Intra-aortic balloon pump counterpulsation (IABP) for myocardial infarction complicated by cardiogenic shock. *Cochr Datab Syst Rev.* (2015) 2015:D7398.

35. Thiele H, Zeymer U, Neumann FJ, Ferenc M, Olbrich HG, Hausleiter J, et al. Intraaortic balloon support for myocardial infarction with cardiogenic shock. N Engl J Med. (2012) 367:1287–96. doi: 10.1056/NEJMoa1208410

36. Nakamura T, Ishida K, Taniguchi Y, Nakagawa T, Seguchi M, Wada H, et al. Prognosis of patients with fulminant myocarditis managed by peripheral venoarterial extracorporeal membranous oxygenation support: a retrospective single-center study. *J Intens Care.* (2015) 3:5. doi: 10.1186/s40560-014-0069-9

37. Israel CW, Manegold JC. Electrical storm: definition, prevalence, causes and prognostic implications. *Herzschrittmacherther Elektrophysiol.* (2014) 25:59–65. doi: 10.1007/s00399-014-0321-y

38. Stretch R, Sauer CM, Yuh DD, Bonde P. National trends in the utilization of short-term mechanical circulatory support: incidence, outcomes, and cost analysis. *J Am Coll Cardiol.* (2014) 64:1407–15. doi: 10.1016/j.jacc.2014.07.958

39. Hsu KH, Chi NH, Yu HY, Wang CH, Huang SC, Wang SS, et al. Extracorporeal membranous oxygenation support for acute fulminant myocarditis: analysis of a single center's experience. *Eur J Cardiothorac Surg.* (2011) 40:682–8. doi: 10.1016/j.ejcts.2010.12.050

40. Pozzi M, Banfi C, Grinberg D, Koffel C, Bendjelid K, Robin J, et al. Veno-arterial extracorporeal membrane oxygenation for cardiogenic shock due to myocarditis in adult patients. *J Thorac Dis.* (2016) 8:E495–502. doi: 10.21037/jtd. 2016.06.26

41. Diddle JW, Almodovar MC, Rajagopal SK, Rycus PT, Thiagarajan R. Extracorporeal membrane oxygenation for the support of adults with acute myocarditis. *Crit Care Med.* (2015) 43:1016–25. doi: 10.1097/CCM. 00000000000920

42. Aoyama N, Izumi T, Hiramori K, Isobe M, Kawana M, Hiroe M, et al. National survey of fulminant myocarditis in Japan: therapeutic guidelines and long-term prognosis of using percutaneous cardiopulmonary support for fulminant myocarditis (special report from a scientific committee). *Circ J.* (2002) 66:133–44. doi: 10.1253/circj.66.133

43. El-Banayosy A, Arusoglu L, Kizner L, Tenderich G, Boethig D, Minami K, et al. Predictors of survival in patients bridged to transplantation with the thoratec VAD device: a single-center retrospective study on more than 100 patients. *J Heart Lung Transplant.* (2000) 19:964–8. doi: 10.1016/s1053-2498(00)001 74-1

44. Adachi Y, Kinoshita O, Hatano M, Shintani Y, Naito N, Kimura M, et al. Successful bridge to recovery in fulminant myocarditis using a biventricular assist device: a case report. *J Med Case Rep.* (2017) 11:295. doi: 10.1186/s13256-017-14 66-1

45. Barrie M, McKnight L, Solanki P. Rapid resolution of acute fulminant myocarditis after IVIG and steroid treatment. *Case Rep Crit Care.* (2012) 2012:262815. doi: 10.1155/2012/262815

46. Li S, Xu S, Li C, Ran X, Cui G, He M, et al. A life support-based comprehensive treatment regimen dramatically lowers the in-hospital mortality of patients with fulminant myocarditis: a multiple center study. *Sci China Life Sci.* (2019) 62:369–80. doi: 10.1007/s11427-018-9501-9

47. Matsumori A, Shimada M, Jie X, Higuchi H, Groot KT, Redegeld FA. Effects of free immunoglobulin light chains on viral myocarditis. *Circ Res.* (2010) 106:1533–40. doi: 10.1161/CIRCRESAHA.110.218438

48. Yen CY, Hung MC, Wong YC, Chang CY, Lai CC, Wu KG. Role of intravenous immunoglobulin therapy in the survival rate of pediatric patients with acute myocarditis: a systematic review and meta-analysis. *Sci Rep.* (2019) 9:10459. doi: 10.1038/s41598-019-46888-0

49. Kato S, Morimoto S, Hiramitsu S, Uemura A, Ohtsuki M, Kato Y, et al. Successful high-dose intravenous immunoglobulin therapy for a patient with fulminant myocarditis. *Heart Vessels.* (2007) 22:48–51. doi: 10.1007/s00380-006-0923-3

50. Shioji K, Matsuura Y, Iwase T, Kitaguchi S, Nakamura H, Yodoi J, et al. Successful immunoglobulin treatment for fulminant myocarditis and serial analysis of serum thioredoxin: a case report. *Circ J.* (2002) 66:977–80. doi: 10.1253/circj.66. 977

51. Ozyigit T, Unal Z, Ozben B. Successful intravenous immunoglobulin therapy in a case of acute fulminant myocarditis. *Turk Kardiyol Dern Ars.* (2011) 39:59–63.

52. Goland S, Czer LS, Siegel RJ, Tabak S, Jordan S, Luthringer D, et al. Intravenous immunoglobulin treatment for acute fulminant inflammatory cardiomyopathy: series of six patients and review of literature. *Can J Cardiol.* (2008) 24:571–4. doi: 10.1016/s0828-282x(08)70638-x 53. Kishimoto C, Shioji K, Hashimoto T, Nonogi H, Lee JD, Kato S, et al. Therapy with immunoglobulin in patients with acute myocarditis and cardiomyopathy: analysis of leukocyte balance. *Heart Vessels*. (2014) 29:336–42. doi: 10.1007/s00380-013-0368-4

54. Yu DQ, Wang Y, Ma GZ, Xu RH, Cai ZX, Ni CM, et al. Intravenous immunoglobulin in the therapy of adult acute fulminant myocarditis: a retrospective study. *Exp Ther Med.* (2014) 7:97–102. doi: 10.3892/etm.2013.1 372

55. Blagova OV, Nedostup AV, Kogan EA, SulimovV A. [Efficiency of immunosuppressive therapy in virus-negative and virus-positive patients with morphologically verified lymphocytic myocarditis]. *Ter Arkh.* (2017) 89:57–67. doi: 10.17116/terarkh201789857-67

56. Matsumori A, Tomioka N, Kawai C. Viral myocarditis: immunopathogenesis and the effect of immunosuppressive treatment in a murine model. *Jpn Circ J.* (1989) 53:58–60. doi: 10.1253/jcj.53.58

57. Chen HS, Wang W, Wu SN, Liu JP. Corticosteroids for viral myocarditis. Cochr Datab Syst Rev. (2013) 2013:D4471. doi: 10.1002/14651858.CD004471.pub3

58. Tschope C, Elsanhoury A, Schlieker S, Van Linthout S, Kuhl U. Immunosuppression in inflammatory cardiomyopathy and parvovirus B19 persistence. *Eur J Heart Fail.* (2019) 21:1468–9. doi: 10.1002/ejhf.1 560

59. Nakamura H, Kunitsugu I, Fukuda K, Matsuzaki M, Sano M. Diverse stagedependent effects of glucocorticoids in a murine model of viral myocarditis. *J Cardiol.* (2013) 61:237–42. doi: 10.1016/j.jjcc.2012.11.006

60. Ammirati E, Veronese G, Brambatti M, Merlo M, Cipriani M, Potena L, et al. Fulminant versus acute nonfulminant myocarditis in patients with left ventricular systolic dysfunction. *J Am Coll Cardiol.* (2019) 74:299–311. doi: 10.1016/j.jacc.2019. 04.063