A thyroid gland with over 30 foci of papillary thyroid carcinoma with activating *BRAF V600E* mutation

Jill Pancer¹, Elliot Mitmaker², Oluyomi Ajise³, Roger Tabah² and Jacques How¹

¹Division of Endocrinology, McGill University Health Centre, Montreal, Quebec, Canada, ²Department of Surgery, McGill University Health Centre, Montreal, Quebec, Canada, and ³Department of Pathology, McGill University Health Centre, Montreal, Quebec, Canada Correspondence should be addressed to J How **Email** jacques.how@mcgill.ca

Summary

Multifocal papillary thyroid carcinoma (PTC) is common and the number of tumor foci rarely exceeds ten. The mechanism of multifocal disease is debated, with the two main hypotheses consisting of either intrathyroidal metastatic spread from a single tumor or independent multicentric tumorigenesis from distinct progenitor cells. We report the case of a 46-year-old woman who underwent total thyroidectomy and left central neck lymph node dissection after fine-needle aspiration of bilateral thyroid nodules that yielded cytological findings consistent with PTC. Final pathology of the surgical specimen showed an isthmic dominant 1.5 cm classical PTC and over 30 foci of microcarcinoma, which displayed decreasing density with increasing distance from the central lesion. Furthermore, all malignant tumors and lymph nodes harbored the activating *BRAF V600E* mutation. The present case highlights various pathological features that support a mechanism of intraglandular spread, namely a strategic isthmic location of the primary tumor, radial pattern of distribution and extensive number of small malignant foci and *BRAF* mutational homogeneity.

Learning points:

- Multifocal papillary thyroid carcinoma (PTC) is commonly seen in clinical practice, but the number of malignant foci is usually limited to ten or less.
- There is no clear consensus in the literature as to whether multifocal PTC arises from a single or multiple distinct tumor progenitor cells.
- Strategic location of the dominant tumor in the thyroid isthmus may favor intraglandular dissemination of malignant cells by means of the extensive lymphatic network.
- An important pathological finding that may be suggestive of intrathyroidal metastatic spread is a central pattern of distribution with a reduction in the density of satellite lesions with increasing distance from the dominant focus.
- PTCs originating from the isthmus with intraglandular metastatic dissemination behave more aggressively. As such, a more aggressive treatment course may be warranted, particularly with regard to the extent of surgery.

Background

Multifocal papillary thyroid carcinoma (PTC) is common, with prevalence rates in the range of 18–87% (1). Recently reported series on multifocal PTC and microcarcinoma found a mean number of 2.7 (range: 2–8) (2) and 1.6

(range: 1–10) (3) foci, respectively. The highest number of tumor foci in a case series of PTC published in the literature is 125, although the corresponding pathological features of the lesions are not described (4).

This work is licensed under a Creative Commons Attribution-NonCommercial-NoDerivatives 4.0 International License. © 2019 The authors



The mechanism by which multifocality in PTC occurs remains unclear. There is controversy in the literature as to whether non-contiguous tumor foci originate independently as a result of distinct genetic mutations or arise from intrathyroidal dissemination of malignant cells from a single primary tumor, presumably via the lymphatic drainage system. Previous studies have used mutational analysis and X chromosome inactivation techniques to address this question, but taken collectively, the results have not clearly favored one theory over the other (1).

Case presentation

A previously healthy 46-year-old woman was referred to our thyroid clinic for evaluation of incidentally discovered bilateral thyroid nodules. She had no risk factors for thyroid cancer and was euthyroid. There was no reported family history of thyroid disease.

Investigation

Initial thyroid function tests were consistent with euthyroidism, with a normal TSH at 3.22 mIU/L (0.40–4.40). The measured level of anti-thyroid peroxidase antibodies (anti-TPO) at <0.35 IU/mL (0.0–9.0) was within normal limits.

A thyroid ultrasound demonstrated the presence of six hypoechoic nodules, including three in the isthmus (Fig. 1). There were two nodules in the lower pole of the left lobe measuring 0.9×1.3 cm and 0.6×0.6 cm, containing cystic spaces and calcifications. There was one nodule at the upper pole of the right thyroid lobe measuring 0.8×1.0 cm with small cystic spaces.

In addition, central neck lymph nodes containing cystic spaces and calcifications, suspicious for metastatic involvement, were seen. Given the highly suspicious sonographic features, ultrasound-guided fine-needle aspiration (FNA) of the dominant left- and right-sided nodules was carried out. Results of cytological analysis revealed atypia of undetermined significance (Bethesda category III) (5). FNA was therefore repeated, and cytology of the left nodule on this occasion was consistent with PTC (Bethesda category VI).

Treatment

The patient underwent total thyroidectomy with left central neck lymph node dissection. The postoperative course was uncomplicated, and she was started on levothyroxine at a dose of 150 µg daily thereafter.

Outcome and follow-up

Final pathology of the surgical specimen was that of an isthmic dominant 1.5 cm classical PTC (Figs 2 and 3) with minimal extrathyroidal extension, along with more than 30 foci of microcarcinoma, one of which showed lymphovascular invasion. Interestingly, there was a diminishing gradient of malignant foci from the isthmus to the lateral aspects of the thyroid lobes (Fig. 4). Seven harvested lymph nodes (six from the central compartment and one Delphian) had metastatic PTC (Fig. 5) The size of the largest metastatic focus was 2.4 cm and extranodal extension was present. This corresponds to a tumor stage of pT1bpN1a (6). Immunohistochemical staining for the activating BRAF V600E mutation was carried out, and all malignant foci were positive (Figs 2, 4 and 5).

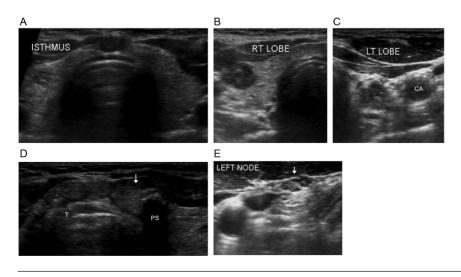

Figure 1

Transverse views of preoperative neck ultrasound findings. (A) The isthmus is prominent and nodular and the hypoechoic right-sided nodule can be appreciated in this image showing the entire thyroid gland. Close-up views of the right (B) and left (C) thyroid lobes reveal the presence of hypoechoic nodules with cystic spaces. (C) Calcifications are present in the left-sided nodule. The carotid artery (CA) can be seen lateral to the nodule in the left lobe. (D) The isthmus, which lies anterior to the trachea (T), contains three discrete hypoechoic nodules. The largest nodule (arrow), located to the left of midline, contains a calcification with posterior shadowing (PS). (E) Left-sided lymph node (arrow) containing cystic spaces and calcifications, suspicious for metastatic involvement.



J Pancer and others

Multifocal papillary thyroid cancer

ID: 19-0006; March 2019 DOI: 10.1530/EDM-19-0006

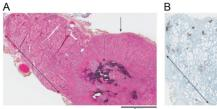



Figure 2

Microphotograph of the dominant 1.5 cm PTC in the isthmus (arrow). The tumor is well circumscribed and contains calcifications of non-psammomatous type (arrowhead). Thyroid tissue adjacent to the main tumor (double-headed arrow) shows multiple scattered foci of micro PTC. (A) Hematoxylin and eosin stain, X10. (B) BRAF V600E immunohistochemical stain, X10.

The patient was placed on suppressive levothyroxine treatment post total thyroidectomy and she also received an ablative dose of 150 mCi of I-131 radioactive iodine under thyrogen stimulation.

Discussion

Multifocality in PTC is a common occurrence in clinical practice, but the clonal relationship between individual tumors remains uncertain. Multiple synchronous tumor foci might develop either through intrathyroidal metastasis of a single malignant clone or from independent progenitor clones (1).

One strategy employed in previous studies to better understand the clonal derivation of multiple tumors has been through *BRAF V600E* mutational analysis. The *BRAF V600E* mutation is a well-characterized oncogenic driver mutation and represents the most common genetic

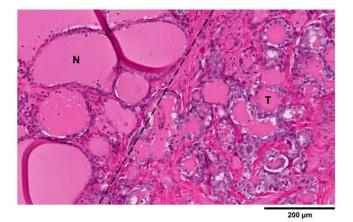

Figure 3

Isthmic tumor (T) cells, depicted in the follicles on the right, are lined by nuclei that are enlarged, clear, and overlapping with irregular contours. This is in contrast to cells in normal (N) follicles, seen on the left, which have smaller nuclei. Hematoxylin and eosin stain, X100.

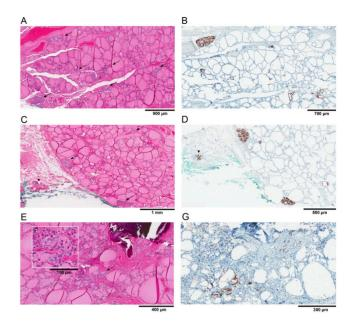

Figure 4

Decreasing density of malignant foci (arrows) with increasing distance from the central tumor. This phenomenon was observed in both thyroid lobes, but only representative images from the right side are depicted. Corresponding hematoxylin and eosin (A, C and E) and BRAF V600E immunohistochemistry (B, D and F) stains are shown. (A and B) Cuts from the lower right thyroid lobe close to the isthmus. (C and D) Cuts from the middle right thyroid lobe. Lymphovascular invasion (arrowhead) can be seen in extrathyroidal fat tissue. (E and G) Cuts from the superior right thyroid lobe, furthest away from the isthmic tumor. The inset (F) shows a higher magnification of malignant cells (hematoxylin and eosin, X200). (A, C and E) Hematoxylin and eosin stain, X20 (A and C), X40 (E). (B, D and G) BRAF V600E immunohistochemical stain, X20 (B and D), X40 (G).

event in PTC. By establishing the presence or absence of the *BRAF V600E* mutation in individual tumor foci, one can determine if there is concordance or discordance among multiple tumors that arise from a single thyroid gland. In tumors that exhibit discordant *BRAF V600E* mutation status (i.e. at least one tumor focus harbors the mutation and at least one does not), it may be inferred that individual tumors arise independently. However, in the case of *BRAF V600E* concordance, one has to be

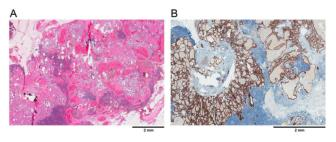

Figure 5

Lymph node showing metastatic PTC. (A) Hematoxylin and eosin stain, X20. (B) BRAF V600E immunohistochemical stain, X20.



more cautious in drawing conclusions concerning clonal origin as it is not possible to distinguish with certainty between a single clonal progenitor that has disseminated throughout the gland and concurrent, unrelated tumor clones that have independently acquired the *BRAF V600E* driver mutation (1, 7, 8, 9).

Published series to date using *BRAF* mutational analysis report discordance rates as high as 40% (7, 8). Of note, when reported, the majority of included cases consist of up to three tumor foci (7, 8, 9); the highest number of explicitly documented malignant nodules is nine. Interestingly, in a case series of 57 tumors from 27 patients with multifocal PTC, cases with at least four nodules tended to have concordant *BRAF V600E* mutation status (8 of 9, or 89%) as compared to those with three nodules or less (9 of 18, or 50%), although this did not reach statistical significance (9).

Our case is unique in displaying more than 30 diffusely spread foci of PTC with mutational homogeneity insofar that all foci harbored the activating *BRAF V600E* mutation.

A recent publication by Jin *et al.* described a case of multifocal PTC with a dominant 2.2 cm tumor located in the isthmus and scattered bilateral foci of micro-PTC distributed around the central lesion in a radial form, with lesion density decreasing with increasing distance from the isthmus. These pathological features are strikingly similar to those observed in our case. In the reported case, two out of three harvested lymph nodes were positive for metastatic PTC but results of *BRAF* mutational analysis were not available (10).

Several findings in our patient and in the recently reported case by Jin et al. are consistent with intrathyroidal metastasis from a primary dominant malignant focus. The isthmic location of the primary tumor provides optimal conditions for spread of tumor cells via the rich lymphatic system, as drainage between thyroid lobes occurs through the isthmus (11). The 'fanning out' pattern of distribution with tumor density decreasing with increasing distance from the central lesion further strengthens the argument for intraglandular spread by means of the lymphatic network. The presence of over 30 foci of microcarcinoma makes the possibility of a corresponding number of genetic events arising independently from one another highly unlikely. Furthermore, all intrathyroidal lesions and lymph node metastases harbored the BRAF V600E mutation. These observations are also in accordance with the known biological effects of the activating BRAF **Table 1**Multifocal PTC: Proposed hallmarks of intrathyroidalmetastatic dissemination.

Features of multifocal PTC consistent with intraglandular
metastasis from a single primary tumor
Isthmic or near-isthmic location of the primary focus
Large number of malignant foci
Predominance of microcarcinoma foci
Fanning-out pattern of malignant foci from the dominant tumor
Mutational homogeneity of the malignant PTC clones

PTC, papillary thyroid carcinoma.

mutation, namely promoting regional lymph node metastases through the lymphatic system (12).

In conclusion, we report the case of multifocal PTC with over 30 tumor foci along with pathological features consistent with intrathyroidal metastatic dissemination of a single dominant focus originating in the isthmus. Recent published studies have emphasized that PTCs located in the isthmus are more aggressive with increased risks of multifocality, capsular invasion, extrathyroidal extension and central lymph node involvement (11, 13). The cascade of a PTC sited in the isthmus with ensuing intrathyroidal spread would enhance the aggressiveness of this phenotype. Based on our experience and review of the literature, we have created a list of parameters and potential hallmarks to facilitate the recognition of such multifocal PTCs (Table 1). Additional patients harboring large numbers of intrathyroidal malignant foci should be studied to validate and refine these proposed features, occurring singly or in various combinations.

Declaration of interest

The authors declare that there is no conflict of interest that could be perceived as prejudicing the impartiality of the research reported.

Funding

This research did not receive any specific grant from any funding agency in the public, commercial or not-for-profit sector.

Patient consent

Written informed consent has been obtained from the patient for publication of the submitted article and accompanying images.

Author contribution statement

J How, E Mitmaker and R Tabah were directly involved in the management of the patient. O Ajise undertook the pathological analysis of the surgical specimen and provided corresponding images. J Pancer drafted the case report. All of the authors contributed to and approved the final draft of the report.



References

- 1 Iacobone M, Jansson S, Barczynski M & Goretzki P. Multifocal papillary thyroid carcinoma – a concensus report of the European Society of Endocrine Surgeons (ESES). *Langenbeck's Archives of Surgery* 2014 **399** 141–154. (https://doi.org/10.1007/s00423-013-1145-7)
- 2 Kim DW, Shin GW, Lee YJ, Jung SJ, Baek HJ & Kang T. Sonographic features of multifocal papillary thyroid carcinomas. *Endocrine Practice* 2018 **24** 351–360. (https://doi.org/10.4158/EP-2017-0205)
- 3 So YK, Kim MW & Son YI. Multifocality and bilaterality of papillary thyroid microcarcinoma. *Clinical and Experimental Otorhinolaryngology* 2015 **8** 174–178. (https://doi.org/10.3342/ ceo.2015.8.2.174)
- 4 Katoh R, Sasaki J, Kurihara H, Suzuki K, Iida Y & Kawaoi A. Multiple thyroid involvement (intraglandular metastasis) in papillary thyroid carcinoma: a clinicopathologic study of 105 consecutive patients. *Cancer* 1992 **70** 1585–1590.
- 5 Cibas ES & Ali SZ. The 2017 Bethesda system for reporting thyroid cytopathology. *Thyroid* 2017 **27** 1341–1346. (https://doi.org/10.1089/thy.2017.0500)
- 6 Tuttle RM, Haugen B & Perrier ND. The updated AJCC/TNM staging system for differentiated and anaplastic thyroid cancer (8th edition): what changed and why? *Thyroid* 2017 **27** 751–756. (https://doi.org/10.1089/thy.2017.0102)
- 7 Park SY, Park YJ, Lee YJ, Lee HS, Choi SH, Choe G, Jang HC, Park SH, Park DJ & Cho BY. Analysis of differential BRAFV600E mutational status in multifocal papillary thyroid carcinoma: evidence of independent clonal origin in distinct tumor foci. *Cancer* 2006 **107** 1831–1838. (https://doi.org/10.1002/cncr.22218)

- 8 Giannini R, Ugolini C, Lupi C, Proietti A, Elisei R, Salvatore G, Berti P, Materazzi G, Miccoli P, Santoro M, *et al.* The heterogeneous distribution of BRAF mutation supports the independent clonal origin of distinct tumor foci in multifocal papillary thyroid carcinoma. *Journal of Clinical Endocrinology and Metabolism* 2007 **92** 3511–3516. (https://doi.org/10.1210/jc.2007-0594)
- 9 Kimbrell HZ, Sholl AB, Ratnayaka S, Japa S, Lacey M, Carpio G, Bhatia P & Kandil E. BRAF testing in multifocal papillary thyroid cancer. *BioMed Research International* 2015 **2015** 486391. (https://doi. org/10.1155/2015/486391)
- 10 Jin H, Yan H, Tang H, Zheng M, Wu C & Liu J. Internal spreading of papillary thyroid carcinoma: a case report and systemic review. *Case Reports in Endocrinology* 2018 **2018** 7618456. (https://doi. org/10.1155/2018/7618456)
- 11 Vasileiadis I, Boutzios G, Karalaki M, Misiakos E & Karatzas T. Papillary thyroid carcinoma of the isthmus: total thyroidectomy or isthmusectomy? *American Journal of Surgery* 2018 **216** 135–139. (https://doi.org/10.1016/j.amjsurg.2017.09.008)
- 12 Li C, Lee KC, Schneider EB & Zeiger MA. BRAF V600E mutation and its association with clinicopathological features of papillary thyroid cancer: a meta-analysis. *Journal of Clinical Endocrinology and Metabolism* 2012 **97** 4559–4570. (https://doi.org/10.1210/ jc.2012-2104)
- 13 Pontiere G, Urselli F, Peschi L, Liccardi A, Ruggiero AR, Vergara E, Bellevicine C, Troncone G, De Palma M & Biondi B. Is the isthmus location an additional risk factor for indeterminate thyroid nodules? Case report and review of the literature. *Frontiers in Endocrinology* 2018 **9** 750. (https://doi.org/10.3389/ fendo.2018.00750)

Received in final form 2 February 2019 Accepted 26 February 2019