RESEARCH

Open Access

Patients with ACVR1^{R206H} mutations have an increased prevalence of cardiac conduction abnormalities on electrocardiogram in a natural history study of Fibrodysplasia Ossificans Progressiva



Samuel Kou¹, Carmen De Cunto², Geneviève Baujat³, Kelly L. Wentworth^{1,4}, Donna R. Grogan⁵, Matthew A. Brown⁶, Maja Di Rocco⁷, Richard Keen⁸, Mona Al Mukaddam^{9,10}, Kim-Hanh le Quan Sang³, Umesh Masharani¹, Frederick S. Kaplan^{9,10}, Robert J. Pignolo¹¹ and Edward C. Hsiao^{1,12*}

Abstract

Background: Genetic contributors to cardiac arrhythmias are often found in cardiovascular conduction pathways and ion channel proteins. Fibrodysplasia ossificans progressiva (FOP) is an ultra-rare disease of massive heterotopic ossification caused by a highly recurrent *R206H* mutation in *ACVR1/ALK2*. This mutation causes abnormal activation of the bone morphogenetic protein (BMP) pathway in response to Activin A. Prior studies suggested increased risks of cardiopulmonary complications in FOP. We examined participants in a Natural History Study (NHS) of FOP (ClinicalTrials.gov #NCT02322255) to better understand their cardiovascular status.

Methods: The NHS is an ongoing 3 year international multi-center longitudinal study of 114 patients (ages 4–56 years) with genetically confirmed *ACVR1/ALK2^{R206H}* FOP. Patients were clinically assessed at baseline and 12 months. Electrocardiograms (ECGs) were reviewed in a central ECG laboratory. Conduction abnormalities were compared against clinical data collected in the NHS, and echocardiograms collected from NHS and non-NHS patients.

(Continued on next page)

* Correspondence: Edward.Hsiao@ucsf.edu

¹Division of Endocrinology and Metabolism, the UCSF Metabolic Bone Clinic, University of California- San Francisco, 513 Parnassus Ave., HSE901G, San Francisco, CA 94143-0794, USA

¹²The Institute for Human Genetics and the Program in Craniofacial Biology, University of California, San Francisco, CA, USA

Full list of author information is available at the end of the article



[©] The Author(s). 2020 **Open Access** This article is licensed under a Creative Commons Attribution 4.0 International License, which permits use, sharing, adaptation, distribution and reproduction in any medium or format, as long as you give appropriate credit to the original author(s) and the source, provide a link to the Creative Commons licence, and indicate if changes were made. The images or other third party material in this article are included in the article's Creative Commons licence, and your intended use is not permitted by statutory regulation or exceeds the permitted use, you will need to obtain permission directly from the copyright holder. To view a copy of this licence, with http://creativecommons.org/licenses/by/4.0/. The Creative Commons.Public Domain Dedication waiver (http://creativecommons.org/publicdomain/zero/1.0/) applies to the data made available in this article, unless otherwise stated in a credit line to the data.

(Continued from previous page)

Results: Conduction abnormalities were present in 45.3% of baseline ECGs, with the majority of abnormalities classified as nonspecific intraventricular conduction delay (37.7%). More specifically, 22.2% of patients > 18 years old had conduction abnormalities, which was significantly higher than a prior published study of a healthy population (5.9%; n = 3978) (p < 0.00001). Patients with FOP < 18 years old also had a high prevalence of conduction abnormalities (62.3%). The 12-month follow up data was similar to baseline results. Conduction abnormalities did not correlate with chest wall deformities, scoliosis, pulmonary function test results, or increased Cumulative Analog Joint Involvement Scale scores. Echocardiograms from 22 patients with FOP revealed 8 with structural cardiac abnormalities, only 1 of which correlated with a conduction abnormality.

Conclusions: We found that patients with FOP may have subclinical conduction abnormalities manifesting on ECG, independent of heterotopic ossification. Although clinically significant heart disease is not typically associated with FOP, and the clinical implications for cardiovascular risk remain unclear, knowledge about ECG and echocardiogram changes is important for clinical care and research trials in patients with FOP. Further studies on how *ACVR1/ ALK2^{R206H}* affects cardiac health will help elucidate the underlying mechanism.

Keywords: Fibrodysplasia Ossificans Progressiva, FOP, Cardiovascular disease, Heterotopic ossification, ECG, Electrocardiogram, Natural history study in FOP

Introduction

Cardiovascular complications and abnormalities are some of the most common contributors to overall morbidity and mortality, and also major reasons why new pharmaceuticals are withdrawn from the market [1]. Most of the known genetic factors associated with conduction abnormalities are in conduction pathways and channel proteins. However, systematic natural history studies for rare genetic diseases that involve other genetic signaling pathways provide opportunities to identify potential novel contributors to cardiovascular risk using simple tests such as electrocardiograms (ECGs).

Fibrodysplasia ossificans progressiva (FOP) is an ultrarare genetic disease characterized by massive heterotopic ossification (HO) in soft tissues, leading to severe disability [2]. Starting from birth, patients show progressive immobilization of their joints from developmental causes and from progressive HO. FOP is most commonly caused by a highly recurrent R206H mutation that causes constitutive activation of *ACVR1/ALK2*, a bone morphogenetic pathway (BMP) type I receptor [3]. Although the most evident presentation in FOP is progressive heterotopic bone formation, the most common cause of death for patients with FOP is cardiorespiratory failure from thoracic insufficiency syndrome (54%), with a median life span of 42 years old [4].

The rarity of FOP has made it difficult to develop the large datasets needed to understand how the *ACVR1/ ALK2* gene affects non-skeletal tissues such as the heart. A prior study of 25 patients with FOP showed a high incidence of extremely limited chest expansion, but a majority had normal pulmonary function and normal echocardiograms. Forty percent of those patients showed ECG evidence of right ventricular dysfunction, leading the investigators to conclude that severely restrictive

chest wall disease was associated with a high incidence of right ventricular abnormalities detected on electrocardiograms [5]. Also, a recently published autopsy series showed no significant cardiovascular calcifications in three patients with FOP [6].

To better define the potential cardiovascular complications that may be found in patients with FOP, we examined the baseline and 12 month follow up ECGs of 114 patients with classical FOP enrolled in the ongoing PVO-1A-001 Natural History Study of Fibrodysplasia Ossificans Progressiva (NHS) [7]. This dataset allowed use to systematically examine the electrocardiography results from patients with FOP, and to correlate our findings with other clinical end points.

Methods

Baseline and year-1 follow up data collected from the Natural History Study of Fibrodysplasia Ossificans Progressiva (NHS; clinicaltrials.gov #NCT02322255), sponsored by Clementia, an Ipsen company, were utilized for this study [7]. The NHS is an ongoing 3-year longitudinal study that includes sites in Buenos Aires, Argentina (20 subjects); Brisbane, Australia (6 subjects); Paris, France (15 subjects); Genoa, Italy (14 subjects); Stanmore, United Kingdom (17 subjects); Philadelphia, Pennsylvania, United States (22 subjects); and San Francisco, California, United States (20 subjects). Participants ranged from ages 4 to 56 years old at enrollment, with at least 10 individuals in each of the following age intervals: < 8 years old, 8-14 years old, 15-24 years old, and 25-65 years old. Only males and females clinically diagnosed with FOP and confirmed to have the ACVR1/ALK2^{R206H} classical mutation were eligible. A total of 114 patients were enrolled in the NHS. All participants provided consent using protocols approved by their local institutional

review board. The lead center for this ECG study was the University of California at San Francisco (IRB approval number: 14–13854). More details regarding the recruitment protocol and cohort characteristics are described separately [7].

The NHS protocol included on-site ECGs, clinical exams (described below), and whole body imaging at baseline and yearly thereafter [7]. Participants without ECG data or with mis-positioned leads were excluded from our analysis (2 participants without ECG data and 6 participants with mis-positioned leads). Valid ECG data were collected for 106 participants at screening and 96 of the patients at the 12 month follow up (10 participants discontinued or were lost to follow up) (Fig. 1). Patients rested for 5 min prior to the ECG. Supine or reclining position was used because some patients were unable to lie flat due to their FOP-related deformities. All ECGs were read by a centralized laboratory (Medpace, Inc., Cincinnati, OH, USA) following the criteria outlined by the AHA/ACCF/HRS Recommendations for the Standardization and Interpretation of the Electrocardiogram [8]. Readers were board-certified cardiologists and were blinded to clinical information about the participants, except age. The same US Board Certified cardiologist read all of the ECGs for the NHS trial, from all clinical sites. A back-up cardiologist was assigned for performing inter-reads; however this second cardiologist did not have to read ECGs for the study as the primary reader was available at all times. Intra-rater reliability was assessed by having the quantitative measures of 19 ECGs read twice by the same reader, approximately 1 year apart. Of the 24 data measures, only one of the QRS rate reads showed a variation of 10.5%. The variability was considered very low for this study. Conduction abnormalities that were included in our analyses were nonspecific intraventricular conduction delay, right/left bundle branch block, incomplete right/left bundle branch block, and left anterior/posterior fascicular block.

Patients with FOP can have clinical complications such as chest wall HO or scoliosis that theoretically could confound ECG assessments. We used the additional clinical assessments in the NHS to examine if these key clinical features may contribute to the increased incidence of nonspecific conduction abnormalities that we observed. Information about physical exams, vital signs, pulmonary function tests, chest wall deformity (present or absent), scoliosis (present or absent), concomitant medications, and Cumulative Analog Joint Involvement Scale (CAJIS) scores, which assessed the range of motion across 12 joints (Left/Right shoulders, elbows, wrists, hips, knees, and ankles) and three body regions (jaw, cervical spine/neck, and thoracic & lumbar spine), were also collected for each subject as part of the NHS dataset.

Prevalence of ECG abnormalities were calculated and compared to previously published normative ECG results in a normal healthy population aged 18 years and older [9]. The study included healthy volunteers from 62 phase I studies conducted globally by different pharmaceutical companies between 2005 and 2009, and were screened vigorously to exclude associated conditions. Significant differences were analyzed by proportional two-tailed t-tests. For the other assessments, NHS

114 subjects with FOP enrolled in the NHS study	112 subjects with ECG results at screening	106 patients with standard lead placement at screening	or 12
Age	Baseline (N=106)	12 month (N=96)	
4-8	17.0% (18)	18.8% (18)	
9-16	37.7% (40)	37.5% (36)	
17-24	21.7% (23)	19.8% (19)	
25-56	23.6% (25)	24.0% (23)	
Sex			
Male	56.6% (60)	56.3% (54)	
	43.4% (46)	43.7% (42)	

Fig. 1 Study Design. Demographics (sex and age distribution) and enrollment exclusion criteria from subjects participating in the Natural History Study of Fibrodysplasia

participants were grouped based on ECG result (Normal ECG, Abnormal ECG, ECG suggesting conduction abnormality) and compared using a two-tailed t-test to determine significant differences in clinical results. Clinical echocardiograms were not part of the NHS protocol; however, participants in the NHS who were referred for echocardiogram, and patients with FOP not in the NHS but had a clinical echocardiogram in their medical record, were reviewed to identify potential cardiac structural abnormalities.

Results

A total of 106 patients with FOP were included in our analyses. Our cohort consisted of slightly more males than females (56.6% males, 43.4% females) and a higher proportion of adolescents than adults (Fig. 1).

Table 1 shows the interpretations of the ECGs from the 106 participants. At screening, 41.5% of the 106 ECGs were determined to be normal; 54.7% abnormal; and 3.8% borderline. Cardiac conduction abnormalities were seen in 45.3% of the baseline ECGs. Most notably, the majority of the abnormalities were identified as nonspecific intraventricular conduction delay (64.5%). Other ECG abnormalities include right axis deviation (16.1%), nonspecific ST and T wave abnormality (11.3%), right bundle branch block (8.1%), sinus arrhythmia (8.1%), incomplete right bundle branch block (3.2%), left axis deviation (3.2%), early repolarization (3.2%), long QT interval (1.6%), left ventricular hypertrophy (1.6%), left ventricular hypertrophy with repolarization abnormality (1.6%), ventricular premature complex (1.6%), and first degree AV block (1.6%). Table 2 stratifies conduction abnormalities by age, showing that a significant majority of those under the age of 18 showed some type of conduction abnormality.

Because a large cohort of individuals without FOP could not be enrolled in the NHS for direct comparison, we instead compared our findings to healthy volunteers participating in phase I studies in a previously published study by Hingorani et al. [9] (Table 3). Since this normative population only included individuals > 18 years old, we re-stratified our NHS cohort into three age categories to provide a valid direct comparison: (a) > 18 years old, (b) 18–20 years old, (c) 21–45 years old. Patients with FOP older than 18 years showed a higher rate of conduction abnormalities (a. 22.2%, b. 22.2%, c. 22.9%) than the normal comparator population (a. 5.9%, b. 5.9%, c. 5.7%) across all age stratifications (a,b,c: p < 0.00001). This difference was also present for ECGs that were interpreted as nonspecific intraventricular conduction delays.

Surprisingly, the prevalence of conduction abnormalities in NHS participants < 18 years old was also high (65.5%). However, since multiple diagnostic criteria are commonly used for pediatric ECGs and the criteria changes with age [10] [11] [12], we were unable to identify a suitable comparator cohort for the pediatric participants in the NHS.

Table 1 Baseline ECG Abnormalities Observed in the NHS Subjects. Frequency of general ECG readings (Normal/Abnormal/ Borderline) and ECG abnormalities observed. Borderline ECGs grouped together with abnormal ECGs

	Number	% (<i>N</i> = 106)	
Normal	44	41.5%	
Abnormal	58	54.7%	
Borderline	4	3.8%	
	Number	% of all Abnormal ECGs ($N = 62$)	% of All ECGs (N = 106)
Conduction Abnormality	48		45.3%
Nonspecific Intraventricular Conduction Delay	40	64.5%	37.7%
Right Axis Deviation	10	16.1%	9.4%
Nonspecific ST and T Wave Abnormality	7	11.3%	6.6%
Right Bundle Branch Block	5	8.1%	4.7%
Sinus Arrhythmia	5	8.1%	4.7%
Incomplete Right Bundle Branch Block	2	3.2%	1.9%
Left Axis Deviation	2	3.2%	1.9%
Early Repolarization	2	3.2%	1.9%
Long QT Interval	1	1.6%	0.9%
Left Ventricular Hypertrophy	1	1.6%	0.9%
Left Ventricular Hypertrophy with Repolarization Abnormality	1	1.6%	0.9%
Ventricular Premature Complex	1	1.6%	0.9%
First Degree AV Block	1	1.6%	0.9%

Table 2 Baseline Conduction Abnormalities Stratified by Age. Frequency of conduction abnormalities stratified by a	ge. Age
stratifications based on those used in the NHS study	

NI IS DASEILLE GALA (CITERIA: SULAWICZ ET AL)						
	% of All ECGs (N = 106)	4–8 yr (n = 18)	9–16 yr (<i>n</i> = 40)	17–24 yr (n = 23)	25–56 yr (n = 25)	
Conduction Abnormality	45.3%	72.2%	62.5%	8.7%	32.0%	
Intraventricular Conduction Delay	37.7%	72.2%	47.5%	16.7%	24.0%	
Right Bundle Branch Block	4.7%	0%	12.5%	0%	0%	
Incomplete Right Bundle Branch Block	1.9%	0%	2.5%	0%	4.0%	
First Degree AV Block	0.9%	0%	0%	0%	4.0%	

NUS baseline data (Criteria: Surawicz et al.)

IVCD Intraventricular conduction delay, RBBB right bundle branch block, IRBBB Incomplete right bundle branch block

Physical examination as well as vitals taken at screening (diastolic blood pressure, systolic blood pressure, height, heart rate, knee to heel length, respiratory rate, temperature, and weight) were all within normal ranges and showed no correlations to ECG abnormalities. Participants with abnormal ECGs or conduction abnormalities did not show significant differences in frequency of chest wall deformity or scoliosis (Table 4). Likewise, pulmonary function testing (FEV1, FVC, and O₂ saturation) showed no correlations with conduction abnormalities (Table 4).

Functional impairment by total cumulative analog joint involvement scale (CAJIS) assessments [13] of normal vs. abnormal ECG subjects at screening did not show any statistically significant differences overall or when evaluated by anatomic site or joint location at the baseline time point (Table 5). This included site-specific assessment of loss of motion in the spine as a surrogate of chest wall involvement. However, at the 12 month follow up, participants with conduction abnormalities showed a statistically significantly lower total CAJIS score (9.93 ± 6.17) than those with normal ECGs (13.55 ± 7.41) (p = 0.0178) suggesting that clinical severity of FOP is not correlated with conduction abnormalities. Individual anatomic site assessments, including the chest wall, also did not show a correlation with an increased presence of conduction abnormalities. Those whose abnormal lead placements excluded them from the analysis did not show significant differences in CAJIS scores.

Figure 2 shows the QRS duration in our NHS cohort plotted by age and the criteria threshold for IVCD by age [8], as well as the CAJIS total score by age. As expected, there was a positive correlation between age and CAJIS, a pattern consistent with previously published results [7] [13]. These data suggest that a majority of participants under the age of 18 years in our NHS cohort have some form of IVCD (60.3%) based on the published age-dependent criteria [8] and is likely the reason individuals with conduction abnormalities recorded lower CAIIS scores.

We also reviewed the list of concomitant medications taken by the subjects (Supplemental Table S1). Two medications taken at high frequency (>10%) were acetaminophen (Paracetamol, N = 33), and antihistamines for systematic use (N = 18). Patients taking these medications did not show a higher correlation with conduction abnormalities than the overall cohort (Supplemental Table S2).

With the exception of CAJIS scores discussed previously, the NHS 12 month follow up data showed no significant differences from the baseline results (see Supplemental Tables S3, S4, S5, S6). Differences between individual ECG readings during baseline and the 12 month follow up were also analyzed. Eight individuals with conduction abnormalities at the 12 month follow

Table 3 Analysis of Baseline Frequency of Conduction Abnormalities in the NHS Cohort. Comparison of frequency of conduction abnormalities in the NHS cohort to the general population observed in Hingorani et al. Age groups are modified to be consistent. (**p* < 0.02, ***p* < 0.00001)

	Hingorani et al. data			NHS baseline data		
	All subjects (n = 3978) (> 18 yr)	18–20 yr (n = 803)	21–45 yr (n = 2458)	All subjects (n = 45) (> 18 yr)	(18–20 yr) (n = 9)	21–45 yr (n = 35)
Conduction Abnormality	5.9%	5.9%	5.7%	22.2%**	22.2%**	22.9%**
Intraventricular Conduction Delay	2.3%	3.2%	2.1%	17.8%**	22.2%**	17.1%**
Right Bundle Branch Block (RBBB)	0.2%	0.0%	0.1%	0%	0%	0%
Incomplete Right Bundle Branch Block (IRBBB)	0.2%	0.5%	0.0%	2.2%*	0%	2.9%**
AV Block First Degree	2.2%	0.5%	2.2%	2.2%	0%	2.9%

*p = 0.004 **p < 0.00001

Table 4 Baseline Clinical Assessments in the NHS Cohort. Results of vitals, physical exam, pulmonary function test, chest wall deformity and scoliosis assessments (present/absent) based on ECG classification. Chest wall deformity and scoliosis percentages represent fraction of subgroup with chest wall deformity or scoliosis present. Subjects with conduction abnormalities were significantly less likely to have chest wall deformities (*p < 0.05)

	Normal	Abnormal	Conduction Abnormality
Vitals			
Diastolic Blood Pressure (mmHg)	68 ± 10 (N = 43)	67 ± 10 (N = 57)	$64 \pm 9 (N = 45)$
Systolic Blood Pressure (mmHg)	$110 \pm 14 \ (N = 43)$	110±13 (N = 57)	107 ± 12 (N = 45)
Height (cm)	153.9 ± 17.9 (N = 43)	154.0 ± 20.9 (N = 58)	150.4 ± 22.0 (N = 45)
Heart Rate (beats/min)	88 ± 13 (N = 44)	87 ± 15 (N = 62)	$88 \pm 14 (N = 48)$
Knee to Heel (cm)	46.6 ± 7.6 (N = 21)	46.0 ± 7.6 (N = 39)	45.7 ± 7.8 (N = 36)
Respiratory Rate (breaths/min)	$20 \pm 4 (N = 44)$	$21 \pm 6 (N = 61)$	22±6 (N = 48)
Temperature (C)	$36.7 \pm 0.4 \ (N = 41)$	$36.5 \pm 0.5 (N = 60)$	$36.5 \pm 0.6 \ (N = 46)$
Weight (kg)	50.0 ± 17.7 (N = 44)	$50.7 \pm 25.2 \ (N = 60)$	49.1 ± 26.0 (N = 47)
Pulmonary Function Tests (PFTs)			
FEV1 (L)	1.66 ± 0.73 (N = 40)	1.69 ± 0.74 (N = 57)	1.78 ± 0.79 (N = 43)
FVC (L)	1.85 ± 0.88 (N = 40)	1.86 ± 0.83 (N = 57)	1.96 ± 0.89 (N = 43)
FEV1/FVC (%)	$90.7 \pm 7.4 (N = 40)$	91.7 ± 8.9 (N = 57)	92.0 ± 9.4 (N = 45)
O2 Saturation (%)	$98 \pm 1 (N = 43)$	98 ± 2 (N = 59)	$98 \pm 2 (N = 43)$
FEV1 (% predicted)	$56 \pm 17 (N = 40)$	56 ± 18 (N = 57)	61 ± 17 (N = 43)
FVC (% predicted)	53 ± 17 (N = 40)	54 ± 18 (N = 57)	$59 \pm 17 (N = 43)$
FEV1/FVC (% predicted)	$105 \pm 9 (N = 40)$	$105 \pm 11 (N = 57)$	$104 \pm 10 (N = 45)$
Presence of Chest Wall Deformity (%)	67.4% (29/43)	56.1% (32/57)	48.9% (22/45)
Presence of Scoliosis (%)	62.8% (27/43)	59.6% (34/57)	55.6% (25/45)

FEV1 Forced Expiratory Volume in 1 s, FVC Forced Vital Capacity

up did not show conduction abnormalities at baseline (8.3%; average age: 12.4 ± 5.3 years). However, fourteen individuals determined to not have conduction abnormalities at the 12 month follow up showed conduction abnormalities at baseline (14.6%; average age: 17.3 ± 10.3).

Finally, we examined whether abnormal ECGs might indicate the presence of functional cardiac abnormalities in patients with FOP. Thirteen participants in the NHS and nine additional patients not in the NHS were identified to have had clinical echocardiograms (Table 6). Echocardiograms from these 22 patients with FOP revealed 8 with structural cardiac abnormalities, only 1 of which correlated with a conduction abnormality. Surprisingly, cardiac structural abnormalities were identified in some patients with FOP who had normal ECGs, the most common of which were mitral valve abnormalities.

Discussion

FOP is a genetic disease characterized by progressive and severe HO, and early death from cardiopulmonary compromise. We systematically studied a large cohort of patients with FOP enrolled in a multi-center natural history study using their baseline and 12 month follow up assessments. We found that patients with FOP who were over 18 years of age had an increased incidence of nonspecific cardiac conduction abnormalities that did not correlate with the presence of scoliosis, decreased pulmonary function, chest wall HO, or overall disease severity as assessed by CAJIS. In addition echocardiograms on a small number of patients with FOP showed no correlation of ECG conduction abnormalities with cardiac function, although a number of patients with FOP and normal ECGs showed structural cardiac abnormalities. Because no large population studies of healthy individuals under the age of 18 years used similar criteria to the NHS data, we were unable to clearly determine the significance of the high incidence of cardiac conduction abnormalities in the children with FOP.

Notably, the high incidence of ECG abnormalities, and more specifically cardiac conduction abnormalities, did not correlate with potential non-cardiac factors such as chest wall deformity, scoliosis, concomitant medications, or higher CAJIS scores. This may be partially related to the use of age-specific criteria in children, since a majority of the patients in our study with potential conduction abnormalities were below the age of 18 years. Thus, the mean age of FOP patients with conduction abnormalities was lower than those with normal ECGs. Since older patients with FOP are more likely to have chest wall

	Baseline Data			12 Month Follow Up Data		
	Normal ECG (N = 44)	Abnormal ECG (N = 61)	Conduction Abnormality $(\mathbf{N} = 47)$	Normal ECG (N = 42)	Abnormal ECG (N = 54)	Conduction Abnormality $(\mathbf{N} = 41)$
Total	12.15 ± 5.52	11.92 ± 6.52	11.21 ± 6.52	13.55 ± 7.41	11.65 ± 7.05	9.93 ± 6.17*
Cervical Spine	1.43 ± 0.65	1.51 ± 0.56	1.38 ± 0.57	1.59 ± 0.58	1.37 ± 0.59	1.27 ± 0.59*
Jaw	0.77 ± 0.88	0.70 ± 0.84	0.53 ± 0.74	0.86 ± 0.91	0.69 ± 0.81	0.56 ± 0.70
Thoraco-Lumbar Spine	1.66 ± 0.56	1.46 ± 0.64	1.36 ± 0.67*	1.71 ± 0.50	1.44 ± 0.71	1.29 ± 0.74*
Left Ankle	0.55 ± 0.69	0.52 ± 0.69	0.43 ± 0.64	0.67 ± 0.68	0.56 ± 0.68	0.49 ± 0.67
Left Elbow	0.75 ± 0.80	0.70 ± 0.73	0.64 ± 0.70	0.71 ± 0.80	0.67 ± 0.72	0.49 ± 0.59
Left Hip	0.86 ± 0.79	0.87 ± 0.80	0.73 ± 0.74	1.17 ± 0.75	0.78 ± 0.79*	0.63 ± 0.69*
Left Knee	0.41 ± 0.61	0.49 ± 0.76	0.34 ± 0.63	0.50 ± 0.73	0.56 ± 0.74	0.49 ± 0.74
Left Shoulder	1.20 ± 0.69	1.23 ± 0.69	1.11 ± 0.66	1.38 ± 0.65	1.13 ± 0.75	0.95 ± 0.73*
Left Wrist	0.27 ± 0.54	0.34 ± 0.54	0.28 ± 0.49	0.21 ± 0.46	0.33 ± 0.51	0.29 ± 0.45
Right Ankle	0.55 ± 0.72	0.56 ± 0.83	0.40 ± 0.61	0.62 ± 0.79	0.57 ± 0.71	0.54 ± 0.70
Right Elbow	0.80 ± 0.76	0.67 ± 0.80	0.57 ± 0.74	0.81 ± 0.88	0.65 ± 0.77	0.46 ± 0.67
Right Hip	0.86 ± 0.89	0.89 ± 0.77	0.72 ± 0.71	1.02 ± 0.86	0.89 ± 0.81	0.73 ± 0.73
Right Knee	0.590 ± 0.81	0.43 ± 0.73	0.28 ± 0.57	0.52 ± 0.76	0.54 ± 0.69	0.46 ± 0.67
Right Shoulder	1.23 ± 0.70	1.26 ± 0.72	1.11 ± 0.72	1.40 ± 0.69	1.20 ± 0.70	1.05 ± 0.70*
Right Wrist	0.23 ± 0.47	0.28 ± 0.52	0.21 ± 0.46	0.36 ± 0.65	0.28 ± 0.49	0.22 ± 0.47

deformities and higher CAJIS scores, the absence of a correlation between the conduction abnormalities and chest wall HO or scoliosis suggests that cardiac conduction changes are persistent in adults with FOP.

Although our limited echocardiogram assessments showed no correlation of conduction abnormalities with structural dysfunction, several patients with normal ECGs showed structural abnormalities on their echocardiograms. However, our study cannot compare the prevalence of echo results of a FOP population to the general population since our subjects were not randomly screened, resulting in ascertainment bias. Rather, our analysis of echocardiograms was to assess whether structural abnormalities could be a possible factor in the high prevalence of cardiac conduction abnormalities. A systematic study may be useful in the future to better understand the incidence and types of structural abnormalities that may be present in patients with FOP.

Although cardiac dysfunction is not thought to be a major clinical complication of FOP, our study suggests that mild ECG changes may be present in some patients and that at least some patients with FOP can have

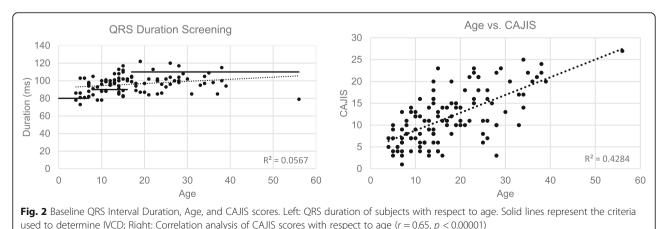

Kou et al. Orphanet Journal of Rare Diseases (2020) 15:193

Patient	Age	ECG Result	Echo Result
1	4	Abnormal Rate of Ventricular Extrasystoles	Normal
2	6	Sinus Tachycardia Right Incomplete Bundle Branch Block	Normal
3	6	Sinus Tachycardia Right Incomplete Bundle Branch Block	Normal
4	7	Normal	Normal
5	7	Normal	Normal
6	15	Intraventricular Conduction Delay	Normal
7	16	Normal	Normal
8	17	Right Bundle Branch Block	Normal
9	17	Right Axis Deviation	Mild Mitral Valve Prolapse
10	18	Intraventricular Conduction Delay	Mild Mitral Regurgitation
11	19	Normal	Mild Mitral Valve Prolapse
12	26	Normal	Mild Mitral Valve Prolapse
13	29	Right Axis Deviation	Normal
14	6*	Normal	Normal
15	11*	First Degree AV Block	Normal
16	16*	Normal	Mitral Dysplasia
17	16*	Normal	Normal
18	17*	Sinus Tachycardia Right Incomplete Bundle Branch Block	Normal
19	17*	Normal	Mitral Insufficiency
20	21*	Normal	Mitral Dysplasia (ballooning)
21	27*	Normal	Pericarditis
22	35*	Normal	Normal

Table 6 ECG and Echocardiogram of Patients with FOP. Results of ECG and trans thoracic echocardiograms of patients from both the NHS study and those not enrolled in the study (*, but still with the classic ACVR1 R206H mutation for FOP)

* Subjects not in the NHS cohort

structural abnormalities of the heart. The specific mechanisms behind this are not clear, but studies have shown that ACVR1/ALK2 is essential for normal heart development, specifically arterial pole development [14]. Mice with loss of ACVR1/ALK2 function have clear cardiac malformations, resulting from dysregulation of gene expression important for myocardial differentiation and regional identity [14]. In addition, BMP pathway signaling has roles in cardiac function and cardiac conduction development. Smith et al. (2009) identified a non-FOP patient with improper atrioventricular septum (AVS) development due to a dominant-negative $\rm ALK2^{L343P}$ allele [15]. Another child with FOP was identified to have ventricular septal hypertrophy, which was hypothesized to be the result of thickening of the fibrous portion of the septum [16]. Thus, it is likely that the ACVR1 pathway has a role in cardiac development, and that the specifics of which need to be further investigated. Other structural phenotypes could also be further investigated to determine cause. Two patients with FOP showed postmortem thickening of the aortic valve cusps and mitral valve leaflets, as well as shortening and thickening of the chordae tendineae of the mitral valve [17]. Furthermore, the ECG findings identified in this study may reflect changes in autonomic dysregulation or parasympathetic activity. While we did not see changes in baseline heart rate of blood pressure, this is an area for future investigation since patients with FOP have white matter lesions on MRI that may reflect a broader neurologic dysfunction [18].

There are several limitations to our analysis. First, although our analyses suggested no correlation of ECG conduction abnormalities with scoliosis or chest wall deformities, we cannot completely rule out that the ECG readings are affected by large volumes of heterotopic bone that may overlay the heart in severe cases of FOP. The heterotopic bone may affect lead placement, thus changing axis and conductivity [19]. Abnormal ECG lead placement is unlikely to be the cause of this study's findings as those individuals with abnormal lead placement were excluded. Also, increased volumes of heterotopic bone would not be expected to affect our readings since tissue conduction through bone would likely decrease the amplitude of readings, but not the timings of current [20].

Second, although the NHS represents one of the largest, systematic studies of patients living with FOP, our evaluation is still limited by numbers since we are examining a rare clinical feature present in only a subset of patients with FOP [7]. Despite similar findings between the baseline and 12 month follow up ECG readings, a small number of subjects showed differences in ECG readings between baseline and 12 month follow ups. Whether this is due to inconsistencies in readings, changes with age, or is a reflection of an evolving cardiac phenotype of FOP remains unknown. Since all subjects were rested for 5 min prior to the ECG, the cardiac conduction changes are unlikely to be a result of physiologic movement. Longer longitudinal studies over the full 3 years of the NHS may help reveal if there is age dependent evolution in the cardiac conditions in FOP.

One other potential limitation is the consistency of the ECG reads between our analytical groups. While our study and the Hingorani study used a central laboratory to evaluate and read ECGs, and the criteria used for each population to determine conduction abnormalities were also identical (for those 18 years and older), the ECGs were not read by the same teams as they were separate study groups. Furthermore, it is difficult to determine whether racial or ethnic differences in ECGs played a role in our results as the majority of subjects in the NHS who reported their race were white. This is likely a reflection of the clinical sites that were able to recruit subjects, and not a reflection of the prevalence of FOP within individual ethnicities. There is no known ethnic bias for FOP. Our data does not show any significant differences in the frequency of cardiac conduction abnormalities between Hispanic or Latino subjects (8/23) and Non-Hispanic or Latino subjects (36/72). However, the samples size of these numbers are small and would benefit from further investigation in a more ethnically and racially diverse cohort.

Finally, the clinical significance of conduction abnormalities observed in individuals with FOP remains unclear. Cardiovascular complications have not been widely reported in patients with FOP, except for the possible role of cardiopulmonary compromise in early death [4] and in patients with known cardiac abnormalities on echocardiogram (Table 6). Thus, clinical awareness of the potential for detecting ECG conduction or structural abnormalities may be important, but we do not yet have recommendations for clinical care for patients with FOP.

Conclusions

Data obtained from the Natural History Study of FOP suggest that cardiac conduction abnormalities are common on ECGs among patients with FOP. Although cardiac conduction abnormalities seen in patients with FOP typically do not require major clinical intervention, these findings are important to take into account for future clinical care and treatments. In addition, investigators need to be aware of conduction abnormalities as a possible subclinical phenotype of FOP, particularly when testing investigational agents. Further studies are needed to understand how the ACVR1/ALK2^{R206H} activating mutation and BMP pathway signaling changes cardiac function, and how these conduction and structural changes affect medical care for patients with FOP.

Supplementary information

Supplementary information accompanies this paper at https://doi.org/10. 1186/s13023-020-01465-x.

Additional file 1 Table S1: List of all Concomitant Medications. List of all concomitant medications taken by the NHS cohort.

Additional file 2 Table S2: Comparison of cardioactive drugs to ECG results. Number of patients with FOP taking potentially cardioactive drugs and the corresponding ECG result. (PPTX 42 kb)

Additional file 3 Table S3: ECG Abnormalities Observed in the NHS Subjects in the 12 month follow up. Frequency of general ECG readings (Normal/Abnormal/Borderline) and ECG abnormalities observed from the 12 month follow up. (PPTX 39 kb)

Additional file 4 Table S4: Conduction Abnormalities Stratified by Age from the 12 month follow up. Frequency of conduction abnormalities stratified by age from subjects at the 12 month follow up. Age stratifications based on those used in the NHS study. (PPTX 39 kb)

Additional file 5 Table S5: Analysis of Frequency of Conduction Abnormalities in the NHS Cohort. Comparison of frequency of conduction abnormalities in the NHS cohort 12 month follow up data to the general population observed in Hingorani et al. [9]. Age groups are modified to be consistent. (PPTX 39 kb)

Additional file 6 Table S6: Pulmonary Function Test results from 12 month follow up. Pulmonary function test results from 12 month follow up data. (PPTX 35 kb)

Abbreviations

ACVR1/ALK2: Activin receptor type 1A; BMP: Bone morphogenetic protein; CAJIS: Cumulative Analog Joint Involvement Scale; CT: Computed Tomography; ECG: Electrocardiogram; FOP: Fibrodysplasia Ossificans Progressiva; HO: Heterotopic Ossification; IVCD: Intraventricular Conduction Delay; NHS: Natural History Study

Acknowledgments

We would like to thank the patients with FOP and their families, and the sub-investigators, clinical research coordinators, and research support teams in the Natural History Study that made this study possible. We thank Tea Chan, Katherine Bigay, Jennifer Ho, Abby Howard, Ana Posada, Helene Favre, Isabella Robles, Carlos de Sousa, Florence Wong, Christine Chang, and Patricia Hong for their technical support. We also thank Dr. Vasanth Vedantham for his valuable discussion on cardiac abnormalities.

Authors' contributions

SK and ECH were responsible for the conception and design of the study. CDC, GB, MAB, MDR, RL, MAM, KHLQS, FSK, RJP, and ECH led the site-specific teams for the subject assessments. KLW and UM contributed subjects to this study. DRG helped make the clinical data from the NHS available for this study. SK and ECH analyzed and interpreted the data, and prepared the manuscript. All authors critically reviewed the manuscript and approved the final version.

Funding

This study was supported by NIH R01AR073015 to ECH. The NHS was funded by Clementia Pharmaceuticals, an Ipsen company. The funders had no role in the design of the ECG study, analysis, interpretation of data, or the writing the manuscript. Clementia, an Ipsen company, provided comments about the manuscript that were reviewed and approved by all authors.

Availability of data and materials

The data that supports the findings of this study are available from the corresponding author upon reasonable request.

Ethics approval and consent to participate

This study was not a part of the original analysis for the NHS, but used clinical data collected during the NHS. The Natural History Study was approved by The Committee on Human Research at the University of California (approval number: 14–13854) and also approved by the ethics committees at the five other study sites institutions (University of Pennsylvania Institutional Review Board; Comité de Protection des Personnes, lle de France II; Comitado Etico Regionale San Martino, Hospital Italiano Comité de Ética de Protocolos de Investigacion; NHS Health Research Authority, London-Stanmore Research Ethics Committee; Metro South Human Research Ethics Committee). The study was registered at clinicaltrials.gov (NCT02322255), and performed in accordance with the Declaration of Helsinki (2013). All study participants were fully consented before participation in this study.

Consent for publication

Not applicable.

Competing interests

DRG was a Clementia employee at the time the study was conducted and data were obtained. CDC, GB, MAB, MDR, RK, MAM, FSK, RJP, UM, KLW, and ECH received funding from Clementia to support the Natural History Study and separate interventional studies sponsored by Clementia, an Ipsen company. ECH, MDR, MAM, FSK and RJP, RK, MAB received clinical trials research funding from Regeneron Pharmaceuticals.

ECH, DRG, GB, CDC, RK, MAB, MAM, FSK and RJP serve in a volunteer capacity on the Medical Registry Advisory Board of the International Fibrodysplasia Ossificans Progressiva Association. ECH serves in a volunteer capacity on the Fibrous Dysplasia Foundation Medical Advisory Board. ECH, CDC, GB, MAB, MDR, RK, MAM, FSK, and RJP are elected members of the International Clinical Council on FOP. These pose no conflicts for this study.

Author details

¹Division of Endocrinology and Metabolism, the UCSF Metabolic Bone Clinic, University of California- San Francisco, 513 Parnassus Ave., HSE901G, San Francisco, CA 94143-0794, USA. ²Pediatric Rheumatology Section, Department of Pediatrics, Hospital Italiano de Buenos Aires, Buenos Aires, Argentina. ³Department de Genetique Institut IMAGINE and Hôpital Necker-Enfants Malades, Paris, France. ⁴Division of Endocrinology and Metabolism, Zuckerberg San Francisco General Hospital, San Francisco, California, USA. ⁵Clementia Pharmaceuticals, an Ipsen Company, Montreal, Canada. ⁶Guy's & St. Thomas' NHS Foundation Trust and King's College London NIHR Biomedical Research Centre, London, England. ⁷Unit of Rare Diseases, Department of Pediatrics, Giannina Gaslini Institute, Genoa, Italy. ⁸Centre for Metabolic Bone Disease, Royal National Orthopaedic Hospital, Stanmore, UK. ⁹Department of Medicine, Perelman School Medicine, University of Pennsylvania, Philadelphia, PA, USA. ¹⁰Department of Orthopaedic Surgery and The Center of Research for FOP & Related Disorders, Perelman School of Medicine, University of Pennsylvania, Philadelphia, PA, USA. ¹¹Department of Medicine, Mayo Clinic, Rochester, MN, USA. ¹²The Institute for Human Genetics and the Program in Craniofacial Biology, University of California, San Francisco, CA, USA.

Received: 31 March 2020 Accepted: 8 July 2020 Published online: 29 July 2020

References

- Mladenka P, Applova L, Patocka J, Costa VM, Remiao F, Pourova J, et al. Comprehensive review of cardiovascular toxicity of drugs and related agents. Med Res Rev. 2018 July 01;38(4):1332–403.
- Kaplan FS, Le Merrer M, Glaser DL, Pignolo RJ, Goldsby RE, Kitterman JA, et al. Fibrodysplasia ossificans progressiva. Best Pract Res Clin Rheumatol. 2008 March 01;22(1):191–205.
- Shore EM, Xu M, Feldman GJ, Fenstermacher DA, Cho TJ, Choi IH, et al. A recurrent mutation in the BMP type I receptor ACVR1 causes inherited and sporadic fibrodysplasia ossificans progressiva. Nat Genet. 2006 May 01;38(5): 525–7.

- Kaplan FS, Zasloff MA, Kitterman JA, Shore EM, Hong CC, Rocke DM. Early mortality and cardiorespiratory failure in patients with fibrodysplasia ossificans progressiva. J Bone Joint Surg Am. 2010 March 01;92(3):686–91.
- Kussmaul WG, Esmail AN, Sagar Y, Ross J, Gregory S, Kaplan FS. Pulmonary and cardiac function in advanced fibrodysplasia ossificans progressiva. Clin Orthop Relat Res. 1998;346:104–9.
- Wentworth KL, Bigay K, Chan TV, Ho JP, Morales BM, Connor J, et al. Clinicalpathological correlations in three patients with fibrodysplasia ossificans progressiva. Bone. 2018;109:104–10.
- Pignolo RJ, Baujat G, Brown MA, De Cunto C, Di Rocco M, Hsiao EC, et al. Natural history of fibrodysplasia ossificans progressiva: cross-sectional analysis of annotated baseline phenotypes. Orphanet J Rare Dis. 2019 May 03;14(1):98–7.
- Surawicz B, Childers R, Deal BJ, Gettes LS, Bailey JJ, Gorgels A, et al. AHA/ ACCF/HRS recommendations for the standardization and interpretation of the electrocardiogram: part III: intraventricular conduction disturbances: a scientific statement from the American Heart Association Electrocardiography and Arrhythmias Committee, Council on Clinical Cardiology; the American College of Cardiology Foundation; and the Heart Rhythm Society. Endorsed by the International Society for Computerized Electrocardiology. J Am Coll Cardiol. 2009;53(11):976–81.
- Hingorani P, Natekar M, Deshmukh S, Karnad DR, Kothari S, Narula D, et al. Morphological abnormalities in baseline ECGs in healthy normal volunteers participating in phase I studies. Indian J Med Res. 2012;135:322–30.
- 10. Dickinson DF. The normal ECG in childhood and adolescence. Heart. 2005 December 01;91(12):1626–30.
- O'Connor M, McDaniel N, Brady WJ. The pediatric electrocardiogram. Part I: age-related interpretation. Am J Emerg Med. 2008 February 01;26(2):221–8.
- Kamphuis VP, Blom NA, van Zwet EW, Man S. Ten Harkel, a D J, Maan AC, et al. Normal values of the ventricular gradient and QRS-T angle, derived from the pediatric electrocardiogram. J Electrocardiol. 2018;51(3):490–5.
- Kaplan FS, Al Mukaddam M, Pignolo RJ. A cumulative analogue joint involvement scale (CAJIS) for fibrodysplasia ossificans progressiva (FOP). Bone. 2017 August 01;101:123–8.
- Thomas PS, Rajderkar S, Lane J, Mishina Y, Kaartinen V. AcvR1-mediated BMP signaling in second heart field is required for arterial pole development: implications for myocardial differentiation and regional identity. Dev Biol. 2014 June 15;390(2):191–207.
- Smith KA, Joziasse IC, Chocron S, van Dinther M, Guryev V, Verhoeven MC, et al. Dominant-negative ALK2 allele associates with congenital heart defects. Circulation. 2009;119(24):3062–9.
- Marseglia L, D'Angelo G, Manti S, Manganaro A, Calabro MP, Salpietro C, et al. Fibrodysplasia ossificans progressiva in a newborn with cardiac involvement. Pediatr Int. 2015 August 01;57(4):719–21.
- Jaworski RC, Gibson M. Mitral and aortic valve abnormalities in a patient with fibrodysplasia ossificans progressiva. Pathology. 1983 July 01;15(3):325– 8.
- Kan L, Kitterman JA, Procissi D, Chakkalakal S, Peng CY, McGuire TL, et al. CNS demyelination in fibrodysplasia ossificans progressiva. J Neurol. 2012; 259(12):2644–55.
- Balmer TW, Vesztergom S, Broekmann P, Stahel A, Buchler P. Characterization of the electrical conductivity of bone and its correlation to osseous structure. Sci Rep 2018 June 05;8(1):8601–0.
- Rinaldi RA, Goodrich JD. Bone electrical conduction. J Bioelectr. 1982;1(1): 83–97.

Publisher's Note

Springer Nature remains neutral with regard to jurisdictional claims in published maps and institutional affiliations.