





Citation: Blanc-Durand P, Van Der Gucht A, Verger A, Langen K-J, Dunet V, Bloch J, et al. (2018) Voxel-based ¹⁸F-FET PET segmentation and automatic clustering of tumor voxels: A significant association with IDH1 mutation status and survival in patients with gliomas. PLoS ONE 13(6): e0199379. https://doi.org/10.1371/journal.pone.0199379

Editor: Pradeep K. Garg, Biomedical Research Foundation, UNITED STATES

Received: January 2, 2018

Accepted: June 6, 2018

Published: June 28, 2018

Copyright: © 2018 Blanc-Durand et al. This is an open access article distributed under the terms of the Creative Commons Attribution License, which permits unrestricted use, distribution, and reproduction in any medium, provided the original author and source are credited.

Data Availability Statement: All relevant data are within the paper and its Supporting Information files.

Funding: This work was supported by a grant from the Lionel Perrier Foundation (Montreux, Switzerland). The authors would like to acknowledge the help of the Pr. Adrien Depeursinge (Institute of Information Systems, RESEARCH ARTICLE

Voxel-based ¹⁸F-FET PET segmentation and automatic clustering of tumor voxels: A significant association with IDH1 mutation status and survival in patients with gliomas

Paul Blanc-Durand^{1*}, Axel Van Der Gucht¹, Antoine Verger², Karl-Josef Langen³, Vincent Dunet⁴, Jocelyne Bloch⁵, Jean-Philippe Brouland⁶, Marie Nicod-Lalonde¹, Niklaus Schaefer¹, John O. Prior¹

- Department of Nuclear Medicine and Molecular Imaging, Lausanne University Hospital, Lausanne, Switzerland,
 Department of Nuclear Medicine and Molecular Imaging, Nancy University Hospital, Nancy, France,
 Department of Nuclear Medicine, University of Aachen, Aachen, Germany,
 Department of Diagnostic and Interventional Radiology, Lausanne University Hospital, Lausanne, Switzerland,
 Department of Neurosurgery, Lausanne University Hospital, Lausanne, Switzerland,
 Department of Pathology and Laboratory Medicine, Lausanne University Hospital, Lausanne, Switzerland
- * paul.blancdurand@gmail.com

Abstract

Introduction

Aim was to develop a full automatic clustering approach of the time-activity curves (TAC) from dynamic ¹⁸F-FET PET and evaluate its association with IDH1 mutation status and survival in patients with gliomas.

Methods

Thirty-seven patients (mean age: 45±13 y) with newly diagnosed gliomas and dynamic ¹⁸F-FET PET before any histopathologic investigation or treatment were retrospectively included. Each dynamic ¹⁸F-FET PET was realigned to the first image and spatially normalized in the Montreal Neurological Institute template. A tumor mask was semi-automatically generated from Z-score maps. Each brain tumor voxel was clustered in one of the 3 following centroids using dynamic time warping and k-means clustering (centroid #1: slowly increasing slope; centroid #2: rapidly increasing followed by slowly decreasing slope; and centroid #3: rapidly increasing followed by rapidly decreasing slope). The percentage of each dynamic ¹⁸F-FET TAC within tumors and other conventional ¹⁸F-FET PET parameters (maximum and mean tumor-to-brain ratios [TBR_{max} and TBR_{mean}], time-to-peak [TTP] and slope) was compared between wild-type and IDH1 mutant tumors. Their prognostic value was assessed in terms of progression free-survival (PFS) and overall survival (OS) by Kaplan-Meier estimates.

Results

Twenty patients were IDH1 wild-type and 17 IDH1 mutant. Higher percentage of centroid #1 and centroid #3 within tumors were positively (P = 0.016) and negatively (P = 0.01) correlated with IDH1 mutated status. Also, TBR_{max} , TBR_{mean} , TTP, and slope discriminated



University of Applied Sciences Western Switzerland [HES-SO], Sierre, Switzerland).

Competing interests: The authors have declared that no competing interests exist.

significantly between tumors with and without IDH1 mutation (P range 0.01 to 0.04). Progression occurred in 22 patients (59%) at a median of 13.1 months (7.6–37.6 months) and 13 patients (35%) died from tumor progression. Patients with a percentage of centroid #1 > 90% had a longer survival compared with those with a percentage of centroid #1 < 90% (P = 0.003 for PFS and P = 0.028 for OS). This remained significant after stratification on IDH1 mutation status (P = 0.029 for PFS and P = 0.034 for OS). Compared to other conventional 18 F-FET PET parameters, TTP and slope were associated with PFS and OS (P range 0.009 to 0.04).

Conclusions

Based on dynamic ¹⁸F-FET PET acquisition, we developed a full automatic clustering approach of TAC which appears to be a valuable noninvasive diagnostic and prognostic marker in patients with gliomas.

Introduction

Gliomas constitute the most frequent brain tumors [1] and are heterogeneous in histology, genetics, and outcome [2]. In particular, the prognostic information of mutations in isocitrate dehydrogenase (IDH) 1 and 2 has been described by several studies [3]. IDH1 mutation is a strong and independent predictor of survival [4]. A longer survival is observed in patients with gliomas harboring the presence of IDH1 or IDH2 mutations [5], whereas the absence of IDH1 appears as a strong predictor for poor prognosis [6]. The World Health Organization has recently updated Central Nervous System (CNS) classification by integrating these molecular parameters for diagnostic and prognostic evaluation of gliomas [7].

Compared to ¹⁸F-Fluorodeoxyglucose (¹⁸F-FDG) which shows high tracer uptake in normal gray matter, radiolabeled amino acids such as ¹¹C-methionine (¹¹C-MET), ¹⁸F-fluoro-L-dopamine (¹⁸F-FDOPA) and ¹⁸F-fluoro-ethyl-tyrosine (¹⁸F-FET PET) [8,9] exhibit a low tracer uptake in the normal brain and can depict brain tumors with a high tumor to background contrast. These tracers are increasingly used in the diagnostic workup of patients with gliomas, including differential diagnosis, evaluation of tumor extension, treatment planning and follow-up [10]. They may add some value either for prognostic or classification purposes [11,12]. The use of amino acid PET was recently recommended by the Response Assessment in Neuro-Oncology (RANO) working group as an additional tool for evaluating gliomas [13]. As both ¹⁸F-FDOPA and ¹⁸F-FET are not integrated into any metabolic pathway, FET uptake signal in tumors is mainly due to perfusion and to the expression of its specialized transporter namely L-amino acid transporter (LAT) [14]. In particular, the correlation between IDH mutation status and imaging metabolite remains unclear [15].

Dynamic 18 F-FET PET showed some interest for tumor grading [16]. Procedures for imaging with 18 F-FET PET usually consist of a dynamic acquisition of 40 to 50 minutes immediately started after the radiotracer injection. From these acquisitions, time-activity curves (TAC) can be computed based on regions of interest (ROI) such as 2-dimensional (2D) circular ROI, 3-dimensional (3D) spherical ROI of 2mL centered by the maximum standardized uptake value (SUV $_{\rm max}$) [17] or fixed threshold which can change but is classically 90% of SUV $_{\rm max}$ [18]. From these TAC, some features may be extracted such as time-to-peak (TTP), maximum activity, area under curve, shape of curve and can be correlated to clinical outcomes



[19]. IDH1 and 2 mutations were more frequent in tumors with homogeneous increasing (90%) and focal decreasing (79%) TAC [20]. The pathophysiological mechanisms of these TAC are not fully known or understood, and may reflect many aspects of tumor microenvironment such as neoangiogenesis, microvessel density, perfusion and tumor phenotype [21–23]. Therefore, the main reason for using TAC is a global integration of multiple factors that could lead to a global tumor phenotype and an individual prognostic based on the shape of the dominant curve [20]. The shape of curve is classically assessed by a visual analysis [16] and may be complemented with objective criteria such as TTP or slope [17,20]. To the best of our knowledge, most of studies have included an analysis of TAC at the tumor level (one TAC for the whole tumor) but not at the voxel level. Then, aim was to develop a full automatic clustering approach of TAC from dynamic ¹⁸F-FET PET and evaluate its association with IDH1 mutation status and survival in patients with gliomas. Results were secondarily compared to those of other conventional ¹⁸F-FET PET parameters.

Materials and methods

Patients

Between August 2009 and December 2015, a total of 52 patients with suspected primary brain tumor on conventional magnetic resonance imaging (MRI) were retrospectively enrolled in this study. Every patient underwent a ¹⁸F-FET PET/CT at an initial stage before any planned subsequent surgical stereotaxic tumor biopsy or any treatment (tumor resection, chemotherapy, radiotherapy). Patients who required rapid surgery (<2 weeks) due to mass effect or intracerebral hemorrhage, as well as patients with history of brain biopsy, surgery or brain treatment were excluded. Also, 15 patients with normal and non-segmentable ¹⁸F-FET PET images by our semi-automatic technique were excluded. All patients underwent imaging procedures as standard care and gave written informed consent before the ¹⁸F-FET PET/CT. Collection and analysis of data was retrospective and performed after de-identification. The local Ethics Research Committee of the State of Vaud took into account the retrospective analysis of our database, approved the protocol (no. 2017–00758) and waived the requirement for patient informed consent for the study analysis.

¹⁸F-FET PET acquisition

Patients underwent a dynamic 18 F-FET PET/CT on Discovery D690 time-of-flight (27 patients) and Discovery LS (10 patients) (GE Healthcare, Waukesha, WI, USA). They were required to fast for at least 4 hours before undergoing the planned 18 F-FET injection as recommended by EANM guidelines [24]. After intravenous injection of 214 ± 25 MBq (range 145-295 MBq) of 18 F-FET, PET images were acquired using a dynamic protocol over 50 minutes (10 frames of 5 min; 3.3-mm or 4.2-mm section thickness; 24 cm field-of-view, matrix size of 256×256). Calibration for the two machines was the same. 18 F-FET PET images were reconstructed by the iterative method ordered-subset expectation maximization (3 iterations and 16 subsets) including a Gaussian post reconstruction filter of 5 mm in full width at half maximum (FWHM). Raw data were corrected for attenuation by soft-tissue and skull bone using an unenhanced CT brain (120 kV, 10 mAs), and normalized to the injected dose and body mass by calculation of the SUV.

Dynamic ¹⁸F-FET PET segmentation

All dynamic ¹⁸F-FET PET brain image volumes were temporally realigned to the first dynamic acquisition, coregistered and spatially normalized onto the Montreal Neurological Institute



template (McGill University, Montreal, Canada). Dimensions of the resulting voxels were $2x2x2 \text{ mm}^3$. Images were smoothed using a Gaussian filter (FWHM 8 mm). Preprocessing was performed using the SPM (SMP12) software implemented in Matlab version R2015a (Mathworks Inc., Sherborn, MA). In order to perform a semi-automatic contouring, a mask for glial tumor was obtained using Z-score maps (Fig 1A). Z-score maps were obtained from the difference between each patient static acquisition (which is a summation images from 40 to 50 minutes) and an averaged normal $^{18}\text{F-FET}$ PET brain template generated from visually normal $^{18}\text{F-FET}$ PET (absence of abnormal $^{18}\text{F-FET}$ uptake detected by a trained nuclear physician on static images and t-test parametric image) of 41 patients with untreated gliomas using a Z-score > 2.5 at the voxel level for tumor delineation and k clusters ≥ 250 voxels. Images and masks were visually controlled by 2 expert brain $^{18}\text{F-FET}$ PET interpreters in consensus, followed by a dilatation (3x3x3 structure element with a square connectivity equal to one and 2 iterations) to not miss adjacent pertinent voxels (Fig 1B).

Voxel clustering and extraction of dynamic ¹⁸F-FET PET TAC

As we were interested in the shape of the TAC which have shown some interest in differentiating IDH mutation status [19,20], the tumor proportion of TAC shape was investigated. A non-supervised approach with k-means clustering to classify each voxel of the tumor mask was used. As recommended [25], we first normalized from the mean and standard deviation dynamic 18 F-FET PET. Each time series (corresponding to a tumor voxel over the 10-time frames) was Z-normalized to have a mean set to 0 and a standard deviation to 1 using the following formula T = (T-mean(T)) / std(T) where T is the 10-dimensional vector of tumor voxel activity over time. Z-normalization is critical to compare time series. Indeed, as empirically demonstrated by Keogh et al. [26], similarity measure on unnormalized data gives wrong results.

The number of clusters was fixed a priori and similar time series were clustered together using dynamic time warping (DTW) Euclidian distance. DTW aims to find the optimal nonlinear alignment between two-time series. More details about DTW are given in \$1 Appendix. K-means algorithm was used for tumor voxel clustering. Therefore, the DTW algorithm with k-means clustering returns the k centroids that maximize intra-cluster similarity and maximize inter-cluster dissimilarity. Each voxel was then classified in one of the k centroids based on the maximization of similarity as measured with Euclidian distance. To find the optimal number of centroids, in which we wanted that each voxel could be classified, the elbow method was used (Fig 2A). The elbow method calculates for each value of k (where k is the number of clusters) the sum of squared errors (SSE) which was obtained by summing the squared error between each original TAC from tumor voxel and the cluster centroids (produced by the DTW and k-mean clustering) from which it was the closest. The idea of the elbow method is to choose the k when the SSE stops decreasing "abruptly", which produces the so-called "elbow effect" in the graphics of SSE. Indeed, adding any cluster after this would complicate more the model without significantly improving performance as measure with SSE. According to the findings of the elbow method and the well-known different types of tumor TAC which are currently used to differentiate low-grade gliomas from high-grade [20,27,28] a number of 3 was set for k, returning 3 centroids and used as main TAC patterns in the current study (Fig 2B). For convenience reason, we labeled each resultant centroids produced by the DTW algorithm identically as already mentioned in previous papers [27,28] (Fig 2C): centroid #1: slowly increasing slope; centroid #2: rapidly increasing followed by slowly decreasing slope; and centroid #3: rapidly increasing followed by rapidly decreasing slope). Each voxel of patients' tumors ROI was attributed to one of the 3 cluster centroids from which the TAC of that voxel

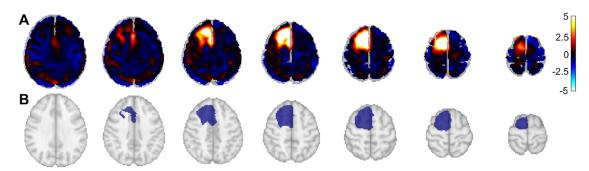

Fig 1. Generation of the mask for each tumor. A. Z-score map obtained from SPM12 between each patient and a population-averaged normal ¹⁸F-FET PET brain template. B. The mask obtained from connected regions of previous Z-score map, followed by a dilatation to not miss adjacent pertinent voxels.

was the closest. Then, the number and percentage of each type of centroids for each patient was computed. To assess the performance of this analysis, results were compared to those of other conventional 18 F-FET PET parameters (maximum and mean tumor-to-brain ratios [TBR $_{\rm max}$ and TBR $_{\rm mean}$], time-to-peak [TTP] and slope) between IDH1 wild-type and IDH1 mutant tumors. As previously described TBR were calculated by dividing the SUV $_{\rm max}$ and SUV $_{\rm mean}$ of the tumor by the SUV $_{\rm mean}$ of a larger crescent shape ROI placed in the semioval centre of the contralateral unaffected hemisphere [29,30]. TTP was the time in minutes from the beginning of the dynamic acquisition up to the maximum SUV of the lesion. The slope of

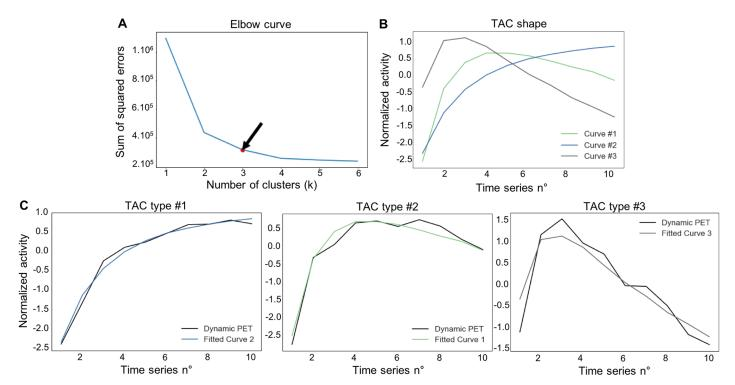

Fig 2. Voxel clustering and features extraction from dynamic ¹⁸F-FET PET. A. The Elbow method, where the abscissa is the time series number and the ordinate axis the sum of squared errors between each voxel real value and the associated centroid which fitted best the time-activity curve (TAC). Black arrow represents the break point in the curve, corresponding to 3 clusters centroids. B. The 3 centroids included in the final model; centroid #1: slowly increasing slope; centroid #2: increasing slope and slowly decreasing slope; centroid #3: rapidly increasing followed by rapidly decreasing curve. C. Centroid #1, centroid #2 and centroid #3 fitted with 3 TAC (black curves) of voxels.



the TAC in the late phase of ¹⁸F-FET uptake was quantified by fitting a linear regression line to the late phase of the curve (20–50 min post-injection) and expressed as SUV/hour [17]. All these computations were performed using python 2.7 with nilearn- and scikit-learn packages [31].

Histopathology and determination of IDH1 mutation status

Histopathologic classification and tumor grading were performed according to the World Health Organization (WHO) guidelines at the respective time point of histopathologic assessment by trained neuropathologists blinded to MRI and ¹⁸F-FET PET brain images. All tumors were classified according to the 2007 WHO classification of tumors of the CNS [32]. IDH1 mutation status was analyzed via immunostaining against the common mutant protein IDH1 variant R132H (anti-IDH1 R132H/DIA-H09, mouse monoclonal anti-brain tumor marker; Dianova GmbH, Hamburg, Germany).

Statistical analysis

Continuous variables were expressed as median with their 25th-75th interquartile range. Categorical variables were presented with absolute and relative frequencies. Characteristics of populations were compared by using Student's t-test or a bilateral Mann Whitney U test for quantitative variables and chi-squared for comparison between categorical variables. Prognostic value of dynamic ¹⁸F-FET TAC and IDH1 mutation status was assessed in terms of progression free-survival (PFS) and overall survival (OS). PFS was defined as the time between initial ¹⁸F-FET PET and demonstration of unequivocal tumor progression on follow-up imaging with MRI based on RANO criteria [33] and/or death. OS was defined as time from the baseline ¹⁸F-FET PET until death from any cause. Patients with no known progression or survival were censored as of their last visit or their last scan date. Survival functions were obtained from Kaplan-Meier estimates and compared using the log-rank test. Using X-tile software version 3.6.1 (Yale University School of Medicine, New Haven, CT) [34], the optimal tumor voxel percentage of each TAC and the optimal TBR_{max}, TBR_{mean}, TTP, and slope to predict PFS and OS served as cutoff to separate high-risk and low-risk patients. All these statistical analyses were performed using SPSS software (version 23 for Windows 2010, SPSS Inc., Chicago, IL, USA). A *P* value < 0.05 was considered statistically significant.

Results

Patient characteristics

Clinical and histopathological data are given in Tables 1 and 2 respectively. Out of the 52 patients included, 37 patients (14 women; mean age: 45 ± 13 y) with positive ¹⁸F-FET PET and histologically proven brain tumor could be segmented and were retained in the final analysis. Twenty patients were IDH1 wild-type and 17 IDH1 mutant. These subgroups differed in terms of age (P = 0.04) and number of patients treated with radiochemotherapy (P = 0.003).

Extraction of dynamic ¹⁸F-FET PET TAC and association with IDH1 mutation status

For all tumors, the proportion of each centroid is given in Table 2. Example of 2 patients with anaplastic oligoastrocytoma IDH1 mutant (patient #22) and anaplastic astrocytoma IDH1 wild-type (patient #24) and their spatial repartition of centroid is illustrated in Fig 3. It showed a higher tumor proportion of centroid #1 (98.6%) in IDH1 mutant tumor and a higher tumor proportion of centroid #2 and centroid #3 (47.6% and 37.9% respectively) in IDH1 wild-type



Table 1. Population characteristics.

Characteristics	All patients (<i>n</i> = 37)	IDH1 wild-type tumors (n = 20)	IDH1 mutant tumors (n = 17)	P value
Age	44.7 (36;53)	49.1 (40-59)	42.6 (36–45)	0.04
Female gender	14 (37.8)	8 (40)	6 (35.3)	0.77
Delay between ¹⁸ F-FET PET and histopathological diagnosis*	1.1 (0.5;1.7)	0.8 (0.2-1.3)	1.4 (1.0-2.1)	0.49
Treatments				
Surgery	6 (16.2)	1 (5)	5 (29.4)	0.05
Radiochemotherapy	11 (29.7)	10 (50)	1 (5.9)	0.003
Chemotherapy	9 (24.3)	4 (20)	5 (29.4)	0.51
Surgery + radiochemotherapy	8 (21.6)	3 (15)	5 (29.4)	0.65
None	3 (8.1)	2 (10)	1 (5.9)	0.29

Values are median (25th-75th interquartile range) or n (%).

IDH, isocitrate dehydrogenase

https://doi.org/10.1371/journal.pone.0199379.t001

tumor. As shown in Fig 4 using boxplots, the automatic voxel clustering based on the 3 fixed centroids confirmed that a higher percentage of tumor voxel with centroid #1 and centroid #3 was positively (P = 0.016) and negatively (P = 0.01) correlated with the IDH1 mutant status respectively. No difference was found with centroid #2 (P = 0.13). As shown in Table 3, TBR $_{\rm max}$, TBR $_{\rm mean}$, TTP, and slope discriminated significantly between IDH1 wild-type and IDH1 mutant tumors (P range 0.01 to 0.04).

Association with survival

The median $(25^{th}-75^{th})$ interquartile range) duration of follow-up was 22.5 months (11.8-38.4 months). Relapse/progression occurred in 22 patients (59%) at a median of 13.1 months (7.6-37.6 months) and 13 patients (35%) died from tumor progression. As shown in Fig 5, Kaplan-Meier estimates revealed that patients with IDH1 mutant tumors had a significant longer PFS (P=0.001) and OS (P=0.004) than IDH1 wild-type. Also, using X-tile software, a single optimal threshold was defined and showed that patients with a higher percentage of tumor voxel with centroid #1 > 90% had a longer PFS (P=0.003) and OS (P=0.028) due to the higher number of IDH1 mutant tumors $(77\% \text{ vs. } 29\% \text{ in patients with tumor voxel percentage of centroid #1 <math>< 90\%$, P=0.005). This remained significant after stratification on IDH1 mutation status (P=0.029 for PFS and P=0.034 for OS). Compared to other conventional ^{18}F -FET PET parameters, only TTP and slope were associated with PFS and OS (P range 0.009 to 0.04, Fig 6).

Discussion

Using an automatic clustering of TAC, we aimed at investigating the association between dynamic ¹⁸F-FET PET findings of whole-tumor voxels, IDH1 mutation status and survival in patients with gliomas. This kind of approach already has been proposed for MRI or ¹⁸F-FDG PET [35], however to the best of our knowledge, this is the first time it has been used for ¹⁸F-FET PET. This method can be easily applied for clinical routine. A trained physician can perform all the necessary steps from spatial normalization to segmentation in less than 5 minutes. The automatic TAC clustering, once it is firstly trained (to get the main centroids), is a matter of seconds. This method, as doesn't involve physicians, is less subjective to bias compared to visual analysis, appears more reproducible and becomes integrated perfectly into the

^{*}expressed as months



Table 2. Histopathological and ¹⁸F-FET PET data.

	Histopathological data				¹⁸ F-FET PET data								
#	Туре	MIB-1	IDH1 mutation	WHO grade	Centroid #1** (%)	Centroid #2** (%)	Centroid #3** (%)	SUV _{max} (g/ml)	SUV _{mean} (g/ml)	TBR _{max}	TBR _{mean}	TTP (min)	Slope (SUV/ h)
1	Oligodendroglioma	5	+	II	98.2	0.1	1.7	3.6	2.1	4.1	2.4	45	1.23
2	Anaplastic astrocytoma	20	-	III	5.2	54.6	40.2	2.4	1.5	4.0	2.5	15	-0.72
3	Anaplastic astrocytoma	5	-	III	27.3	70.8	1.9	2.2	1.8	2.4	2.0	25	-0.43
4	Oligodendroglioma	15	+	II	7.5	57.4	35.1	3.4	2.1	3.8	2.3	15	-0.28
5_	Low-grade glioma	0	+	I	97.2	0	2.8	1.4	1.1	1.6	1.2	30	0.14
6	Anaplastic oligoastrocytoma	Unknown	+	III	95.3	4.7	0	4.0	2.2	3.1	1.7	45	0.05
7	Secondary glioblastoma*	15	+	IV	100	0	0	1.1	1.0	1.2	1.1	45	0.35
8	Anaplastic oligoastrocytoma	10	+	III	5.2	33.9	60.9	1.7	1.2	2.4	1.7	10	-0.32
9	Primary glioblastoma	30	-	IV	99.9	0	0.1	3.7	2.1	4.4	2.6	45	0.79
10	Anaplastic oligodendroglioma	60	-	III	54.3	45.7	0	2.3	1.6	3.3	2.3	35	-0.26
11	Oligoastrocytoma	15	+	II	71.7	28.3	0	2.2	1.7	2.8	2.1	40	0.11
12	Oligoastrocytoma	15	-	II	10.9	24.8	64.3	2.9	2.1	3.3	2.5	10	-0.83
13	1 0	40	-	IV	27.6	31.3	41.1	2.4	1.6	3.0	2.0	10	-0.61
14	Anaplastic oligoastrocytoma	30	-	III	89.9	9.7	0.4	2.4	1.9	2.0	1.6	45	-0.07
15	Anaplastic oligodendroglioma	60	-	III	15.5	33.5	51	2.5	1.8	3.2	2.1	10	-0.65
16	Oligoastrocytoma	10	-	II	11.8	28.8	59.4	3.3	2.0	4.1	2.5	10	-0.96
17	Oligodendroglioma	10	+	II	14.6	83	2.4	2.6	1.4	2.9	1.6	15	-1.01
18	Anaplastic astrocytoma	10	+	III	12.6	85.7	1.7	2.2	1.7	1.8	1.4	20	0.06
19	Anaplastic astrocytoma	40	-	III	81.9	10.2	7.9	4.0	2.3	6.7	3.8	40	0.55
20	Diffuse astrocytoma	5	-	II	21.1	66.4	12.5	3.3	2.4	3.7	2.6	20	-1.16
21	Ganglioglioma	2	-	II	1.8	28.9	69.3	2.6	1.5	4.3	2.5	10	-0.70
22	Anaplastic oligoastrocytoma	2	+	III	98.6	0.1	1.3	2.2	1.7	2.4	1.9	45	1.11
23	Low-grade glioma	3	-	I	6.5	76.7	16.8	2.6	1.9	2.9	2.1	15	-0.50
24	Anaplastic astrocytoma	10	-	III	14.5	47.6	37.9	2.4	1.6	3.4	2.3	15	-0.68
25	Anaplastic oligodendroglioma	20	+	III	42.2	28.8	29	3.5	2.3	3.9	2.5	20	-0.91
26	Oligodendroglioma	3	+	II	98.8	1.1	0.1	2.7	2.0	3.4	2.5	45	0.34
27	Gemistocytic astrocytoma	0	+	II	93.5	6.5	0	2.2	1.7	2.9	2.2	35	0.32
28	Oligoastrocytoma	1	+	II	100	0	0	1.6	1.4	2.3	2.0	45	0.56
29	Oligoastrocytoma	10	+	II	97.2	2.7	0.1	3.3	2.2	3.4	2.1	45	0.34
30	Primary glioblastoma	30	-	IV	9.3	50.3	40.4	5.4	2.9	5.3	2.8	10	-0.94
31	Oligoastrocytoma	10	-	II	93.5	3.3	3.2	4.5	3.3	4.9	3.8	40	0.43
32	Diffuse astrocytoma	3	-	II	0	0.1	99.9	1.4	1.2	1.9	1.4	5	-0.66
33	 	1	-	I	100	0	0	2.9	1.8	4.1	2.6	45	0.54
34	Oligodendroglioma	5	+	II	92.5	7.5	0	2.2	1.8	2.8	2.3	45	0.13

(Continued)



Table 2. (Continued)

	Histopathological data				¹⁸ F-FET PET data								
#	Туре	MIB-1	IDH1 mutation	WHO grade	Centroid #1** (%)	Centroid #2** (%)	Centroid #3** (%)	SUV _{max} (g/ml)	SUV _{mean} (g/ml)	TBR _{max}	TBR _{mean}	TTP (min)	Slope (SUV/ h)
35	Anaplastic oligoastrocytoma	8	+	III	30.8	57.1	12.1	1.8	1.4	2.6	2.0	25	-0.08
36	Primary glioblastoma	80	-	IV	73.5	26.5	0	1.9	1.4	2.7	2.0	45	-0.31
37	Anaplastic astrocytoma	40	-	III	50.6	22.5	26.9	2.1	1.8	2.2	1.9	20	0.04

IDH, isocitrate dehydrogenase; WHO, World Health Organization; SEGA, subependymal giant cell astrocytoma; SUV, standardized uptake value; TBR, tumor-to-brain ratio; TTP, time-to-peak;

https://doi.org/10.1371/journal.pone.0199379.t002

new area of large database. Also, as data were normalized, this kind of approach is more homogeneous between different centers and allows more feasible multicenter clinical trials.

Advantages of voxel-wise analysis of TAC include more precise characterization of tumor phenotypes and more precise assessment of survival. Indeed, when considering the whole tumor ROI for extracting the TAC, in 34 patients out of 37, the TAC's shape of the whole tumor was in accordance with the predominant TAC (the one with the highest proportion). The whole tumor TAC shape didn't reflect the majority of the voxels shape TAC in 3 patients. For example, in one patient with anaplastic astrocytoma IDH1 wild-type (patient #37), the extracted TAC was centroid #2 when considering a ROI on the whole tumor. When considering the proportion of each centroid, his prognosis was more defined. With a predominant centroid #1 of 50.6%, the patient was classified as high-risk (as it was less than the threshold of 90%). Follow-up confirmed his worse survival with a low PFS and OS (3.4 and 13.8 months respectively). This discrepancy between both analyses may be explained by the fact that when a

Anaplastic oligoastrocytoma (WHO grade III), IDH1 mutant

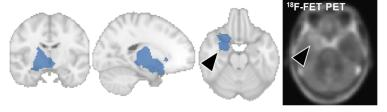

Anaplastic astrocytoma (WHO grade III), IDH1 wild-type

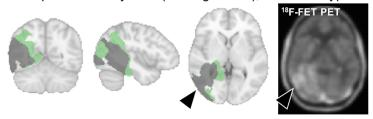

Fig 3. Example of 2 patients with anaplastic oligoastrocytoma IDH1 mutant (patient #22) and anaplastic astrocytoma IDH1 wild-type (patient #24) and their spatial repartition of centroid (blue: Tumor repartition of centroid #1, green: Tumor repartition of centroid #2, grey: Tumor repartition of centroid #3).

^{*}malignant transformation from oligodendroglioma;

^{**} tumor proportion of each centroid



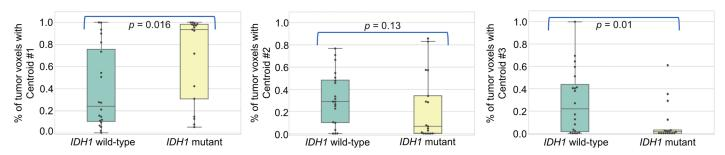

Fig 4. Association with IDH1 mutation status. Boxplots with percentage of tumor voxels with centroids #1, #2 and #3 (from left to right) according to the IDH1 mutation status.

full ROI is taken, data are summed and some local variations of voxel of lower intensity may be lost. Then, retained information are the ones of the most actives voxels.

Shapes of TAC are not yet fully understood and are hypothesized to reflect many aspects of tumor microenvironment and tumor phenotype. Using PET MRI scan, Zhang et al. [23] reported that a positive correlation (r = 0.53; P = 0.002) was found on 2D ROI between ¹⁸F-FET PET tumor-to-brain ratio and regional cerebral blood flow as measured using arterial spin labeling. Nevertheless, as shown with the Pearson product moment "r", even if there might be a positive correlation, it remained weak and didn't fully reflect the pathophysiological complexity of gliomas. Xiong et al. found that IDH mutant tumors had also a lower microvascular density [36]. These findings are in accordance with our study as a lower microvascular density could lead, all other things equal otherwise, to a lower perfusion and therefore to a lower uptake and slope of shape. Our IDH1 mutant tumors had a lower ¹⁸F-FET uptake and as they were composed of majority of centroid #1 (with the lowest initial slope) and less centroid #3 (high initial slope). The centroid #3 is classically described as a high wash-out curve which may reflect local tumor aggressiveness due to a higher perfusion and an increased metabolic turnover in tumor cells. Also, our results are in line with those observed by Thon et al. [20], as the ascending curves would correspond to our centroid #1 and had a better prognosis in term of PFS (85% 2-year survival for homogeneous increasing TAC against 51% for focal decreasing TAC and 28% for homogeneous decreasing TAC).

IDH1 mutant tumors had a lower 18 F-FET uptake in our cohort (Table 3). IDH1 and IDH2 belong to the NADP⁺- dependent IDH isoforms which are found in the cytosol for IDH1 and mitochondria for IDH2. IDH1 and IDH2 produce NADPH by catalyzing the oxidative decarboxylation of isocitrate to α -oxoglutarate (OG) outside of the Krebs cycle. NADPH plays a substantial role in cellular control of oxidative damage. Loss of enzyme activity due to the dominant negative effect of IDH mutants leads to a new enzymatic activity transforming α -cetoglutarate into 2-hydroxyglutarate (2-HG). This leads to an inhibition of the 2-OG

Table 3. Association with IDH1 mutation status.

	All patients	IDH1 wild-type tumors	IDH1 mutant tumors	P value
TBR _{max}	2.9 (2.4;3.6)	3.3 (2.7;4.1)	2.6 (2.2;3.3)	0.02
TBR _{mean}	2.1 (1.7;2.3)	2.2 (2;2.5)	1.9 (1.7;2.2)	0.02
TTP (min)	25 (15;45)	17.5 (10;40)	40 (20;45)	0.04
Slope (SUV/h)	-0.08 (-0.66;0.34)	-0.56 (-0.7;-0.05)	0.13 (-0.08;0.35)	0.01

Values are median (25th;75th interquartile range)

SUV, standard uptake value; TBR, tumor-to-brain ratio; TTP, time-to-peak



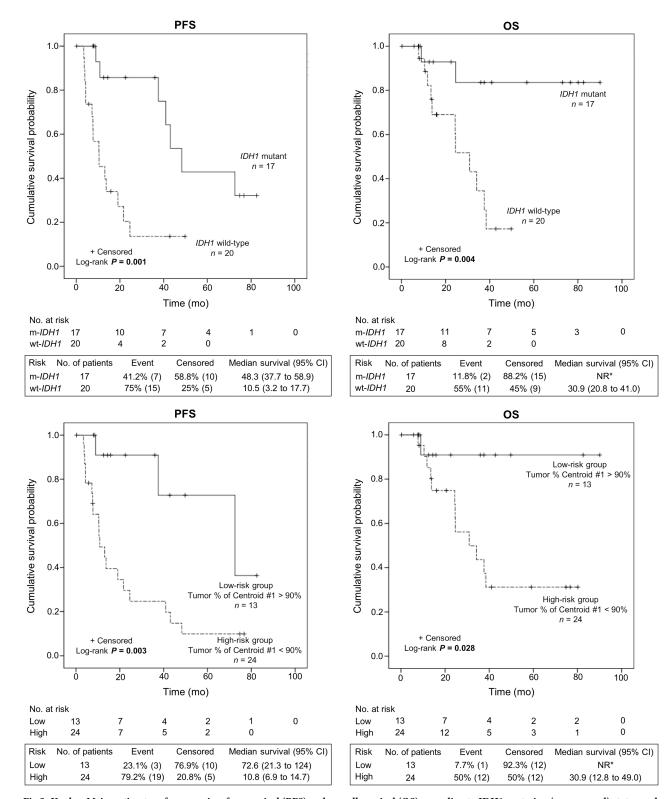

Fig 5. Kaplan-Meier estimates of progression-free survival (PFS) and overall survival (OS) according to IDH1 mutation (upper panel) status and tumor percentage of centroid #1 (lower panel). * NR = Not reached due to the lack of event.



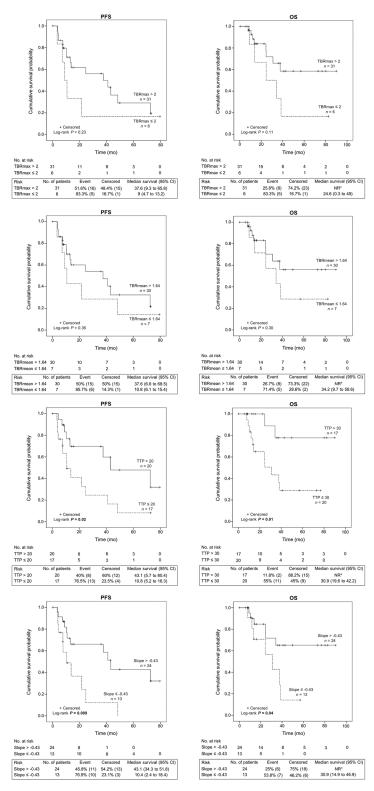

Fig 6. Kaplan-Meier estimates of progression-free survival (PFS) and overall survival (OS) according to other conventional 18 F-FET PET parameters (TBR $_{max}$, TBR $_{mean}$, TTP, and slope). * NR = Not reached due to the lack of event.



dependent enzymes and may act as an oncometabolite with alternative molecular pathways [37] that may influence amino acid tracer uptake in the tumor [15]. Controversial results have been described for the effect of IDH mutant on the hypoxia-inducible factor (HIF) pathway which is known to stimulate the expression of glucose transporter (GLUT) and LAT. Indeed, as ¹⁸F-FET is not metabolized nor stocked, its signal only depends on the expression of the LAT and the intra/extracellular concentration of ¹⁸F-FET. IDH1 appears to function as a tumor suppressor that, when mutationally inactivated, contributes to tumorigenesis in part through the induction of the HIF-1 pathway. Zhao et al. reported that overexpression of IDH mutant in U87M glioma cells increased HIF-1α target expression proteins [38]. Nevertheless, another study showed that R-2HG that would promote the activation of EGLN1-2 or 3, which would result in the degradation of HIF- 1α . Analysis of the gene expression from the TCGA data archives revealed that tumors expressing the IDH mutant had a reduced expression of HIF target genes compared to tumors containing IDH wild-type [39]. HIF is known to be related to the metabolism enzyme, particularly GLUT, but also LAT and even if its role remain unclear, it have been described in other cancers such as mesotheliomas or lung cancer [40]. Other amino acid tracers have been investigated. Recently, in 109 patients with gliomas, Lopci et al. showed that ¹¹C-MET PET parameters were significantly correlated with histological grade and IDH1 mutation status. In this cohort, even if it didn't reach the significance level (P = 0.05), SUV_{max} seemed to be inversely correlated with the presence of IDH1 mutation in this cohort [41]. Also, Verger et al. [42] found that IDH mutations were paradoxically correlated with a higher ¹⁸F-FDOPA uptake in diffuse gliomas. The apparent discrepancy between the uptake pattern of ¹⁸F-FET, ¹¹C-MET and ¹⁸F-FDOPA may be linked to the metabolomic profile of IDH mutant tumors [15].

The current study had several limitations. The main limitation was the retrospective nature of the data collection that may have introduced a selection bias. Secondly, as some ¹⁸F-FET PET were visually normal and confirmed with normal Z-score maps, it was impossible to delineate 15 patients out of the 52 patients initially included. This may also have included a selection bias. Thirdly, we may criticize the generation of the "normal FET population" using 41 patients with visually normal ¹⁸F-FET PET and untreated gliomas. Indeed, those patients had abnormal MRI but which didn't show any metabolic rendering. Nevertheless, using SPM, it was checked that each patient didn't statistically differ from the 40 other patients and we do not think that it shall impact greatly on the final ROI because of the voxel that may be missed would be the ones with the smallest intensity value. Fourthly, glioblastomas (5 patients) which are classically IDH wild-type (90% of glioblastomas) for primary subtype, are highly metabolic tumors with a high amino acid metabolism and are associated with a poorer prognosis. Nevertheless, removing them didn't change the significance level of our findings in an additional analysis. Two different PET/CT scanners were used in this study. It has been verified that the mean activity was not statistically different between both machines. After preprocessing, the resulting voxel were downsampled to the same size. All data were normalized from mean which shouldn't impact the shape and tumor proportion of TAC. As no normalization was performed on the unnormalized data to compare the mean tumor activity between IDH1 wild-type and IDH1 mutant, it has been checked (data not shown) that activity was not statistically different between both PET/CT scanners. Also, the proportion of IDH1 mutant tumors was split equally between both PET/CT machines.

Conclusion

In conclusion, based on dynamic ¹⁸F-FET PET acquisition, we developed a full automatic clustering approach of TAC which appears to be a valuable noninvasive diagnostic (for IDH1



mutant status) and prognostic marker in patients with gliomas. Further larger prospective studies are warranted to validate these findings.

Supporting information

S1 Appendix. Dynamic time warping (DTW). DTW aims to find a non-linear agreement between two-time series. Let's consider two time series Q and C with the same number of time points n where Q = q1, q2..., qn and C = c1, c2..., cn, it can build the M matrix of dimension $n \times n$ matrix whose i, j^{th} element is the Euclidean distance between qi and cj. Therefore, objective of DTW aims to find the path through M that minimizes the cumulative distance. The optimal path is found following recursive function: $\gamma(i,j) = d(qi,cj) + \min(\gamma(i-1,j-1), \gamma(i-1,j), \gamma(i,j-1))$. (DOCX)

Author Contributions

Conceptualization: Paul Blanc-Durand, Axel Van Der Gucht, Antoine Verger, Karl-Josef Langen, Jocelyne Bloch, Marie Nicod-Lalonde.

Data curation: Paul Blanc-Durand.

Formal analysis: Paul Blanc-Durand, Axel Van Der Gucht.

Funding acquisition: John O. Prior.

Investigation: Paul Blanc-Durand, Axel Van Der Gucht, John O. Prior.

Methodology: Paul Blanc-Durand, Axel Van Der Gucht.

Project administration: John O. Prior.

Resources: John O. Prior.

Software: Paul Blanc-Durand. **Supervision:** John O. Prior.

Validation: Paul Blanc-Durand, Axel Van Der Gucht, John O. Prior.

Visualization: Paul Blanc-Durand, Axel Van Der Gucht, John O. Prior.

Writing - original draft: Paul Blanc-Durand, Axel Van Der Gucht.

Writing – review & editing: Paul Blanc-Durand, Axel Van Der Gucht, Antoine Verger, Karl-Josef Langen, Vincent Dunet, Jocelyne Bloch, Jean-Philippe Brouland, Marie Nicod-Lalonde, Niklaus Schaefer, John O. Prior.

References

- Dolecek TA, Propp JM, Stroup NE, Kruchko C. CBTRUS Statistical Report: Primary Brain and Central Nervous System Tumors Diagnosed in the United States in 2005–2009. Neuro-Oncol. 2012; 14:v1–49. https://doi.org/10.1093/neuonc/nos218 PMID: 23095881
- Weller M, Pfister SM, Wick W, Hegi ME, Reifenberger G, Stupp R. Molecular neuro-oncology in clinical practice: a new horizon. Lancet Oncol. 2013; 14:e370–379. https://doi.org/10.1016/S1470-2045(13) 70168-2 PMID: 23896276
- Cohen A, Holmen S, Colman H. IDH1 and IDH2 Mutations in Gliomas. Curr Neurol Neurosci Rep. 2013; 13:345. https://doi.org/10.1007/s11910-013-0345-4 PMID: 23532369
- Ducray F, Idbaih A, Wang X-W, Cheneau C, Labussiere M, Sanson M. Predictive and prognostic factors for gliomas. Expert Rev Anticancer Ther. 2011; 11:781–789. https://doi.org/10.1586/era.10.202 PMID: 21554053



- Yan H, Parsons DW, Jin G, McLendon R, Rasheed BA, Yuan W, et al. IDH1 and IDH2 Mutations in Gliomas. N Engl J Med. 2009; 360:765–773. https://doi.org/10.1056/NEJMoa0808710 PMID: 19228619
- Wick W, Hartmann C, Engel C, Stoffels M, Felsberg J, Stockhammer F, et al. NOA-04 randomized phase III trial of sequential radiochemotherapy of anaplastic glioma with procarbazine, lomustine, and vincristine or temozolomide. J Clin Oncol. 2009; 27:5874–5880. https://doi.org/10.1200/JCO.2009.23. 6497 PMID: 19901110
- Louis DN, Perry A, Reifenberger G, von Deimling A, Figarella-Branger D, Cavenee WK, et al. The 2016 World Health Organization Classification of Tumors of the Central Nervous System: a summary. Acta Neuropathol. 2016; 131:803–820. https://doi.org/10.1007/s00401-016-1545-1 PMID: 27157931
- Langen K-J, Hamacher K, Weckesser M, Floeth F, Stoffels G, Bauer D, et al. O-(2-[18F]fluoroethyl)- L-tyrosine: uptake mechanisms and clinical applications. Nucl Med Biol. 2006; 33:287–294. https://doi.org/10.1016/j.nucmedbio.2006.01.002 PMID: 16631076
- Dunet V, Pomoni A, Hottinger A, Nicod-Lalonde M, Prior JO. Performance of 18F-FET versus 18F-FDG-PET for the diagnosis and grading of brain tumors: systematic review and meta-analysis. Neuro-Oncol. 2016; 18:426–434. https://doi.org/10.1093/neuonc/nov148 PMID: 26243791
- la Fougere C, Suchorska B, Bartenstein P, Kreth F-W, Tonn J-C. Molecular imaging of gliomas with PET: Opportunities and limitations. Neuro- Oncol. 2011; 13:806–819. https://doi.org/10.1093/neuonc/nor054 PMID: 21757446
- Lohmann P, Herzog H, Rota Kops E, Stoffels G, Judov N, Filss C, et al. Dual-time-point O-(2-[(18)F] fluoroethyl)-L-tyrosine PET for grading of cerebral gliomas. Eur Radiol. 2015; 25:3017–3024. https://doi.org/10.1007/s00330-015-3691-6 PMID: 25813014
- Janvier L, Olivier P, Blonski M, Morel O, Vignaud J-M, Karcher G, et al. Correlation of SUV-Derived Indices With Tumoral Aggressiveness of Gliomas in Static 18F-FDOPA PET: Use in Clinical Practice. Clin Nucl Med. 2015; 40:e429–435. https://doi.org/10.1097/RLU.0000000000000897 PMID: 26204212
- Albert NL, Weller M, Suchorska B, Galldiks N, Soffietti R, Kim MM, et al. Response Assessment in Neuro-Oncology working group and European Association for Neuro-Oncology recommendations for the clinical use of PET imaging in gliomas. Neuro-Oncol. 2016; 18:1199–1208. https://doi.org/10.1093/neuonc/now058 PMID: 27106405
- 14. Papin-Michault C, Bonnetaud C, Dufour M, Almairac F, Coutts M, Patouraux S, et al. Study of LAT1 Expression in Brain Metastases: Towards a Better Understanding of the Results of Positron Emission Tomography Using Amino Acid Tracers. PloS One. 2016; 11:e0157139. https://doi.org/10.1371/journal.pone.0157139 PMID: 27276226
- Verger A, Taieb D, Guedj E. Is the information provided by amino acid PET radiopharmaceuticals clinically equivalent in gliomas? Eur J Nucl Med Mol Imaging. 2017; 44:1408–1410. https://doi.org/10.1007/s00259-017-3710-8 PMID: 28451826
- Jansen NL, Schwartz C, Graute V, Eigenbrod S, Lutz J, Egensperger R, et al. Prediction of oligodendroglial histology and LOH 1p/19q using dynamic [18F]FET-PET imaging in intracranial WHO grade II and III gliomas. Neuro-Oncol. 2012; 14:1473–1480. https://doi.org/10.1093/neuonc/nos259 PMID: 23090986
- Ceccon G, Lohmann P, Stoffels G, Judov N, Filss CP, Rapp M, et al. Dynamic O-(2-18F-fluoroethyl)-L-tyrosine positron emission tomography differentiates brain metastasis recurrence from radiation injury after radiotherapy. Neuro-Oncol. 2017; 19:281–288. https://doi.org/10.1093/neuonc/now149 PMID: 27471107
- Pöpperl G, Kreth FW, Mehrkens JH, Herms J, Seelos K, Koch W, et al. FET PET for the evaluation of untreated gliomas: correlation of FET uptake and uptake kinetics with tumour grading. Eur J Nucl Med Mol Imaging. 2007; 34:1933–1942. https://doi.org/10.1007/s00259-007-0534-y PMID: 17763848
- Suchorska B, Jansen NL, Kraus T, Giese A, Bartenstein P, Tonn J. Correlation of dynamic 18FET-PET with IDH 1 mutation for prediction of outcome in anaplastic astrocytoma WHO° III independently from tumor vascularisation. J Clin Oncol. 2015; 33:2037–2037.
- 20. Thon N, Kunz M, Lemke L, Jansen NL, Eigenbrod S, Kreth S, et al. Dynamic ¹⁸FET PET in suspected WHO grade II gliomas defines distinct biological subgroups with different clinical courses: Dynamic PET in Suspected Low-Grade Gliomas. Int J Cancer. 2015; 136:2132–2145. https://doi.org/10.1002/ijc. 29259 PMID: 25311315
- Stockhammer F, Plotkin M, Amthauer H, van Landeghem FKH, Woiciechowsky C. Correlation of F-18fluoro-ethyl-tyrosin uptake with vascular and cell density in non-contrast-enhancing gliomas. J Neurooncol. 2008; 88:205–210. https://doi.org/10.1007/s11060-008-9551-3 PMID: 18317691
- Kunz M, Thon N, Eigenbrod S, Hartmann C, Egensperger R, Herms J, et al. Hot spots in dynamic 18FET-PET delineate malignant tumor parts within suspected WHO grade II gliomas. Neuro-Oncol. 2011; 13:307–316. https://doi.org/10.1093/neuonc/noq196 PMID: 21292686



- 23. Zhang K, Langen K-J, Neuner I, Stoffels G, Filss C, Galldiks N, et al. Relationship of regional cerebral blood flow and kinetic behaviour of O-(2-(18)F-fluoroethyl)-L-tyrosine uptake in cerebral gliomas. Nucl Med Commun. 2014; 35:245–251. https://doi.org/10.1097/MNM.0000000000000086 PMID: 24240195
- Vander Borght T, Asenbaum S, Bartenstein P, Halldin C, Kapucu O, Van Laere K, et al. EANM procedure guidelines for brain tumour imaging using labelled amino acid analogues. Eur J Nucl Med Mol Imaging. 2006; 33:1374–1380. https://doi.org/10.1007/s00259-006-0206-3 PMID: 16932934
- **25.** Rakthanmanon T, Campana B, Mueen A, Batista G, Westover B, Zhu Q, et al. Addressing Big Data Time Series: Mining Trillions of Time Series Subsequences Under Dynamic Time Warping. ACM Trans Knowl Discov Data. 2013; 7:10:1–10:31.
- Keogh E, Kasetty S. On the need for time series data mining benchmarks: a survey and empirical demonstration. Data Min Knowl Discov. 2003; 7:349–371.
- 27. Calcagni ML, Galli G, Giordano A, Taralli S, Anile C, Niesen A, et al. Dynamic O-(2-[18F]fluoroethyl)-L-tyrosine (F-18 FET) PET for glioma grading: assessment of individual probability of malignancy. Clin Nucl Med. 2011; 36:841–847. https://doi.org/10.1097/RLU.0b013e3182291b40 PMID: 21892031
- Galldiks N, Stoffels G, Filss C, Rapp M, Blau T, Tscherpel C, et al. The use of dynamic O-(2-18F- fluor-oethyl)-l-tyrosine PET in the diagnosis of patients with progressive and recurrent glioma. Neuro-Oncol. 2015; 17:1293–1300. https://doi.org/10.1093/neuonc/nov088 PMID: 26008606
- Verger A, Stoffels G, Bauer EK, Lohmann P, Blau T, Fink GR, et al. Static and dynamic 18F-FET PET for the characterization of gliomas defined by IDH and 1p/19q status. Eur J Nucl Med Mol Imaging. 2017. https://doi.org/10.1007/s00259-017-3846-6 PMID: 29043400
- **30.** Herzog H, Langen K-J, Weirich C, Rota Kops E, Kaffanke J, Tellmann L, et al. High resolution BrainPET combined with simultaneous MRI. Nukl Nucl Med. 2011; 50:74–82.
- Abraham A, Pedregosa F, Eickenberg M, Gervais P, Mueller A, Kossaifi J, et al. Machine learning for neuroimaging with scikit-learn. Front Neuroinformatics. 2014; 8:14.
- Louis DN, Ohgaki H, Wiestler OD, Cavenee WK, Burger PC, Jouvet A, et al. The 2007 WHO Classification of Tumours of the Central Nervous System. Acta Neuropathol. 2007; 114:97–109. https://doi.org/10.1007/s00401-007-0243-4 PMID: 17618441
- Wen PY, Macdonald DR, Reardon DA, Cloughesy TF, Sorensen AG, Galanis E, et al. Updated response assessment criteria for high-grade gliomas: response assessment in neuro- oncology working group. J Clin Oncol. 2010; 28:1963–1972. https://doi.org/10.1200/JCO.2009.26.3541 PMID: 20231676
- Camp RL, Dolled-Filhart M, Rimm DL. X-tile: a new bio-informatics tool for biomarker assessment and outcome-based cut-point optimization. Clin Cancer Res. 2004; 10:7252–7259. https://doi.org/10.1158/1078-0432.CCR-04-0713 PMID: 15534099
- Ikawa M, Okazawa H, Tsujikawa T, Matsunaga A, Yamamura O, Mori T, et al. Increased oxidative stress is related to disease severity in the ALS motor cortex: A PET study. Neurology. 2015; 84:2033– 2039. https://doi.org/10.1212/WNL.0000000000001588 PMID: 25904686
- **36.** Xiong J, Tan W-L, Pan J-W, Wang Y, Yin B, Zhang J, et al. Detecting isocitrate dehydrogenase gene mutations in oligodendroglial tumors using diffusion tensor imaging metrics and their correlations with proliferation and microvascular density: DTI Metrics in the Detection of IDH Mutations. J Magn Reson Imaging. 2016; 43:45–54. https://doi.org/10.1002/jmri.24958 PMID: 26016619
- Metellus P, Colin C, Taieb D, Guedj E, Nanni-Metellus I, de Paula AM, et al. IDH mutation status impact on in vivo hypoxia biomarkers expression: new insights from a clinical, nuclear imaging and immunohistochemical study in 33 glioma patients. J Neurooncol. 2011; 105:591–600. https://doi.org/10.1007/ s11060-011-0625-2 PMID: 21643985
- Zhao S, Lin Y, Xu W, Jiang W, Zha Z, Wang P, et al. Glioma-Derived Mutations in IDH1 Dominantly Inhibit IDH1 Catalytic Activity and Induce HIF-1. Science. 2009; 324:261–265. https://doi.org/10.1126/science.1170944 PMID: 19359588
- Koivunen P, Lee S, Duncan CG, Lopez G, Lu G, Ramkissoon S, et al. Transformation by the (R)-enantiomer of 2-hydroxyglutarate linked to EGLN activation. Nature. 2012; 483:484–488. https://doi.org/10.1038/nature10898 PMID: 22343896
- 40. Kaira K, Oriuchi N, Takahashi T, Nakagawa K, Ohde Y, Okumura T, et al. LAT1 expression is closely associated with hypoxic markers and mTOR in resected non-small cell lung cancer. Am J Transl Res. 2011; 3:468–478. PMID: 22046488
- Lopci E, Riva M, Olivari L, Raneri F, Soffietti R, Piccardo A, et al. Prognostic value of molecular and imaging biomarkers in patients with supratentorial glioma. Eur J Nucl Med Mol Imaging. 2017; 44:1155– 1164. https://doi.org/10.1007/s00259-017-3618-3 PMID: 28110346
- 42. Verger A, Metellus P, Sala Q, Colin C, Bialecki E, Taieb D, et al. IDH mutation is paradoxically associated with higher 18F-FDOPA PET uptake in diffuse grade II and grade III gliomas. Eur J Nucl Med Mol Imaging. 2017; 44:1306–1311. https://doi.org/10.1007/s00259-017-3668-6 PMID: 28293705