#### Check for updates

#### **OPEN ACCESS**

EDITED BY Yan Yu, Tongji University School of Medicine, China

REVIEWED BY Giovanna Pavone, University of Foggia, Italy Zhao Lang, Beijing Jishuitan Hospital, China

\*CORRESPONDENCE Jincai Yang jincaiy2008@163.com Peng Yin yinpeng3904@126.com

SPECIALTY SECTION

This article was submitted to Orthopedic Surgery, a section of the journal Frontiers in Surgery

RECEIVED 10 September 2022 ACCEPTED 03 October 2022 PUBLISHED 28 October 2022

#### CITATION

Pang D, Yang J, Hai Y, Fan Z, Gao H and Yin P (2022) Changes in paraspinal muscles and facet joints after percutaneous endoscopic transforaminal lumbar interbody fusion for the treatment of lumbar spinal stenosis: A 3-year follow-up.

Front. Surg. 9:1041105. doi: 10.3389/fsurg.2022.1041105

#### COPYRIGHT

© 2022 Pang, Yang, Hai, Fan, Gao and Yin. This is an open-access article distributed under the terms of the Creative Commons Attribution License (CC BY). The use, distribution or reproduction in other forums is permitted, provided the original author(s) and the copyright owner(s) are credited and that the original publication in this journal is cited, in accordance with accepted academic practice. No use, distribution or reproduction is permitted which does not comply with these terms.

Changes in paraspinal muscles and facet joints after percutaneous endoscopic transforaminal lumbar interbody fusion for the treatment of lumbar spinal stenosis: A 3-year follow-up

Daming Pang, Jincai Yang<sup>\*</sup>, Yong Hai, Zhexuan Fan, Haifeng Gao and Peng Yin<sup>\*</sup>

Department of Spine Surgery, Affiliated Beijing Chaoyang Hospital of Capital Medical University, Beijing, China

**Objectives:** This study investigates the changes in the paraspinal muscles of lumbar spinal stenosis patients after percutaneous endoscopic transforaminal lumbar interbody fusion (PE-TLIF).

**Methods:** Thirty-three patients from Beijing Chaoyang Hospital who had L4/5 segment lumbar spinal stenosis between January, 2017 and January, 2019were included in this study. Patient-reported outcomes including the visual analog scale scores for back pain and leg pain (VAS-BP and VAS-LP, respectively) and the Oswestry disability index (ODI) scores at pre-operation and 1-week, 3-month, 12-month, and (at least) 3-year follow-up (the final follow-up) were evaluated. Computed tomography (CT) was performed at the 12-month follow-up, 24-month follow-up, and the final follow-up after surgery. Multifidus (MF) muscle functional cross-sectional area (FCSA) and fat infiltration (FI) were evaluated using Pathria scores.

**Results:** All patients underwent at least a 3-year follow-up period. The VAS-BP, VAS-LP, and ODI were significantly lower at 1-week, 3-month, 12-month, and 3-year follow-up than at pre-operation (P < 0.05). At the 3-year follow-up, no differences were found in FCSA and FI for any patient's MF muscle at the lower third of the vertebral body (L3) above the operation level (P > 0.05), and there was no statistical difference in the central plane of the L3/4 and L5/S1 vertebral facet joints at pre-operation, 12-month, 24-month, and 3-month follow-up (P > 0.05).

**Conclusions:** PE-TLIF can provide satisfactory clinical outcomes for patients with lumbar spinal stenosis. Furthermore, the technique may also reduce the injury on the paravertebral muscles, especially the MF muscle, as well as on adjacent facet joints.

Abbreviation

PE-TLIF, percutaneous endoscopic transforaminal lumbar interbody fusion; VAS-LBP, visual analogue scale on lumbar pain; VAS-LP, visual analogue scale on leg pain; ODI, oswestry disability index; CT, computed tomography; MF, multifidus; FCSA, functional cross-sectional area; FI, fat infiltration; LSS, lumbar spinal stenosis; SAP, superior articular process; ROI, regions of interest; ASD, adjacent segment degeneration; USFJ, upper segment facet joints; LSFJ, lower segment facet joints.

#### KEYWORDS

transforaminal lumbar interbody fusion, endoscopy, paraspinal muscles atrophy, functional cross-sectional area, spondylolisthesis

# Background

Since the 1990s, traditional open surgery has been widely used to treat Lumbar spinal stenosis (LSS) (1), a condition that affects 47.2% of people worldwide (2). However, paraspinal muscle atrophy, especially the multifidus (MF), and degeneration of the facet joints are frequently observed as a complication of the procedure during follow-up, due traditional open surgery's lack of protection of the paraspinal muscles and facet joints (3). Paraspinal muscles such as the MF and facet joints play an important role in maintaining the stability of lumbar vertebrae (4), and injuries to these structures can lead to chronic back pain (4–8). Therefore, finding effective treatments for stenosis that reduce the chance of injuries to these structures is of paramount importance.

Clinical trials have shown that minimally invasive interbody fusions are effective at reducing muscle injuries (9). In 2002, Foley and Lefkowitz introduced minimally invasive fusion technology for the first time, and the technique exhibited clear advantages in reduced trauma, wound size, and hospitalization time (10). However, the MIS-TLIF technique uses screws in a similar way to conventional open surgery, and this method can too often lead to the injury of the medial branch of the dorsal ramus, increasing the possibility of MF atrophy. As a result, surgeons have begun to attempt percutaneous screw fixation in lumbar surgery.

By applying a minimally invasive approach and developing spinal endoscopic techniques, we have developed some novel techniques for performing percutaneous endoscopic transforaminal lumbar interbody fusion. Furthermore, we have developed a guided superior articular process (SAP) resection device that can excise the articular processes precisely and reduce iatrogenic injury (11, 12). Thus, the objective of this study is to evaluate the changes in paraspinal muscles and facet joint degeneration after PE-TLIF and a follow-up period of at least 3 years in order to assess the clinical value of PE-TLIF in the treatment of lumbar spinal stenosis.

## Materials and methods

### Patient population

This retrospective study was performed at Beijing Chaoyang Hospital and included 33 patients who were diagnosed with lumbar spinal stenosis according their symptoms, clinical signs, and medical images and subsequently underwent PE-TLIF between January, 2017 and January, 2019. Inclusion criteria were as follows: (1) degenerative instability on the L4/5 level and LSS; (2) receipt of PE-TLIF treatment; and (3) a follow-up period of at least 3 years. Exclusion criteria were: (1) receipt of previous spinal surgery and (2) suffering from infection, trauma, or spondylolisthesis. This study was approved by the Ethics Committee of Beijing Chaoyang Hospital.

### Surgical technique

The specific procedure is detailed in our previous research (12).

### Data collection

In order to examine the changes in paraspinal muscles and facet joints degeneration after PE-TLIF, we obtained MF functional cross-sectional area (FCSA) (13) and fat infiltration (FI) measurements from axial CT axial images at the lower third of the vertebral body (L3) above the operation level (L4/5) before surgery and 12 months, 24 months, and 3 years (or final follow-up if longer than 3 years) after surgery to avoid any artifacts produced by the screws themselves. In addition, to prevent interference from the nearby fat, bony structures, and other soft tissues, we measured the MF FCSA and FI using purpose-built software from GE Healthcare (United States) according to the manufacturer's selection method for muscle regions of interest (ROI) (Figure 1) (14). The FI rate was graded according to the degree to which MF muscle was replaced by adipose tissue: "0" for estimates of normal or no obvious FI within the muscle, "1" for <10% FI, "2" for 10%-50% FI, and "3" for >50% FI. We obtained the total segmental value for FI by summing the left and right values.

The central planes of the L3/4 and L5/S1 vertebral facet joints were qualitatively evaluated using the Pathria grading system in axial scanning CT imaging (15), and once again we obtained the total segmental scores for each level by summing the left and right Pathria scores for that level. Clinical effects, including the visual analog scale scores (VAS) for back pain and leg pain (VAS-LBP and VAS-LP, respectively) and the Oswestry disability index (ODI), were evaluated at

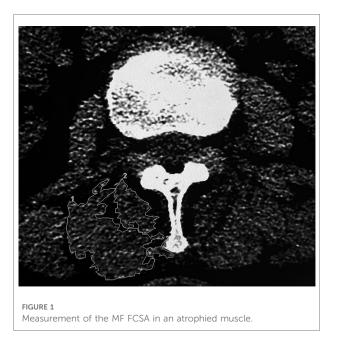

pre-operation, and at the 1-week, 3-month, 12-month and final follow-ups.

### Statistical analyses

All data were analyzed using SPSS 21.0 software. We used the Friedman rank-sum test for nominal data and repeated measures analysis of variance for continuous data in order to test MF functional cross-sectional area. For each test, we considered a P < 0.05 to indicate a statistically significant result.

## Results

### Patient demographics

A total of 33 patients were included in this study. There were 13 male and 20 female patients, and the mean age of patients was  $61.0 \pm 8.9$  years (range, 45–82 years). All patients received a follow-up period of at least 3 years, and the average follow-up period was  $41.7 \pm 3.5$  months. The mean body mass index (BMI) was  $23.5 \pm 3.9$  kg/m<sup>2</sup>, and the average operation time was  $208.7 \pm 28.5$  min. Mean blood loss from the operation was  $138.2 \pm 83.5$  ml, and the average postoperative rest time for each patient was  $17.9 \pm 2.2$  days (see Table 1 and Figure 2).

### Postoperative outcomes

The ODI score decreased from 62% (56,65) at pre-operation to 24% (20,30) at 3-month follow-up, 12% (9.5,16.5) at

TABLE 1 Characteristics of patients.

Characteristics	n
Gender	
Male	13
Female	20
Age (years)	$59.0\pm8.9$
BMI (kg/m <sup>2</sup> )	$23.5\pm3.9$
Average incision length (cm)	$8.7\pm2.5$
Operation time (min)	$208.7\pm28.5$
Intraoperative blood loss (ml)	$138.2\pm83.5$
Postoperative rest time (days)	$17.9 \pm 2.2$
Follow-up period (months)	$41.7\pm3.5$

12-month follow-up, and 8% (4,15.5) at final follow-up. The VAS-LBP decreased from 7 (7,8) at pre-operation to 3 (2,3) at 1-week follow-up, 1 (1,2) at 3-month follow-up, 1 (0,2) at 12-month follow-up, and 1 (0,1) at final follow-up. Similarly, the VAS-LP decreased from 6 (5,7) at pre-operation to 2 (1,3) at 1-week follow-up, 1 (1,2) at 3-month follow-up, 1 (0,2) at 12-month follow-up, and 0 (0,1) at final follow-up (**Table 2**). Compared to the preoperative FCSA of the MF, the postoperative FCSA of the MF for any follow-up stage was not statistically different (P > 0.05). Furthermore, the median preoperative MF muscle FI was 3, the median 12-month postoperative MF muscle FI was 3, and the median final follow-up MF muscle FI was 3. None of these differences were statistically different from 0 (P > 0.05) (**Table 3**).

The postoperative upper segment facet joint scores at 12 months and 24 months were also not statistically different compared to pre-operation (P > 0.05), and compared to the preoperative lower segment facet joint score, the postoperative lower segment facet joint scores at 12 months and 24 months were not statistically different either (P > 0.05) (Table 4). Finally, intervertebral fusion was completed in all patients after 12 months, according to the Bridwell criteria (16), Grade I in 13 cases, Grade II in 16 cases, and Grade III in 4cases.

## Discussion

The focus of our study was on the effects of PE-TLIF for single segment LSS on the MF and facet joints. During the follow-up period for this procedure, we found that use of the PE-TLIF technique provided adequate protection for the MF and adjacent facet joints. Additionally, the PE-TLIF surgery significantly improved the ODI and VAS for all patients, indicating that the clinical symptoms of the patients had been effectively relieved.

The MF is the most important stabilizing muscle of the spine and is located in the deepest part of the spinal column.

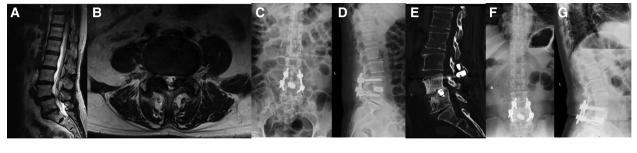

#### FIGURE 2

A 69-year-old female. Preoperative VAS-LBP: 6; Preoperative VAS-LP: 8; Preoperative ODI: 70%. (A, B) A L4/5 spinal stenosis identified in the preoperative MRI. (C, D) A good implantation position shown by x-rays taken a week after the operation. (E) At 12 months after the surgery, a CT scan image revealed a standard lumbar fusion. (F, G) The final x-ray images indicated that the implantation occurred in a good position.

USFI

LSFI

0 m m / / / /

TABLE 2 Comparison of indicators related to efficacy evaluation before and after PE-TLIF.

----

Р	reoperative		Post-	Post-	Fi	nal follow-ı	ıp
joints.	Preoperative	and	postoperative	scores	or the	segment rac	et

24 m

5 (4.5)\*

5 (4,6)\*

5 (4,6)\*

5 (4,7)\*

12 m

5 (4,6)\*

5 (4,5)\*

<i>n</i> = 33	VAS-LBP	VAS-LP	ODI (%)
Pre-operation	7 (7,8)	6 (5,7)	62 (56,65)
Post-1 w	3 (2,3)*	2 (1,3)*	-
Post-3 m	1 (1,2)*	1 (1,2)*	24 (20,30)*
Post-12 m	1 (0,2)*	1 (0,1)*	12 (9.5,16.5)*
Final follow-up	1 (0,1)*	0 (0,1)*	8 (4,15.5)*

Note. \*Compared to pre-operation, P<0.05.

TABLE 3 Preoperative and postoperative paraspinal muscle parameters.

	Preoperative	Post- 12 m	Post- 24 m	Final follow-up
FCSA of the MF	(568.09 ± 49.82)	(557.12 ± 51.31)*	(558.55 ± 53.37)*	(537.51 ± 55.11)*
FI of the MF	2 (2,3)	3 (2,3)*	3 (2,3)*	3 (3,3)*

Note. \*Compared to pre-operation, P > 0.05.

During spinal movement, two-thirds of stabilizing stiffness is provided by the MF. In lumbar surgery, it is necessary to protect paraspinal muscles.

The traditional posterior surgery has great trauma, which causes direct damage to the paraspinal muscles in the process of muscle stripping. In addition, Tsutsumimoto et al. (17) believe that the continuous stretch of the paraspinal muscle caused by the retractor increases the pressure of the paraspinal muscle and affects the blood perfusion of the capillaries of the paraspinal muscle in traditional open surgery. This ischemic change of paraspinal muscles will eventually lead to functional changes of paraspinal muscles and muscle atrophy. The PE-TLIF technology we have developed has the advantages of smaller incision size and reduced paravertebral muscle dissection, which reduces the direct injury to the paraspinal

Note. \*Compared to pre-operation, P > 0.05.

5 (4.6)

5 (4,6)

muscle and the influence on the blood circulation of the paraspinal muscle. Moreover, through the analysis of the morphological changes of the multifidus in MRI after the injury of the the medial branch of the dorsal ramus after operation, it is considered that the muscle atrophy after lumbar surgery is related to the iatrogenic injury of the medial branch of the dorsal ramus (18-21). According to anatomy, it was found that the MF was innervated only by the medial branch. Traditional posterior open surgery increases the probability of injury of this nerve and the possibility of denervated atrophy of MF. In order to reduce the risk of the nerve injury, different from the traditional posterior lumbar interbody fusion and minimally invasive fusion technique, we chose to use the percutaneous method. According to Regev et al. (22), percutaneous screw placement can reduce the incidence of indirect injury to the medial branch nerve from 84% to 20%.

In order to evaluate the changes of MF after PE-TLIF, we compared the FCSA and FI rate of MF at pre-operation, 12-month follow-up, 24-month follow-up, and at final follow-up. Some studies have shown that the decrease of muscle volume and the increase of fat deposition are the main characteristics of paraspinal muscle degeneration (23, 24). Kang et al. confirmed by MRI that the decrease of paraspinal muscle degeneration can be reflected by the decrease of paraspinal muscle FCSA and FI (25). In our study, we used FCSA and FI to assess the degree of MF atrophy by CT axial images. FCSA assessed by CT has high intraclass correlation with MRI according to Hu et al. (26). Due to interference from the metal artifacts, however, the MF had to

be measured in selected axial images (27). The results showed that the FI rate of the MF muscles did not change significantly at 12 months, 24 months, or the final follow-up after surgery. Some studies have reported that the function of the MF can be affected after operation (28, 29), but in this study we found no difference in the FCSA of the MF at 12 months, 24 months, or the final follow-up after PE-TLIF.

In order to help us perform this novel procedure, we have invented a cannula with a hook-shaped front. This tool can effectively remove part of the articular process and protect local tissue. By reducing intraoperative trauma, the impact on adjacent segments can be reduced. The adjacent segmental facet joint scores of the 33 patients in this study were not statistically different from their preoperative scores. In our study, all the patients achieved satisfactory clinical results, and their postoperative lumbar pain was significantly reduced. No obvious degeneration of adjacent facet joint was found at least 3 years after operation, but for long-term results, it is necessary to analyze the effects of degeneration and operation on adjacent segments, so as to evaluate the results of PE-TLIF. However, this study has several limitations. First, the study was retrospective and single-center in design, and it was neither randomized nor controlled. Second, the sample size was small. Finally, we couldn't estimate the effects of our procedure on the muscles at the fusion level due to the interference from the metal artifacts.

## Conclusion

Our novel PE-TLIF can provide satisfactory clinical outcomes for patients with lumbar spinal stenosis. By the avoiding direct injury to the paraspinal muscle and the traction of the paraspinal muscle, and reducing the injury probability of the medial dorsal branch, Our PE-TLIF can adequately protect the MF and reduce the degeneration of the adjacent facet joints.

## Data availability statement

The original contributions presented in the study are included in the article/Supplementary Material, further inquiries can be directed to the corresponding author/s.

# References

1. Farrokhi MR, Yadollahikhales G, Gholami M, Mousavi SR, Mesbahi AR, Asadi-Pooya AA. Clinical outcomes of posterolateral fusion vs. Posterior lumbar interbody fusion in patients with lumbar spinal stenosis and degenerative instability. *Pain Phy.* (2018) 21:383–406. doi: 10.36076/ppj.2018.4.383.

2. Cole AA. Fusion for lumbar spinal stenosis? *BMJ*. (2016) 353:i3145. doi: 10. 1136/bmj.i3145.

## **Ethics statement**

The studies involving human participants were reviewed and approved by the Ethics Committee of Beijing Chaoyang Hospital. The patients/participants provided their written informed consent to participate in this study. Written informed consent was obtained from the individual(s) for the publication of any potentially identifiable images or data included in this article.

# Author contributions

PY, JY, YH, and DP contributed to the design and operation of the study. HG and ZF were in charge of data collection. DP and HG collected follow-up information specifically. DP contributed to the graphics and statistical analysis. All authors contributed to the article and approved the submitted version.

# Acknowledgments

The authors thank AiMi Academic Services (www.aimieditor. com) for English language editing and review services.

# Conflict of interest

The authors declare that the research was conducted in the absence of any commercial or financial relationships that could be construed as a potential conflict of interest.

# Publisher's note

All claims expressed in this article are solely those of the authors and do not necessarily represent those of their affiliated organizations, or those of the publisher, the editors and the reviewers. Any product that may be evaluated in this article, or claim that may be made by its manufacturer, is not guaranteed or endorsed by the publisher.

<sup>3.</sup> Fan SW, Hu ZJ, Fang XQ, Zhao FD, Huang Y, Yu HJ. Comparison of paraspinal muscle injury in one-level lumbar posterior inter-body fusion: modified minimally invasive and traditional open approaches. *Orthop Surg.* (2010) 2:194–200. doi: 10.1111/j.1757-7861.2010.00086.x.

<sup>4.</sup> Freeman MD, Woodham MA, Woodham AW. The role of the lumbar multifidus in chronic low back pain: a review. *PM R.* (2010) 2:142–6, 1-167. doi: 10.1016/j.pmrj.2009.11.006.

5. Lee JC, Cha JG, Kim Y, Kim YI, Shin BJ. Quantitative analysis of back muscle degeneration in the patients with the degenerative lumbar flat back using a digital image analysis: comparison with the normal controls. *Spine (Phila Pa 1976)*. (2008) 33:318–25. doi: 10.1097/BRS.0b013e318162458f.

6. Shafaq N, Suzuki A, Matsumura A, Terai H, Toyoda H, Yasuda H, et al. Asymmetric degeneration of paravertebral muscles in patients with degenerative lumbar scoliosis. *Spine (Phila Pa 1976).* (2012) 37:1398–406. doi: 10.1097/BRS. 0b013e31824c767e.

7. Sihvonen T, Herno A, Paljärvi L, Airaksinen O, Partanen J, Tapaninaho A. Local denervation atrophy of paraspinal muscles in postoperative failed back syndrome. *Spine (Phila Pa 1976)*. (1993) 18:575–81. doi: 10.1097/00007632-199304000-00009.

8. Cho SM, Kim SH, Ha SK, Kim SD, Lim DJ, Cha J, et al. Paraspinal muscle changes after single-level posterior lumbar fusion: volumetric analyses and literature review. *BMC Musculoskelet Disord*. (2020) 21:73. doi: 10.1186/s12891-020-3104-0.

9. Schwender JD, Holly LT, Rouben DP, Foley KT. Minimally invasive transforaminal lumbar interbody fusion (TLIF): technical feasibility and initial results. *J Spinal Disord Tech.* (2005) 18(Suppl):S1-6. doi: 10.1097/01.bsd. 0000132291.50455.d0.

10. Foley KT, Lefkowitz MA. Advances in minimally invasive spine surgery. *Clin Neurosurg.* (2002) 49:499–517.

11. Yang J, Liu C, Hai Y, Yin P, Zhou L, Zhang Y, et al. Percutaneous endoscopic transforaminal lumbar interbody fusion for the treatment of lumbar spinal stenosis: preliminary report of seven cases with 12-month follow-up. *Biomed Res Int.* (2019) 2019:3091459. doi: 10.1155/2019/3091459.

12. Yin P, Gao H, Zhou L, Pang D, Hai Y, Yang J. Enhanced recovery after an innovative percutaneous endoscopic transforaminal lumbar interbody fusion for the treatment of lumbar spinal stenosis: a prospective observational study. *Pain Res Manag.* (2021) 2021:7921662. doi: 10.1155/2021/7921662.

13. Yoo JS, Min SH, Yoon SH, Hwang CH. Paraspinal muscle changes of unilateral multilevel minimally invasive transforaminal interbody fusion. *J Orthop Surg Res.* (2014) 9:130. doi: 10.1186/s13018-014-0130-3.

14. Crawford RJ, Cornwall J, Abbott R, Elliott JM. Manually defining regions of interest when quantifying paravertebral muscles fatty infiltration from axial magnetic resonance imaging: a proposed method for the lumbar spine with anatomical cross-reference. *BMC Musculoskelet Disord*. (2017) 18:25. doi: 10. 1186/s12891-016-1378-z.

15. Pathria M, Sartoris DJ, Resnick D. Osteoarthritis of the facet joints: accuracy of oblique radiographic assessment. *Radiol.* (1987) 164:227–30. doi: 10.1148/ radiology.164.1.3588910.

16. Bridwell KH, Lenke LG, McEnery KW, Baldus C, Blanke K. Anterior fresh frozen structural allografts in the thoracic and lumbar spine. Do they work if combined with posterior fusion and instrumentation in adult patients with kyphosis or anterior column defects? *Spine (Phila Pa 1976).* (1995) 20:1410–8. doi: 10.1097/00007632-199506020-00014.

17. Tsutsumimoto T, Shimogata M, Ohta H, Misawa H. Mini-open versus conventional open posterior lumbar interbody fusion for the treatment of lumbar degenerative spondylolisthesis: comparison of paraspinal muscle damage

and slip reduction. Spine (Phila Pa 1976). (2009) 34:1923-8. doi: 10.1097/BRS. 0b013e3181a9d28e.

18. Hultman G, Nordin M, Saraste H, Ohlsèn H. Body composition, endurance, strength, cross-sectional area, and density of MM erector spinae in men with and without low back pain. *J Spinal Disord*. (1993) 6:114–23. doi: 10.1097/00002517-199304000-00004.

19. Barker KL, Shamley DR, Jackson D. Changes in the cross-sectional area of multifidus and psoas in patients with unilateral back pain: the relationship to pain and disability. *Spine (Phila Pa 1976).* (2004) 29:E515–9. doi: 10.1097/01.brs. 0000144405.11661.eb.

20. Hansen L, de Zee M, Rasmussen J, Andersen TB, Wong C, Simonsen EB. Anatomy and biomechanics of the back muscles in the lumbar spine with reference to biomechanical modeling. *Spine (Phila Pa 1976)*. (2006) 31:1888–99. doi: 10.1097/01.brs.0000229232.66090.58.

21. Tsutsumimoto T, Shimogata M, Ohta H, Misawa H. Mini-open versus conventional open posterior lumbar interbody fusion for the treatment of lumbar degenerative spondylolisthesis: comparison of paraspinal muscle damage and slip reduction. *Spine (Phila Pa 1976)*. (2009) 34:1923–8. doi: 10.1097/BRS. 0b013e3181a9d28e.

22. Regev GJ, Lee YP, Taylor WR, Garfin SR, Kim CW. Nerve injury to the posterior rami medial branch during the insertion of pedicle screws: comparison of mini-open versus percutaneous pedicle screw insertion techniques. *Spine* (*Phila Pa 1976*). (2009) 34:1239–42. doi: 10.1097/BRS.0b013e31819e2c5c.

23. Fan SW, Hu ZJ, Fang XQ, Zhao FD, Huang Y, Yu HJ. Comparison of paraspinal muscle injury in one-level lumbar posterior inter-body fusion: modified minimally invasive and traditional open approaches. *Orthop Surg.* (2010) 2:194–200. doi: 10.1111/j.1757-7861.2010.00086.x.

24. Kameyama K, Ohba T, Endo T, Katsu M, Koji F, Kensuke K, et al. Radiological assessment of postoperative paraspinal muscle changes after lumbar interbody fusion with or without minimally invasive techniques. *Global Spine J.* (2021):302288682. doi: 10.1177/2192568221994794.

25. Kang CH, Shin MJ, Kim SM, Lee SH, Lee CS. MRI Of paraspinal muscles in lumbar degenerative kyphosis patients and control patients with chronic low back pain. *Clin Radiol.* (2007) 62:479–86. doi: 10.1016/j.crad.2006.12.002.

26. Hu ZJ, He J, Zhao FD, Fang XQ, Zhou LN, Fan SW. An assessment of the intra- and inter-reliability of the lumbar paraspinal muscle parameters using CT scan and magnetic resonance imaging. *Spine (Phila Pa 1976)*. (2011) 36: E868–74. doi: 10.1097/BRS.0b013e3181ef6b51.

27. He W, He D, Sun Y, Xing Y, Liu M, Wen J, et al. Quantitative analysis of paraspinal muscle atrophy after oblique lateral interbody fusion alone vs. Combined with percutaneous pedicle screw fixation in patients with spondylolisthesis. *BMC Musculoskelet Disord*. (2020) 21:30. doi: 10.1186/s12891-020-3051-9.

28. Fan SW, Hu ZJ, Fang XQ, Zhao FD, Huang Y, Yu HJ. Comparison of paraspinal muscle injury in one-level lumbar posterior inter-body fusion: modified minimally invasive and traditional open approaches. *Orthop Surg.* (2010) 2:194–200. doi: 10.1111/j.1757-7861.2010.00086.x.

29. Zhu HF, Wang GL, Zhou ZJ, Fan SW. Prospective study of long-term effect between multifidus muscle bundle and conventional open approach in one-level posterior lumbar interbody fusion. *Orthop Surg.* (2018) 10:296–305. doi: 10. 1111/os.12402.