# Asymptomatic Tubular Duplication of the Transverse Colon in an Adult

Young Wan Kim, Junuk Kim, Kang Young Lee, Nam Kyu Kim, and Chang Hwan Cho

Department of Surgery, Yonsei University College of Medicine, Seoul, Korea.

Colonic duplication is a rare congenital anomaly of the alimentary tract. In most cases, symptomatic duplications of the colon are recognized and treated by childhood. It is uncommon for these lesions to be detected in the adulthood since they present with vague symptoms if at all. We experienced a case of asymptomatic tubular duplication of the transverse colon in a 40-year-old female. Barium enema revealed a tubular duplication of the transverse colon. The duplicated segment arose from the mid ascending colon and incorporated just proximal to the splenic flexure, running parallel to the transverse colon and communicating with it at both ends. Colonoscopy demonstrated a normal colonic mucosa in the duplicated segment. The diameter of its lumen gradually narrowed proximally and the colonoscope could not be passed through the proximal opening of the segment. The patient did not need any treatment. Duplications of the alimentary tract can be found at any age. The possibility of congenital lesions in the adult population should not be overlooked.

**Key Words:** Transverse colon, duplication, tubular, communicating, adult

## INTRODUCTION

Duplications of the alimentary tract are rare congenital anomalies. Although the duplication can occur along any part of the alimentary tract, the hindgut is rarely affected. In a review of 8 series, where 495 alimentary tract duplications in 455 patients were studied, Stringer et al. found that only 7% of the duplications involved the colon. The transverse colon is a relatively uncom-

Received June 26, 2004 Accepted August 2, 2004

Reprint address: requests to Dr. Chang Hwan Cho, Department of Surgery, Yonsei University College of Medicine, 134, Shinchondong, Seodaemun-Ku, Seoul 120-752, Korea. Tel: 82-2-361-5543, Fax: 82-2-313-8289, E-mail: chcho@yumc.yonsei.ac.kr

mon site of duplication in the hindgut.3

Most duplications of the alimentary tract are symptomatic and are thus detected and treated in infancy or childhood. However, some lesions are unrecognized until adulthood because the signs and symptoms caused by the duplications are vague, making correct interpretation of the clinical findings difficult.

Upon review of the Korean literature, one case of tubular duplication of the transverse colon was reported in a 9-year-old female. To our knowledge, this paper is the first report of a tubular duplication of the transverse colon in an adult in Korea.

### CASE REPORT

A 40-year-old woman was referred to the Colorectal Section, Department of Surgery, Yonsei University College of Medicine, Seoul, Korea on February 23rd 2004 because of findings on an abdominal CT scan was taken for routine health check-up at a local community hospital, which showed a 8 × 3 cm sized cystic mass in the right lower quadrant. She did not complain of any gastrointestinal symptoms including pain, nausea, vomiting, or bowel habit change, and denied any history of melena or hematochezia. On physical examination, there was no palpable mass or tender area in the abdomen. Laboratory study findings were within normal limits. Barium enema revealed tubular duplication of the transverse colon (Fig. 1A). The duplicated segment originated from the lateral border of the mid ascending colon about 7 cm distal from the ileocecal valve and ended inferior aspects of the transverse colon

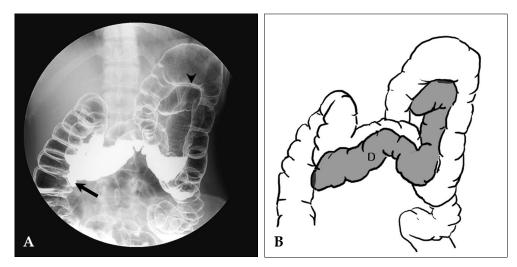

Fig. 1. A. Barium enema showing the transverse colon and the duplicated segment. The duplicated segment is a tubular structure similar to the transverse colon in appearance and diameter. The lumen communicates with the transverse colon at both ends. B. Diagram illustrating the tubular duplication of the transverse colon. The duplicated segment (D) begins at the mid ascending colon and passes across the abdomen into the splenic flexure.

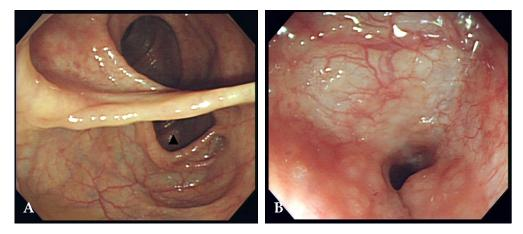

Fig. 2. A. Colonoscopic findings. Colonoscopy showing two lumens at the splenic flexure. The distal part of the duplicated segment (▲) communicates with the proper lumen and shows grossly normal colonic mucosa. B. Colonoscopic findings. The proximal opening to the duplicated segment on the mid ascending colon is shown. The colonoscope could not be passed through this opening.

just proximal to the splenic flexure, running parallel to the transverse colon and communicating at both ends (Fig. 1B). Colonoscopy demonstrated a normal colonic mucosa in the duplicated segment (Fig. 2A). The lumen of the duplicated segment was similar in diameter to the transverse colon at the distal opening, but gradually narrowed proximally. The colonoscope could not be passed through the proximal opening of the segment (Fig 2B). The patient did not require any treatment and has been doing well without complaints during a

follow-up period of 4 months.

# **DISCUSSION**

Duplications of the alimentary tract are spherical or tubular structures, which possess a well-enveloped smooth muscular layer lined with the mucosa,<sup>5</sup> which may be blind or communicating with the proper lumen. The shapes of duplications are more commonly spherical rather than tubular.

Tubular duplications usually communicate with the adjacent bowel and the symptoms may vary according to the presence of their proximal and distal communications.<sup>6</sup> In this patient, the duplicated segment was communicating with the normal transverse colon at both ends. It is likely that the stool and mucus had been freely passing into the duplicated segment since there were no symptoms.

The pathogenesis of these lesions has not yet been well characterized. One of the most widely accepted theories is that an abnormality of the embryonic gut results in the formation of a diverticulum, a cyst, or twinning of a bowel segment. Environmental factors such as trauma or hypoxia during early fetal development have also been suggested to play a role. §

Symptomatic or complicated duplications, including bowel obstruction, perforation, and malignancy are indications for surgical resection, but the lesion is not appeared to contribute to the symptoms, surgical correction is unnecessary for asymptomatic lesions.<sup>9</sup>

The patient described in our report presented with the above clinical characteristics reported in the literature. The patient presented with no symptoms and a mesenteric cyst was initially suspected from abdominal CT scan. Barium enema and colonoscopy made the definitive diagnosis by demonstrating a tubular duplication of the transverse colon and the patient did not require any treatment after the diagnosis.

Although duplications of the alimentary tract

are rare, the possibility of congenital lesions of the alimentary tract should not be overlooked even in adults presenting with vague or no gastrointestinal symptoms.

#### **REFERENCES**

- Tamoney HJ Jr, Testa RE. Carcinoma arising in a duplicated colon. Case report. Cancer 1967;20:478-81.
- 2. Stringer MD, Spitz L, Abel R, Kiely E, Drake DP, Agrawal M, et al. Management of alimentary tract duplication in children. Br J Surg 1995;82:74-8.
- 3. Dutheil-Doco A, Ducou Le Pointe H, Larroquet M, Ben Lagha N, Montagne J. A case of perforated cystic duplication of the transverse colon. Pediatr Radiol 1998; 28:20-2.
- 4. Kang YW, Park WK, Lee JK, Kim YK. Duplication of the transverse colon: A case report. J Korean Soc Coloproctol 2002;18:59-63.
- 5. Larizadeh R, Powell DE. Neoplastic change in a duplicated colon. Br J Surg 1965;52:666-8.
- 6. Posthuma N, van Schaik C, Meuwissen SG, Cuesta MA. Tubular colonic duplication combined with unilateral renal hypoplasia. Am J Gastroenterol 1991;86:1833-5.
- 7. Hickey WF, Corson JM. Squamous cell carcinoma arising in a duplication of a colon: Case report and literature review of squamous cell carcinoma of the colon and of malignancy complicating colonic duplication. Cancer 1981;47:602-9.
- Bishop HC, Koop CE. Surgical management of duplications of the alimentary tract. Am J Surg 1964;107: 434-42.
- 9. Holcomb GW III, Gheissari A, O'Neill JA Jr, Shorter NA, Bishop HC. Surgical management of alimentary tract duplications. Ann Surg 1989;209:167-74.