REVIEW

427

Genetic Testing in CYLD Cutaneous Syndrome: An Update

Nikoletta Nagy^{1,2} Anna Dubois³ Marta Szell^{1,2} Neil Rajan (1)^{3,4}

¹Department of Medical Genetics, University of Szeged, Szeged, Hungary; ²Dermatological Research Group of the Eotvos Lorand Research Network, University of Szeged, Szeged, Hungary; ³Department of Dermatology, Royal Victoria Infirmary, Newcastle upon Tyne, NEI 4LP, UK; ⁴Translational and Clinical Research Institute, Newcastle University, Newcastle upon Tyne, NEI 3BZ, UK

Correspondence: Neil Rajan Translational and Clinical Research Institute, Newcastle University, Newcastle upon Tyne, NEI 3BZ, UK Email neil.rajan@newcastle.ac.uk Abstract: CYLD cutaneous syndrome (CCS) is an inclusive label for the inherited skin adnexal tumour syndromes Brooke-Spiegler Syndrome (BSS-OMIM 605041), familial cylindromatosis (FC - OMIM 132700) and multiple familial trichoepitheliomas (MFT-OMIM 601606). All three syndromes arise due to germline pathogenic variants in CYLD, a tumour suppressor gene (OMIM 605018). CCS is transmitted in an autosomal dominant pattern, and has variable expressivity, both of the three syndromic phenotypes, and of the severity of tumour burden. Age-related penetrance figures are not precisely reported. The first tumours typically appear during puberty and progressively accumulate through adulthood. Penetrance is typically high, with equal numbers of males and females affected. Genetic testing is important for confirmation of the clinical diagnosis, genetic counselling and family planning, including preimplantation diagnosis. Additionally, identified CCS patients may be eligible for future clinical trials of non-surgical pre-emptive interventions that aim to prevent tumour growth. In this update, we review the clinical presentations of germline and mosaic CCS. An overview of the germline pathogenic variant spectrum of patients with CCS reveals more than 100 single nucleotide variants and small insertions and deletions in coding exons, most frequently resulting in predicted truncation. In addition, a minority of patients have large deletions involving the CYLD gene, intronic pathogenic variants that affect splicing, or inversions. We discuss germline and somatic testing approaches. Somatic testing of tumour tissue, relevant in mosaic CCS, can reveal recurrently detected pathogenic variants when two or more tumours are tested. This can influence genetic testing of children, who may inherit this as a germline variant, and inform genetic counselling and prenatal diagnosis. Finally, we discuss testing technologies that are currently used, their benefits and limitations, and future directions for genetic testing in CCS.

Keywords: CYLD gene testing

Introduction

CYLD cutaneous syndrome (CCS) is an inclusive label for the inherited skin adnexal tumour syndromes Brooke–Spiegler Syndrome (BSS-OMIM 605041), familial cylindromatosis (FC – OMIM 132700) and multiple familial trichoepitheliomas (MFT-OMIM 601606). All three syndromes arise due to germline pathogenic variants in *CYLD*. CCS patients develop multiple benign hair follicle tumours on the head and torso,¹ which grow from puberty and accumulate throughout adulthood² (Figure 1A).³ The most frequent tumours seen in CCS are cylindromas, spiradenomas and trichoepitheliomas. The presentation of multiple cylindromas, and/or the related tumour spiradenoma, is exclusively seen in CCS, as is the presentation of multiple trichoepitheliomas in combination with cylindromas. In

The Application of Clinical Genetics 2021:14 427-444

© 2021 Nagy et al. This work is published and licensed by Dove Medical Press Limited. The full terms of this license are available at https://www.dovepress.com/terms.php you hereby accept the Terms. Non-commercial uses of the work are permitted without any further permission from Dove Medical Press Limited, provided the work is properly attributed. For permission for commercial use of this work, please see paragraphs 4.2 and 5 of our Terms (http://www.dovepress.com/terms.php).



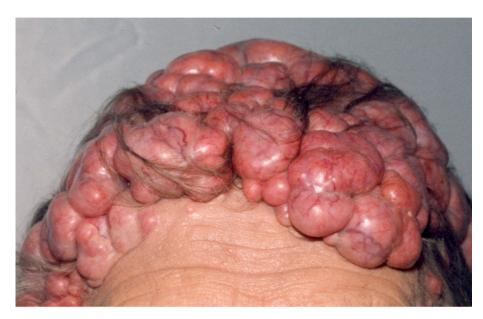

В

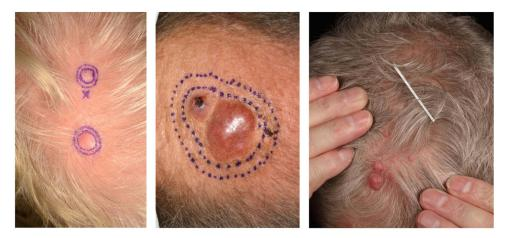

Figure I Cylindromas: germline and mosaic presentations. (A) Cylindromas and spiradenomas progressively grow and form a confluent mass, as seen in this severely affected patient with CCS. (B) Mosaic presentations of unilateral cylindromas, that may warrant skin biopsy and genetic testing to determine a recurrently detected pathogenic variant across multiple tumours. Image (B) reprinted from *J Am Acad Dermatol*, 81, Arefi M, Wilson V, Muthiah S et al. Diverse presentations of cutaneous mosaicism occur in CYLD cutaneous syndrome and may result in parent-to-child transmission. 1300–1307, Copyright (2019), with permission from Elsevier.²⁴

severe cases, tumours may cover most of the scalp or face, and sun-protected hair-bearing sites such as pubic skin can be affected. Despite an autosomal dominant pattern of inheritance, female CCS patients may be more severely affected, and whilst this has been reported in several families, the underlying mechanism for this disparity is not fully understood.⁴

CYLD is a tumour suppressor gene. Pathogenic variants in *CYLD* that give rise to CCS result in loss of function of the encoded protein. CCS patients are heterozygous for pathogenic variants in *CYLD* in all normal cells, ie, one copy of *CYLD* is mutated, but the remaining normal copy is functional. When the normal copy is mutated, the result is loss of functional CYLD, which can lead to the affected cell becoming neoplastic. It is believed that this "two-hit" mechanism⁵ occurs in hair follicle stem cells leading to the different skin adnexal tumours seen frequently in CCS. Recent genetic studies have confirmed that in cylindroma cells, both copies of *CYLD* are inactivated, and biallelic *CYLD* pathogenic variants alone appear sufficient to drive

tumourigenesis.⁶ Malignant transformation of skin tumours has been described, where additional genetic changes in addition to biallelic CYLD mutations are reported.⁶

Clinical Phenotype of CCS

Cylindromas are smooth nodular tumours which are typically pink in colour, although can have a translucent appearance. Blood vessels may be seen across the surface of the tumour (Figure 2A). Cylindromas grow progressively over many years, and at presentation skin tumours may be several centimetres in size.⁷ Spiradenomas (Figure 2B) are also nodular and may have a striking blue/black colour; sometimes this is only noticed intraoperatively. Spiradenomas are usually reported to be

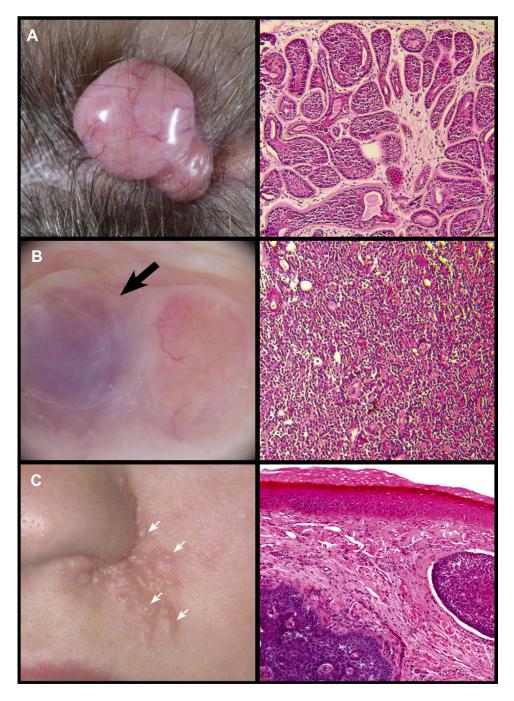

Figure 2 Skin tumours frequently seen in CCS. (A) Cylindroma. (B) Spiradenoma indicated by black arrow. (C) Trichoepithelioma indicated by white arrows. Reprinted from *Dermatol Clin*, 35 (1), Dubois A, Hodgson K, Rajan N. Understanding Inherited Cylindromas: Clinical Implications of Gene Discovery. 61–71, Copyright (2017), with permission from Elsevier.¹¹⁶

painful and can grow quickly compared to cylindromas. Features of both lesions are also seen to occur in a single tumour, in keeping with the histological finding of cylindrospiradenoma discussed below. Trichoepitheliomas (Figure 2C) are skin-coloured, small, papular tumours, usually found on the perinasal, melo-labial and glabellar skin. In patients with European ancestry, they are usually 3–4mm across. In patients with African, Indian, and Chinese ancestry, trichoepitheliomas may be larger and the face may be the predominant tumour site, with few cases of confluent scalp tumours reported in the literature. Milia may also be seen in CCS patients and are sometimes the only indication of carrier status in a pedigree with CCS.⁸

Histologic and Genetic Features of CCS Skin Tumours

CCS skin tumours are postulated to arise from hair follicle stem cells, due to clinical features such as presentation at hair-bearing sites and expression of histological markers seen in hair follicles (Figure 2A-C).⁹⁻¹¹ Cylindromas are non-encapsulated nodular tumours that extend into the dermis. Basaloid tumour cells are usually arranged in a cylindrical pattern, apparent when the tumour is sectioned, which originally inspired the name cylindroma. Each "cylinder" is arranged in a jigsaw pattern, separated by a thickened basement membrane.¹² Compared to cylindroma, tumour cells in spiradenomas are disorganised. A dense basophilic cellular proliferation is seen and typically lymphocytes are present. Skin tumours in CCS patients may demonstrate clinical and histological features consistent with both cylindroma and spiradenoma. Spiradenocylindroma is a term that has been coined to capture this frequent histophenotype.^{13,14} It is now recognised that cylindroma and spiradenoma represent different levels of organisation of the same tumour type. Epigenetic dysregulation of the Wnt signalling pathway has been shown to be associated with the development of spiradenoma.¹⁵ Recent studies of CCS tumours using whole-genome sequencing have shown that additional epigenetic modifier genes DNMT3A and BCOR are somatically mutated in these tumours, and may also explain the transition to spiradenoma.⁶ Notably, sporadic spiradenomas do not usually carry CYLD mutations, but instead have mutations in ALPK1.¹⁶ Trichoepitheliomas are comprised of basaloid cells, with palisading evident peripherally. Mesenchymal papillary bodies may also be seen. Again, biallelic CYLD mutations have been described in these tumours recently. 6

The Clinical Burden of Disease in CCS

The "benign" histological label applied to CCS frequently fails to capture the clinical burden of disease faced by CYLD pathogenic variant carriers. The progressive growth of these tumours is not widely documented in the existing literature, and small studies have shown that the majority of CCS tumours grow over time, making early surgery a useful intervention. The severity of the phenotype may be assessed by multiple factors including the total number of skin tumours, tumour size, tumour symptoms and the presence of malignant tumours. In some cases, the need for repeated surgery from an early age and complete scalp removal serve as proxy markers of tumour burden. The tumours and the surgical procedures themselves can be disfiguring in patients who are severely affected. Total scalp excision is considered a last resort to address severely affected cases, where tumours form a confluent mass affecting large areas of the scalp.¹⁷ It is thought that early pre-emptive surgery may reduce the need for, or delay, total scalp excision. CCS tumours favour the ear canal, and the patency and consequently hearing of CCS patients may be impaired. This is a challenging site for surgical intervention, and tumours are preferably removed before they cause deafness.¹⁸ Exceptionally, patients with severe periocular trichoepitheliomas may experience impairment of visual fields and eyelid opening. The pubic and perineal skin is another favoured site of CCS tumour development. Painful spiradenomas at this site may impair sexual function. Patients with CCS have been reported with depression and social withdrawal due to their skin tumour burden.

Mosaic Presentations of CCS

Patients may present with only a cluster of CCS tumours arranged in a linear, often unilateral pattern.^{19,20} These lines are recognised to correspond to the lines of Blaschko (Figure 1B),²¹ which are linear bands of skin that are thought to develop from a single epidermal progenitor cell during fetal development.²² Such presentations reflect genetic mosaicism, where some cells carry a different genetic sequence from the rest of the person. There are two genetic scenarios relating to mosaicism to consider in CCS. The first is in an individual whose parent has CCS and has transmitted a heterozygous pathogenic variant in CYLD in the germline of the fetus. A further random somatic mutation in the remaining normal allele of CYLD occurring during early fetal development will result in both copies of the CYLD gene being inactivated in that progenitor cell. Daughter cells from this progenitor cell contributing to the line of Blaschko will be predisposed to develop cutaneous tumours, sometimes from childhood.²³ Alternatively, a somatic mutation in CYLD may occur at during early fetal development in an individual whose parent does not have CCS, and in such cases the daughter cells contributing to a line of Blaschko will still have one working copy of the CYLD gene. These patients typically develop tumours in a unilateral cluster later in adult life, when additional second hits affecting the CYLD gene in this band occur. Genetic analysis of two or more such skin tumours should demonstrate a recurrently detected CYLD pathogenic variant. These patients may also demonstrate a low level of the same pathogenic variant in blood leucocyte DNA, demonstrable with next-generation sequencing techniques sensitive to detect low-level mosaicism, if the post-zygotic mutational event occurred in a cell that contributed to both skin and blood lineages.²⁴

Malignancy in CCS

Cutaneous malignancy is well recognised in CCS, although it occurs relatively infrequently.²⁵ Cylindroma and spiradenoma may both undergo malignant transformation, or apparent de novo skin malignancies may arise in CCS patients. Clinical features that should be reported by patients as they are associated with cutaneous malignancy are as follows: tumour ulceration; rapid tumour growth; tumour pain; intermittent bleeding from a tumour, colour change in the surface of the tumour; tethering of the tumour to underlying bone.²⁶ Invasion through the skull plate has been observed,^{27,28} supporting the use of radiological imaging in selected advanced CCS cases preoperatively. Malignant CCS tumours may metastasise to other tissues including the liver, lungs and bones.²⁵ In patients with malignant metastatic disease, death from metastatic CCS disease has been reported in patients as young as 42 years of age.²⁹

The histological features seen in malignant CCS tumours have been reported²⁹ to include salivary gland type basal cell adenocarcinoma-like pattern, low-grade (BCAC-LG) and high-grade BCAC. Sarcomatoid (meta-plastic) carcinoma and invasive adenocarcinoma are also recognised. Comprehensive genomic analyses, performed

in just a small number of cases so far, have provided new insights, and suggest that molecular analysis of these tumours may aid classification.⁶ A case of poorly differentiated adenocarcinoma from the skin of a CCS patient that underwent whole-exome sequencing demonstrated somatic mutations in *TP53* and *EP300*. In a case of BCAC-LG, a mutation in *BCOR* in addition to biallelic mutations in *CYLD* was found. Finally, a case of spiradenocarcinoma was found to have homozygous *MBD4* mutations, and this tumour also had a mutation in the gene that encodes the epigenetic modifier *KDM6A*.

In addition to the adnexal carcinomas above, cutaneous squamous cell carcinoma (cSCC) arising in patients with CCS has been described in isolated reports^{30,31} as well as follicular cSCC.³² Trichoblastic carcinoma has been reported to arise from preexisting trichoblastoma in CCS,³³ which can metastasise. BCC has been reported to arise from trichoepithelioma,³⁴ and has been reported to be associated with mutations in *PTCH1* in addition to *CYLD*. In a recent study of a South American family with CCS, BCC was reported in 25% of affected patients.³⁵

Salivary Gland Tumours

A benign salivary gland tumour termed membranous basal cell adenoma (MBCA)³⁶ is recognised to develop infrequently in CCS, usually after the age of 40. Presentation of MBCA in the parotid gland may be unilateral or bilateral. MBCA can be managed surgically, but recurs in up to 25% of cases.³⁷ MBCA may transform to adenocarcinoma in CCS, but this is rare.^{38,39}

Pulmonary Cylindromas

Lung metastases resulting from cutaneous cylindromas are recognised (Figure 3). $^{40-42}$ These pulmonary tumours may be single or multiple and have been considered to be "benign" metastases, as there is no history of a primary malignant cutaneous cylindroma in the skin, an absence of lymph node disease, and benign histology in pulmonary cylindromas. Pulmonary tumours may present with breathlessness, and at times warrant surgical interventions such as endoscopic laser ablation or surgery to maintain lung function, as they may be present for several years. The true rate of these tumours in CCS patients is not currently known, as some of these tumours are asymptomatic. Recently, whole-genome sequencing of pulmonary cylindromas demonstrated a pathogenic variant in AKT1 in addition to biallelic mutations in CYLD. Mutational signature and clonality analysis of multiple tumours

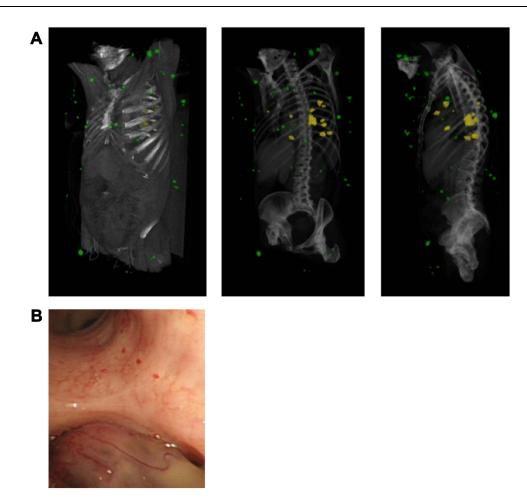

Figure 3 Pulmonary and cutaneous cylindromas visualised radiologically and endoscopically. (A) Spatial location of cutaneous CCS tumours seen on a CT with contrast indicated in green, and pulmonary CCS tumours indicated in yellow. Adapted from (B) Intra bronchial CCS tumour visualised during bronchoscopy. Adapted with permission from Brown SM, Arefi M, Stones R, et al. Inherited pulmonary cylindromas: extending the phenotype of CYLD mutation carriers. *Br J Dermatol.* 2018;179:662–668. © 2018 The Authors. *British Journal of Dermatology* published by John Wiley & Sons Ltd on behalf of British Association of Dermatologists.⁴¹

demonstrated the presence of a UV mutation signature, confirming origin from a cutaneous skin tumour.⁶

CYLD as a Causative Gene for CCS

CYLD was discovered using DNA samples from carefully phenotyped pedigrees of families with FC, BSS and MFT. The *CYLD* locus was mapped to chromosome 16⁴³ using linkage analysis of large CCS families from the North of England, and the *CYLD* gene was subsequently found to be mutated in patients with BSS, FC and MFT phenotypes.^{44–46} Linkage studies suggest that CCS is a single locus disease,⁴⁵ and supports the encompassing term CCS. A minority of cases deemed "mutationnegative" by Sanger sequencing have been subsequently shown to have large rearrangements that disrupt *CYLD*,⁴⁷ intronic variants that impact on *CYLD* splicing⁴⁸ or large contiguous deletions that include *CYLD* and adjacent genes.⁴⁹ Of note, whilst *CYLD* mutations in CCS cause loss of function, gain of function mutations in *CYLD* have recently been reported in familial frontotemporal dementia – amyotrophic lateral sclerosis,⁵⁰ extending the roles of the *CYLD* gene in human disease.

CYLD spans a 56kb genomic footprint and has 20 exons (Figure 4A).⁵¹ It encodes an ubiquitin hydrolase enzyme that is involved in removing ubiquitin molecules that are "tagged" on a range of protein substrates as post-translational modifications, influencing the function, localisation and docking of ubiquitin-tagged proteins. CYLD demonstrates specificity for protein substrates tagged with lysine 63 linked and Met 1 ubiquitin chains.^{52,53} CYLD function has been extensively reviewed.^{54–57} Importantly in the context of CCS, CYLD negatively regulates several key cell survival pathways important in hair development, growth and maintenance, including NF-κB,⁵⁸ Wnt,⁵⁹ Notch⁶⁰ and TGF-β,⁶¹ which are also

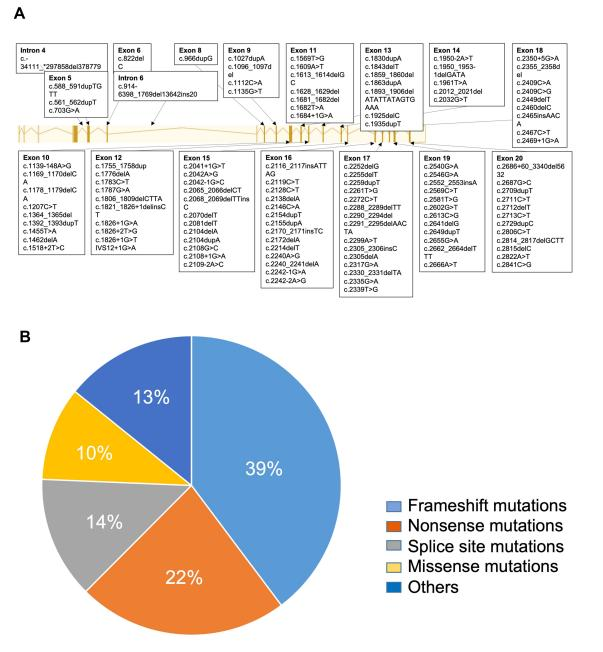

Figure 4 CYLD gene pathogenic variants identified to date. (A) Exonic locations of CYLD pathogenic variants in CCS patients; note a predisposition to the 3' end of the gene, from which the catalytic domains are encoded. (B) Frameshift and nonsense pathogenic variants resulting in a predicted truncating protein are the most frequent mutation type seen.

important in inflammation and cancer. Deregulation of NF-KB and Wnt signalling pathways following loss of functional CYLD in CCS tumour cells has been demonstrated, and may play a central role in tumorigenesis.^{6,62}

Germline Pathogenic Variants in CCS

The first 21 pathogenic variants in *CYLD* were identified in 2000.⁴⁴ Fifteen years later the number had risen to 95,⁶³

increasing further to 107 in the last six years.^{64–69} Pathogenic variants are named according to Human Genome Variation Society (HGVS) nomenclature guidelines (<u>www.HGVS.org</u>). These are numbered with respect to the *CYLD* gene reference sequence (ENSG00000083799 corresponding to the *CYLD* gene and ENST00000311559 corresponding to the *CYLD* transcript). Here, we review previously published *CYLD* pathogenic variants (Table 1) and also report two which are novel: a heterozygous four-base deletion

Paper	Year	Mutation	Exon	Mutation Type
Vanecek et al.	2014	c34111_*297858del378779	N/A	Large deletion
Nasti et al.	2009	c.561_562dupT	5	NS
Parren et al.	2018	c.588_591dupTGTT	5	FS
Shiver et al.	2015	c.703G>A	5	MS
Parren et al.	2018	c.822delC	6	FS
Vanecek et al.	2014	c.914-6398_1769de113642ins20	N/A	Large deletion
Dubois et al.	2015	c.966dupG	8	FS
Grossman et al.	2013	c.1027dupA	9	FS
Saggar et al.	2008	c.1096_1097del	9	FS
Bignall et al, Bowen et al, Saggar et al.	2000;2005;2008	c.1112C>A	9	NS
Almeida et al.	2008	c.1135G>T	9	NS
Kazakov et al.	2009	c.1139–148A>G	10	Splice
Wu et al.	2014	c.1169 1170delCA	10	FS
Ying et al.	2012		10	FS
Almeida et al.	2008	c.1207C>T	10	NS
Liang et al.	2008	c.1364_1365del	10	FS
Nasti et al.	2009	c.1392 I393dupT	10	NS
Bignell et al.	2000	c.1455T>A	10	NS
Zheng et al.	2004	c.1462delA	10	FS
Ly et al.	2004	c.1518+2T>C	10	Splice
Bignell et al.	2004	c.1569T>G		NS
Solak et al.	2000	c.1609A>T	11	NS
Andersson et al.	2019			FS
	2019	c.1613_1614delGC	11	
Saggar et al.		c.1628_1629del		NS FS
Bignell et al.	2000	c.1681_1682del	11	NS
van den Ouweland et al.	2011	c.1682T>A		
Kazakov et al.	2010	c.1684+1G>A	11	Splice
Bowen et al; Saggar et al.	2005, 2008	c.1755_1758dup	12	FS
Bignell et al.	2000	c. I 776delA	12	FS
Pinho et al.	2015	c.1783C>T	12	NS
Zuo et al.	2007	c.1787G>A	12	MS
Nagy et al.	2021	c.1806_1809delCTTA	12	NS
Tantcheva-Poór et al.	2016	c.1821_1826+1delinsCT	12	FS
Huang et al.	2009	c.1826+1G>A	12	Splice
Liang et al.	2005	c.1826+2T>G	12	Splice
Kazakov et al.	2011	c.1826+1G>T	12	Splice
Huang et al.	2009	IVS12+1G>A	12	Splice
Bignell et al, Saggar et al.	2000, 2008	c.1830dupA	13	FS
Reuven et al.	2013	c.1843delT	13	FS
Bignell et al, Saggar et al.	2000, 2008	c.1859_1860del	13	FS
Saggar et al.	2008	c.1863dupA	13	FS
Nasti et al.	2009	c.1893_1906delATATTATAGTGAAA	13	NS
Chen et al.	2011	c.1925delC	13	FS
Bignell et al.	2000	c.1935dupT	13	NS
Nasti et al.	2009	c.1950–2A>T	14	Splice
Nasti et al.	2009	c.1950_1953-1delGATA	14	Splice
Kazakov et al.	2009	c.1961T>A	14	MS
Heinritz et al.	2006	c.2012_2021del	14	FS
Nagy N et al.	2015	c.2032G>T	14	NS
Kacerovska et al.	2013	c.2041+1G>T	15	Splice
Almeida et al.	2008	c.2042A>G	15	MS

(Continued)

Table I (Continued).

Paper	Year	Mutation	Exon	Mutation Type
Malzone et al.	2015	c.2042–IG>C	15	Splice
van den Ouweland et al.	2011	c.2065_2066delCT	15	FS
van den Ouweland et al.	2011	c.2068_2069delTTinsC	15	FS
Guardoli et al.	2014	c.2070delT	15	FS
Almeida et al, Parren et al.	2008, 2018	c.2081delT	15	NS
Sima et al, Cakmak Genc et al.	2010, 2019	c.2104delA	15	FS
Salhi et al.	2004	c.2104dupA	15	FS
Sima et al.	2010	c.2108+1G>C	15	Splice
Parren et al.	2018	c.2108+1G>A	15	Splice
Parren et al.	2018	c.2109–2A>C	15	Splice
Melly et al.	2012	c.2116_2117insATTAG	16	FS
Sima et al.	2010	_ c.2119C>T	16	NS
Zheng et al, Chen et al.	2004, 2011	c.2128C>T	16	NS
Bignall et al.	2000	c.2138delA	16	FS
van den Ouweland et al.	2011	c.2146C>A	16	MS
Saggar et al.	2008	c.2154dupT	16	FS
Grossman et al.	2013	c.2155dupA	16	FS
Sima et al.	2010	c.2170 2171insTC	16	FS
Bignall et al, Scheinfeld et al, Saggar et al.	2000, 2003, 2008	c.2172delA	16	FS
Saggar et al.	2008	c.2214delT	16	FS
Hu et al, Saggar et al.	2003, 2008	c.2240A>G	16	MS
Liang et al.	2005	c.2240_2241 delA	16	FS
Fujii et al.	2017	c.2242–IG>A	16	Splice
Parren et al.	2018	c.2242–2A>G	16	Splice
Poblete Gutierrez et al.	2002	c.2252delG	17	FS
Hongli et al.	2002	c.2255delT	17	FS
Kazakov et al.	2014	c.2259dupT	17	FS
Parren et al.	2018	c.2261T>G	17	MS
Bignall et al, Oiso et al, Zhang et al, Farkas	2000, 2004, 2006,	c.2272C>T	17	NS
et al.	2000, 2004, 2008, 2016	0.2272021	17	115
Grossman et al.	2018	c.2288 2289delTT	17	FS
Saggar et al.	2013	c.2290 2294del	17	FS
Grossman et al.	2008	—	17	FS
	2013	c.2291_2295delAACTA c.2299A>T	17	rs NS
Sima et al.			17	FS
Bignell et al.	2000	c.2305_2306insC c.2305delA		_
Bowen et al; Saggar et al.	2005, 2008		17 17	FS
Wang et al.	2010 2013	c.2317G>A		MS FS
Hester et al.		c.2330_2331delTA	17	
Wang et al.	2010	c.2335G>A	17	MS
Bowen et al, Saggar et al.	2005, 2008	c.2339T>G	17	NS
Bignall et al.	2000	c.2350+5G>A	18	Splice
Zhang et al.	2004	c.2355_2358del	18	FS
Parren et al.	2018	c.2409C>A	18	NS
Liang et al.	2008	c.2409C>G	18	NS
Amaro C et al.	2010	c.2449delT	18	NS
Bignall et al.	2000	c.2460delC	18	NS
Hunstig et al.	2015	c.2465insAACA	18	FS
Bignall et al.	2000	c.2467C>T	18	NS
Bignall et al.	2000	c.2469+1G>A	18	Splice
Parren et al.	2018	c.2540G>A	19	NS
Almeida et al.	2008	c.2546G>A	19	NS

(Continued)

Table I (Continued).

Paper	Year	Mutation	Exon	Mutation Type
Scholz et al.	2010	c.2552_2553insA	19	FS
Bignall et al.	2000	c.2569C>T	19	NS
Parren	2018	c.2581T>G	19	MS
Bignall et al, Oranje et al.	2000, 2008	c.2602G>T	19	NS
Nagy et al.	2012	c.2613C>G	19	MS
Grossman et al.	2013	c.2641 delG	19	FS
Parren et al.	2018	c.2649dupT	19	FS
van den Ouweland et al.	2011	c.2655G>A	19	NS
van den Ouweland et al.	2011	c.2662_2664delTTT	19	Deletion
Tantcheva-Poór et al.	2016	c.2666A>T	19	MS
van den Ouweland et al.	2011	c.2686+60_3340del5632	20	Large deletion
Espana et al.	2007	c.2687G>C	20	MS
Furuichi et al.	2012	c.2709dupT	20	FS
Ly et al.	2008	c.2711C>T	20	MS
Tantcheva-Poór et al.	2016	c.2712delT	20	FS
Grossman et al.	2013	c.2713C>T	20	NS
Sima et al.	2010	c.2729dupC	20	FS
Bignall et al, Bowen et al, Young et al,	2000, 2005, 2006,	c.2806C>T	20	NS
Saggar et al, Kazakov et al, Nagy et al.	2008, 2009, 2013			
Sima et al.	2010	c.2814_2817delGCTT	20	FS
Qian et al.	2014	c.2815delC	20	FS
Zheng et al.	2004	c.2822A>T	20	MS
Nagy et al.	2021	c.2841C>G	20	NS

Note: All mutations described in relation to reference sequence NM_015247.

Abbreviations: FS, frameshift; NS, nonsense; MS, missense.

(c.1806_1809delCTTA) located in exon 12 detected in a Hungarian patient affected by CCS, and a nonsense pathogenic variant (c.2841C > G) in exon 20 identified in a CCS patient from the UK (Figure 4A). For the two novel reported mutations, written informed consents were obtained from the enrolled patients according to a protocol (Ref ID: BSS-GENET-001, BSS-GENET-002) approved by the Local Ethics Committee and the National Public Health and Medical Officer Service in adherence to the Helsinki guidelines.

Across the 107 published pathogenic variants of the *CYLD* gene, almost all (99%) identified pathogenic variants are located between exon 9 and 20, most frequently in exon 16, 17 or 20. The encoded CYLD protein has two known functional domains: three cytoskeleton-associated glycine-rich domains (CAP-GLY) connecting CYLD to the micro-tubules and the ubiquitin-specific protease domain (USP) responsible for the deubiquitinase activity of the protein.⁷⁰ The USP domain is coded by exons 12–20, the region in which exists the majority (80%) of identified *CYLD* pathogenic variants in CCS patients (Figure 4).^{63–69}

Regarding mutation types (Figure 4B), the most common are frameshift mutations (39%), which are responsible for approximately half of the reported CYLD diseasecausing variants.^{20,34,44,46–48,64–66,71–87} Nonsense mutations (22%) account for one quarter of the total identified mutations. 44,47,68,69,71,73,74,76,83,85,88-94 Missense mutations are represented with a relatively low number, just 10% of the CYLD pathogenic variants, 47,48,67,71,74,85,88,95-99 and splice site mutations 14%.44,66,69,82,83,97,100-104 A small proportion of reported pathogenic variants are due to large deletions^{24,49} and rearrangements.⁴⁷ It is of interest to note that more than 10 large deletions including CYLD and adjacent genes have been described in children in an online database of developmental disorders, DECIPHER.¹⁰⁵ Renal hypoplasia and intellectual disability have been reported in these cases, and only a single case currently reports a skin tumour, but no histological data is available for this case. In other cases with contiguous deletions involving CYLD, external ear abnormalities (pinnae), anal atresia and hypospadias in males has also been reported.²⁴

Eleven percent of the *CYLD* pathogenic variants are recurrent.^{44,71–74,89–93,106,107} Haplotype analyses suggest that some of these recurrent pathogenic variants such as c.2806C > T and c.2272C > T, reported in geographically distant patients including Japanese, Chinese, Spanish, Dutch, Austrian, Canadian, Irish, Czech and Hungarian, are located in regions that are likely to be mutational hotspots in *CYLD*.^{44,48,73,74,90–93,106}

Genotype–phenotype correlation has not been established, and mutations do not appear to predict severity. The phenotypes seen with each mutation type vary even within families, both in terms of phenotypic presentation and tumour number.^{93,106} Besides several other presumed yet unidentified genetic, environmental or lifestyle causes, the observed high phenotypic diversity in CCS patients may also be explained by the presence of genetic variants located outside the *CYLD* gene locus that could modify the phenotype.¹⁰⁸ Genetic variants identified in *STAT3, TRAF3* and in *NBR1* may alter the effect of the loss of CYLD function on NF- κ B activity in CCS tumour cells.¹⁰⁸ The results of recent functional analyses support the role of these genes in the modulation of CYLD function,¹⁰⁹ and support larger scale investigations to discover phenotype modifier genes.

Genetic Testing in CCS

Before considering genetic testing for CCS, genetic disorders where multiple facial papules may be a presenting sign should also be considered. The differential diagnosis, in addition to the MFT phenotype of CCS for multiple facial papules, includes the following conditions: Birt-Hogg-Dubé syndrome: presents with multiple facial fibrofolliculomas and trichodiscomas due to germline pathogenic variants in FLCN. Tuberous sclerosis: presents with facial angiofibromas that may mimic trichoepitheliomas, and is due to pathogenic variants in TSC1 and TSC2. Neurofibromatosis, due to pathogenic variants in NF1, has also been recognised as a mimic of CCS.¹¹⁰ Cowden syndrome may present with periauricular trichilemmomas, and is due to pathogenic variants in PTEN. Multiple facial trichoepitheliomas and severe hair loss should raise the possibility of Marie-Unna hypotrichosis, recently linked to a pathogenic variant in an untranslated inhibitory region in the open reading frame of HR.¹¹¹ Multiple scalp tumours may represent trichilemmal cysts, and these are associated with pathogenic variants in PLCD1. These examples highlight the importance of dermatopathology assessment of these skin tumours. In some healthcare settings, these disorders are tested as a panel of genes, as discussed below.

Genetic testing to establish *CYLD* pathogenic variant status can be performed in patients satisfying clinical diagnostic criteria for CCS: 1) A patient with two or more cylindromas, spiradenomas or trichoepitheliomas (with at least one tumour being histologically confirmed); 2) A patient with a single (ideally histologically confirmed) cylindroma, spiradenoma or trichoepithelioma who has a family history of confirmed CCS (either based on genetic or histological information).

Germline Testing for CCS

The aim of germline DNA testing is to obtain sequence data covering the CYLD locus, typically of the coding exons where the majority of pathogenic variants lie (Figure 5). Peripheral blood leucocytes are the preferred DNA source but, in some cases, buccal swabs are used. It is helpful to check requirements with the receiving laboratory. Extracted DNA can be subject to a range of different assays, including PCR of the coding exons of CYLD, targeted capture of CYLD followed by next-generation sequencing, either alone, as part of a panel of genes, or as part of a whole-exome capture, with analysis of selected genes (virtual panel). In England, for example, CYLD testing is currently available as part of panel genes used for the clinical presentation of "Multiple benign monogenic skin tumours" (https://panelapp.genomicsengland.co.uk/panels/558/).

Such sequence data from coding CYLD exons allow detection of single nucleotide missense, nonsense and splice site variants, as well as small indels that disrupt the reading frame. The study of RNA sequencing data derived from peripheral blood leucocytes can inform the reclassification of novel splice site variants of uncertain significance. The yield of such tests in patients with multiple scalp cylindromas ranges from 85% to 100%.⁷⁴ In patients with the MFT phenotype alone, the yield may be lower, and in one study was 44%. Overall, the rate from this study of all CCS phenotypes was 72%.⁷⁴ This aligns with our experience as a UK test centre receiving national referrals for CCS over a 5-year period, and detecting a pathogenic variant in 69% of the 56 pedigrees submitted.¹¹² In mutation-negative cases, additional testing to determine copy number changes and large deletions may be achieved via MLPA or SNP arrays (Figure 5). In some settings, RNA sequencing data of mutationnegative cases can lead to the detection of deep intromutations.48 Increasingly, as whole-genome nic

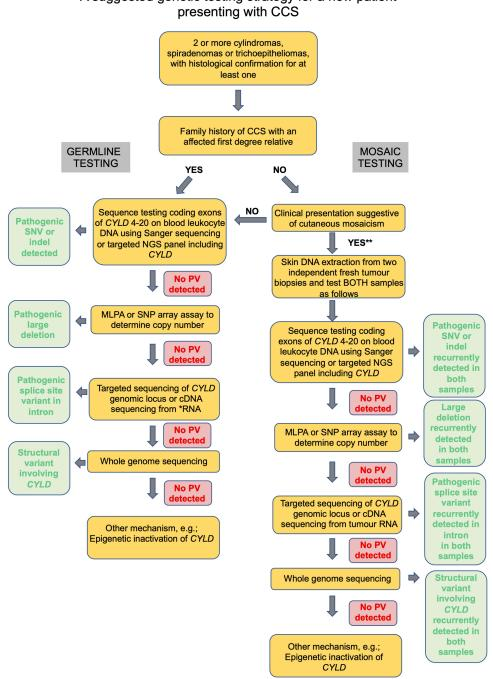

A suggested genetic testing strategy for a new patient

Figure 5 A suggested testing strategy for CCS that addresses germline and mosaic presentations. *RNA from blood leucocytes require special collection tubes; **in principle such a patient may still yet harbour a germline pathogenic variant, and it remains the clinician's decision if she would prefer to pursue GERMLINE testing first. Abbreviations: PV, pathogenic variant; SNV, single nucleotide variant.

sequencing reduces in cost, this may be a means to obtain comprehensive information on genetic variation involving CYLD, including structural changes such as inversions or gene fusions. Providing CYLD coverage is of sufficient depth, there is the additional potential to detect mosaicism.

Risk to Immediate Family in a Genotyped Individual with Germline CCS

In most cases of germline CCS, the affected parent is clinically obvious. It can be helpful to determine the parental origin by confirmatory cascade testing where parental DNA is accessible and parents appear to be unaffected. CCS can present with subtle features, however, and some patients can be asymptomatic. If an unaffected parent of a proband is confirmed to have the proband's pathogenic variant, the proband's siblings have a 50% risk of also having inherited the familial pathogenic variant. In the scenario where neither parent is affected and does not carry the proband's pathogenic variant, this may represent a *de novo* pathogenic mutation. It is important to recognise that the risk to the proband's siblings in this case is still higher than the background population as either parent may have gonadal mosaicism. Cascade testing in the proband's siblings can determine their genetic status.

Children of the proband themselves also have a 50% risk of inheriting the familial pathogenic variant. Importantly, mutation analysis cannot currently prognosticate severity. Because intrafamilial clinical variability is observed in CCS, offspring who inherit a *CYLD* pathogenic variant may be more or less severely affected than the transmitting parent.

Testing of Suspected Mosaic CCS Cases

Unilateral clustered CCS skin tumours should lead the physician to consider a diagnosis of mosaic CCS. Suspected mosaic CCS patients can have two different genetic mechanisms for the presentation of unilateral CCS tumours as discussed above. Unilateral tumours and a family history of CCS should lead to germline testing of blood leucocyte DNA.¹¹³ In the absence of a family history, and a negative blood DNA result, CYLD sequencing of DNA from two CCS tumours from such a cluster should reveal a recurring pathogenic CYLD variant. This should ideally be done on fresh biopsies, as paraffin-embedded samples can be challenging to sequence due to DNA fragmentation. This approach may also benefit some cases with evidence of bilateral or multiple clusters where blood DNA testing is negative (Figure 6). Gonadal mosaicism in such cases is possible as discussed below.²⁴

Genetic Counselling Issues for Genotyped CCS Patients

Family Planning

Genetic counselling can be informed by knowledge of genetic status, particularly in individuals that have not

developed a clinical phenotype. Genetic testing is often discussed when a patient with CCS is considering family planning. A confirmed absence of the familial pathogenic variant in an at risk unaffected patient can assure the prevention of transmission of CCS to the next generation. The lack of ability to currently prognosticate severity in CCS based on genetic information makes a positive result less useful. In the context of prenatal testing, when a *CYLD* pathogenic variant is established in a family, prenatal testing and preimplantation genetic diagnosis (PGD) for pregnancies at increased risk are possible. A limitation of the ability to currently prognosticate severity and the variability of severity between generations should be discussed with the family when exploring such options.

Sporadic mosaic CCS cases may also have gonadal mosaicism, and there is a risk of parent-to-child transmission that is lower than in germline CCS.²⁴ Knowledge of the mosaic pathogenic variant from skin tumour genetic assessment may allow techniques such DNA analysis of sperm in males to determine the level of gonadal mosaicism. Otherwise, PGD or other strategies may be considered in mosaic individuals who wish to use them when family planning.

Surveillance of CCS Patients

An annual full skin examination by a dermatologist is recommended in individuals with a clinical and/or genetic diagnosis of CCS. The frequency of follow-up can be tailored to the individual patient, as some patients require repeated surgery every three to four months if tumours continue to appear and grow. In patients with stable disease, or those without skin tumours, it may be reasonable to offer ad hoc follow-up. All CCS patients should be asked to report change in existing tumours such as rapid growth, tumours that appear different to existing lesions, or bleeding or ulcerated tumours. Dermatological assessment should be rapidly available for these patients, to determine if urgent excision is warranted. Clinical salivary gland examination may also be performed on an annual basis. Patients over 40 years of age reporting new-onset breathlessness should have pulmonary radiological imaging due to the potential risk of pulmonary cylindromas.

Clinical Trials for Genotyped CCS Patients

Treatment for CCS is predominantly surgical and is reviewed elsewhere.¹¹⁴ A placebo-controlled, phase 1b/2a clinical trial

Mosaic presentations of CYLD cutaneous syndrome

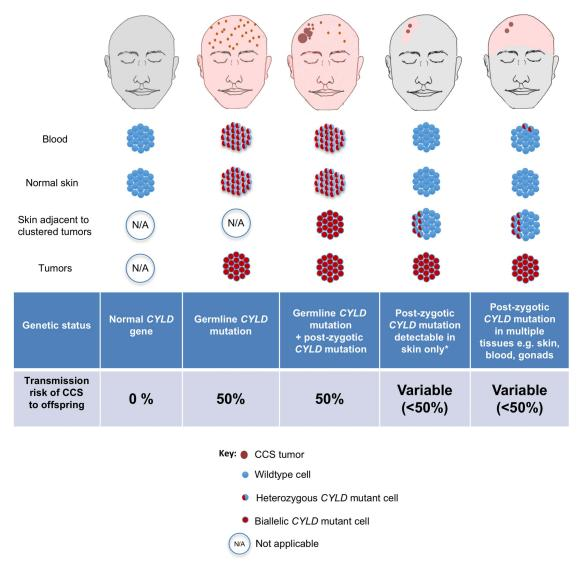

Figure 6 An overview of risk of transmission of germline and mosaic variants in CCS.

Notes: Reprinted from J Am Acad Dermatol, 81, Arefi M, Wilson V, Muthiah S et al. Diverse presentations of cutaneous mosaicism occur in CYLD cutaneous syndrome and may result in parent-to-child transmission. 1300–1307, Copyright (2019), with permission from Elsevier.²⁴

of a topical targeted kinase inhibitor (tropomyosin receptor kinase-Trk) has been reported and showed short-term safety.¹¹⁵ Additional research is needed to determine the utility of targeting Trk in CCS. There are isolated single-case reports of topical, intralesional or systemic interventions in CCS, but the generalisability of these are limited as they are not placebo controlled, they lack objective measures used to assess improvement and so far, only short-term follow-up is reported. Resources where new clinical trials are registered, and are

regularly updated include <u>www.clinicaltrials.gov</u> and <u>www.</u> <u>clinicaltrialsregister.eu</u>.

Concluding Statements

Genetic testing in CCS has been advanced by nextgeneration sequencing technologies, in particular for mosaic presentations. Determining the pathogenic variant in *CYLD* in an affected patient with CCS influences genetic counselling and family planning decisions. Challenges ahead include the comprehensive delineation of disease modifying genes, such that clinicians are better placed to prognosticate regarding severity of future disease. In addition, the progressive molecular dissection of CCS skin tumours may yield targetable pathways that are amenable to pre-emptive therapeutic interventions in future clinical trials. Continued research in partnership with patients with CCS is essential to address these challenges.

Acknowledgments

NR's research is also supported by the Newcastle NIHR Biomedical Research Centre (BRC). The project received funding from the Hungarian Research Development and Innovation Office grants GINOP-2.3.2-15-2016-00039 and EFOP-3.6.1-16-2016-00008. We thank the patients for granting permission to publish this information. We are grateful to the patients for allowing the use of their clinical images.

Disclosure

The authors declare no conflicts of interest in this work.

References

- Rajan N, Langtry JA, Ashworth A, et al. Tumor mapping in 2 large multigenerational families with CYLD mutations: implications for disease management and tumor induction. *Arch Dermatol.* 2009;145:1277–1284. doi:10.1001/ archdermatol.2009.262
- Blake PW, Toro JR. Update of cylindromatosis gene (CYLD) mutations in Brooke-Spiegler syndrome: novel insights into the role of deubiquitination in cell signaling. *Hum Mutat.* 2009;30:1025–1036. doi:10.1002/humu.21024
- Brown S, Worthy SA, Langtry JAA, et al. Tracking tumor kinetics in patients with germline CYLD mutations. J Am Acad Dermatol. 2018;79:949–951. doi:10.1016/j.jaad.2018.04.014
- van Balkom ID, Hennekam RC. Dermal eccrine cylindromatosis. J Med Genet. 1994;31:321–324. doi:10.1136/jmg.31.4.321
- Knudson AG. Mutation and cancer: statistical study of retinoblastoma. *Proc Natl Acad Sci U S A*. 1971;68:820–823. doi:10.1073/pnas.68.4.820
- Davies HR, Hodgson K, Schwalbe E, et al. Epigenetic modifiers DNMT3A and BCOR are recurrently mutated in CYLD cutaneous syndrome. *Nat Commun.* 2019;10:4717. doi:10.1038/ s41467-019-12746-w
- Evans CD. Turban tumour. Br J Dermatol. 1954;66:434–443. doi:10.1111/j.1365-2133.1954.tb12575.x
- Bajwa DS, Nasr B, Carmichael AJ, et al. Milia: a useful clinical marker of CYLD mutation carrier status. *Clin Exp Dermatol.* 2018;43:193–195. doi:10.1111/ced.13296
- Massoumi R, Podda M, Fassler R, et al. Cylindroma as tumor of hair follicle origin. J Invest Dermatol. 2006;126:1182–1184. doi:10.1038/sj.jid.5700218
- Sellheyer K. Spiradenoma and cylindroma originate from the hair follicle bulge and not from the eccrine sweat gland: an immunohistochemical study with CD200 and other stem cell markers. *J Cutan Pathol.* 2015;42:90–101. doi:10.1111/cup.12406

- Cotton DW, Braye SG. Dermal cylindromas originate from the eccrine sweat gland. Br J Dermatol. 1984;111:53–61. doi:10.1111/j.1365-2133.1984.tb04016.x
- Bilroth T. Die cylindergeschwulst (cylindroma) in Untersuchungenuber die Entwicklung der Blutgefasse, nebstBeobachtungenaus der koniglichenchirugischenUniverstats-Klink zu Berlin. Berlin: Riemer Germany; 1856:1855–1869.
- Michal M, Lamovec J, Mukensnabl P, et al. Spiradenocylindromas of the skin: tumors with morphological features of spiradenoma and cylindroma in the same lesion: report of 12 cases. *Pathol Int.* 1999;49:419–425. doi:10.1046/j.1440-1827.1999.00890.x
- Kazakov DV, Magro G, Kutzner H, et al. Spiradenoma and spiradenocylindroma with an adenomatous or atypical adenomatous component: a clinicopathological study of 6 cases. *Am J Dermatopathol.* 2008;30:436–441. doi:10.1097/DAD.0b0 13e3181812729
- Rajan N, Burn J, Langtry J, et al. Transition from cylindroma to spiradenoma in CYLD-defective tumours is associated with reduced DKK2 expression. *J Pathol.* 2011;224:309–321. doi:10.1002/path.2896
- Rashid M, van der Horst M, Mentzel T, et al. ALPK1 hotspot mutation as a driver of human spiradenoma and spiradenocarcinoma. *Nat Commun.* 2019;10:2213. doi:10.1038/ s41467-019-09979-0
- Freedman AM, Woods JE. Total scalp excision and auricular resurfacing for dermal cylindroma (turban tumor). *Ann Plast Surg.* 1989;22:50–57. doi:10.1097/00000637-198901000-00010
- Langtry J, Rajan N. Pre-emptive intra-auricular electrosurgical resurfacing of cylindromas to prevent conductive deafness in CYLD cutaneous syndrome. *Br J Dermatol.* 2020;183:e188. doi:10.1111/bjd.19331
- Chang YC, Colome-Grimmer M, Kelly E. Multiple trichoepitheliomas in the lines of Blaschko. *Pediatr Dermatol.* 2006;23:149–151. doi:10.1111/j.1525-1470.2006.00202.x
- Furuichi M, Makino T, Yamakoshi T, et al. Blaschkoid distribution of cylindromas in a germline CYLD mutation carrier. *Br J Dermatol.* 2012;166:1376–1378. doi:10.1111/j.1365-2133.20 12.10869.x
- Blaschko A. Die Nevenverteilung in derhant in ihrer Beziehung zuden Ekrankungender Haut. In: Verhand Deust Dermatol Gessel. Breslan: VH Congress; 1901.
- Moss C, Larkins S, Stacey M, et al. Epidermal mosaicism and Blaschko's lines. J Med Genet. 1993;30:752–755. doi:10.1136/ jmg.30.9.752
- Happle R. Segmental forms of autosomal dominant skin disorders: different types of severity reflect different states of zygosity. *Am J Med Genet.* 1996;66:241–242. doi:10.1002/(SICI)1096-8628(19961211)66:2<241::AID-AJMG24>3.0.CO;2-S
- Arefi M, Wilson V, Muthiah S, et al. Diverse presentations of cutaneous mosaicism occur in CYLD cutaneous syndrome and may result in parent-to-child transmission. J Am Acad Dermatol. 2019;81:1300–1307. doi:10.1016/j.jaad.2019.05.021
- Gerretsen AL, van der Putte SC, Deenstra W, et al. Cutaneous cylindroma with malignant transformation. *Cancer.* 1993;72:1618–1623. doi:10.1002/1097-0142(19930901) 72:5<1618::AID-CNCR2820720521>3.0.CO;2-5
- Durani BK, Kurzen H, Jaeckel A, et al. Malignant transformation of multiple dermal cylindromas. Br J Dermatol. 2001;145:653–656. doi:10.1046/j.1365-2133.2001.04460.x
- Serracino HS, Kleinschmidt-Demasters BK. Skull invaders: when surgical pathology and neuropathology worlds collide. *J Neuropathol Exp Neurol.* 2013;72:600–613. doi:10.1097/ NEN.0b013e318299c40f

- Gildea JH, Lillehei KO, Golitz LE, et al. Benign cylindroma causing transcalvarial invasion in a patient with familial cylindromatosis. *Clin Neuropathol.* 2007;26:125–130. doi:10.5414/NPP26125
- 29. Kazakov DV, Zelger B, Rutten A, et al. Morphologic diversity of malignant neoplasms arising in preexisting spiradenoma, cylindroma, and spiradenocylindroma based on the study of 24 cases, sporadic or occurring in the setting of Brooke-Spiegler syndrome. *Am J Surg Pathol.* 2009;33:705–719. doi:10.1097/PAS.0b013 e3181966762
- Ma H, Feng S, Pei W, et al. Twelve years' observation of multiple familial trichoepithelioma with squamous carcinoma. *Indian J Dermatol.* 2016;61:348. doi:10.4103/0019-5154.182464
- Ganguly S, Jaykar KC, Banerjee PK, et al. Multiple familial trichoepitheliomas in association with squamous cell carcinoma. *Indian Dermatol Online J.* 2012;3:151–153. doi:10.4103/2229-5178.96726
- Dubois A, Mestre T, Oliphant T, et al. Squamous cell carcinoma and multiple familial trichoepitheliomas: a recurrent association. *Acta Derm Venereol*. 2018;98:910–911. doi:10.2340/00015555-2988
- Schulz T, Proske S, Hartschuh W, et al. High-grade trichoblastic carcinoma arising in trichoblastoma: a rare adnexal neoplasm often showing metastatic spread. *Am J Dermatopathol.* 2005;27:9–16. doi:10.1097/01.dad.0000142240.93956.cb
- 34. Melly L, Lawton G, Rajan N. Basal cell carcinoma arising in association with trichoepithelioma in a case of Brooke-Spiegler syndrome with a novel genetic mutation in CYLD. J Cutan Pathol. 2012;39:977–978. doi:10.1111/j.1600-0560.2012.01952.x
- Arruda AP, Cardoso-Dos-Santos AC, Mariath LM, et al. A large family with CYLD cutaneous syndrome: medical genetics at the community level. *J Community Genet*. 2020;11:279–284. doi:10.1007/s12687-019-00447-2
- Jungehulsing M, Wagner M, Damm M. Turban tumour with involvement of the parotid gland. J Laryngol Otol. 1999;113:779–783. doi:10.1017/S0022215100145190
- Zarbo RJ. Salivary gland neoplasia: a review for the practicing pathologist. *Mod Pathol.* 2002;15:298–323. doi:10.1038/ modpathol.3880525
- Hyman BA, Scheithauer BW, Weiland LH, et al. Membranous basal cell adenoma of the parotid gland. Malignant transformation in a patient with multiple dermal cylindromas. *Arch Pathol Lab Med.* 1988;112:209–211.
- Kazakov DV. Brooke-Spiegler syndrome and phenotypic variants: an update. *Head Neck Pathol.* 2016;10:125–130. doi:10.1007/ s12105-016-0705-x
- Vernon HJ, Olsen EA, Vollmer RT. Autosomal dominant multiple cylindromas associated with solitary lung cylindroma. J Am Acad Dermatol. 1988;19:397–400. doi:10.1016/S0190-9622(88)70186-3
- Brown SM, Arefi M, Stones R, et al. Inherited pulmonary cylindromas: extending the phenotype of CYLD mutation carriers. *Br J Dermatol.* 2018;179:662–668. doi:10.1111/bjd.16573
- Bulau JE, Kreipe HH, Jessen E, et al. Pulmonary cylindromas in CYLD cutaneous syndrome: a rare differential diagnosis of pulmonary adenoid cystic carcinoma. *Clin Lung Cancer*. 2021. doi:10.1016/j.cllc.2021.03.016
- 43. Biggs PJ, Wooster R, Ford D, et al. Familial cylindromatosis (turban tumour syndrome) gene localised to chromosome 16q12-q13: evidence for its role as a tumour suppressor gene. *Nat Genet.* 1995;11:441–443. doi:10.1038/ng1295-441
- Bignell GR, Warren W, Seal S, et al. Identification of the familial cylindromatosis tumour-suppressor gene. *Nat Genet*. 2000;25:160–165. doi:10.1038/76006
- 45. Takahashi M, Rapley E, Biggs PJ, et al. Linkage and LOH studies in 19 cylindromatosis families show no evidence of genetic heterogeneity and refine the CYLD locus on chromosome 16q12-q13. *Hum Genet.* 2000;106:58–65. doi:10.1007/s004399900227

- 46. Zhang XJ, Liang YH, He PP, et al. Identification of the cylindromatosis tumor-suppressor gene responsible for multiple familial trichoepithelioma. *J Invest Dermatol.* 2004;122:658–664. doi:10.1111/j.0022-202X.2004.22321.x
- 47. van den Ouweland AM, Elfferich P, Lamping R, et al. Identification of a large rearrangement in CYLD as a cause of familial cylindromatosis. *Fam Cancer.* 2011;10:127–132. doi:10.1007/s10689-010-9393-y
- Kazakov DV, Thoma-Uszynski S, Vanecek T, et al. A case of Brooke-Spiegler syndrome with a novel germline deep intronic mutation in the CYLD gene leading to intronic exonization, diverse somatic mutations, and unusual histology. *Am J Dermatopathol.* 2009;31:664–673. doi:10.1097/DAD.0b013e3181a05dad
- Vanecek T, Halbhuber Z, Kacerovska D, et al. Large germline deletions of the CYLD gene in patients with Brooke-Spiegler syndrome and multiple familial trichoepithelioma. *Am J Dermatopathol.* 2014;36:868–874. doi:10.1097/DAD.00 0000000000068
- Dobson-Stone C, Hallupp M, Shahheydari H, et al. CYLD is a causative gene for frontotemporal dementia - amyotrophic lateral sclerosis. *Brain*. 2020;143:783–799. doi:10.1093/brain/ awaa039
- 51. Cunningham F, Amode MR, Barrell D, et al. Ensembl 2015. Nucleic Acids Res. 2015;43:D662–9. doi:10.1093/nar/gku1010
- Kupka S, De Miguel D, Draber P, et al. SPATA2-mediated binding of CYLD to HOIP enables CYLD recruitment to signaling complexes. *Cell Rep.* 2016;16:2271–2280. doi:10.1016/j. celrep.2016.07.086
- Elliott PR, Leske D, Hrdinka M, et al. SPATA2 links CYLD to LUBAC, activates CYLD, and controls LUBAC signaling. *Mol Cell*. 2016;63:990–1005. doi:10.1016/j.molcel.2016.08.001
- Lork M, Verhelst K, Beyaert R. CYLD, A20 and OTULIN deubiquitinases in NF-kappaB signaling and cell death: so similar, yet so different. *Cell Death Differ*. 2017;24:1172–1183. doi:10.1038/cdd.2017.46
- Hellerbrand C, Massoumi R. Cylindromatosis–a protective molecule against liver diseases. *Med Res Rev.* 2016;36:342–359. doi:10.1002/med.21381
- Masoumi KC, Shaw-Hallgren G, Massoumi R. Tumor suppressor function of CYLD in nonmelanoma skin cancer. J Skin Cancer. 2011;2011:614097. doi:10.1155/2011/614097
- Massoumi R. Ubiquitin chain cleavage: CYLD at work. *Trends Biochem Sci.* 2010;35:392–399. doi:10.1016/j.tibs.2010.02.007
- Kloepper JE, Ernst N, Krieger K, et al. NF-κB activity is required for anagen maintenance in human hair follicles in vitro. *J Invest Dermatol.* 2014;134:2036–2038. doi:10.1038/jid.2014.82
- Tauriello DV, Haegebarth A, Kuper I, et al. Loss of the tumor suppressor CYLD enhances Wnt/β-catenin signaling through K63-linked ubiquitination of Dvl. *Mol Cell*. 2010;37:607–619. doi:10.1016/j.molcel.2010.01.035
- Rajan N, Elliott RJ, Smith A, et al. The cylindromatosis gene product, CYLD, interacts with MIB2 to regulate notch signalling. *Oncotarget*. 2014;5:12126–12140. doi:10.18632/oncotarget.2573
- Lim JH, Jono H, Komatsu K, et al. CYLD negatively regulates transforming growth factor-β-signalling via deubiquitinating Akt. *Nat Commun.* 2012;3:771. doi:10.1038/ncomms1776
- Rajan N, Elliott R, Clewes O, et al. Dysregulated TRK signalling is a therapeutic target in CYLD defective tumours. *Oncogene*. 2011;30:4243–4260. doi:10.1038/onc.2011.133
- Nagy N, Farkas K, Kemeny L, et al. Phenotype-genotype correlations for clinical variants caused by CYLD mutations. *Eur J Med Genet.* 2015;58:271–278. doi:10.1016/j.ejmg.2015.02.010
- Dubois A, Wilson V, Bourn D, et al. CYLD GeneticTesting for Brooke-Spiegler syndrome, familial cylindromatosis and multiple familial trichoepitheliomas. *PLoS Curr.* 2015;7. doi:10.1371/currents.eogt.45c4e63dd43d62e12228cc5264d6a0db

- 65. Hunstig F, Schulz S, Nieten I, et al. A case of Brooke-Spiegler syndrome with a novel mutation in the CYLD gene in a patient with aggressive non-Hodgkin's lymphoma. J Cancer Res Clin Oncol. 2016;142:845–848. doi:10.1007/s00432-015-2079-y
- 66. Tantcheva-Poor I, Vanecek T, Lurati MC, et al. Report of three novel germline CYLD mutations in unrelated patients with Brooke-Spiegler syndrome, including classic phenotype, multiple familial trichoepitheliomas and malignant transformation. *Dermatology*. 2016;232:30–37. doi:10.1159/000437303
- 67. Shiver M, Hughes M, Naylor M, et al. A novel CYLD gene mutation and multiple basal cell carcinomas in a patient with Brooke-Spiegler syndrome. *Clin Exp Dermatol.* 2016;41:98–100. doi:10.1111/ced.12669
- Pinho AC, Gouveia MJ, Gameiro AR, et al. Brooke-Spiegler Syndrome - an underrecognized cause of multiple familial scalp tumors: report of a new germline mutation. *J Dermatol Case Rep.* 2015;9:67–70. doi:10.3315/jdcr.2015.1208
- 69. Malzone MG, Campanile AC, Losito NS, et al. Brooke-Spiegler syndrome presenting multiple concurrent cutaneous and parotid gland neoplasms: cytologic findings on fine-needle sample and description of a novel mutation of the CYLD gene. *Diagn Cytopathol.* 2015;43:654–658. doi:10.1002/dc.23275
- Gao J, Huo L, Sun X, et al. The tumor suppressor CYLD regulates microtubule dynamics and plays a role in cell migration. *J Biol Chem.* 2008;283:8802–8809. doi:10.1074/jbc.M708470200
- Sima R, Vanecek T, Kacerovska D, et al. Brooke-Spiegler syndrome: report of 10 patients from 8 families with novel germline mutations: evidence of diverse somatic mutations in the same patient regardless of tumor type. *Diagn Mol Pathol.* 2010;19:83–91. doi:10.1097/PDM.0b013e3181ba2d96
- Cakmak Genc G, Dursun A, Nagy N, et al. Brooke-Spiegler syndrome: two patients from a Turkish family with multiple familial trichoepithelioma. *Am J Dermatopathol.* 2019;41:778–780. doi:10.1097/DAD.000000000001265
- Bowen S, Gill M, Lee DA, et al. Mutations in the CYLD gene in Brooke-Spiegler syndrome, familial cylindromatosis, and multiple familial trichoepithelioma: lack of genotype-phenotype correlation. *J Invest Dermatol.* 2005;124:919–920. doi:10.1111/ j.0022-202X.2005.23688.x
- 74. Saggar S, Chernoff KA, Lodha S, et al. CYLD mutations in familial skin appendage tumours. J Med Genet. 2008;45:298–302. doi:10.1136/jmg.2007.056127
- Wu JW, Xiao SX, Huo J, et al. A novel frameshift mutation in the cylindromatosis (CYLD) gene in a Chinese family with multiple familial trichoepithelioma. *Arch Dermatol Res.* 2014;306:857–860. doi:10.1007/s00403-014-1499-x
- 76. Grossmann P, Vanecek T, Steiner P, et al. Novel and recurrent germline and somatic mutations in a cohort of 67 patients from 48 families with Brooke-Spiegler syndrome including the phenotypic variant of multiple familial trichoepitheliomas and correlation with the histopathologic findings in 379 biopsy specimens. *Am J Dermatopathol.* 2013;35:34–44.
- Hongli J, Lifeng Z, Zhenzhen F, et al. Detection of grass carp reovirus (GCRV) with monoclonal antibodies. *Arch Virol.* 2014;159:649–655. doi:10.1007/s00705-013-1864-7
- Reuven B, Margarita I, Dov H, et al. Multiple trichoepitheliomas associated with a novel heterozygous mutation in the CYLD gene as an adjunct to the histopathological diagnosis. *Am J Dermatopathol.* 2013;35:445–447. doi:10.1097/ DAD.0b013e31827132af
- Hester CC, Moscato EE, Kazakov DV, et al. A new Cylindromatosis (CYLD) gene mutation in a case of Brooke-Spiegler syndrome masquerading as basal cell carcinoma of the eyelids. *Ophthalmic Plast Reconstr Surg.* 2013;29:e10–1. doi:10.1097/IOP.0b013e3182565c41

- 80. Ying ZX, Ma HQ, Liu Y, et al. A novel mutation of CYLD in a Chinese family with multiple familial trichoepithelioma. *J Eur Acad Dermatol Venereol.* 2012;26:1420–1423. doi:10.1111/ j.1468-3083.2011.04309.x
- Chen M, Liu H, Fu X, et al. Mutation analysis of the CYLD gene in two Chinese families with multiple familial Trichoepithelioma. *Australas J Dermatol.* 2011;52:146–147. doi:10.1111/j.1440-0960.2011.00763.x
- Kazakov DV, Vanecek T, Zelger B, et al. Multiple (familial) trichoepitheliomas: a clinicopathological and molecular biological study, including CYLD and PTCH gene analysis, of a series of 16 patients. *Am J Dermatopathol.* 2011;33:251–265. doi:10.1097/ DAD.0b013e3181f7d373
- Liang YH, Sun CS, Ye XY, et al. Novel substitution and frameshift mutations of CYLD in two Chinese families with multiple familial trichoepithelioma. *Br J Dermatol.* 2008;158:1156–1158. doi:10.1111/j.1365-2133.2008.08491.x
- Heinritz W, Grunewald S, Strenge S, et al. A case of Brooke-Spiegler syndrome with a new mutation in the CYLD gene. Br J Dermatol. 2006;154:992–994. doi:10.1111/j.1365-2133.2006.07142.x
- Zheng G, Hu L, Huang W, et al. CYLD mutation causes multiple familial trichoepithelioma in three Chinese families. *Hum Mutat*. 2004;23:400. doi:10.1002/humu.9231
- Salhi A, Bornholdt D, Oeffner F, et al. Multiple familial trichoepithelioma caused by mutations in the cylindromatosis tumor suppressor gene. *Cancer Res.* 2004;64:5113–5117. doi:10.1158/ 0008-5472.CAN-04-0307
- Poblete Gutierrez P, Eggermann T, Holler D, et al. Phenotype diversity in familial cylindromatosis: a frameshift mutation in the tumor suppressor gene CYLD underlies different tumors of skin appendages. *J Invest Dermatol*. 2002;119:527–531. doi:10.1046/ j.1523-1747.2002.01839.x
- Almeida S, Maillard C, Itin P, et al. Five new CYLD mutations in skin appendage tumors and evidence that aspartic acid 681 in CYLD is essential for deubiquitinase activity. *J Invest Dermatol.* 2008;128:587–593. doi:10.1038/sj.jid.5701045
- Oranje AP, Halley D, den Hollander JC, et al. Multiple familial trichoepithelioma and familial cylindroma: one cause! *J Eur Acad Dermatol Venereol.* 2008;22:1395–1396. doi:10.1111/j.1468-3083.2008.02648.x
- Young AL, Kellermayer R, Szigeti R, et al. CYLD mutations underlie Brooke-Spiegler, familial cylindromatosis, and multiple familial trichoepithelioma syndromes. *Clin Genet*. 2006;70:246–249. doi:10.1111/j.1399-0004.2006.00667.x
- Oiso N, Mizuno N, Fukai K, et al. Mild phenotype of familial cylindromatosis associated with an R758X nonsense mutation in the CYLD tumour suppressor gene. Br J Dermatol. 2004;151:1084–1086. doi:10.1111/j.1365-2133.2004.06231.x
- 92. Zhang G, Huang Y, Yan K, et al. Diverse phenotype of Brooke-Spiegler syndrome associated with a nonsense mutation in the CYLD tumor suppressor gene. *Exp Dermatol.* 2006;15:966–970. doi:10.1111/j.1600-0625.2006.00501.x
- 93. Farkas K, Deak BK, Sanchez LC, et al. The CYLD p.R758X worldwide recurrent nonsense mutation detected in patients with multiple familial trichoepithelioma type 1, Brooke-Spiegler syndrome and familial cylindromatosis represents a mutational hotspot in the gene. *BMC Genet*. 2016;17:36. doi:10.1186/s12863-016-0346-9
- Amaro C, Freitas I, Lamarao P, et al. Multiple trichoepitheliomas–a novel mutation in the CYLD gene. *J Eur Acad Dermatol Venereol*. 2010;24:844–846. doi:10.1111/j.1468-3083.2009.03497.x
- 95. Espana A, Garcia-Amigot F, Aguado L, et al. A novel missense mutation in the CYLD gene in a Spanish family with multiple familial trichoepithelioma. *Arch Dermatol.* 2007;143:1209–1210. doi:10.1001/archderm.143.9.1209

- 96. Zuo YG, Xu Y, Wang B, et al. A novel mutation of CYLD in a Chinese family with multiple familial trichoepithelioma and no CYLD protein expression in the tumour tissue. Br J Dermatol. 2007;157:818–821. doi:10.1111/j.1365-2133.2007.08081.x
- Ly H, Black MM, Robson A. Case of the Brooke-Spiegler syndrome. *Australas J Dermatol.* 2004;45:220–222. doi:10.1111/ j.1440-0960.2004.00101.x
- Wang FX, Yang LJ, Li M, et al. A novel missense mutation of CYLD gene in a Chinese family with multiple familial trichoepithelioma. *Arch Dermatol Res.* 2010;302:67–70. doi:10.1007/s00403-009-1003-1
- 99. Nagy N, Farkas K, Kinyo A, et al. A novel missense mutation of the CYLD gene identified in a Hungarian family with Brooke-Spiegler syndrome. *Exp Dermatol.* 2012;21:967–969. doi:10.1111/exd.12040
- 100. Huang TM, Chao SC, Lee JY. A novel splicing mutation of the CYLD gene in a Taiwanese family with multiple familial trichoepithelioma. *Clin Exp Dermatol.* 2009;34:77–80. doi:10.1111/j.1365-2230.2008.02870.x
- 101. Nasti S, Pastorino L, Bruno W, et al. Five novel germline function-impairing mutations of CYLD in Italian patients with multiple cylindromas. *Clin Genet*. 2009;76:481–485. doi:10.1111/ j.1399-0004.2009.01259.x
- 102. Kazakov DV, Schaller J, Vanecek T, et al. Brooke-Spiegler syndrome: report of a case with a novel mutation in the CYLD gene and different types of somatic mutations in benign and malignant tumors. *J Cutan Pathol.* 2010;37:886–890. doi:10.1111/j.1600-0560.2010.01511.x
- 103. Schmidt A, Schmitz R, Giefing M, et al. Rare occurrence of biallelic CYLD gene mutations in classical Hodgkin lymphoma. *Genes Chromosomes Cancer*. 2010;49:803–809.
- 104. Kacerovska D, Szep Z, Kollarikova L, et al. A novel germline mutation in the CYLD gene in a Slovak patient with Brooke-Spiegler syndrome. *Cesk Patol.* 2013;49:89–92.
- 105. Firth HV, Richards SM, Bevan AP, et al. DECIPHER: database of chromosomal imbalance and phenotype in humans using ensembl resources. *Am J Hum Genet*. 2009;84:524–533. doi:10.1016/j. ajhg.2009.03.010
- 106. Nagy N, Rajan N, Farkas K, et al. A mutational hotspot in CYLD causing cylindromas: a comparison of phenotypes arising in different genetic backgrounds. *Acta Derm Venereol*. 2013;93:743–745. doi:10.2340/00015555-1590

- 107. Hu G, Onder M, Gill M, et al. A novel missense mutation in CYLD in a family with Brooke-Spiegler syndrome. J Invest Dermatol. 2003;121:732–734. doi:10.1046/j.1523-1747.20 03.12514.x
- 108. Pap EM, Farkas K, Szell M, et al. Identification of putative phenotype-modifying genetic factors associated with phenotypic diversity in Brooke-Spiegler syndrome. *Exp Dermatol.* 2020;29:1017–1020. doi:10.1111/exd.14161
- 109. Danis J, Kelemen E, Rajan N, et al. TRAF3 and NBR1 both influence the effect of the disease-causing CYLD(Arg936X) mutation on NF-κB activity. *Exp Dermatol.* 2021. doi:10.1111/ exd.14365
- 110. Baden HP. Cylindromatosis simulating neurofibromatosis. N Engl J Med. 1962;267:296–297. doi:10.1056/NEJM196208092670608
- 111. Huang Y, Cai C, Ren L, et al. Marie Unna hereditary hypotrichosis accompanied by multiple familial trichoepithelioma in a Chinese family. *J Dermatol.* 2019;46:413–417. doi:10.1111/ 1346-8138.14811
- 112. Dubois A, Rajan N. CYLD cutaneous syndrome. In: Adam MP, Ardinger HH, Pagon RA, editors. *GeneReviews((R))*. Seattle: University of Washington, Seattle Copyright 1993–2020; 1993.
- 113. Saunders H, Tucker P, Saurine T, et al. Pedigree of multiple benign adnexal tumours of Brooke-Spiegler type. *Australas J Dermatol.* 2003;44:144–148. doi:10.1046/j.1440-0960.20 03.00663.x
- 114. Rajan N, Trainer AH, Burn J, et al. Familial cylindromatosis and Brooke-Spiegler syndrome: a review of current therapeutic approaches and the surgical challenges posed by two affected families. *Dermatol Surg.* 2009;35:845–852. doi:10.1111/j.1524-4725.2009.01142.x
- 115. Danilenko M, Stamp E, Stocken DD, et al. Targeting tropomyosin receptor kinase in cutaneous CYLD defective tumors with pegcantratinib: the TRAC randomized clinical trial. *JAMA Dermatol.* 2018;154:913–921. doi:10.1001/jamadermatol.2018.1610
- Dubois A, Hodgson K, Rajan N. Understanding inherited cylindromas: clinical implications of gene discovery. *Dermatol Clin*. 2017;35(1):61–71. doi:10.1016/j.det.2016.08.002

The Application of Clinical Genetics

Dovepress

Publish your work in this journal

The Application of Clinical Genetics is an international, peerreviewed open access journal that welcomes laboratory and clinical findings in the field of human genetics. Specific topics include: Population genetics; Functional genetics; Natural history of genetic disease; Management of genetic disease; Mechanisms of genetic disease;

Counselling and ethical issues; Animal models; Pharmacogenetics; Prenatal diagnosis; Dysmorphology. The manuscript management system is completely online and includes a very quick and fair peer-review system, which is all easy to use. Visit http://www.dovepress. com/testimonials.php to read real quotes from published authors.

Submit your manuscript here: https://www.dovepress.com/the-application-of-clinical-genetics-journal