Original Article

Radiography Finding in the Jaws in Children Taking Bisphosphonate

Moeini M MD¹, Moeini M MD², Lotfizadeh N MD³, Alavi M MD⁴

- 1. Resident of Oral and Maxillofacial Radiology, Faculty of Dentistry, Shahid Sadoughi University of Medical Science and Health Services, Yazd, Iran.
- 2. Dentist, Esfahan, Iran.
- 3. Dentist, Tehran, Iran.
- 4. Student, Faculty of Dentistry, Shahid Sadoughi University of Medical Science and Health Services, Yazd, Iran.

Received: 28July2013 Accepted: 28August 2013

Abstract

Background

Bisphosphonates inhibit osteoclasts, prevent bone resorption and decrease bone turnover. This study examined radiography finding in bisphosphonate-associated osteonecrosis of jaws.

Materials and Methods

This is a retrospective series of 12 clinically diagnosed patients between 7 to 21 year old (average 13 years). They required emergency dental conditions requiring management by dentist: non healing extraction sockets and pain of bone exposure. The panoramic radiography and cone beam computed tomography was performed to assess the problem.

Thickening of the lamina dura was observed in 7 patients (58.3 %). But full-thickness sclerosis was seen in 6 patients (50 %). Sclerotic changes in the mandibular canal were noted in 3 patients (25 %). 5 patients (41.6 %) had poorly healing or non-healing of socket in (22.2 %) to the health principle of the school of the s

4 people (33.3 %) had widening of periodontal ligament (PDL) space and osteolysis.

Sequestra were seen in 3 persons (25 %). Finally in 2 children (16.6 %) were found oroantral fistula. Only one child (8.3 %) had thickening of soft tissue mid periosteal reaction.

Results

Most patients had some degree of osteosclerosis, especially in the area of alveolar bone. Thickening of the lamina dura was also seen in children. Other findings include: osteolysis, sequestra, periosteal new bone formation, widening of PDL,soft tissue thickening, non healing extraction sockets, oroantral fistula and periapical lucencies (P-value < 0.05).

Conclusion

Common radiographic features in patients taking bisphosphonate, was osteosclerosis. This sclerosis had different views that thickening of the lamina dura and alveolar crest were most common.

Keywords

Osteonecrosis; Jaw; Radiography; Thalassemia

Corresponding author:

Alavi M MD, Student, Faculty of Dentistry, Shahid Sadoughi University of Medical Science, Yazd, Iran. Email:Maryam_aalavi@yahoo.com.

Introduction

Bisphosphonates are drugs that are used for the following diseases such as: osteoporosis, Paget's disease, osseous metastases, osteogenesis imperfecta, thalassemia major, and multiple myeloma,

rheumatoid arthritisand malignancy-related hypercalcemia (1, 2, 3, and 4). The bisphosphonates inhibit osteoclasts, inhibit bone resorption and decrease bone turnover (5, 6, 7, 8, 9). In 2002, the relationship between osteonecrosis of the jaw and

bisphosphonates was proved (10, 11, and 12). These patients often complain about painful bone exposure and non healing extraction socket (13, 14, 15, 16). Nowadays due to the increasing incidence of malignancies and increasing the bisphosphonates, side effects of these drugs should be further. Bisphosphonate-associated investigated osteonecrosis of jaws (BOJ)is diagnosed through: clinical examination of the patient's mouth and radiography because these patients have problem in healing postsurgical intervention and biopsy site (17, 18). So radiography and radiographic findings has great role in BOJ diagnosis. In this study we investigated all of radiographic findings in BOJ.

Common radiographic features are "osteosclerosis" (sclerosing of the alveolar margin and thickening of the lamina dura). In more sever patients higher degrees of sclerosis were seen, which were very similar to osteopetrosis. "Narrowing of the inferior alveolar canal" was seen in large lesions. Other radiographic findings with lower incidence are: osteolysis, periosteal reaction, oroantral fistula, sequestra, periapical lucency and swelling soft tissue. To our knowledge, few papers have been published about radiographic findings of BOJ.

Materials and Methods

In this study we assess 12 children taking bisphosphonates (in Esfahan city, Iran) who had osteonecrosis of the jaws (from April 2012 until May 2013) and were diagnosed clinically. These patients received bisphosphonate therapyand meanwhile they required emergency dental conditions: non healing extraction sockets, pain of bone exposure, infection difficult to manage with conventional treatment which was requiring management by dentist. So the panoramic radiography and cone beam computed tomography (CBCT) was taken to findingthe reasons. Two radiologists reviewed the imaging of the jaws.

Results

Nine patients were women. All of patients had prostate thalassemia major. The age range of the patients (at the first time seen by a dentist) was between 7 to 21 year old (average, 13 years). The mandible was the clinical site of involvement in 9 patients (75 %), and the maxilla was involved in 3 patients (25 %). All patients in our study had some degree of BOJ. Most of them were involved in alveolar margin. Thickening of the lamina dura was observed in 7 patients (58.3 %). But full-thickness sclerosis was seen in 6 patients (50 %). Sclerotic changes in the mandibular canal were noted in 3 patients (25 %). 5 patients (41.6 %) had poorly healing or non-healing of socket in extracted tooth

and periapical lucencies. 4 people (33.3 %) had widening of periodontal ligament (PDL) space and osteolysis. Sequestra were seen in 3 persons (25 %). Finally in 2 children (16.6 %) were found oroantral fistula. Only one child (8.3 %) had thickening of soft tissue associated with periosteal reaction.

Radiographic Findings

Common radiographic features were "osteosclerosis" (sclerosing of the alveolar margin and thickening of the lamina dura) similar to the study by Marx et al (19) (figure 1). Usually sizes of bone defects are larger than clinical lesions. In more advanced patients were seen higher degrees of sclerosis (figure 2, 3), which were very similar to osteopetrosis. In large lesions was seen "narrowing of the inferior alveolar canal". We think that generalized nature of BOJ help radiologist to recognize these lesions from localized reactive sclerosis around the inflammatory center.

Other radiographic findings with lower incidence are: "osteolysis", "periosteal reaction", "oroantral fistula", "sequestra", "periapical lucency" and "swelling soft tissue". To our knowledge, few papers have been presented about radiographic findings of BOJ. Most authors described lytic degenerative changes, sequestra and swelling soft tissue. Until Marx et al. mentioned sclerotic change in jaws (19).

Differential diagnoses for osteoradionecrosis, chronic sclerotic osteomyelitis, metastatic carcinoma, Paget's disease osteopetrosis. In osteoradionecrosis, patient always has a history of radiotherapy and the borders of these lesions in radiographic feature have poorly defines.Chronic sclerotic osteomyelitis has several radiologic hallmarks: sequestra, periosteal reaction, sclerosis and bone expansion. Metastases often occur in the posterior mandible that formsmultiple lytic lesions except prostate and breast metastatic cancers which can be sclerotic. On the otherPaget's disease has bone expansion and coarse trabecular.

We can define superimposed infection on BOJ by radiographic view. Also it can be used for staging of BOJ (17).

CT scan especially CBCT has highest sensitivity than panoramic radiography the swelling soft tissue, periosteal reaction and sequestra are easierdiagnosed by CT (17, 20).

Finally, the main limitation of our study was low number of patients. We suggest that in future studies have larger samples.

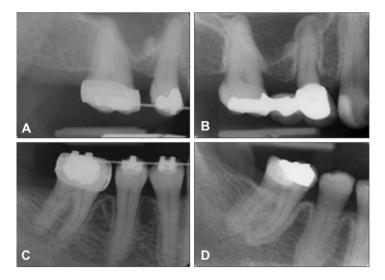

Figure 1. Periapical radiographs of a woman, showing generalized osseous sclerosis of uniform thickness involving the cortical plate and lamina dura. A and C radiographs shows the pre-bisphosphonate therapy condition of the cortical plates and the lamina dura. B and D radiographs shows thickening of the cortical plate and lamina dura after 2 years bisphosphonate therapy. No clinical signs and symptoms were established at this initial stage.

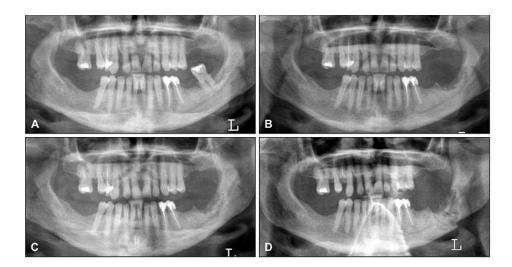

Figure 2.

A = Panoramic radiograph of a woman with breast cancer treated with zoledronate who presented with a painful tooth # 37.

B = Panoramic radiograph after 7 months, showing non healing extraction site in the left posterior mandible, absence of bone remodeling and sclerotic bone changes of the body of the mandible.

C = Panoramic radiograph after 9 months demonstrates a nonhealing extraction site in the left posterior mandible with progressive sclerosis of the left body and angle of the mandible with encroachment on the left mandibular canal.

D = Panoramic radiograph after 19 months with intervening curettage, demonstrates progression of sclerosis to pathologic fracture of the mandible.

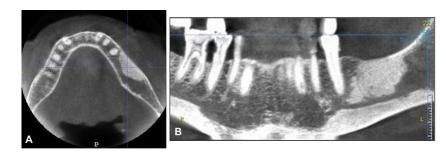

Figure 3.

A = Axial images of the mandible obtained with CBCT unit showing thickening of cortical plate and focal region of medullary bone density on the left body of mandible, the overlying mucosa is clinically intact.

B = Two-dimensional multiplanar reconstruction image showing the vertical dimension of the region of osteosclerosis and the relationship with mandibular canal.

Discussion

In normal bone, there is a balance between bone formation and resorption. Bisphosphonates are drugs that reduce bone resorption by inhibiting osteoclasts. BOJ is a known health crisis that is due to bisphosphonate use.

Specific clinical evidence to determine is bone exposure with or without pain and history of bisphosphonates usage. In these patients biopsy should be avoided. Since these patients have a fundamental problem in bone repair, biopsy is recommended only when they are suspected to metastasis.

It should be noted that BOJ can occur long time after the treatment with bisphosphonates. Bisphosphonates skeletal half-life is 12 years. Themechanism of BOJ is very similar to osteopetrosis since it has a defect in bone resorption too. Clinical effects of osteopetrosis in jaws are like to BOJ such as problem in healing and infection of jaws after dental procedures.

Betweenall bones of the body, jaws bones (maxilla and mandible) are more sensitive to the effects of bisphosphonates because they have high bone turnover. A few examples of the BOJare reported out of the oral cavity.

BOJ diagnosis is based on clinical principles: clinical examination, radiography and history of bisphosphonate use.

Conclusion

Common radiographic features in patients (children) taking bisphosphonate, was osteosclerosis. This sclerosis had different views than thickening of the lamina dura and alveolar crest in jaws were most common.

Acknowledgment

The authors wish to thank Dr. Azam Hashemi, Dr. Fatemeh Ezoddini Ardakani, Mr.Hadi Zare-

Zardini, Dr. James Olutayo, Dr. Jimoh Olubanwo, Dr. Agbaje, Dr. Reinhilde Jacobs, Dr. Vicky Verhaeghe, Dr. Filip Vande Velde, and Dr. Frans Vinckier for help in preparing this article.

Conflict of Interest

The authors have no conflict of interest.

References

1.Takagi Y, Sumi Y, Harada A. Osteonecrosis associated with short-term oral administration of bisphosphonate. J Prosthet Dent. 2009; 101(5): 289-92.

2.Bagan J, Scully C, Sabater V, Jimenez Y. Osteonecrosis of the jaws in patients treated with intravenous bisphosphonates (BRONJ): A concise update. Oral Oncol. 2009; 45(7): 551-4.

3. Sparidans RW, Twiss IM, Talbot S. Bisphosphonates in bone diseases. Pharm World Sci. 1998; 20(5): 206-13.

4.Junquera L, Gallego L, Pelaz A, Olay S. Oral bisphosphonates-associated osteonecrosis in rheumatoid arthritis. Med Oral Patol Oral Cir Bucal. 2009; 14(6): 292-4.

5.Pennisi P, Pizzarelli G, Spina M, Riccobene S, Fiore CE. Quantitative ultrasound of bone and clodronate effects in thalassemia-induced osteoporosis. J Bone Miner Metab. 2003; 21(6): 402-8

6.Schettini F, Mele M, De Mattia D, Falcone G, D'Addabbo A. Bone metabolism in thalassemia major. J Pediatr. 1987; 111(1): 158.

7.Katz K, Horev G, Goshen J, Tamary H. The pattern of bone disease in transfusion-dependent thalassemia major patients. Isr J Med Sci.1994; 30(8): 577-80.

8.orabito N, Lasco A, Gaudio A, Crisafulli A, Di Pietro C, Meo A, et al. Bisphosphonates in the treatment of thalassemia-induced osteoporosis. Osteoporos Int.2002; 13(8): 644-9.

- 9.Gilfillan CP, Strauss BJ, Rodda CP, Bowden DK, Kean AM, Obaid M, et al. A randomized, double-blind, placebo-controlled trial of intravenous zoledronic acid in the treatment of thalassemia-associated osteopenia. Calcif Tissue Int. 2006; 79(3): 138-44.
- 10.Reiriz AB, De Zorzi PM, Lovat CP. BISPHOSPHONATES AND OSTEONECROSIS OF THEJAW: A CASE REPORT. CLINICS.2008; 63(2): 281-4.
- 11. Passeri LA, Bértolo MB, Abuabara A. Bisphosphonate-related osteonecrosis of the jaws. Rev Bras Reumatol. 2011; 51(4): 401-3, 407.
- 12.Epstein MS, Wicknick FW, Epstein JB, Berenson JR, Gorsky M. Management of bisphosphonate-associated osteonecrosis: pentoxifylline and tocopherol in addition to antimicrobial therapy. An initial case series. Oral Surg Oral Med Oral Pathol Oral Radiol Endod. 2010; 110(5): 593-6.
- 13.Ruggiero SL, Drew SJ. Osteonecrosis of the jaws and bisphosphonate therapy. JDent Res 2007; 86(11): 1013–21.
- 14.Santini D, Vespasiani Gentilucci U, Vincenzi B, Picardi A, Vasaturo F, La Cesa A, et al. The antineoplastic role of bisphosphonates: from basic research to clinical evidence. Ann Oncol. 2003; 14(10): 1468-76.
- 15.Hortobagyi GN, Theriault RL, Porter L, Blayney D, Lipton A, Sinoff C, et al. Efficacy of pamidronate

- in reducing skeletal complications in patients with breast cancer and lytic bone metastases. Protocol 19 Aredia Breast Cancer Study Group. N Engl J Med. 1996; 335(24): 1785-91.
- 16. Van den Wyngaert T, Huizing MT, Vermorken JB. Bisphosphonates and osteonecrosis of the jaw: cause and effect or a post hoc fallacy? Ann Oncol. 2006; 17(8): 1197-204.
- 17.Phal PM, Myall RW, Assael LA, Weissman JL. Imaging findings of bisphosphonate-associated osteonecrosis of the jaws. AJNR Am J Neuroradiol. 2007; 28(6): 1139-45.
- 18.Expert panel recommendations for the prevention, diagnosis, and treatment of osteonecrosis of the jaws. LDA J. 2005; 64(3): 21-4.
- 19.Marx RE, Sawatari Y, Fortin M, Broumand V. Bisphosphonate-induced exposed bone osteonecrosis/osteopetrosis) of the jaws: risk factors, recognition, prevention, and treatment. J Oral Maxillofac Surg. 2005; 63(11): 1567-75.
- 20.Olutayo J, Agbaje JO, Jacobs R, Verhaeghe V, Velde FV, Vinckier F. Bisphosphonate Related Osteonecrosis of the Jaw Bone: Radiological Pattern and the Potential Role of CBCT in Early Diagnosis.J Oral Maxillofac Res.2010; 1(2): 1-9.