

# Spinal abscess in a patient with undiagnosed Gerbode defect: a case report

#### Yuen Wei Liao 💿 , Bode Ensam 💿 \*, Aaditya Kodamanchile, and Simon Duckett

Department of Cardiovascular Medicine and Science, University Hospitals of North Midlands, Newcastle Road, Stoke-on-Trent ST4 6QG, UK

Received 2 February 2021; first decision 2 March 2021; accepted 23 August 2021; online publish-ahead-of-print 15 September 2021

Background	Gerbode defect (GD) is a rare cardiac defect in which an abnormal communication occurs between the left ven- tricle and right atrium. The aetiology is usually congenital but acquired defects can occur.
Case summary	We report on a 47-year-old male with atrioventricular block prior to decompression of an epidural abscess extending from the skull base to the 7th thoracic vertebrae. Following positive blood cultures for <i>Staphylococcus aureus</i> , a transoesophageal echocardiogram performed revealed a small GD with associated endocarditis. In our case, the defect was small and there was no evidence of heart failure, there was little guidance or literature available on how to best manage our patient. A multidisciplinary decision was taken to treat the endocarditis medically and to not close the defect in the acute setting. He recovered well and did not suffer any further cardiac complications. A repeat transthoracic echocardiogram did not reveal any evidence of endocarditis.
Conclusion	Gerbode defects are rare but have been known to increase the risk of developing endocarditis. It is important to have a high clinical suspicion of endocarditis in patients with evidence of conduction disorders and systemic infection.
Keywords	Gerbode defect • Infective endocarditis • Complete heart block • Epidural abscess • Inherited cardiac conditions • Case report

#### Learning points

- Have high index of suspicion for endocarditis in patients with evidence of conduction disorders with systemic infection.
- Important to look for abnormal left ventricle to right atrium communications on echocardiography in patients with suspected endocarditis.
- Patients should be followed up regularly to monitor the defect and to assess for complications.

## Introduction

A Gerbode defect (GD) is an abnormal communication between the left ventricle and right atrium. Gerbode defect was first described in an autopsy report in 1838<sup>1</sup> and further investigated by Thurnam<sup>1</sup> in 1838, Buhl<sup>2</sup> in 1857, and Hillier<sup>3</sup> in 1859. It was eventually named after the surgeon Frank Gerbode who published a case series of successful surgical repairs in five patients.<sup>4</sup>

Congenital GD are extremely rare and only account for <1% of all congenital heart disorders.<sup>5</sup> Acquired GD can be present following

<sup>\*</sup> Corresponding author. Tel: 01216272000, Email: bode.ensam@nhs.net

Handling Editor: Anastasia Egorova

Peer-reviewers: Rizwan Ahmed and A. Shaheer Ahmed

Compliance Editor: Max Sayers

Supplementary Material Editor: Nida Ahmed

<sup>©</sup> The Author(s) 2021. Published by Oxford University Press on behalf of the European Society of Cardiology.

This is an Open Access article distributed under the terms of the Creative Commons Attribution-NonCommercial License (https://creativecommons.org/licenses/by-nc/4.0/), which permits non-commercial re-use, distribution, and reproduction in any medium, provided the original work is properly cited. For commercial re-use, please contact journals.permissions@oup.com

prior cardiac surgery,<sup>6</sup> myocardial infarction,<sup>7</sup> trauma,<sup>8</sup> or associated with endocarditis.<sup>9</sup> Due to the advancement of imaging modalities and increase in awareness amongst clinicians, more acquired GD are being identified in patients.

Here, we describe an atypical presentation of GD associated with infective endocarditis in a patient with conduction abnormalities. Following a comprehensive review of the literature, we have not been able to identify any cases published in which GD was detected in this context.

# Timeline

Time	Event
Day 0	Presentation to emergency department with acute
	onset lower limb weakness, pyrexia, and lower back
	pain.
	Magnetic resonance imaging of spine: collection in anter-
	ior and posterior epidural space causing compression of thecal sac.
	Electrocardiogram (ECG) prior to surgery revealed
	complete atrioventricular (AV) dissociation prior to
	surgery however ventricular rate was not impaired.
	Urgent cervicothoracic decompression and washout performed.
	Patient was noted to be bradycardic post-surgery with
	ECG again revealing complete AV dissociation and
	started on noradrenaline.
Day 1	Admission to the intensive care unit (ICU).
Day 3	Blood cultures taken on admission and pus obtained
	during surgery both positive for Staphylococcus aureus
	and patient started on extended course of antibiotics.
Day 17	Transoesophageal echocardiogram revealed an abnor-
	mal communication between the left ventricle and the
	right atrium with an associated small vegetation.
Day 38	Transthoracic echocardiogram repeated to assess for
	endocarditis. Previous vegetation was not appreciated
	on the scan.
Day 49	Completion of antibiotic therapy.
	No further positive blood cultures.
Day 55	Discharge from ICU and transferred to the orthopaedic
	rehab ward.
Day 83	No further episodes of cardiac rhythm abnormality.
	Discharged from hospital to spinal rehab facility.

## **Case presentation**

A 47-year-old male with no cardiovascular history presented to the emergency department with acute onset lower limb weakness. He had a 3-day history of being unwell with pyrexia, rigours, lethargy, supra-pubic discomfort, and bilateral flank pain. Upon arrival, he had a blood pressure of 147/68 mmHg and tachycardic at 125 beats per minute (b.p.m.). His was tachypnoeic at 24 breaths a minute and pyrexial with a temperature of 39.4°C. On examination, he had tenderness over the lumbar spine with reduction of power (2/5) in the proximal lower limbs. There was absence of anal tone on digital rectal examination and he failed a tug test when a catheter was inserted due to urinary retention. His heart sounds were normal with no murmurs appreciated. There was no evidence of splinter haemorrhages, Janeway lesions, or Osler nodes.

Bloods on admission showed raised inflammatory markers, hence a set of blood cultures were obtained. The electrocardiogram (ECG) obtained on admission (*Figure 1A*) shows sinus tachycardia with a ventricular rate of 125 b.p.m. with a normal cardiac axis, PR interval, QT and QTc intervals, and QRS duration. Given the neurological findings, a magnetic resonance imaging spine (*Figure 2*) was performed for suspected cord compression. This revealed a collection in both the anterior and posterior epidural space causing compression of the thecal sac. Post-contrast imaging performed confirmed an enhancing epidural abscess extending from the skull base to the 7th thoracic vertebrae. The brain parenchyma was unremarkable with no identifiable abnormality.

An ECG performed prior to surgery (*Figure 1B*) revealed complete atrioventricular (AV) dissociation (3rd degree AV block). However, the resulting ventricular rate was 75 b.p.m. and the QRS was narrow (<100 ms) in duration. As the ventricular rate was normal, no specific intra-operative precautions were taken at this point. The patient underwent urgent cervicothoracic decompression and washout of cervical vertebrae 6 to thoracic vertebrae 5. Pus obtained during surgery was sent for microscopy, culture, and sensitivity.

Post-spinal surgery, he was still in complete AV dissociation but now bradycardic (*Figure 1C*) in the intensive care unit (ICU) and was started on noradrenaline. Due to this change, the cardiology team was contacted to review the patient. Our choice for chronotropic support would have been isoprenaline. However, our colleagues in the intensive care setting were not as familiar with this and felt more comfortable with noradrenaline titration. As the heart rate improved with low-dose noradrenaline and the blood pressure was not compromised, the cardiology and ICU team felt that a temporary pacing wire was not required at that point. The patient remained on a cardiac monitor in ICU with close monitoring from the cardiology team. Given the lack of cardiac history, the initial working diagnosis was autonomic dysreflexia (AD).

An infective haematogenous spread was suspected as *Staphylococcus aureus* was grown from peripheral blood cultures and pus obtained during spinal surgery. There was no obvious bacterial entry point identified on inspection of the patient, however a formal dental check was not performed. Given the evidence of heart block pre- and post-surgery, the source of infection was suspected to be from the heart. A transoesophageal echocardiogram performed revealed evidence of GD associated with small vegetation measuring  $4.0 \times 7.0 \text{ mm}$  (*Figure 3*, *Videos 1 and 2*) Both atria were mildly dilated but bi-ventricular size and function were normal. There were no additional valve lesions observed and no evidence of an aortic root abscess.

The patient was discussed at the infective endocarditis multidisciplinary meeting, the decision was made to treat with IV antibiotics and not close the GD in the acute setting. At the time of discussion, the

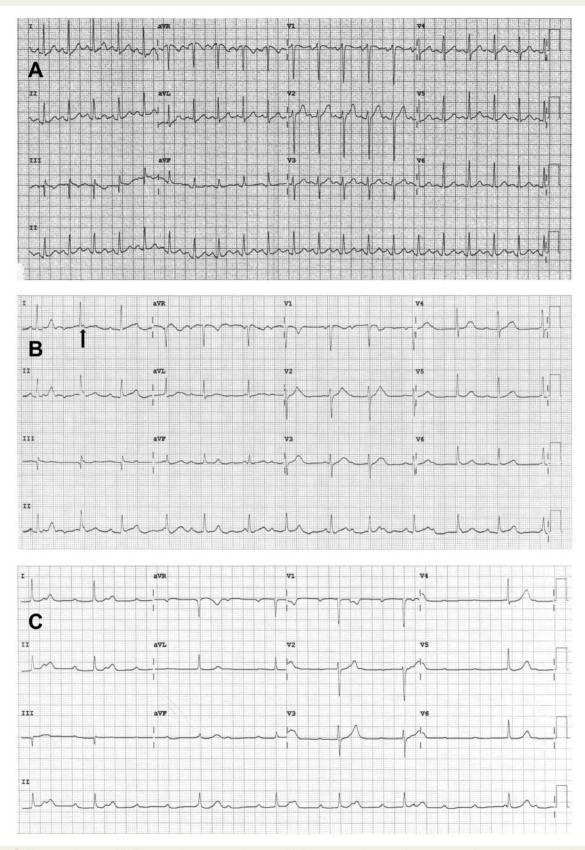

**Figure I** Electrocardiogram. (A) Electrocardiogram on admission. (B) Pre-surgery electrocardiogram—complete atrioventricular dissociation (arrow demonstrating atrial activity within the QRS complex). (C) Post-surgery electrocardiogram—3rd degree atrioventricular block, bradycardia and narrow QRS duration.

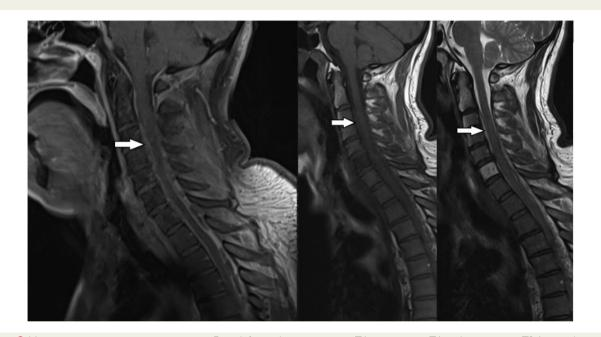

Figure 2 Magnetic resonance imaging spine images. From left to right: post-contrast T1, pre-contrast T1, and pre-contrast T2 (arrow demonstrating epidural abscess).

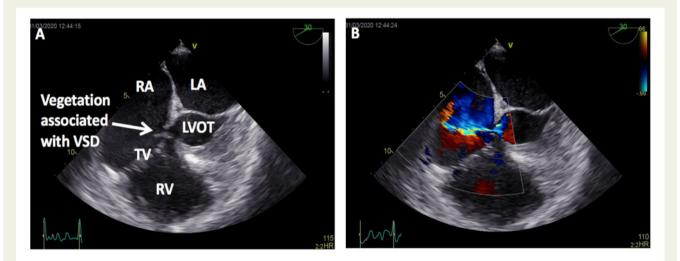

**Figure 3** Transoesophageal echocardiogram images. (A) Ventricular septal defect from left ventricular outflow tract to right atrium with an associated vegetation. (B) Colour flow imaging showing high velocity jet from left ventricular outflow tract into right atrium consistent with a Gerbode ventricular septal defect. LA, left atrium; LVOT, left ventricular outflow tract; RA, right atrium; RV, right ventricle; TV, tricuspid valve; VSD, ventricular septal defect.

patient was recovering from surgery in ICU with significant paralysis of the lower limbs. Furthermore, the shunt size was small with no ventricular chamber enlargement or reduction in systolic function. A positron emission tomography–computed tomography was not performed as the patient had clear vegetations associated with the GD and no pacing wires inserted. However, it would have been beneficial if the source of infection was unclear. He received IV Vancomycin for 46 days while recovering from spinal surgery. The vegetation was not seen on transthoracic echocardiogram (*Figure 4*, *Video 3*) performed 35 days post-antibiotic initiation. There were no further positive blood cultures and no murmur was heard. Intermittent periods of sinus rhythm with normal AV conduction were noted whilst being monitored in ICU and this was confirmed and sustained during recovery. Electrocardiogram 2 months' post-surgery demonstrated a sinus tachycardia with no further episodes of complete heart block noted.

The patient was discharged from hospital after 83 days and is currently receiving rehabilitation in the local spinal rehab unit due to persistent lower limb weakness.

Our patient remains severely debilitated and disabled. He has been referred to the regional adult congenital heart disease (ACHD) team for long-term follow-up to monitor the defect and if he develops any symptoms of heart failure. We have deferred the decision to close is

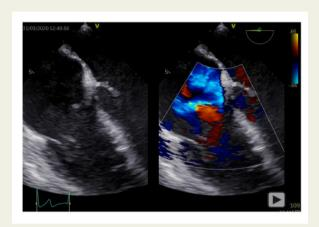

**Video I** Transoesophageal echocardiogram: simultaneous 2D (left) and colour Doppler (right) apical four-chamber view at 0° demonstrating colour flow communications from left ventricle to right atrium with associated vegetation.

defect pending his neurological recovery. If surgery were to be performed, he would almost certainly require permanent pacing as the conduction defect would likely be exacerbated by surgery.

#### Discussion

Gerbode defects can be classified depending on the position of the defect in relation to the tricuspid valve (TV) (*Figure 5*). Type I defects

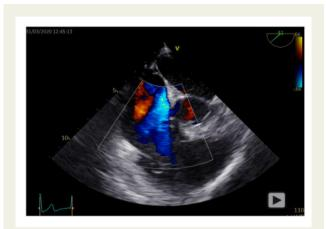

Video 2 Transoesophageal echocardiogram: colour Doppler (right) aortic valve short-axis view at 41° demonstrating colour communication from left ventricle to right atrium.

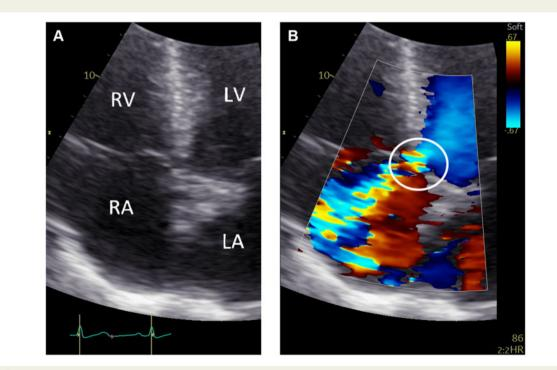

Figure 4 Transthoracic echocardiogram: Simultaneous 2D (A) and colour Doppler (B) focused apical four-chamber view demonstrating colour flow communication from left ventricle to right atrium (circled). LA, left atrium; LV, left ventricle; RA, right atrium; RV, right ventricle.

are defects located above the TV in the AV component of the membranous septum. Type II defects are located below the TV and occurs via a perimembranous ventricular septal defect.<sup>10</sup> This is almost always associated with a malformed TV. In rare cases, there can be both supravalvular and infravalvular defects are present, this is a type III defect.<sup>11</sup>

A review in 2015 found that acquired GD are more common in males (68%) with an average age of diagnosis is 49 years.<sup>12</sup> Furthermore, it showed that the incidence of Type I defect was the highest at 76%, followed by Type II at 16% and Type III defect at only at 8%.<sup>12</sup> The spectrum of clinical presentations in patients with GD can range from minimal symptoms to severe heart failure. Those presenting with symptoms may complain of chest pain, effort intolerance, or palpitations<sup>13</sup> and may have features consistent with right heart failure or pulmonary artery hypertension, due to shunting of blood from the left ventricle to the right atrium.

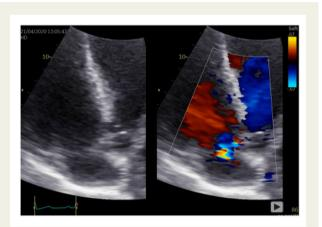

**Video 3** Transthoracic echocardiogram: simultaneous 2D (left) and colour Doppler (right) focused apical four-chamber view demonstrating colour flow communication from left ventricle to right atrium.

Our patient had a Type I GD. It is likely to be a congenital defect due to its small size and the lack of involvement of other structures. The small size of the defect would also make it unlikely to cause any symptoms but would be a site for infection. There are no specific recommendations on the management of GD found in the 2015 European Society of Cardiology guidelines on infective endocarditis, the 2018 American College of Cardiology/American Heart Association guidelines on the management of ACHD, or the 2020 European Society of Cardiology (ESC) Guidelines for the management of ACHD.

The consensus available in current literature regarding the decision for treatment of GD is mainly based on symptoms. Asymptomatic GD are normally detected incidentally on echocardiogram and can be managed conservatively with regular follow-up.<sup>14</sup> However, some have argued that all GD should be closed surgically as they rarely close spontaneously<sup>15</sup> and there is an increased risk of developing endocarditis. Surgical closure of GD has been the traditional approach with favourable outcomes.<sup>16</sup> When surgery is performed, a suture repair may be sufficient in small GD and patch repair employed in moderate to large defects.<sup>14</sup> A surgical approach is also the preferred method in specific scenarios like infective endocarditis, as a percutaneous device cannot be implanted during active infection.<sup>15</sup>

Given the extensive damage to our patient's spinal cord, it was not unreasonable for our initial suspicion for the intermittent AV block to be due to AD. Cardiac rhythm abnormalities post spinal cord injury is not completely understood but is thought to be caused by a loss of supraspinal sympathetic control and increased parasympathetic cardiac control.<sup>17</sup> In AD, a peripheral afferent stimulus below the level of the lesion triggers a cascade of events which eventually leads to an increase in parasympathetic activity resulting in brady or tachyarrhythmias. However, despite the many peripheral stimuli he would have received on ICU, there were no further episodes of bradyarrhythmia. There were also no autonomic abnormalities seen in other organ systems.

With the vegetation located so close to the AV node, it is likely that the mechanism of the AV block is due to oedema associated

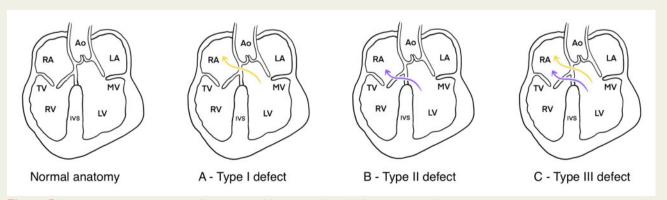

**Figure 5** Illustration demonstrating the different types of Gerbode defects. (A) Supravalvular defect. In some papers, this is known as a direct defect because blood is shunted directly from the left ventricle to the right atrium. (B) Infravalvular defect. This is known as an indirect defect as blood is first shunted from the left ventricle to the right ventricle before entering the right atrium. (C) Combination of both infravalvular and supravalvular shunts. AO, aorta; IVS, interventricular septum; LA, left atrium; LV, left ventricle; MV, mitral valve; RA, right atrium; RV, right ventricle; TV, tricuspid valve.

with endocarditis. It is very difficult, maybe even impossible, for us to say for certain if the intermittent AV block was caused by AD or endocarditis or perhaps even a combination of the two. However, the cessation of abnormal cardiac rhythm after an extensive period of antibiotics seems to favour endocarditis as the underlying cause. Furthermore, most high-level spinal cord injury patients experience life-long abnormalities in systemic arterial pressure control,<sup>18</sup> this was not seen in our patient.

## Conclusion

In summary, this case highlights a rare congenital defect presenting in an atypical fashion. Gerbode defects are being detected more frequently now given the sophisticated imaging techniques available. The decision for closure in patients with small defects and without signs of cardiovascular compromise remains an area of contention. However, long-term regular monitoring of the defect should be planned to identify any early signs of heart failure.

#### Lead author biography



Dr Yuen Wei Liao is an Internal Medicine Trainee based in Liverpool. He completed 2 years of Academic Foundation Training in Stoke-on-Trent and is pursuing a career in Cardiology.

## Supplementary material

Supplementary material is available at European Heart Journal - Case Reports online.

#### Acknowledgements

Chia A.: Assisted with illustrations and image editing. Bennett S.: Clinical scientist. Assisted in TTE and TOE images and videos. Yucel-Finn A.: Consultant radiologist. Assisted in MRI spine images. **Slide sets:** A fully edited slide set detailing this case and suitable for local presentation is available online as Supplementary data.

**Consent:** The authors confirm that written consent for submission and publication of this case report including images and associated text has been obtained from the patient in line with COPE guidance.

#### Conflict of interest: None declared.

**Funding:** The funding for the open access licence charge was provided by Keele University (Jisc affiliated).

#### References

- 1. Thurnam J. On aneurisms of the heart; with cases. Med Chir Trans 1838;21: 187–265.
- Meyer H. Ueber angeborene Enge oder Verschluss der Lungenarterienbahn. Virchows Arch Pathol Anat Physiol Klin Med 1857;12:497–538.
- Hillier T. Congenital malformation of the heart; perforation of the septum ventriculorum, establishing a communication between the left ventricle and the right auricle. *Trans Path Soc Lond* 1859;**10**:110.
- Gerbode F, Hultgren H, Melrose D, Osborn J. Syndrome of left ventricular-right atrial shunt successful surgical repair of defect in five cases, with observation of bradycardia on closure. Ann Surg 1958;148:433–446.
- Wasserman S, Fann J, Atwood J, Burdon T, Fadel B. Acquired left ventricularright atrial communication Gerbode-type defect. *Echocardiography* 2002;19: 67–72.
- Siama A, Fountoulakis P, Tsoukas A, Manolis A. Acquired Gerbode type defect after bioprosthetic aortic valve replacement. *Hellenic J Cardiol* 2019;60:266–268.
- Peters P, Safi L, Sadler M, Cotto M. Atrioventricular shunt post acute myocardial infarction. Case (Phila) 2017;1:14–16.
- Sasaki N, Shimoyama M. Acquired supravalvar type of left ventricular to right atrial communication following non-penetrating cardiac trauma caused by traffic accident. *Heart* 2003;89:341.
- Kretzer A, Amhaz H, Nicoara A, Kendall M, Glower D, Jones M. A case of Gerbode ventricular septal defect endocarditis. *Case (Phila)* 2018;2:207–209.
- Riemenschneider T, Moss A. Left ventricular—right atrial communication. Am J Cardiol 1967;19:710-718.
- Saker E, Bahri GN, Montalbano MJ, Johal J, Graham RA, Tardieu GG et al. Gerbode defect: a comprehensive review of its history, anatomy, embryology, pathophysiology, diagnosis, and treatment. J Saudi Heart Assoc 2017;29:283–292.
- Sinisalo J, Sreeram N, Jokinen E, Qureshi S. Acquired left ventricular-right atrium shunts. Eur J Cardiothorac Surg 2011;39:500–506.
- Yuan S. A systematic review of acquired left ventricle to right atrium shunts (Gerbode defects). *Hellenic J Cardiol* 2015;56:357–372.
- Toprak C, Kahveci G, Akpinar S, Tabakçi M, Güler Y. Concomitant Gerbode-like defect and anterior mitral leaflet perforation after aortic valve replacement for endocarditis. *Echocardiography* 2013;**30**:E231–E235.
- Taskesen T, Prouse A, Goldberg S, Gill E. Gerbode defect: another nail for the 3D transesophagel echo hammer? Int J Cardiovasc Imaging 2015;31:753–764.
- Breatnach C, Walsh K. Ruptured sinus of valsalva aneurysm and gerbode defects: patient and procedural selection: the key to optimising outcomes. *Curr Cardiol Rep* 2018;20:90.
- Teasell R, Arnold J, Krassioukov A, Delaney G. Cardiovascular consequences of loss of supraspinal control of the sympathetic nervous system after spinal cord injury. Arch Phys Med Rehabil 2000;81:506–516.
- Krassioukov A. Which pathways must be spared in the injured human spinal cord to retain cardiovascular control? Prog Brain Res 2006;152:39–47.