### Review Article

# Advanced modalities of molecular imaging in precision medicine for musculoskeletal malignancies

#### ABSTRACT

Musculoskeletal malignancies consist of a heterogenous group of mesenchymal tumors, often with high inter- and intratumoral heterogeneity. The early and accurate diagnosis of these malignancies can have a substantial impact on optimal treatment and quality of life for these patients. Several new applications and techniques have emerged in molecular imaging, including advances in multimodality imaging, the development of novel radiotracers, and advances in image analysis with radiomics and artificial intelligence. This review highlights the recent advances in molecular imaging modalities and the role of non-invasive imaging in evaluating tumor biology in the era of precision medicine.

Keywords: Artificial intelligence, heterogeneity, molecular imaging, musculoskeletal, precision medicine, radiomics

#### **INTRODUCTION**

The number of new cancer cases in 2011–2015 was 439.2/100,000 persons/year, with approximately 163.5 cancer-related deaths/100,000 persons/year.<sup>[1]</sup> Cancers arise from complex biochemical cellular processes secondary to alterations in normal DNA, often resulting in uncontrolled rapid cellular proliferation. Tumor biomarkers are essential in the diagnosis, risk-stratification, and treatment planning of tumors. With the continual growing emphasis on genomics, proteomics, and radiomics, as well as advances in molecular imaging, personalized precision medicine is becoming a tangible reality. This manuscript aims to provide an overview of molecular imaging for musculoskeletal (MSK) malignancies, highlighting the role it may play in the era of precision medicine.

## TUMOR HETEROGENEITY, GENOMIC BIOMARKERS, AND MOLECULAR IMAGING

Cancers consist of a heterogeneous collection of cell with various mutations, leading to different biologic properties, including degrees of differentiation and growth rate.<sup>[2,3]</sup> This heterogeneity serves as a strong internal mechanism for tumor cells to escape various oncologic treatments. Cancer cell heterogeneity can be categorized as intertumoral

Access this article online	
	Quick Response Code
Website: www.wjnm.org	
<b>DOI:</b> 10.4103/wjnm.WJNM_119_18	

and intratumoral. Intertumoral heterogeneity alludes to various biological properties among different lesions of

#### Narges Jokar, Erik Velez<sup>1</sup>, Hossein Shooli, Habibollah Dadgar<sup>2</sup>, Seyed Abbas Sadathosseini<sup>3</sup>, Majid Assadi<sup>4</sup>, Ali Gholamrezanezhad<sup>1</sup>

The Persian Gulf Nuclear Medicine Research Center, The Persian Gulf Biomedical Sciences Research Institute, Bushehr University of Medical Sciences, <sup>4</sup>Department of Molecular Imaging and Radionuclide Therapy (MIRT), The Persian Gulf Nuclear Medicine Research Center, The Persian Gulf Biomedical Sciences Research Institute, Bushehr Medical University Hospital, Bushehr University of Medical Sciences, Bushehr, <sup>2</sup>Cancer Research Center, RAZAVI Hospital, Imam Reza International University, Mashhad, <sup>3</sup>Department of Medical Ethics, School of Medicine, Shahid Sadoughi University of Medical Sciences, Yazd, Iran, <sup>1</sup>Department of Diagnostic Radiology, Keck School of Medicine, University of Southern California, Los Angeles, CA, USA

Address for correspondence: Dr. Majid Assadi, Department of Molecular Imaging and Radionuclide Therapy, The Persian Gulf Nuclear Medicine Research Center, The Persian Gulf Biomedical Sciences Research Institute, Bushehr Medical University Hospital, Bushehr University of Medical Sciences, Bushehr, Iran. E-mail: assadipoya@yahoo.com

Submission: 25-12-2018 Accepted: 18-05-19 Published: 18-12-2019

This is an open access journal, and articles are distributed under the terms of the Creative Commons Attribution-NonCommercial-ShareAlike 4.0 License, which allows others to remix, tweak, and build upon the work non-commercially, as long as appropriate credit is given and the new creations are licensed under the identical terms.

For reprints contact: reprints@medknow.com

**How to cite this article:** Jokar N, Velez E, Shooli H, Dadgar H, Sadathosseini SA, Assadi M, *et al.* Advanced modalities of molecular imaging in precision medicine for musculoskeletal malignancies. World J Nucl Med 2019;18:345-50.

© 2019 World Journal of Nuclear Medicine | Published by Wolters Kluwer - Medknow

an identical malignancy. Intertumoral heterogeneity arises from a combination of intrinsic and extrinsic mechanisms, including genetic and epigenetic mutations and influences of the tumor microenvironment, causing varying biology of the same tumor type between patients or even different lesions within the same patient.<sup>[4]</sup> Intratumoral heterogeneity refers to the microheterogeneity within a tumor, in part secondary to imperfect rapid DNA replication in rapidly growing cancers. This leads to a diverse population of cancer cell types within a single lesion, creating difficulties in interpreting limited tissue sampling of a malignancy, such as a biopsy, and determining appropriate therapeutic management.<sup>[5,6]</sup>

Genetic mutations in tumors can consist of oncogenes (such as c-myc, fos, Ha-ras, Ki-ras, sis, met, SAS MFH, and MDM2), tumor suppressor genes (such as p53, Rb, NF1, and APC), and tumor-specific translocations (such as CHOP-FUS [TLS], EWS-FLI1, EWS-ATF1, SYT-SSX, and PAX3-FKHR).<sup>[3,7,8]</sup> Traditional medical management of tumors typically involves obtaining a single sample of a tumor and determining the appropriate therapeutic option from that encapsulating diagnosis. Precision medicine aims to capture both the inter- and intratumoral heterogeneity within a patient to create a personalized treatment plan. Molecular imaging noninvasively images the complex biochemical and genetic processes of cancers. This imaging consists of various physiologic imaging techniques targeting components such as peptides, antibodies, proteins, affibodies, aptamers, and nanoparticles, predominantly in the field of nuclear medicine, as well as analysis of quantitative data from cross-sectional imaging, such as computed tomography (CT), magnetic resonance imaging (MRI), and ultrasound (US). Utilizing various imaging techniques, molecular imaging provides a realistic method to better quantify tumor heterogeneity throughout

a patient.<sup>[9-11]</sup> Molecular imaging not only provides an insight into initial personalized cancer treatment decisions, but also allows for continual monitoring during treatment. This may lead to the detection of new cancer mutations during treatment, which could prompt changes in therapy before other signs of tumor progression.<sup>[12-15]</sup> With continuing improvements in molecular imaging techniques and devices, recognition of new genetic and molecular targets, and new methods of analyzing and quantifying data with artificial intelligence, there is an increasing role of molecular imaging in the diagnosis and treatment of MSK malignancies [Figure 1].

#### **PHYSIOLOGIC IMAGING**

#### **Bone scintigraphy**

Nuclear medicine bone scintigraphy, most commonly with the use of <sup>99m</sup>Tc-methylene diphosphonate (MDP), is a functional measurement of bone metabolism. It can play a significant role in the evaluation of osseous metastases and cancer staging, and help distinguish metabolicallyinactive treated bone metastases from active disease. The specificity, sensitivity, and accuracy for bone scintigraphy for the detection of osseous metastases are 80.9%-96%, 67%–95.2%, and 60%–80.3%, respectively.<sup>[16]</sup> Bone scintigraphy can be performed with either a singlestatic phase to identify regions of bone with high osteoblast activity, or as a dynamic threephase study, with additional perfusion and blood pool phases to help distinguish inflammatory conditions and changes in blood supply. With a high sensitivity, bone scans are useful in identifying new metastatic lesions. However, the study is limited due to radiotracer uptake up by a variety of other disease processes, including metabolic bone diseases, infections, traumatic injury, and inflammatory conditions. [17-20]

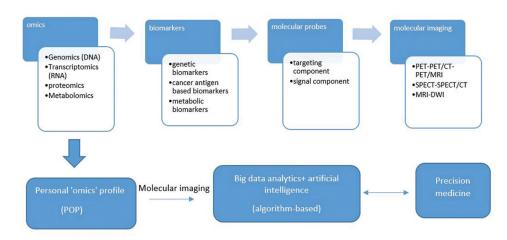

Figure 1: From omics to molecular imaging and precision medicine

#### Single-photon emission tomography

Single-photon emission computed tomography (SPECT) scans are spatial three-dimensional acquisitions of radionuclides. With multiplanar reconstruction, SPECT allows for better contrast resolution and improvement lesion localization. In addition, SPECT can be fused with CT to allow for concurrent anatomical and functional imaging, resulting in improved specificity, sensitivity, and spatial resolution for MSK malignancies.<sup>[21-23]</sup> In particular, SPECT-CT has been shown to reduce equivocal interpretations compared to SPECT or planar scintigraphy in MSK malignancies.<sup>[21,24-28]</sup>

#### Positron emission tomography

The development and advances in positron emission tomography (PET) have revolutionized functional imaging. With the use <sup>18</sup>F-fluorodeoxyglucose (<sup>18</sup>F-FDG) to evaluate tumor metabolism, and various other radiopharmaceuticals targeting specific molecular targets, PET has now plays a big role in the accurate staging and monitoring of MSK malignancies, and can also serve as a predictor for treatment outcomes [Figures 2-4].<sup>[29-32]</sup>

Sarcomas are one of the less common malignancies, and despite current treatments, patients have poor outcomes and life expectancy.<sup>[33,34]</sup> <sup>18</sup>F-FDG uptake in sarcomas has

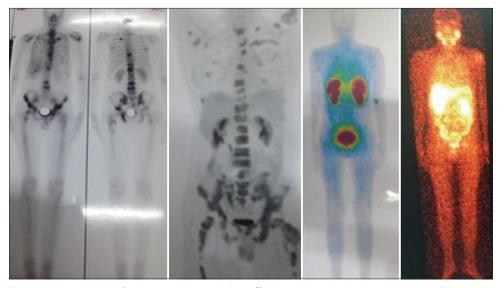

Figure 2: A 44-year-old man with carcinoma of unknown primary. The bone <sup>99m</sup>Tc-methylene diphosphonate scintigraphy demonstrated several skeletal lesions throughout the body, <sup>99m</sup>Tc-prostate-specific membrane antigen scintigraphy and <sup>18</sup>F-fluorodeoxyglucose positron emission tomography images showed avid lesions only in the pelvis, and <sup>99m</sup>Tc-octreotide scintigraphy demonstrated no activity, highlighting the intertumoral heterogeneity

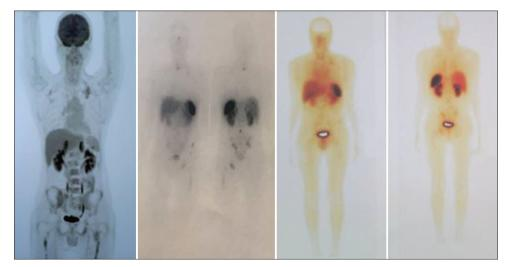

Figure 3: A 29-year-old man with poorly differentiated neuroendocrine tumor (Ki-67 = 28%). <sup>99m</sup>Tc-octreotide scintigraphy and post-<sup>177</sup>Lu-DOTATATE therapy images showed intense uptake within the skeletal lesions, predicting a good response to <sup>177</sup>Lu-DOTATATE therapy in patients with somatostatin-expressing neuroendocrine tumors. However, <sup>18</sup>F-fluorodeoxyglucose positron emission tomography-computed tomography images demonstrated numerous <sup>18</sup>F-fluorodeoxyglucose-avid lesions throughout the skeleton and marrow, representing a poor prognosis

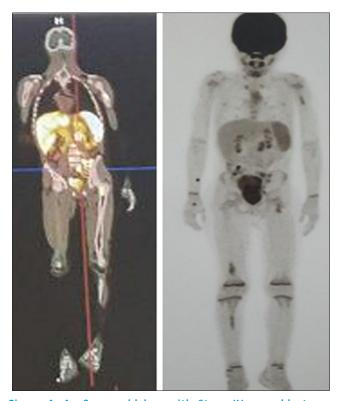

Figure 4: An 8-year-old boy with Stage IV neuroblastoma. <sup>18</sup>F-fluorodeoxyglucose positron emission tomography-computed tomography images demonstrated faint-<sup>18</sup>F-fluorodeoxyglucose-avid lesions throughout the skeleton (standardized uptake value <2), while <sup>68</sup>Ga-DOTATATE positron emission tomography-computed tomography showed numerous <sup>68</sup>Ga-DOTATATE-avid lesions in the same region (standardized uptake value >10)

been shown to be reflective of tumor biology and has a valid predictor for tumor aggressiveness and patient outcomes.<sup>[30,35]</sup> In addition, PET has a growing role in the evaluation of intra- and intertumoral heterogeneity.<sup>[36]</sup> Piperkova *et al.* demonstrated advantages of <sup>18</sup>F-FDG PET-CT for the initial staging, restaging, and evaluation of the treatment response for bone and soft-tissue sarcomas.<sup>[31]</sup> PET studies fused with cross-sectional imaging, PET-CT or PET-MRI, allow for more accurate disease localization, detection, and as a guide for biopsies.<sup>[37]</sup> Furthermore, <sup>18</sup>F-FDG PET-CT has been shown to better differentiate soft-tissue and osseous malignancies from benign lesions compared to PET or CT alone.<sup>[38-41]</sup>

In addition to <sup>18</sup>F-FDG, several novel PET radiotracers have shown promising results. <sup>18</sup>F-Fluoroestradiol, which targets estrogen receptors (ER) has been shown to have a high sensitivity for the detection of ER-positive skeletal metastases and is useful for quantifying *in vivo* ER expression without the need for biopsy.<sup>[42]</sup> Similar results have been seen for identifying osseous metastases of thyroid malignancy with <sup>124</sup>I.<sup>[43]</sup> <sup>18</sup>F-Fluorothymidine (FLT), a radiotracer which measures tumor proliferation, has shown promise in imaging bone and soft-tissue sarcomas. <sup>18</sup>F-FLT can help differentiate between high- and low-grade sarcomas and may be useful in evaluating changes in tumor biology over time and assessing intratumoral heterogeneity.<sup>[44]</sup> Furthermore, the use of dual tracer "cocktail scans" are actively being investigated. lagaru *et al.* have shown increased detection of osseous metastases with combined <sup>18</sup>F-NaF and <sup>18</sup>F-FDG PET-CT compared to the modalities individually.<sup>[45-48]</sup>

#### **Radiomics and artificial intelligence**

Radiomics utilizes quantifiable data from imaging modalities to provide insight into tumor biology and heterogeneity. In the era of "-omics" this data can be combined with genetic and other data to obtain a comprehensive understanding of a patient's tumor biology. In addition, radiomics can aid in the diagnosis of tumor cell type, potentially negating the need for tissue biopsy in some cases and providing a better understanding of intratumoral heterogeneity, which is an intrinsic limitation of limited tissue sampling.<sup>[49-53]</sup> Imaging features analyzed with radiomics have been shown to have prognostic implications for a diversity of tumors.<sup>[54-57]</sup> In patients with soft-tissue sarcomas of the extremities, Vallières et al. demonstrated an association between extracted texture features from <sup>18</sup>F-FDG PET-CT and a propensity for developing lung metastases.<sup>[58]</sup> Radiomic MRI features have also been shown to help distinguish intermediate- and high-grade soft-tissue sarcomas.[59] Associations such as these aid in risk assessment at diagnosis and may help guide first-line therapy choices.

As this field continues to grow, and imaging databases become larger, new trends may arise from mining these large datasets. A current major limitation to the clinical applications of radiomics is the lack of effective autosegmentation techniques, with the majority of current studies performed with either manual or semi-automated segmentation. However, since machine learning techniques are becoming more sophisticated, the possibility of seamless autosegmentation in clinical practice is becoming more realistic.<sup>[51-55]</sup> Indeed, these algorithms and programs may soon be able to rapidly synthesize the imaging data with other clinical data points to provide even more diagnostic and prognostic information, allowing for more personalized treatment planning.<sup>[60-64]</sup>

#### CONCLUSION

Musculoskeletal malignancies have a wide array of intra- and inter-tumoral heterogeneity. With continued advances in molecular imaging, noninvasive methods of understanding tumor biology show promising results. This may aid in the diagnosis, prognosis, and treatment planning and monitoring of musculoskeletal malignancies.

#### **Declaration of patient consent**

The authors certify that they have obtained all appropriate patient consent forms. In the form the patient(s) has/have given his/her/their consent for his/her/their images and other clinical information to be reported in the journal. The patients understand that their names and initials will not be published and due efforts will be made to conceal their identity, but anonymity cannot be guaranteed.

#### **Financial support and sponsorship** Nil.

#### **Conflicts of interest**

There are no conflicts of interest.

#### REFERENCES

- Forouzanfar MH, Afshin A, Alexander LT, Anderson HR, Bhutta ZA, 1. Biryukov S, et al. Global, regional, and national comparative risk assessment of 79 behavioural, environmental and occupational, and metabolic risks or clusters of risks, 1990-2015: A systematic analysis for the global burden of disease study 2015. Lancet 2016;388:1659-724.
- Alic L, Niessen WJ, Veenland JF. Quantification of heterogeneity 2. as a biomarker in tumor imaging: A systematic review. PLoS One 2014;9:e110300.
- Thakur ML. Genomic biomarkers for molecular imaging: Predicting the 3. future. In: Seminars in nuclear medicine WB Saunders; 2009. p. 236-46.
- 4. Sutherland KD, Visvader JE. Cellular mechanisms underlying intertumoral heterogeneity. Trends Cancer 2015;1:15-23.
- 5. Gatenby RA, Grove O, Gillies RJ. Quantitative imaging in cancer evolution and ecology. Radiology 2013;269:8-15.
- Chowdhury R, Ganeshan B, Irshad S, Lawler K, Eisenblätter M, 6. Milewicz H, et al. The use of molecular imaging combined with genomic techniques to understand the heterogeneity in cancer metastasis. Br J Radiol 2014;87:20140065.
- Cormier JN, Pollock RE. Soft tissue sarcomas. CA Cancer J Clin 7. 2004:54:94-109.
- Uchida A, Seto M, Hashimoto N, Araki N. Molecular diagnosis and 8. gene therapy in musculoskeletal tumors. J Orthop Sci 2000;5:418-23.
- Mankoff DA. A definition of molecular imaging. J Nucl Med 9. 2007;48:18N, 21N.
- 10. Ghasemi M, Nabipour I, Omrani A, Alipour Z, Assadi M. Precision medicine and molecular imaging: New targeted approaches toward cancer therapeutic and diagnosis. Am J Nucl Med Mol Imaging 2016;6:310-27.
- 11. Blasberg RG, Tjuvajev JG. Molecular-genetic imaging: Current and future perspectives. J Clin Invest 2003;111:1620-9.
- 12. Pysz MA, Gambhir SS, Willmann JK. Molecular imaging: Current status and emerging strategies. Clin Radiol 2010;65:500-16.
- James ML, Gambhir SS. A molecular imaging primer: Modalities, 13. imaging agents, and applications. Physiol Rev 2012;92:897-965.
- Cai W, Olafsen T, Zhang X, Cao Q, Gambhir SS, Williams LE, et al. 14. PET imaging of colorectal cancer in xenograft-bearing mice by use of an 18F-labeled T84.66 anti-carcinoembryonic antigen diabody. J Nucl Med 2007;48:304-10.
- 15. Liu K, Wang MW, Lin WY, Phung DL, Girgis MD, Wu AM, et al. Molecular imaging probe development using microfluidics. Curr Org Synth 2011;8:473-87.
- 16. Catalano OA, Nicolai E, Rosen BR, Luongo A, Catalano M, Iannace C,

et al. Comparison of CE-FDG-PET/CT with CE-FDG-PET/MR in the evaluation of osseous metastases in breast cancer patients. Br J Cancer 2015:112:1452-60.

- Sudol-Szopińska I, Cwikła JB. Current imaging techniques in 17. rheumatology: MRI, scintigraphy and PET. Pol J Radiol 2013;78:48-56.
- Palestro CJ. Radionuclide imaging of musculoskeletal infection: 18. A review. J Nucl Med 2016;57:1406-12.
- 19. Brown ML, O'Connor MK, Hung JC, Hayostek RJ. Technical aspects of bone scintigraphy. Radiol Clin North Am 1993;31:721-30.
- 20. Palestro CJ. The current role of gallium imaging in infection. In: Seminars in Nuclear Medicine. WB Saunders: Elsevier; 1994.
- 21. Saha S, Burke C, Desai A, Vijayanathan S, Gnanasegaran G. SPECT-CT: Applications in musculoskeletal radiology. Br J Radiol 2013;86:20120519.
- 22. Buck AK, Nekolla S, Ziegler S, Beer A, Krause BJ, Herrmann K, et al. SPECT/CT. J Nucl Med 2008;49:1305-19.
- 23. Hasegawa BH, Wong KH, Iwata K, Barber WC, Hwang AB, Sakdinawat AE, et al. Dual-modality imaging of cancer with SPECT/ CT. Technol Cancer Res Treat 2002;1:449-58.
- 24. Bybel B, Brunken RC, DiFilippo FP, Neumann DR, Wu G, Cerqueira MD, et al. SPECT/CT imaging: Clinical utility of an emerging technology. Radiographics 2008;28:1097-113.
- 25. Lu SJ, Ul Hassan F, Vijayanathan S, Gnanasegaran G. Radionuclide bone SPECT/CT in the evaluation of knee pain: Comparing two-phase bone scintigraphy, SPECT and SPECT/CT. Br J Radiol 2018;91:20180168.
- Palestro CJ, Love C, Schneider R. The evolution of nuclear medicine 26. and the musculoskeletal system. Radiol Clin North Am 2009;47:505-32.
- 27. Pachowicz M, Staśkiewicz G, Florek K, Chrapko BE. The usefulness of SPECT/CT in characterization of skeletal and soft tissue lesions - Report of two cases. Nucl Med Rev Cent East Eur 2014;17:29-34.
- 28. Upadhyay B, Mo J, Beadsmoore C, Marshall T, Toms A, Buscombe J. Technetium-99m methylene diphosphonate single-photon emission computed tomography/computed tomography of the foot and ankle. World J Nucl Med 2017;16:88-100.
- 29. Aboagye EO, Kraeber-Bodéré F. Highlights lecture EANM 2016: "Embracing molecular imaging and multi-modal imaging: A smart move for nuclear medicine towards personalized medicine". Eur J Nucl Med Mol Imaging 2017;44:1559-74.
- Jadvar, H, Velez E, Desai B, Ji L, Colletti PM, Quinn DI. Prediction 30. of time to hormonal treatment failure in metastatic castrate-sensitive prostate cancer with (18)F-FDG PET/CT. J Nucl Med 2019.
- 31. Piperkova E, Mikhaeil M, Mousavi A, Libes R, Viejo-Rullan F, Lin H, et al. Impact of PET and CT in PET/CT studies for staging and evaluating treatment response in bone and soft tissue sarcomas. Clin Nucl Med 2009:34:146-50.
- 32. Feldman F, van Heertum R, Manos C. 18FDG PET scanning of benign and malignant musculoskeletal lesions. Skeletal Radiol 2003;32:201-8.
- Hawkins DS, Rajendran JG, Conrad EU 3rd, Bruckner JD, Eary JF. 33. Evaluation of chemotherapy response in pediatric bone sarcomas by [F-18]-fluorodeoxy-D-glucose positron emission tomography. Cancer 2002:94:3277-84.
- 34. Hawkins DS, Conrad EU 3rd, Butrynski JE, Schuetze SM, Eary JF. [F-18]-fluorodeoxy-D-glucose-positron emission tomography response is associated with outcome for extremity osteosarcoma in children and young adults. Cancer 2009;115:3519-25.
- 35. Treglia G, Salsano M, Stefanelli A, Mattoli MV, Giordano A, Bonomo L, et al. Diagnostic accuracy of 18F-FDG-PET and PET/CT in patients with ewing sarcoma family tumours: A systematic review and a meta-analysis. Skeletal Radiol 2012;41:249-56.
- 36 Basu S, Kwee TC, Gatenby R, Saboury B, Torigian DA, Alavi A, et al. Evolving role of molecular imaging with PET in detecting and characterizing heterogeneity of cancer tissue at the primary and metastatic sites, a plausible explanation for failed attempts to cure malignant disorders. Eur J Nucl Med Mol Imaging 2011;38:987-91.

- O'Sullivan PJ, Rohren EM, Madewell JE. Positron emission tomography-CT imaging in guiding musculoskeletal biopsy. Radiol Clin North Am 2008;46:475-86, v.
- Thomas L, Balmus C, Ahmadzadehfar H, Essler M, Strunk H, Bundschuh RA, *et al.* Assessment of bone metastases in patients with prostate cancer-A comparison between 99mTc-bone-scintigraphy and [68Ga]Ga-PSMA PET/CT. Pharmaceuticals (Basel) 2017;10. pii: E68.
- Hongtao L, Hui Z, Bingshun W, Xiaojin W, Zhiyu W, Shuier Z, et al. 18F-FDG positron emission tomography for the assessment of histological response to neoadjuvant chemotherapy in osteosarcomas: A meta-analysis. Surg Oncol 2012;21:e165-70.
- 40. Benz MR, Evilevitch V, Allen-Auerbach MS, Eilber FC, Phelps ME, Czernin J, *et al.* Treatment monitoring by 18F-FDG PET/CT in patients with sarcomas: Interobserver variability of quantitative parameters in treatment-induced changes in histopathologically responding and nonresponding tumors. J Nucl Med 2008;49:1038-46.
- 41. Bischoff M, Bischoff G, Buck A, von Baer A, Pauls S, Scheffold F, *et al.* Integrated FDG-PET-CT: Its role in the assessment of bone and soft tissue tumors. Arch Orthop Trauma Surg 2010;130:819-27.
- Mahajan A, Azad GK, Cook GJ. PET imaging of skeletal metastases and its role in personalizing further management. PET Clin 2016;11:305-18.
- 43. van Kruchten M, Glaudemans AW, de Vries EF, Beets-Tan RG, Schröder CP, Dierckx RA, *et al.* PET imaging of estrogen receptors as a diagnostic tool for breast cancer patients presenting with a clinical dilemma. J Nucl Med 2012;53:182-90.
- Kandathil A, Subramaniam RM. PET/Computed tomography and precision medicine: Musculoskeletal sarcoma. PET Clin 2017;12:475-88.
- 45. Iagaru A, Mittra E, Yaghoubi SS, Dick DW, Quon A, Goris ML, et al. Novel strategy for a cocktail 18F-fluoride and 18F-FDG PET/CT scan for evaluation of malignancy: Results of the pilot-phase study. J Nucl Med 2009;50:501-5.
- Samarin A, Burger C, Wollenweber SD, Crook DW, Burger IA, Schmid DT, *et al.* PET/MR imaging of bone lesions – Implications for PET quantification from imperfect attenuation correction. Eur J Nucl Med Mol Imaging 2012;39:1154-60.
- 47. Eiber M, Takei T, Souvatzoglou M, Mayerhoefer ME, Fürst S, Gaertner FC, *et al.* Performance of whole-body integrated 18F-FDG PET/MR in comparison to PET/CT for evaluation of malignant bone lesions. J Nucl Med 2014;55:191-7.
- Kogan F, Fan AP, Gold GE. Potential of PET-MRI for imaging of non-oncologic musculoskeletal disease. Quant Imaging Med Surg 2016;6:756-71.
- Lambin P, van Stiphout RG, Starmans MH, Rios-Velazquez E, Nalbantov G, Aerts HJ, et al. Predicting outcomes in radiation oncology – Multifactorial decision support systems. Nat Rev Clin Oncol

2013;10:27-40.

- Orndal C, Rydholm A, Willén H, Mitelman F, Mandahl N. Cytogenetic intratumor heterogeneity in soft tissue tumors. Cancer Genet Cytogenet 1994;78:127-37.
- Sala E, Mema E, Himoto Y, Veeraraghavan H, Brenton JD, Snyder A, et al. Unravelling tumour heterogeneity using next-generation imaging: Radiomics, radiogenomics, and habitat imaging. Clin Radiol 2017;72:3-10.
- Lambin P, Rios-Velazquez E, Leijenaar R, Carvalho S, van Stiphout RG, Granton P, *et al.* Radiomics: Extracting more information from medical images using advanced feature analysis. Eur J Cancer 2012;48:441-6.
- Avanzo M, Stancanello J, El Naqa I. Beyond imaging: The promise of radiomics. Phys Med 2017;38:122-39.
- Gillies RJ, Kinahan PE, Hricak H. Radiomics: Images are more than pictures, they are data. Radiology 2016;278:563-77.
- van Griethuysen JJ, Fedorov A, Parmar C, Hosny A, Aucoin N, Narayan V, *et al.* Computational radiomics system to decode the radiographic phenotype. Cancer Res 2017;77:e104-7.
- Choi ER, Lee HY, Jeong JY, Choi YL, Kim J, Bae J, *et al.* Quantitative image variables reflect the intratumoral pathologic heterogeneity of lung adenocarcinoma. Oncotarget 2016;7:67302-13.
- Aerts HJ, Velazquez ER, Leijenaar RT, Parmar C, Grossmann P, Carvalho S, *et al.* Decoding tumour phenotype by noninvasive imaging using a quantitative radiomics approach. Nat Commun 2014;5:4006.
- Vallières M, Freeman CR, Skamene SR, El Naqa I. A radiomics model from joint FDG-PET and MRI texture features for the prediction of lung metastases in soft-tissue sarcomas of the extremities. Phys Med Biol 2015;60:5471-96.
- Corino VD, Montin E, Messina A, Casali PG, Gronchi A, Marchianò A, *et al.* Radiomic analysis of soft tissues sarcomas can distinguish intermediate from high-grade lesions. J Magn Reson Imaging 2018;47:829-40.
- Beam AL, Kohane IS. Translating artificial intelligence into clinical care. JAMA 2016;316:2368-9.
- Darcy AM, Louie AK, Roberts LW. Machine learning and the profession of medicine. JAMA 2016;315:551-2.
- Jiang F, Jiang Y, Zhi H, Dong Y, Li H, Ma S, *et al.* Artificial intelligence in healthcare: Past, present and future. Stroke Vasc Neurol 2017;2:230-43.
- Murff HJ, FitzHenry F, Matheny ME, Gentry N, Kotter KL, Crimin K, et al. Automated identification of postoperative complications within an electronic medical record using natural language processing. JAMA 2011;306:848-55.
- 64. Crown WH. Potential application of machine learning in health outcomes research and some statistical cautions. Value Health 2015;18:137-40.