# Surgical Neurology International

Editor-in-Chief: Nancy E. Epstein, MD, Clinical Professor of Neurological Surgery, School of Medicine, State U. of NY at Stony Brook. Editor

SNI: General Neurosurgery

Eric Nussbaum, MD National Brain Aneurysm and Tumor Center, Twin Cities, MN, USA

Case Report

ScientificScholar<sup>®</sup>

Publisher of Scientific Journals

Knowledge is power

# Spontaneous chronic subdural hematoma associated with arachnoid cyst in a child: A case report and critical review of the literature

Faisal T. Sayer, Abdulrahman Khalaf Alanezi, Salem Nabil Zaidan

Department of Neurosurgery, Ibn Sina Hospital, Kuwait.

E-mail: \*Faisal T. Sayer - faisal.sayer.t@gmail.com; Abdulrahman Khalaf Alanezi - alaneziar1@gmail.com; Salem Nabil Zaidan - salemz1368@gmail.com



\*Corresponding author: Faisal T. Sayer, Department of Neurosurgery, Ibn Sina Hospital, Kuwait.

faisal.sayer.t@gmail.com

Received : 24 January 2022 Accepted : 09 February 2022 Published: 15 April 2022

DOI 10.25259/SNI\_100\_2022

**Quick Response Code:** 



# ABSTRACT

Background: Arachnoid cysts (ACs) are benign, congenital, fluid-filled collection between two layers of the arachnoid membrane accounting for about 1% of all the intracranial space occupying lesions. These lesions are usually asymptomatic and detected incidentally by magnetic resonance imaging (MRI) or computed tomography scan imaging (CT). However, these lesions can present as spontaneous chronic subdural hematoma (CSDH) causing neurological deficits that require neurosurgical intervention.

Case Description: We report a case of CSDH associated with AC in a 14-year-old Kuwaiti boy who presented with a 2 weeks history of headache, which was worsening over the time. Brain CT scan demonstrated a left frontotemporal large CSDH in contact with an underlying temporal AC that appeared isodense to the CSF. The patient underwent an emergency surgery to evacuate the CSDH through a burr hole, while the AC was left intact. During the postoperative period, the patient showed good recovery in terms of neurological symptoms. Followup MRI showed stable size of the AC with no recurrence of the CSDH.

Conclusion: Literature's review was done to determine the best surgical approach in treating spontaneous CSDH associated with AC. Burr hole evacuation of CSDH with irrigation only, leaving the AC intact, is a successful surgical approach for treatment and was associated with good outcome.

Keywords: Arachnoid cysts, Burr hole, Craniotomy, Rupture, Rupture, Spontaneous chronic subdural hematoma

# **INTRODUCTION**

Arachnoid cysts (ACs) are benign, congenital, fluid-filled compartments between two layers of the arachnoid membrane, comprising 1% of all the intracranial space-occupying lesions.<sup>[3]</sup> In the majority of cases, ACs are asymptomatic and have been increasingly detected as an incidental finding with the advent of computed tomography and magnetic resonance imaging (MRI).<sup>[4,18,49]</sup> They are sporadically recognized as a cause of chronic subdural hematoma (CSDH) after minor head injury in young people. However, there are several controversies regarding the incidence of ACs in association with CSDH, how does an AC favor the development of CSDH, and what is the best surgical approach to treat patients with a CSDH in association with an AC.

We report a case of AC in association with a spontaneous CSDH successfully treated by burr holes and irrigation. We also reviewed the available literature to recommend a surgical approach

This is an open-access article distributed under the terms of the Creative Commons Attribution-Non Commercial-Share Alike 4.0 License, which allows others to remix, transform, and build upon the work non-commercially, as long as the author is credited and the new creations are licensed under the identical terms. ©2022 Published by Scientific Scholar on behalf of Surgical Neurology International



based on the proposed underlying pathophysiology and the outcome of the different surgical approaches as reported.

# CASE REPORT

A 14-year-old Kuwaiti boy presented with 2 weeks history of headache, which was worsening over the time. There was no history of head trauma and physical examination was unremarkable for neurological deficits. Brain computed tomography (CT) scan demonstrated a left frontotemporal large CSDH [Figure 1] in contact with an underlying Type 2 Galassi temporal AC [Figure 2]. The patient underwent an emergency surgery to evacuate the CSDH through a burr hole while the AC was left intact. During the postoperative period, the patient's conditions gradually improved and ultimately his headache disappeared. The immediate postoperative CT head showed good evacuation of the CSDH [Figure 3]. One month after surgery, the left temporal CSDH was diminished significantly in size and the patient was asymptomatic. On postoperative MR imaging, the AC appeared as a markedly hyperintense area on T1- and T2-weighted MR images and was unchanged in size as compared to preoperative images [Figure 4]. A 2-year follow-up with MRI brain showed no change in the size of the AC nor recurrence of the CSDH.

# DISCUSSION

The ACs are most often found in children with a male-tofemale ratio of 3:1 and involve the middle cranial fossa in 50% of cases with a slight predilection for the left side.<sup>[62,65]</sup> Although mostly asymptomatic, ACs can present in the form of headache and other features of high intracranial pressure due an increase in their volume due to unidirectional flow through a ball valve opening in the wall with resultant trapping of CSF within the cyst.<sup>[37]</sup> Another form of presentation is in association with CSDH [Table 1], with an estimated annual risk of hemorrhage within or around the cyst of <0.1%.<sup>[44]</sup> This figure seems to be more accurate than the reported 16% incidence of CSDH in patients with middle fossa AC<sup>[18]</sup> or that of 2.43% of patients with CSDH would have an associated AC.<sup>[44]</sup> The first description of an AC in association with CSDH was by Davidoff and Dyke in 1938.[44] Reviewing the literature, we found 57 reports published during 1976–2019, with a total number of 183 cases of CSDH in association with AC with age ranging between 3 years and 58 years [Table 1].[1,7,8,11-17,20-22,25,26,29,30,33,34,36,39,40,42,45,46,48,54-60,63,64,66-71] There were 31 single case reports, 12 publications reporting on 2-3 patients, and 14 case series reporting on 5-16 patients. There are some data to support that the coexistence of CSDH and AC is not incidental, and two pathogenic mechanisms were proposed to explain such association. First, electron microscopic studies showed that dural border cells extend from the dura and adhere tightly to the arachnoid membrane, delimiting a "potential space" - namely, the "subdural compartment." The presence of an AC, due to an increase in its size or fluid motion within the cyst, weakens the subdural compartment at the level of the junction of the two compartments and causes bleeding with no or minimal trauma.<sup>[15]</sup> Second, the unsupported vessels around the AC wall and abnormal veins bridging the widened Sylvian fissure are fragile and could bleed spontaneously or after a relatively minor trauma resulting in CSDH.<sup>[10,18,35,38,43]</sup> These two proposed mechanisms should be put in consideration when approaching this disease entity.

Although there are a few published cases in which a CSDH associated with an AC was treated conservatively,<sup>[2,6,19,44]</sup> most patients were managed surgically. There is no general agreement on the best surgical approach, craniotomy,  $^{\scriptscriptstyle[5,31,32,43,51,52,61]}$  or burr hole, and irrigation.[15,19,23,24,38,41,44] The second pathogenic mechanism would suggest that evacuation of the CSDH alone is not sufficient, and that removal of the membrane of the AC and coagulation of the associated abnormal vessels by craniotomy are required to prevent or reduce the risk of rebleeding. However, irrigation of the CSDH through burr holes was shown to be adequate in most of the cases.<sup>[23,24]</sup> Oka et al. (1994) reviewed the literature and found that out of 18 patients treated with burr hole and irrigation, only four required a craniotomy because of rebleeding or fluid retention in the subdural space or under the scalp. The other patients achieved a good outcome with only the irrigation procedure.

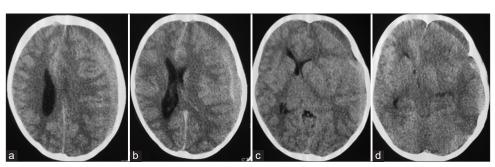

Figure 1: (a and b) Brain CT scan demonstrated a left frontotemporal large CSDH.

**Table 1:** The case series published in the English languageliterature of CSDH in association with AC.

Author (s)	Number of cases
Kim <i>et al.</i> , 2019	2
Kim <i>et al.</i> , 2019	1
Furtado <i>et al.</i> , 2019	1
Kaszuba <i>et al.</i> , 2018	1
Johnson <i>et al.</i> , 2018	1
Kode <i>et al.</i> , 2018	1
Adin <i>et al.</i> , 2017	2
Yüksel <i>et al.</i> , 2016	1
Kobayashi <i>et al.</i> , 2016	1
Chandra <i>et al.</i> , 2015	1
Patel <i>et al.</i> , 2015	1
Bora <i>et al.</i> , 2015	1
Kwak et al., 2013	11
Takayasu <i>et al.</i> , 2012	2
Kertmen <i>et al.</i> , 2012	1
Zeng <i>et al.</i> , 2011	2
Wang <i>et al.</i> , 2011	11
Gelabert-González, 2010	12
Dilvesi et al., 2009	1
Hong <i>et al.</i> , 2008	1
Domenicucci <i>et al.</i> , 2009	8
Ziaka <i>et al.</i> , 2008	1
Kocaeli and Korfali, 2008	1
Chan <i>et al.</i> , 2008	1
Zhang <i>et al.</i> , 2007	2
Wester and Helland, 2008	11
Leung and Fan, 2005	1
Czernicki <i>et al.</i> , 2005	3
Abderrahim <i>et al.</i> , 2004	2
Demetriades et al., 2004	1
Tsuzuki <i>et al.</i> , 2003	1
Mori <i>et al.</i> , 2002	12
Ulmer <i>et al.</i> , 2002	1
Prabhu and Bailes, 2002	1
Wijdicks <i>et al.</i> , 2000	5
Parsch <i>et al.</i> , 1997	16
Cole and Lam, 1996	1
Okura <i>et al.</i> , 1994	1
Oka <i>et al.</i> , 1994	3
Servadei <i>et al.</i> , 1993	3
van Burken <i>et al.</i> , 1992	1
Kamiura and Oka, 1990	1
Endo <i>et al.</i> , 1988	7
Munk <i>et al.</i> , 1988	1
Page <i>et al.</i> , 1987	7
Saito <i>et al.</i> , 1987	3
Suzuki <i>et al.</i> , 1986	1
Takanohashi <i>et al.</i> , 1986	3
Cappelen and Unsgaard, 1986	1
	(Contd)

Table 1: (Continued).	
Author (s)	Number of cases
Tajima <i>et al.</i> , 1984	6
Kusuno <i>et al.</i> , 1984	1
Kushida <i>et al.</i> , 1983	5
Kadowaki <i>et al</i> ., 1983	1
Nabeshima <i>et al.</i> , 1982	3
Auer <i>et al.</i> , 1981	5
Varma <i>et al.</i> , 1981	6
Smith and Smith, 1976	1
Total	183

**Table 2:** The case series published 1981–1993, where the majority of patients underwent craniotomy for evacuation of CSDH and fenestration of the AC.

	n=	Burr hole	Craniotomy	Conservative
Servadei <i>et al.</i> , 1993	3	0	3	0
Page et al., 1987	7	3	4	0
Kushida <i>et al.</i> , 1983	5	0	5	0
Auer et al., 1981	5	0	5	0
Varma <i>et al.</i> , 1981	6	2 (failed)	6	0
Total	26	5/3	23/21	0

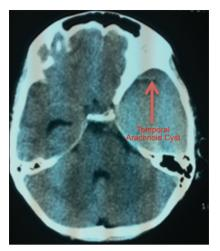

**Figure 2:** Brain CT scan demonstrated a left frontotemporal large CSDH in contact with an underlying temporal AC that appeared isodense to CSF (red arrow).

Our review of the literature revealed two interesting findings. First, there was a clear change in the surgical approach for treating CSDH associated with AC over time. Case series published 1981–1993 included a total of 26 patients, of which 23 (88.5%) underwent a craniotomy (21 as first option and two after failed burr hole irrigation)

(Contd...)

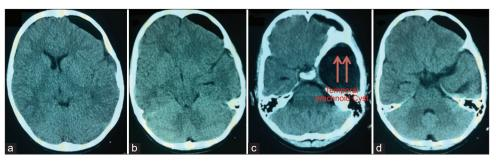

Figure 3: (a-d) The immediate postoperative CT head showed good evacuation of the CSDH.

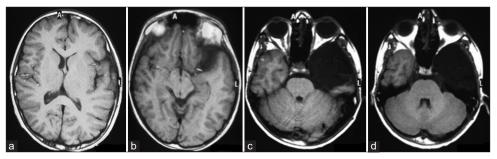

Figure 4: (a-d) Postoperative MR imaging showing unchanged size of the AC as compared to preoperative images.

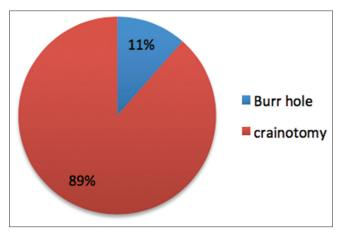

**Figure 5:** The case series published 1981–1993, where the majority of patients underwent craniotomy for evacuation of CSDH and fenestration of the AC.

[Table 2] [Figure 5]. On the other hand, case series published 1994–2019 included 79 patients, 71 (89.9%) were treated successfully with burr hole and irrigation and only four required a craniotomy [Table 3] [Figure 6]. Second, there was a high success rate for the burr hole and irrigation approach, where only a few required reoperations with same technique, but none of the 71 patients required a craniotomy on long-term follow-up.

Histological data from transmission electron microscopy studies indicated the presence of a membrane separating the AC from the CSDH, rendering them two separate a noncommunicating entity.<sup>[47,50,53]</sup> Because a thin membrane

**Table 3:** The case series published 1994–2019, where the vast majority of patients treated with burr hole evacuation of CSDH.

	n=	Burr hole	Craniotomy	Conservative
Kim <i>et al.</i> , 2019	2	2	0	0
Adin <i>et al.</i> , 2017	2	0	1	1
Kwak <i>et al.</i> , 2013	11	11	0	0
Takayasu	2	2	0	0
et al., 2012				
Wang	11	9	2	0
et al., 2011				
Gelabert-	12	11	0	1
González, 2010				
Domenicucci	8	8	0	0
et al., 2009				
Mori <i>et al.</i> , 2002	12	12	0	0
Parsch	16	13	1	2
et al., 1997				
Oka <i>et al.</i> , 1994	3	3	0	0
Total	79	71	4	4

separates the two entities, the CSDH remains confined within the intradural compartment, whereas an AC remains exclusively intra-arachnoid. These anatomical and imaging features could explain the good outcome after evacuating the CSDH leaving the membrane separating it from the AC intact. Furthermore, several reports showed good surgical outcome in patients treated by CSDH drainage alone while the AC was left intact, and the postoperative course resembled that of patients with CSDH not associated with an AC.<sup>[15,27,28,31,38,44]</sup>

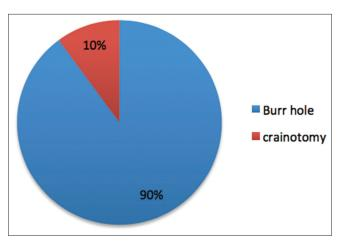

**Figure 6:** The case series published 1994–2019, where the vast majority of patients treated with burr hole evacuation of CSDH.

# CONCLUSION

The available literature suggests that most patients presenting with CSDH and associated AC can be successfully treated with burr hole and irrigation, and only a minority would require craniotomy.

### Declaration of patient consent

The authors certify that they have obtained all appropriate patient consent.

### Financial support and sponsorship

Nil.

### **Conflicts of interest**

There are no conflicts of interest.

### REFERENCES

- 1. Abderrahim E, Hedri H, Lâabidi J, Raies L, Kheder A, Abdallah TB, *et al.* Chronic subdural haematoma and autosomal polycystic kidney disease: Report of two new cases. Nephrology (Carlton) 2004;9:331-3.
- 2. Adin ME, Yıldız MS, Deniz MA, Behzadi AH, Mata-Mbemba D. Arachnoid cysts with spontaneous intracystic hemorrhage and associated subdural hematoma: Report of management and follow-up of 2 cases. Radiol Case Rep 2017;13:516-21.
- 3. Aicardi J. Diseases of the Nervous System in Childhood. London: Mac Keith Press; 1992. p. 822-6.
- 4. Arai H, Sato K, Wachi A, Okuda O, Takeda N. Arachnoid cysts of the middle cranial fossa: Experience with 77 patients who were treated with cystoperitoneal shunting. Neurosurgery 1996;39:1108-12.
- 5. Auer LM, Gallhofer B, Ladurner G, Sager WD, Heppner F, Lechner H. Diagnosis and treatment of middle fossa arachnoid cysts and subdural hematomas. J Neurosurg 1981;54:366-9.

- Bora A, Yokuş A, Batur A, Bulut MD, Yavuz A, Gülşen İ, *et al.* Spontaneous rupture of the middle fossa arachnoid cyst into the subdural space: Case report. Pol J Radiol 2015;80:324-7.
- 7. Cappelen J, Unsgaard G. Arachnoid cysts of the middle cranial fossa and traumatic complications. Childs Nerv Syst 1986;2:225-7.
- 8. Chan JY, Huang CT, Liu YK, Lin CP, Huang JS. Chronic subdural hematoma associated with arachnoid cyst in young adults: A case report. Kaohsiung J Med Sci 2008;24:41-4.
- Chandra VV, Prasad BC, Subramanium CS, Kumar R. Spontaneous intracystic hemorrhage complicating an intracranial arachnoid cyst. J Neurosci Rural Pract 2015;6:629-30.
- 10. Chillala S, Read C, Evans PA. An unusual case of subdural haematoma presenting to the accident and emergency department. Emerg Med J 2001;18:308-9.
- 11. Cole WG, Lam TP. Arachnoid cyst and chronic subdural haematoma in a child with osteogenesis imperfecta Type III resulting from the substitution of glycine 1006 by alanine in the pro alpha 2(I) chain of Type I procollagen. J Med Genet 1996;33:193-6.
- 12. Czernicki T, Marchel A, Nowak A, Bojarski P. Arachnoid cysts of the middle cranial fossa presented as subdural hematomas. Neurol Neurochir Pol 2005;39:328-34.
- 13. Demetriades AK, McEvoy AW, Kitchen ND. Subdural haematoma associated with an arachnoid cyst after repetitive minor heading injury in ball games. Br J Sports Med 2004;38:E8.
- 14. Dilvesi D, Vuleković P, Cigić T, Kojadinović Z, Horvat I, Karan M. Treatment of recurrent chronic subdural hematoma in a patient with arachnoid cyst. Med Pregl 2009;62:469-72.
- Domenicucci M, Russo N, Giugni E, Pierallini A. Relationship between supratentorial arachnoid cyst and chronic subdural hematoma: Neuroradiological evidence and surgical treatment. J Neurosurg 2009;110:1250-5.
- Endo G, Matsumoto M, Yamazaki T, Kuroki T, Seki T, Terao H. Temporal fossa arachnoid cyst associated with chronic subdural hematoma. Clinical analysis of 7 cases. Shinkei Gaisho 1988;11:160-6.
- 17. Furtado LM, Val Filho JA, Ferreira RI, Mariano IG. Intracranial arachnoid cyst rupture after mild TBI in children: Have we underestimated this risk? BMJ Case Rep 2019;12:e228790.
- Galassi E, Piazza G, Gaist G, Frank F. Arachnoid cysts of the middle cranial fossa: A clinical and radiological study of 25 cases treated surgically. Surg Neurol 1980;14:211-9.
- Gelabert-González M, Castro-Bouzas D, Arcos-Algaba A, Santín-Amo JM, Díaz-Cabanas L, Serramito-García R, *et al.* Chronic subdural hematoma associated with arachnoid cyst. Report of 12 cases. Neurocirugia (Astur) 2010;21:222-7.
- Gelabert-González M, Iglesias-Pais M, García-Allut A, Martínez-Rumbo R. Chronic subdural haematoma: Surgical treatment and outcome in 1000 cases. Clin Neurol Neurosurg 2005;107:223-9.
- 21. Hong JC, Kim MS, Chang CH, Kim SH. Arachnoid cyst with spontaneous intracystic hemorrhage and chronic subdural hematoma. J Korean Neurosurg Soc 2008;43:54-6.
- 22. Johnson R, Amine A, Farhat H. Spontaneous acute subdural hematoma associated with arachnoid cyst and intra-cystic hemorrhage. Cureus 2018;10:e3383.

- 23. Kadowaki H, Ide M, Takara E, Yamamoto M, Imanaga H, Jimbo M. A case of arachnoid cyst as sociated with chronic subdural hematoma. No Shinkei Geka 1983;11:431-6.
- 24. Kamiura T, Oka H. A case of chronic subdural hematoma associated with arachnoid cyst. Teikyo Igaku Zasshi 1990;13:261-6.
- 25. Kaszuba MC, Tan LA, Moftakhar R, Kasliwal MK. Nontraumatic subdural hematoma and intracystic hemorrhage associated with a middle fossa arachnoid cyst. Asian J Neurosurg 2018;13:116-8.
- 26. Kertmen H, Gürer B, Yilmaz ER, Sekerci Z. Chronic subdural hematoma associated with an arachnoid cyst in a juvenile taekwondo athlete: A case report and review of the literature. Pediatr Neurosurg 2012;48:55-8.
- 27. Kim DU, Park HR, Chang JC, Park SQ, Cho SJ, Park HK. Disappearance of arachnoid cyst after burrhole trephination: Case series. Korean J Neurotrauma 2019;15:170-5.
- 28. Kim DY, Lee S, Choi BS, Kim JS. Spontaneous disappearance of an arachnoid cyst after burr hole drainage of chronic subdural hematoma. Korean J Neurotrauma 2019;15:159-63.
- 29. Kobayashi A, Nagashima G, Noda M, Kato A, Morishima H, Koike J. A case of organized arachnoid cyst with repeated hemorrhage. Clin Case Rep. 2016;4:250-254.
- Kocaeli H, Korfali E. Rupture of a small middle cerebral artery aneurysm into middle fossa arachnoid cyst presenting as a chronic subdural haematoma. Acta Neurochir (Wien) 2008;150:407-8.
- 31. Kode S, Hegde A, Menon G. Chronic subdural hematoma associated with congenital arachnoid cysts: Management dilemmas. Cureus 2018;10:e2550.
- 32. Kushida Y, Terao H, Shibata I, Shishido M, Seiki Y, Tsutsumi S. Chronic subdural hematoma associated with arachnoid cyststudy of the mechanism of its development. No Shinkei Geka 1983;11:1211-7.
- 33. Kusuno K, Yoshida Y, Takahashi A, Ishii S. Chronic subdural hygroma caused by rupture of arachnoid cyst. As a probable course to chronic subdural hematoma: Case report. Neurol Med Chir (Tokyo) 1984;24:349-54.
- 34. Kwak YS, Hwang SK, Park SH, Park JY. Chronic subdural hematoma associated with the middle fossa arachnoid cyst: Pathogenesis and review of its management. Childs Nerv Syst 2013;29:77-82.
- 35. LaCour F, Trevor R, Carey M. Arachnoid cyst and associated subdural hematoma. Observations on con ventional roentgenographic and computerized tomographic diagnosis. Arch Neurol 1978;35:84-9.
- 36. Leung GK, Fan YW. Chronic subdural haematoma and arachnoid cyst in autosomal dominant polycystic kidney disease (ADPKD). J Clin Neurosci 2005;12:817-9.
- Mooij JJ, Go KG. Cysts, cyst-like tumors and other maldevelopmental tumors. In: Vecht CJ, editor. Handbook of Clinical Neurology. Neuro-Oncology Part 2. Amsterdam: Elsevier Science; 1997. p. 310-4.
- 38. Mori K, Yamamoto T, Horinaka N, Maeda M. Arachnoid cyst is a risk factor for chronic subdural hematoma in juveniles: Twelve cases of chronic subdural hematoma associated with arachnoid cyst. J Neurotrauma 2002;19:1017-27.
- 39. Munk PL, Robertson WD, Durity FA. Middle fossa arachnoid

cyst and subdural hematoma: CT studies. J Comput Assist Tomogr 1988;12:1073-5.

- 40. Nabeshima S, Makita Y, Motomochi M, Itagaki T, Tei T, Keyaki A. Three cases of arachnoid cysts associated with chronic subdural hematoma (author's transl). No To Shinkei 1982;34:173-8.
- 41. Oka Y, Kumon Y, Ohta S, Sakaki S, Ohue S, Takeda S. Chronic subdural hematoma associated with middle fossa arachnoid cysts-three case reports. Neurol Med Chir (Tokyo) 1994;34:95-9.
- 42. Okura A, Noguchi S, Yuge T, Maruiwa H, Matsunaga M, Shigemori M. A case of convexity arachnoid cyst associated with chronic subdural hematoma and intracystic hemorrhage. No Shinkei Geka 1994;22:273-7.
- 43. Page A, Paxton RM, Mohan D. A reappraisal of the relationship between arachnoid cysts of the middle fossa and chronic subdural haematoma. J Neurol Neurosurg Psychiatry 1987;50:1001-7.
- 44. Parsch C, Krau J, Hoffman E, Meixensberger J, Roosen K. Arachnoid cysts associated with subdural hematomas and hygromas. Follow-up, and review of the literature. Neurosurgery 1997;40:483-90.
- 45. Patel AP, Oliverio PJ, Kurtom KH, Roberti F. Spontaneous subdural hematoma and intracystic hemorrhage in an arachnoid cyst. Radiol Case Rep 2015;4:298.
- 46. Prabhu VC, Bailes JE. Chronic subdural hematoma complicating arachnoid cyst secondary to soccer-related head injury: Case report. Neurosurgery 2002;50:195-7; discussion 197-8.
- 47. Rengachary SS, Watanabe I. Ultrastructure and pathogenesis of intracranial arachnoid cysts. J Neuropathol Exp Neurol 1981;40:61-83.
- Saito A, Nakazawa T, Matsuda M, Handa J. Association of subdural hematoma and middle fossa arachnoid cyst: Report of 3 cases and a review. No Shinkei Geka 1987;15:689-93.
- 49. Sato K, Shimoji T, Yaguchi K, Sumie H, Kuru Y, Ishii S. Middle fossa arachnoid cyst: Clinical, neuroradiological, and surgical features. Childs Brain 1983;10:301-16.
- 50. Schachenmayr W, Friede RL. Fine structure of arachnoid cysts. J Neuropathol Exp Neurol 1979;38:434-46.
- 51. Servadei F, Vergani G, Fratarelli M, Pasini A, Arista A, Fagioli L. Arachnoid cyst of middle cranial fossa and ipsilateral subdural haematoma: Diagnostic and therapeutic implications in three cases. Br J Neurosurg 1993;7:249-53.
- 52. Smith RA, Smith WA. Arachnoid cysts of the middle cranial fossa. Surg Neurol 1976;5:246-52.
- 53. Starkman SP, Brown TC, Linell EA. Cerebral arachnoid cysts. J Neuropathol Exp Neurol 1958;17:484-500.
- 54. Suzuki M, Takahashi S, Sonobe M, Kuwayama N. Arachnoid cyst of the middle cranial fossa combined with ipsilateral multiple chronic subdural hematomas. Case report. Neurol Med Chir (Tokyo) 1986;26:240-4.
- 55. Tajima K, Saito Y, Nagai K, Takeda Y, Miwa T, Hasue M, *et al.* Clinical analysis of six cases of arachnoid cysts associated with chronic subdural hematomas or intracystic hemorrhage. Shinkei Gaisho 1984;7:123-30.
- 56. Takanohashi M, Amano Y, Mizutani T, Tanoi C, Akabane A. Three cases of arachnoid cyst of the middle cranial fossa associated with subdural hematoma. Shizuoka Saiseikai Byoin

Igaku Zasshi 1986;4:9-18.

- 57. Takayasu T, Harada K, Nishimura S, Onda J, Nishi T, Takagaki H. Chronic subdural hematoma associated with arachnoid cyst. Two case histories with pathological observations. Neurol Med Chir (Tokyo) 2012;52:113-7.
- 58. Tsuzuki N, Katoh H, Ohtani N. Chronic subdural hematoma complicating arachnoid cyst secondary to soccer-related head injury: Case report. Neurosurgery 2003;53:242-3.
- Ulmer S, Engellandt K, Stiller U, Nabavi A, Jansen O, Mehdorn MH. Chronic subdural hemorrhage into a giant arachnoidal cyst (Galassi classification Type III). J Comput Assist Tomogr 2002;26:647-53.
- 60. Van Burken MM, Sarioglu AC, O'Donnell HD. Supratentorial arachnoid cyst with intracystic and subdural haematoma. Neurochirurgia (Stuttg) 1992;35:199-203.
- Varma TR, Sedzimir CB, Miles JB. Post-traumatic complications of arachnoid cysts and temporal lobe agenesis. J Neurol Neurosurg Psychiatry 1981;44:29-34.
- 62. Voss M, Knottenbelt JD, Peden MM. Patients who reattend after head injury: A high risk group. BMJ 1995;311:1395-8.
- 63. Wang KD, Zhao JZ, Li JS, Zhang Y. Clinical study of patients of arachnoid cyst associated with chronic subdural hematoma. Zhonghua Yi Xue Za Zhi 2011;91:460-3.
- 64. Wester K, Helland CA. How often do chronic extracerebral haematomas occur in patients with intracranial arachnoid

cysts? J Neurol Neurosurg Psychiatry 2008;79:72-5.

- 65. Wester K. Gender distribution and sidedness of middle fossa arachnoid cysts: A review of cases diagnosed with computed imaging. Neurosurgery 1992;31:940-4.
- 66. Wijdicks EF, Torres VE, Schievink WI. Chronic subdural hematoma in autosomal dominant polycystic kidney disease. Am J Kidney Dis 2000;35:40-3.
- 67. Yüksel MO, Gürbüz MS, Senol M, Karaarslan N. Spontaneous subdural haematoma developing secondary to arachnoid cyst rupture. J Clin Diagn Res 2016;10:PD05-6.
- 68. Zeng T, Shi SS, Lin YF. Chronic subdural hematoma associated with sylvian arachnoid cyst in juvenile athletes: Report of two cases and literature review. Chin J Traumatol 2011;14:174-7.
- 69. Zhang H, Zhang J, Chen G. Chronic subdural hematoma associated with arachnoid cyst: Report of two cases. Chin Med J 2007;120:2339-40.
- 70. Ziaka DS, Kouyialis AT, Boviatsis EJ, Sakas DE. Asymptomatic massive subdural hematoma in a patient with bitemporal agenesis and bilateral temporal arachnoid cysts. South Med J 2008;101:324-6.

**How to cite this article:** Sayer FT, Alanezi AK, Zaidan SN. Spontaneous chronic subdural hematoma associated with arachnoid cyst in a child: A case report and critical review of the literature. Surg Neurol Int 2022;13:156.