# CORRECTION

**Open Access** 

Correction to: Inflammatory markers before and after farrowing in healthy sows and in sows affected with postpartum dysgalactia syndrome

M. Kaiser<sup>1\*</sup>, M. Jacobson<sup>2</sup>, P. H. Andersen<sup>2</sup>, P. Bækbo<sup>3</sup>, J. J. Cerón<sup>4</sup>, J. Dahl<sup>5</sup>, D. Escribano<sup>4</sup> and S. Jacobsen<sup>1</sup>

## Correction

The original article [1] contains an error whereby the caption in Figure 8 is incorrect; the correct caption can be seen ahead alongside its respective image.



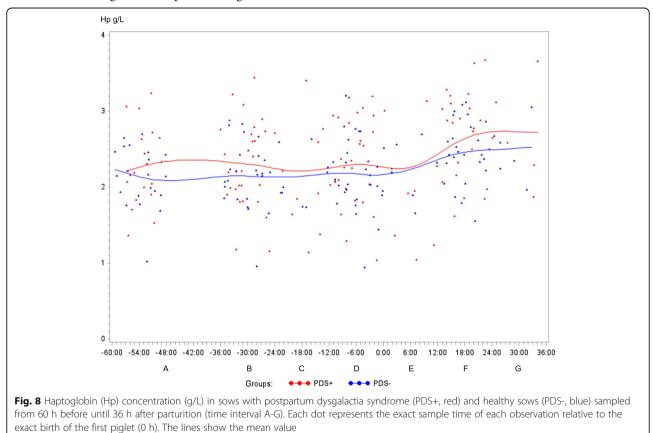

\* Correspondence: kaiser@sund.ku.dk

<sup>1</sup>Department of Veterinary Clinical Sciences, Faculty of Health and Medical Sciences, Copenhagen University, Højbakkegård Alle 5, 2630 Taastrup, Denmark



© The Author(s). 2018 **Open Access** This article is distributed under the terms of the Creative Commons Attribution 4.0 International License (http://creativecommons.org/licenses/by/4.0/), which permits unrestricted use, distribution, and reproduction in any medium, provided you give appropriate credit to the original author(s) and the source, provide a link to the Creative Commons license, and indicate if changes were made. The Creative Commons Public Domain Dedication waiver (http://creativecommons.org/publicdomain/zero/1.0/) applies to the data made available in this article, unless otherwise stated.

### Author details

<sup>1</sup>Department of Veterinary Clinical Sciences, Faculty of Health and Medical Sciences, Copenhagen University, Højbakkegård Alle 5, 2630 Taastrup, Denmark. <sup>2</sup>Department of Clinical Sciences, Faculty of Veterinary Medicine and Animal Science, Swedish University of Agricultural Sciences, p.o. Box 7054, SE-750 07 Uppsala, Sweden. <sup>3</sup>SEGES, Danish Pig Research Center, Danish Agriculture & Food Council, Agro Food Park 15, 8200 Aarhus N, Denmark. <sup>4</sup>Department of Animal Medicine and Surgery, Regional "Campus of Excellence Mare Nostrum", University of Murcia, 30100 Espinardo, Murcia, Spain. <sup>5</sup>Danish Agriculture and Food Council, Axelborg, Axeltorv 3, 1709 Copenhagen V, Denmark.

### Published online: 01 June 2018

#### Reference

 Kaiser M, et al. Inflammatory markers before and after farrowing in healthy sows and in sows affected with postpartum dysgalactia syndrome. BMC Vet Res. 2018;14:83.