

Since January 2020 Elsevier has created a COVID-19 resource centre with free information in English and Mandarin on the novel coronavirus COVID-19. The COVID-19 resource centre is hosted on Elsevier Connect, the company's public news and information website.

Elsevier hereby grants permission to make all its COVID-19-related research that is available on the COVID-19 resource centre - including this research content - immediately available in PubMed Central and other publicly funded repositories, such as the WHO COVID database with rights for unrestricted research re-use and analyses in any form or by any means with acknowledgement of the original source. These permissions are granted for free by Elsevier for as long as the COVID-19 resource centre remains active. NEUROLOG

www.journals.elsevier.com/neurology-perspectives

PERSPECT



SCIENTIFIC LETTER

Bilateral olfactory bulb enhancement in a case of COVID19 with anosmia



Realce bilateral del bulbo olfatorio en un paciente con COVID-19 y anosmia

C. Castañeda-Cruz¹, B. Talavera^{2,*}, D. García-Azorín², R. Sigüenza-González¹, J. Trigo-López², E. Martínez-Pías² and M. Rodríguez-Velasco¹

¹ Radiology Department. Hospital Clínico Universitario de Valladolid. Valladolid, Spain
² Neurology Department. Hospital Clínico Universitario de Valladolid, Valladolid, Spain

Received 28 April 2021; accepted 3 May 2021 Available online 28 May 2021

Case report

A 39-year-old man male presented to the emergency room with right periocular headache, different and more intense than his usual migraine; cough; pleuritic chest pain; anosmia and dysgeusia for three days. Auscultation revealed bibasal crackling rales with no other abnormal signs in the physical and neurological examination. His blood tests showed increased levels of D-dimer, interleukin 6, ferritin and C-reactive protein. The real-time reverse-transcriptase-polymerase-chain-reaction assav from oropharyngeal swab was positive for Severe Acute Respiratory Syndrome Coronavirus-2 (SARS-CoV-2) and serum antibody testing exhibited positive IgM and negative IgG antibodies versus SARS-CoV-2. Chest X-ray findings were described as bibasal opacities with associated interstitial pattern. The SARS-CoV-2 RT-PCR in cerebrospinal fluid (CSF) was negative and all the CSF parameters were within normal range. He was therefore diagnosed with bilateral COVID pneumonia. On the 10th day since the onset of symptoms, after a remarkable improvement of

Abbreviations: SARS-CoV-2, Severe Acute Respiratory Syndrome Coronavirus-2; CSF, cerebrospinal fluid; MRI, magnetic resonance imaging

* Corresponding author:

E-mail addresses: blanca.talavera@hotmail.com, 05324324p@saludcastillayleon.es (B. Talavera).

the clinic and completely recovery of the smell, a magnetic resonance imaging (MRI) was carried out. The MRI (Fig. 1) showed bilateral localized contrast enhancement in olfactory bulbs. Pathophysiology of anosmia in Covid-19 patients is yet unknown and the neurotropism of the virus is unclear.^{1–2} Enhancement of olfactory bulb could suggest focal neuropathy. In the present case, it was notable that image findings persisted longer in time regardless of the symptom's remission.

Compliance with Ethical Standards

This study was approved by the hospital Ethics Review Board (code PI:17-831)

The patient has given the written consent for participating and publication of its potential personal data.

Availability of data and material is available upon request by the corresponding author.

Authors' contributions

All authors contributed to the study conception and design. Material preparation and data collection were performed by Carlos Castañeda Cruz, Blanca Talavera, David García Azorín Rebeca Sigüenza González, Javier Trigo López, Enrique Martínez Pías and Margarita Rodríguez Velasco. The first draft of the manuscript was written by Carlos Castañeda Cruz and Blanca Talavera and

https://doi.org/10.1016/j.neurop.2021.05.002

^{2667-0496/© 2021} Sociedad Española de Neurología. Published by Elsevier España, S.L.U. This is an open access article under the CC BY-NC-ND license (http://creativecommons.org/licenses/by-nc-nd/4.0/).

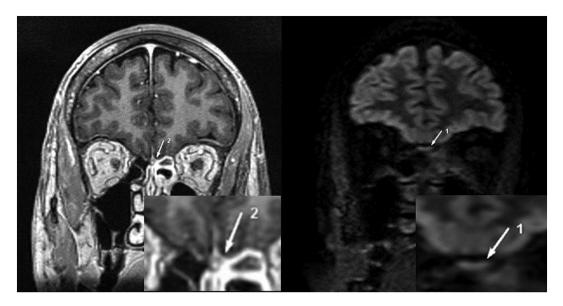

Fig. 1 Left: Brain MRI. T1-BRAVO Coronal slice with paramagnetic contrast. The white arrow (2) points the olfactory bulbs, showing bilateral contrast enhancement. Right: Brain MRI. T2/FLAIR Coronal slice. The white arrow (1) points the olfactory bulbs, showing bilateral T2 hyperintensity.

all authors commented on previous versions of the manuscript. All authors drafted the work, revised it critically for important intellectual content and approved the final manuscript.

Declaration of Competing Interest

The authors declare that they have no known competing financial interests or personal relationships that could have appeared to influence the work reported in this paper.

References

- 1. Ng Kee Kwong KC, Mehta PR, Shukla G, Mehta AR. COVID-19, SARS and MERS: a neurological perspective. J Clin Neurosci. 2020;77: 13–6. https://doi.org/10.1016/j.jocn.2020.04.124.
- Aragão MFVV, Leal MC, Cartaxo Filho OQ, Fonseca TM, Valença MM. Anosmia in COVID-19 associated with injury to the olfactory bulbs evident on MRI. AJNR Am J Neuroradiol. 2020;41:1703–6. https://doi.org/10.3174/ajnr.A6675.